MEDICOVER HOSPITALS

UNIT NO.04,BASEMENT, C/O MEDICOVER HOSPITALS,PLOT NO.01,SECTOR NO.10,KHARGHAR,PANVEL (RAIGAD ZONE 1)MAHARASHTRA INDIA 410210 ., Navimumbai

Name	: Mr. SANDEEP TRIPATHI	**Age /Sex**	: 38Y Y(s)/MALE
Bill No.	: MCB54250301828	**UMR No.**	: 542503000489

LABORATORY REPORT : BIOCHEMISTRY

Parameters	Result	Reference Range	Units
HBA1C (GLYCOSYLATED HAEMOGLOBIN)			
(Bill Date : 07-Mar-2025 09:11 AM **Result ID :** RMI250305811)			
HBA1C *HPLC*	5.1	" Normal : < 5.7% Pre diabetic : 5.7 % - 6.5 % Diabetic : > 6.5 %	
FBS (FASTING BLOOD GLUCOSE WITH URINE GLUCOSE)			
(Bill Date : 07-Mar-2025 09:11 AM **Result ID :** RMI250305820)			
FASTING BLOOD GLUCOSE *Hexokinase*	93	Normal Range : 70 - 99 Impaired Glucose tolerance : 100 -125 Diabetes Mellitus : >=126	mg/dL
FASTING URINE GLUCOSE	NIL		

N SHARADA
MD Pathology, Head - Lab Services

Name	: Mr. SANDEEP TRIPATHI	**Age /Sex**	: 38Y Y(s)/MALE
Bill No.	: MCB54250301828	**UMR No.**	: 542503000489

LABORATORY REPORT : BIOCHEMISTRY

Parameters	Result	Reference Range	Units
BUN(BLOOD UREA NITROGEN)			
(Bill Date : 07-Mar-2025 09:11 AM **Result ID :** RMI250305810)			
BUN (Blood Urea Nitrogen.) *Calculated*	12	7 - 21.0	mg/dL
LIPID PROFILE			
(Bill Date : 07-Mar-2025 09:11 AM **Result ID :** RMI250305812)			
TOTAL CHOLESTEROL *Enzymatic colorimetric*	128	Desirable : : < 200 mg/dL Borderline High : : 200 - 239 mg/dL High risk : > 240 mg/dL	mg/dL
HDL CHOLESTEROL *Homogeneous enzymatic colorimetric*	30	Low : : < 40 mg/dL High : : > 60 mg/dL	mg/dL
LDL CHOLESTEROL *Direct-Enzymatic colorimetric*	74	Very High : - > 190 mg/dL Optimal : - < 100 mg/dL Near Optimal : 100 - 129 mg/dL High : 160 - 189 mg/dL Borderline High:130-159 mg/dl	mg/dL
VLDL *Calculation*	**31 ***	2 - 30 mg/dL	mg/dL
SERUM TRYGLYCERIDES *Enzymatic colorimetric*	**158 ***	< 150 mg/dL Borderline High : 150 - 199 mg/dL High : 200 - 499 mg/dL	mg/dL
CHO/HDL RATIO *Calculation*	**4.27 ***	Normal : - < 3.5 High Risk : - > 5.0	
LDL/HDL RATIO	2.47		
SERUM CREATININE			
(Bill Date : 07-Mar-2025 09:11 AM **Result ID :** RMI250305813)			
CREATININE *Jaffe*	**0.75 ***	0.8 - 1.3	mg/dL
BUN / CREATININE RATIO			
(Bill Date : 07-Mar-2025 09:11 AM **Result ID :** RMI250305814)			
BUN / CREATININE RATIO *CALCULATED*	16	10-20	

Name	: Mr. SANDEEP TRIPATHI	**Age /Sex**	: 38Y Y(s)/MALE
Bill No.	: MCB54250301828	**UMR No.**	: 542503000489

LFT(LIVER FUNCTION TEST)

(Bill Date : 07-Mar-2025 09:11 AM **Result ID :** RMI250305815)

TOTAL BILIRUBIN *DIAZO*	1.0	<1.2	mg/dL
DIRECT BILIRUBIN *DIAZO*	**0.3 ***	<=0.20	mg/dL
INDIRECT BILIRUBIN *Calculated*	0.7	<=1.0	mg/dL
SGPT (ALT) *UV without P5P*	18	<=41	U/L
SGOT (AST) *UV without P5P*	20	<=40	U/L
ALKALINE PHOSPHATASE (ALP) *PNPP, AMP Buffer - IFCC Ref.*	90	40-129 U/L	U/L
TOTAL PROTEINS *Biuret method*	7.5	6.0 - 8.0 g/dL	g/dL
SERUM ALBUMIN *Bromcresol Green (BCG)*	4.9	3.5 - 5.2 g/dL	g/dL
GLOBULINS *Calculated*	2.6	2.5 - 3.5 g/dL	g/dL
A/G RATIO *Calculation*	1.88	1.2 - 2.5	
GAMMA GLUTAMYL TRANSFERASE(GGT) *G-glutamyl-carboxy-nitroanilide-IFCC*	18	6-42	U/L

SERUM URIC ACID

(Bill Date : 07-Mar-2025 09:11 AM **Result ID :** RMI250305816)

SERUM URIC ACID *uricase*	**3.3 ***	3.4-7.0	mg/dL

T3,T4 AND TSH

(Bill Date : 07-Mar-2025 09:11 AM **Result ID :** RMI250305821)

T3 *ECLIA*	157.6	70 - 204	ng/dL
T4 *ECLIA*	11.03	5.1 - 14.1	ug/dL

Name	: Mr. SANDEEP TRIPATHI	**Age /Sex**	: 38Y Y(s)/MALE
Bill No.	: MCB54250301828	**UMR No.**	: 542503000489

TSH(THYROID STIMULATING HORMONE) *ECLIA*	2.55	0.270 - 4.20	uIU/mL

PLBS (POST LUNCH BLOOD SUGAR WITH URINE SUGAR)

(Bill Date : 07-Mar-2025 09:11 AM **Result ID :** RMI250306223)

PLBS (POST LUNCH BLOOD GLUCOSE)	77	Normal Range : <140 Impaired Glucose Tolerance : 140 -199 Diabetes Mellitus: >=200
URINE SUGAR	NIL	

PATIL SONIYA ANANT
MBBS MD PATHOLOGY

MEDICOVER HOSPITALS

UNIT NO.04,BASEMENT, C/O MEDICOVER HOSPITALS,PLOT NO.01,SECTOR NO.10,KHARGHAR,PANVEL (RAIGAD ZONE 1)MAHARASHTRA INDIA 410210 ., Navimumbai

Name	: Mr. SANDEEP TRIPATHI	**Age /Sex**	: 38Y Y(s)/MALE
Bill No.	: MCB54250301828	**UMR No.**	: 542503000489

LABORATORY REPORT : BLOOD BANK

Parameters	Result	Reference Range	Units

BLOOD GROUPING AND RH

(Bill Date : 07-Mar-2025 09:11 AM **Result ID :** RMI250305819)

BLOOD GROUP *Tube agglutination*	O		
RH TYPE	POSITIVE		

INTERPRETATION

1. If Rh is Du positive it is best considered as Rh negative as recipient and Rh positive as donor. Proper Cross matching is recommended before transfusion.
2. In case of forward and reverse grouping discrepancy, clinical correlation and repeat sample analysis is recommended.
3. For Infants below 6 months only forward grouping is performed.
4. A sub-grouping is recommended after the age of 6 months.

N SHARADA
MD Pathology, Head - Lab Services

Name	: Mr. SANDEEP TRIPATHI	**Age /Sex**	: 38Y Y(s)/MALE
Bill No.	: MCB54250301828	**UMR No.**	: 542503000489

LABORATORY REPORT : CLINICAL PATHOLOGY

Parameters	Result	Reference Range	Units
CUE(COMPLETE URINE EXAMINATION)			
(Bill Date : 07-Mar-2025 09:11 AM **Result ID :** RMI250305817)			
PHYSICAL EXAMINATION			
VOLUME	20ML		ml
COLOUR	PALE YELLOW	PALE YELLOW	
APPEARANCE	CLEAR	CLEAR	
CHEMICAL EXAMINATION			
DEPOSIT	ABSENT	ANSENT	
SPECIFIC GRAVITY *Bromthymol blue*	1.025	1.000 - 1.030	
PH *Bromthymol blue*	6.0	5.0 - 8.0	
PROTEIN *Tetra-bromophenol blue/Heat coagulation test*	NIL	NIL (<15 mg/dL)	
GLUCOSE *Glucose oxidase Peroxidase/Benedict?s test*	NIL	NIL (<25 mg/dL)	
UROBILINOGEN *Diazonium salt*	NIL	NIL	
KETONE *Sodium nitroprusside/Rothera?s test.*	NIL	NIL (<5 mg/dL)	
BILIRUBIN *Dipstick/Fouchets test*	NIL	NEGATIVE	
BILE SALT *Hays sulphur powder*	NIL	NEGATIVE	
BILE PIGMENT *Fouchet test*	NIL	NEGATIVE	
NITRITE *Sulfanilic acid*	NIL	NEGATIVE	
LEUCOCYTE ESTERASE	NIL	NEGATIVE	

MEDICOVER HOSPITALS

UNIT NO.04,BASEMENT, C/O MEDICOVER HOSPITALS,PLOT NO.01,SECTOR NO.10,KHARGHAR,PANVEL (RAIGAD ZONE 1)MAHARASHTRA INDIA 410210 ., Navimumbai

Name	: Mr. SANDEEP TRIPATHI	**Age /Sex**	: 38Y Y(s)/MALE
Bill No.	: MCB54250301828	**UMR No.**	: 542503000489

MICROSCOPIC EXAMINATION

PUS CELLS	2-3	0 - 5 /hpf	
EPITHELIAL CELLS	0-1	0 - 5	hpf
RBC	NIL	0 - 5 /hpf	
CAST *Microscopy examination*	NIL	NIL	
CRYSTALS	NIL	NIL	
BACTERIA *Microscopic examination*	NIL		
YEAST *Microscopic examination*	NIL		
AMORPHOUS DEPOSITS *Microscopic examination*	NIL		
MUCUS THREAD *Microscopic examination*	NIL		

NOTE

Microscopic examination of urine is carried out on centrifuged urinary sediment

Dr Neeta Shrivastava
MBBS, MD, DNB (Microbiology)

MEDICOVER HOSPITALS

UNIT NO.04,BASEMENT, C/O MEDICOVER HOSPITALS,PLOT NO.01,SECTOR NO.10,KHARGHAR,PANVEL (RAIGAD ZONE 1)MAHARASHTRA INDIA 410210 ., Navimumbai

Name	: Mr. SANDEEP TRIPATHI	**Age /Sex**	: 38Y Y(s)/MALE
Bill No.	: MCB54250301828	**UMR No.**	: 542503000489

LABORATORY REPORT : HAEMATOLOGY

Parameters	Result	Reference Range	Units
CBP(COMPLETE BLOOD PICTURE)			
(Bill Date : 07-Mar-2025 09:11 AM **Result ID :** RMI250305809)			
R B C COUNT *Electrical Impedance*	5.08	4.5 - 5.5 10^{12}/L	10^{12}/L
HEMOGLOBIN *Photometric*	14.2	13.0 - 17.0	gms/dL
PCV/HCT *Calculated*	45.4	40 - 50	%
MCV *Calculated*	89.4	83 - 101	fl
MCH *Calculated*	28.0	27 - 32	pg
MCHC *Calculated*	**31.3 ***	31.5 - 34.5	g/dL
RDW(cv)	**17.3 ***	11.6 - 14.0 %	%
TLC (TOTAL LEUCOCYTE COUNT) *Impedance*	6.11	4.0 - 10.0	10^3/µl
DIFFERENTIAL COUNT			
NEUTROPHILS *DHSS/Microscopy*	67	40 - 80 %	
LYMPHOCYTES *DHSS/Microscopy*	23	20 - 40 %	
MONOCYTES *DHSS/Microscopy*	05	02 - 10 %	
EOSINOPHILS *DHSS/Microscopy*	05	00 - 06 %	
BASOPHILS *DHSS/Microscopy*	00	00 - 01 %	
PLATELET COUNT *Electrical Impedance*	**97 ***	150 - 400 10^3/µL	10^3/µL

RBC

Platelets reduced on smear; macro platelets seen

MEDICOVER HOSPITALS

UNIT NO.04,BASEMENT, C/O MEDICOVER HOSPITALS,PLOT NO.01,SECTOR NO.10,KHARGHAR,PANVEL (RAIGAD ZONE 1)MAHARASHTRA INDIA 410210 ., Navimumbai

Name	: Mr. SANDEEP TRIPATHI	**Age /Sex**	: 38Y Y(s)/MALE
Bill No.	: MCB54250301828	**UMR No.**	: 542503000489

ESR

(Bill Date : 07-Mar-2025 09:11 AM **Result ID :** RMI250305818)

ESR *MODIFIED WESTERGREN`S METHOD*	04	0 - 10	mm/1st hour

N SHARADA
MD Pathology, Head - Lab Services

MEDICOVER HOSPITALS

MEDICOVER HOSPITALS

MEDICAL HEALTH CHECK- UP ASSESMENT FORM

NAME : Mr / Mrs Sandeep Tripathi DATE: 7/3/25

AGE : 39Y SEX: Male/ Female

UMR NO : 5H2503000489 DOCTOR'S NAME:

Health checkup

TEMP :	96.3 °f	BP :	130/100 mmHg
PULSE :	80 b/m	HEIGHT :	172 cm
RR :	20 b/m	WEIGHT :	68.0 kg
SPO2 :	98 %	HGT:	-

REMARK:

MEDICOVER
HOSPITALS

Patient ID:	*542503000489*	*Patient Name:*	*SANDEEP TRIPATHI*
Age:	*38YRS*	*Sex:*	*M*
Accession Number:		*Modality:*	*US*
Referring Physician:	*EHC*	*Study:*	*USG ABDOMEN*
Study Date:	*07-Mar-2025*		

ULTRASOUND EXAMINATION OF ABDOMEN & PELVIS

The Liver is normal in size (13.6 cm) and shows normal parenchymal reflectivity. No focal lesion is seen. The Hepatic veins appear normal. There is no IHBR dilatation. The portal vein appears normal.

The gall bladder is physiologically distended with normal wall thickness. There is no evidence of gallstones. C.B.D. is of normal caliber.

The Pancreas is normal in size and shows homogeneous reflectivity.

The spleen is normal size. It measures 10.7 cm in long axis. No focal lesion is seen.

Both kidneys are normal in position and size. They show normal cortical reflectivity and cortico-medullary distinction.
The Right Kidney measures 10.5 x 4.8 cm.
The Left Kidney measures 10.3 x 5.2 cm.
There is no evidence of renal calculi, hydronephrosis, or mass noted.

There is no evidence of ascites or para aortic lymphadenopathy.

The Urinary bladder is adequately distended and shows normal wall thickness. No evidence of any intraluminal mass or calculi.

The Prostate gland is normal in size.
It has smooth outlines and normal reflectivity. It measures 17 cc.

IMPRESSION:

No significant abnormality seen.

DR. RIYAJUL HAQUE
MD RADIODIAGNOSIS.

HC 542503000489 SANDEEP TRIPATHY 3/7/2025 1:54:25 PM
38 Years Male

Rate	75
PR	166
QRSD	73
QT	333
QTc	372

. Sinus rhythm.....normal P axis, V-rate 50- 99
. Abnormal R-wave progression, early transition.....QRS area>0 in V2

--AXIS--

P	62
QRS	5
T	29

- OTHERWISE NORMAL ECG -

12 Lead; Standard Placement Unconfirmed Diagnosis

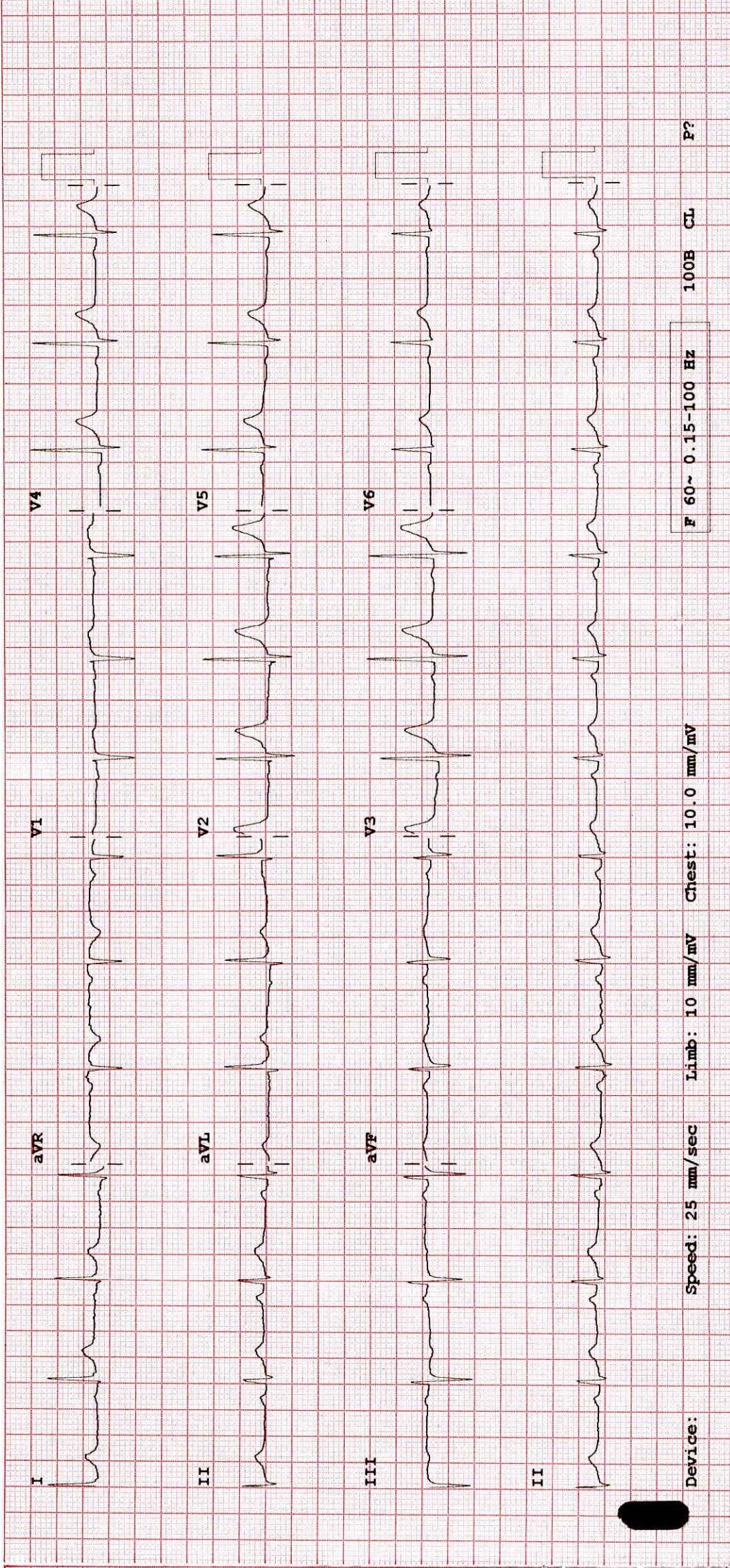

Device: Speed: 25 mm/sec Limb: 10 mm/mV Chest: 10.0 mm/mV F 60~ 0.15-100 Hz 100B CL P?

MEDICOVER HOSPITALS

Patient ID:	*542503000489*	*Patient Name:*	*SANDEEP TRIPATHI*
Age:	*38YRS*	*Sex:*	*M*
Accession Number:		*Modality:*	*US*
Referring Physician:	*EHC*	*Study:*	*USG ABDOMEN*
Study Date:	*07-Mar-2025*		

ULTRASOUND EXAMINATION OF ABDOMEN & PELVIS

The Liver is normal in size (13.6 cm) and shows normal parenchymal reflectivity. No focal lesion is seen. The Hepatic veins appear normal. There is no IHBR dilatation. The portal vein appears normal.

The gall bladder is physiologically distended with normal wall thickness. There is no evidence of gallstones. C.B.D. is of normal caliber.

The Pancreas is normal in size and shows homogeneous reflectivity.

The spleen is normal size. It measures 10.7 cm in long axis. No focal lesion is seen.

Both kidneys are normal in position and size. They show normal cortical reflectivity and cortico-medullary distinction.
The Right Kidney measures 10.5 x 4.8 cm.
The Left Kidney measures 10.3 x 5.2 cm.
There is no evidence of renal calculi, hydronephrosis, or mass noted.

There is no evidence of ascites or para aortic lymphadenopathy.

The Urinary bladder is adequately distended and shows normal wall thickness. No evidence of any intraluminal mass or calculi.

The Prostate gland is normal in size.
It has smooth outlines and normal reflectivity. It measures 17 cc.

IMPRESSION:

No significant abnormality seen.

DR. RIYAJUL HAQUE
MD RADIODIAGNOSIS.

MEDICOVER HOSPITALS
NAVI MUMBAI

2D ECHO CARDIOGRAPHY WITH COLOR DOPPLER

Name	**: Mr. Sandeep Tripathi**	**Date:-07/03/2025**
Age / Sex	**: 38 Yrs / Male**	**UMR No. 542503000489**
Referred By	**: Health check up**	

FINDINGS:

- No left ventricle regional wall motion abnormality.
- Normal left ventricle systolic function. LVEF = 60%.
- No left ventricle diastolic dysfunction. No e/o raised LVEDP.
- Trivial mitral regurgitation.
- No aortic regurgitation. No aortic stenosis.
- Trivial tricuspid regurgitation. No pulmonary hypertension.
  PASP = 22 mmHg
  No left ventricle clot / vegetation / pericardial effusion.
- Intact IAS and IVS.
- Normal left atrium and left ventricle dimensions.
- Normal right atrium and right ventricle dimensions.
- Normal right ventricle systolic function. No hepatic congestion.

IMP:

- **No RWMA.**
- **Trivial MR and TR. No PH.**
- **Normal LV and RV systolic function.**

DR RISHI BHARGAVA
MD DM CARDIOLOGY

M-MODE MEASURMENTS:

LA	34	mm
AO root	29	mm
AO CUSP SEP	18	mm
LVID(s)	33	mm
LVID(d)	42	mm
IVS(d)	11	mm
LVPW(d)	10	mm
RVID(d)	29	mm
RA	31	mm
LVEF	60	%

	PEAK	MEAN	Vmax	Gradient of Regurgitation
MITRAL	N			Trivial
AORTIC	7			Nil
TRICUSPID	22			Trivial
PULMONERY	4.1			Nil

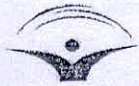

MEDICOVER HOSPITALS

MEDICOVER HOSPITALS

MEDICAL HEALTH CHECK- UP ASSESMENT FORM

NAME : Mr / Mrs Sandeep Tripathi DATE: 7/3/25

AGE : 39Y SEX: Male/ Female

UMR NO : 25H2503000289 DOCTOR'S NAME:

Health checkup

TEMP :	96.3 °f	BP :	130/100 mmHg
PULSE :	80 b/m	HEIGHT :	172 cm
RR :	20 b/m	WEIGHT :	68.0 kg
SPO2 :	98 %	HGT:	-

REMARK:

MEDICOVER HOSPITALS

OUT PATIENT DEPARTMENT

Patient Name	: Mr. SANDEEP TRIPATHI	**UMR No**	: 542503000489
Age/Gender	: 38Years, 8Months/MALE	**Bill No**	: HC542503000272_13 **Bill Dt** : 07-Mar-2025
Mobile	: 9450729782	**Visit Dt.**	: 07-Mar-2025 **Visit Type**: Single
Organisation	: AROCFEMI HEALTHCARE PVT LTD (MEDIWHEEL)		

Vitals :

BP Sit	BP Stand	Weight	Height	HR	TEMP	Resp	SP02	BMI
130/100	0/	68.0	172	80	96.3	20	98	23

Consultant :

DR.Anushree Sameer Vankar

CONSULTANT

Ophthalmology History :

HEALTH CHECKUP

Assessment And Plan :

VN(PGP) (RE) : 6I7.5 N6 (LE): 6/7.5 N6
COLOUR VISION : (BE) NORMAL
REF : (RE) : -1.75DS --6/6 (LE) : -1.75DS-:6/6
ANT SEG (BE) - WNL DISC (BE) - 0.5

Remarks :

CONSULTATION (11 AM TO 3 PM)

Rx :

TOTAL NO.OF MEDICINES: 1

	Medicine	Frequency	Route - Timing - Duration
1	**REFRESH TEARS EYE DROP**	**1-1-1-1**	LOCAL APPLICATION - Not Applicable - 1 Months
	Dose/ Volume / Tablet : 1 DROP	*Timing :* --	

DR.Anushree Sameer Vankar

CONSULTANT

Created By : Darshana Amol Jadhav - 029772
Printed By : Vikrant Padghan - 022706

Created On : 07-Mar-2025 09:10 AM
Printed On : 10-Mar-2025 03:50 PM

MEDICOVER HOSPITALS

Patient ID:	*542503000489*	*Patient Name:*	*SANDEEP TRIPATHI*
Age:	*38 Years*	*Sex:*	*M*
Accession Number:	*HC*	*Modality:*	*DX*
Referring Physician:	*DR ER*	*Study:*	*CHEST*
Study Date:	*07-Mar-2025*		

RADIOGRAPH CHEST PA VIEW

Both lungs are clear.

The frontal cardiac dimensions are normal.

The pleural spaces are clear.

Both hilar shadows are normal in position and density.

No diaphragmatic abnormality is seen.

The soft tissues and bony thorax are normal.

Impression:

- **No significant abnormality is seen.**

DR. RIYAJUL HAQUE
MD RADIODIAGNOSIS.