



# PANACEA HOSPITAL

B 36/44 F.K KABIR NAGAR, DURGAKUND  
TOLLFREE NO-18001233070. Whatsapp No - 8795832852  
www.piire.org  
panaceaquery@gmail.com|panceahospitalit@gmail.com



## OP Slip

Print Date : 15-Nov-2024 11:45AM



<b>UHID No</b> :- UD-24250004380	<b>OP No</b> :- OP-24250013052	<b>OP Date</b> :- 15 Nov 2024 11:44AM
<b>Patient Name</b> :- Mr - SHIV PRATAP SINGH	<b>Age/Sex</b> :- 28 Y/Male	<b>Mobile No</b> :- 9761884970
<b>Father</b> :-	<b>Department</b> :- GENERAL MEDICINE	
<b>Pay Type</b> :- Cr	<b>Consultant</b> :- Dr Pallavi Mishra (MBBS,MD,MBBS)	
<b>Token No</b> :- NOR. - 6	<b>Paid/Bal</b> :- 0.00 /1000.00	
<b>Patient Type</b> :- Normal		
<b>Address</b> :- KORARI SARHAD PILAKHTARFATEH 2051147, Firozabad, Firozabad		

BP :- 117/75 **Rx**  
 height :- 177  
 Weight (kg) :- 65kg  
 BMI :- 20.74

PR- 95  
 SpO2 98+  
~~PR 88~~  
 RFPB. 350  
 NC 34  
 WC- 83  
 CH 88

**Rx**  
 Tab Montemans FX NS  
 Tab Mucinac 600 BD  
 0-0  
 Tab Nutripure B12 OD  
 Pow Aracal 60 SUN/TWU

RIA 1 month

Printed By : Ms. Anjali Prajapati  
 Created By : Ms. Anjali Prajapati

**Dr. Pallavi Mishra**  
 MBBS, MD (General Medicine)  
 MCI Reg. No. 52033



# PANACEA HOSPITAL

B 36/44 F.K KABIR NAGAR, DURGAKUND  
TOLLFREE NO-18001233070. Whatsapp No - 8795832852  
www.piire.org  
panaceaquery@gmail.com|panaceahospital@gmail.com



## OP Slip

Print Date : 15-Nov-2024 11:46AM



<b>UHID No</b> :- UD-24250004380	<b>OP No</b> :- OP-24250013055	<b>OP Date</b> :- 15 Nov 2024 11:46AM
<b>Patient Name</b> :- Mr - SHIV PRATAP SINGH	<b>Age/Sex</b> :- 28 Y/Male	<b>Mobile No</b> :- 9761884970
<b>Father</b> :-	<b>Department</b> :- OPHTHALMOLOGY	
<b>Pay Type</b> :- Cr	<b>Consultant</b> :- Dr SANTOSH VERMA (MBBS,MS)	
<b>Token No</b> :- NOR. - 5	<b>Paid</b> :- 0.00	
<b>Patient Type</b> :- Normal		
<b>Address</b> :- KORARI SARHAD PILAKHTARFATEH 2051147, Firozabad, Firozabad		

BP :- 117/75 **Rx**  
 height :- 177  
 Weight (kg) :- 65  
 BMI :- 20.74

PR - 95  
 SpO2 - 98  
 PEFr - 350  
 VC - 34  
 WC - 83  
 CH - 88

VA  $\left\{ \begin{array}{l} 6/6' \\ 6/6' \end{array} \right.$

Near  $\left\{ \begin{array}{l} N6 \\ N6 \end{array} \right.$

BE. Fundus. WNL

Locally BE.

I.L. Clear Eye - TAs.  
 000

Page 1 of 1

**Dr. SANTOSH VERMA**  
 MBBS, MS (Ophthalmologist)  
 MCI Reg. No. 09-34327

Printed By : Ms. Anjali Prajapati  
 Created By : Ms. Anjali Prajapati



# PANACEA HOSPITAL

B 36/44 F.K KABIR NAGAR, DURGAKUND  
TOLLFREE NO-18001233070. Whatsapp No - 8795832852  
www.piire.org  
panaceaquery@gmail.com|panaceahospitalit@gmail.com



## OP Slip

Print Date : 15-Nov-2024 11:45AM



<b>UHID No</b> :- UD-24250004380	<b>OP No</b> :- OP-24250013054	<b>OP Date</b> :- 15 Nov 2024 11:45AM
<b>Patient Name</b> :- Mr - SHIV PRATAP SINGH	<b>Age/Sex</b> :- 28 Y/Male	<b>Mobile No</b> :- 9761884970
<b>Father</b> :-	<b>Department</b> :- DERMATOLOGY	
<b>Pay Type</b> :- Cr	<b>Consultant</b> :- Dr DR ASHUTOSH MISHRA (MBBS,MD)	
<b>Token No</b> :- NOR. - 6	<b>Paid</b> :- 0.00	
<b>Patient Type</b> :- Normal		
<b>Address</b> :- KORARI SARHAD PILAKHTARFATEH 2051147,Firozabad,Firozabad		

BP :- 117/75 **Rx**  
 height :- 177  
 Weight (kg) :- 65  
 BMI :- 20.74

PR-95  
 SP02-98  
 NE-34  
 Oe-83  
 CH-88  
 PEFr-350

*As advised by doctor*

*R*  
*no. 17 humer skin.*  
 • Bilastin 20mg tabs *OD* x 20 days  
 • Neem soap  
 • Blood sugar w/c *x 17*



Printed By : Ms. Anjali Prajapati  
 Created By : Ms. Anjali Prajapati



# PANACEA HOSPITAL

B 36/44 F.K KABIR NAGAR, DURGAKUND  
TOLLFREE NO-18001233070. Whatsapp No - 8795832852  
www.piire.org  
panaceaquery@gmail.com|panceahospitalit@gmail.com



## OP Slip

Print Date : 15-Nov-2024 11:45AM



<b>UHID No</b> :- UD-24250004380	<b>OP No</b> :- OP-24250013053	<b>OP Date</b> :- 15 Nov 2024 11:45AM
<b>Patient Name</b> :- Mr - SHIV PRATAP SINGH	<b>Age/Sex</b> :- 28 Y/Male	<b>Mobile No</b> :- 9761884970
<b>Father</b> :-	<b>Department</b> :- DENTAL	
<b>Pay Type</b> :- Cr	<b>Consultant</b> :- Dr SHRUTI MISHRA (AA)	
<b>Token No</b> :- NOR. - 6	<b>Paid</b> :- 0.00	
<b>Patient Type</b> :- Normal		
<b>Address</b> :- KORARI SARHAD PILAKHTARFATEH 2051147,Firozabad,Firozabad		

BP :- 117/75  
 height :- 177  
 Weight (kg) :- 65  
 BMI :- 20.74

**Rx** c/c => patient came for routine dental check up.

PR - 95  
 SpO2 - 98  
 MC - 34  
 WC - 83  
 CH - 88  
 PEFIR - 350

O/E => stain/calculus => ++/++

P/p => chronic gen gingivitis

*Shruti*  
**Dr. SHRUTI MISHRA**  
 BDS, (DENTIST)  
 MCI Reg. No. (A-09784)

Printed By : Ms. Anjali Prajapati  
 Created By : Ms. Anjali Prajapati



# PANACEA HOSPITAL



*A shelter for many hearts A Home for many lives*  
 (An ISO 9001:2008 Certified Organisation)  
 Lab Attached with CMC Under EQAS Scheme

Dept. of Radiodiagnosis - 32 Slice CT Scan, 3D/4D USG, 2D ECHO, Colour Doppler, Intervention Procedures, Digital X-Ray

NAME: SHIV PRATAP SINGH

AGE/SEX: 28YRS/MALE

REF. DR. DR. ASHUTOSH MISHRA (MD)

DATE: 15/11/2024

### Echo - Cardiography

MITRAL VALVE Doppler	AML - normal morphology MV Flow - E - 0.5 A-0.4 E/A=1.26	PML - normal morphology MVA - 3.0 cm <sup>2</sup> Mitral Regurgitation - No
TRICUSPID VALVE Doppler	Normal TV Flow -No	Tricuspid Regurgitation - No
PULMONARY VALVE Doppler	Normal PV Flow -No	Pulmonary Regurgitation - No
AORTIC VALVE Doppler	Trileaflet-No AV Flow - no	Aortic Regurgitation - No
MEASUREMENT	Aorta - 24.0 (20-38) mm IVS ed -8.0 (6-12) mm LVID ed -33.1 (35-55) mm LVPW ed - 12.0 (6-12) mm OA - 7 (> 5) mm	LA -29.7 (24-32) mm IVS es -10.9 (6-12) mm LVID es -20.6 (24-40) mm LVPW es - 15.4 (6-12) mm EPSS - 4 (< 9) mm

**CONCLUSION** All cardiac chamber dimensions are WNL  
 No valvular abnormalities  
 Good LV systolic function present Modified Simpson's method (4C, 2C) (LVEF-69%)  
 No diastolic dysfunction present (E/A = 1.26)  
 No pericardial effusion  
 No RWMA  
 Intact IAS / IV  
 No PAH  
 No intra cardiac mass /thrombus /vegetation

**IMPRESSION** Normal Echocardiogram

  
 Nidhi Mishra  
 Physician Assistant  
 (PIIRE)

  
 Dr. Pallavi Mishra  
 M.D., M.D. (MD) (General Medicine)  
 Echocardiography Specialist, MIAE  
 MBBS, MD (General Medicine)  
 Women Cardiologist  
 Diabetocardiologist  
 MCI Reg. No. 52033

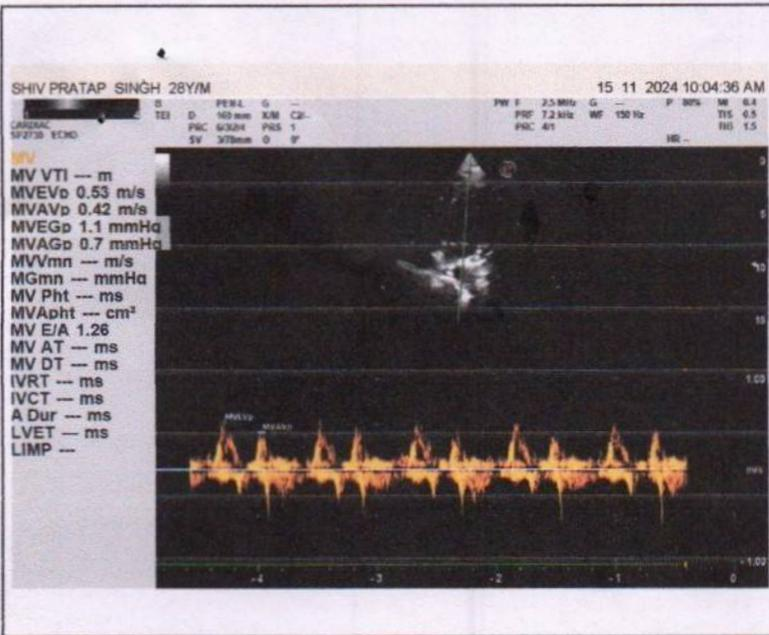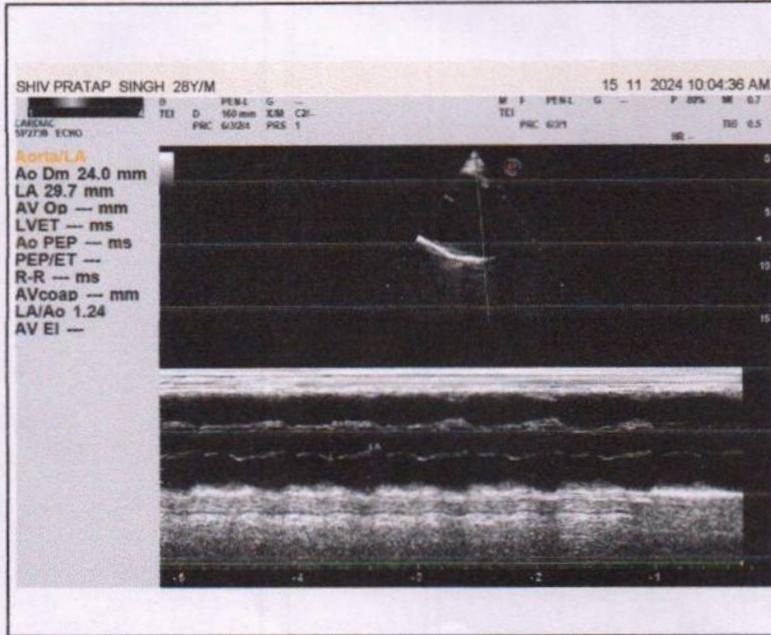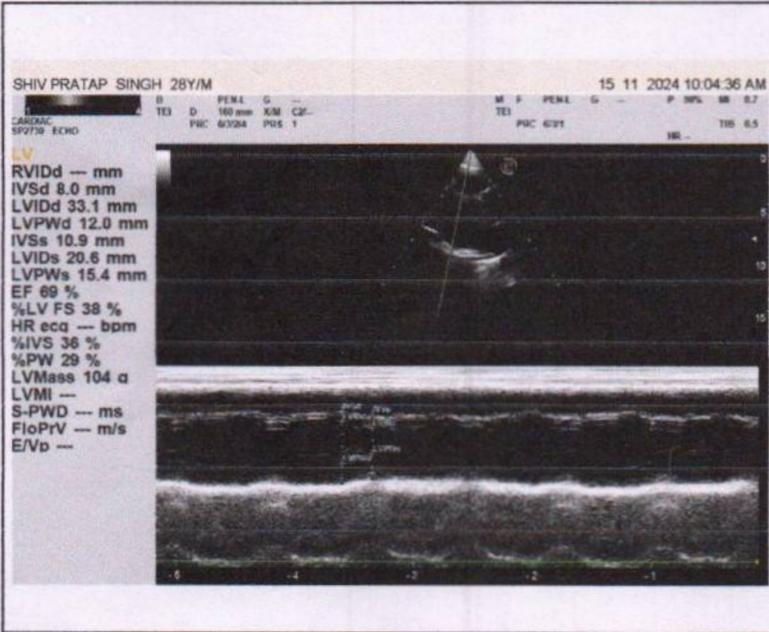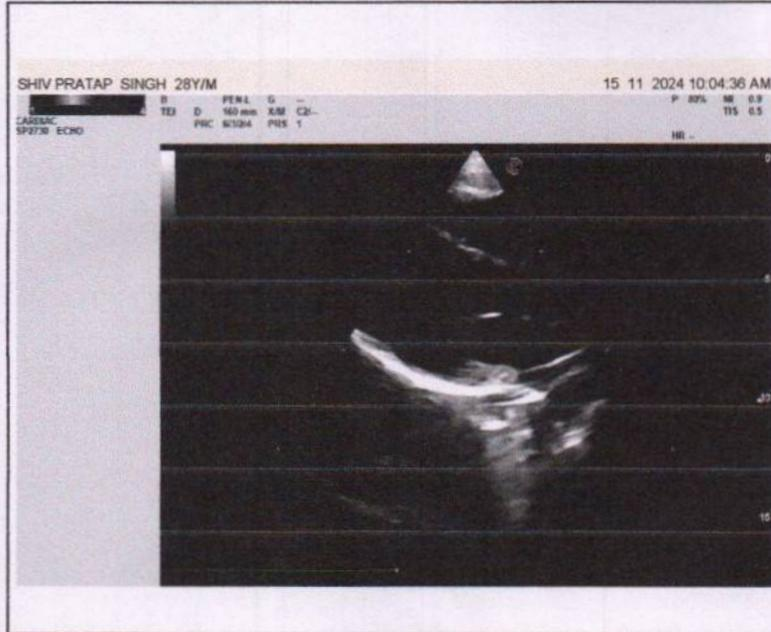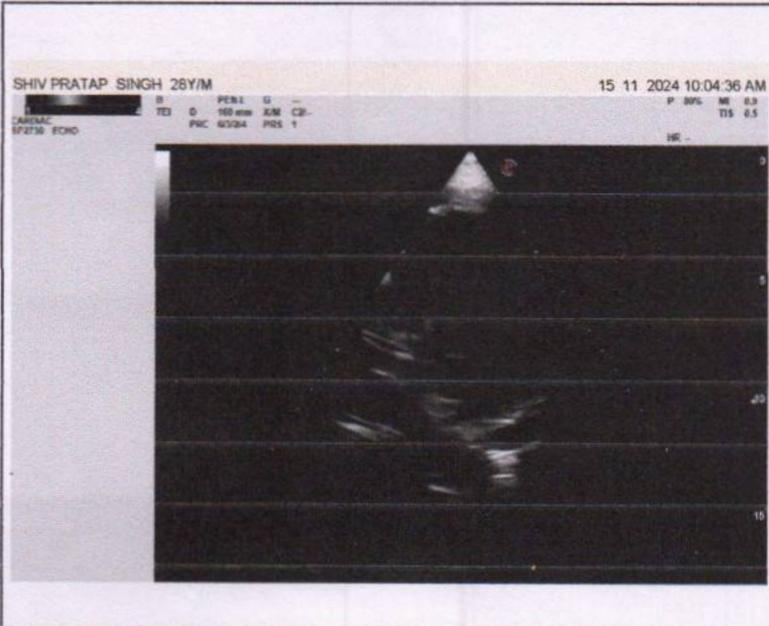



Call Now - 1800-123-3070

# PANACEA HOSPITAL



*A shelter for many hearts A Home for many lives*  
(An ISO 9001:2008 Certified Organisation)  
Lab Attached with CMC Under EQAS Scheme

Dept. of Radiodiagnosis - 32 Slice CT Scan, 3D/4D USG, 2D ECHO, Colour Doppler, Intervention Procedures, Digital X-Ray

PATIENT NAME	SHIV PRATAP SINGH	AGE/SEX	28YRS/M
REF. BY DR.	DR. ASHUTSOH MISHRA	DATE	15/11/2024

## X-RAY CHEST (AP VIEW)

- Lung fields show hazy opacities in both parahilar, basal zone with mild prominent brochopulmonary markings.
- Rest of the bilateral lung fields appear normal.
- Trachea and mediastinum appear normal in position.
- Both hila appear normal in size and are symmetrical.
- Transverse cardiac diameter is within normal limits.
- Both CP angles appear clear. Normal position and contour diaphragms noted.
- Bony rib cage and soft tissue shadows appear normal.

*Thanks for reference.*

*Radiologist*  
**Dr. Rahul Kumar Tiwari**  
MBBS, MD (Radio Diagnosis)  
MCI Reg. No. 57557

Disclaimer: This report is not valid for Madicolegal or Judicial Purpose. Radiological diagnosis is solely interpretation of images produced by tissue & may not be always conclusive.

Address : B36/44 B4 Kabir Nagar (Near Sanjay Shiksha Niketan), Durgakund, Varanasi

Mobile : 9554572190 / 9453837595 / Recpn, 9389994334

Email : dramishra@gmail.com, drpallaviojha@gmail.com, Website : www.piire.org

Name: SHIV PRATAP SINGH  
Age: 28Y  
Sex: M

R  
PA

L

THORAX  
15-11-2024  
101127

R

L

20 cm

PANACEA HOSPITAL, KABIR NAGAR, DURGAKUND, VARANASI

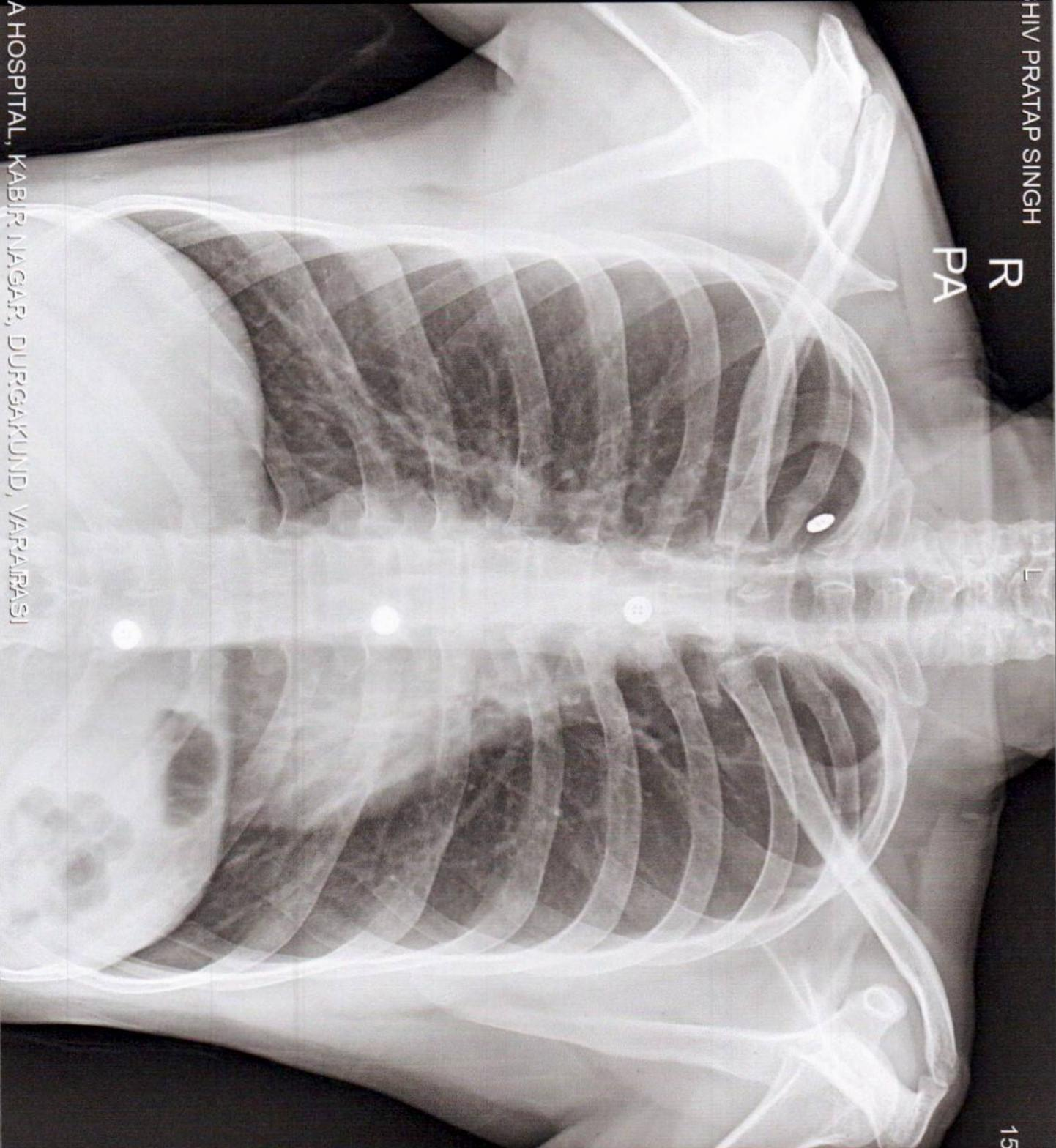



Call Now - 1800-123-3070

# PANACEA HOSPITAL



*A shelter for many hearts A Home for many lives*  
(An ISO 9001:2008 Certified Organisation)  
Lab Attached with CMC Under EQAS Scheme

Dept. of Radiodiagnosis - 32 Slice CT Scan, 3D/4D USG, 2D ECHO, Colour Doppler, Intervention Procedures, Digital X-Ray

**NAME: SHIV PRATAP SINGH**  
**REF.DR.ASHUTOSH MISHRA(MD)**

**AGE/SEX: 28 YRS/MALE**  
**DATE: 15/11/2024**

## ULTRASOUND WHOLE ABDOMEN REPORT

**Liver:** Normal in size(127mm), shape, & echogenicity. Intra & extra hepatic biliary radicals & vascular structures are normal. Margins are smooth and regular.

**Gall bladder:** Normally distended with echo free lumen.

**Portal vein:** Normal in course and caliber.

**CBD diameter:** Visualized part normal in course & caliber.

**Pancreas:** Normal in size, shape & echogenicity. Margins are smooth & regular. No diffuse/ focal lesion seen. Pancreatic duct not visualized.

**Spleen:** Normal in size, shape & echogenicity. Margins are smooth & regular. No diffuse / focal lesion seen.

**Kidney:** Both normal in size, shape echogenicity & position. Cortical-medullary differentiation is maintained. Pelvicalyceal system normal. No evidence of any calculus/mass lesion seen. No hydronephrosis/ hydroureter seen. No suprarenal mass lesion.

**Urinary bladder:** Normally distended with normal wall thickness. No echogenic foci lumen or diverticula seen. Both VUJ appears normal. No evidence of calculus / mass lesion seen.

**Prostate:** Normal in size(31X39X29mmVol19.6ml), shape & echogenicity.

**Others:** No free fluid in peritoneal cavity.  
No free fluid in bilateral pleural cavity.  
No evidence of significantly enlarged retroperitoneal/ mesenteric lymph nodes noted.

**IMPRESSION: -** **NO OBVIOUS SONOLOGICAL ABNORMALITY SEEN.**

Please correlate clinically and further investigations.

Sonologist

**Dr. Rahul Kumar Tiwari**  
MBBS, MD (Radio Diagnosis)  
MCI Reg. No. 57557

Note: (1) This report is not valid for medico-legal purposes.  
(2) In case of any discrepancy due typing error, please get it Rectified immediately.

Disclaimer: This report is not valid for Madicolegal or Judicial Purpose. Radiological diagnosis is solely interpretation of images produced by tissue & may not be always conclusive.

Address : B36/44 B4 Kabir Nagar (Near Sanjay Shiksha Niketan), Durgakund, Varanasi  
Mobile : 9554572190 / 9453837595 / Recpn, 9389994334  
Email : dramishra@gmail.com, drpallaviojha@gmail.com, Website : www.piire.org

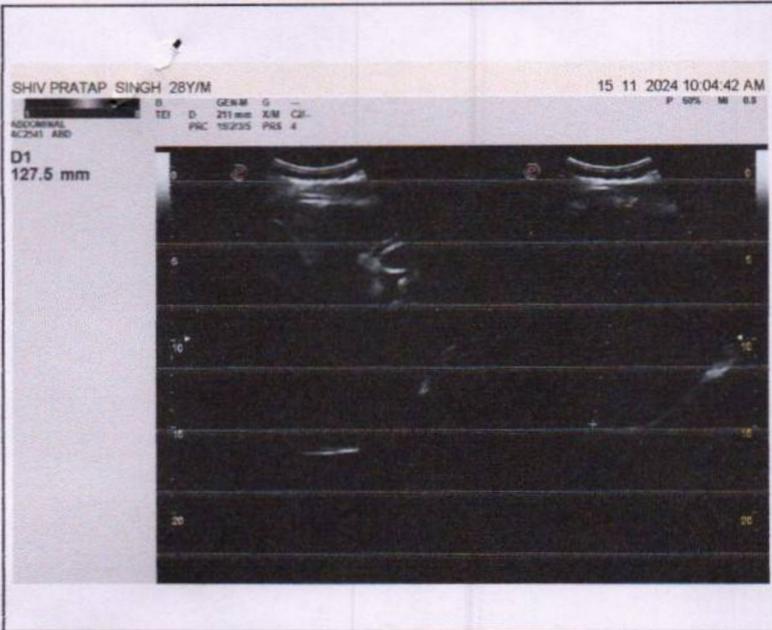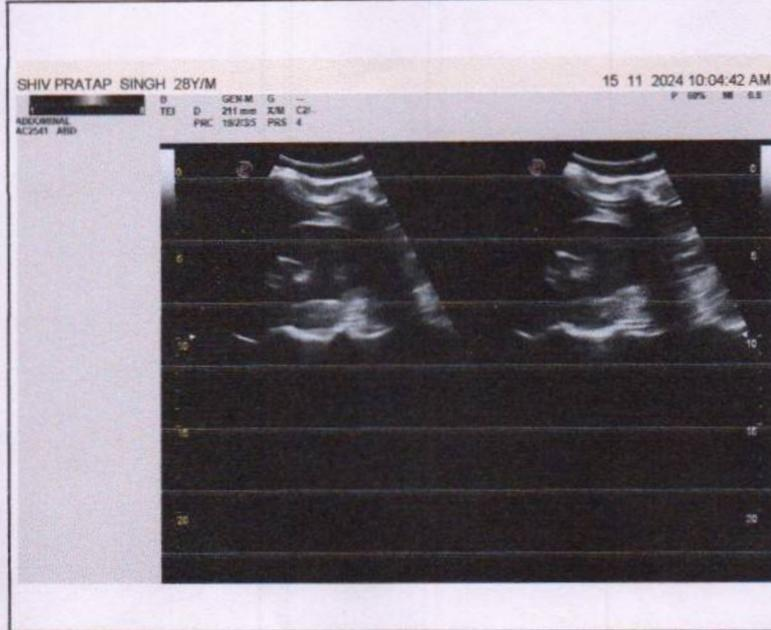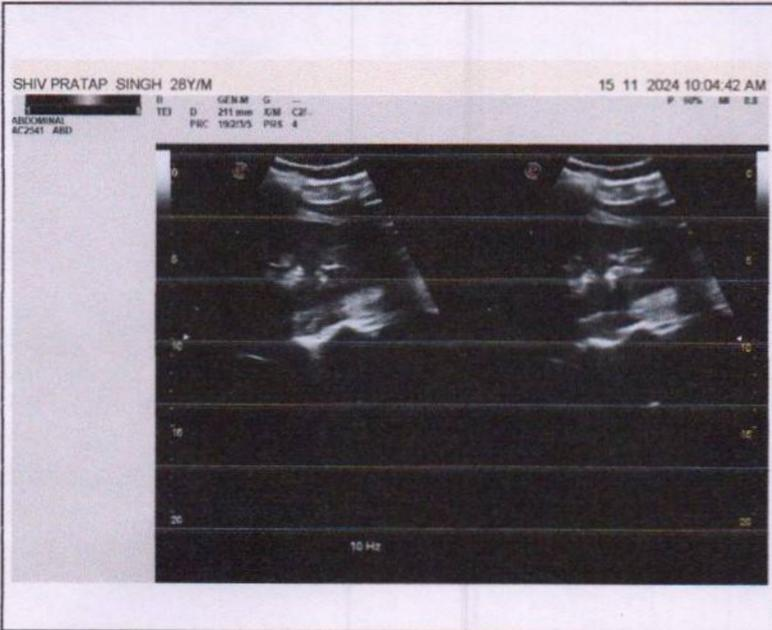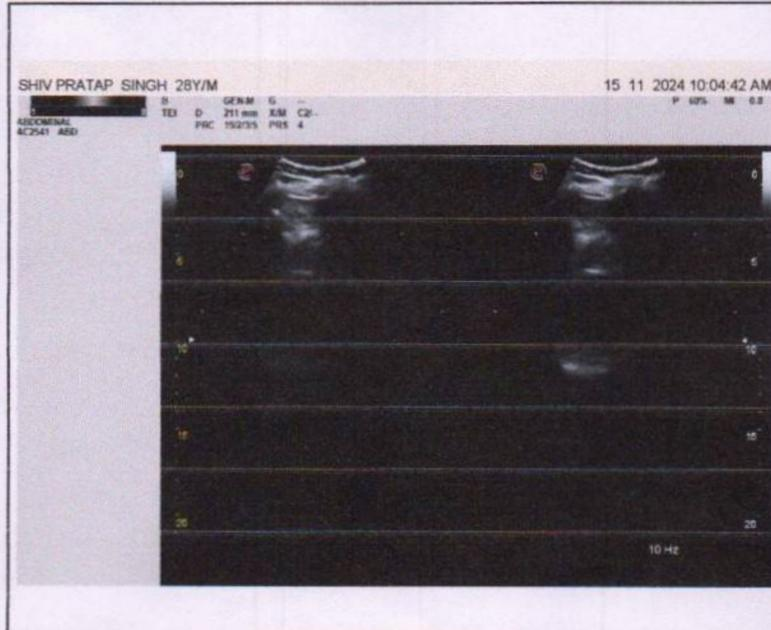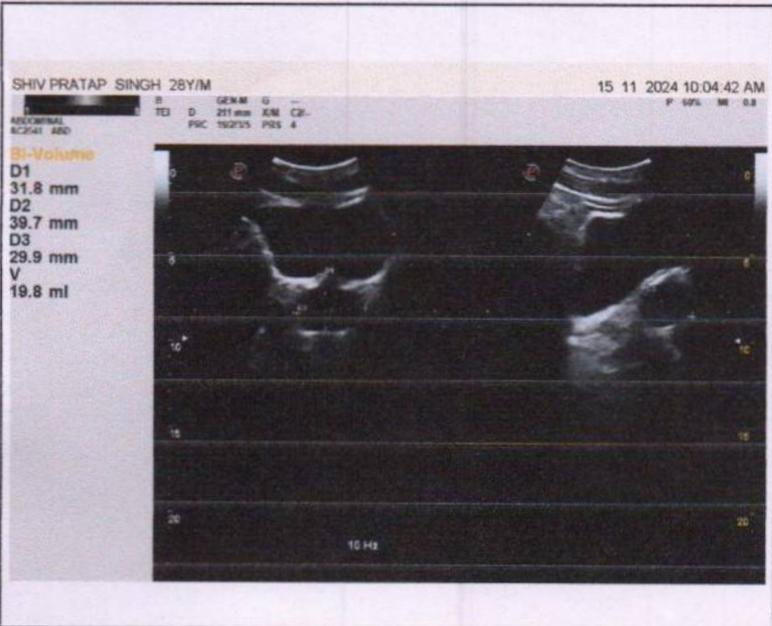

**Facilities:**

All clinical Biomedical & Hematology Investigations including Bone Marrow Examination  
 VPT, Podiascan & Complete Foot Care (First Time in Purvanchal)  
 All Hormonal Investigation by Chemiluminescent Method  
 Visceral Fat by (AB-140) Ambulatory BP Monitoring  
 CGMS & Insulin Pump Available  
 PFT, 2D-ECHO (Color Doppler), Holter, TMT, Cardiac-3 available  
 VIA, VILI, Colposcopy available  
 Special Endocrinological Investigation Protocols.

ISO 9001:2008 Certified  
 Mobile: 9389994334, 9554572190, 9453837595



# Panacea Pathology

## Clinical Reference Lab

Persistence, Preparedness and Precision  
 EQAS (CMC Vellore Attached) & IQAS System  
 पूर्वांचल की सर्वोत्तम गुणवत्ता वाली पैथोलॉजी

**UHID No** :- UD-24250004380 **Booking No/Date** :- 23 / 15-Nov-2024 12:13 PM  
**Patient Name** :- Mr - SHIV PRATAP SINGH **Age/Sex** :- 28 Y/M  
**Father** :- **Reg No** :- 24250004380  
**Address** :- KORARI SARHAD PILAKHTARFATEH **Mobile No** :- 9761884970  
 2051147, Firozabad, Firozabad  
**Consultant** :- Dr ASHUTOSH MISHRA (MD(MEDICINE), IMS, BHU)

**Investigations** **Observations** **Biological Ref. Interval** **Unit**

### HAEMATOLOGY

#### CBC

HAEMOGLOBIN <small>DefaultMethod / test Machine</small>	15.4	13.00 - 16.00	gm/dl
TLC <small>Methology / Carm</small>	6600	4000.00 - 11000.00	Cells/cumm.
DLC DIFFERENTIAL LEUCOCYTE COUNT			
NEUTROPHILS	55	40.00 - 75.00	%
LYMPHOCYTES	36	20.00 - 45.00	%
EOSINOPHILS	04	1.00 - 6.00	%
MONOCYTES	05	2.00 - 10.00	%
BASOPHILS	00	&lt;1-2	%
PLATELET COUNT	1.63	1.50 - 4.10	lacs /cumm
PCV	48.9	33.00 - 42.00	%
RBC <small>Methology / Carm</small>	5.78	4.50 - 5.50	million/cumm
MCV(MEAN CELL VOLUME)	84.5	83.00 - 101.00	fl
MCH(MEAN CELL HAEMOGLOBIN)	26.6	27.00 - 32.00	pg
MCHC	31.5	31.50 - 35.00	gm%
RDW-CV	13.6	11.00 - 16.00	%
RDW-SD	46.3	37.00 - 57.00	fl

Lab Technician

Consulting Pathologist

Dr. UMESH KUMAR  
 M.D. Pathology  
 MCI Reg. No. 41413

Timing : 24/7 hrs

This Report is not valid for medico legal purpose

Note: These tests have technical limitations. Clinico-pathological interpretation is necessary. In case of any disparity test may be repeated immediately.

Address : 36/44 FK Kabir Nagar, Durgakund, Varanasi – 221005

Email: [dramishra@gmail.com](mailto:dramishra@gmail.com), [drpallaviojha@gmail.com](mailto:drpallaviojha@gmail.com) Website: [panaceahospital.org](http://panaceahospital.org)

**Facilities:**

All clinical Biomedical & Hematology Investigations including Bone Marrow Examination  
 VPT, Podiascan & Complete Foot Care (First Time in Purvanchal)  
 All Hormonal Investigation by Chemiluminescent Method  
 Visceral Fat by (AB-140) Ambulatory BP Monitoring  
 CGMS & Insulin Pump Available  
 PFT, 2D-ECHO (Color Doppler), Holter, TMT, Cardiac-3 available  
 VIA, VILI, Colposcopy available  
 Special Endocrinological Investigation Protocols.

ISO 9001:2008 Certified  
 Mobile: 9389994334, 9554572190, 9453837595



# Panacea Pathology

## Clinical Reference Lab

Persistence, Preparedness and Precision  
 EQAS (CMC Vellore Attached) & IQAS System  
 पूर्वांचल की सर्वोत्तम गुणवत्ता वाली पैथोलॉजी

**UHID No** :- UD-24250004380 **Booking No/Date** :- 23 / 15-Nov-2024 12:13 PM  
**Patient Name** :- Mr - SHIV PRATAP SINGH **Age/Sex** :- 28 Y/M  
**Father** :- **Reg No** :- 24250004380  
**Address** :- KORARI SARHAD PILAKHTARFATEH **Mobile No** :- 9761884970  
 2051147, Firozabad, Firozabad  
**Consultant** :- Dr ASHUTOSH MISHRA (MD(MEDICINE), IMS, BHU)

Investigations	Observations	Biological Ref. Interval	Unit
<b>HAEMATOLOGY</b>			
ESR	12.0	0.00 - 15.00	mm at 1 hr
<b>BLOOD GROUP ABO &amp; RH FACTOR</b>			
BLOOD GROUP	"B"		
RH FACTOR	POSITIVE		
<b>BIOCHEMISTRY</b>			
<b>LIPID PROFILE</b>			
TOTAL CHOLESTROL	156.0	Desirable : - &lt; 200 mg/dL Borderline: - 200 - 239 mg/dL High : - &gt; 240mg/dL	mg/dl
TRIGLYCERIDES	146.0	35.00 - 160.00	mg/dl
HDL CHOLESTROL	40.0	35.30 - 79.50	mg/dl
LDL CHOLESTROL	86.8	&lt;130	mg/dl
VLDL	29.20	&lt;40	mg/dl
CHOLESTROL/ HDL RATIO	3.90	&lt;3.0 LOW RISK, 3.0-5.0 AVG RISK, &gt;5.0 HIGH RISK	ratio
LDL/HDL RATIO	2.17	&lt;3	ratio
<b>LFT (LIVER FUNCTION TESTS)</b>			
TOTAL BILIRUBIN	0.58	0.00 - 1.20	mg/dl
DIRECT BILIRUBIN	0.18	0.00 - 0.30	mg/dl

Consulting Pathologist  
**Dr. UMESH KUMAR**  
 MBBS, MD (Pathologist)  
 M.D. Pathology

Lab Technician

Timing : 24/7 hrs

This Report is not valid for medico legal purpose

Note: These tests have technical limitations. Clinico-pathological interpretation is necessary. In case of any disparity test may be repeated immediately.

Address : 36/44 FK Kabir Nagar, Durgakund, Varanasi - 221005

Email: [dramishra@gmail.com](mailto:dramishra@gmail.com), [drpallaviojha@gmail.com](mailto:drpallaviojha@gmail.com) Website: [panaceahospital.org](http://panaceahospital.org)

**Facilities:**  
 All clinical Biomedical & Hematology Investigations  
 including Bone Marrow Examination  
 VPT, Podiascan & Complete Foot Care (First Time in Purvanchal)  
 All Hormonal Investigation by Chemiluminescent Method  
 Visceral Fat by (AB-140) Ambulatory BP Monitoring  
 CGMS & Insulin Pump Available  
 PFT, 2D-ECHO (Color Doppler), Holter, TMT, Cardiac-3 available  
 VIA, VILI, Colposcopy available  
 Special Endocrinological Investigation Protocols.

ISO 9001:2008 Certified  
 Mobile: 9389994334, 9554572190, 9453837595



# Panacea Pathology

## Clinical Reference Lab

Persistence, Preparedness and Precision  
 EQAS (CMC Vellore Attached) & IQAS System  
 पूर्वांचल की सर्वोत्तम गुणवत्ता वाली पैथोलॉजी

**UHID No** :- UD-24250004380 **Booking No/Date** :- 23 / 15-Nov-2024 12:13 PM  
**Patient Name** :- Mr - SHIV PRATAP SINGH **Age/Sex** :- 28 Y/M  
**Father** :- **Reg No** :- 24250004380  
**Address** :- KORARI SARHAD PILAKHTARFATEH **Mobile No** :- 9761884970  
 2051147, Firozabad, Firozabad  
**Consultant** :- Dr ASHUTOSH MISHRA (MD(MEDICINE), IMS, BHU)

Investigations	Observations	Biological Ref. Interval	Unit
INDIRECT BILIRUBIN	0.40	0.20 - 0.70	mg/dl
SGOT	31.0	2.00 - 31.00	U/L
SGPT	33.0	10.00 - 45.00	U/L
ALKALINE PHOSPHATASE	89.0	25.00 - 140.00	U/L
TOTAL PROTIENS	7.22	6.60 - 8.70	g/dl
ALBUMIN	4.12	3.50 - 5.20	gm%
GLOBULIN	3.10	1.50 - 3.60	gms/dl
A/G RATIO	1.32	2:1	RATIO
<b>RFT (RENAL FUNCTION TESTS)</b>			
SERUM CREATININE	0.69	0.60 - 1.60	mg/dl
URIC ACID	3.76	3.60 - 7.70	mg/dl
<b><u>IMMUNOLOGY</u></b>			
<b>THYROID PROFILE (T3,T4,TSH)</b>			
T3	0.91	0.60 - 1.81	ng/ml
T4	8.8	4.50 - 10.90	ug/dl
TSH	2.15	0.39 - 6.10	uIU/mL

\* END OF REPORT \*

Lab Technician

Timing : 24/7 hrs

This Report is not valid for medico legal purpose

Consulting Pathologist  
 Dr. UMESH KUMAR  
 MBBS, MD (Pathologist)  
 MCI Reg. No. 41423

Note: These tests have technical limitations. Clinico-pathological interpretation is necessary. In case of any disparity test may be repeated immediately.

Address : 36/44 FK Kabir Nagar, Durgakund, Varanasi – 221005

Email: [dramishra@gmail.com](mailto:dramishra@gmail.com), [drpallaviojha@gmail.com](mailto:drpallaviojha@gmail.com) Website: [panaceahospital.org](http://panaceahospital.org)

**Facilities:**

All clinical Biomedical & Hematology Investigations including Bone Marrow Examination VPT, Podiascan & Complete Foot Care (First Time in Purvanchal) All Hormonal Investigation by Chemiluminescent Method Visceral Fat by (AB-140) Ambulatory BP Monitoring CGMS & Insulin Pump Available PFT, 2D-ECHO (Color Doppler), Holter, TMT, Cardiac-3 available VIA, VILI, Colposcopy available Special Endocrinological Investigation Protocols.

ISO 9001:2008 Certified  
Mobile: 9389994334, 9554572190, 9453837595



# Panacea Pathology

## Clinical Reference Lab

Persistence, Preparedness and Precision  
EQAS (CMC Vellore Attached) & IQAS System  
पूर्वाचल की सर्वोत्तम गुणवत्ता वाली पैथोलॉजी

**UHID No** :- UD-24250004380 **Booking No/Date** :- 104 / 15-Nov-2024 02:59 PM  
**Patient Name** :- Mr - SHIV PRATAP SINGH **Age/Sex** :- 28 Y/M  
**Father** :- **Reg No** :- 24250004380  
**Address** :- KORARI SARHAD PILAKHTARFATEH **Mobile No** :- 9761884970  
2051147, Firozabad, Firozabad  
**Consultant** :- Dr PALLAVI MISHRA (MBBS)

Investigations	Observations	Biological Ref. Interval	Unit
<b>BIOCHEMISTRY</b>			
<b>CALCIUM</b>	9.41	8.60 - 10.40	mg/dl

\* END OF REPORT \*

Consulting Pathologist

Dr. Umesh Kumar  
M.D. Pathology  
MBBS, MD (Pathologist)  
MCI Reg. No. 41413

Lab Technician

Timing : 24/7 hrs

This Report is not valid for medico legal purpose

Note: These tests have technical limitations. Clinico-pathological interpretation is necessary. In case of any disparity test may be repeated immediately.

Address : 36/44 FK Kabir Nagar, Durgakund, Varanasi – 221005

Email: [dramishra@gmail.com](mailto:dramishra@gmail.com), [drpallaviojha@gmail.com](mailto:drpallaviojha@gmail.com) Website: [panaceahospital.org](http://panaceahospital.org)

AUTO 10mm/mV

10mm/mV

5mm/mV

5mm/mV

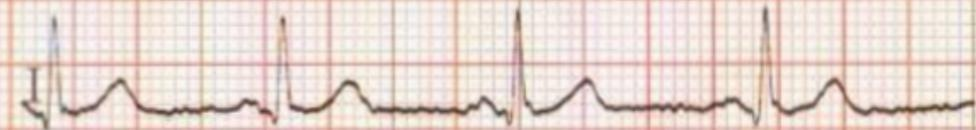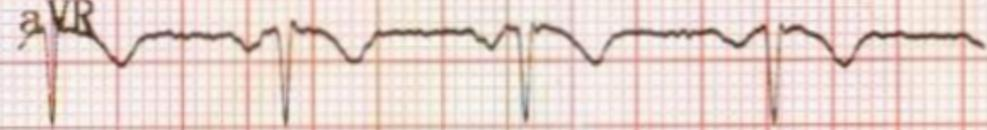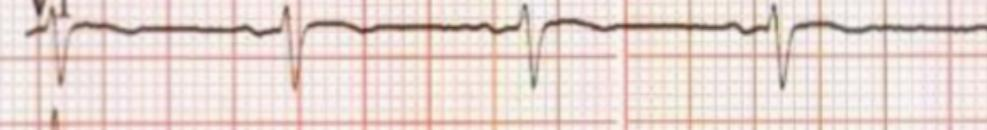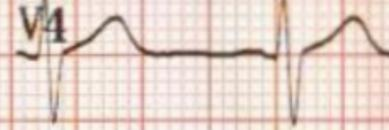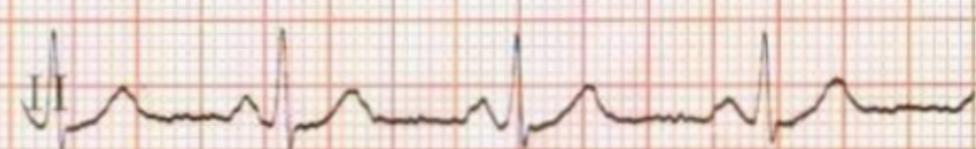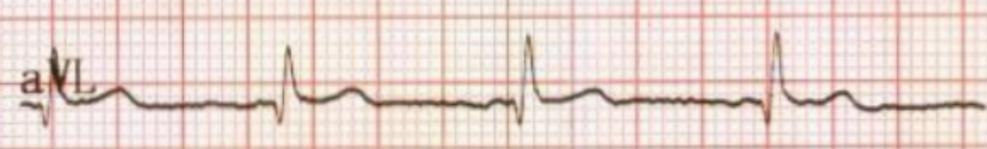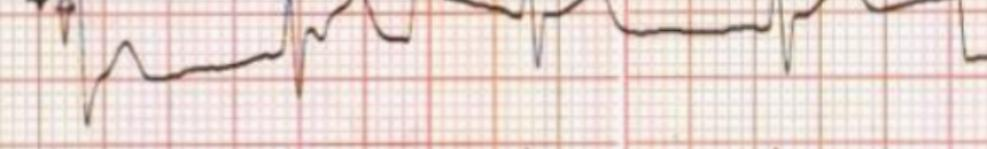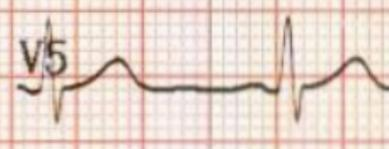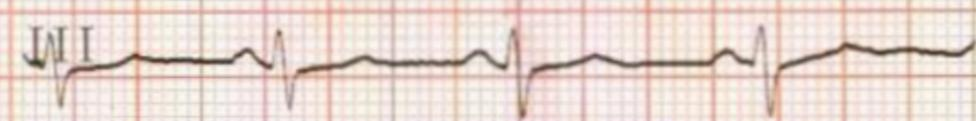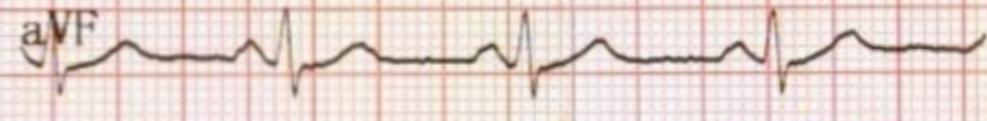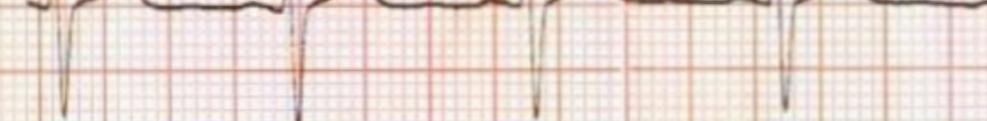

V5 10mm/mV

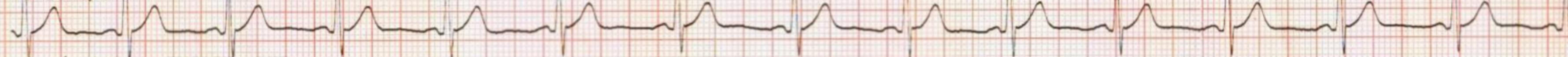

25mm/s AC50Hz+EMG35Hz+DFT

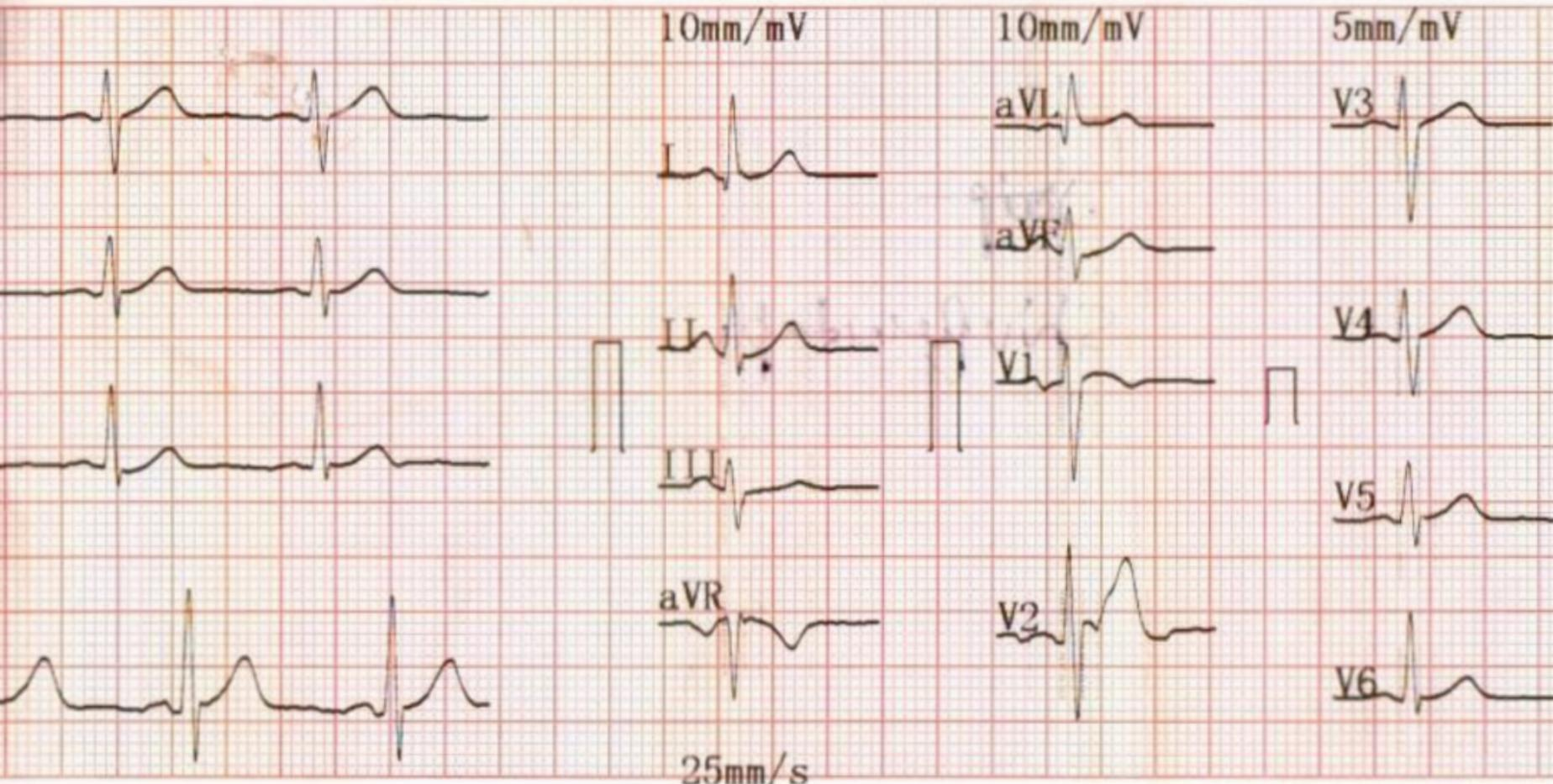

2024-11-15 10:44

<< Conclusions >>

ID :  
 Name : **Shiv Pratap Singh**  
 Sex : **M** Age : **28**  
 Height : **177** Weight : **65** kg  
 SYS :  
 DIA :

Normal Sinus Rhythm;  
 Longitudinal Left axis deviation;  
 \*\*Report need physician confirm\*\*

HR [bpm] : 77  
 PR Interval [ms] : 133  
 P Duration [ms] : 120  
 QRS Duration [ms] : 73  
 T Duration [ms] : 193  
 QT/QTc [ms] : 325/368  
 P/QRS/T Axis [deg] : 64.5/21.2/39.0  
 R(V5)/S(V1) [mV] : 1.09/0.90  
 R(V5)+S(V1) [mV] : 1.99

*Pallavi*

**Dr. Pallavi Misra**  
 MBBS, MD (General Medicine)  
 MCI Reg. No. 52033

Physician \_\_\_\_\_