



भारत सरकार
Government of India



Issue Date, 29-12-2016



दीपक कुमार
Deepak Kumar
जन्म तिथि/DOB: 15/05/1995
पुरुष/ MALE

9323 795 873

VID : 9167 8012 1087

मेरा आरोग्य पहचान





General Physical Examination

Date of Examination: 16/11/2024

Name: Deepak Kumar Age/Sex: 29/M DOB: 15/05/1995

Photo Id: Jadhar

Height (in cm): 154

Weight (in kg): 61

Chest (Inspiration): 82 (cm)

Chest (Expiration): 80 (cm)

Abdomen circumference: 72 (cm)

Blood Pressure: 110/70 (mm/hg) -

Pulse Rate: 76 /min

Respiratory Rate: 18 /min

Temperature: Afebrile

BMI: 25.7

Audiometry: Normal

DENTAL EXAMINATION:- Normal

Eye Examination: LE - CLC, RE CLC

Colour vision

Others: Normal

Dr. Deepak Agrawal
 MBBS, DNB (Ophthalmology)
 Reg No - 31654

On Examination he/she appears physically and mentally fit: Yes / No

Signature Of Examinee: [Signature]

Medical Examiner Signature: DR. RAMAN
 MBBS, MD
 Regd. No. 33940

Medical Examiner Name: DR. Raman



ID: 159
DEEPAK KUMAR
Male 29Years

16-11-2024 09:50:52 AM
HR : 93 bpm
P : 78 ms
PR : 119 ms
QRS : 79 ms
QT/QTc : 332/414 ms
PQRST : 53/41/11 °
RV5/SV1 : 1.648/1.123 mV

Diagnosis Information:
Sinus Rhythm
Short PR Interval
Low T Wave(V4, V5, V6)

DR. RAVANAN
MBBS, MD
Reg. No. - 33940
Ref-Phys. Report
Report Confirmed by:

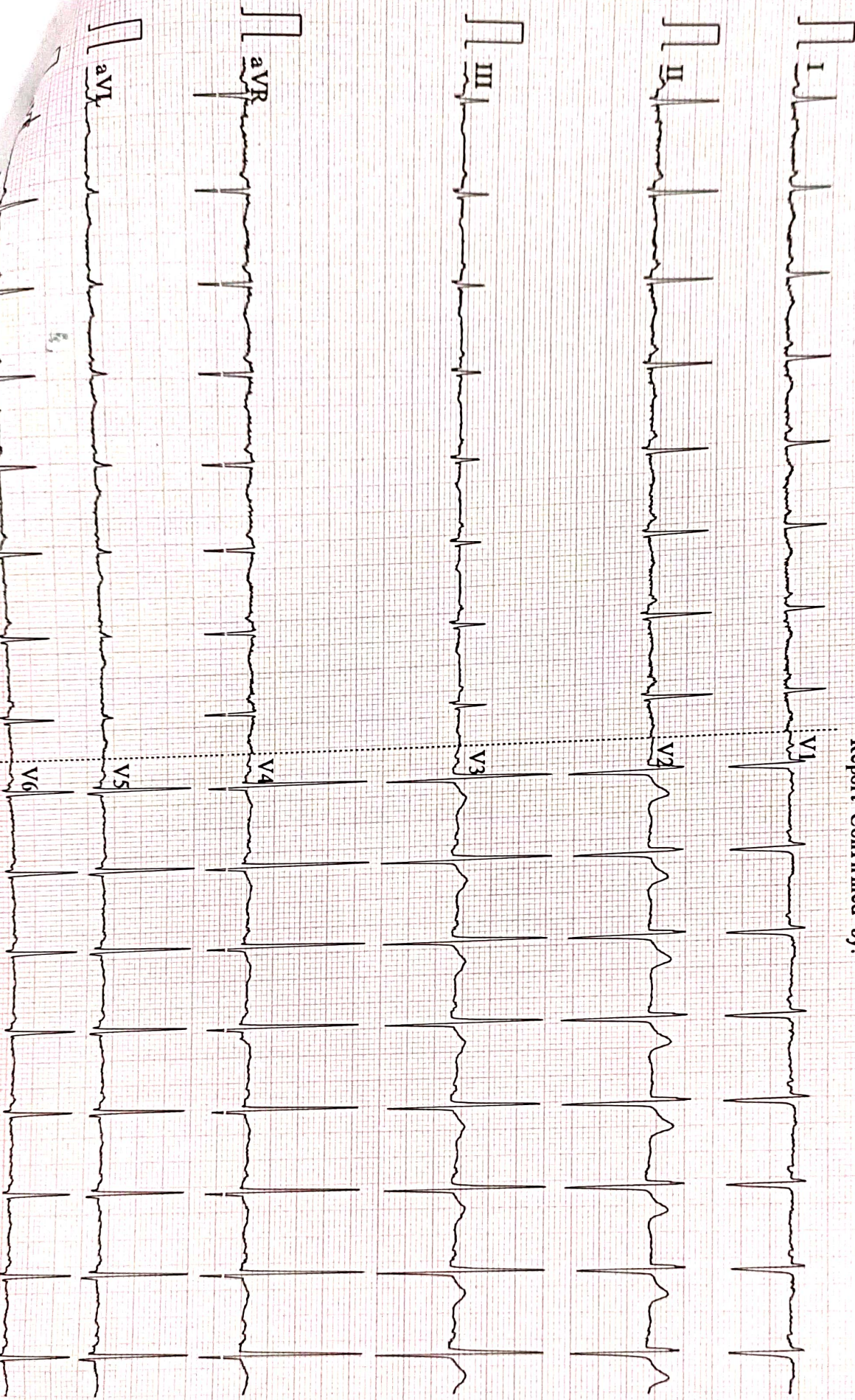

4550 25mm/s 10mm/mV 2=5.0s V93 V2.2 SEMIP V1.81 DAIGNOSTIC

Patient Name	DEEPAK KUMAR	Date	16-11-2024
Age/Sex	29/M	Ref. Dr.	CORPORATE

CHEST X-ray(PA)

FINDINGS:

Normal bronchovascular markings in bilateral lung fields

Bilateral hila are normal.

Trachea appears normal.

Visualized bones are grossly normal.

Cardiac shadow is within normal limits

Bilateral costophrenic angles are clear.

Impression :

- *No significant abnormality detected.*



Dr. Sandip Maheshwari

MD Radio diagnosis





ISO 9001 : 2015

AAROGYAM DIAGNOSTICS

(A UNIT OF CULPAM HEALTH CARE PVT. LTD.)

F- 41, P.C. Colony, Opp. Madhuban Complex,
Near Malahi Pakari Chowk, Kankarbagh, Patna – 20

9264278360, 9065875700, 8789391403

info@aarogyamdiagnostics.com

www.aarogyamdiagnostics.com

Date	16/11/2024	Srl No. 3	Patient Id 2411160003
Name	Mr. DEEPAK KUMAR	Age 29 Yrs.	Sex M
Ref. By	Dr.MEDIWHEEL		

Test Name	Value	Unit	Normal Value
COMPLETE BLOOD COUNT (CBC)			
HAEMOGLOBIN (Hb)	14.0	gm/dl	13.5 - 18.0
TOTAL LEUCOCYTE COUNT (TLC)	6,800	/cumm	4000 - 11000
DIFFERENTIAL LEUCOCYTE COUNT (DLC)			
NEUTROPHIL	65	%	40 - 75
LYMPHOCYTE	30	%	20 - 45
EOSINOPHIL	02	%	01 - 06
MONOCYTE	03	%	02 - 10
BASOPHIL	00	%	0 - 0
ESR (WESTEGREN's METHOD)	14	mm/1st hr.	0 - 15
R B C COUNT	4.74	Millions/cmm	4.5 - 5.5
P.C.V / HAEMATOCRIT	42	%	40 - 54
M C V	88.61	fl.	80 - 100
M C H	29.54	Picogram	27.0 - 31.0
M C H C	33.3	gm/dl	33 - 37
PLATELET COUNT	2.26	Lakh/cmm	1.50 - 4.00

**** End Of Report ****

Dr.R.B.RAMAN
MBBS, MD
CONSULTANT PATHOLOGIST



Date	16/11/2024	Srl No.	3	Patient Id	2411160003
Name	Mr. DEEPAK KUMAR	Age	29 Yrs.	Sex	M
Ref. By	Dr.MEDIWHEEL				

Test Name	Value	Unit	Normal Value
-----------	-------	------	--------------

HAEMATOLOGY

BLOOD GROUP ABO	"B"
RH TYPING	POSITIVE

**** End Of Report ****

Dr.R.B.RAMAN
MBBS, MD
CONSULTANT PATHOLOGIST



ISO 9001 : 2015

AAROGYAM DIAGNOSTICS

(A UNIT OF CULPAM HEALTH CARE PVT. LTD.)

F- 41, P.C. Colony, Opp. Madhuban Complex,
Near Malahi Pakari Chowk, Kankarbagh, Patna – 20

9264278360, 9065875700, 8789391403

info@aarogyamdiagnostics.com

www.aarogyamdiagnostics.com

Date	16/11/2024	Srl No. 3	Patient Id 2411160003
Name	Mr. DEEPAK KUMAR	Age 29 Yrs.	Sex M
Ref. By	Dr.MEDIWHEEL		

Test Name	Value	Unit	Normal Value
-----------	-------	------	--------------

BIOCHEMISTRY

BLOOD SUGAR FASTING	96.0	mg/dl	70 - 110
SERUM CREATININE	0.78	mg%	0.7 - 1.4
BLOOD UREA	22.6	mg /dl	15.0 - 45.0
SGPT	44.4	IU/L	5.0 - 55.0
TOTAL CHOLESTEROL	131.1	mg/dL	29.0 - 199.0
URINE ROUTINE			
QUANTITY	20	ml.	
COLOUR	PALE YELLOW		
TRANSPARENCY	CLEAR		
SPECIFIC GRAVITY	1.015		
PH	6.0		
ALBUMIN	NIL		
SUGAR	NIL		

MICROSCOPIC EXAMINATION

PUS CELLS	0-1	/HPF
RBC'S	NIL	/HPF
CASTS	NIL	
CRYSTALS	NIL	
EPITHELIAL CELLS	1-2	/HPF
BACTERIA	NIL	
OTHERS	NIL	

Dr.R.B.RAMAN
MBBS, MD
CONSULTANT PATHOLOGIST