

Patient Name	: Mrs.MALLIKA P SHETTY	Collected	: 26/Oct/2024 08:55AM
Age/Gender	: 50 Y 1 M 30 D/F	Received	: 26/Oct/2024 10:23AM
UHID/MR No	: AHMYS.0000249024	Reported	: 26/Oct/2024 10:38AM
Visit ID	: CMYSOPV130886	Status	: Final Report
Ref Doctor	: Self	Sponsor Name	: ARCOFEMI HEALTHCARE LIMITED
Emp/Auth/TPA ID	: 22S30635		

**DEPARTMENT OF HAEMATOLOGY**

**PERIPHERAL SMEAR , WHOLE BLOOD EDTA**

-----



Dr. PAVAN KUMAR M  
M.B.B.S,M.D(Pathology)  
Consultant Pathologist

SIN No:MYS241001432



Patient Name : Mrs.MALLIKA P SHETTY	Collected : 26/Oct/2024 08:55AM
Age/Gender : 50 Y 1 M 30 D/F	Received : 26/Oct/2024 10:23AM
UHID/MR No : AHMYS.0000249024	Reported : 26/Oct/2024 02:00PM
Visit ID : CMYSOPV130886	Status : Final Report
Ref Doctor : Self	Sponsor Name : ARCOFEMI HEALTHCARE LIMITED
Emp/Auth/TPA ID : 22S30635	

DEPARTMENT OF HAEMATOLOGY

ARCOFEMI - MEDIWHEEL - FULL BODY ANNUAL PLUS CHECK ADVANCED - FEMALE - 2D ECHO - PAN INDIA - FY232

Test Name	Result	Unit	Bio. Ref. Interval	Method
<b>HEMOGRAM , WHOLE BLOOD EDTA</b>				
HAEMOGLOBIN	14.9	g/dL	12.5-15	Spectrophotometer
PCV	44.60	%	36-46	Electronic pulse & Calculation
RBC COUNT	<b>5.47</b>	Million/cu.mm	3.8-4.8	Electrical Impedance
MCV	<b>81.5</b>	fL	83-101	Calculated
MCH	27.3	pg	27-32	Calculated
MCHC	33.5	g/dL	31.5-34.5	Calculated
R.D.W	<b>16.1</b>	%	11.6-14	Calculated
TOTAL LEUCOCYTE COUNT (TLC)	5,360	cells/cu.mm	4000-10000	Electrical Impedance
<b>DIFFERENTIAL LEUCOCYTIC COUNT (DLC)</b>				
NEUTROPHILS	56	%	40-80	Electrical Impedance
LYMPHOCYTES	31	%	20-40	Electrical Impedance
EOSINOPHILS	4	%	1-6	Electrical Impedance
MONOCYTES	7	%	2-10	Electrical Impedance
BASOPHILS	2	%	0-2	Electrical Impedance
<b>ABSOLUTE LEUCOCYTE COUNT</b>				
NEUTROPHILS	3001.6	Cells/cu.mm	2000-7000	Calculated
LYMPHOCYTES	1661.6	Cells/cu.mm	1000-3000	Calculated
EOSINOPHILS	214.4	Cells/cu.mm	20-500	Calculated
MONOCYTES	375.2	Cells/cu.mm	200-1000	Calculated
BASOPHILS	<b>107.2</b>	Cells/cu.mm	0-100	Calculated
Neutrophil lymphocyte ratio (NLR)	1.81		0.78- 3.53	Calculated
PLATELET COUNT	272000	cells/cu.mm	150000-410000	Electrical impedance
ERYTHROCYTE SEDIMENTATION RATE (ESR)	<b>26</b>	mm at the end of 1 hour	0-20	Modified Westergren
<b>PERIPHERAL SMEAR</b>				

**R.B.C:** Majority are normocytic normochromic.  
**W.B.C:** Are normal in number,morphology and distribution.  
**Platelets:** Adequate and are seen in singles and clumps.  
**Hemoparasites:** Not seen.

Page 2 of 15



Dr. PAVAN KUMAR M  
M.B.B.S,M.D(Pathology)  
Consultant Pathologist

SIN No:MYS241001432



Patient Name	: Mrs.MALLIKA P SHETTY	Collected	: 26/Oct/2024 08:55AM
Age/Gender	: 50 Y 1 M 30 D/F	Received	: 26/Oct/2024 10:23AM
UHID/MR No	: AHMYS.0000249024	Reported	: 26/Oct/2024 02:00PM
Visit ID	: CMYSOPV130886	Status	: Final Report
Ref Doctor	: Self	Sponsor Name	: ARCOFEMI HEALTHCARE LIMITED
Emp/Auth/TPA ID	: 22S30635		

**DEPARTMENT OF HAEMATOLOGY**

**ARCOFEMI - MEDIWHEEL - FULL BODY ANNUAL PLUS CHECK ADVANCED - FEMALE - 2D ECHO - PAN INDIA - FY232**

**IMPRESSION: NORMOCYTIC NORMOCHROMIC BLOOD PICTURE.**



Dr. PAVAN KUMAR M  
M.B.B.S,M.D(Pathology)  
Consultant Pathologist

SIN No:MYS241001432



Patient Name : Mrs.MALLIKA P SHETTY	Collected : 26/Oct/2024 08:55AM
Age/Gender : 50 Y 1 M 30 D/F	Received : 26/Oct/2024 10:23AM
UHID/MR No : AHMYS.0000249024	Reported : 26/Oct/2024 12:54PM
Visit ID : CMYSOPV130886	Status : Final Report
Ref Doctor : Self	Sponsor Name : ARCOFEMI HEALTHCARE LIMITED
Emp/Auth/TPA ID : 22S30635	

**DEPARTMENT OF HAEMATOLOGY**

**ARCOFEMI - MEDIWHEEL - FULL BODY ANNUAL PLUS CHECK ADVANCED - FEMALE - 2D ECHO - PAN INDIA - FY232**

Test Name	Result	Unit	Bio. Ref. Interval	Method
<b>BLOOD GROUP ABO AND RH FACTOR , WHOLE BLOOD EDTA</b>				
BLOOD GROUP TYPE	A			Forward & Reverse Grouping with Slide/Tube Aggluti
Rh TYPE	POSITIVE			Forward & Reverse Grouping with Slide/Tube Agglutination



**Dr. PAVAN KUMAR M**  
M.B.B.S,M.D(Pathology)  
Consultant Pathologist

SIN No: MYS241001432



Patient Name : Mrs.MALLIKA P SHETTY	Collected : 26/Oct/2024 11:44AM
Age/Gender : 50 Y 1 M 30 D/F	Received : 26/Oct/2024 12:34PM
UHID/MR No : AHMYS.0000249024	Reported : 26/Oct/2024 01:27PM
Visit ID : CMYSOPV130886	Status : Final Report
Ref Doctor : Self	Sponsor Name : ARCOFEMI HEALTHCARE LIMITED
Emp/Auth/TPA ID : 22S30635	

DEPARTMENT OF BIOCHEMISTRY

ARCOFEMI - MEDIWHEEL - FULL BODY ANNUAL PLUS CHECK ADVANCED - FEMALE - 2D ECHO - PAN INDIA - FY232

Test Name	Result	Unit	Bio. Ref. Interval	Method
GLUCOSE, FASTING , NAF PLASMA	96	mg/dl	74-106	GOD, POD

Comment:

As per American Diabetes Guidelines, 2023

Fasting Glucose Values in mg/dL	Interpretation
70-100 mg/dL	Normal
100-125 mg/dL	Prediabetes
≥126 mg/dL	Diabetes
<70 mg/dL	Hypoglycemia

Note:

- 1.The diagnosis of Diabetes requires a fasting plasma glucose of > or = 126 mg/dL and/or a random / 2 hr post glucose value of > or = 200 mg/dL on at least 2 occasions.
2. Very high glucose levels (>450 mg/dL in adults) may result in Diabetic Ketoacidosis & is considered critical.

Test Name	Result	Unit	Bio. Ref. Interval	Method
GLUCOSE, POST PRANDIAL (PP), 2 HOURS , SODIUM FLUORIDE PLASMA (2 HR)	123	mg/dl	70-140	GOD, POD

Comment:

It is recommended that FBS and PPBS should be interpreted with respect to their Biological reference ranges and not with each other. Conditions which may lead to lower postprandial glucose levels as compared to fasting glucose levels may be due to reactive hypoglycemia, dietary meal content, duration or timing of sampling after food digestion and absorption, medications such as insulin preparations, sulfonylureas, amylin analogues, or conditions such as overproduction of insulin.



Dr. PAVAN KUMAR M  
M.B.B.S,M.D(Pathology)  
Consultant Pathologist

SIN No:MYS241001526



Patient Name : Mrs.MALLIKA P SHETTY	Collected : 26/Oct/2024 08:55AM
Age/Gender : 50 Y 1 M 30 D/F	Received : 26/Oct/2024 10:35AM
UHID/MR No : AHMYS.0000249024	Reported : 26/Oct/2024 01:05PM
Visit ID : CMYSOPV130886	Status : Final Report
Ref Doctor : Self	Sponsor Name : ARCOFEMI HEALTHCARE LIMITED
Emp/Auth/TPA ID : 22S30635	

**DEPARTMENT OF BIOCHEMISTRY**

**ARCOFEMI - MEDIWHEEL - FULL BODY ANNUAL PLUS CHECK ADVANCED - FEMALE - 2D ECHO - PAN INDIA - FY232**

Test Name	Result	Unit	Bio. Ref. Interval	Method
<b>HBA1C (GLYCATED HEMOGLOBIN) , WHOLE BLOOD EDTA</b>				
HBA1C, GLYCATED HEMOGLOBIN	4.9	%		HPLC
ESTIMATED AVERAGE GLUCOSE (eAG)	94	mg/dL		Calculated

**Comment:**

Reference Range as per American Diabetes Association (ADA) 2023 Guidelines:

REFERENCE GROUP	HBA1C %
NON DIABETIC	<5.7
PREDIABETES	5.7 – 6.4
DIABETES	≥ 6.5
DIABETICS	
EXCELLENT CONTROL	6 – 7
FAIR TO GOOD CONTROL	7 – 8
UNSATISFACTORY CONTROL	8 – 10
POOR CONTROL	>10

**Note:** Dietary preparation or fasting is not required.

1. HbA1c is recommended by American Diabetes Association for Diagnosing Diabetes and monitoring Glycemic Control by American Diabetes Association guidelines 2023.

2. Trends in HbA1c values is a better indicator of Glycemic control than a single test.

3. Low HbA1c in Non-Diabetic patients are associated with Anemia (Iron Deficiency/Hemolytic), Liver Disorders, Chronic Kidney Disease. Clinical Correlation is advised in interpretation of low Values.

4. Falsely low HbA1c (below 4%) may be observed in patients with clinical conditions that shorten erythrocyte life span or decrease mean erythrocyte age. HbA1c may not accurately reflect glycemic control when clinical conditions that affect erythrocyte survival are present.

5. In cases of Interference of Hemoglobin variants in HbA1C, alternative methods (Fructosamine) estimation is recommended for Glycemic Control

A: HbF >25%

B: Homozygous Hemoglobinopathy.

(Hb Electrophoresis is recommended method for detection of Hemoglobinopathy)



Dr. PAVAN KUMAR M  
M.B.B.S,M.D(Pathology)  
Consultant Pathologist

SIN No:MYS241001433



Patient Name : Mrs.MALLIKA P SHETTY	Collected : 26/Oct/2024 08:55AM
Age/Gender : 50 Y 1 M 30 D/F	Received : 26/Oct/2024 10:23AM
UHID/MR No : AHMYS.0000249024	Reported : 26/Oct/2024 12:54PM
Visit ID : CMYSOPV130886	Status : Final Report
Ref Doctor : Self	Sponsor Name : ARCOFEMI HEALTHCARE LIMITED
Emp/Auth/TPA ID : 22S30635	

DEPARTMENT OF BIOCHEMISTRY

ARCOFEMI - MEDIWHEEL - FULL BODY ANNUAL PLUS CHECK ADVANCED - FEMALE - 2D ECHO - PAN INDIA - FY232

Test Name	Result	Unit	Bio. Ref. Interval	Method
<b>LIPID PROFILE , SERUM</b>				
TOTAL CHOLESTEROL	<b>309</b>	mg/dl	0-200	CHOD
TRIGLYCERIDES	<b>268</b>	mg/dl	0-150	GPO, Trinder
HDL CHOLESTEROL	<b>51</b>	mg/dL	40-60	CHOD
NON-HDL CHOLESTEROL	<b>258</b>	mg/dL	<130	Calculated
LDL CHOLESTEROL	<b>204.57</b>	mg/dL	<100	Calculated
VLDL CHOLESTEROL	<b>53.52</b>	mg/dL	<30	Calculated
CHOL / HDL RATIO	<b>6.07</b>		0-4.97	Calculated
ATHEROGENIC INDEX (AIP)	<b>0.36</b>		<0.11	Calculated

**Comment:**

Reference Interval as per National Cholesterol Education Program (NCEP) Adult Treatment Panel III Report.

	Desirable	Borderline High	High	Very High
TOTAL CHOLESTEROL	< 200	200 - 239	≥ 240	
TRIGLYCERIDES	<150	150 - 199	200 - 499	≥ 500
LDL	Optimal < 100 Near Optimal 100-129	130 - 159	160 - 189	≥ 190
HDL	≥ 60			
NON-HDL CHOLESTEROL	Optimal <130; Above Optimal 130-159	160-189	190-219	>220



Dr. PAVAN KUMAR M  
M.B.B.S,M.D(Pathology)  
Consultant Pathologist

SIN No:MYS241001431



Patient Name : Mrs.MALLIKA P SHETTY	Collected : 26/Oct/2024 08:55AM
Age/Gender : 50 Y 1 M 30 D/F	Received : 26/Oct/2024 10:23AM
UHID/MR No : AHMYS.0000249024	Reported : 26/Oct/2024 12:54PM
Visit ID : CMYSOPV130886	Status : Final Report
Ref Doctor : Self	Sponsor Name : ARCOFEMI HEALTHCARE LIMITED
Emp/Auth/TPA ID : 22S30635	

DEPARTMENT OF BIOCHEMISTRY

ARCOFEMI - MEDIWHEEL - FULL BODY ANNUAL PLUS CHECK ADVANCED - FEMALE - 2D ECHO - PAN INDIA - FY232

Test Name	Result	Unit	Bio. Ref. Interval	Method
<b>LIVER FUNCTION TEST (LFT) , SERUM</b>				
BILIRUBIN, TOTAL	0.53	mg/dl	0-1.2	NBD
BILIRUBIN CONJUGATED (DIRECT)	0.14	mg/dl	0-0.2	Diazotized sulfanilic acid
BILIRUBIN (INDIRECT)	0.39	mg/dL	0.0-1.1	Dual Wavelength
ALANINE AMINOTRANSFERASE (ALT/SGPT)	27	U/l	0-45	IFCC
ASPARTATE AMINOTRANSFERASE (AST/SGOT)	26.0	U/l	0-31	IFCC
AST (SGOT) / ALT (SGPT) RATIO (DE RITIS)	1.0		<1.15	Calculated
ALKALINE PHOSPHATASE	<b>103.00</b>	U/l	42-98	IFCC (AMP buffer)
PROTEIN, TOTAL	<b>8.40</b>	g/dl	6.4-8.3	Biuret
ALBUMIN	4.70	g/dl	3.5-5.2	Bromcresol Green
GLOBULIN	<b>3.70</b>	g/dL	2.0-3.5	Calculated
A/G RATIO	1.27		0.9-2.0	Calculated

**Comment:**

LFT results reflect different aspects of the health of the liver, i.e., hepatocyte integrity (AST & ALT), synthesis and secretion of bile (Bilirubin, ALP), cholestasis (ALP, GGT), protein synthesis (Albumin) Common patterns seen:

1. Hepatocellular Injury:

\*AST – Elevated levels can be seen. However, it is not specific to liver and can be raised in cardiac and skeletal injuries.\*ALT – Elevated levels indicate hepatocellular damage. It is considered to be most specific lab test for hepatocellular injury. Values also correlate well with increasing BMI. Disproportionate increase in AST, ALT compared with ALP. AST: ALT (ratio) – In case of hepatocellular injury AST: ALT > 1 In Alcoholic Liver Disease AST: ALT usually >2. This ratio is also seen to be increased in NAFLD, Wilsons’s diseases, Cirrhosis, but the increase is usually not >2.

2. Cholestatic Patten:\*ALP – Disproportionate increase in ALP compared with AST, ALT. ALP elevation also seen in pregnancy, impacted by age and sex.\*Bilirubin elevated- predominantly direct , To establish the hepatic origin correlation with elevated GGT helps.

3. Synthetic function impairment:\*Albumin- Liver disease reduces albumin levels, Correlation with PT (Prothrombin Time) helps.

4. Associated tests for assessment of liver fibrosis - Fibrosis-4 and APRI Index.



Dr. PAVAN KUMAR M  
M.B.B.S,M.D(Pathology)  
Consultant Pathologist

SIN No:MYS241001431





Patient Name	: Mrs.MALLIKA P SHETTY	Collected	: 26/Oct/2024 08:55AM
Age/Gender	: 50 Y 1 M 30 D/F	Received	: 26/Oct/2024 10:23AM
UHID/MR No	: AHMYS.0000249024	Reported	: 26/Oct/2024 12:50PM
Visit ID	: CMYSOPV130886	Status	: Final Report
Ref Doctor	: Self	Sponsor Name	: ARCOFEMI HEALTHCARE LIMITED
Emp/Auth/TPA ID	: 22S30635		

DEPARTMENT OF BIOCHEMISTRY

ARCOFEMI - MEDIWHEEL - FULL BODY ANNUAL PLUS CHECK ADVANCED - FEMALE - 2D ECHO - PAN INDIA - FY232

Test Name	Result	Unit	Bio. Ref. Interval	Method
<b>RENAL PROFILE/KIDNEY FUNCTION TEST (RFT/KFT) , SERUM</b>				
CREATININE	0.63	mg/dL	0.51-1.04	Enzymatic colorimetric
UREA	23.66	mg/dl	13-43	Urease, UV
BLOOD UREA NITROGEN	11.1	mg/dL	8.0 - 23.0	Calculated
URIC ACID	<b>7.50</b>	mg/dL	2.6-6	Uricase
CALCIUM	<b>10.70</b>	mg/dl	8.6-10.3	Arsenazo III
PHOSPHORUS, INORGANIC	3.63	mg/dl	2.7-4.5	Molybdate
SODIUM	139	mmol/L	135-145	Direct ISE
POTASSIUM	4.3	mmol/L	3.5-5.1	Direct ISE
CHLORIDE	107	mmol/L	98 - 107	Direct ISE
PROTEIN, TOTAL	<b>8.40</b>	g/dl	6.4-8.3	Biuret
ALBUMIN	4.70	g/dl	3.5-5.2	Bromcresol Green
GLOBULIN	<b>3.70</b>	g/dL	2.0-3.5	Calculated
A/G RATIO	1.27		0.9-2.0	Calculated



Dr. PAVAN KUMAR M  
M.B.B.S,M.D(Pathology)  
Consultant Pathologist

SIN No: MYS241001431



Patient Name : Mrs.MALLIKA P SHETTY	Collected : 26/Oct/2024 08:55AM
Age/Gender : 50 Y 1 M 30 D/F	Received : 26/Oct/2024 10:23AM
UHID/MR No : AHMYS.0000249024	Reported : 26/Oct/2024 12:04PM
Visit ID : CMYSOPV130886	Status : Final Report
Ref Doctor : Self	Sponsor Name : ARCOFEMI HEALTHCARE LIMITED
Emp/Auth/TPA ID : 22S30635	

**DEPARTMENT OF BIOCHEMISTRY**

**ARCOFEMI - MEDIWHEEL - FULL BODY ANNUAL PLUS CHECK ADVANCED - FEMALE - 2D ECHO - PAN INDIA - FY232**

Test Name	Result	Unit	Bio. Ref. Interval	Method
<b>GAMMA GLUTAMYL TRANSPEPTIDASE (GGT) , SERUM</b>	22.00	U/l	0-38	IFCC



**Dr. PAVAN KUMAR M**  
M.B.B.S,M.D(Pathology)  
Consultant Pathologist

SIN No:MYS241001431



Patient Name : Mrs.MALLIKA P SHETTY	Collected : 26/Oct/2024 08:55AM
Age/Gender : 50 Y 1 M 30 D/F	Received : 26/Oct/2024 10:23AM
UHID/MR No : AHMYS.0000249024	Reported : 26/Oct/2024 11:47AM
Visit ID : CMYSOPV130886	Status : Final Report
Ref Doctor : Self	Sponsor Name : ARCOFEMI HEALTHCARE LIMITED
Emp/Auth/TPA ID : 22S30635	

DEPARTMENT OF IMMUNOLOGY

ARCOFEMI - MEDIWHEEL - FULL BODY ANNUAL PLUS CHECK ADVANCED - FEMALE - 2D ECHO - PAN INDIA - FY232

Test Name	Result	Unit	Bio. Ref. Interval	Method
<b>THYROID PROFILE TOTAL (T3, T4, TSH) , SERUM</b>				
TRI-IODOTHYRONINE (T3, TOTAL)	1.23	ng/mL	0.87-1.78	CLIA
THYROXINE (T4, TOTAL)	10.83	µg/dL	6.09-12.23	CLIA
THYROID STIMULATING HORMONE (TSH)	3.500	µIU/mL	0.38-5.33	CLIA

Comment:

<b>For pregnant females</b>	<b>Bio Ref Range for TSH in uIU/ml (As per American Thyroid Association)</b>
First trimester	0.1 - 2.5
Second trimester	0.2 – 3.0
Third trimester	0.3 – 3.0

- TSH is a glycoprotein hormone secreted by the anterior pituitary. TSH activates production of T3 (Triiodothyronine) and its prohormone T4 (Thyroxine). Increased blood level of T3 and T4 inhibit production of TSH.
- TSH is elevated in primary hypothyroidism and will be low in primary hyperthyroidism. Elevated or low TSH in the context of normal free thyroxine is often referred to as sub-clinical hypo- or hyperthyroidism respectively.
- Both T4 & T3 provides limited clinical information as both are highly bound to proteins in circulation and reflects mostly inactive hormone. Only a very small fraction of circulating hormone is free and biologically active.
- Significant variations in TSH can occur with circadian rhythm, hormonal status, stress, sleep deprivation, medication & circulating antibodies.

TSH	T3	T4	FT4	Conditions
High	Low	Low	Low	Primary Hypothyroidism, Post Thyroidectomy, Chronic Autoimmune Thyroiditis
High	N	N	N	Subclinical Hypothyroidism, Autoimmune Thyroiditis, Insufficient Hormone Replacement Therapy.
N/Low	Low	Low	Low	Secondary and Tertiary Hypothyroidism
Low	High	High	High	Primary Hyperthyroidism, Goitre, Thyroiditis, Drug effects, Early Pregnancy
Low	N	N	N	Subclinical Hyperthyroidism
Low	Low	Low	Low	Central Hypothyroidism, Treatment with Hyperthyroidism
Low	N	High	High	Thyroiditis, Interfering Antibodies
N/Low	High	N	N	T3 Thyrotoxicosis, Non thyroidal causes



Dr. PAVAN KUMAR M  
M.B.B.S,M.D(Pathology)  
Consultant Pathologist

SIN No: MYS241001428



Patient Name	: Mrs.MALLIKA P SHETTY	Collected	: 26/Oct/2024 08:55AM
Age/Gender	: 50 Y 1 M 30 D/F	Received	: 26/Oct/2024 10:23AM
UHID/MR No	: AHMYS.0000249024	Reported	: 26/Oct/2024 11:47AM
Visit ID	: CMYSOPV130886	Status	: Final Report
Ref Doctor	: Self	Sponsor Name	: ARCOFEMI HEALTHCARE LIMITED
Emp/Auth/TPA ID	: 22S30635		

**DEPARTMENT OF IMMUNOLOGY**

**ARCOFEMI - MEDIWHEEL - FULL BODY ANNUAL PLUS CHECK ADVANCED - FEMALE - 2D ECHO - PAN INDIA - FY232**

High	High	High	High	Pituitary Adenoma; TSHoma/Thyrotropinoma
------	------	------	------	------------------------------------------



**Dr. PAVAN KUMAR M**  
M.B.B.S,M.D(Pathology)  
Consultant Pathologist

SIN No: MYS241001428





Patient Name : Mrs.MALLIKA P SHETTY	Collected : 26/Oct/2024 08:55AM
Age/Gender : 50 Y 1 M 30 D/F	Received : 26/Oct/2024 12:12PM
UHID/MR No : AHMYS.0000249024	Reported : 26/Oct/2024 12:56PM
Visit ID : CMYSOPV130886	Status : Final Report
Ref Doctor : Self	Sponsor Name : ARCOFEMI HEALTHCARE LIMITED
Emp/Auth/TPA ID : 22S30635	

**DEPARTMENT OF CLINICAL PATHOLOGY**

**ARCOFEMI - MEDIWHEEL - FULL BODY ANNUAL PLUS CHECK ADVANCED - FEMALE - 2D ECHO - PAN INDIA - FY232**

Test Name	Result	Unit	Bio. Ref. Interval	Method
<b>COMPLETE URINE EXAMINATION (CUE) , URINE</b>				
<b>PHYSICAL EXAMINATION</b>				
COLOUR	PALE YELLOW		PALE YELLOW	Visual
TRANSPARENCY	CLEAR		CLEAR	Physical Measurement
pH	5.5		5-7.5	Double Indicator
SP. GRAVITY	1.010		1.002-1.030	Bromothymol Blue
<b>BIOCHEMICAL EXAMINATION</b>				
URINE PROTEIN	NEGATIVE		NEGATIVE	Protein Error Of Indicator
GLUCOSE	NEGATIVE		NEGATIVE	Glucose Oxidase
URINE BILIRUBIN	NEGATIVE		NEGATIVE	Azo Coupling Reaction
URINE KETONES (RANDOM)	NEGATIVE		NEGATIVE	Sodium Nitro Prusside
UROBILINOGEN	NORMAL		NORMAL	Modified Ehrlich Reaction
NITRITE	NEGATIVE		NEGATIVE	Diazotization
LEUCOCYTE ESTERASE	NEGATIVE		NEGATIVE	Leucocyte Esterase
<b>CENTRIFUGED SEDIMENT WET MOUNT AND MICROSCOPY</b>				
PUS CELLS	1 - 2	/hpf	0-5	Microscopy
EPITHELIAL CELLS	4 - 6	/hpf	<10	Microscopy
RBC	NIL	/hpf	0-2	Microscopy
CASTS	NIL		0-2 Hyaline Cast	Microscopy
CRYSTALS	ABSENT		ABSENT	Microscopy

**Comment:**

All urine samples are checked for adequacy and suitability before examination. All abnormal chemical examination are rechecked and verified by manual methods. Microscopy findings are reported as an average of 10 high power fields.



**Dr. PAVAN KUMAR M**  
M.B.B.S,M.D(Pathology)  
Consultant Pathologist

SIN No:MYS241001429



Patient Name	: Mrs.MALLIKA P SHETTY	Collected	: 26/Oct/2024 08:55AM
Age/Gender	: 50 Y 1 M 30 D/F	Received	: 26/Oct/2024 12:12PM
UHID/MR No	: AHMYS.0000249024	Reported	: 26/Oct/2024 02:01PM
Visit ID	: CMYSOPV130886	Status	: Final Report
Ref Doctor	: Self	Sponsor Name	: ARCOFEMI HEALTHCARE LIMITED
Emp/Auth/TPA ID	: 22S30635		

**DEPARTMENT OF CLINICAL PATHOLOGY**

**ARCOFEMI - MEDIWHEEL - FULL BODY ANNUAL PLUS CHECK ADVANCED - FEMALE - 2D ECHO - PAN INDIA - FY232**

Test Name	Result	Unit	Bio. Ref. Interval	Method
URINE GLUCOSE(POST PRANDIAL)	NEGATIVE		NEGATIVE	GOD-POD

Test Name	Result	Unit	Bio. Ref. Interval	Method
URINE GLUCOSE(FASTING)	NEGATIVE		NEGATIVE	GOD-POD



**Dr. PAVAN KUMAR M**  
M.B.B.S,M.D(Pathology)  
Consultant Pathologist

SIN No:MYS241001427



Patient Name	: Mrs.MALLIKA P SHETTY	Collected	: 26/Oct/2024 01:18PM
Age/Gender	: 50 Y 1 M 30 D/F	Received	: 27/Oct/2024 02:29PM
UHID/MR No	: AHMYS.0000249024	Reported	: 29/Oct/2024 11:43AM
Visit ID	: CMYSOPV130886	Status	: Final Report
Ref Doctor	: Self	Sponsor Name	: ARCOFEMI HEALTHCARE LIMITED
Emp/Auth/TPA ID	: 22S30635		

**DEPARTMENT OF CYTOLOGY**

**LBC PAP SMEAR , CERVICAL SAMPLE**

	<b>CYTOLOGY NO.</b>	23782/24
<b>I</b>	<b>SPECIMEN</b>	
<b>a</b>	SPECIMEN ADEQUACY	ADEQUATE
<b>b</b>	<b>SPECIMEN TYPE</b>	LIQUID-BASED PREPARATION (LBC)
	SPECIMEN NATURE/SOURCE	CERVICAL SMEAR
<b>c</b>	ENDOCERVICAL-TRANSFORMATION ZONE	ABSENT
<b>d</b>	COMMENTS	SATISFACTORY FOR EVALUATION
<b>II</b>	<b>MICROSCOPY</b>	Superficial and intermediate squamous epithelial cells with benign morphology.  Inflammatory cells, predominantly neutrophils.  Negative for intraepithelial lesion/malignancy
<b>III</b>	<b>RESULT</b>	
<b>a</b>	<b>EPITHEIAL CELL</b>	
	SQUAMOUS CELL ABNORMALITIES	NOT SEEN
	GLANDULAR CELL ABNORMALITIES	NOT SEEN
<b>b</b>	<b>ORGANISM</b>	NIL
<b>IV</b>	<b>INTERPRETATION</b>	NEGATIVE FOR INTRAEPITHELIAL LESION OR MALIGNANCY

Pap Test is a screening test for cervical cancer with inherent false negative results. Regular screening and follow-up is recommended (Bethesda-TBS-2014) revised

**Amended Report-** This reports supersedes all previous released reports on 29-Oct-2024 and 11:42 AM.  
Typographically error:TYPING ERROR

\*\*\* End Of Report \*\*\*



Dr. Reshma Stanly  
M.B.B.S, DNB(Pathology)  
Consultant Pathologist

SIN No: MYS241001532


Patient Name : Mrs.MALLIKA P SHETTY  
 Age/Gender : 50 Y 1 M 30 D/F  
 UHID/MR No : AHMYS.0000249024  
 Visit ID : CMYSOPV130886  
 Ref Doctor : Self  
 Emp/Auth/TPA ID : 22S30635

Collected : 26/Oct/2024 01:18PM  
 Received : 27/Oct/2024 02:29PM  
 Reported : 29/Oct/2024 11:43AM  
 Status : Final Report  
 Sponsor Name : ARCOFEMI HEALTHCARE LIMITED

**TERMS AND CONDITIONS GOVERNING THIS REPORT**

1. Reported results are for information and interpretation of the referring doctor or such other medical professionals, who understand reporting units, reference ranges and limitation of technologies. Laboratories not be responsible for any interpretation whatsoever.
2. It is presumed that the tests performed are, on the specimen / sample being to the patient named or identified and the verifications of particulars have been confirmed by the patient or his / her representative at the point of generation of said specimen.
3. The reported results are restricted to the given specimen only. Results may vary from lab to lab and from time to time for the same parameter for the same patient (within subject biological variation).
4. The patient details along with their results in certain cases like notifiable diseases and as per local regulatory requirements will be communicated to the assigned regulatory bodies.
5. The patient samples can be used as part of internal quality control, test verification, data analysis purposes within the testing scope of the laboratory.
6. This report is not valid for medico legal purposes. It is performed to facilitate medical diagnosis only.



Dr. Reshma Stanly  
 M.B.B.S, DNB(Pathology)  
 Consultant Pathologist



SIN No: MYS241001532

**Apollo Health and Lifestyle Limited** (CIN: U89110TG0000PLN15819)  
 Regd. Office: 1-10-60/62, Ashoka Raghupathi Chambers, 5th Floor, Begumpet, Hyderabad, Telangana - 500 016 |  
 www.apollohl.com | Email ID: enquiry@apollohl.com, Ph No: 040-4904 7777, Fax No: 4904 7744

**GSTIN: 29AAD007335173**  
 Address: 22, 23, 24, 25/T01/3, Sree Rama Layout, BNR Complex,  
 OPP.RBI Layout, JP Nagar, 7th Phase, Bengaluru, Karnataka



**APOLLO CLINICS NETWORK**  
 Telangana: Hyderabad (AS Rao Nagar | Chanda Nagar | Kondapur | Nallakunta | Nizampet | Manikonda | Uppal) | Andhra Pradesh: Vizag (Seethamma Peta) | Karnataka: Bangalore (Basavanagudi | Bellandur | Electronics City | Fraser Town | HSR Layout | Indira Nagar | JP Nagar | Kundalahalli | Koramangala | Sarjapur Road) | Mysore (VV Mohalla) | Tamilnadu: Chennai (Annanagar | Kotturpuram | Mogappair | T Nagar | Valasaravakkam | Velachery) | Maharashtra: Pune (Aundh | Nigdi Pradhikaran | Viman Nagar | Wanowrie) | Uttar Pradesh: Ghaziabad (Indrapuram) | Gujarat: Ahmedabad (Satellite) | Punjab: Amritsar (Court Road) | Haryana: Faridabad (Railway Station Road)



---

Patient Name	: Mrs. MALLIKA P SHETTY	Age	: 50Yrs 2Mths 3Days
UHID	: AHMYS.0000249024	OP Visit No.	: CMYSOPVI30886
Printed On	: 29-10-2024 11:36 AM	Advised/Pres Doctor	: --
Department	: Radiology	Qualification	: --
Referred By	: Self	Registration No.	: --
Employee Id	: 22S30635		

---

### DEPARTMENT OF RADIOLOGY

---

**LIVER:** It is normal in size and is increased in echotexture. No focal lesions seen. IHBR are not dilated. CBD and Portal vein are normal.

**GALL BLADDER:** It is well distended and normal. No calculi seen.

**SPLEEN:** It is normal in size, outline and echopattern. No e/o focal lesions.

**PANCREAS:** It is normal.

**RIGHT KIDNEY:** It measures 9.0cm with parenchymal thickness of 1.1cm. It is normal in size, outline and echotexture. No e/o calculus or hydronephrosis seen.

**LEFT KIDNEY:** It measures 9.0cm with parenchymal thickness of 1.3cm. It is normal in size, outline and echotexture. No e/o hydronephrosis seen .**A small hyper dense calculus measuring ~5mm is noted in inter pole calyx of left kidney**

**URINARY BLADDER:** It is well distended. The UB wall is normal. No calculi seen.

**UTERUS:** It is anteverted and measures 9.1x4.3x6.5 cm with ET=3.7 mm. It is normal in size, outline and echotexture. No mass lesion. **A tiny cystic lesion measuring ~12x 9mm is noted in posterior lip of cervix -nabothian cyst .**

---

**Rt. OVARY:** It measures 2.0x1.6cm. It is normal. No mass lesion seen.

**Lt. OVARY:** It measures 2.3x1.7 cm. It is normal. No mass lesion seen.

**OTHERS:** No e/o free fluid in the abdomen. No e/o lymphadenopathy. No e/o gut wall thickening. No mass lesion seen in the abdomen.

**IMPRESSION:**

-GRADE I FATTY LIVER .

-NON OBSTRUCTIVE LEFT RENAL CALCULUS

---End Of The Report---



Dr.CHETAN HOLEPPAGOL  
MBBS, DNB(RADIO DIAGNOSIS)  
90037  
Radiology

---

---

Patient Name	: Mrs. MALLIKA P SHETTY	Age	: 50Yrs 2Mths 3Days
UHID	: AHMYS.0000249024	OP Visit No.	: CMYSOPV130886
Printed On	: 29-10-2024 11:36 AM	Advised/Pres Doctor	: --
Department	: Radiology	Qualification	: --
Referred By	: Self	Registration No.	: --
Employeer Id	: 22S30635		

---

**DEPARTMENT OF RADIOLOGY**

---

**RIGHT BREAST:** It is normal in echopattern. Few (3-4 in number) well defined circumscribed small round cystic lesions largest measuring ~1.2x 0.6 cm is noted in upper-outer quadrant of right breast at 9/ 10 'o clock position ~5 cm from nipple aerolar complex .No calcifications seen within .No internal vascularity seen

A well defined circumscribed small oval hypoechoic lesion measuring ~1.2x 0.7 cm is noted in lower inner quadrant of right breast at 7 /8 'o clock position ~4.3 cm from nipple aerolar complex .No calcifications seen within .No internal vascularity seen

No e/o calcifications. The skin over the breast is normal. Nipple and areola are normal. The subcutaneous and retro mammary zones are normal.

**LEFT BREAST:** It is normal in echopattern. No e/o focal nodular or mass lesions seen. No e/o calcifications. The skin over the breast is normal. Nipple and areola are normal. The subcutaneous, mammary and retro mammary zones are normal.

No e/o axillary lymphadenopathy.

**IMPRESSION:**

---

---

-Few simple cysts are noted in upper outer quadrant of right breast -BIRADS II

-A well defined circumscribed small oval hypoechoic lesion in lower inner quadrant of right breast-likely small fibroadenoma (BIRADS II)

---End Of The Report---



Dr.CHETAN HOLEPPAGOL  
MBBS, DNB(RADIO DIAGNOSIS)  
90037  
Radiology

Patient Name	: Mrs. MALLIKA P SHETTY	Age	: 50Yrs 2Mths
UHID	: AHMYS.0000249024	OP Visit No.	: CMYSOPVI30886
Printed On	: 26-10-2024 07:59 AM	Advised/Pres Doctor	: --
Department	: Radiology	Qualification	: --
Referred By	: Self	Registration No.	: --
Employer Id	: 22S30635		

## DEPARTMENT OF RADIOLOGY

Lung fields are clear.

Cardio thoracic ratio is normal.

Apices, costo and cardio phrenic angles are free.

Cardio vascular shadow and hila show no abnormal feature.

Bony thorax shows no significant abnormality.

Domes of diaphragm are well delineated.

**IMPRESSION: NORMAL STUDY .**

---End Of The Report---



Dr.CHETAN HOLEPPAGOL  
MBBS, DNB(RADIO DIAGNOSIS)  
90037  
Radiology

Patient Name	: Mrs. MALLIKA P SHETTY	Age	: 50Yrs 2Mths
UHID	: AHMYS.0000249024	OP Visit No.	: CMYSOPVI30886
Printed On	: 26-10-2024 07:37 AM	Advised/Pres Doctor	: --
Department	: Cardiology	Qualification	: --
Referred By	: Self	Registration No.	: --
Employer Id	: 22S30635		

---

### DEPARTMENT OF CARDIOLOGY

---

Observation :-

1. Sinus Rhythm.
2. Heart rate is 70 beats per minutes.

**Impression:**

NORMAL RESTING ECG.

---End Of The Report---



Dr. GURU PRASAD B V  
MBBS, PGDCC  
69949  
Cardiology

---

Patient	Mrs. MALLIKA P SHETTY	Doctor	PRAVEEN R	Appt ID	CMYSAPT1165
Age/Gender	50Y   Female	Qualification	MBBS, MS (ENT)	Consult Date	27 Oct 2024
UHID	AHMYS.0000249024	Reg. No.	66012	Order Bill ID	CMYS-OCR-24550
				Visit Display ID	CMYSOPV130886

---

## VITALS

---

Weight : 78Kgs	Height : 158Cms
Pulse : 74 BPM	Spo2 : 98%
BP : 120 / 70 MmHg	Respiratory Rate : 22 BPM
Temperature : 98.3 °F	

PRAVEEN R  
**Doctor's Signature**

**Apollo Health and Lifestyle Limited**

(CIN-U85110TG2000PLC115819)

Corporate Office: 7-1-617/A, 7\* Floor, Imperial Towers, Ameerpet, Hyderabad-500016, Telangana

Ph No: 040-4904 7777 | www.apollohl.com | Email ID:enquiry@apollohl.com

8, 9, 12 eye

HGT 159  
WGT 65.5  
BP 120/80

Name : Mrs. MALLIKA P SHETTY

Age : 50Y IM 30D

UHID : AHMYS 0000249024

Address : Mysore Mysore Karnataka INDIA 570001

sex : Female



OP No: CMYSOPVI30886

Bill No: CMYS-OCR-24550

Date: Oct 26th, 2024, 8:49 AM

Plan : ARCOFEMI MEDIWHEEL FEMALE AHC  
CREDIT PAN INDIA OP AGREEMENT

Sno.	Service Type/Service Name	Department	
1	ARCOFEMI - MEDIWHEEL - FULL BODY ANNUAL PLUS CHECK ADVANCED - FEMALE - 2D ECHO - PAN INDIA - FY2324	Ultrasound Radiology	<input type="checkbox"/>
<del>1</del>	ULTRASOUND - WHOLE ABDOMEN	Consultation	<input type="checkbox"/>
2	FITNESS BY GENERAL PHYSICIAN → P	Biochemistry	<input type="checkbox"/>
<del>3</del>	HbA1c, GLYCATED HEMOGLOBIN	Histopathology	<input type="checkbox"/>
<del>4</del>	LBC PAP TEST- PAPSURE	Clinical Pathology	<input type="checkbox"/>
<del>5</del>	COMPLETE URINE EXAMINATION	Mammography	<input type="checkbox"/>
<del>6</del>	SONO MAMOGRAPHY - SCREENING	Blood Bank	<input type="checkbox"/>
<del>7</del>	BLOOD GROUP ABO AND RH FACTOR	Biochemistry	<input type="checkbox"/>
<del>8</del>	LIVER FUNCTION TEST (LFT)	Biochemistry	<input type="checkbox"/>
<del>9</del>	GLUCOSE, POST PRANDIAL (PP), 2 HOURS (POST MEAL)	Biochemistry	<input type="checkbox"/>
<del>10</del>	GLUCOSE, FASTING	Consultation	<input type="checkbox"/>
<del>11</del>	OPHTHAL BY GENERAL PHYSICIAN	General	<input type="checkbox"/>
12	DIET CONSULTATION → P	Consultation	<input type="checkbox"/>
13	DENTAL CONSULTATION	General	<input type="checkbox"/>
<del>14</del>	BODY MASS INDEX (BMI)	X Ray Radiology	<input type="checkbox"/>
<del>15</del>	X-RAY CHEST PA	Haematology	<input type="checkbox"/>
<del>16</del>	HEMOGRAM + PERIPHERAL SMEAR	Haematology	<input type="checkbox"/>
<del>17</del>	PERIPHERAL SMEAR	Biochemistry	<input type="checkbox"/>
<del>18</del>	LIPID PROFILE	Cardiology	<input type="checkbox"/>
19	2 D ECHO → P	Consultation	<input type="checkbox"/>
20	GYNAECOLOGY CONSULTATION → P	Cardiology	<input type="checkbox"/>
<del>21</del>	ECG	Biochemistry	<input type="checkbox"/>
<del>22</del>	THYROID PROFILE (TOTAL T3, TOTAL T4, TSH)	Consultation	<input type="checkbox"/>
23	ENT CONSULTATION → P	Clinical Pathology	<input type="checkbox"/>
<del>24</del>	URINE GLUCOSE(POST PRANDIAL)	Clinical Pathology	<input type="checkbox"/>
<del>25</del>	URINE GLUCOSE(FASTING)	Biochemistry	<input type="checkbox"/>
<del>26</del>	GAMMA GLUTAMYL TRANSFERASE (GGT)	Biochemistry	<input type="checkbox"/>
<del>27</del>	RENAL PROFILE/RENAL FUNCTION TEST (RFT/KFT)	Biochemistry	<input type="checkbox"/>

**Apollo Health and Lifestyle Limited**

(CIN - U85110TG2000PLC115919)  
Regd. Office: #7-1-617/A, 615 & 616, Imperial Towers, 7th Floor, Amberpet, Hyderabad 500038, Telangana |  
www.apollohi.com | Email ID: enquiry@apollohi.com | Ph No: 040-4904 7777, Fax No: 4904 7744

**APOLLO CLINICS NETWORK**  
Telangana: Hyderabad (AS Rao Nagar | Chanda Nagar | Kondapur | Nallakunta | Nisampet | Manikonda | Uppal | Andhra Pradesh: Visakhapatnam | Karnataka: Bengaluru (Basavanagudi | Bollinur | Electronic City | MSR Layout | Indira Nagar | JP Nagar | Kumbhahalli | Koramangala | Sarjapur Road) Mysuru (VV Mohalla) Tamil Nadu: Chennai (Anna Nagar | Kotturpuram) T. Nagar | Vellore  
Kerala: Kollam (Kollam) Odisha: Bhubaneswar (Bhubaneswar) West Bengal: Kolkata (Kolkata) Uttar Pradesh: Ghaziabad (Ghaziabad)

GSTIN: 29AAOCA0733E173

Address: 23, Kalhassa Road, VV Mohalla, Mysuru 560009

**1860 500 7788**



## CERTIFICATE OF MEDICAL FITNESS

This is to certify that I have conducted the clinical examination

of Marilka P Shetty on 26/10/24

After reviewing the medical history and on clinical examination it has been found that he/she is

	Tick
<ul style="list-style-type: none"> <li>• Medically Fit</li> </ul>	<input checked="" type="checkbox"/>
<ul style="list-style-type: none"> <li>• Fit with restrictions/recommendations</li> </ul> <p>Though following restrictions have been revealed, in my opinion, these are not impediments to the job.</p> <p>1.....</p> <p>2.....</p> <p>3.....</p> <p>However the employee should follow the advice/medication that has been communicated to him/her.</p> <p>Review after _____</p>	
<ul style="list-style-type: none"> <li>• Currently Unfit. Review after _____ recommended</li> </ul>	
<ul style="list-style-type: none"> <li>• Unfit</li> </ul>	

Dr. *[Signature]*  
Medical Officer

**Apollo Clinic**  
# 23, 1st Floor,

*This certificate is not meant for medico-legal purposes*  
# 23, 1st Floor, Mysore - 02  
Ph : 0821-4006040/41

**Apollo Health and Lifestyle Limited**

(CIN - U85110TG2000PLC115819)

Regd. Office: 1-10-60/62, Ashoka Raghupathi Chambers, 5th Floor, Begumpet, Hyderabad, Telangana - 500 016.

Ph No: 040-4904 7777, Fax No: 4904 7744 | Email ID: enquiry@apollohl.com | www.apollohl.com

**APOLLO CLINICS NETWORK KARNATAKA**

**Bangalore** (Basavanagudi | Bellandur | Electronic City | Fraser Town | HSR Layout | Indira Nagar | JP Nagar | Kundalahalli | Koramangala | Sarjapur Road) **Mysore** (VV Mohalla)

Online appointments: www.apolloclinic.com

TO BOOK AN APPOINTMENT

 **1860 500 7788**

Mrs. Mallika P Shetty

50 Years / Female.

Dr Umesh HB

Height: 159	Weight: 65.5	BMI:	Waist Circum:
Temp:	Pulse: 74	Resp: 18/min	B.P: 140/80

General Examination /  
Allergies History

Clinical Diagnosis & Management Plan

CVS  
AS  
RA / NA

Adv  
Regular Exercise / wt reduction

T Azotel-22 001 - (30) /

T Linc 500 100 - (15)

T Evion 400 100 (15)

T Dolo 650 500 (10)

RIA - 15 days

T Gasanuron - NR - 300/10 (10)  
0-07

Follow up date :

Umesh HB  
Doctor Signature  
**Apollo Clinic**  
# 23, 1st Floor,  
Kallidasa Road, Mysore - 02  
Ph : 0821-4006040/41

FLP

Date : 10/26/2024 Department : ENT  
 Patient Name : Mrs. MALLIKA P SHETTY Doctor : Dr. PRAVEEN KUMAR R  
 UHID : AHMYS.0000249024 Registration No. : 66012  
 Age / Gender : 50Yrs 1Mths 30Days / Female Qualification : MBBS, MS (ENT)  
 Consultation Timing : 10:34 AM

Height : 159	Weight : 65.5	BMI :	Waist Circum :
Temp :	Pulse :	Resp :	B.P : 140/80

General Examination /  
Allergies History

Clinical Diagnosis & Management Plan

Came for medical health check

Ears - bilateral TM @

Nose - nasal mucus @

oral cavity in crypts - @

throat @

Heart

Follow up date :

  
 Doctor Signature

**Apollo Clinic**  
 # 23, 1st Floor,  
 Kalidasa Road, Mysore - 02  
 Ph : 0821-4006040/41



Date : 10/26/2024  
 Patient Name : Mrs. MALLIKA P SHETTY Doctor  
 UHID : AHMYS.0000249024 Registration No. : A104102  
 Age / Gender : 50Yrs 1Mths 30Days / Female Qualification : M.Sc. Nutrition and Dietetics  
 Consultation Timing : 10:33 AM **PhD\***

: Nutrition & Dietetics  
 : Miss.MADHURA B P  
 : A104102  
 : M.Sc. Nutrition and Dietetics  
**PhD\***

IBW - 55kg

Height : 159	Weight : 65.5	BMI : 25.9	Waist Circum : 101
Temp :	Pulse :	Resp :	B.P : 140/80

**General Examination / Allergies History**

ESR - 26  
 Total cholesterol - 309  
 Triglycerides - 288  
 Non HDL - 258  
 LDL - 204.57  
 VLDL - 53.52  
 Chol/HDL - 6.07  
 uric acid - 7.50

**Clinical Diagnosis & Management Plan**

Δ<sup>pts</sup> - Grade I Fatty Liver, Left renal calculus  
 → Advised low fat diet with fiber rich food.  
 → Take small frequent meals, do not skip meals.  
 → Include all variety of seasonal fruits, vegetables & green leafy vegetables regularly.  
 → Include nuts like Almonds, walnuts and dry-fruits like dried dates & raisins.  
 → Avoid red meat.  
 → Include seeds like Flaxseed, Pumpkin seed, Sunflower seeds, watermelon seeds & Sesame seed - 1 teaspoon each, dry roasted.  
 → Avoid foods which increases uric acid like deep fried, packed food, processed food, organ meat, sweetened beverage, organ & glandular meat - such as liver, kidney & sweet bread.

Doctor Signature  
**Apollo Clinic**  
 # 23, 1st Floor,  
 Kalidasa Road, Mysore - 02  
 Ph : 0821-4006040/41

Date : 10/26/2024 Department : Obstetrics & Gynaecology  
 Patient Name : Mrs. MALLIKA P SHETTY Doctor : Dr. RASHMI B N  
 UHID : AHMYS.0000249024 Registration No. : 33393  
 Age / Gender : 50Yrs 1Mths 30Days / Female Qualification : MBBS, DGO, DNB (GYNAECOLOGY)  
 Consultation Timing : 10:34 AM

Height : 159	Weight : 65.5	BMI :	Waist Circum :
Temp :	Pulse :	Resp :	B.P : 140/80

General Examination /  
Allergies History

Clinical Diagnosis & Management Plan

ML → 2brrs. Bab - FTN 128  
9ubertomised

MH → irregular mls  
since 7m  
(perimenopausal)

ump → 2018/24  
↓ flow +

slam → non b. left renal calculus.  
or I dath with.

Went & vomes (N).

(mammogram)

slam → 2w simple cysts in upper outer quadrant of rt breast  
small fibroadenoma → lower inner quadrant of rt breast.



mammogram.

Follow up date :

Dr. R.  
Doctor Signature

**Apollo Clinic**  
# 23, 1st Floor,  
Kalidasa Road, Mysore - 02  
Ph : 0821-4005040/4\*

[Ophthal]

Date : 10/26/2024 Department : General Practice  
Patient Name : Mrs. MALLIKA P SHETTY Doctor : Dr.SUJATHA T R  
UHID : AHMYS.0000249024 Registration No. : 69649  
Age / Gender : 50Yrs 1Mths 30Days / Female Qualification : MBBS, PGDMCH  
Consulation Timing : 10:33 AM

Height : 159	Weight : 65.5	BMI :	Waist Circum :
Temp :	Pulse :	Resp :	B.P : 140/80

General Examination /  
Allergies History

Clinical Diagnosis & Management Plan

Distance  
vision

Near  
vision

Colour  
vision

Un  $\left\{ \begin{array}{l} 6/9 \\ 6/9 \end{array} \right.$  rph  $\left\{ \begin{array}{l} 6/6 \\ 6/6 \end{array} \right.$   
N<sub>10</sub>

Sub =

R = +1.00 Sp

L = +1.25 Sp

Add

= +2.00 Sp (BE)

(CV) = normal

Sub

- need to change the glasses

Follow up date : 26/10/24

Ateeba  
Signature  
Doctor Signature

**Apollo Clinic**  
# 23, 1st Floor,  
Kalldasa Road, Mysore - 02  
Ph : 0821-4006040/41

<b>Patient Name: Mrs. MALLIKA P SHETTY</b>	<b>Date :26.10.2024</b>	<b>Referring Doctor: Dr .Self</b>
<b>Age / Sex: 50Yrs/Female</b>	<b>UHID No: 249024</b>	<b>Location : OP</b>
<b>ULTRASONOGRAPHY- BREAST</b>		

**RIGHT BREAST:** It is normal in echopattern. Few (3-4 in number) well defined circumscribed small round cystic lesions largest measuring ~1.2x 0.6 cm is noted in upper-outer quadrant of right breast at 9/ 10 'o clock position ~5 cm from nipple aerolar complex .No calcifications seen within .No internal vascularity seen

A well defined circumscribed small oval hypoechoic lesion measuring ~1.2x 0.7 cm is noted in lower inner quadrant of right breast at 7 /8 'o clock position ~4.3 cm from nipple aerolar complex .No calcifications seen within .No internal vascularity seen

No e/o calcifications. The skin over the breast is normal. Nipple and areola are normal. The subcutaneous and retro mammary zones are normal.

**LEFT BREAST:** It is normal in echopattern. No e/o focal nodular or mass lesions seen. No e/o calcifications. The skin over the breast is normal. Nipple and areola are normal. The subcutaneous, mammary and retro mammary zones are normal.

No e/o axillary lymphadenopathy.

**IMPRESSION:**

-Few simple cysts are noted in upper outer quadrant of righth breast -BIRADS II

-A well defined circumscribed small oval hypoechoic lesion in lower inner quadrant of right breast-likely small fibroadenoma (BIRADS II)

*Kar*  
**Dr. Karthik H V MDRD , DNB**  
Consultant Radiologist.

**Apollo Health and Lifestyle Limited**

(CIN U85110TG2000PLC115819)

Head Office: 1-10-60-62, Ashoka Raghupathi Chambers, 5th Floor, Begumpet, Hyderabad, Telangana - 500 016  
Ph: No (040) 4904 7777, Fax No: 4904 7744 | Email ID: enquiry@apollohl.com | www.apollohl.com

**APOLLO CLINICS NETWORK KARNATAKA**

Bangalore (Basavanagudi) | Bellandur | Electronic City | Fraser Town | HSR Layout | Indira Nagar | JP Nagar | Kundalahalli | Koramangala | Sarjapur Road | Mysore (VV Mohalla)

Online appointments: www.apolloclinic.com

TO BOOK AN APPOINTMENT

**1860 500 7788**

Patient Name: Mrs. MALLIKA P SHETTY	Date : 26.10.2024	Referring Doctor: Dr. Self
Age / Sex: 50Yrs/Female	UHID No :249024	Location : OP
<b>ULTRASONOGRAPHY- ABDOMEN &amp; PELVIS</b>		

**LIVER:** It is normal in size and is increased in echotexture. No focal lesions seen. IHBR are not dilated. CBD and Portal vein are normal.

**GALL BLADDER:** It is well distended and normal. No calculi seen.

**SPLEEN:** It is normal in size, outline and echopattern. No e/o focal lesions.

**PANCREAS:** It is normal.

**RIGHT KIDNEY:** It measures 9.0cm with parenchymal thickness of 1.1cm. It is normal in size, outline and echotexture. No e/o calculus or hydronephrosis seen.

**LEFT KIDNEY:** It measures 9.0cm with parenchymal thickness of 1.3cm. It is normal in size, outline and echotexture. No e/o hydronephrosis seen. A small hyper dense calculus measuring ~5mm is noted in inter pole calyx of left kidney

**URINARY BLADDER:** It is well distended. The UB wall is normal. No calculi seen.

**UTERUS:** It is anteverted and measures 9.1x4.3x6.5 cm with ET=3.7 mm. It is normal in size, outline and echotexture. No mass lesion. A tiny cystic lesion measuring ~12x 9mm is noted in posterior lip of cervix -nabothian cyst .

**Rt. OVARY:** It measures 2.0x1.6cm. It is normal. No mass lesion seen.

**Lt. OVARY:** It measures 2.3x1.7 cm. It is normal. No mass lesion seen.

**OTHERS:** No e/o free fluid in the abdomen. No e/o lymphadenopathy. No e/o gut wall thickening. No mass lesion seen in the abdomen.

**IMPRESSION:**

- GRADE I FATTY LIVER ,
- NON OBSTRUCTIVE LEFT RENAL CALCULUS

*Karthik*  
Dr. Karthik H V MDRD , DNB  
Consultant Radiologist.

**Apollo Health and Lifestyle Limited**

(CIN U85110TG2000PLC115819)

Regd Office 1 10-60 62, Ashoka Raghupathi Chambers, 5th Floor, Begumpet, Hyderabad, Telangana - 500 016

Ph No 040 4904 7777 Fax No 4904 7744 | Email ID: enquiry@apollohl.com | www.apollohl.com

**APOLLO CLINICS NETWORK KARNATAKA**

Bangalore (Basavanagudi | Bellandur | Electronic City | Fraser Town | MSR Layout | Indira Nagar | JP Nagar | Kundalahalli |

Koramangala | Sarjapur Road) Mysore (VV Mohalla)

Online appointments. www.apolloclinic.com

TO BOOK AN APPOINTMENT

**1860 500 7788**



Patient Name : Mrs. MALLIKA P SHETTY Age : 50Yrs 1Mths 30Days  
UHID : AHMYS.0000249024 OP Visit No. : CMYSOPV130886  
Printed On : 26-10-2024 01:29 PM Advised/Pres Doctor : --  
Department : Radiology Qualification : --  
Referred By : Self Registration No. : --  
Employee Id : 22S30635

**DEPARTMENT OF RADIOLOGY**

Lung fields are clear.

Cardio thoracic ratio is normal.

Apices, costo and cardio phrenic angles are free.

Cardio vascular shadow and hila show no abnormal feature.

Bony thorax shows no significant abnormality.

Domes of diaphragm are well delineated.

**IMPRESSION: NORMAL STUDY .**

---End Of The Report---



Dr.CHETAN HOLEPPAGOL  
MBBS, DNB(RADIO DIAGNOSIS)

90037

Radiology

Patient's Name : Mrs. MALLIKA P SHETTY	Age & sex : 50Yrs /Female
Date : 26.10.2024	UHID No :249024


**2D ECHOCARDIOGRAPHY STUDY**

**Impression:**

- Normal chamber volumes
- Normal left ventricular systolic function. EF 61%
- LV diastolic dysfunction
- No regional wall motion abnormality
- Normal valves
- No clots. No pericardial effusion

**Findings**

Left Ventricle:	Normal
Right Ventricle	Normal
Left Atrium	Normal
Right Atrium	Normal
Aorta	Normal
Pulmonary Artery	Normal
IAS	Intact
IVS	Intact
Valves	Normal
Pericardium	Normal
Doppler	LV diastolic dysfunction

*f*   
**Dr. C.B. KESHAVAMURTHY MD, DM, DNB**  
**CONSULTANT CARDIOLOGIST**

**Apollo Health and Lifestyle Limited**

(CIN: UB5110TG2000PLC115819)

Regd Office: 1-10-60/62, Ashoka Raghupathi Chambers, 5th Floor, Begumpet, Hyderabad, Telangana - 500 016

Ph: No: 040 4904 7777, Fax No: 4904 7744 | Email ID: enquiry@apollohl.com | www.apollohl.com

**APOLLO CLINICS NETWORK KARNATAKA**

Bangalore (Basavanagudi) | Bellandur | Electronic City | Fraser Town | HSR Layout | Indira Nagar | JP Nagar | Kundalahalli | Koramangala | Sarjapur Road | Mysore (VV Mohalla)

Online appointments: www.apolloclinic.com

TO BOOK AN APPOINTMENT

 **1860 500 7788**

Patient's Name : Mrs. MALLIKA P SHETTY	Age & sex : 50Yrs /Female
Date : 26.10.2024	UHID No :249024

Measurements

AO : 2.58 cm  
LA : 2.50 cm

RV : 1.81 cm  
LVIDd : 4.19 cm  
LVIDs : 2.83 cm  
IVSd : 1.02 cm  
IVSs : 1.24 cm  
PWd : 1.02 cm  
PWs : 1.33 cm  
EF : 61.0 %  
FS : 32.0 %

Doppler

MV	TV	AV	PV
E: 0.48 m/s	E 0.48 m/s	V max 1.33 m/s	V max 0.96 m/s
A: 0.75 m/s	A 0.42 m/s		
MR Nil	TR Nil	AR Nil	PR Nil

*[Signature]*

**Dr. C.B. KESHAVAMURTHY MD, DM, DNB**  
**CONSULTANT CARDIOLOGIST**

**Apollo Health and Lifestyle Limited**

ICIN U85110TG2000PLC115819)  
Regd Office: 110-60/62, Ashoka Raghupathi Chambers, 5th Floor, Begumpet, Hyderabad, Telangana - 500 016  
Ph. No: (040) 4904 7777, Fax No: 4904 7744 | Email ID: enquiry@apollohl.com | www.apollohl.com

**APOLLO CLINICS NETWORK KARNATAKA**

Bangalore (Basavanagudi) | Bellandur | Electronic City | Fraser Town | HSR Layout | Indira Nagar | JP Nagar | Kundalahalli |  
Koramangala | Sarjapur Road | Mysore (VV Mohalla)

Online appointments: www.apolloclinic.com

TO BOOK AN APPOINTMENT

**1860 500 7788**

AGE: 50  
 Measurement Results: 80 ms  
 QRS : 346 / 427 ms  
 QT/QTcB : 148 ms  
 PR : 108 ms  
 P : 660 ms  
 RR/PP : 658 / 45 degrees  
 P/QRS/T : 70 / 40 / 32 ms  
 QT/QTcBD : 26 / 32 ms  
 Sokolow : 13 mV  
 NK



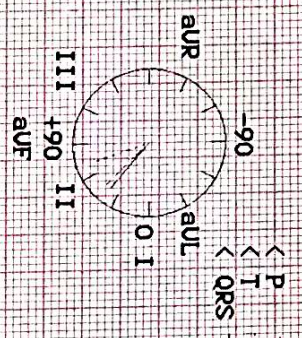

Interpretation:

**Apollo Clinic**  
 # 23, 1st Floor,  
 Kallidasa Road, Mysore - 02  
 Ph: 0821-4006040/41

Unconfirmed report.

