



Medicover Hospitals

VENKOJIPALAM VISAKHAPATNAM - 530017
ANDHRA PRADESH - INDIA
PHONE NO : 0891-6829999

Dr. RAKESH P
MD
GENERAL PHYSICIAN

NAME: K. GANESH AGE 36 / M

WT: 70kg's

HT: 170cm's

→ BP: 146/80mmHg

PR: 92 v. min

→ Dyslipidemia

Adv:
fasting lipid profile ✓



MEDICOVER
HOSPITALS

A UNIT OF SAHRUDAYA HEALTHCARE PVT LTD.

MEDICOVER HOSPITALS

VENKOJIPALEM VISAKHAPATNAM -530017
ANDHRA PRADESH -INDIA
PHOppNE NO ; 0891-6829999

Dr. DENTAL CONSULTATION CONSULTANT DENTAL

NAME : K, GANESH

AGE : 36/M

No general checkup.

calculus ++

stains ++

Chronic generalised gingivitis

- Adv oral prophylaxis

Gay



MEDICOVER
HOSPITALS

A UNIT OF SAHRUDAYA HEALTHCARE PVT LTD.

Medicover Hospitals

VENKOJIPALAM VISKHAPATNAM -530017

ANDHRA PRADESH -INDIA

PHONO NO : 0891-6829999

OPHTHALMOLOGIST CONSULTATION

NAME: K. Ganesh AGE: 36/male

DATE: 14/10/24

AR R -0.25-1.00x86°
L -0.25-0.25x108°

SV R 6/12 -0.75x90° 6/6 ✓
L 6/6 -0.25x110° 6/6

NO
contact

low vision / ✓

Dr: Nagesh
Ashtwal

Dr
J
←



MEDICOVER
HOSPITALS

LABORATORY REPORT : HAEMATOLOGY

A UNIT OF SAHRUDAYA HEALTHCARE PVT LTD.

Name	: Mr. KODI GANESH	Age /Sex	: 36Y Y(s)/MALE
Bill Date	: 14-Oct-2024 08:52 AM	UMR No.	: 482410002006
Rec. Dt	: 14-Oct-2024 10:35 AM	Bill No.	: MCB48241007055
Rept. Dt	: 14-Oct-2024 10:58 AM	Result No	: RU4241018324
Ref By	: Dr. ER PHYSICIAN	Sample ID	: MCV484056859
Sample Type	: WHOLE BLOOD		

CBP(COMPLETE BLOOD PICTURE)

<u>Parameters</u>	<u>Result</u>	<u>Reference Range</u>	<u>Units</u>
HEMOGLOBIN <i>Photometric</i>	14.0	13.0 - 17.0 gms/dL	gms/dL
R B C COUNT <i>Electrical Impedance</i>	5.19	4.5 - 5.5 10 ¹² /L	10 ¹² /L
PCV/HCT <i>Calculated</i>	40.5	40 - 50	%
MCV <i>Calculated</i>	78.0 *	83 - 101	fl
MCH <i>Calculated</i>	27.0	27 - 32	pg
MCHC <i>Calculated</i>	34.6	31 - 37	g/dL
RDW(cv)	14.6 *	11.6 - 14.0 %	%
TLC (TOTAL LEUCOCYTE COUNT) <i>Impedance</i>	8.19	4.0 - 11.0	10 ³ /μl
NEUTROPHILS <i>DHSS/Microscopy</i>	57	40 - 80 %	
LYMPHOCYTES <i>DHSS/Microscopy</i>	30	20 - 40 %	

Dr. BANDAVAT SANKAR NAIK
MBBS, MD, PATHOLOGY

Medicover Unit - I

18-1-3, KGH Down, Maharanipecta,
Jagadamba Junction, Visakapantam,
Andhrapradesh - 530 002.
Ph : +91 96526 69351

Medicover Unit - III

Sry. No. 27, Plot No. 05, BRTS Road,
Health City, Arilova, Chinagadili mandal,
Visakhapatnam, Andhrapradesh-530 040.
Ph: +91 08916677888

Medicover - MVP

1-1-83, Sector-6, Venkojipalem,
MVP Colony, Visakapatnam,
Andhrapradesh-530017.
Ph : +91 8886655677



MEDICOVER
HOSPITALS

LABORATORY REPORT : HAEMATOLOGY

A UNIT OF SAHRUDAYA HEALTHCARE PVT LTD.

Name	: Mr. KODI GANESH	Age /Sex	: 36Y Y(s)/MALE
Bill Date	: 14-Oct-2024 08:52 AM	UMR No.	: 482410002006
Rec. Dt	: 14-Oct-2024 10:35 AM	Bill No.	: MCB48241007055
Rept. Dt	: 14-Oct-2024 10:58 AM	Result No	: RU4241018324
Ref By	: Dr. ER PHYSICIAN	Sample ID	: MCV484056859
Sample Type	: WHOLE BLOOD		

MONOCYTES <i>DHSS/Microscopy</i>	08	02 - 10 %	
EOSINOPHILS <i>DHSS/Microscopy</i>	05	00 - 06 %	
BASOPHILS <i>DHSS/Microscopy</i>	00	00 - 01 %	
PLATELET COUNT <i>Electrical Impedance</i>	252	150 - 400 $10^3/\mu\text{L}$	$10^3/\mu\text{L}$

*** End Of Report ***

Dr. BANDAVAT SANKAR NAIK
MBBS, MD, PATHOLOGY

Medicover Unit - I

18-1-3, KGH Down, Maharani-peta,
Jagadamba Junction, Visakapatnam,
Andhrapradesh - 530 002.
Ph : +91 96526 69351

Medicover Unit - III

Sry. No. 27, Plot No. 05, BRTS Road,
Health City, Arilova, Chinagadili mandal,
Visakhapatnam, Andhrapradesh-530 040.
Ph: +91 08916677888

Medicover - MVP

1-1-83, Sector-6, Venkojipalem,
MVP Colony, Visakapatnam,
Andhrapradesh-530017.
Ph : +91 8886655677



MEDICOVER
HOSPITALS

LABORATORY REPORT : HAEMATOLOGY

A UNIT OF SAHRUDAYA HEALTHCARE PVT LTD.

Name	: Mr. KODI GANESH	Age /Sex	: 36Y Y(s)/MALE
Bill Date	: 14-Oct-2024 08:52 AM	UMR No.	: 482410002006
Rec. Dt	: 14-Oct-2024 10:35 AM	Bill No.	: MCB48241007055
Rept. Dt	: 14-Oct-2024 12:01 PM	Result No	: RU4241018313
Ref By	: Dr. ER PHYSICIAN	Sample ID	: MCV484056853
Sample Type	: WHOLE BLOOD		

ESR

<u>Parameters</u>	<u>Result</u>	<u>Reference Range</u>	<u>Units</u>
ESR MODIFIED WESTERGREN'S METHOD	08	0 - 10	mm/1st hour

*** End Of Report ***

Dr. BANDAVAT SANKAR NAIK
MBBS, MD, PATHOLOGY

Medicover Unit - I

18-1-3, KGH Down, Maharanipecta,
Jagadamba Junction, Visakapatnam,
Andhrapradesh - 530 002.
Ph : +91 96526 69351

Medicover Unit - III

Sry. No. 27, Plot No. 05, BRTS Road,
Health City, Arilova, Chinagadili mandal,
Visakhapatnam, Andhrapradesh-530 040.
Ph: +91 08916677888

Medicover - MVP

1-1-83, Sector-6, Venkojipalem,
MVP Colony, Visakapatnam,
Andhrapradesh-530017.
Ph : +91 8886655677



MEDICOVER
HOSPITALS

LABORATORY REPORT : BLOOD BANK

A UNIT OF SAHRUDAYA HEALTHCARE PVT LTD.

Name	: Mr. KODI GANESH	Age /Sex	: 36Y Y(s)/MALE
Bill Date	: 14-Oct-2024 08:52 AM	UMR No.	: 482410002006
Rec. Dt	: 14-Oct-2024 10:35 AM	Bill No.	: MCB48241007055
Rept. Dt	: 14-Oct-2024 11:42 AM	Result No	: RU4241018314
Ref By	: Dr. ER PHYSICIAN	Sample ID	: MCV484056854
Sample Type	: WHOLE BLOOD		

BLOOD GROUPING AND RH

<u>Parameters</u>	<u>Result</u>	<u>Reference Range</u>	<u>Units</u>
BLOOD GROUP <i>Automated microcolumn gel method</i>	"O"		
RH TYPE	POSITIVE		

INTERPRETATION

1. If Rh is Du positive it is best considered as Rh negative as recipient and Rh positive as donor. Proper Cross matching is recommended before transfusion.
2. In case of forward and reverse grouping discrepancy, clinical correlation and repeat sample analysis is recommended.
3. For Infants below 6 months only forward grouping is performed.
4. A sub-grouping is recommended after the age of 6 months.

*** End Of Report ***

Dr. BANDAVAT SANKAR NAIK
MBBS, MD, PATHOLOGY

Medicover Unit - I

18-1-3, KGH Down, Maharanipeta,
Jagadamba Junction, Visakapatnam,
Andhrapradesh - 530 002.
Ph : +91 96526 69351

Medicover Unit - III

Sry. No. 27, Plot No. 05, BRTS Road,
Health City, Arilova, Chinagadili mandal,
Visakhapatnam, Andhrapradesh-530 040.
Ph: +91 08916677888

Medicover - MVP

1-1-83, Sector-6, Venkojipalem,
MVP Colony, Visakapatnam,
Andhrapradesh-530017.
Ph : +91 8886655677



MEDICOVER
HOSPITALS

LABORATORY REPORT : CLINICAL PATHOLOGY

A UNIT OF SAHRUDAYA HEALTHCARE PVT LTD.

Name	: Mr. KODI GANESH	Age /Sex	: 36Y Y(s)/MALE
Bill Date	: 14-Oct-2024 08:52 AM	UMR No.	: 482410002006
Rec. Dt	: 14-Oct-2024 10:35 AM	Bill No.	: MCB48241007055
Rept. Dt	: 14-Oct-2024 11:58 AM	Result No	: RU4241018315
Ref By	: Dr. ER PHYSICIAN	Sample ID	: MCV484056855
Sample Type	: URINE		

CUE(COMPLETE URINE EXAMINATION)

<u>Parameters</u>	<u>Result</u>	<u>Reference Range</u>	<u>Units</u>
SPECIFIC GRAVITY	1.010	1.000 - 1.030	
PH	6.0	5.0 - 8.0	
PROTEIN	NIL	NIL (<15 mg/dL)	
GLUCOSE	NIL	NIL (<25 mg/dL)	
UROBILINOGEN	NIL	NIL	
KETONE	NIL	NIL (<5 mg/dL)	
BLOOD	NIL		
BILIRUBIN	NIL	NIL (<0.5 mg/dL)	
NITRITE	NIL	NEGATIVE	
LEUCOCYTES	NIL		

Dr. BANDAVAT SANKAR NAIK
MBBS, MD, PATHOLOGY

Medicover Unit - I

18-1-3, KGH Down, Maharanipecta,
Jagadamba Junction, Visakapatnam,
Andhrapradesh - 530 002.
Ph : +91 96526 69351

Medicover Unit - III

Sry. No. 27, Plot No. 05, BRTS Road,
Health City, Arilova, Chinagadili mandal,
Visakhapatnam, Andhrapradesh-530 040.
Ph: +91 08916677888

Medicover - MVP

1-1-83, Sector-6, Venkoojipalem,
MVP Colony, Visakapatnam,
Andhrapradesh-530017.
Ph : +91 8886655677



MEDICOVER
HOSPITALS

LABORATORY REPORT : CLINICAL PATHOLOGY

A UNIT OF SAHRUDAYA HEALTHCARE PVT LTD.

Name	: Mr. KODI GANESH	Age /Sex	: 36Y Y(s)/MALE
Bill Date	: 14-Oct-2024 08:52 AM	UMR No.	: 482410002006
Rec. Dt	: 14-Oct-2024 10:35 AM	Bill No.	: MCB48241007055
Rept. Dt	: 14-Oct-2024 11:58 AM	Result No	: RU4241018315
Ref By	: Dr. ER PHYSICIAN	Sample ID	: MCV484056855
Sample Type	: URINE		

MICROSCOPIC EXAMINATION

PUS CELLS	2-4	0 - 5 /hpf	
EPITHELIAL CELLS	1-2	0 - 5	hpf
RBC	NIL	0 - 5 /hpf	
CASTS	NIL	NIL	
CRYSTALS	NIL	NIL	

*** End Of Report ***

Dr. BANDA VAT SANKAR NAIK
MBBS, MD, PATHOLOGY

Medicover Unit - I

18-1-3, KGH Down, Maharani-peta,
Jagadamba Junction, Visakapantam,
Andhrapradesh - 530 002.
Ph : +91 96526 69351

Medicover Unit - III

Sry. No. 27, Plot No. 05, BRTS Road,
Health City, Arilova, Chinagadili mandal,
Visakhapatnam, Andhrapradesh-530 040.
Ph: +91 08916677888

Medicover - MVP

1-1-83, Sector-6, Venkojipalem,
MVP Colony, Visakapatnam,
Andhrapradesh-530017.
Ph : +91 8886655677



MEDICOVER
HOSPITALS

LABORATORY REPORT : BIOCHEMISTRY

A UNIT OF SAHRUDAYA HEALTHCARE PVT LTD.

Name	: Mr. KODI GANESH	Age /Sex	: 36Y Y(s)/MALE
Bill Date	: 14-Oct-2024 08:52 AM	UMR No.	: 482410002006
Rec. Dt	: 14-Oct-2024 11:23 AM	Bill No.	: MCB48241007055
Rept. Dt	: 14-Oct-2024 11:30 AM	Result No	: RU4241018316
Ref By	: Dr. ER PHYSICIAN	Sample ID	: MCV484056856
Sample Type	: SERUM		

SERUM URIC ACID

<u>Parameters</u>	<u>Result</u>	<u>Reference Range</u>	<u>Units</u>
SERUM URIC ACID <small>uricase</small>	6.6	3.4-7.0	mg/dL

*** End Of Report ***

DR. MOHAMMAD SIMI IQBAL
M.B.B.S, M.D CONSULTANT BIOCHEMIST

Medicover Unit - I

18-1-3, KGH Down, Maharanipecta,
Jagadamba Junction, Visakapantam,
Andhrapradesh - 530 002.
Ph : +91 96526 69351

Medicover Unit - III

Sry. No. 27, Plot No. 05, BRTS Road,
Health City, Arilova, Chinagadili mandal,
Visakhapatnam, Andhrapradesh-530 040.
Ph: +91 08916677888

Medicover - MVP

1-1-83, Sector-6, Venkojipalem,
MVP Colony, Visakapatnam,
Andhrapradesh-530017.
Ph : +91 8886655677



MEDICOVER
HOSPITALS

LABORATORY REPORT : BIOCHEMISTRY

A UNIT OF SAHRUDAYA HEALTHCARE PVT LTD.

Name	: Mr. KODI GANESH	Age /Sex	: 36Y Y(S)/MALE
Bill Date	: 14-Oct-2024 08:52 AM	UMR No.	: 482410002006
Rec. Dt	: 14-Oct-2024 11:23 AM	Bill No.	: MCB48241007055
Rept. Dt	: 14-Oct-2024 11:33 AM	Result No	: RU4241018317
Ref By	: Dr. ER PHYSICIAN	Sample ID	: MCV484056856
Sample Type	: SERUM		

LFT(LIVER FUNCTION TEST)

Parameters	Result	Reference Range	Units
TOTAL BILIRUBIN <i>DIAZO</i>	0.3	<1.2	mg/dL
DIRECT BILIRUBIN <i>DIAZO</i>	0.1	<=0.20	mg/dL
INDIRECT BILIRUBIN <i>CALCULATION</i>	0.2	<=1.0	mg/dL
SGPT (ALT) <i>UV without P5P</i>	27	<=41	U/L
SGOT (AST) <i>UV without P5P</i>	18	<=40	U/L
ALKALINE PHOSPHATASE (ALP) <i>PNPP, AMP Buffer - IFCC Ref.</i>	66	40-129 U/L	U/L
TOTAL PROTEINS <i>Biuret method</i>	8.1 *	6.0 - 8.0 g/dL	g/dL
SERUM ALBUMIN <i>Bromcresol Green (BCG)</i>	4.5	3.5 - 5.2 g/dL	g/dL

*** End Of Report ***

DR. MOHAMMAD SIMI IQBAL
M.B.B.S. M.D CONSULTANT BIOCHEMIST



MEDICOVER HOSPITALS

LABORATORY REPORT : BIOCHEMISTRY

A UNIT OF SAHJADAYA HEALTHCARE PVT LTD.

Name	: Mr. KODI GANESH	Age /Sex	: 36 Y (S)/MALE
Bill Date	: 14-Oct-2024 08:52 AM	UMR No.	: 482410002006
Rec. Dt	: 14-Oct-2024 11:23 AM	Bill No.	: MCB48241007055
Rept. Dt	: 14-Oct-2024 11:30 AM	Result No	: RU4241018318
Ref By	: Dr. ER PHYSICIAN	Sample ID	: MCV484056856
Sample Type	: SERUM		

T3,T4 AND TSH

Parameters	Result	Reference Range	Units
T3 ECLIA	1.36	0.8 - 2.0	ng/mL
T4 ECLIA	7.87	5.1 - 14.1	ug/dL
TSH(THYROID STIMULATING HORMONE) ECLIA	2.38	0.270 - 4.20	uIU/mL

*** End Of Report ***

DR. MOHAMMAD SIMI IQBAL

DR. MOHAMMAD SIMI IQBAL

M.B.B.S, M.D CONSULTANT BIOCHEMIST

Medicover Unit - I

18-1-3, KGH Down, Maharanieta,
Jagadamba Junction, Visakapatnam,
Andhrapradesh - 530 002.
Ph : +91 96526 69351

Medicover Unit - III

Sry. No. 27, Plot No. 05, BRTS Road,
Health City, Arilova, Chinagadili mandal,
Visakhapatnam, Andhrapradesh-530 040.
Ph: +91 08916677888

Medicover - MVP

1-1-83, Sector-6, Venkojipalem,
MVP Colony, Visakapatnam,
Andhrapradesh-530017.
Ph : +91 8886655677



MEDICOVER HOSPITALS

LABORATORY REPORT : BIOCHEMISTRY

A UNIT OF SAHJADAYA HEALTHCARE PVT LTD.

Name	: Mr. KODI GANESH	Age /Sex	: 36Y Y(S)/MALE
Bill Date	: 14-Oct-2024 08:52 AM	UMR No.	: 482410002006
Rec. Dt	: 14-Oct-2024 11:23 AM	Bill No.	: MCB48241007055
Rept. Dt	: 14-Oct-2024 11:30 AM	Result No	: RU4241018319
Ref By	: Dr. ER PHYSICIAN	Sample ID	: MCV484056856
Sample Type	: SERUM		

SERUM CREATININE

<u>Parameters</u>	<u>Result</u>	<u>Reference Range</u>	<u>Units</u>
CREATININE <i>Jaffe</i>	0.9	0.7 - 1.2	mg/dL

*** End Of Report ***

DR. MOHAMMAD SIMI IQBAL
M.B.B.S, M.D CONSULTANT BIOCHEMIST

Medicover Unit - I
18-1-3, KGH Down, Maharanipecta,
Jagadamba Junction, Visakapatnam,
Andhrapradesh - 530 002.
Ph: +91 96526 69351

Medicover Unit - III
Sry. No. 27, Plot No. 05, BRTS Road,
Health City, Arilova, Chinagadili mandal,
Visakhapatnam, Andhrapradesh-530 040.
Ph: +91 08916677888

Medicover - MVP
1-1-83, Sector-6, Venkojipalem,
MVP Colony, Visakapatnam,
Andhrapradesh-530017.
Ph: +91 8886655677



MEDICOVER
HOSPITALS

LABORATORY REPORT : BIOCHEMISTRY

A UNIT OF SAHRUDAYA HEALTHCARE PVT LTD.

Name	: Mr. KODI GANESH	Age /Sex	: 36Y Y(s)/MALE
Bill Date	: 14-Oct-2024 08:52 AM	UMR No.	: 482410002006
Rec. Dt	: 14-Oct-2024 11:23 AM	Bill No.	: MCB48241007055
Rept. Dt	: 14-Oct-2024 11:30 AM	Result No	: RU4241018320
Ref By	: Dr. ER PHYSICIAN	Sample ID	: MCV484056856
Sample Type	: SERUM		

BUN(BLOOD UREA NITROGEN)

Parameters	Result	Reference Range	Units
BLOOD UREA <i>Urease kinetic</i>	24	16.6 - 48.5	mg/dL

*** End Of Report ***

DR.MOHAMMAD SIMI IQBAL
M.B.B.S, M.D CONSULTANT BIOCHEMIST

Medicover Unit - I

18-1-3, KGH Down, Maharanipecta,
Jagadamba Junction, Visakapantam,
Andhrapradesh - 530 002.
Ph: +91 96526 69351

Medicover Unit - III

Sry. No. 27, Plot No. 05, BRTS Road,
Health City, Arilova, Chinagadili mandal,
Visakhapatnam, Andhrapradesh-530 040.
Ph: +91 08916677888

Medicover - MVP

1-1-83, Sector-6, Venkojipalem,
MVP Colony, Visakapatnam,
Andhrapradesh-530017.
Ph: +91 8886655677



MEDICOVER HOSPITALS

LABORATORY REPORT : BIOCHEMISTRY

A UNIT OF SAHABUDAYA HEALTHCARE PVT LTD.

Name : Mr. KODI GANESH
Bill Date : 14-Oct-2024 08:52 AM
Rec. Dt : 14-Oct-2024 11:23 AM
Rept. Dt : 14-Oct-2024 11:33 AM
Ref By : Dr. ER PHYSICIAN
Sample Type : SERUM

Age /Sex : 36Y Y(S)/MALE
UMR No. : 482410002006
Bill No. : MCB48241007055
Result No : RU4241018321
Sample ID : MCV484056857

HBA1C (GLYCOSYLATED HAEMOGLOBIN)

Parameters

HBA1C
HPLC

Result

5.6

Reference Range

" Normal : $\leq 5.6\%$
Pre diabetic : $5.7\% - 6.4\%$
Diabetic : $\geq 6.5\%$

Units

*** End Of Report ***

DR. MOHAMMAD SIMI IQBAL

M.B.B.S, M.D CONSULTANT BIOCHEMIST

Medicover Unit - I

18-1-3, KGH Down, Maharanipecta,
Jagadamba Junction, Visakapatnam,
Andhrapradesh - 530 002.
Ph : +91 96526 69351

Medicover Unit - III

Sry, No. 27, Plot No. 05, BRTS Road,
Health City, Arilova, Chinagadili mandal,
Visakhapatnam, Andhrapradesh-530 040.
Ph: +91 08916677888

Medicover - MVP

1-1-83, Sector-6, Venkojipalem,
MVP Colony, Visakapatnam,
Andhrapradesh-530017.
Ph : +91 8886655677



MEDICOVER HOSPITALS

LABORATORY REPORT : BIOCHEMISTRY

A UNIT OF SAHRUDAYA HEALTHCARE PVT LTD.

Name	: Mr. KODI GANESH	Age /Sex	: 36Y Y(s)/MALE
Bill Date	: 14-Oct-2024 08:52 AM	UMR No.	: 482410002006
Rec. Dt	: 14-Oct-2024 11:23 AM	Bill No.	: MCB48241007055
Rept. Dt	: 14-Oct-2024 11:34 AM	Result No	: RU4241018322
Ref By	: Dr. ER PHYSICIAN	Sample ID	: MCV484056856
Sample Type	: SERUM		

LIPID PROFILE

Parameters	Result	Reference Range	Units
TOTAL CHOLESTEROL <i>Enzymatic colorimetric</i>	240 *	Desirable :: < 200 mg/dL Borderline High :: 200 - 239 mg/dL High risk : > 240 mg/dL	mg/dL
HDL CHOLESTEROL <i>Homogeneous enzymatic colorimetric</i>	33	Low :: < 40 mg/dL High :: > 60 mg/dL	mg/dL
LDL CHOLESTEROL <i>Direct-Enzymatic colorimetric</i>	146 *	Very High : - > 190 mg/dL Optimal : - < 100 mg/dL Near Optimal : 100 - 129 mg/dL High : 160 - 189 mg/dL Borderline High: 130-159 mg/dl	mg/dL
VLDL <i>Calculation</i>	62 *	2 - 30 mg/dL	mg/dL
SERUM TRYGLYCERIDES <i>Enzymatic colorimetric</i>	308 *	< 150 mg/dL Borderline High : 150 - 199 mg/dL High : 200 - 499 mg/dL	mg/dL
CHO/HDL RATIO <i>Calculation</i>	7.27 *	Normal : - < 3.5 High Risk : - > 5.0	
LDL/HDL RATIO	4.42		

*** End Of Report ***

DR. MOHAMMAD SIMI IQBAL
M.B.B.S, M.D CONSULTANT BIOCHEMIST

Medicover Unit - I

18-1-3, KGH Down, Maharanipecta,
Jagadamba Junction, Visakapatnam,
Andhrapradesh - 530 002.
Ph : +91 96526 69351

Medicover Unit - III

Sry. No. 27, Plot No. 05, BRTS Road,
Health City, Arilova, Chinagadili mandal,
Visakhapatnam, Andhrapradesh-530 040.
Ph: +91 08916677888

Medicover - MVP

1-1-83, Sector-6, Venkajipalem,
MVP Colony, Visakapatnam,
Andhrapradesh-530017.
Ph : +91 8886655677



MEDICOVER
HOSPITALS

LABORATORY REPORT : BIOCHEMISTRY

A UNIT OF SAHARJUDAYA HEALTHCARE PVT LTD.

Name	: Mr. KODI GANESH	Age /Sex	: 36Y Y(S)/MALE
Bill Date	: 14-Oct-2024 08:52 AM	UMR No.	: 482410002006
Rec. Dt	: 14-Oct-2024 11:23 AM	Bill No.	: MCB48241007055
Rept. Dt	: 14-Oct-2024 11:34 AM	Result No	: RU4241018323
Ref By	: Dr. ER PHYSICIAN	Sample ID	: MCV484056858
Sample Type	: PLASMA		

FBS (FASTING BLOOD GLUCOSE WITH URINE GLUCOSE)

Parameters	Result	Reference Range	Units
FASTING BLOOD GLUCOSE <i>Hexokinase</i>	96	Normal Range : 70 - 99 Impaired Glucose tolerance : 100 -125 Diabetes Mellitus : >=126	mg/dL

*** End Of Report ***

DR. MOHAMMAD SIMI IQBAL
M.B.B.S, M.D CONSULTANT BIOCHEMIST

Medicover Unit - I

18-1-3, KGH Down, Maharanipecta,
Jagadamba Junction, Visakapantam,
Andhrapradesh - 530 002.
Ph : +91 96526 69351

Medicover Unit - III

Sry. No. 27, Plot No. 05, BRTS Road,
Health City, Arilova, Chinagadili mandal,
Visakhapatnam, Andhrapradesh-530 040.
Ph: +91 08916677888

Medicover - MVP

1-1-83, Sector-6, Venkobjipalem,
MVP Colony, Visakapatnam,
Andhrapradesh-530017.
Ph : +91 8886655677



MEDICOVER HOSPITALS

LABORATORY REPORT : BIOCHEMISTRY

A UNIT OF SAURJAYA HEALTHCARE PVT LTD.

Name	: Mr. KODI GANESH	Age /Sex	: 36 Y (S)/MALE
Bill Date	: 14-Oct-2024 08 52 AM	UMR No.	: 482410002006
Rec. Dt	: 14-Oct-2024 11:23 AM	Bill No.	: MCB48241007055
Rept. Dt	: 14-Oct-2024 12:40 PM	Result No	: RU4241018532
Ref By	: Dr. ER PHYSICIAN	Sample ID	: MCV484056986
Sample Type	: PLASMA		

PLBS (POST LUNCH BLOOD SUGAR WITH URINE SUGAR)

<u>Parameters</u>	<u>Result</u>	<u>Reference Range</u>	<u>Units</u>
URINE SUGAR	118		

*** End Of Report ***

M.M. Simi Iqbal
DR. MOHAMMAD SIMI IQBAL
M.B.B.S. M.D CONSULTANT BIOCHEMIST

Medicover Unit - I

18-1-3, KGH Down, Maharanipecta,
Jagadamba Junction, Visakapatnam,
Andhrapradesh - 530 002.
Ph : +91 96526 69351

Medicover Unit - III

Sry. No. 27, Plot No. 05, BRTS Road,
Health City, Arilova, Chinagadili mandal,
Visakhapatnam, Andhrapradesh-530 040.
Ph: +91 08916677888

Medicover - MVP

1-1-83, Sector-6, Venkojipalem,
MVP Colony, Visakapatnam,
Andhrapradesh-530017.
Ph : +91 8886655677



A UNIT OF SAHIRUDAYA HEALTHCARE PVT.LTD.

Patient ID:	482410002006	Patient Name:	K GANESH
Age:	36 Years	Sex:	M
Accession Number:		Modality:	DX
Referring Physician:		Study:	CHEST
Study Date:	14-Oct-2024		

X-RAY CHEST - PA VIEW

Findings :

Trachea central and appears normal.

• Aortic silhouette appears normal.

Both hila appear normal.

Visualised both lung fields clear.

Both costophrenic angles clear.

Visualised bony thorax and soft tissues appear normal.

IMPRESSION:

* No significant abnormality detected .


Dr. V. VULAPU CHENNAKRISHNA RAO, .
MBBS, DNB
CONSULTANT RADIOLOGIST

Date: 14-Oct-2024 11:57:42



Name : Mr. KODI GANESH

Age/Sex : 036Y/MALE

Bill Date : 14-Oct-2024 08:52 AM

UMR No : 482410002006

Rec. Dt : 14-Oct-2024 10:15 AM

Bill No : HC482410000412_8

Rept Dt : --

Result No : HC482410000412_8

Ref By : Dr. ER PHYSICIAN

Ref Unit : --

Cardiology 2D Echo With Colour Doppler

MITRAL VALVE : NORMAL

AORTIC VALVE : NORMAL

MITRAL CUSPID VALVE : NORMAL

RIGHT ATRIUM : NORMAL

RIGHT VENTRICULAR : NORMAL

LEFT ATRIUM : 3.0 CM

LEFT VENTRICULAR : NO RWMA

LVIDD : 4.3 CM IVSD: 1.0 CM EF = 61%

LVVIDS : 2.8 CM PWD: 1.0 CM

IAS : INTACT

IVS : INTACT

AORTA : 2.8 CM

PULMONARY ARTERY : NORMAL

A UNIT OF SAHRUDAYA HEALTHCARE PVT LTD.



Name : Mr. KODI GANESH

Age/Sex : 036Y/MALE

Bill Date : 14-Oct-2024 08:52 AM

UMR No : 482410002006

Rec. Dt : 14-Oct-2024 10:15 AM

Bill No : HC482410000412_8

Rept Dt : --

Result No : HC482410000412_8

Ref By : Dr. ER PHYSICIAN

Ref Unit : --



PERICARDIUM : NORMAL

PERICARDIU MASS : NORMAL

IVC/SVC/CS : NORMAL

PULMONARY VEINES : NORMAL

COLOUR FLOW MAPPING & DOPPLER

MITRAL : E>A

AORTIC : 1.2 m/sec

PULMONARY : 0.9 m/sec

TRICUSPID VALVE :

FINAL IMPRESSION:

NO RWMA OF LV

NORMAL LV/RV SYSTOLIC FUNCTION

NORMAL CARDIAC VALVES

NORMAL CARDIAC CHAMBERS

A UNIT OF SAHRUDAYA HEALTHCARE PVT LTD.

Medicover Unit - I

18-1-3, KGH Down, Maharanipeta,
Jagadamba Junction, Visakhapatnam,
Andhrapradesh - 530 002.
Ph: +91 96526 69351

Medicover Unit - III

Sry. No. 27, Plot No. 05, BRTS Road,
Health City, Arilova, Chinnagadili Mandal,
Visakhapatnam, Andhrapradesh - 530 040.
Ph: +91 0891-6677888

Medicover - MVP

1-1-83, Sector-6, Venkojipalem,
MVP Colony, Visakhapatnam,
Andhrapradesh-530017.
Ph: +91 8886655677



Name : Mr. KODI GANESH

Age/Sex : 036Y/MALE

Bill Date : 14-Oct-2024 08:52 AM

UMR No : 482410002006

Rec. Dt : 14-Oct-2024 10:15 AM

Bill No : HC482410000412_8

Rept Dt : --

Result No : HC482410000412_8

Ref By : Dr. ER PHYSICIAN

Ref Unit : --

NO MR, NO AR, NO TR,NO PAH

NO PERICARDIAL EFFUSION

DR.ASHWIN KUMAR PANDA DNB., MD.

CONSULTANT CARDIOLOGIST

A UNIT OF SAHRUDAYA HEALTHCARE PVT LTD.

Medicover Unit - I

18-1-3, KGH Down, Maharanieta,
Jagadamba Junction, Visakhapatnam,
Andhrapradesh - 530 002.
Ph: +91 96526 69351

Medicover Unit - III

Sry. No. 27, Plot No. 05, BRTS Road,
Health City, Arilova, Chinnagadili Mandal,
Visakhapatnam, Andhrapradesh - 530 040.
Ph: +91 0891-6677888

Medicover - MVP

1-1-83, Sector-6, Venkojipalem,
MVP Colony, Visakhapatnam,
Andhrapradesh-530017.
Ph: +91 8886655677



Patient ID:	482410002006	Patient Name:	K GANESH
Age:	36	Sex:	M
Accession Number:		Modality:	US
Referring Physician:		Study:	USG ABDOMEN
Study Date:	14-Oct-2024	Study Time:	

USG ABDOMEN (MALE)

Findings:

Liver:
Measuring 15.3 cm. Mildly enlarged in size with normal homogeneous echotexture. There is no evidence of IHBR/EHBR dilatation seen. The portal, hepatic vessels are normal. No S.O.L. noted.

Gall bladder:
Normal in volume and wall thickness. No evidence of intraluminal calculi/ masses seen. C.B.D appears normal with no intraluminal mass/ calculi.

Pancreas:
Head, Body & Tail are identified with normal echopattern & smooth outlines. The pancreatic duct system appears normal. The peri pancreatic fat planes are well preserved.

Spleen:
Normal in size (10.7 cm) with homogenous echotexture.

Right kidney:
Measuring 9.8 cm. Normal in size and echopattern.
Cortico-Medullary differentiation is normal.
No evidence of mass / calculi / hydronephrosis seen.

Left kidney:
Measuring 9.2 cm. Normal in size and echopattern.
Cortico-Medullary differentiation is normal
No evidence of mass / calculi / hydronephrosis seen.

Urinary bladder:
Distended. Wall thickness is normal.
No intraluminal mass / calculi noted.

Prostate:
Normal in size and echopattern.
No evidence of ascites/ pleural effusion seen.
No detectable bowel pathology seen.



Impression:

*** Mild hepatomegaly.**



Dr. VENKATA SUMAN KUNA, MBBS, M.D.,
PDCC(MSK)
CONSULTANT RADIOLOGIST

Date: 14-Oct-2024 10:14:38

Medicover Unit - I

18-1-3, KGH Down, Maharanipeta,
Jagadamba Junction, Visakhapatnam,
Andhrapradesh - 530 002.
Ph: +91 96526 69351

Medicover Unit - III

Sry. No. 27, Plot No. 05, BRTS Road,
Health City, Arilova, Chinnagadili Mandal,
Visakhapatnam, Andhrapradesh - 530 040.
Ph: +91 0891-6677888

Medicover - MVP

1-1-83, Sector-6, Venkojipalem,
MVP Colony, Visakhapatnam,
Andhrapradesh-530017.
Ph: +91 8886655677

kodi ganesh
Male

14/10/2024 08:50:39
MEDCOVER HOSPITALS MVP VZAG

36 Years

WELLNESS

Rate 86 . SINUS RHYTHM normal P axis, V-rate 50- 99
PROBABLE LEFT ATRIAL ABNORMALITY P >50ms, <-0.10mV V1

PR 168
QRS 80
QT 364
QTc 436
--AXIS--
P 59
QRS -4
T 48
12 Lead; Standard Placement

- BORDERLINE ECG -

Unconfirmed Diagnosis

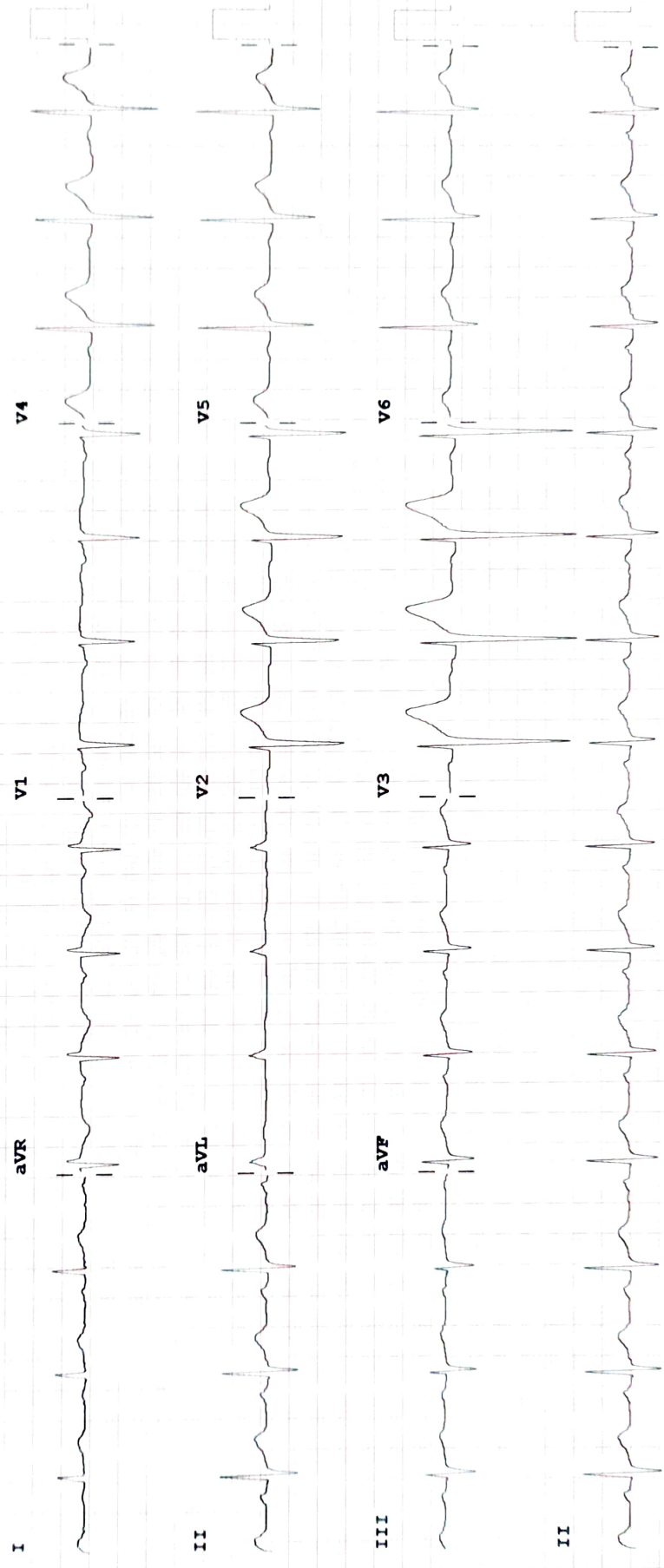

Device:

Speed: 25 mm/sec

Limb: 10 mm/mV

Chest: 10.0 mm/mV

F 50~ 0.50- 40 Hz W

PH090A CL