

LETTER OF APPROVAL / RECOMMENDATION

To,

The Coordinator,
Mediwheel (Arcofemi Healthcare Limited)
Helpline number: 011- 41195959

Dear Sir / Madam,

Sub: Annual Health Checkup for the employees of Bank of Baroda

This is to inform you that the following employee wishes to avail the facility of Cashless Annual Health Checkup provided by you in terms of our agreement.

PARTICULARS	EMPLOYEE DETAILS
NAME	MR. PRAJAPATI M S
EC NO.	155521
DESIGNATION	JOINT MANAGER
PLACE OF WORK	MEDHASAN
BIRTHDATE	17-06-1964
PROPOSED DATE OF HEALTH CHECKUP	26-02-2022
BOOKING REFERENCE NO.	21M155521100012034E

This letter of approval / recommendation is valid if submitted along with copy of the Bank of Baroda employee id card. This approval is valid from **19-02-2022** till **31-03-2022** The list of medical tests to be conducted is provided in the annexure to this letter. Please note that the said health checkup is a **cashless facility** as per our tie up arrangement. We request you to attend to the health checkup requirement of our employee and accord your top priority and best resources in this regard. The EC Number and the booking reference number as given in the above table shall be mentioned in the invoice, invariably.

We solicit your co-operation in this regard.

Yours faithfully,

Sd/-

Chief General Manager
HRM Department
Bank of Baroda



(Note: This is a computer-generated letter. No Signature required. For any clarification, please contact Mediwheel (Arcofemi Healthcare Limited))





भारत सरकार

Unique Identification Authority of India
Government of India

नोंधणीनी ओळख / Enrollment No 1081/15303/50520

To,
प्रजापति महेशकुमार शंकरलाल
Prajapati Maheshkumar Shankarlal
S/O: Prajapati Shankarlal Maganlal
20
21/09/2013
sanskardham society
near nalanda-2-modasa modasa
Modasa
Modas Modasa Sabarkantha
Gujarat 383315
9428555412

Ref: 224 / 281 / 216607 / 216678 / P



SH342653284FT

तमारे आधार नंबर / Your Aadhaar No. :

3507 6429 3987

आधार - सामान्य माणसनी अधिकार

Dr. Jindan M. Shah
DNB (Medicine) FCCS (USA)
Reg. No. G-20693



भारत सरकार
Government of India



प्रजापति महेशकुमार शंकरलाल
Prajapati Maheshkumar Shankarlal
जन्म तारीख / DOB : 17/06/1964
पुरुष / Male



3507 6429 3987

आधार - सामान्य माणसनी अधिकार

Handwritten signature
9428555412
Age: 57 Yrs

Patient's name : MAHESHKUMAR PRAJAPATI	Age/Sex : 57 Years/Male
Referred by : Self	Reg. No : 7738
Date : 12/03/2022	Mobile : 9428555412
Patient's Id : MP602	Ref ID. :

Fitness Certificate

GENERAL EXAMINATION

Height (cms) : 173

Weight (kgs) : 93.6

Blood Pressure : 110/70 mmHg

Pulse :57 /Min

No Clubbing/Cynosis/Pallor/Pedel Oedem

Systemic Examination:

Cardio vascular System - S1,S2 Normal, No Murmur

Respiratory system - AEBE

Central Nervous System - No FND

Abdomen - Soft, Non Tender, No Organomegaly

End of Report

This is an electronically authenticated report.
Note:((LL-Very Low, L-Low, HH-Very High)

Approved On : 12/03/2022 5:03:00 PM
Generated On : 12/03/2022 17:34




Dr Jinen M Shah
DNB (Medicine)FCCS (USA)

'B' Block, Mondeal Business Park, Near Gurudwara, Bodakdev, S.G. Highway, Ahmedabad-380054, Gujarat.

Patient's name : MAHESHKUMAR PRAJAPATI
Referred by : Self
Date : 12/03/2022
Patient's Id : MP602

Age/Sex : 57 Years/Male
Reg. No : 7738
Mobile : 9428555412
Ref ID. :

HEMOGRAM REPORT

Performed on 5-Part Fully Auto Hematology Analyzer SIEMENS ADVIA 2120I)

Test	Result	Unit	Biological Reference Interval
Sample Type:	EDTA		
Haemoglobin:	14.5	gm/dL	13.5 - 18.0
Total WBC Count:	5230	/microlitre	4000 - 10500
Platelets Count:	203000	/microlitre	1,50,000 - 4,50,000
Differential Count:			
Neutrophils:	47	%	40-80
Lymphocytes:	35	%	20-40
Eosinophils:	06	%	Upto 6
Monocytes:	12	%	2-10
Basophils:	00	%	<1-2
RBC indices:			
RBC Count:	4.80	*10 ⁶ /microL	4.5 - 5.5
HCT:	43.5	%	40 - 50
MCV:	90.7	fL	83-101
MCH:	30.3	pg	27-32
MCHC:	33.4	%	31.5-34.5
RDW:	16.0	%	11.6 - 14.0
Erythrocytes Sedimentation Rate(ESR): (By AUTO ESR-10, USA)			
ESR 1st Hr:	02	mm	2 - 15 mm in 1Hr.
Thick Smear Preparation:			
Haemoparasite:	Malarial parasites are not seen.		
Peripheral Smear Examination:			
RBCs:	Normocytic & Normochromic.		
Platelet:	Platelet adequate & normal on smear.		

End of Report

Dr. KEYUR Patel
M.B.DCP

This is an electronically authenticated report.
Note:((LL-Very Low, L-Low, HH-Very High)

Approved On : 12/03/2022 18:40:00
Generated On : 14/03/2022 12:38



'B' Block, Mondeal Business Park, Near Gurudwara, Bodakdev, S.G. Highway, Ahmedabad-380054, Gujarat.

Patient's name : MAHESHKUMAR PRAJAPATI Age/Sex : 57 Years/Male
 Referred by : Self Reg. No : 7738
 Date : 12/03/2022 Mobile : 9428555412
 Patient's Id : MP602 Ref ID. :

LIPID PROFILE

(Performed on Semi Auto Chemistry Analyzer BeneSphera)

Test	Result	Unit	Biological Reference Interval
Sample Type: Fasting Serum			
S.Cholesterol (Oxidase Peroxidase)	270	mg/dL	< 200 Desirable 200-239 Boderline High > 240 High
S.HDLC (Direct) (Phosphotungsstic Acid)	40.8	mg/dL	< 40 Low > 60 High
S.Triglyceride (GPO-POD)	209.8	mg/dL	< 150 mg/dl Normal 150-199 Boderline High 200-499 High > 500 Very High
S.VLDL (Calculated)	41.96	mg/dL	10-40 Normal
S.LDLC (Calculated)	187.24	mg/dL	< 100 Optimal 100-129 Near to above optimal 130-159 Boderline high 160-189 High >190 Very High
S.Cholesterol / HDLC Ratio (Calculated)	6.62		< 4 Normal 4-6 Borderline 6-8 Risklevel > 8 High Risk
S.LDLC / HDLC Ratio (Calculated)	4.59		< 3 Normal 3-4 Borderline 4-6 Risk Level > 6 High Risk
Cholesterol / HDLC Ratio (Calculated)	6.62		< 3.5 Normal
Triglyceride / HDLC Ratio (Calculated)	5.14		< 2 Normal > 4 Risk Level > 6 High Risk
Non HDLC (Calculated)	229.2		< 130 Normal 130 - 159 Near Normal 160 - 189 Borderline 190 - 219 Risklevel > 220 High Risk

End of Report

Dr. KEYUR Patel
M.B.DCP

This is an electronically authenticated report.
 Note:((LL-Very Low, L-Low, HH-Very High)

Approved On : 12/03/2022 19:31:00
 Generated On : 14/03/2022 12:38



'B' Block, Mondeal Business Park, Near Gurudwara, Bodakdev, S.G. Highway, Ahmedabad-380054, Gujarat.

Patient's name : MAHESHKUMAR PRAJAPATI
Referred by : Self
Date : 12/03/2022
Patient's Id : MP602


Age/Sex : 57 Years/Male
Reg. No : 7738
Mobile : 9428555412
Ref ID. :

LIVER FUNCTION TEST

(Performed on Fully Auto DRY Chemistry Analyzer VITROS-250)

Test	Result	Unit	Biological Reference Interval
Sample Type: Serum			
S.Bilirubin			
Total Bilirubin	1.37	mg/dl	0 - 1.2
(Azobilirubin)			
Conjugated Bilirubin	0.25	mg/dl	0 - 0.4
(Dual Wavelength spectrophotometric)			
Unconjugated Bilirubin	1.12	mg/dl	0.0 - 1.1
(Dual Wavelength spectrophotometric)			
S.G.P.T. (ALT)	56.0	IU/L	0 - 49
(Kinetic with Pyridoxal 5-Phosphate)			
S.G.O.T. (AST)	47.7	IU/L	Up to 46
(Kinetic with Pyridoxal 5-Phosphate)			
S.ALP (Alkaline Phosphatase)	132.1	U/L	80 - 306
(4-Nitrophenyl phosphate)			
S.Protein			
Total Protein	7.96	gm/dl	6.3 - 8.2
(Biuret)			
Albumin	5.07	gm/dl	3.5 - 5.2
(BCG)			
Globulin	2.89	gm/dl	1.9 - 3.5
(Calculated)			
Albumin Globulin Ratio	1.75		
S.GammaGT	73.0	IU/L	15-73
(L-Gamma Glutamyl-4-Nitroanalide)			

----- End of Report -----


Dr. KEYUR Patel
M.B.DCP

This is an electronically authenticated report.
Note:((LL-Very Low, L-Low, HH-Very High)

Approved On : 12/03/2022 19:31:00
Generated On : 14/03/2022 12:38



'B' Block, Mondeal Business Park, Near Gurudwara, Bodakdev, S.G. Highway, Ahmedabad-380054, Gujarat.

Patient's name : MAHESHKUMAR PRAJAPATI Age/Sex : 57 Years/Male
Referred by : Self Reg. No : 7738
Date : 12/03/2022 Mobile : 9428555412
Patient's Id : MP602 Ref ID. :

BLOOD GROUP

Sample Type: EDTA
ABO Group : "A"
Rh Type : Positive

RENAL FUNCTION TEST

(Performed on Fully Auto DRY Chemistry Analyzer VITROS-250)

Test	Result	Unit	Biological Reference Interval
Sample Type: Serum			
S.Urea (Urease with indicator dye)	5.7	mg/dl	Male: 19.6-43.6 Female: 15.2-37.0
S.Creatinine (Enzymatic)	0.98	mg/dL	0.55 - 1.30
S.Uric Acid (Uricase)	6.87	mg/dL	Male: 3.5-8.5 Female: 2.5-6.2

SERUM LDH LEVEL

Test	Result	Unit	Biological Reference Interval
Sample Type:	Serum		
LDH Activity (Lactate Dehydrogenase): Pyruvate to lactate Kinetic Method	197.5	U/L	120 - 246

#Tests Performed on Fully Auto DRY Chemistry Analyzer VITROS-250

----- End of Report -----


Dr. KEYUR Patel
M.B.DCP

This is an electronically authenticated report.
Note:((LL-Very Low, L-Low, HH-Very High)

Approved On : 12/03/2022 19:31:00
Generated On : 14/03/2022 12:38



Patient's name : MAHESHKUMAR PRAJAPATI Age/Sex : 57 Years/Male
Referred by : Self Reg. No : 7738
Date : 12/03/2022 Mobile : 9428555412
Patient's Id : MP602 Ref ID. :

GLYCOSYLATED HAEMOGLOBIN (HbA1C) ESTIMATION

Test	Result	Unit	Biological Reference Interval
Sample Type: EDTA			
Glycosylated Haemoglobin (HbA1C)	6.30	%	Pre-Diabetic (Adult): 5.7 - 6.4 Diabetic (Adult): >6.5 Therapeutic goal for glycemic control: <7.0
Mean Blood Glucose Level (An average of 2 -3 Months)	134.11		

Method : HPLC on D-10, Bio-Rad,USA

INTERPRETATION:

- * Blood sample can be drawn at any time. Fasting is not required.
- * Reflects average blood sugar levels for the 2 to 3 months period before the test.
- * Provides information for evaluating diabetic treatment modalities and tracks control of blood glucose of particular value in diabetic children, diabetics in whom the renal threshold for glucose is abnormal, unstable insulin dependent diabetics where blood sugars vary markedly from day to day.
- * High value in poorly controlled DM and moves towards normal in patients with optimal control.

Dr. KEYUR Patel
M.B.DCP

----- End of Report -----

This is an electronically authenticated report.
Note:((LL-Very Low, L-Low, HH-Very High)

Approved On : 12/03/2022 19:31:00
Generated On : 14/03/2022 12:38



Patient's name : MAHESHKUMAR PRAJAPATI	Age/Sex : 57 Years/Male
Referred by : Self	Reg. No : 7738
Date : 12/03/2022	Mobile : 9428555412
Patient's Id : MP602	Ref ID. :

BLOOD GLUCOSE LEVEL

Test	Result	Unit	Biological Reference Interval
Sample Type:	Flouride		
Fasting Blood Glucose (Hexokinase)	96.0	mg/dl	70-110
Collection Time:			
Collection Time:			
Post Prandial Blood Glucose (2 Hrs) (Hexokinase)	94.7	mg/dl	80-140

Tests Performed on Fully Auto DRY Chemistry Analyzer VITROS-250

THYROID FUNCTION TEST
(by CLIA on SIEMENS ADVIA Centaur XP)

Test	Result	Unit	Biological Reference Interval
Sample Type: Serum			
S.T3 (Total Triiodothyronine by CLIA)	1.27	ng/mL	1 - 23 Months: 1.17 - 2.39 2 - 12 Years: 1.05 - 2.07 13 - 20 Years: 0.86 - 1.92 Adult: 0.6 - 1.81
S.T4 (Total Thyroxine by CLIA)	7.80	mcg/dL	3.2 - 12.6
S.TSH (Thyroid Stimulating Hormone by CLIA)	5.743	microU/mL	0 -12 Yrs: 0.77 - 5.64 12-19 Yrs: 0.75-3.69 19-100 Yrs: 0.35 -5.50

----- End of Report -----


Dr. KEYUR Patel
M.B.DCP

This is an electronically authenticated report.
Note:((LL-Very Low, L-Low, HH-Very High)

Approved On : 12/03/2022 19:31:00
Generated On : 14/03/2022 12:38



'B' Block, Mondeal Business Park, Near Gurudwara, Bodakdev, S.G. Highway, Ahmedabad-380054, Gujarat.

Patient's name : MAHESHKUMAR PRAJAPATI Age/Sex : 57 Years/Male
Referred by : Self Reg. No : 7738
Date : 12/03/2022 Mobile : 9428555412
Patient's Id : MP602 Ref ID. :

Prostate Specific Antigen
(Carried out on miniVIDAS, Biomerieux)

Test	Result	Unit	Reference Interval
S.PSA : (Prostate Specific Antigen)	0.940	ng/ml	M : Healthy Male upto 4.00

----- End of Report -----



Dr. KEYUR Patel
M.B.DCP

This is an electronically authenticated report.
Note:(LL-Very Low, L-Low, HH-Very High)

Approved On : 12/03/2022 19:31:00
Generated On : 14/03/2022 12:38



Patient's name : MAHESHKUMAR PRAJAPATI	Age/Sex : 57 Years/Male
Referred by : Self	Reg. No : 7738
Date : 12/03/2022	Mobile : 9428555412
Patient's Id : MP602	Ref ID. :

URINE ROUTINE ANALYSIS

Sample Type: Fresh Urine

Physical Examination

(Naked Eye Observation)

	Result	Biological Ref. Value
Amount	30 ml	>10 ml
Colour	Pale Yellow	Pale Yellow
Appearance	Clear	Clear

Chemical Examination

pH (Dip stick)	5.0	4.5-8.0
Specific Gravity (Bromothymol Blue)	1.025	1.002-1.030
Albumin (Tetrabromophenol)	Absent	Absent
Glucose (Specific Glucose Oxidase/Peroxidase)	Absent	Absent
Bilirubin (Azo-coupling reaction)	Absent	Absent
Acetone (Sodium Nitroprusside Reaction)	Absent	Absent
Urobilinogen (Modified Ehrlich Reaction)	Absent	Absent
Nitrites (Diazotization Reaction)	Absent	Absent

Microscopic Examination

(After centrifugation at 1500 RPM for 10min./hpf)

Pus Cells(WBCs)	1 - 2	Absent
Red Blood Cells(RBCs)	Absent	Absent
Epithelial cells	1 - 2	
T.Vaginals	Absent	Absent
Spermatozoa	Absent	Absent
Casts	Absent	Absent
Crystals	Absent	Absent
Amorphous Material	Absent	Absent

----- End of Report -----


Dr. KEYUR Patel
M.B.DCP

This is an electronically authenticated report.
Note:((LL-Very Low; L-Low; HH-Very High))

Approved On : 12/03/2022 19:31:00
Generated On : 14/03/2022 12:39



'B' Block, Mondeal Business Park, Near Gurudwara, Bodakdev, S.G. Highway, Ahmedabad-380054, Gujarat.

Patient's name : MAHESHKUMAR PRAJAPATI
Referred by : Self
Date : 12/03/2022
Patient's Id : MP602

Age/Sex : 57 Years/Male
Reg. No : 7738
Mobile : 9428555412
Ref ID. :

Electrocardiogram

Findings

Normal Sinus Rhythm.

Within Normal Limit.

----- End of Report -----



Dr Jinen M Shah
DNB (Medicine) FCCS (USA)

This is an electronically authenticated report.
Note:((LL-Very Low, L-Low, HH-Very High)

Approved On : 12/03/2022 5:03:00 PM
Generated On : 12/03/2022 17:34



Mahakumar
 Prajapati
 50
 57 years / 94 kg
 Male

HR 57/min
 Paxis: P 52°
 QRS 71°
 T 34°
 Intervals:
 P 120 ms
 PR 134 ms
 QR5 86 ms
 QT 386 ms
 QTc 378 ms (Bazett)
 P (II) 0.10 mV
 S (V1) -0.81 mV
 R (V5) 1.76 mV
 Sokol. 2.82 mV



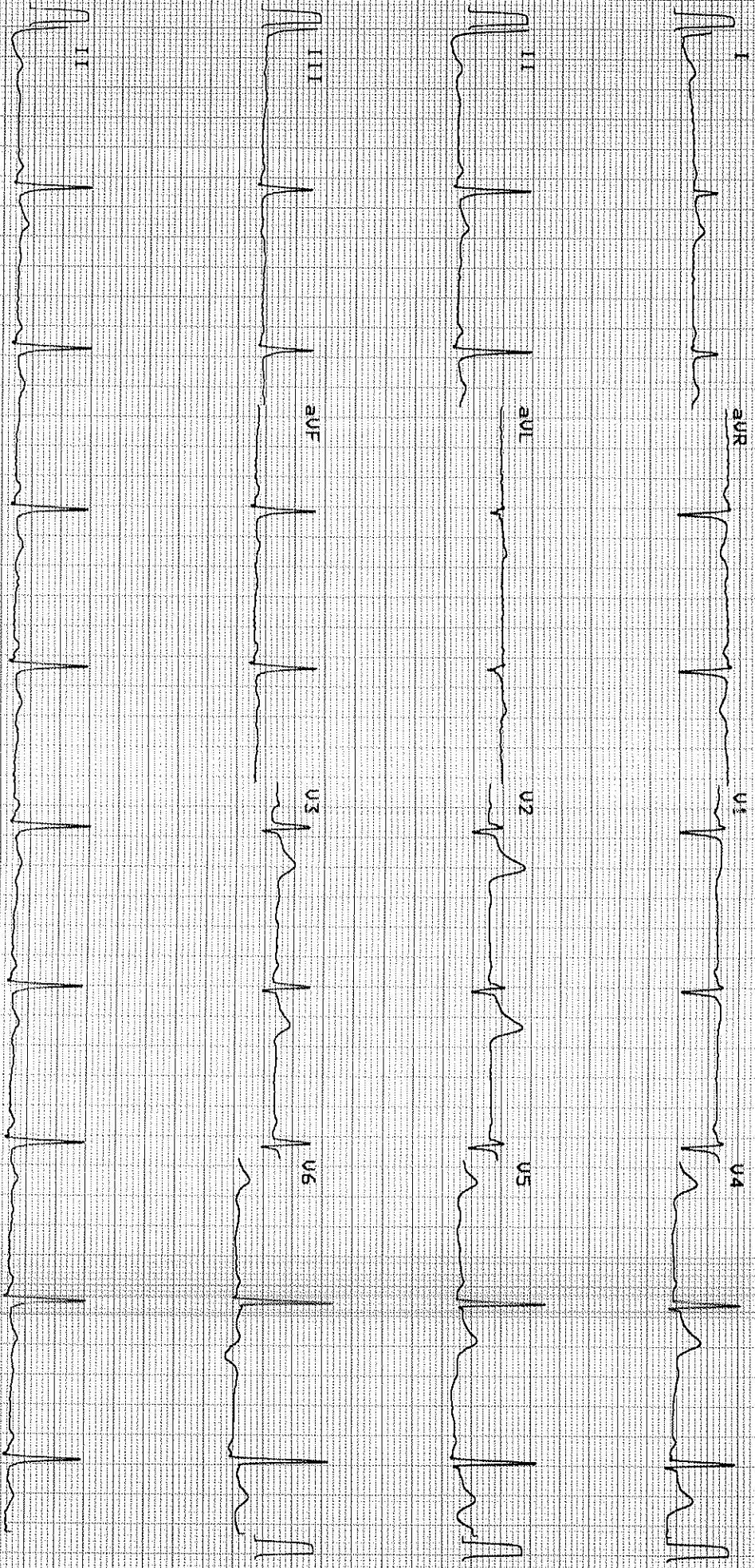

25 mm/s
 10 mm/mV

SCHILLER

0.05-25 Hz F50 S5E 585 12.03.2022 13:00:52

CURVOVIS HEALTHCARE

AT-102plus 1.24 C
 089

Patient's name : MAHESHKUMAR PRAJAPATI
Referred by : Self
Date : 12/03/2022
Patient's Id : MP602

Age/Sex : 57 Years/Male
Reg. No : 7738
Mobile : 9428555412
Ref ID. :

2D Echo Colour Doppler

OBSERVATION:

2 D Echo and color flow studies were done in long and short axis, apical and Sub coastal views.

1. Normal LV size. No RWMA at rest.
2. Normal RV and RA. Concentric LVH.
3. All Four valves are structurally normal.
4. Good LV systolic function. LVEF = 60%.
5. Reduced LV Compliance.
6. Trivial TR. Mild MR. No AR.
7. Mild PAH. RVSP = 40 mmHG.
8. Intact IAS and IVS.
9. No Clot, No Vegetation.
10. No pericardial effusion.

CONCLUSION

1. Normal LV size with Good LV systolic function.
2. Concentric LVH . Reduced LV Compliance
3. Trivial TR with Mild PAH. Mild MR. No AR
4. No RWMA at rest.

This echo doesn't rule out any kind of congenital cardiac anomalies.

----- End of Report -----

This is an electronically authenticated report.
Note:((LL-Very Low, L-Low, HH-Very High)

Dr Jinen M Shah
DNB (Medicine)FCCS (USA)

Approved On : 12/03/2022 5:03:00 PM
Generated On : 12/03/2022 17:34



'B' Block, Mondeal Business Park, Near Gurudwara, Bodakdev, S.G. Highway, Ahmedabad-380054, Gujarat.

Patient's name : MAHESHKUMAR PRAJAPATI
Referred by : Self
Date : 12/03/2022
Patient's Id : MP602

Age/Sex : 57 Years/Male
Reg. No : 7738
Mobile : 9428555412
Ref ID. :

X RAY CHEST PA

Both lung fields appear clear.

No evidence of any active infiltrations or consolidation.

Cardiac size appears within normal limits.

Both costo-phrenic angles appear free of fluid.

Both domes of diaphragm appear normal.

COMMENT: No significant abnormality is detected.

----- End of Report -----

Atul Patel

Dr. Atul Patel

MD Radio-Dignosis

This is an electronically authenticated report.
Note:((LL-Very Low, L-Low, HH-Very High)

Approved On : 12/03/2022 5:58:00 PM
Generated On : 12/03/2022 17:58



Patient's name : MAHESHKUMAR PRAJAPATI	Age/Sex : 57 Years/Male
Referred by : Self	Reg. No : 7738
Date : 12/03/2022	Mobile : 9428555412
Patient's Id : MP602	Ref ID. :

USG ABDOMEN

Liver appears normal in size, show homogenous increased parenchymal echo. No evidence of focal solid or cystic lesion seen. No evidence of dilatation of intra-hepatic biliary or portal radicals. PV is normal in caliber.

Gall bladder is normally distended. No evidence of calculus or mass seen. Gall bladder wall thickness appears normal.

Pancreas Visualized portion appears normal in size and echopattern. No evidence of focal lesions.

Spleen appears normal in size & normal in echopattern. No evidence of focal lesions.

Both kidneys are normal in size, shape and position. C.M. differentiation on both sides is maintained. No evidence of hydronephrosis, calculus or solid mass on either side.

Urinary bladder contour is normal, No evidence of calculus or mass.

Prostate is normal in size and show homogenous echo, outline is smooth.

No evidence of para-aortic lymph adenopathy.

No evidence of dilated small bowel loops.

No evidence of free fluid in peritoneal cavity.

COMMENTS :

Fatty changes in liver.

----- End of Report -----

Atul Patel

Dr. Atul Patel

MD Radio-Dignosis

This is an electronically authenticated report.

Note:((LL-Very Low, L-Low, HH-Very High)

Approved On : 12/03/2022 5:59:00 PM

Generated On : 12/03/2022 17:59



'B' Block, Mondeal Business Park, Near Gurudwara, Bodakdev, S.G. Highway, Ahmedabad-380054, Gujarat.

Patient's name : MAHESHKUMAR PRAJAPATI
Referred by : Self
Date : 12/03/2022
Patient's Id : MP602

Age/Sex : 57 Years/Male
Reg. No : 7738
Mobile : 9428555412
Ref ID. :

Eye Check - Up

RIGHT EYE

SP: +2.00
CY: -0.50
AX: 85

LEFT EYE

SP: +1.75
CY: -0.25
AX: 125

	Without Glasses	With Glasses
Right Eye	6/12	6/5
Left Eye	6/18	6/6

Near Vision: Right Eye -N/6, Left Eye - N/6

Fundus Examination: Within Normal Limits.

Colour Vision: Normal

Comments: Normal

Dr.Kejal Patel
MB,DO(Ophth)

Approved On : 12/03/2022 5:14:00 PM
Generated On : 12/03/2022 17:34

CLIENT NAME:- MAHESHKUMAR PRAJAPATI.

AGE:- 57Y / M

DATE:- 12/03/2022.

AUDIOGRAM



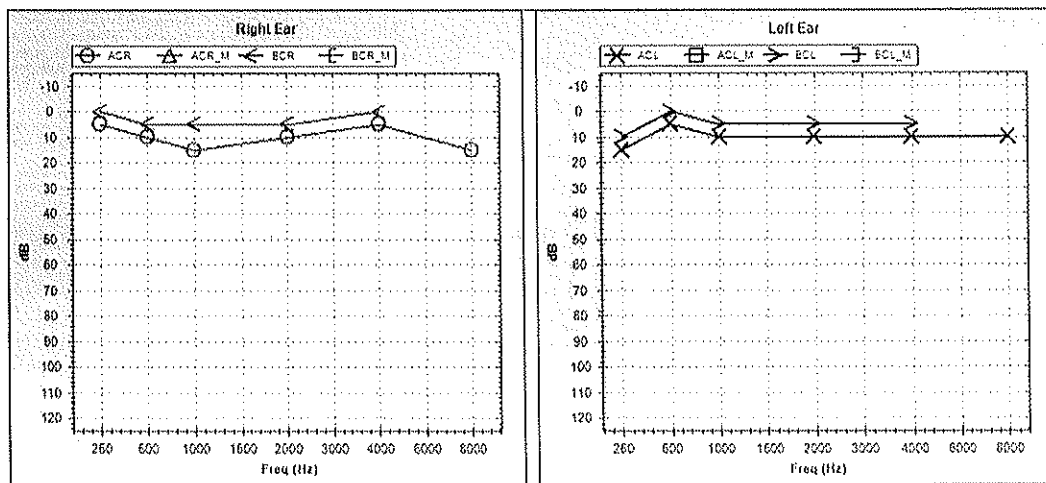

EAR	MODE	Air Conduction		Bone Conduction		Colour Code	Threshold in dB	RIGHT	LEFT
		Masked	UnMasked	Masked	UnMasked				
LEFT		□	×	□	>	Blue		11.5	11.5
RIGHT		△	○	□	<	Red			
NO RESPONSE : Add ↓ below the respective symbols									
							SPEECH		

Comments:-

Bilateral Hearing Sensitivity Within Normal Limits.

