

To Whomsoever It May Concern

This is to certify that Mr. Akshat Gupta Age, 25/Male S/o Mr. Manoj Gupta Visited as on opd patient. His physical examination and investigations are normal. He is physically and mentally fit.

Dr. H.P.K Nagpal

(M.D Medicine)

PMC NO-33621

H.P.K Nagpal
M.D. Medicine PMC 33621
Nagpal Superspeciality Hospital



भारत सरकार
Government of India



Aadhaar No. Issued: 07/03/2015



ਅਕਸ਼ਤ ਗੁਪਤਾ
Akshat Gupta
ਜਨਮ ਮਿਤੀ/DOB: 19/12/1999
ਮਰਦ/ MALE

आधार पहचान का प्रमाण है, नागरिकता का नहीं।
Aadhaar is proof of identity, not of citizenship.

3296 1920 3154

VID: 9110 0574 7900 1704

ਮੇਰਾ ਆਧਾਰ, ਮੇਰੀ ਪਛਾਣ

Akshat Gupta



भारतीय विशिष्ट पहचान प्राधिकार
Unique Identification Authority of India



ਪਤਾ:
ਸਰਪ੍ਰਸਤ: ਮਨੋਜ ਗੁਪਤਾ, ਹਾਉਸ ਨੰਬਰ 5, ਤਾਰਾ ਏਸਟੇਟ,
ਅਬੋਹਰ, ਅਬੋਹਰ, ਫਾਜ਼ਿਲਕਾ,
ਪੰਜਾਬ - 152116

Details As On: 27/03/2024

Address:
C/O: Manoj Gupta, House Number 5, Tara
Estate, Abohar, PO: Abohar, DIST: Fazilka,
Punjab - 152116



3296 1920 3154

1947

help@uidai.gov.in

www.uidai.gov.in

Nagpal Superspeciality Hospital

Name. Akshat Gupta
Ref.By: Dr. H.P.K . Nagpal


Age/Sex.25y/M
Date: 12-04-2024

REPORT

X-RAY CHEST (P.A VIEW)

- SOFT TISSUE AND BONY CAGE IS NORMAL.
- BOTH C.P. ANGLES ARE CLEAR
- BOTH CARDIOPHRENIC ANGLES ARE NORMAL
- BOTH LUNG FIELD ARE CLEAR.
- BOTH HILA ARE NORMAL
- NO MEDIASTINAL WIDENING/SHIFT SEEN
- HEART SHADOW IS WITHIN NORMAL LIMIT

IMPRESSION:-NORMAL STUDY


Dr. H.P.K. Nagpal
M.D.Medicine PMC 33621
Nagpal Superspeciality Hospital
MD Medicine

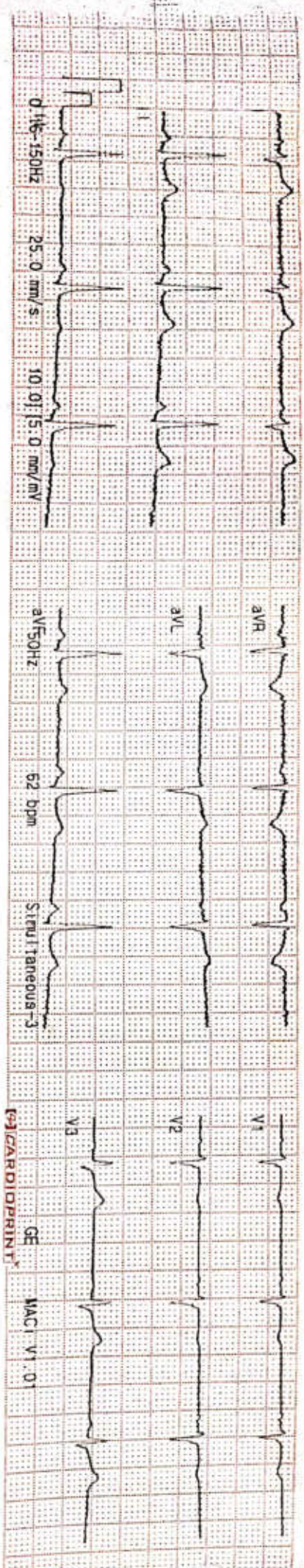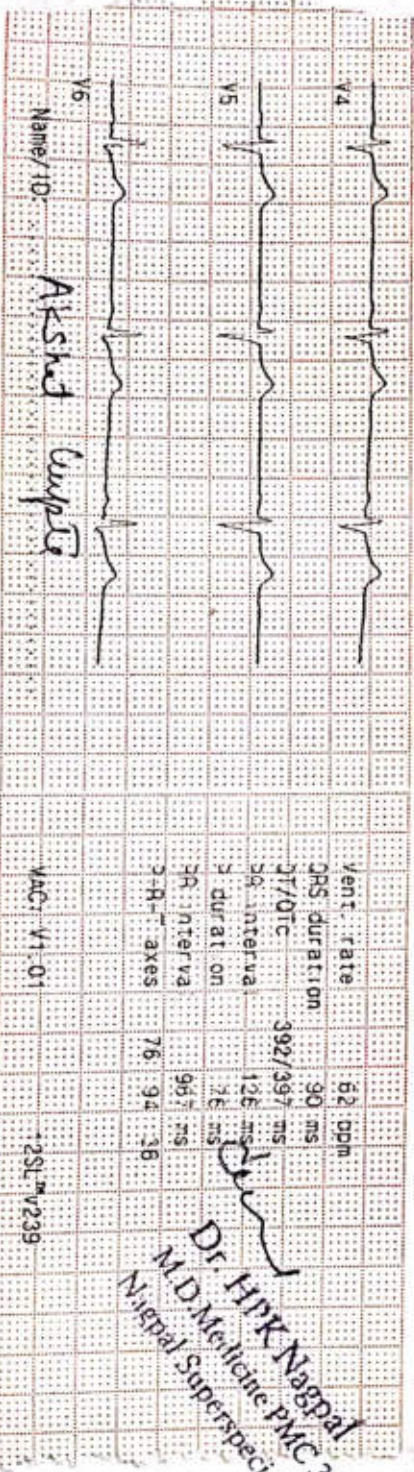

Akshay Gupta

Name-Akshat Gupta
UHID:68982

Date: 12/04/2024
Age:25/male

Thyroid Profile

TRI-IODOTHYRONINE (T3,TOTAL)	0.87 ng/mL	0.60 -1.81 ng/mL
THYROXINE (T4, TOTAL)	4.10 ug/dl	3.2-12.6 ug/dl
ULTRASENSTIVE TSH	1.010 IU/ml	0.55-4.78 IU/ml

Dr. HPK Nagpal
M.D.Medicine PMC 33621
Nagpal Superspeciality Hospital

Name-Akshat Gupta
UHID:68982

Date: 12/04/2024
Age:25/male

CBC

Test Name	Result	Range
WBC	3.7 10^3 /ul	4.0-11.0 /ul
RBC	4.67 10^6 /ul	3.80-5.30 /ul
Haemoglobin	15.2 Gm/dl	12.0-16.0 gm/dl
HCT	32.5L %	34.0- 56.0 %
MCV	69.6L fl	80-100 fl
MCH	24.4L Pg	27.0-32.0 pg
MCHC	35.1 g/dl	32.0-36.0 g/dl
PLATELET COUNT	196 10^3 /u	120-380 /u
LYMPHOCYTES	25.6 %	25.0-125.0 %
MONOCYTES	9.2H %	0.0-9.0 %
GRANULOCYTES	65.2 %	42.0-85.0 %

Hba1c	5.0	4.0%-6.4%
-------	-----	-----------

LIPID PROFILE

Test Name	Result	Range
TOTAL CHOLESTROL	152 Mg/dl	0-200 mg/dl
S.Triglycerides	110 Mg/dl	0-161 mg/dl
S.HDL Cholestrol	50 Mg/dl	42-88 mg/dl
S.LDL Cholestrol	80 Mg/dl	0-130 mg/dl
S.VLDL Cholestrol	22 Mg/dl	30-65

LFT

SGOT	24 U\L	0-45 U\L
SGPT	29 U\L	0-45 U\L
Alkaline Phosphate	98 U\L	37-147U\L
GAMMA GT	32 U\L	0-38 U\L
Albumin	4.0 Mg/dl	3.40-5.50 Mg/dl
Globulin	3.0 Mg/dl	2.60-3.60 Mg/dl
Total Bilirubin	0.6 Mg/dl	0-1.0 Mg/dl
S.Bilirubin Direct	0.3 mg/dl	0.1 - 0.3 mg/dl
S.Bilirubin Indirect	0.3 mg/dl	0.1 - 0.3 mg/dl
S. Total Proteins	7.0 gm/dl	6.0 - 7.8 gm/dl
E.S.R	06 Mm 1 hr	0-20 mm 1hr
FBS	80 Mg/dl	60-110 mg/dl
RBS	146 Mg/dl	70-180 mg/dl

Name-Akshat Gupta
UHID:68982

Date: 12/04/2024
Age:25/male

Blood group	B+ve	
-------------	------	--

RFT

S. Creatnine	0.9	Mg/dl	0.50-1.40 mg/dl
BUN	27	Mg/dl	6.0-24 mg/dl
Uric Acid	5.8	Mg/dl	3.5 -7.0 mg/dl

Urine routine

	Observed values	Unit
Cal Oxalate	NIL	
Physical examination	-	-
colour	-	YELLOW
appearance	-	CLEAR
volume	-	30ML
PH	6.7	-
Specific Gravity	-	1.121
Chemical examination	-	-
albumin	NIL	-
sugar	NIL	-
Microbiology Examination	normal	-
Pus cell	2-3	/HPF
Epithelial cells	NIL	-
RBCS	NIL	-
CASTA	NIL	-
CRYSTALS	NIL	-

Dr. HJK Nagpal
M.D.Medicine PMC 33621
Nagpal Superspeciality Hospital

MD Medicine

