



భారత ప్రభుత్వం
GOVERNMENT OF INDIA



మాలె జోషి ప్రీయదర్శన్
Male Joshi Priyadarshan

ప్రజ్ఞాపన సంవత్సరం/Year of Birth : 1984
పురుషుడు / Male

4092 3541 1580



ఆధార్ - సామాన్యుని హక్కు



భారత ప్రభుత్వం
Unique Identification Authority of India
Government of India

నమోదు సంఖ్య/ Enrollment No. : 1027/10264/03397

06/04/2012

To
Male Joshi Priyadarshan
మాలె జోషి ప్రీయదర్శన్
S/O Prasad Babu
11-289/1
ambedkar road
near ambedkar park
thurpu mala palli
Chilakaluripet H/O.Purushotha Patnam
Chilakaluripet, Guntur
Andhra Pradesh - 522616



UF207596591IN

20759659



మీ ఆధార్ సంఖ్య / Your Aadhaar No. :

4092 3541 1580

ఆధార్ - సామాన్యుని హక్కు



MURUGAN HOSPITALS

HEALING HANDS



LAB REPORT

Patient Name : Mr. JOSHI PRIYADARSHAN
Age / Gender : 39-Years / Male
UHID ID : MH20240054895
Doctor Name : Dr. ARUN PRAKASH

OP Report No. : INVA2113440
Bill No. : INV2309077
Sample Date : 09/03/2024 - 11:15 AM
Report Date : 09/03/2024 - 02:16 PM

Test Name	Result	Units	Reference Interval
-----------	--------	-------	--------------------

HAEMATOLOGY

COMPLETE BLOOD CELL COUNT(CBC)

HAEMOGLOBIN	13.5	gms/dl	male :13.0 - 17.0 female :12.0 - 15.0
PACKED CELL VOLUME	42.4	%	male : 40 - 50 female : 36 - 46
RBC COUNT	5.15	millions cells/cu.mm	female: 3.8 - 4.8 male : 4.5 - 5.5
TOTAL WBC	5,190	Cells/Cumm	4,000 - 11,000
Differential Count			
NEUTROPHILS	56.1	%	40 - 65
LYMPHOCYTES	35.4	%	30-50
EOSINOPHILS	1.3	%	01-06
MONOCYTES	7.2	%	1-10
BASOPHILS	0.0	%	0-2
ESR 60 MTS	06	mm	5 - 20
PLATELET COUNT	1.97	Lakhs/cumm	1.5 - 4.5
MCV	82.4	fL	76 - 96
MCH	<u>26.3</u>	pg	27 - 32
MCHC	31.9	gms/dl	30 - 36
BLOOD GROUPING & RH TYPING	* A * POSITIVE		

Page 1 of 4

Healing Hearts and Lives

264/125, Kilpauk Garden Road, Kilpauk, Chennai - 600 010.
Phone : +91 44 4644 8989 / 75500 53335 | Email : muruganhosp@gmail.com
Website : www.muruganhospitals.in



MURUGAN HOSPITALS

HEALING HANDS



LAB REPORT

Patient Name : Mr. JOSHI PRIYADARSHAN
Age / Gender : 39-Years / Male
UHID ID : MH20240054895
Doctor Name : Dr. ARUN PRAKASH

OP Report No. : INVA2113440
Bill No. : INV2309077
Sample Date : 09/03/2024 - 11:15 AM
Report Date : 09/03/2024 - 02:16 PM

Test Name	Result	Units	Reference Interval
-----------	--------	-------	--------------------

BIO CHEMISTRY

BLOOD SUGAR FASTING	92	mgs/dl	70-110
BLOOD SUGAR POST PRANDIAL	97	mgs/dl	80- 160
SERUM URIC ACID	4.7	mg/dl	male 3.1-7.0 , female 2.5-5.6
SERUM CREATININE	1.2	mg/dl	0.6-1.4
LIPID PROFILE			
TOTALCHOLESTEROL	180	mg/dl	< 200
TRIGLYCERIDE	115	mg/dl	< 150
HDL	42	mg/dl	35 - 80
VLDL	23	mg/dl	2 to 30
LDL	115	mg/dl	<130
CHOLESTEROL/ HDL RATIO	4.2	mg/dl	



MURUGAN HOSPITALS

HEALING HANDS



LAB REPORT

Patient Name : Mr. JOSHI PRIYADARSHAN
Age / Gender : 39-Years / Male
UHID ID : MH20240054895
Doctor Name : Dr. ARUN PRAKASH

OP Report No. : INVA2113440
Bill No. : INV2309077
Sample Date : 09/03/2024 - 11:15 AM
Report Date : 09/03/2024 - 02:16 PM

Test Name	Result	Units	Reference Interval
-----------	--------	-------	--------------------

LIVER FUNCTION TEST

BILLIRUBIN(TOTAL)	0.4	mg/dl	0.0 -1.0
BILLIRUBIN(DIRECT)	0.2	mg/dl	0.1- 0.30
BILLIRUBIN(INDIRECT)	0.2	mg/dl	0.2-0.8
SGOT	20	IU/L	0-38
SGPT	27	IU/L	0.0-40
ALKALINE PHOSPHATASE	57	IU/L	40-140

TOTAL PROTEIN	7.5	gm/dl	6.6-8.7
ALBUMIN	4.7	gm/dl	3.5 - 5.5
GLOBULIN	2.8	gm/dl	2.0-3.5
AG RATIO	1.6		
GAMMA G T	13.0	U/L	< 55 U/ L

BLOOD UREA NITROGEN	10.4	mg/dl	7-21
---------------------	------	-------	------

HBA1C	6.0	%	normal: <6.0 good control: 6.1-7.0 fair control: 7.1- 8.0 poor control:8.1 -10.0 unsatisfactory: >10.0
-------	-----	---	--



MURUGAN HOSPITALS

HEALING HANDS



LAB REPORT

Patient Name : Mr. JOSHI PRIAYADARSHAN
Age / Gender : 39-Years / Male
UHID ID : MH20240054895
Doctor Name : Dr. ARUN PRAKASH

OP Report No. : INVA2113440
Bill No. : INV2309077
Sample Date : 09/03/2024 - 11:15 AM
Report Date : 09/03/2024 - 02:16 PM

Test Name	Result	Units	Reference Interval
-----------	--------	-------	--------------------

CLINICAL PATHOLOGY

URINE ROUTINE

COLOUR	Yellow	
APPEARANCE	Clear	
REACTION	Acidic	
SUGAR	Nil	
ALBUMIN	Nil	
DEPOSITES		
PUS CELLS	1 - 2	/ HPF
EPI CELLS	0 - 1	/ HPF
RBC COUNT	Nil	/ HPF
CAST	Nil	
CRYSTALS	Nil	
OTHERS	Nil	

NITHYALAB
Verified by

*** End of Report ***



Healing Hearts and Lives



MURUGAN HOSPITALS

HEALING HANDS



LAB REPORT

NAME : MR. JOSHI PRIYADARSHAN
PIN : AND23380252386
AGE/GENDER : 39 Year(s)/Male
REFERRED BY : Dr. ARUN PRAKASH .
CLIENT NAME : MURUGAN HOSPITAL

SAMPLE NO : 3823185929
COLLECTED ON : 09/03/2024 04:05 PM
RECEIVED ON : 09/03/2024 04:05 PM
REPORTED ON : 09/03/2024 06:05 PM
REPRINT DATE : 09/03/2024 06:05 PM

Test	Obtained Value	Units	Bio.Ref.Intervals
IMMUNOASSAY			
PSA(Prostate Specific Antigen) - Total, Serum (SERUM,ECLIA)	0.426	ng/mL	<= 1.4

-- End of Report --




Dr. T. Uma ME, DCP
Consultant Biochemist

Page 1 / 1

Healing Hearts and Lives

264/125, Kilpauk Garden Road, Kilpauk, Chennai - 600 010.
Phone : +91 44 4644 8989 / 75500 53335 | Email : muruganhosp@gmail.com
Website : www.muruganhospitals.in




LAB REPORT

NAME : MR. JOSHI PRIYADARSHAN
PIN : AND23380252524
AGE/GENDER : 39 Year(s)/Male
REFERRED BY : Dr. ARUN PRAKASH .
CLIENT NAME : MURUGAN HOSPITAL

SAMPLE NO : 3823186044
COLLECTED ON : 09/03/2024 06:38 PM
RECEIVED ON : 09/03/2024 06:38 PM
REPORTED ON : 09/03/2024 08:22 PM
REPRINT DATE : 09/03/2024 08:22 PM

Test	Obtained Value	Units	Bio.Ref.Intervals
CLINICAL PATHOLOGY			
Stool Routine			
General Examination (Stool)			
Colour	Brownish yellow		Yellow to Brown
Form & Consistency	Semi solid		Semi solid
Mucus	Absent		Absent
Blood	Absent		Absent
Chemical Examination (Stool)			
pH(pH strip test)	Acidic		Variable depending on food
Microscopy (Saline and Iodine mount) (Stool)			
Cyst	Not Present		Absent
Ova	Not Present		Absent
Trophozoites	Not Present		
Red Blood Cells	Not Present	/hpf	Absent
Pus Cells	2 - 4	/hpf	0-5
Epithelial Cells	Not Present	/hpf	0-4
OTHER	Not present		

-- End of Report --


Dr Sarangan A MD Pathology
Consultant Pathology
Reg No : 84591



MURUGAN HOSPITALS

HEALING HANDS



LAB REPORT

Patient Name : Mr. JOSHI PRIYADARSHAN
Age / Gender : 39-Years / Male
UHID ID : MH20240054895
Doctor Name : Dr. ARUN PRAKASH

OP Report No. : INVA2113440
Bill No. : INV2309077
Sample Date : 09/03/2024 - 11:15 AM
Report Date : 09/03/2024 - 05:56 PM

Test Name	Result	Units	Reference Interval
-----------	--------	-------	--------------------

ENDOCRINOLOGY

T3	1.761	ng/ml	0.52-1.85
T4	12.342	ug/dl	5.0 -13.0 ug/dl
TSH	0.663	uIU/ml	0.39 - 6.16 uIU/ml

SHENBAGAVALLI

Verified by

*** End of Report ***

Authorized Signature



ID : 2403090001

Name:
Sex:
Divisions:

HR 80 bpm
P Dur/PR int 110/145ms
QRS Dur 104ms
QT/QTc int 340/394 ms
P/QRS/T axis 61/39/28°

Date/Time: 2024-03-09 10:47
Age
BP
Bed No.
RV5/SV1 amp 0.948/0.932mV
RV5+SV1 amp 1.880mV
RV6/SV2 amp 1.827/0.625mV

Patient ID:
Height
Weight
Hospital No.:

Minnesota Code

Hospital:

Diagnosis Info
800: Sinus Rhythm
Normal ECG

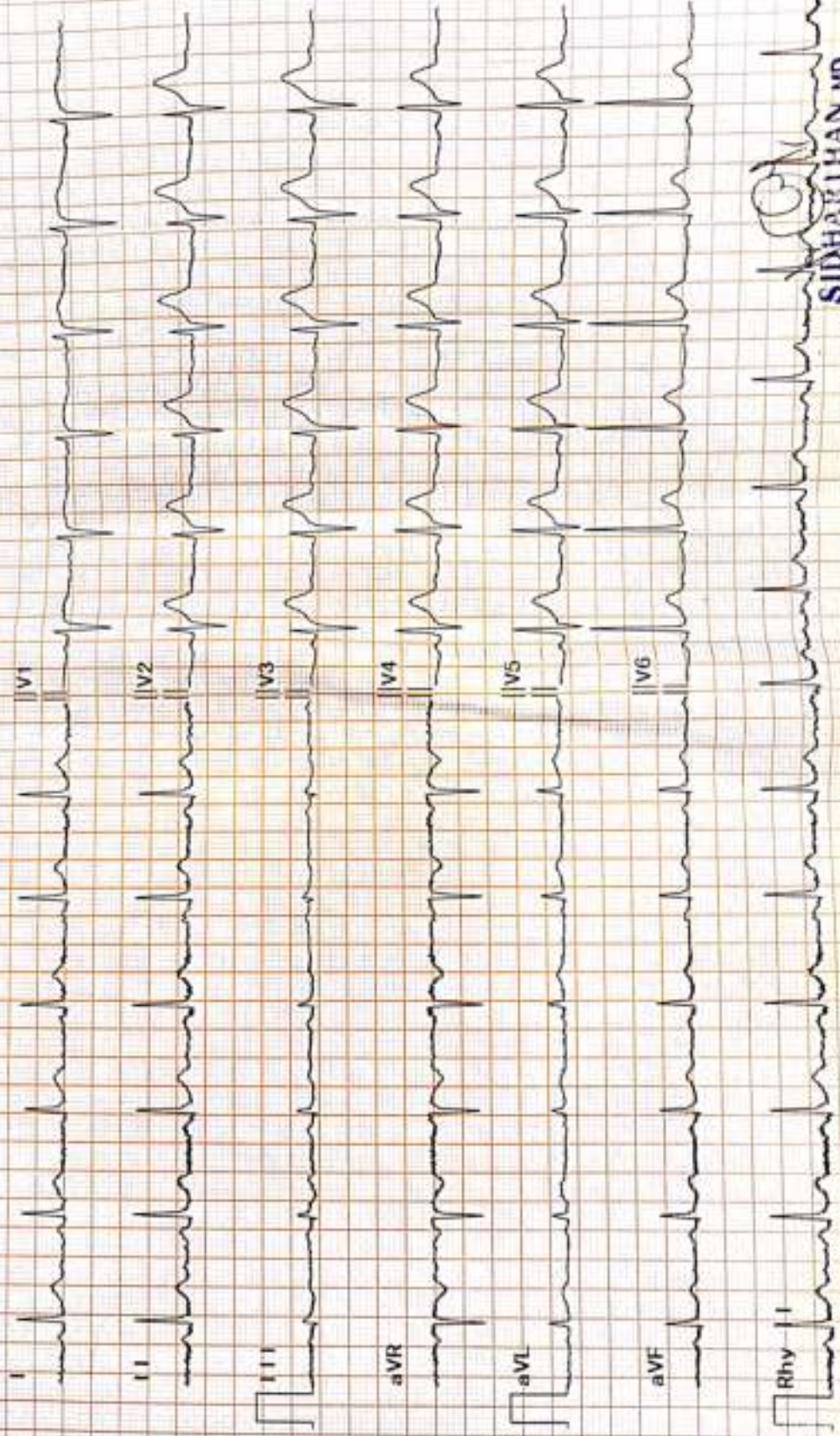

Diagnosis for reference, ask your doctor to confirm
AUTO PRINT 6X2+1R-80bpm 10 mm/mV 0.50Hz-25Hz AC 60Hz 25 mm/sec

SIDHARTHAN MD
Consultant Cardiologist
By Reg No. 62979



MURUGAN HOSPITALS

HEALING HANDS



ECHO CARDIOGRAM REPORT

NAME : MR.JOSHI PRIAYADARSHAN

UHIDNO: MH20240054895

AGE&SEX : 39Y /MALE

IP/OP : OUTPATIENT

CONSULTANT: DR. ARUN PRAKASH

DATE : 09-03-2024

2D PLAX (mm)

RV - 24 mm
AO - 28 mm
LA - 38 mm

COLOR DOPPLER

Normal

M-Mode (mm)

IVS - 07 mm
PW - 11 mm
LVD - 50 mm
LVS - 33 mm
EF - 62 %
FS - 33 %

DOPPLER (m/sec)

MITRAL E - 0.8m/s
MITRAL A - 0.3 m/s
PULMONARY - 0.7 m/s
AORTIC - 1.1 m/s
TRICUSPID - 0.5 m/s

IMPRESSION:

No regional wall motion abnormality
Normal biventricular function
No pulmonary hypertension
No pericardial effusion
No obvious clot/ Vegetation.

Consultant Cardiologist



Healing Hearts and Lives

264/125, Kilpauk Garden Road, Kilpauk, Chennai - 600 010.

Phone : +91 44 4644 8989 / 75500 53335 | Email : muruganhosp@gmail.com

Website : www.muruganhospitals.in

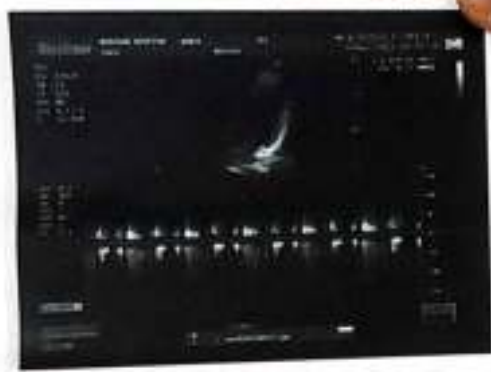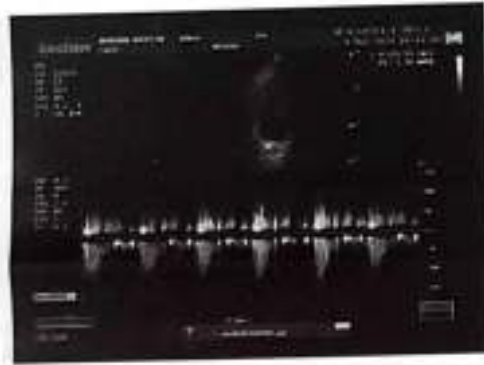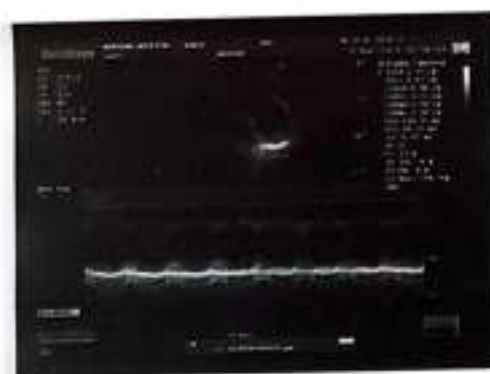



MURUGAN HOSPITALS

HEALING HANDS



SCAN REPORT

NAME	:MR.JOSHI PRIYADARSHAN	PATIENT ID	:MH20240054895
AGE/SEX	:39- Years / MALE	IP / OP NO	:OP21076080
CONSULTANT	:DR.ARUN PRAKASH	DATE	:09/03/2024

ULTRA SOUND SCAN OF ABDOMEN

LIVER: Normal in size, measures 13.3 cm and normal in echotexture. No focal lesions are seen. No dilatation of intra-hepatic biliary radicals present. Hepatic veins and IVC appear normal. Portal vein is normal in caliber. Common bile duct is normal in caliber.

GALL BLADDER: Normal in size and wall thickness. No evidence of any calculus or mass present. No evidence of pericholecystic collections.

PANCREAS: Normal in size and echotexture. No focal lesions are seen. No evidence of calculi or calcifications. No evidence of pancreatic duct dilation.

PARA AORTIC AREAS: Aorta and IVC appear normal. No evidence of para aortic lymphadenopathy.

SPLEEN: Normal in size and measures-10.5 cm. Normal in echotexture. No evidence of focal lesions.

RIGHT KIDNEY: Measures 9.2X 8.2 cm and is normal in size and echotexture. Cortico medullary differentiation is well maintained. There is no hydronephrosis or mass.

LEFT KIDNEY: Measures 9.2 x 4.4 cm and is normal in size and echotexture. Cortico medullary differentiation is well maintained. There is no calculus or hydronephrosis or mass.

Healing Hearts and Lives

264/125, Kilpauk Garden Road, Kilpauk, Chennai - 600 010. Phone : +91 44 4644 8989 / 75500 53335
Email : muruganhosp@gmail.com | Website : www.muruganhospitals.in

URINARY BLADDER: Normal in size, contour and wall thickness. There is no evidence of calculus or mass. No vesical diverticulum present.

PROSTATE: Normal

No ascites present. No retroperitoneal lymphadenopathy present.

IMPRESSION:

No significant abnormality detected in the visualized abdominal organs.


CONSULTANT RADIOLOGIST,

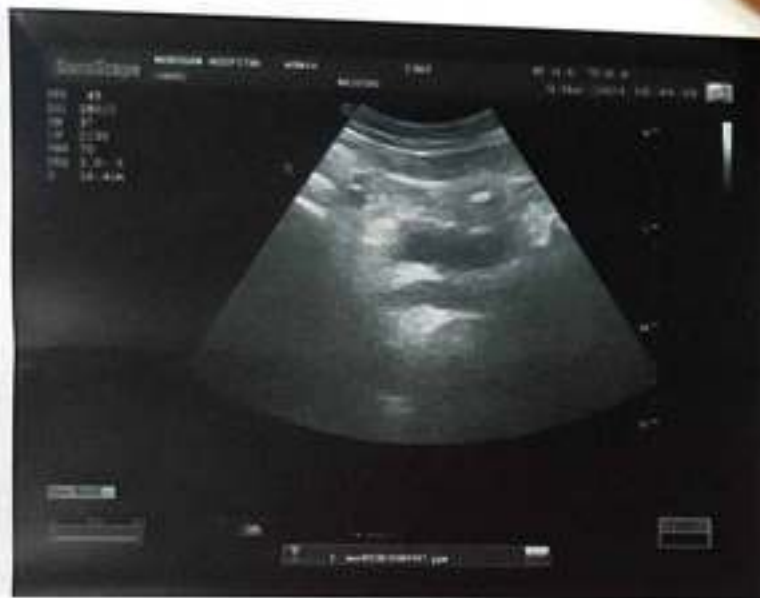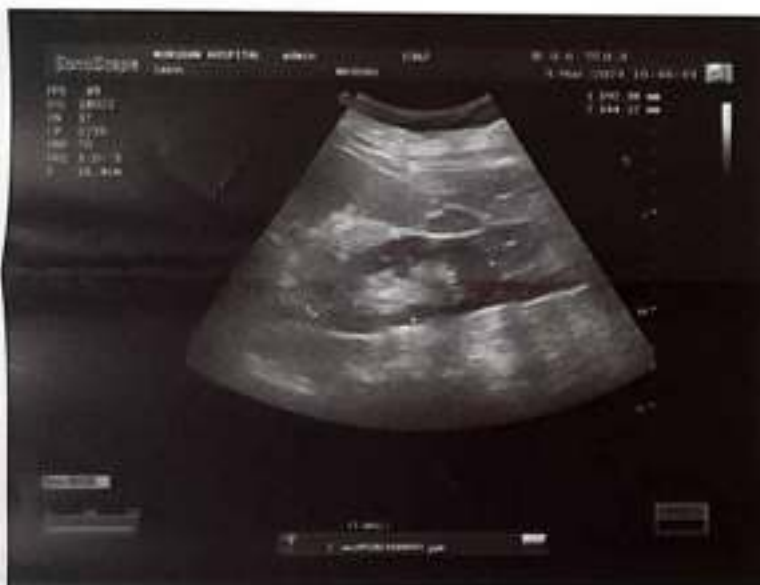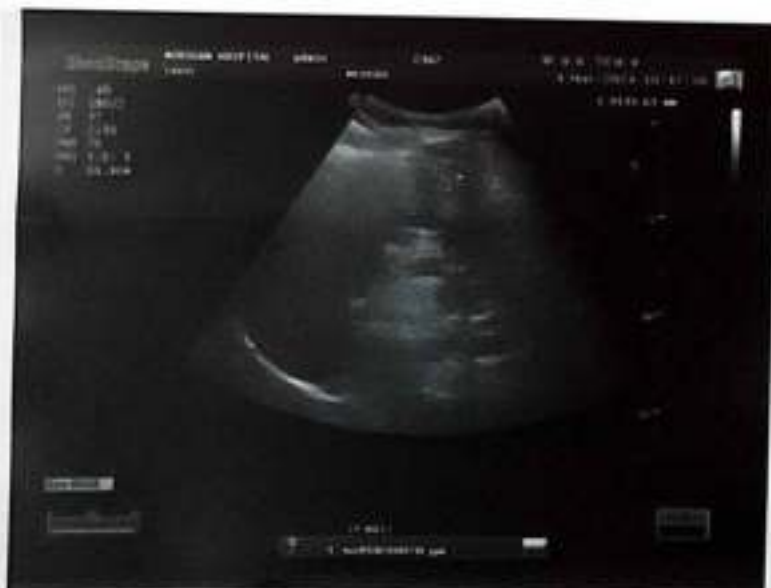



MURUGAN HOSPITALS

HEALING HANDS

NAME : MR.JOSHI PRIYADARSHAN UHID : MH20240054895
AGE&SEX : 39Y/MALE DATE : 09.03.2024
REF.BY : DR. ARUN PRAKASH OP/IP NO : OP

X-RAY CHEST (PA VIEW)

- The cardio thoracic ratio is normal
- The heart size and configuration are within normal limits
- The aortic arch is normal
- The lung fields show normal broncho- Vascular markings
- Both the pulmonary hila are normal in size
- The costophrenic and cardiophrenic recesses and the domes of diaphragm are normal
- The bones and soft tissues of the chest wall show no abnormality

IMPRESSION:

Normal Study


MEDICAL OFFICER



264/125, Kilpauk Garden Road, Kilpauk, Chennai - 600 010.

☎ : +91 44 4644 8989 / 75500 53335 email : muruganhosp@gmail.com

Website : www.muruganhospitals.in

