

OUT PATIENT BILL

Visit No. :	OP3.0051097	Bill Date & Time :	27/01/2024 09:10 AM
UHID :	WHN2.0000332786	Bill No. :	OCR3/24/0005649
Patient Name :	Mr ASHISH DOIFODE	Bill Type :	Credit
Age/Gender :	38 Yrs/Male	Hospital GSTIN :	27AAACW3342G1ZH
Consultant :	Dr. WOCKHARDT DOCTOR	Department :	Health Check Up
Hospital PAN No. :	AAACW3342G	Name of Company :	MEDIWHEEL
Mobile No. :	7709344042	Name of TPA/insurance :	CORPORATE
Doctor Code :	1127	Ref. Doctor :	

Sr. No.	Service Name	Qty.	Amount
1	MEDIWHEEL FULL BODY HCU MALE AND FEMALE BELOW 40	1	2200.00
Total Amount (Rs.) :			2200.00
Net Amount (Rs.) :			2200.00

Amount In Words : Rs. TWO THOUSAND TWO HUNDRED ONLY

- Received with thanks from -

Remark :

Payer/Patient	Bill Amt.	GST At Bill	Disc.	Deposit	Receipt	Refund	TDS	Credit Note	Debit Note	Balance
MEDIWHEEL	2200.00	0.00	0.00	0.00	0.00	0.00	0.00	0.00	0.00	2200.00
Patient	0.00	0.00	0.00	0.00	0.00	0.00	0.00	0.00	0.00	0.00
Total	2200.00	0.00	0.00	0.00	0.00	0.00	0.00	0.00	0.00	2200.00

Total : 2200.00

Cashier : VINAY ZADE

Print Date & Time : 27/01/2024 09:12 AM

I have persued the above mentioned bill and acquiesce to the same.I undertake to make the payment immediately and this undertaking will be binding upon me and/or my legal heirs for any non-payment of the bill. This undertaking shall be enforceable till the full and final amount is realized.



Use  VINAY ZADE

VINAY ZADE

Prepared By

Printed By

Authorised By

Patient / Attendant Sign



WOCKHARDT HOSPITALS, NAGPUR

1643, North Ambazari Road, Nagpur - 440 010. Tel : (0712) 6624444, 6624100

Website : www.wockhardthospitals.com

Registered Office : A/501, 5th Floor, Kanakia Zillion, Next to Kuria Bus Depot, Kuria, Mumbai - 400070, India. Tel. +91-22-2653 6917

CIN : U85100MH1991PLC063096

CONSULT. F111310/L111310

Blood Pressure : 120/70 mm of Hg

Height : 166 cm

Weight : 67 Kg

Body Mass Index : 24.36

WHIL/NAG/CC/HCU/03

Rate 64 . Age not entered, assumed to be 50 years old for purpose of ECG interpretation
 . Sinus rhythm.....normal P axis, V-rate 50- 99
 . Abnormal R-wave progression, early transition.....QRS area>0 in V2
 . ST elevation suggests acute pericarditis.....ST >0.10mV, ant/lat/inf

--AXIS--
 P 38
 QRS 58
 T 25

- ABNORMAL ECG -



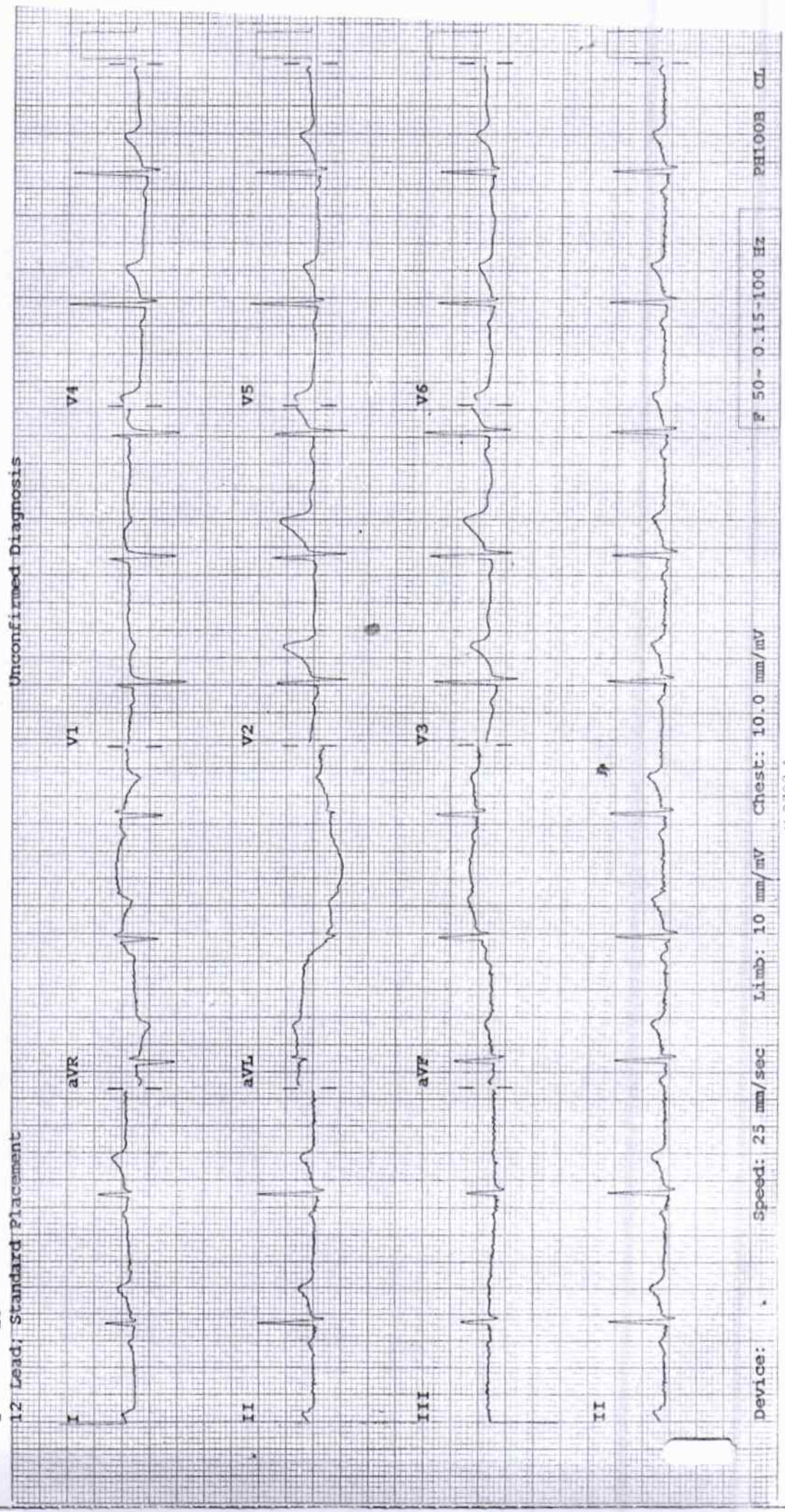

DEPARTMENT OF LABORATORY MEDICINE

HEMATOLOGY

Final Report

Patient Name	: Mr ASHISH DOIFODE	Order Date	: 27/01/2024 09:10 AM
Age / Sex	: 38 Years / Male	Sample Collection	: 27/01/2024 09:21 AM
UHID	: WHN2.0000332786	Report Date	: 27/01/2024 11:05 AM
Primary Consultant	: DR. WOCKHARDT DOCTOR	Specimen	: EDTA Blood
Order No.	: 45322		
Bill No.	: OCR3/24/0005649		

PARAMETER	METHOD	RESULT	UNIT	B.R.I
Complete Blood Count (With ESR)- EDTA Blood				
Haemoglobin	SLS Method	13.5	g%	11-15
Haematocrit	RBC Pulse Height Detection	42.9	%	40 - 50
MCV	Calculated	87.4	fl	83-101
MCH	Calculated	27.5	pg	27-32
MCHC	Calculated	31.5	g/dl	32-35
RBC Count	DC Detection	4.91	Million/ul	4.5-5.5
RDW-CV	Calculated	12.8	%	12-14
WBC Total Count (TLC)	Electrical Impedance	7100	Cells/cumm	4000 - 10000
Neutrophils	Hydrodynamic Focussing And Microscopy	51	%	40-80
Lymphocytes	Hydrodynamic Focussing And Microscopy	40	%	20-40
Monocytes	Hydrodynamic Focussing And Microscopy	07	%	2-10
Eosinophils	Hydrodynamic Focussing And Microscopy	02	%	0-6
Basophils	Hydrodynamic Focussing And Microscopy	00	%	0-2
Platelet Count	Hydrodynamic Focussing DC	190	Thou/Cumm	150-450
PDW	Calculated	13.6	fl	9.0-17
MPV	Calculated	11.4	fl	9.4-12.3
P-LCR	Calculated	35.3	%	13.0-43.0
PCT	Calculated	0.22	%	0.17-0.35
Blood ESR	Westergren Method	14	mm/hr	0-15

--- END OF REPORT ---

JWALA GAJBHIYE
Verified By


Dr. LAXMI LOKESH
 Consultant Pathologist
 MDPATH

Partial Reproduction of Report not permitted. This Report Relates to Sample received by Laboratory
 * B.R.I : BIOLOGICAL REFERENCE INTERVAL ** Test not in Scope of Accreditation

DEPARTMENT OF LABORATORY MEDICINE

BIOCHEMISTRY

Final Report

Patient Name	: Mr ASHISH DOIFODE	Order Date	: 27/01/2024 09:10 AM
Age / Sex	: 38 Years / Male	Sample Collection	: 27/01/2024 09:21 AM
UHID	: WHN2.0000332786	Report Date	: 27/01/2024 11:05 AM
Primary Consultant	: DR. WOCKHARDT DOCTOR	Specimen	: EDTA Blood
Order No.	: 45322		
Bill No.	: OCR3/24/0005649		

PARAMETER	METHOD	RESULT	UNIT	B.R.I
Glycosylated Haemoglobin- EDTA Blood				
Glycosylated Haemoglobin	HPLC	5.7	%	Action required: 7.0-8.0% Good control: 6.5-7.0% Normal control: 4.8-6.4% Poor control: >8.0%
Estimated Mean glucose	Calculated	125.62	mg/dL	

--- END OF REPORT ---

JWALA GAJBHIYE
Verified By


Dr. LAXMI LOKESH
 Consultant Pathologist
 MDPATH

Partial Reproduction of Report not permitted This Report Relates to Sample received by Laboratory
 * B.R.I. - BIOLOGICAL REFERENCE INTERVAL ** Test not in Scope of Accreditation

DEPARTMENT OF LABORATORY MEDICINE

BIOCHEMISTRY

Final Report

Patient Name : Mr ASHISH DOIFODE	Order Date : 27/01/2024 09:10 AM
Age / Sex : 38 Years / Male	Sample Collection : 27/01/2024 09:21 AM
UHID : WHN2.0000332786	Report Date : 27/01/2024 10:38 AM
Primary Consultant : DR. WOCKHARDT DOCTOR	Specimen : Serum
Order No. : 45322	
Bill No. : OCR3/24/0005649	

<u>PARAMETER</u>	<u>METHOD</u>	<u>RESULT</u>	<u>UNIT</u>	<u>B.R.I</u>
Serum Urea	Urease-GLDH	35.2	mg/dL	1-50
Blood Urea Nitrogen	Calculated	16.44	mg/dL	6-20
Creatinine- Serum				
Creatinine	Enzymatic colorimetric	1.05	mg/dL	0.67-1.17
Plasma Glucose				
Plasma Glucose - Fasting.	Enzymatic Hexokinase	90.50	mg/dL	74-109
Urine Sugar Fasting	Double Sequential Enzyme Reaction - GOD/ POD	Absent		
Uric Acid- Serum				
Uric Acid	Enzymatic colorimetric	8.6	mg/dL	3.4-7
Lipid Profile				
Cholesterol	Colorimetric - Cholesterol Oxidase	222.19	mg/dL	0-200
Triglycerides	Enzymatic colorimetric	171.6	mg/dL	0-150
HDL Cholesterol - Direct	Direct Homogenous Enzymatic Colorimetric	54.9		1. No Risk: >65 2. Moderate Risk: 45-65 3. High Risk: <45
LDL-Cholesterol -Direct	Direct Homogenous Enzymatic Colorimetric	132.97	mg/dL	0-100
VLDL Cholesterol	Calculated	34.32	mg/dL	10-35
Chol/HDL Ratio		4.04		1.Low Risk: 3.3-4.4 2.Average Risk: 4.4-7.1 3.Moderate Risk: 7.1-11.0 4.High Risk: >11.0
Liver Function Test (L.F.T.)				
Alkaline Phosphatase	Colorimetric IFCC	81.1	U/L	40-129
S.G.O.T (AST)	IFCC Without Pyridoxal 5 Phosphate	17.4	U/L	0-40
S.G.P.T (ALT)	IFCC Without Pyridoxal 5 Phosphate	12.6	U/L	0-50
Total Protein (Serum)	Colorimetric - Biuret Method	7.5	g/dL	6.4-8.3
Albumin, BCG	Colorimetric - Bromo-Cresol Green	4.72	g/dL	3.5-5.2
Globulin	Calculated	2.78	g/dL	1.9-3.5
Albumin/Globulin Ratio	Calculated	1.69		0.9-2
Serum Total Bilirubin	Colorimetric Diazo	0.8	mg/dL	0-1.2
Serum Direct Bilirubin	Colorimetric Diazo	0.26	mg/dL	0-0.4
Serum Indirect Bilirubin	Calculated	0.54	mg/dL	0-1

--- END OF REPORT ---

JAMILUDDIN SIDDIQUI
Verified By


Dr. LAXMI LOKESH
 Consultant Pathologist
 MDPATH

DEPARTMENT OF LABORATORY MEDICINE

IMMUNOLOGY

Final Report

Patient Name	: Mr ASHISH DOIFODE	Order Date	: 27/01/2024 09:10 AM
Age / Sex	: 38 Years / Male	Sample Collection	: 27/01/2024 09:21 AM
UHID	: WHN2.0000332786	Report Date	: 27/01/2024 10:38 AM
Primary Consultant	: DR. WOCKHARDT DOCTOR	Specimen	: Serum
Order No.	: 45322		
Bill No.	: OCR3/24/0005649		

PARAMETER	METHOD	RESULT	UNIT	B.R.I
TOTAL T3	ECLIA	73.96	ng/dl	80-200
TOTAL T4	ECLIA	7.49	ug/dl	4.5-11.7
TSH	ECLIA	3.81	μIU/mL	0.27-4.2

--- END OF REPORT ---

JAMILUDDIN SIDDIQUI
Verified By


Dr. LAXMI LOKESH
 Consultant Pathologist
 MDPATH

Partial Reproduction of Report not permitted This Report Relates to Sample received by Laboratory
 * B.R.I: BIOLOGICAL REFERENCE INTERVAL ** Test not in Scope of Accreditation

DEPARTMENT OF LABORATORY MEDICINE

CLINICAL PATHOLOGY

Final Report

Patient Name	: Mr ASHISH DOIFODE	Order Date	: 27/01/2024 09:10 AM
Age / Sex	: 38 Years / Male	Sample Collection	: 27/01/2024 09:21 AM
UHID	: WHN2.0000332786	Report Date	: 27/01/2024 09:50 AM
Primary Consultant	: DR. WOCKHARDT DOCTOR	Specimen	: Urine
Order No.	: 45322		
Bill No.	: OCR3/24/0005649		

PARAMETER	METHOD	RESULT	UNIT	B.R.1
Urine Routine				
Physical Examination				
Colour		Pale Yellow		
Appearance		Clear		
Urinalyser (Roche UriSys 1100)				
Specific Gravity		1.020		1.003 - 1.035
Reaction (pH)		6		
Leukocytes, microscopy		neg	/hpf	
Erythrocytes, microscopy		neg	/hpf	
Nitrite, urinalyser		neg		
Protein, urinalyser		neg		
Glucose, urinalyzer		neg		
Ketone, urinalyser		neg		
Urobilinogen urinalyser		neg		
Billirubin uirnalyser		neg		

--- END OF REPORT ---

JWALA GAJBHIYE
Verified By


Dr. LAXMI LOKESH
 Consultant Pathologist
 MDPATH

Partial Reproduction of Report not permitted This Report Relates to Sample received by Laboratory
 * B.R.1 : BIOLOGICAL REFERENCE INTERVAL ** Test not in Scope of Accreditation

DEPARTMENT OF RADIO DIAGNOSTICS

Patient Name : Mr ASHISH DOIFODE
Age/Sex : 38 Yrs / Male Order Date : 27/01/2024 09:10 AM
UHID : WHN2.0000332786 Referred by :
Reporting Date : 27/01/2024 11:38 AM Order No. : 17445
Bill No. : OCR3/24/0005649

CHEST X-RAY PA VIEW :

Both lung fields are clear.

The costophrenic angles and domes of diaphragm appear normal.

No hilar or mediastinal lesion seen.

Cardiac silhouette is within normal limits.

Visualised bony thorax and soft tissues appear normal.

Impression:

Normal Chest X-Ray.



DR. VISHAL GAJBHIYE
M.B.B.S., M.D.
CONSULTANT - RADIOLOGIST

DEPARTMENT OF RADIO DIAGNOSTICS

Patient Name	: Mr ASHISH DOIFODE	Order Date	: 27/01/2024 09:10 AM
Age/Sex	: 38 Yrs / Male	Referred by	:
UHID	: WHN2.0000332786	Order No.	: 17445
Reporting Date	: 27/01/2024 11:50 AM		
Bill No.	: OCR3/24/0005649		

USG ABDOMEN WITH PELVIS :

Real time sonography of the abdomen and pelvis was performed using the 3.5 MHz transducer.

The liver is normal in size and shows moderate increased echogenicity suggesting fatty infiltration. No focal parenchymal lesion noted.

Intrahepatic biliary tree and venous radicles are normal.

The portal vein and CBD appear normal in course and calibre.

The gall bladder is normal in size with a normal wall thickness and there are no calculi noted within.

The pancreas is normal in size and echotexture. No evidence of focal lesion or calcification or duct dilatation seen.

The spleen is normal in size and echotexture.

Both kidneys are normal in size, position and echogenicity.

Cortical thickness and corticomedullary differentiation are normal.

No hydronephrosis or calculi noted.

The urinary bladder is normal in contour, capacity and wall thickness. No vesical calculi noted.

The prostate is normal in size and homogenous in echotexture.

There is no evidence of ascites.

Impression :

Grade II fatty infiltration of liver.



DR. VISHAL GAJBHIYE
M.B.B.S., M.D.
CONSULTANT - RADIOLOGIST