

Health Check up Booking Request(36E1962)

Mediwheel <wellness@mediwheel.in>
To: healthcare.medicals@gmail.com
Cc: customercare@mediwheel.in

Sat, Sep 7, 2024 at 3:24 PM



011-41195959

Dear Healthcare Medical Centre and Diagnostics

We have received a booking request with the following details. Provide your confirmation by clicking on the Yes button.

You confirm this booking?

Name : Sanket Chavan
Contact Details : 9892365421
Hospital Package Name : Pre-employment Health Checkup H
Location : 1st Floor, Yogi Avenue, Yogi Nagar, behind Vakharia institute, Borivali (W)
Appointment Date : 09-09-2024

Member Information		
Booked Member Name	Age	Gender
Sanket Chavan	29 year	Male

Tests included in this Package

- Creatinine
- Bilirubin Total
- CBC
- Blood Group ABO RH Typing
- Blood Glucose (Post Prandial)
- SGPT
- BUN
- ESR
- Blood Glucose (Fasting)
- Chest X-ray
- ECG
- Eye Check-up consultation
- General Physician Consultation

Thanks,
Mediwheel Team
Please Download Mediwheel App





+91 98923 65421 ~PsyWolf

Today at 9:41 am



09:40 86%

Ad Space

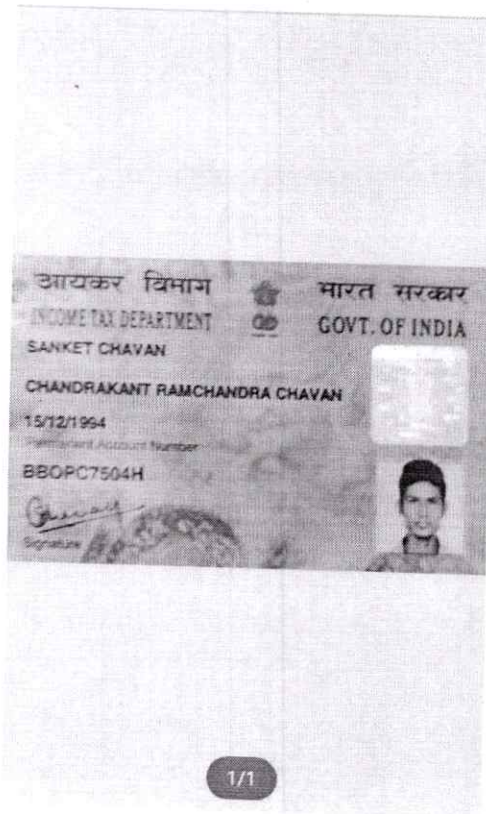

Mk Dand
DR. YOGESH J. MEHTA M.D
Physician & Cardiologist
Reg. No. - 71131

Santley

HEALTHCARE
Medical Centre And Daignostics
Yogi Avenue, Yogi Nagar,
Borivali (West), Mumbai - 400 092.
Tel. 28998865



- COMPU. PATHOLOGY • ALLERGY TESTING
- DIGITAL WHOLE BODY X-RAYS
- DIGITAL 3D SONOGRAPHY
- DIGITAL WHOLE BODY COLOUR DOPPLER
- DIGITAL 2-D ECHO WITH COLOUR DOPPLER
- E.C.G. • LUNG FUNCTION TEST
- MAMMOGRAPHY & BONE MINERAL DENSITOMETRY

- COMPUTERISED STRESS TEST
- DENTAL
- ADVANCED DENTISTRY
- PHYSIOTHERAPY
- AUDIOMETRY & SPEECH THERAPY
- FULL BODY HEALTH CHECK-UPS
- CORPORATE HEALTH CHECKUPS



HEALTHCARE

MEDICAL CENTRE & DIAGNOSTICS

NAME MR SANKET CHAVAN
 HEIGHT: 176.5CMS WT: 67.5KG
 REFERRED BY MEDIWHEEL

DATE 09/09/2024
 AGE 29YRS
 SEX MALE

PRESENT COMPLAINS: NIL

PAST HISTORY: FRACTURE RT 2ND TOE OPERATED 10 YRS BACK DUE ACCIDENT

ALLERGY: NIL HABITS: OCC. SMOKING APPETITE: GOOD
 SLEEP: GOOD BLADDER: NAD BOWEL: REGULAR

FAMILY HISTORY: FATHER: NIL MOTHER: NIL

GENERAL EXAMINATION:

ADVICE-

P: 74/min BP: 120/70mmHg

fit for employment

PALLOR: NIL ICTERUS: NIL

OEDEMA: NIL OTHERS: NAD

*↓ oily, fatty food
 .. ↑ fluid intake.*

RS: A E B E clear

CVS: NAD

PA: SOFT, NON TENDER

CNS: NAD

DR. Y. J. MEHTA [M.D.]

INVESTIGATION:

DR. YOGESH J. MEHTA M.D.

Physician & Cardiologist
 Reg. No. - 71131

HEALTHCARE
 Medical Centre And Daignostics
 Yogi Avenue, Yogi Nagar,
 Borivali (West), Mumbai - 400 092.
 Tel.. 28996565

- COMPU. PATHOLOGY • ALLERGY TESTING
- DIGITAL WHOLE BODY X-RAYS
- DIGITAL 3D SONOGRAPHY
- DIGITAL WHOLE BODY COLOUR DOPPLER
- DIGITAL 2-D ECHO WITH COLOUR DOPPLER
- E.C.G. • LUNG FUNCTION TEST
- MAMMOGRAPHY & BONE MINERAL DENSITOMETRY

- COMPUTERISED STRESS TEST
- DENTAL
- ADVANCED DENTISTRY
- PHYSIOTHERAPY
- AUDIOMETRY & SPEECH THERAPY
- FULL BODY HEALTH CHECK-UPS
- CORPORATE HEALTH CHECKUPS



HEALTHCARE

MEDICAL CENTRE & DIAGNOSTICS

EYE CHECK UP & COLOUR VISION

NAME: MR SANKET CHAVAN		DATE:09/09/2024
REFERRED BY : MEDIWHEEL	AGE: 29YRS	SEX :MALE

	RIGHT EYE	LEFT EYE
CORNEA	NORMAL	NORMAL
PUPIL	CCERL	CCERL
SCLERA	NORMAL	NORMAL
EYE MOVEMENTS	NORMAL	NORMAL
REFRACTIVE ERROR	FAR.VISION CORREC.WITH GLASSES	FAR VISION CORREC.WITH GLASSES
COLOUR VISION	NORMAL	NORMAL

HEALTHCARE

Medical Centre And Daignostics
Yogi Avenue, Yogi Nagar,
Borivali (West), Mumbai - 400 042.
Tel. 28996565

DR. SIGNATURE

- COMPU. PATHOLOGY • ALLERGY TESTING
- DIGITAL WHOLE BODY X-RAYS
- DIGITAL 3D SONOGRAPHY
- DIGITAL WHOLE BODY COLOUR DOPPLER
- DIGITAL 2-D ECHO WITH COLOUR DOPPLER
- E.C.G. • LUNG FUNCTION TEST
- MAMMOGRAPHY & BONE MINERAL DENSITOMETRY

- COMPUTERISED STRESS TEST
- DENTAL
- ADVANCED DENTISTRY
- PHYSIOTHERAPY
- AUDIOMETRY & SPEECH THERAPY
- FULL BODY HEALTH CHECK-UPS
- CORPORATE HEALTH CHECKUPS



HEALTHCARE

MEDICAL CENTRE & DIAGNOSTICS

Patient's Name : MR SANKET CHAVAN

Lab No. : LIC7750 *LIC7750*

Referred By Dr : ARCOFEMI HEALTHCARE PVT.LTD

Reg. Date : 09-Sep-2024 9:05 am

Sex : MALE Age : 29 Years

Report Date: 09-Sep-2024 10:05 am

Collected At : YOGI NAGAR MAIN BRANCH

Print Date : 09-Sep-2024 10:43 am

X-RAY CHEST P. A. VIEW

The lungs on the either side show equal translucency.

The peripheral pulmonary vasculature is normal.

No focal lung lesion is seen.

The pleural spaces are normal.

Both hila are normal in size, have equal density and bear normal relationship.

The heart and trachea are central in position.

No mediastinal abnormality is visible.

The cardiac size is normal.

The domes of the diaphragms are normal in position, and show smooth outline.

Ribs appear normal.

IMPRESSION :

NO EVIDENCE OF PULMONARY, PLEURAL OR CARDIAC PATHOLOGY IS NOTED.

CLINICAL CORELATION WITH NECESSARY INVESTIGATIONS.

DR. SHAILESH SANGALE
CONS. RADIOLOGIST

DR. SHRIKANT BODKE
CONS. RADIOLOGIST

DR. NIKUNJ KOTHIA
CONS. RADIOLOGIST

DR. BHAGYA SANNANANJA
CONS. RADIOLOGIST

- COMPU. PATHOLOGY
- DIGITAL X-RAY
- DIGITAL SONOGRAPHY
- DIGITAL COLOR DOPPLER
- 2D ECHO CARDIOGRAPHY
- MAMMOGRAPHY & BONE MINERAL DENSITOMETRY (BMD)
- ECG ■ PFT
- COMPU. TREADMILL TEST
- PHYSIOTHERAPY
- DENTAL
- HEALTH CHECK-UP



MR SANKET CHAVAN
 ELIC7750 09-Sep-2024
 ECG



ELECTROCARDIOGRAM (ECG)

PATIENT MR. SANKET CHAVAN AGE 29 SEX M

REF. BY DR. MEDIMHEEL DATE 09/09/2024

INTERPRETATION : with Normal leads.

DR. padave

HEALTHCARE
 Medical & Diagnostic Diagnostics
 31 Avenue, Yogi Nagar,
 Wadi, Warananagar - 400 092
 Tel: 26222005

DR. YOGESH J. MEHTA M.D
 Physician & Cardiologist
 Reg. No. - 71131

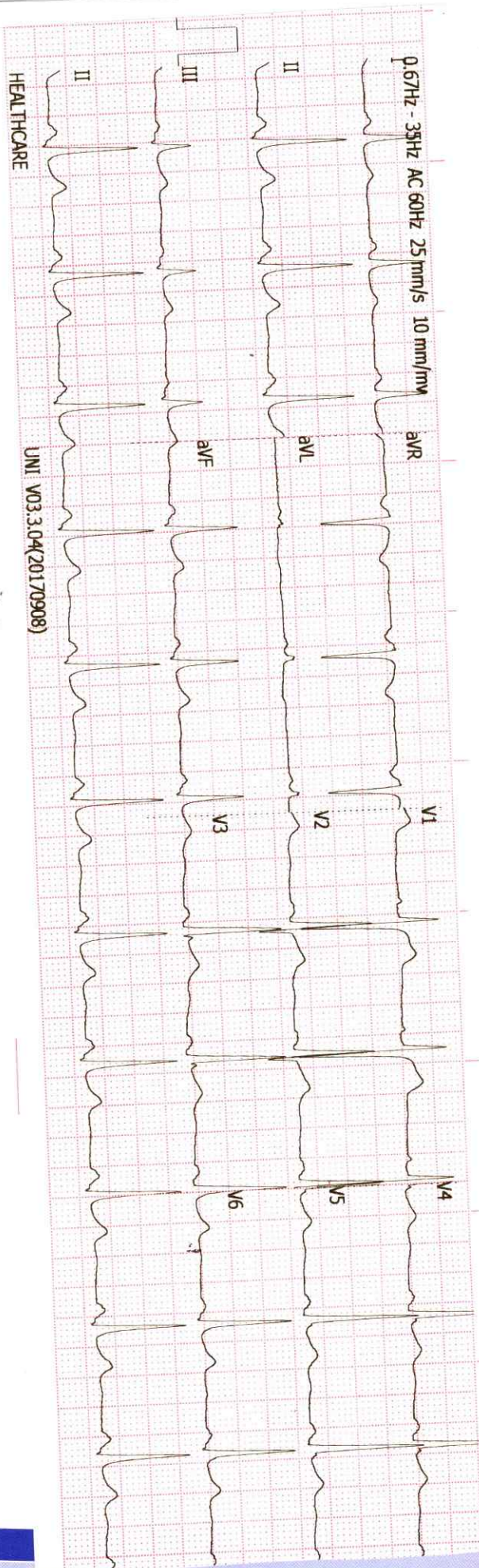

History :

B.P. :

Drugs :

Standard : 10 mm

Auricular Rate : 72 bpm

Ventricular Rate : 72 bpm

Rhythm : regular

Mechanism : sinus

Voltage : M

Axis : +60

P Waves : N

PR Interval : N

Q Waves : —

QRS Interval : —

ST Segment : N

T Waves : N

QT Interval : —

Extra Systoles : —

REMARKS & CONCLUSIONS :

WML