

Acc no:4182XC008555	Name: Mrs. Jancylatha K	Age: 56 y	Sex: Female	Date: 25.03.24	RADIOLOGY DIVISION
---------------------	-------------------------	-----------	-------------	----------------	---------------------------

US SCAN WHOLE ABDOMEN (TAS ONLY)

LIVER is enlarged in size (15.6 cm). Margins are regular. Hepatic parenchyma shows increased echogenicity. No focal lesions seen. No dilatation of intrahepatic biliary radicles. CBD is not dilated. Portal vein is normal in caliber (10.6 mm).

GALL BLADDER is partially distended grossly normal. No pericholecystic fluid seen.

SPLEEN is normal in size (10.8 cm) and parenchymal echotexture. No focal lesion seen.

PANCREAS Head and body visualized, appears normal in size and parenchymal echotexture. Pancreatic duct is not dilated.

RIGHT KIDNEY is normal in size (12.2 x 4.2 cm) and shows normal parenchymal echotexture. Cortico medullary differentiation is maintained. Parenchymal thickness is normal. An exophytic cortical cyst measuring 1 x 0.5 cm noted at middle third. No echogenic focus with shadowing suggestive of renal calculi seen. No dilatation of pelvicalyceal system seen. Ureter is not dilated. Perinephric spaces are normal.

LEFT KIDNEY is normal in size (11.8 x 4.7 cm) and shows normal parenchymal echotexture. Cortico medullary differentiation is maintained. Parenchymal thickness is normal. No echogenic focus with shadowing suggestive of renal calculi seen. No dilatation of pelvicalyceal system seen. Ureter is not dilated. Perinephric spaces are normal.

PARAAORTIC AREA No retroperitoneal lymphadenopathy or mass seen.

URINARY BLADDER is distended, normal in wall thickness, lumen clear.

UTERUS measures 8 x 3.4 x 4.8 cm. cm, myometrial echopattern normal. No focal lesions seen. Endometrial thickness is 4.2 mm.

Both ovaries are not separately identified.

No ascites or pleural effusion.

Gaseous distension of bowel loops noted. No obvious bowel wall thickening seen sonologically.

Diastasis recti noted. Inter recti measures 3.8 cm supraumbilical region.

CONCLUSION:-

- > Hepatomegaly with grade II fatty changes - suggest LFT correlation .
- > Right renal cyst.


Dr. Nisha Unni MD , DNB (RD)
Consultant radiologist.

*Thanks for referral. Your feedback will be appreciated.
(Please bring relevant investigation reports during all visits)
Because of technical and technological limitations complete accuracy cannot be assured on imaging.
Suggested correlation with clinical findings and other relevant investigations consultations, and if required repeat imaging recommended in the event of controversies.*

(For appointments / any clarification of report please contact 9496005190 between 9 am – 5.30 pm).

DDRC agilus Pathlabs Limited.

Corp. Office : Express House, Second-Floor, Opp. Pothys Silks, Banerjee Road, Kaloor -682017

Contact :- 93334 93334, Web :- www.ddrcagilus.com Email :- info.ddrc@agilus.in

MAMMOGRAM REPORT (BOTH)

RADIOLOGY DIVISION

Acc no: 4182XC008555

Name: Mrs. Jancylatha K

Age: 56 y

Sex: Female

Date: 23.03.24

(i) **INDICATION** :-

(ii) **BREAST COMPOSITION** :-

RIGHT : Heterogeneously dense breast, which may obscure small masses.

LEFT : Heterogeneously dense breast, which may obscure small masses.

(iii) **OBSERVATION** :-

RIGHT :- A few coarse round calcifications noted in diffuse distribution with lucent centre No mass / asymmetry / architectural distortion Suggestion of a few axillary lymphnodes.

LEFT :- An oval hyper dense mass with circumscribed margin noted in lower inner quadrant. Subtle focal asymmetric density noted in upper outer quadrant. No architectural distortion / significant calcifications. Suggestion of a few axillary lymphnodes.

(iv) **COMPARISON WITH THE PREVIOUS STUDIES** :-

(v) **ULTRASOUND FINDINGS** :-

RIGHT : Breast composition - Heterogeneous background echotexture.

Coarsening, hypoechogenicity of glandular elements and hyperechogenicity of periglandular stromal elements noted predominantly in upper outer quadrant - possibility of fibroadenotic changes - D/D nature. No mass / cysts / intramammary duct dilation. Nipple areolar complex normal. A few morphologically benign axillary lymphnodes noted, largest measuring 3.9 x 0.9 cm - composed predominantly of fatty hilum and thin rim of outer cortex.

LEFT :- Breast composition - Heterogeneous background echotexture.

Coarsening, hypoechogenicity of glandular elements and hyperechogenicity of periglandular stromal elements noted predominantly in upper outer quadrant - possibility of fibroadenotic changes - D/D nature. Oval iso - hypoechoic lesion measuring 1.3 x 1.5 x 0.7 cm noted at about 7-8 O'clock position. It shows circumscribed margin posterior enhancement and no internal vascularity. Similar appearing lesion measuring 1.3 x 0.7 x 1.1 cm notes at about 2- 3 o'clock position - possibly fibroadenoma. No cysts / intramammary duct dilation. Nipple areolar complex normal. A few morphologically benign axillary lymphnodes noted, largest measuring 1.7 x 0.7 cm.

(vi) **IMPRESSION** :-

RIGHT :- BIRADS assessment category - Benign
BIRADS numeric code - 2

LEFT :- BIRADS assessment category - Possibly Benign.
BIRADS numeric code - 3.

(vii) **RECOMMENDATIONS** :- Right- Routine mammography screening.
Left - short interval follow up (6 months).


Dr. Nisha Unni MD, DNB (RD)
Consultant radiologist.

Thanks, your feedback will be appreciated.

(Please bring relevant investigation reports during all visits).

Because of technical and technological limitations complete accuracy cannot be assured on imaging.

Suggested correlation with clinical findings and other relevant investigations consultations, and if required repeat imaging recommended in the event of controversies.

(For appointments please contact **9496005190** between 9 am - 5.30 pm).

DDRC *agilus* Pathlabs Limited.

Corp. Office : Express House, Second Floor, Opp. Pothys Silks, Banerjee Road, Kaloor -682017
Contact :- 93334 93334, Web :- www.ddrcagilus.com Email :- info.ddrc@agilus.in

NAME: *Taney Latha K G*
COMPANY NAME: *Union Bank of India*
DATE: *24/3/24*

TO
DDRC AGILUS PATHLABS LTD
ULLOOR
TRIVANDRUM

RESPECTED SIR/MAM,

I AM NOT INTERESTED TO DO STOOL/MOTION TEST AS
PART OF MY HEALTH CHECKUP.

THANKS & REGARDS
SIGN:

Taney Latha K G



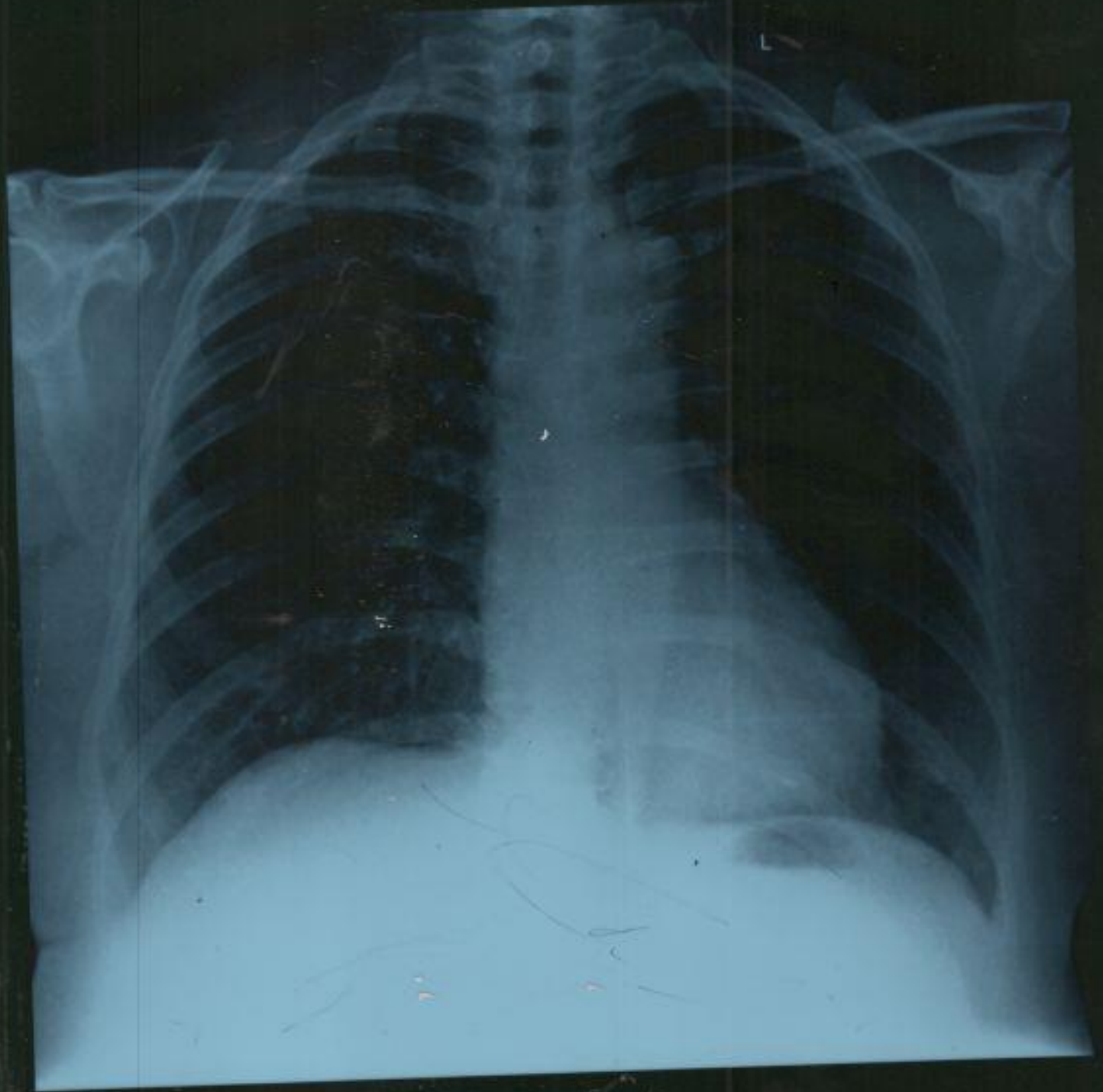

JANCYLATHA.K 56Y F DDRC AGILUS 3/23/2024 CHEST- PA XC008555 ne

Standard

L I

L II

L III

L III Inspiration

ID: 008555 23-03-2024 10:33:42 AM

0.5-25Hz AC50 25mm/s 10mm/mV 90 V1.0 SEMIP V1.7 DDRG-AGILUS

A-2W CE



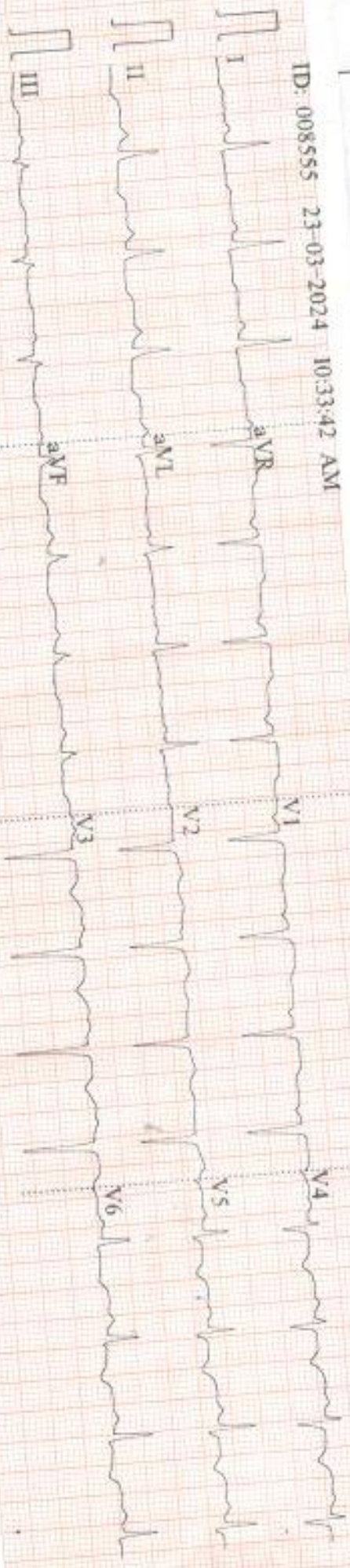

V1

V2

V3

ID: 008555

Diagnosis Information:

Female

mmHg

56 Years

cm

kg

Jinglatu K

HR

90 bpm

P

108 ms

PR

150 ms

QRS

93 ms

QT/QTc

349/429 ms

P/ORS/T

50/26/257 °

RV5/SV1

0.501/0.871 mV

Report Confirmed by



V6

Standard

RML0



JANCYLATHA K 56Y F 3/23/2024 MAMMOGRAPHY-MLO XC008555 ne

DDRC AGILUS

R-cc



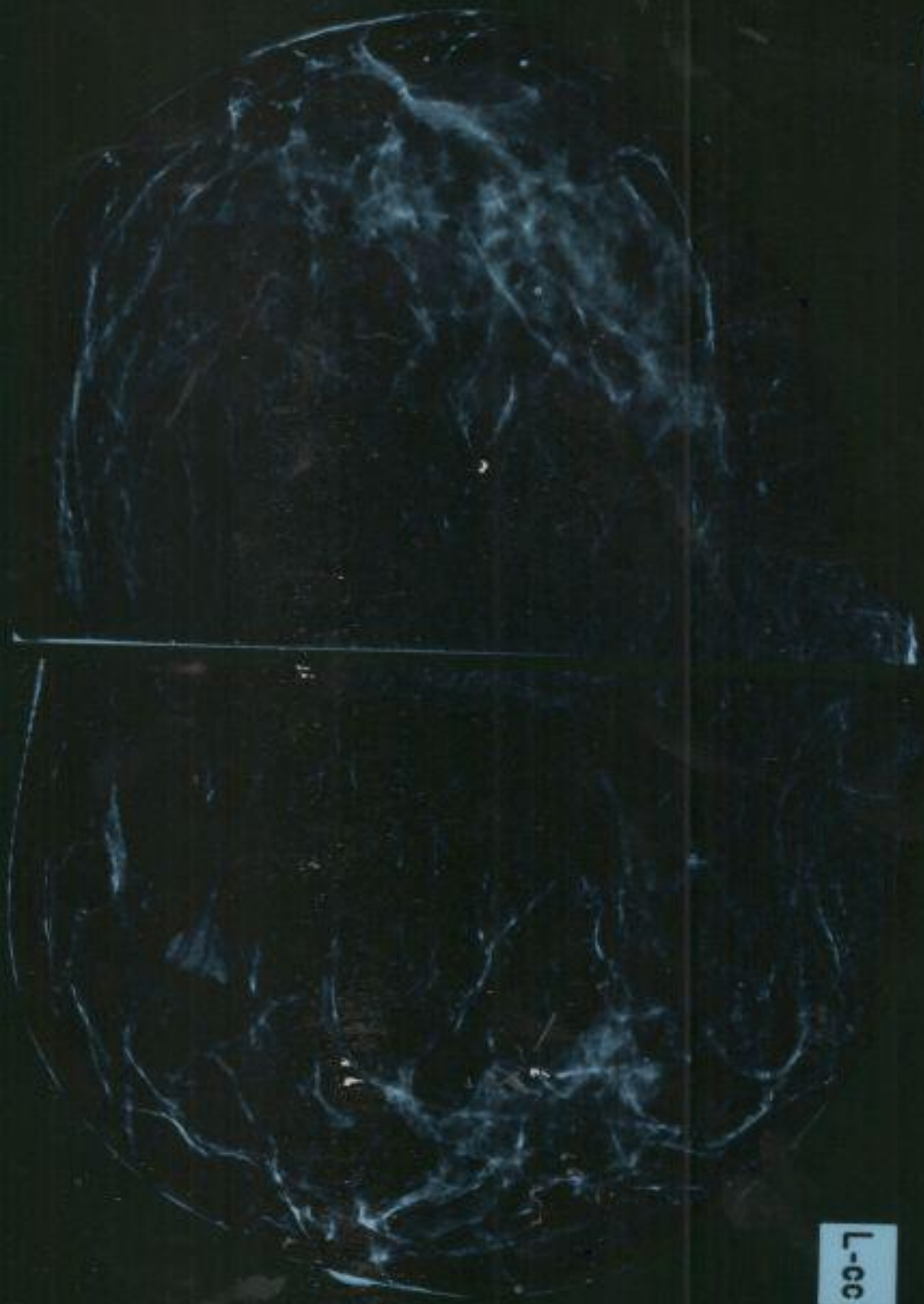

L-cc

JANCY LATHA K 56Y F 3/23/2024 MAMMOGRAPHY-CC XC008555 ne

DDRC AGILUS

PATIENT NAME : JANCYLATHA K		REF. DOCTOR : SELF	
CODE/NAME & ADDRESS : CA00010147 - MEDIWHEEL ARCOFEMI HEALTHCARE LIMITED F701A, LADO SARAI, NEW DELHI,SOUTH DELHI, DELHI, SOUTH DELHI 110030 8800465156	ACCESSION NO : 4182XC008555	AGE/SEX : 56 Years Female	DRAWN :
	PATIENT ID : JANCF1105674182	RECEIVED : 23/03/2024 08:54:42	REPORTED : 27/03/2024 10:07:24
	CLIENT PATIENT ID:		
	ABHA NO :		

Test Report Status	Final	Results	Biological Reference Interval	Units
--------------------	-------	---------	-------------------------------	-------

MEDIWHEEL HEALTH CHECKUP ABOVE 40(F)2DECHO

DENTAL CHECK UP

DENTAL CHECK UP REPORT GIVEN

OPHTHAL

OPHTHAL REPORT GIVEN

PHYSICAL EXAMINATION

PHYSICAL EXAMINATION DONE

**DR NISHA UNNI, MBBS,MD
(RD),DNB (Reg.No:50162)
Consultant Radiologist**



View Details



View Report

PERFORMED AT :

DDRC AGILUS PATHLABS LIMITED
 ASTER SQUARE BUILDING, ULLOOR,
 MEDICAL COLLEGE P.O
 TRIVANDRUM, 695011
 KERALA, INDIA
 Tel : 93334 93334, Fax : CIN - U85190MH2006PTC161480
 Email : customercare.ddrc@agilus.in



Patient Ref. No. 66600008307159

PATIENT NAME : JANCYLATHA K

REF. DOCTOR : SELF

CODE/NAME & ADDRESS : CA00010147 -

MEDIWHEEL ARCOFEMI HEALTHCARE LIMITED
F701A, LADO SARAI, NEW DELHI,SOUTH DELHI,
DELHI,
SOUTH DELHI 110030
8800465156ACCESSION NO : **4182XC008555**

PATIENT ID : JANCF1105674182

CLIENT PATIENT ID:

ABHA NO :

AGE/SEX : 56 Years Female

DRAWN :

RECEIVED : 23/03/2024 08:54:42

REPORTED : 27/03/2024 10:07:24

Test Report Status **Final**

Results

Units

MEDIWHEEL HEALTH CHECKUP ABOVE 40(F)2DECHO**ECG WITH REPORT****REPORT****REPORT GIVEN****2D - ECHO WITH COLOR DOPPLER****REPORT****REPORT GIVEN****USG ABDOMEN AND PELVIS****REPORT****REPORT GIVEN****CHEST X-RAY WITH REPORT****REPORT****REPORT GIVEN****MAMMOGRAPHY -BOTH****REPORT****REPORT GIVEN****HAEMATOLOGY****MEDIWHEEL HEALTH CHECKUP ABOVE 40(F)2DECHO****GLYCOSYLATED HEMOGLOBIN(HBA1C), EDTA WHOLE BLOOD**

HBA1C

13.3 High

Non-diabetic Adult < 5.7

%

Pre-diabetes 5.7 - 6.4

*Nisha***DR NISHA UNNI, MBBS,MD
(RD),DNB (Reg.No:50162)
Consultant Radiologist***Vaishali***DR.VAISHALI RAJAN, MBBS DCP
(Pathology)
(Reg No - TCC 27150)
HOD - HAEMATOLOGY***Meera***DR. MEERA B S MBBS, MD
Biochemistry (Reg No - TCMC
53376)
CONSULTANT BIOCHEMIST**

View Details



View Report

Page 2 Of 10

PERFORMED AT :DDRC AGILUS PATHLABS LIMITED
ASTER SQUARE BUILDING, ULLOOR,
MEDICAL COLLEGE P.O
TRIVANDRUM, 695011
KERALA, INDIA
Tel : 93334 93334, Fax : CIN - U85190MH2006PTC161480
Email : customercare.ddrc@agilus.in

Patient Ref. No. 66600008307159

PATIENT NAME : JANCYLATHA K

REF. DOCTOR : SELF

CODE/NAME & ADDRESS : CA00010147 -
 MEDIWHEEL ARCOFEMI HEALTHCARE LIMITED
 F701A, LADO SARAI, NEW DELHI,SOUTH DELHI,
 DELHI,
 SOUTH DELHI 110030
 8800465156

ACCESSION NO : **4182XC008555**
PATIENT ID : JANCF1105674182
CLIENT PATIENT ID:
ABHA NO :

AGE/SEX : 56 Years Female
DRAWN :
RECEIVED : 23/03/2024 08:54:42
REPORTED : 27/03/2024 10:07:24

Test Report Status	Final	Results	Units
--------------------	-------	---------	-------

		Diabetes diagnosis: > or = 6.5 Therapeutic goals: < 7.0 Action suggested : > 8.0 (ADA Guideline 2021)	
MEAN PLASMA GLUCOSE	335.0 High	< 116.0	mg/dL

BLOOD COUNTS,EDTA WHOLE BLOOD

HEMOGLOBIN	15.3 High	12.0 - 15.0	g/dL
RED BLOOD CELL COUNT	5.37 High	3.80 - 4.80	mil/ μ L
WHITE BLOOD CELL COUNT	7.71	4.0 - 10.0	thou/ μ L
PLATELET COUNT	252	150 - 410	thou/ μ L

RBC AND PLATELET INDICES

HEMATOCRIT	44.7	36.0 - 46.0	%
MEAN CORPUSCULAR VOL	83.2	83.0 - 101	fL
MEAN CORPUSCULAR HGB.	28.5	27.0 - 32.0	pg
MEAN CORPUSCULAR HEMOGLOBIN CONCENTRATION	34.2	31.50 - 34.50	g/dL
RED CELL DISTRIBUTION WIDTH	12.2	11.60 - 14.0	%
MENTZER INDEX	15.5		
MEAN PLATELET VOLUME	9.7	6.80 - 10.90	fL

WBC DIFFERENTIAL COUNT

SEGMENTED NEUTROPHILS	61	40.0 - 80.0	%
LYMPHOCYTES	34	20.0 - 40.0	%
MONOCYTES	3	2.0 - 10.0	%
EOSINOPHILS	2	1.0 - 6.0	%
BASOPHILS	0	0.0 - 1.0	%
ABSOLUTE NEUTROPHIL COUNT	4.68	2.0 - 7.0	thou/ μ L

Vaishali
DR. VAISHALI RAJAN, MBBS DCP
 (Pathology)
 (Reg No - TCC 27150)
 HOD - HAEMATOLOGY

Meera
DR. MEERA B S MBBS, MD
 Biochemistry (Reg No - TCMC
 53376)
 CONSULTANT BIOCHEMIST



View Details



View Report

PERFORMED AT :

DDRC AGILUS PATHLABS LIMITED
 ASTER SQUARE BUILDING, ULLOOR,
 MEDICAL COLLEGE P.O
 TRIVANDRUM, 695011
 KERALA, INDIA
 Tel : 93334 93334, Fax : CIN - U85190MH2006PTC161480
 Email : customercare.ddrc@agilus.in



Patient Ref. No. 66600008307159

PATIENT NAME : JANCYLATHA K

REF. DOCTOR : SELF

CODE/NAME & ADDRESS : CA00010147 -
MEDIWHEEL ARCOFEMI HEALTHCARE LIMITED
F701A, LADO SARAI, NEW DELHI, SOUTH DELHI,
DELHI,
SOUTH DELHI 110030
8800465156

ACCESSION NO : **4182XC008555**
PATIENT ID : JANCF1105674182
CLIENT PATIENT ID:
ABHA NO :

AGE/SEX : 56 Years Female
DRAWN :
RECEIVED : 23/03/2024 08:54:42
REPORTED : 27/03/2024 10:07:24

Test Report Status	Final	Results	Units	
ABSOLUTE LYMPHOCYTE COUNT		2.61	1.0 - 3.0	thou/ μ L
ABSOLUTE MONOCYTE COUNT		0.22	0.20 - 1.0	thou/ μ L
ABSOLUTE EOSINOPHIL COUNT		0.15	0.02 - 0.50	thou/ μ L
ABSOLUTE BASOPHIL COUNT		0.00		thou/ μ L
NEUTROPHIL LYMPHOCYTE RATIO (NLR)		1.8		

ERYTHROCYTE SEDIMENTATION RATE (ESR), EDTA BLOOD

SEDIMENTATION RATE (ESR) **25 High** 0 - 20 mm at 1 hr

SUGAR URINE - POST PRANDIAL

SUGAR URINE - POST PRANDIAL **DETECTED (++)** NOT DETECTED

Comments

Rechecked

SUGAR URINE - FASTING

SUGAR URINE - FASTING **DETECTED (++)** NOT DETECTED

IMMUNOHAEMATOLOGY

MEDIWHEEL HEALTH CHECKUP ABOVE 40(F)2DECHO

ABO GROUP & RH TYPE, EDTA WHOLE BLOOD

ABO GROUP TYPE A
RH TYPE POSITIVE

METHOD : COLUMN AGGLUTINATION TECHNOLOGY



DR. VAISHALI RAJAN, MBBS DCP
(Pathology)
(Reg No - TCC 27150)
HOD - HAEMATOLOGY



DR. MEERA B S MBBS, MD
Biochemistry (Reg No - TCMC
53376)
CONSULTANT BIOCHEMIST

Page 4 Of 10



View Details



View Report

PERFORMED AT :

DDRC AGILUS PATHLABS LIMITED
ASTER SQUARE BUILDING, ULLOOR,
MEDICAL COLLEGE P.O
TRIVANDRUM, 695011
KERALA, INDIA
Tel : 93334 93334, Fax : CIN - U85190MH2006PTC161480
Email : customercare.ddrc@agilus.in



Patient Ref. No. 66600008307159

PATIENT NAME : JANCYLATHA K

REF. DOCTOR : SELF

CODE/NAME & ADDRESS : CA00010147 -
MEDIWHEEL ARCOFEMI HEALTHCARE LIMITED
F701A, LADO SARAI, NEW DELHI,SOUTH DELHI,
DELHI,
SOUTH DELHI 110030
8800465156

ACCESSION NO : **4182XC008555**
PATIENT ID : JANCF1105674182
CLIENT PATIENT ID:
ABHA NO :

AGE/SEX : 56 Years Female
DRAWN :
RECEIVED : 23/03/2024 08:54:42
REPORTED : 27/03/2024 10:07:24

Test Report Status	Final	Results	Units
--------------------	-------	---------	-------

Interpretation(s)

ABO GROUP & RH TYPE, EDTA WHOLE BLOOD-Blood group is identified by antigens and antibodies present in the blood. Antigens are protein molecules found on the surface of red blood cells. Antibodies are found in plasma. To determine blood group, red cells are mixed with different antibody solutions to give A,B,O or AB.

Disclaimer: "Please note, as the results of previous ABO and Rh group (Blood Group) for pregnant women are not available, please check with the patient records for availability of the same."

The test is performed by both forward as well as reverse grouping methods.

BIO CHEMISTRY

MEDIWHEEL HEALTH CHECKUP ABOVE 40(F)2DECHO

BLOOD UREA NITROGEN (BUN), SERUM

BLOOD UREA NITROGEN	8	Adult(<60 yrs) : 6 to 20	mg/dL
---------------------	---	--------------------------	-------

Comments

Kindly correlate clinically.
Kindly contact lab within 24 HR, if clinically not correlated.

BUN/CREAT RATIO

BUN/CREAT RATIO	11
-----------------	----

CREATININE, SERUM

CREATININE	0.72	18 - 60 yrs : 0.6 - 1.1	mg/dL
------------	------	-------------------------	-------

GLUCOSE, POST-PRANDIAL, PLASMA

GLUCOSE, POST-PRANDIAL, PLASMA	522 C.High	Diabetes Mellitus : > or = 200. Impaired Glucose tolerance/ Prediabetes : 140 - 199. Hypoglycemia : < 55.	mg/dL
--------------------------------	-------------------	--	-------



DR. MEERA B S MBBS, MD
Biochemistry (Reg No - TCMC
53376)
CONSULTANT BIOCHEMIST



DR.VAISHALI RAJAN, MBBS DCP
(Pathology)
(Reg No - TCC 27150)
HOD - HAEMATOLOGY

Page 5 Of 10



View Details



View Report

PERFORMED AT :

DDRC AGILUS PATHLABS LIMITED
ASTER SQUARE BUILDING, ULLOOR,
MEDICAL COLLEGE P.O
TRIVANDRUM, 695011
KERALA, INDIA
Tel : 93334 93334, Fax : CIN - U85190MH2006PTC161480
Email : customercare.ddrc@agilus.in



Patient Ref. No. 66600008307159

PATIENT NAME : JANCYLATHA K		REF. DOCTOR : SELF	
CODE/NAME & ADDRESS : CA00010147 - MEDIWHEEL ARCOFEMI HEALTHCARE LIMITED F701A, LADO SARAI, NEW DELHI,SOUTH DELHI, DELHI, SOUTH DELHI 110030 8800465156		ACCESSION NO : 4182XC008555	AGE/SEX : 56 Years Female
		PATIENT ID : JANCF1105674182	DRAWN :
		CLIENT PATIENT ID:	RECEIVED : 23/03/2024 08:54:42
		ABHA NO :	REPORTED : 27/03/2024 10:07:24

Test Report Status	Final	Results	Units
--------------------	-------	---------	-------

Comments

Kindly correlate clinically.
Kindly contact lab within 24 hrs if clinically not correlated.

GLUCOSE FASTING,FLUORIDE PLASMA

FBS (FASTING BLOOD SUGAR)	328 High	Diabetes Mellitus : > or = 126. Impaired fasting Glucose/ Prediabetes : 101 - 125. Hypoglycemia : < 55.	mg/dL
----------------------------------	-----------------	--	-------

LIVER FUNCTION TEST WITH GGT

BILIRUBIN, TOTAL	0.43	General Range : < 1.1	mg/dL
BILIRUBIN, DIRECT	0.15	General Range : < 0.3	mg/dL
BILIRUBIN, INDIRECT	0.28	General Range : <0.85	mg/dL
TOTAL PROTEIN	7.1	Ambulatory : 6.4 - 8.3 Recumbant : 6 - 7.8	g/dL
ALBUMIN	4.5	20-60yrs : 3.5 - 5.2	g/dL
GLOBULIN	2.6	General Range : 2 - 3.5 Premature Neonates : 0.29 - 1.04	g/dL
ALBUMIN/GLOBULIN RATIO	1.7	General Range : 1.1 - 2.5	RATIO
ASPARTATE AMINOTRANSFERASE (AST/SGOT)	13	Adults : < 33	U/L
ALANINE AMINOTRANSFERASE (ALT/SGPT)	20	Adults : < 34	U/L
ALKALINE PHOSPHATASE	100	Adult (<60yrs) : 35 - 105	U/L
GAMMA GLUTAMYL TRANSFERASE (GGT)	27	Adult (female) : < 40	U/L

TOTAL PROTEIN, SERUM

TOTAL PROTEIN	7.1	Ambulatory : 6.4 - 8.3	g/dL
---------------	-----	------------------------	------

Meera
DR. MEERA B S MBBS, MD
Biochemistry (Reg No - TCMC 53376)
CONSULTANT BIOCHEMIST



View Details



View Report

PERFORMED AT :

DDRC AGILUS PATHLABS LIMITED
ASTER SQUARE BUILDING, ULLLOOR,
MEDICAL COLLEGE P.O
TRIVANDRUM, 695011
KERALA, INDIA
Tel : 93334 93334, Fax : CIN - U85190MH2006PTC161480
Email : customercare.ddrc@agilus.in



Patient Ref. No. 66600008307159

PATIENT NAME : JANCYLATHA K

REF. DOCTOR : SELF

CODE/NAME & ADDRESS : CA00010147 -
MEDIWHEEL ARCOFEMI HEALTHCARE LIMITED
F701A, LADO SARAI, NEW DELHI, SOUTH DELHI,
DELHI,
SOUTH DELHI 110030
8800465156

ACCESSION NO : 4182XC008555
PATIENT ID : JANCF1105674182
CLIENT PATIENT ID:
ABHA NO :

AGE/SEX : 56 Years Female
DRAWN :
RECEIVED : 23/03/2024 08:54:42
REPORTED : 27/03/2024 10:07:24

Test Report Status	Final	Results	Units
--------------------	-------	---------	-------

Recumbant : 6 - 7.8

URIC ACID, SERUM

URIC ACID 5.4 Adults : 2.4-5.7 mg/dL

BIOCHEMISTRY - LIPID

MEDIWHEEL HEALTH CHECKUP ABOVE 40(F)2DECHO

LIPID PROFILE, SERUM

CHOLESTEROL	315 High	Desirable : < 200 Borderline : 200-239 High : >or= 240	mg/dL
TRIGLYCERIDES	300 High	Normal : < 150 High : 150-199 Hypertriglyceridemia : 200-499 Very High : > 499	mg/dL
HDL CHOLESTEROL	55	General range : 40-60	mg/dL
LDL CHOLESTEROL, DIRECT	231 High	Optimum : < 100 Above Optimum : 100-129 Borderline High : 130-159 High : 160-189 Very High : >or= 190	mg/dL
NON HDL CHOLESTEROL	260 High	Desirable : < 130 Above Desirable : 130 -159 Borderline High : 160 - 189 High : 190 - 219 Very high : > / = 220	mg/dL
VERY LOW DENSITY LIPOPROTEIN CHOL/HDL RATIO	60.0 High 5.7	</= 30.0 Low Risk : 3.3 - 4.4 Average Risk : 4.5 - 7.0 Moderate Risk : 7.1 - 11.0 High Risk : > 11.0	mg/dL

DR. MEERA B S MBBS, MD
Biochemistry (Reg No - TCMC 53376)
CONSULTANT BIOCHEMIST



View Details



View Report

PERFORMED AT :

DDRC AGILUS PATHLABS LIMITED
ASTER SQUARE BUILDING, ULLLOOR,
MEDICAL COLLEGE P.O
TRIVANDRUM, 695011
KERALA, INDIA
Tel : 93334 93334, Fax : CIN - U85190MH2006PTC161480
Email : customercare.ddrc@agilus.in



Patient Ref. No. 66600008307159

PATIENT NAME : JANCYLATHA K
REF. DOCTOR : SELF
CODE/NAME & ADDRESS : CA00010147 -

 MEDIWHEEL ARCOFEMI HEALTHCARE LIMITED
 F701A, LADO SARAI, NEW DELHI, SOUTH DELHI,
 DELHI,
 SOUTH DELHI 110030
 8800465156

ACCESSION NO : 4182XC008555

PATIENT ID : JANCNF1105674182

CLIENT PATIENT ID:
ABHA NO :
AGE/SEX : 56 Years Female

DRAWN :
RECEIVED : 23/03/2024 08:54:42

REPORTED : 27/03/2024 10:07:24

Test Report Status	Final	Results	Units
--------------------	-------	---------	-------

LDL/HDL RATIO	4.2	Desirable/Low Risk - 0.5-3 Borderline/Moderate Risk- 3.1-6 High Risk- >6.0
---------------	-----	--

HISTOPATHOLOGY

MEDIWHEEL HEALTH CHECKUP ABOVE 40(F)2DECHO

CYTOLOGY - CS (PAP SMEAR)

CYTOLOGY - CS (PAP SMEAR)

CERVICAL CYTOLOGY REPORT (2014) BETHESDA SYSTEM.

CR No:466/3/24
SPECIMEN TYPE : Conventional pap smear.

SPECIMEN ADEQUACY : Satisfactory for evaluation. Transformation zone component absent.

GENERAL CATEGORIZATION : Negative for intraepithelial lesion / malignancy.

INTERPRETATION /RESULT : Negative for intraepithelial lesion / malignancy.
 Inflammatory smear with reactive change.


OTHER MALIGNANT NEOPLASM : Nil

EDUCATIONAL NOTES & SUGGESTIONS: Repeat smear after treatment of inflammation.

SPECIALISED CHEMISTRY - HORMONE

MEDIWHEEL HEALTH CHECKUP ABOVE 40(F)2DECHO

Page 8 Of 10



DR. MEERA B S MBBS, MD
Biochemistry (Reg No - TCMC
53376)
CONSULTANT BIOCHEMIST



DR. ALISHA ALIYAR MBBS, M.D
Pathology (Reg No: TCMC62966)
CONSULTANT PATHOLOGIST



View Details



View Report

PERFORMED AT :

 DDRC AGILUS PATHLABS LIMITED
 ASTER SQUARE BUILDING, ULLOOR,
 MEDICAL COLLEGE P.O
 TRIVANDRUM, 695011
 KERALA, INDIA
 Tel : 93334 93334, Fax : CIN - U85190MH2006PTC161480
 Email : customercare.ddrc@agilus.in

Patient Ref. No. 66600008307159

PATIENT NAME : JANCYLATHA K

REF. DOCTOR : SELF

CODE/NAME & ADDRESS : CA00010147 -
MEDIWHEEL ARCOFEMI HEALTHCARE LIMITED
F701A, LADO SARAI, NEW DELHI, SOUTH DELHI,
DELHI,
SOUTH DELHI 110030
8800465156

ACCESSION NO : 4182XC008555
PATIENT ID : JANCF1105674182
CLIENT PATIENT ID:
ABHA NO :

AGE/SEX : 56 Years Female
DRAWN :
RECEIVED : 23/03/2024 08:54:42
REPORTED : 27/03/2024 10:07:24

Test Report Status	Final	Results	Units
--------------------	-------	---------	-------

THYROID PANEL, SERUM

T3	86.50	Adult : 80-200	ng/dL
T4	7.54	Adults : 4.5-12.1	µg/dl
TSH 3RD GENERATION	2.020	55-80 yrs : 0.35 - 4.5	µIU/mL

CLINICAL PATH - URINALYSIS

MEDIWHEEL HEALTH CHECKUP ABOVE 40(F)2DECHO

PHYSICAL EXAMINATION, URINE

COLOR	YELLOW
APPEARANCE	CLEAR

CHEMICAL EXAMINATION, URINE

PH	5.0	4.7 - 7.5
SPECIFIC GRAVITY	1.044 High	1.003 - 1.035
PROTEIN	DETECTED (TRACE)	NOT DETECTED
GLUCOSE	DETECTED (++)	NOT DETECTED
KETONES	NEGATIVE	NOT DETECTED
BLOOD	NOT DETECTED	NOT DETECTED
BILIRUBIN	NEGATIVE	NOT DETECTED
UROBILINOGEN	NORMAL	NORMAL
METHOD : DIPSTICK		
NITRITE	NEGATIVE	NOT DETECTED

MICROSCOPIC EXAMINATION, URINE

RED BLOOD CELLS	NOT DETECTED	NOT DETECTED	/HPF
WBC	0-1	0-5	/HPF
EPITHELIAL CELLS	0-1	0-5	/HPF

Meera B S
DR. MEERA B S MBBS, MD
Biochemistry (Reg No - TCMC 53376)
CONSULTANT BIOCHEMIST

Vaishali
DR. VAISHALI RAJAN, MBBS DCP
(Pathology)
(Reg No - TCC 27150)
HOD - HAEMATOLOGY



View Details



View Report

PERFORMED AT :

DDRC AGILUS PATHLABS LIMITED
ASTER SQUARE BUILDING, ULLOOR,
MEDICAL COLLEGE P.O
TRIVANDRUM, 695011
KERALA, INDIA
Tel : 93334 93334, Fax : CIN - U85190MH2006PTC161480
Email : customercare.ddrc@agilus.in



Patient Ref. No. 66600008307159

PATIENT NAME : JANCYLATHA K

REF. DOCTOR : SELF

CODE/NAME & ADDRESS : CA00010147 - MEDIWHEEL ARCOFEMI HEALTHCARE LIMITED F701A, LADO SARAI, NEW DELHI,SOUTH DELHI, DELHI, SOUTH DELHI 110030 8800465156	ACCESSION NO : 4182XC008555 PATIENT ID : JANCF1105674182 CLIENT PATIENT ID: ABHA NO :	AGE/SEX : 56 Years Female DRAWN : RECEIVED : 23/03/2024 08:54:42 REPORTED : 27/03/2024 10:07:24
---	---	--

Test Report Status	Final	Results	Units
--------------------	-------	---------	-------

CASTS	NEGATIVE
CRYSTALS	NEGATIVE
REMARKS	NIL

METHOD : AUTOMATED ANALYSER, MICROSCOPY

****End Of Report****

Please visit www.srlworld.com for related Test Information for this accession

DR.VAISHALI RAJAN, MBBS DCP
(Pathology)
(Reg No - TCC 27150)
HOD - HAEMATOLOGY



View Details



View Report

PERFORMED AT :

DDRC AGILUS PATHLABS LIMITED
ASTER SQUARE BUILDING, ULLOOR,
MEDICAL COLLEGE P.O
TRIVANDRUM, 695011
KERALA, INDIA
Tel : 93334 93334, Fax : CIN - U85190MH2006PTC161480
Email : customercare.ddrc@agilus.in



Patient Ref. No. 66600008307159

NAME : MRS.JANCY LATHA	AGE:56/F	DATE: 23/03/2024
------------------------	----------	------------------

CHEST X-RAY REPORT

CHEST X-RAY PA VIEW : Trachea central
 No cardiomegaly
 Normal vascularity
 No parenchymal lesion.
 Costophrenic and cardiophrenic angles clear

➤ **IMPRESSION** : Normal Chest Xray

ELECTRO CARDIOGRAM : NSR:-90/minute
 No evidence of ischaemia

➤ **IMPRESSION** : Normal Ecg.




Dr. SERIN LOPEZ. MBBS
 Reg. No. 77656
 MEDICAL OFFICER
 DDRC AGILUS PATHLABS LTD.
 Aster Square, Medical College. P.O, TVM

Company name: MEDIWHEEL

DR SERIN LOPEZ MBBS
 Reg No 77656
 DDRC AGILUS PATHLABS LTD