

भारत सरकार  
Government of India

प्रजय कुमार  
Ajay Kumar  
जन्म तिथि / DOB : 16/06/1976  
पुरुष / Male



5497 8853 6565

मेरा आधार, मेरी पहचान

*(Handwritten signature)*

भारत सरकार  
जा पहचान  
Unique Identification Authority of India

पता: आम्बज, रामजी नगर, पुनिस  
कला के सामने, लखवाडा, तापुकरा,  
अस्यर, त्रिजारा, राजस्थान, 301707

Address: S/O: Rami Lal, pooka thana ke  
samne, Tapukara, Alwar, Tjara,  
Rajasthan, 301707

5497 8853 6565

1947

http://uidai.gov.in

MISAM  
www.uidai.gov.in



# THAREJA NURSING HOME



DIGITAL X-RAY, OPG, COMPUTERISED ECG & EEG, DIAGNOSTIC  
LABORATORY EQUIPED WITH COMPUTERISED AUTO ANALYZER & CBC

1, Ram Kuteer, Company Bagh Road, ALWAR - 301001 (Raj.) Ph: 0144-2700184, 2331842

PROPOSAL NO. PKG10000236  
Patient Name **AJAY KUMAR**  
Ref. By Dr. **M. N. THAREJA**

Date **23-07-2022**  
Age **44 Yrs.**  
Sex **M**

Details of packages		Patients report	Units	Normal value
	HB	13.4	gm%	M-11.5-18, F-11.5-16.5
	TRBC	5.15	million /cu mm	M-4.0-5.5, F-3.9-5.6
	TWBC	6400	cu mm	4000-11000
DLC	Polymorphs	70	%	42-75
	Lymphocytes	28	%	20-50
	Eosinophil	02	%	1-6
	ESR	03	mm 1 <sup>st</sup> Hr.	M-0-9, F-0-20
	Platelets	237000	Lack / cu mm	1.5-4
	PCV	38.1	%	37-54
	MCV	74.0	Cubicmicrons	86-98
	MCH	26.0	Picograms	26-34
	MCHC	35.2	%	32-36
Blood Grouping & Rh Factor		**B**Rh+Ve(Positive)		
	BUN	13.0		04-20
	S.Creatinine	0.87	Mg/100ml	0.9-1.4 mg /100 ml
	HBsAg	-		
	HIV I & II	-	Elisa Method	
	HbA1C	5.1	%	4-6%
	PSA	-	Ng/ml	Less Than 4.0 Ng/ml

Details of packages		Patients report	Units	Normal value	
LFT	GGTP	21.0	U/L	5-60	
	SGOT	15.0	Units / ml	Upto 40	
	SGPT	18.0	Units / ml	Upto 40	
	S. Bilirubi.	Total	0.6	mg%	Upto 1.2
		Direct	0.4	mg%	0-0.25
		Indirect	0.2	mg%	
		T. Protein	7.4	Gm%	6.2-8.3
		S. Albumin	4.3	Gm%	3.2-5.3
		Globulin	3.1	Gm%	
		Alkaline phosphate	102.0	IU/L	60 - 170
S. Calcium	-	Gm%	8.5-10.5		
Uric Acid	3.8	Mg%	2.5-7 mg%		
Blood Sugar Fasting		76.0	Mg%	60-110/ mg %	
Blood Sugar PP		110.0	Mg%	Upto 160	
Lipid Profile	S. Cholesterol	270.0	mg%	120-220	
	S. Triglycerides	130.0	mg/ml	Upto 170	
	HDL Cholesterol	55.0	IU/L	30 to 70	
	LDL cholesterol	189.0	IU/L	450 at 37° C	
	VLDL	26.0	mg %	Upto 35	

### Routine Urine Analysis

Physical/ Chemical		Microscopic:	
Appearance	Clear	RBCs	Nil
Specific Gravity	1010	WBCs	2-3/ HPF
Ph	ACIDIC	Epith. Cells	1-2/HPF
Albumin	Nil	Casts	Nil
Glucose	NIL	Crystals	Nil
Ketones	----	Bacteria	Nil
Blood	Nil	Urine for Nicotine	-

Signature of Technician

Signature of Doctor

This Report is not Valid for Medical Legal Purpose



# THAREJA NURSING HOME



DIGITAL X-RAY, OPG, COMPUTERISED ECG & EEG, DIAGNOSTIC  
LABORATORY EQUIPED WITH COMPUTERISED AUTO ANALYZER & CBC

1, Ram Kuteer, Company Bagh Road, ALWAR - 301001 (Raj.) Ph: 0144-2700184, 2331842

PROPOSAL NO. PKG10000236  
Patient Name AJAY KUMAR  
Ref. By Dr. M. N. THAREJA

Date 23/07/2022  
Age 44 Yrs.  
Sex M

PART - X-RAYED : X-RAY CHEST PA VIEW  
REPORT : X-RAY CHEST P.A. VIEW  
:- Chest is bilaterally symmetrical.  
:- C.P. Angles are clear.

**CONCLUSION: Normal Study**

  
Signature of Technician

  
Signature of Doctor





Right



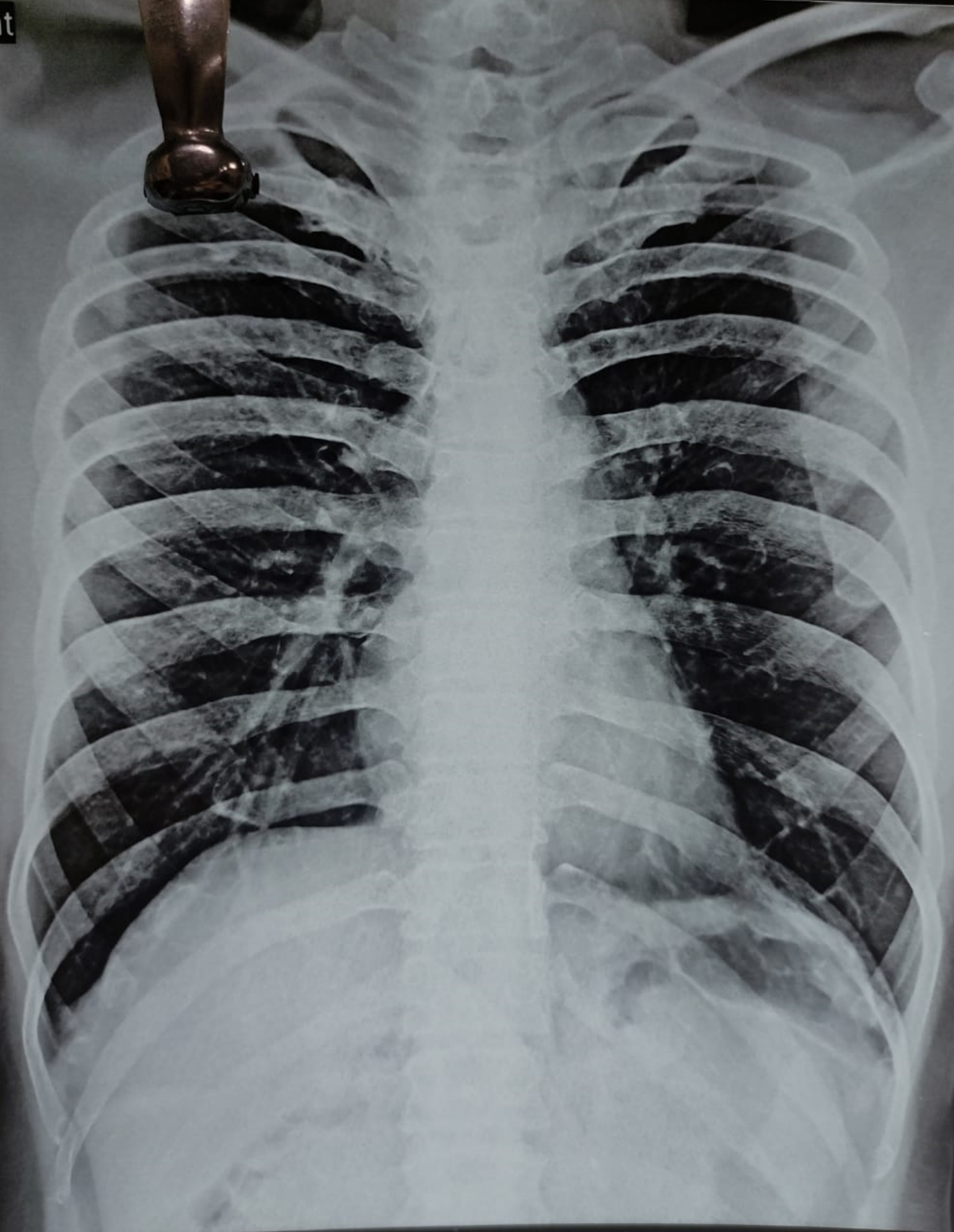

AJAY KUMAR 46Y BY DR M.N.THAREJA 8504.22 M CHEST, PA 7/23/2022  
THAREJA NURSING HOME. COMPANY BAGH ROAD, ALWAR



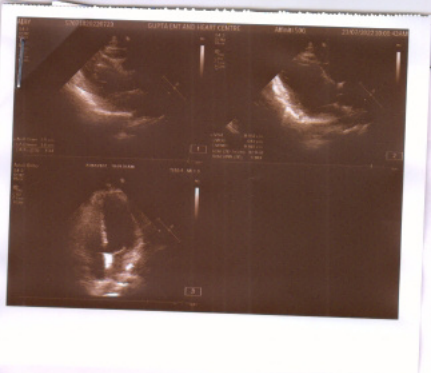

HEART CENTRE



# GUPTA ENT AND HEART CENTRE

Dayanand Marg, Nangli Circle, Alwar (Raj.) Ph. 0144-3591336 | M. 7378184427

## Echocardiography Report

Name : Mr. Ajay Kumar Refd by: Dr. M. N. Thareja  
Age / Sex : 46yrs./male Date : 23 July 2022

Clinical Diagnosis : For Cardiac Evaluation  
2D Echocardiography Findings  
Mitral Valve : Normal  
Aortic Valve : Normal  
Tricuspid Valve : Normal  
Pulmonary Valve : Normal  
Left Atrium : 3.6cm: Normal  
Left Ventricle : Normal LV size with normal LV systolic function. No RWMA

LVIDd	4.5cm.	IVSd	0.9cm.	EF	60%	Visual
LVIDs	2.6cm.	PWd	0.9cm.	EF	%	F.S.

Right Atrium : Normal  
Right Ventricle : Normal  
Aorta : 2.5cm: Normal  
Pulmonary Artery : Normal  
Pulmonary Veins : Normal  
Superior Venacava : Normal  
Inferior Venacava : Normal  
Pericardium : Normal  
Intracardiac Masses : No Intracardiac masses seen  
IAS/IVS : Intact

### Doppler Findings:

Valve	Peak Velocity (cm/s)	Peak Gradient (mmHg)	Mean Gradient (mmHg)	Regurgitation Grade	others/comments
Mitral Valve	E-/A-76/65			No MR	
Aortic Valve	115				
Tricuspid Valve				No TR, No PAH.	
Pulmonary Valve	74				

Diagnosis : Transthoracic echo done in supine position at resting heart rate of 70bpm, shows  
**Normal LV size with normal LV systolic function. LVEF~60% (Visual).  
No RWMA.**  
Other cardiac chambers are normal in Size.  
No MR, No TR, No PAH.  
Normal MIP.  
No pericardial effusion /Vegetation /Clot Intracardiac masses seen.  
Normal left sided arch of aorta, No Coarctation.

Dr. Prachi Gupta  
MBBS, PGCC  
Non Invasive Cardiology  
Gupta ENT and Heart Centre  
Nangli Circle, Alwar

Please correlate clinically

This report is not valid for medico legal purpose.





# THAREJA NURSING HOME

1, Ram Kuteer Company Bagh Road, ALWAR - 301001 (Raj.)  
Mob. 9982111801, Ph. 0144-2700184, 2331842, Telefax: 0144-2342339  
E-mail: drmnthareja@yahoo.com



Name Mr Ajay Kumar Age..... Yr OPD/UHID..... Date. 23-7-22  
Address..... Mobile No.....

VITALS	B.P.	Pulse	Temp.	Wt.	Ht.	Allergies
--------	------	-------	-------	-----	-----	-----------

### Complaints

Routine eye check up  
RK surgery B/E done 30 yrs back

### Findings

VA - 6/9  
6/9  
N36 -> N6  
Investigation N36 -> N6  
glasses  
SL  
Cornea clear B/E centrally  
RK marks

Color vision - WNL  
WNL

### Treatment

Adv

Continue glasses

**DR. M.N. THAREJA**

7233 (RMC)  
Male Infertility Specialist

**DR. SAVITA THAREJA**

7600 (RMC)  
Female Infertility Specialist

**DR. JAYANT THAREJA**

A-0824 (RSDC)  
M.D.S.  
Oral & Maxillo - Facial Surgery  
Ex Resident Trauma Centre,  
AIIMS, Delhi

**DR. SHIVANI THAREJA**

10807 / 31220 (RMC)  
Ophthalmologist  
Cornea Specialist

**DR. PRERNA THAREJA**

A-3574  
MDS (Endodontics)  
Root Canal Specialist  
Ex Resident  
AIIMS, Jodhpur

**DR. H.R. GUPTA**

1744 (RMC)  
Senior Consultant  
M.S. Gen Surgeon

**DR. VARUN SAPRA**

Reg. No. 70990 (DMC)  
MBBS DNB ORTHO, D.ORTHO  
Joint Replacement &  
Arthroscopy Surgeon

Shivani  
**Dr. Shivani Thareja**  
M.S. (OPHTHAL)  
Fellow (CORNEA)  
L.V. Prasad Eye Institute  
CORNEA CONSULTANT

**Pain Scale**











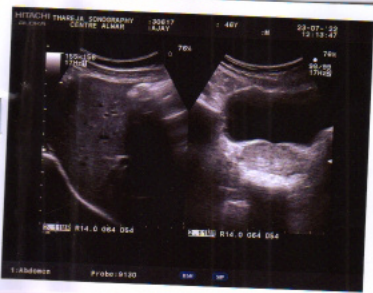

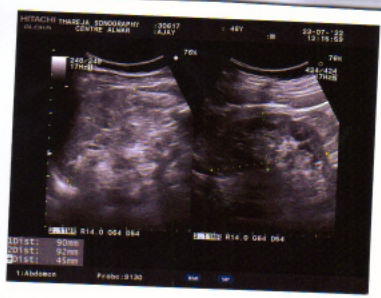

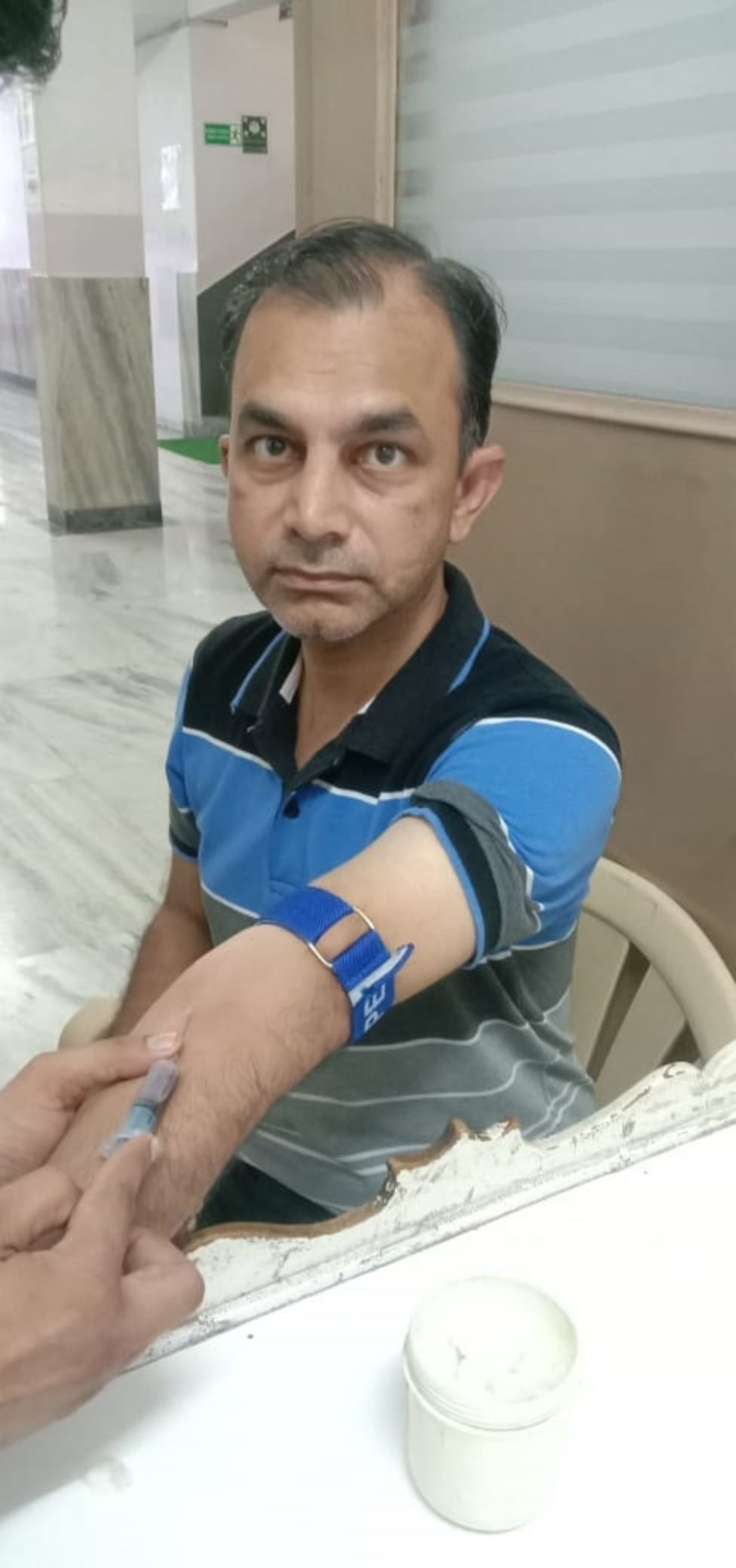

# THAREJA SONOGRAPHY CENTRE

1, Ram Kuteer, Company Bagh Road, ALWAR - 📞 (0144) 2700184



This report is not valid for MLC Purpose

Ref. No.

Date.....

23/07/2022

Name of Patient: MR. AJAY      Age : 44 Yrs.      Sex: M  
Ref by : SELF

## Sonography Report – abdomen

LIVER:      Size: RL:11.6cm      L. L.:5.0 Cm.  
              Margins: Regular      I.H.B.R: ND  
              Parenchyma : Echo  
C. B. D.      Size: 3.2 mm      LUMEN: Clear  
P.V.      Size: mm      LUMEN: Clear  
GALL BLADDER : Size 3.6X 1.6 cm      Lumen : Clear  
Wall thickness N  
PANCREAS: N  
SPLEEN: 9.0 cm  
KIDNEYS:      Right: 9.0X 3.6 cm      Left:9.2 X 4.0 cm

PELVICALYCAL SYSTEM: |  
CORTICO – MEDU. DIFF: | N

RETROPERITONEUM : |  
LYMPH – NODES : | Not Seen  
PLEURAL EFFUSION : |  
ASCITES : |


URINARY BLADDER:  
Prevoiding Volume 196 cc      Residual Urine C.C.  
Wall Thickness N      Lumen: Clear

PROSTATE: N      Capsule: Intact  
              Size:22.0 cc  
              Parenchyma: Echo

SEMINAL – VASICLES: – Normal

**Conclusion:- Normal Study**

Thanks,

  
Dr. Savita Thareja  
Reg. No. 7600  
Rajasthan Medical Council

Enclosed: Photo - 2

PLEASE NOTE: INTESTINAL PATHOLOGY CAN NOT BE RULE OUT

This is only an opinion, not a diagnosis, which should be clinically co-related. No procedure/surgery should be undertaken simply on the basis of this opinion because Ultrasound accuracy is only 96%.

- \* Subject to Alwar jurisdiction.
- \* Not valid for medico-legal purpose.



# THAREJA NURSING HOME



DIGITAL X-RAY, OPG, COMPUTERISED ECG & EEG, DIAGNOSTIC  
LABORATORY EQUIPED WITH COMPUTERISED AUTO ANALYZER & CBC

1, Ram Kuteer, Company Bagh Road, ALWAR - 301001 (Raj.) Ph: 0144-2700184, 2331842

Name : **AJAY KUMAR**

age **46**

Sex : **MALE**

Ref. By : **M.N.THAREJA**

Lab No. :

Date : **July 23, 2022**

## HORMONES & MARKERS

Test	Value	Units	Biological Ref. Values
T3 (Total Triiodothyronine)	0.81	ng/dL	0.60-1.81 ng/dL Adults
T4 (Total Thyroxine)	7.19	µg/dL	3.2-12.60 µg/dL : Adults
TSH (Thyroid Stimulating Hormone)	0.56	µIU/mL	Adults : 0.35-5.50 µIU/mL

### Interpretation of TSH :-

#### Children

0 Days : 1.0-39.0 uIU/mL  
 5 days : 1.7-9.1 uIU/mL  
 1 year : 0.4-8.6 uIU/mL  
 2 years : 0.4-7.6 uIU/mL  
 3 years : 0.3-6.7 uIU/mL  
 4-19 years : 0.4-6.2 uIU/mL

#### Interpretation of TSH :-

##### Children

3.20 - 34.6 µIU/mL 1- 2 Days  
 0.70 - 15.4 µIU/mL 3 - 4 Days  
 0.70 - 9.10 µIU/mL 15 Days - 5 Months  
 0.70 - 6.40 µIU/mL 5 Months - 20 Years

##### Adults

20-54 years : 0.35-5.50 uIU/mL  
 55-87 years : 0.5-8.9 uIU/mL

##### Pregnancy

1st Trimester : 0.30 - 4.50 µIU/mL  
 2nd Trimester : 0.50 - 4.60 µIU/mL  
 3rd Trimester : 0.80 - 5.20 µIU/mL

##### Pregnancy

0.30 - 4.50 µIU/mL 1st Trimester  
 0.50 - 4.60 µIU/mL 2nd Trimester  
 0.80 - 5.20 µIU/mL 3rd Trimester

Method : **Fluorescence Immunoassay Technology**

Sample Type : **Fresh Blood Serum**

### Remarks :

Primary malfunction of the Thyroid gland may result in excessive (hyper) or Low (hypo) release of T3 or T4. In addition, as TSH directly affect thyroid function, malfunction of the pituitary or the hypothalamus influences the thyroid gland activity.

Disease in any portion of the thyroid-pituitary-hypothalamus system may influence the level of T3 and T4 in the blood, in Primary Hypothyroidism,

TSH levels are significantly elevated, while in secondary and tertiary hypothyroidism, TSH levels may be low. In addition, in Euthyroid sick syndrome, multiple alterations in serum thyroid function test findings have been recognized.

Signature of Technician

Signature of Doctor