

Mrs. Sheetal Gaus

28/11/24

TSH: 8.87

ALP: 121.7

ECG: T wave inversion in II, aVF

USG Breast: Cystic lesion in
right breast

ESR, uric acid & galactose

→ Need medication for thyroid
(hypothyroidism) & follow up
required.

→ Do Sr-Dg level.

→ For USG breast finding meet general
surgery person

Dr. Milind Shinde



Dr. MILIND SHINDE
MBBS, DNB Medicine
Reg. No. 2011/05/1544

PUNE LAB ADDRESS: Seraph Centre, Opp. BSNL Exchange, Shahu College Road, Off Pune-Satara Road, Behind Panchami Hotel, Pune - 411009

CENTRAL PROCESSING LAB: 2nd Floor, Aston, Sundervan Complex, Above Mercedes Showroom, Andheri West, Mumbai - 400053

HEALTHLINE - MUMBAI: 022-6170-0000 | OTHER CITIES: 1800-266-4343 | For Feedback - customerservice@suburbandiagnosics.com | www.suburbandiagnosics.com

Brief Disclaimer: (1) Suburban Diagnostics ensures that the tests are conducted with utmost care and safety and are performed on samples received as per the sample collection guide of Suburban Diagnostics. (2) Sample may be rejected if unacceptable for the requested tests. (3) Test results may vary from laboratory to laboratory and also in some parameters from time to time for the same patient. (4) Report must not be copied in part, only in full. (5) This report is not valid for medico-legal purposes. (6) Patient information or data will not be communicated to a third party except in the case of a notifiable disease to a Public Care Unit. (7) Suburban Diagnostics reserves the right to subcontract samples to other laboratories as required. (8) Suburban Diagnostics is not liable for any penalties or liabilities arising out of or relating in any way to these services and/or content or information provided herein. (9) For the elaborated disclaimer, please turn over the page or visit our website.

NAME : MRS. SHEETAL GAUR

AGE / SEX: 32 YRS/ FEMALE

DATE : 27/11/2021

CID : 2133132735

GYNAEC CHECK-UP

32 yrs

History - No complaint

MH - Past Present - LMP: → 16/10/2021

Obs. History - P/L LCB: - 1yr - 2 ses Indie: → P/v leak

Prev Illness - H/O Hypothyroidism

Prev Op - L ses

Drugs - NS

Breasts:

R - | NAD
L - |

PA - soft; NAD

PS - Cx and vagina (H)

PV - papsmea taken
Flu & report

IMPRESSION :

[Signature]
DR. SWATIKA KUMARI
MBBS DGO DNB
Obstetrician & Gynaecologist
Regd.No.2009/06/2395

Brief Disclaimer: (1)Suburban Diagnostics ensures that the tests are conducted with utmost care and safety and are performed on samples received as per the sample collection guide of Suburban Diagnostics.(2)Sample may be rejected if unacceptable for the requested tests. (3)Test results may vary from laboratory to laboratory and also in some parameters from time to time for the same patient.(4)Report must not be copied in part, only in full. (5)This report is not valid for medico-legal purposes.(6)Patient information or data will not be communicated to a third party except in the case of a notifiable disease to a Public Care Unit.(7)Suburban Diagnostics reserves the right to subcontract samples to other laboratories as required.(8)Suburban Diagnostics is not liable for any penalties or liabilities arising out of or relating in any way to these services and/or content or information provided herein.(9) For the elaborated disclaimer, please turn to our website.

SUBURBAN DIAGNOSTICS - LULLANAGAR, PUNE

Patient Name: SHEETAL GAUR
 Patient ID: 2133132735

Date and Time: 27th Nov 21 10:25 AM



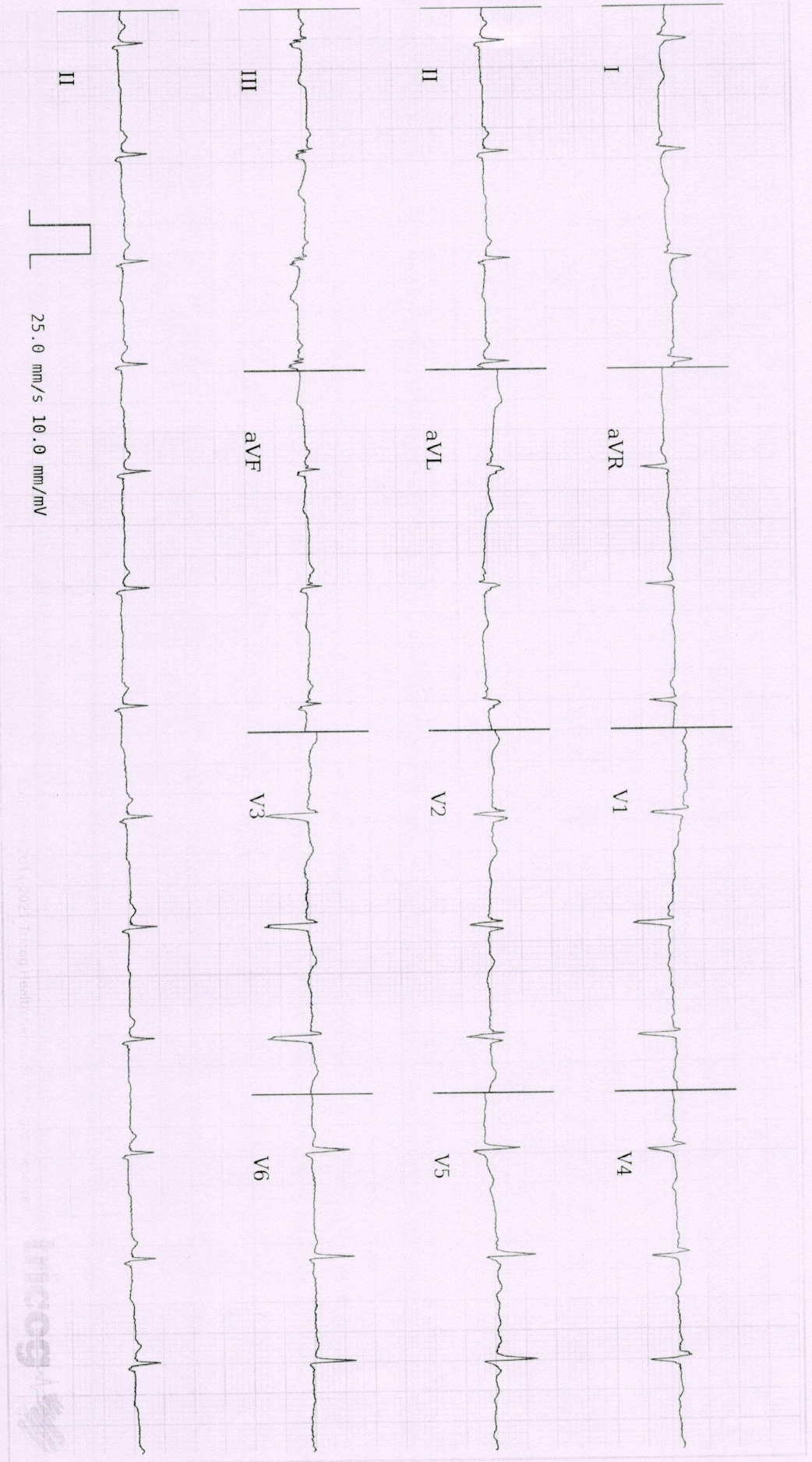

Sinus Rhythm, Normal Axis. T wave inversion in III and AVF. RBBB adv - 2d echo. Please correlate clinically.

Age 32 NA 16
 years months days

Gender Female

Heart Rate 82 bpm

Patient Vitals

BP: NA
 Weight: NA
 Height: NA
 Pulse: NA
 SpO2: NA
 Resp: NA
 Others:

Measurements

QSRD: 86 ms
 QT: 368 ms
 QTc: 429 ms
 PR: 120 ms
 P-R-T: 62° 18° -51°

REPORTED BY

[Signature]

Dr. Milind Shinde
 MBBS, DNB Medicine
 2011/05/1544

Disclaimer: 1) Analysis in this report is based on ECG alone and should be used as an adjunct to clinical history, symptoms, and results of other invasive and non-invasive tests and must be interpreted by a qualified physician. 2) Patient vitals are as entered by the clinician and not derived from the ECG.

PATIENT NAME: MRS. SHEETAL GAUR. AGE: 32 YEARS/F.

DATE: 27.11.2021.

CID NO : 2133132735.

2D ECHOCARDIOGRAPH & COLOUR DOPPLER

M - Mode values

Doppler Values

AORTIC ROOT (mm)	30	PULMONARY VEL (m/sec)	0.9
LEFT ATRIUM (mm)	30	PG (mmHg)	3
RV (mm)	10	AORTIC VEL (m/sec)	1.2
IVS - S (mm)	11	PG (mmHg)	6
LVID - D (mm)	41	MITRAL E WAVE (m/sec)	1.1
LVID - S (mm)	24	A WAVE (m/sec)	0.6
LVPW - D (mm)	10	TRICUSPID VEL. (m/sec)	
EJECTION FRACTION (%)	60	PG (mmHg)	

REPORT:

Normal size LV.
Normal LV systolic function, LVEF 60 %
No regional wall motion abnormality.
Normal sized other cardiac chambers.

Mitral valve has normal leaflets with normal flow. No mitral regurgitation. Normal flow velocities noted across the valve.
Aortic valve has three thin leaflets with normal structure and function. No aortic regurgitation.
Normal Tricuspid & pulmonary valves.
No tricuspid regurgitation.
PA pressures Normal.

Intact IAS and IVS.
No clots, vegetations, pericardial effusion noted.

IMPRESSION :

NORMAL LV SIZE AND FUNCTION.

NORMAL VALVES.

NORMAL PA PRESSURE.



Dr. ANUJA MULAY
M.B.B.S, MD, DNB (CARDIOLOGY)
Reg. No. 2003/03/1418

Dr. Anuja Mulay, Cardiologist.
M. D., D.N.B Card.

....End of Report....

ADDRESS: Seraph Centre, Opp. BSNL Exchange, Shahu College Road, Off Pune-Satara Road, Behind Panchami Hotel, Pune - 411009

CENTRAL PROCESSING LAB: 2nd Floor, Aston, Sundervan Complex, Above Mercedes Showroom, Andheri West, Mumbai - 400053

HEALTHLINE - MUMBAI: 022-6170-0000 | OTHER CITIES: 1800-266-4343 | For Feedback - customerservice@suburbandiagnosics.com | www.suburbandiagnosics.com

PATIENT NAME : MRS. SHEETAL GAUR.
AGE : 32/Y/F.
CID -2133132735.
DATE : 27.11.2021.

USG BREAST

RIGHT BREAST :-

Right breast shows a anechoic cystic lesion of size 6 x 5 mm at 3 O' clock position.

Rest normal glandular breast parenchyma is seen.

Right axillary lymphnode of size 16 x 5 mm.

LEFT BREAST :-

Normal glandular breast parenchyma is seen.


There is no evidence of any other solid or cystic mass lesion noted.

There is no evidence of any axillary adenopathy.

Impression -

❖ Anechoic cystic lesion in right breast likely s/o ? simple cyst/? galactocele.

Advice - Clinical and lab correlation.


DR. PALLAVI RAWAL
MD, RADIO-DIAGNOSIS.
Dr. PALLAVI RAWAL
MBBS, MD Radiology
Reg No 2013/04/1170

ADDRESS: Seraph Centre, Opp. BSNL Exchange, Shahu College Road, Off Pune-Satara Road, Behind Panchami Hotel, Pune - 411009

CENTRAL PROCESSING LAB: 2nd Floor, Aston, Sundervan Complex, Above Mercedes Showroom, Andheri West, Mumbai - 400053

HEALTHLINE - MUMBAI: 022-6170-0000 | OTHER CITIES: 1800-266-4343 | For Feedback - customerservice@suburbandiagnosics.com | www.suburbandiagnosics.com

Brief Disclaimer: (1)Suburban Diagnostics ensures that the tests are conducted with utmost care and safety and are performed on samples received as per the sample collection guide of Suburban Diagnostics.(2)Sample may be rejected if unacceptable for the requested tests. (3)Test results may vary from laboratory to laboratory and also in some parameters from time to time for the same patient.(4)Report must not be copied in part, only in full. (5)This report is not valid for medico-legal purposes.(6)Patient information or data will not be communicated to a third party except in the case of a notifiable disease to a Public Care Unit.(7)Suburban Diagnostics reserves the right to subcontract samples to other laboratories as required.(8)Suburban Diagnostics is not liable for any penalties or liabilities arising out of or relating in any way to these services and/or content or information provided herein.(9) For the elaborated disclaimer, please turn over the page or visit our website.



CID : 2133132735
Name : Mrs SHEETAL GAUR
Age / Sex : 32 Years/Female
Ref. Dr :
Reg.Location : Lulla Nagar, Pune Main Centre

Reg. Date : 27-Nov-2021 / 10:35
Report Date : 27-Nov-2021 / 10:37
Printed : 27-Nov-2021 / 10:37

USG (ABDOMEN + PELVIS)

LIVER : The liver is normal in size, shape and smooth margins. It shows normal parenchymal echo pattern. The intra hepatic biliary and portal radical appear normal. No evidence of any intra hepatic cystic or solid lesion seen. The main portal vein and CBD appears normal.

GALL BLADDER : The gall bladder is physiologically distended. The visualized gall bladder appears normal. No evidence of pericholecystic fluid is seen.

PANCREAS : The pancreas is well visualised and appears normal. No evidence of solid or cystic mass lesion is noted.

KIDNEYS : Right kidney measures 9.2 x 3.6 cm. Left kidney measures 9.6 x 5.3 cm. Both the kidneys are normal in size, shape and echotexture. No evidence of any calculus, hydronephrosis or mass lesion seen.

SPLEEN : The spleen is normal in size, shape and echotexture. No evidence of focal lesion is noted.

URINARY BLADDER : The urinary bladder is well distended. It shows thin walls and sharp mucosa. No evidence of calculus is noted. No mass or diverticulum is seen.

UTERUS : The uterus is anteverted and appears normal. It measures 9.5 x 3.6 x 5.0 cm in size. The endometrial thickness is 6.4 mm.

OVARIES : Both the ovaries are well visualised. Right ovary appears normal. **Left ovary shows a dominant follicle of size 20 x 17 mm.** There is no evidence of any ovarian or adnexal mass seen.

Visualized small bowel loops appear non-dilated. Gaseous distension of large bowel loops. There is no evidence of any lymphadenopathy or ascitis.

IMPRESSION :

- No significant abnormality seen.

Advice - Clinical and lab correlation.

-----End of Report-----

R. Rawal.
Dr. PALLAVI RAWAL
MBBS, MD Radiology
Reg No 2013/04/1170

CID#	: 2133132735	SID#	: 177802496878
Name	: MRS.SHEETAL GAUR	Registered	: 27-Nov-2021 / 08:53
Age / Gender	: 32 Years/Female	Collected	: 27-Nov-2021 / 08:53
Ref. Dr	: -	Reported	: 27-Nov-2021 / 09:24
Reg.Location	: Lulla Nagar, Pune (Main Centre)	Printed	: 27-Nov-2021 / 09:25

X-RAY CHEST PA VIEW

The lung fields are clear with no parenchymal lesion.

The cardiothoracic ratio is maintained and the cardiac outline is normal

The domes of the diaphragm are normal.

The cardio and costophrenic angles are clear.

Bony thorax is normal.

IMPRESSION:

No significant abnormality detected.

*** End Of Report ***



Dr.Pallavi Rawal
MD. RADIODIAGNOSIS
RADIOLOGIST

ADDRESS: Seraph Centre, Opp. BSNL Exchange, Shahu College Road, Off Pune-Satara Road, Behind Panchami Hotel, Pune - 411009

CENTRAL PROCESSING LAB: 2nd Floor, Aston, Sundervan Complex, Above Mercedes Showroom, Andheri West, Mumbai - 400053

HEALTHLINE - MUMBAI: 022-6170-0000 | **OTHER CITIES:** 1800-266-4343 | **For Feedback -** customerservice@suburbandiagnosics.com | **www.suburbandiagnosics.com**

Brief Disclaimer: (1)Suburban Diagnostics ensures that the tests are conducted with utmost care and safety and are performed on samples received as per the sample collection guide of Suburban Diagnostics. (2)Sample may be rejected if unacceptable for the requested tests. (3)Test results may vary from laboratory to laboratory and also in some parameters from time to time for the same patient. (4)Report must not be copied in part, only in full. (5)This report is not valid for medico-legal purposes. (6)Patient information or data will not be communicated to a third party except in the case of a notifiable disease to a Public Care Unit. (7)Suburban Diagnostics reserves the right to subcontract samples to other laboratories as required. (8)Suburban Diagnostics is not liable for any penalties or liabilities arising out of or relating in any way to these services and/or content or information provided herein. (9) For the elaborated disclaimer, please turn over the page or visit our website.