

DEPT OF BIO CHEMISTRY

Name : Mr. SUBBARAO . Age : 58Yr 0Mth 24Days Gender : Male
 UHID : AHS.0000251823 / AHSOPP801725 W/BNo/RefNo : OP
 SIN \ LRN : 8093413 \ 8093408 \ 8093411 \ 3544926
 Specimen : Serum
 Ref Doctor : SELF REFERRAL



Collected on : 08-OCT-2022 10:47:54 AM Received on : 08-OCT-2022 11:22:04 AM Reported on : 08-OCT-2022 02:24:10 PM

MEDIWHEEL FULL BODY HC MALE ABOVE 40

TEST NAME	RESULT	BIOLOGICAL REFERENCE INTERVALS	UNITS
GLYCOSYLATED HEMOGLOBIN (HBA1C) - WHOLE BLOOD (HPLC)			
GLYCOSYLATED HEMOGLOBIN (HbA1C) - WHOLE BLOOD	6.5 *	"NON- DIABETICS: 4.0-6.0GOOD CONTROL: 6.0-7.0FAIR CONTROL: 7.0-8.0POOR CONTROL: gt>8"	%
ALT(SGPT) - SERUM (IFCC without P5P - Photometric)	46	MALE < 50	U/L
ALBUMIN - SERUM (BCG method Photometric)	4.7	3.5-5.2	g/dL
GLOBULIN - SERUM - CALCULATED	3.3	Adult 2.0 - 4.0	g/dL
ALBUMIN:GLOBULIN (RATIO) - CALCULATED	1.4	0.8 - 2.0	
ALKALINE PHOSPHATASE - SERUM (PNPP AMP Buffer Photometric)	59.7	Adult: 30.0 - 120.0	U/L
AST (SGOT) - SERUM (IFCC without P5P - Photometric)	40	< 50 U/L	U/L
BILIRUBIN, TOTAL - SERUM (DPD Photometric)	0.8	0.3- 1.2	mg/dL
CHLORIDE - SERUM (ISE INDIRECT)	104	101-109	mmol/L
CHOLESTEROL - SERUM (CHO-POD- Photometric)			
TOTAL CHOLESTEROL - SERUM	206 *	Desirable : <200 Borderline High : >200 to <239	mg/dL

Name : Mr. SUBBARAO . Age : 58Yr 0Mth 24Days Gender : Male
 UHID : AHS.0000251823 / AHSOPP801725 W/BNo/RefNo : OP
 SIN \ LRN : 8093413 \ 8093408 \ 8093411 \ 3544926
 Specimen : Serum
 Ref Doctor : SELF REFERRAL



Collected on : 08-OCT-2022 10:47:54 AM Received on : 08-OCT-2022 11:22:04 AM Reported on : 08-OCT-2022 02:24:10 PM

High : > 240

CREATININE - SERUM / PLASMA (Modified Jaffes Kinetic)	1.1	Male : 0.67 - 1.17	mg/dL
CREATININE - SERUM	62 *	< 55	U/L
GGTP: GAMMA GLUTAMYL TRANSPEPTIDASE - SERUM (IFCC-ENZYMATIC)			
GLUCOSE - SERUM / PLASMA (FASTING) (Hexokinase - Photometric)	98	Adult: 74 - 100	mg/dL
GLUCOSE - PLASMA (FASTING)			
HDL CHOLESTEROL - SERUM / PLASMA (Immuno-inhibition - Enzymatic)	61 *	Low : <40 High: >59	mg/dL
HDL CHOLESTEROL - SERUM			
LDL CHOLESTEROL - SERUM (DIRECT LDL) (Enzymatic Selective Protection)	127 *	<100	mg/dL
LDL CHOLESTEROL - SERUM	4.3	5-120y : 3.5-5.1	mmol/L
POTASSIUM - SERUM (ISE INDIRECT)	8.0	6.3 - 8.1	g/dL
PROTEIN TOTAL - SERUM (Biuret -Photometric)	140	136- 146	mmol/L
SODIUM - SERUM (ISE INDIRECT)	304 *	Adult Normal <150 High 150-199 Hypertriglyceridemic 200-499	mg/dL
TRIGLYCERIDES - SERUM (GPO POD Photometric)			

Name : Mr. SUBBARAO . Age : 58Yr 0Mth 24Days Gender : Male
 UHID : AHS.0000251823 / AHSOPP801725 W/BNo/RefNo : OP
 SIN \ LRN : 8093413 \ 8093408 \ 8093411 \ 3544926
 Specimen : Serum
 Ref Doctor : SELF REFERRAL



Collected on : 08-OCT-2022 10:47:54 AM Received on : 08-OCT-2022 11:22:04 AM Reported on : 08-OCT-2022 02:24:10 PM

TOTAL CHOLESTEROL/HDL CHOLESTEROL RATIO(Calculated)	3.4	Very high > 499 < 5.0	
UREA - SERUM / PLASMA (Urease / GLDH- Kinetic)	14.8	40 to 59yM :10-24	mg/dL
URIC ACID - SERUM (Uricase PAP Photometric)	3.9	Adult Male: 3.5 - 7.2	mg/dL
VLDL CHOLESTEROL - SERUM (Calculated)	61 *	10 - 35	mg/dl
BILIRUBIN CONJUGATED (DIRECT) - SERUM (DPD Photometric)	0.1	upto 0.4	mg/dL
BILIRUBIN INDIRECT - SERUM - CALCULATED (PEP-MD - Enzymatic)	0.7	0.1 - 1.0	mg/dL
BICARBONATE (HCO ₃) - SERUM / PLASMA (Hexokinase - Photometric)	25	HealthyAdults: 21.0 - 31.0	
GLUCOSE - SERUM / PLASMA (POST PRANDIAL) (Hexokinase - Photometric)	147 *	80 - 140	mg/dL
GLUCOSE - PLASMA (POST PRANDIAL)			

Report Status:Final

* - Abnormal Value

*** END OF REPORT ***

CHECKED BY 147400
719788

Printed On : 10-OCT-2022 10:44:35 AM

Dr DEEPA MAHESH



MC-4282

HAEMATOLOGY

Name : Mr. SUBBARAO . Age : 58Yr 0Mth 24Days Gender : Male
 UHID : AHS.0000251823 / AHSOPP801725 W/BN/RefNo : OP
 SIN \LRN : 8093407 \ 3544926
 Specimen : Whole Blood (EDTA)
 Ref Doctor : SELF REFERRAL



Collected on : 08-OCT-2022 10:47:54 AM Received on : 08-OCT-2022 11:12:43 AM Reported on : 08-OCT-2022 12:22:20 PM

MEDIWHEEL FULL BODY HC MALE ABOVE 40

TEST NAME	RESULT	BIOLOGICAL REFERENCE INTERVALS	UNITS
ERYTHROCYTE SEDIMENTATION RATE (ESR)			
ERYTHROCYTE SEDIMENTATION RATE (ESR) [Capillary photometry]	24 *	Adult Male- 0 - 10	mm/1st hr
CBC			
Hemoglobin (Photometry)	13.6	13-17	g/dL
RBC COUNT (Electrical impedance)	5.38	4.5 - 5.5	x(10) ¹² /l
Packed cell volume (Calculated)	43	40 - 50	%
WBC Count (Electrical impedance)	5.6	4 - 11	x(10) ⁹ /l
Differential Count (Flowcytometry/ Microscopy)			
Neutrophils	52	40 - 80	%
Lymphocytes	30	20 - 40	%
Monocytes	10	2 - 10	%
Eosinophils	08 *	1 - 6	%
Basophils	00	0 - 2	%
Platelet Count (Electrical impedance)	230	150 - 450	x(10) ⁹ /l

Report Status:Final

* - Abnormal Value

* END OF REPORT *

CHECKED BY : 147052
 150725

Dr. TRIVENI M

Printed On : 10-OCT-2022 10:46:13 AM

DEPARTMENT OF HAEMATOLOGY

Name : Mr. SUBBARAO . Age : 58Yr 0Mth 24Days Gender : Male
 UHID : AHS.0000251823 / AHSOPP801725 W/BNo/RefNo : OP
 SIN \LRN : 8093410 \ 3544926
 Specimen : Blood
 Ref Doctor : SELF REFERRAL



Collected on : 08-OCT-2022 10:47:54 AM Received on : 08-OCT-2022 12:17:24 PM Reported on : 08-OCT-2022 03:22:47 PM

MEDIWHEEL FULL BODY HC MALE ABOVE 40
TEST NAME RESULT

BLOOD GROUPING AND TYPING (ABO and Rh)
 BLOOD GROUP O
 Rh (D) Type: POSITIVE
 Method: COLUMN AGGLUTINATION
 Report Status:Final

* - Abnormal Value

* END OF REPORT *

CHECKED BY : 1117376
 150725



Dr. TRIVENI M

Printed On : 10-OCT-2022 10:46:41 AM



MC-4282

DEPT IMMUNOCHEMISTRY

Name : Mr. SUBBARAO .
 UHID : AHS.0000251823 / AHSOPP801725
 SIN \ LRN : 8093409 \ 3544926
 Specimen : Blood
 Ref Doctor : SELF REFERRAL

Age : 58Yr 0Mth 24Days Gender : Male
 W/BNo/RefNo : OP



Collected on : 08-OCT-2022 10:47:54 AM Received on : 08-OCT-2022 11:22:39 AM Reported on : 08-OCT-2022 01:04:09 PM

MEDIWHEEL FULL BODY HC MALE ABOVE 40

<u>TEST NAME</u>	<u>RESULT</u>	<u>BIOLOGICAL REFERENCE INTERVALS</u>	<u>UNITS</u>
TOTAL T3: TRI IODOTHYRONINE - SERUM (Chemiluminescence)	115	87 - 178	ng/dL
TOTAL T4: THYROXINE - SERUM (Chemiluminescence)	9.02	4.87 - 11.72	µg/dL
THYROID STIMULATING HORMONE [TSH] (Chemiluminescence)	2.85	0.35 - 4.94	µIU/mL
PROSTATIC SPECIFIC ANTIGEN (PSA TOTAL) - SERUM (Chemiluminescence)	1.02	0 - 4.0	ng/mL

Report Status: Final

* - Abnormal Value

* END OF REPORT *

CHECKED BY 1172634
 719788

Printed On : 10-OCT-2022 10:47:12 AM

 Dr DEEPA MAHESH

DEPARTMENT OF RADIOLOGY

Patient's Details	: Mr. SUBBARAO .	M 58 Years
UHID	: AHS.0000251823	Ward/Bed No. : OP /
I.P.No./Bill No.	: AHSOPP801725	Scanned on : 08-Oct-2022 14:2
Accession Number	: 10391.222087320	Reported On : 08-Oct-2022 14:40
Referring Doctor	: SELF REFERRAL	

ULTRASOUND ABDOMEN AND PELVIS

Clinical Information: Health checkup.

FINDINGS:

Liver appears normal in size and shows diffuse increase in echogenicity. No focal parenchymal lesions identified. No evidence of intra / extrahepatic biliary tree dilatation noted. Portal vein appears to be of normal size.

Gallbladder is moderately distended. No definite calculi identified. No evidence of abnormal wall thickening noted. CBD is normal.

Spleen appears normal in size, shape and echopattern. No focal parenchymal lesions identified.

Visualized portion of pancreas appears normal in size, shape and echopattern. No definite calcification or ductal dilatation noted.

Both kidneys appear normal in size, shape and echopattern. Corticomedullary differentiation appears maintained. No evidence of calculi or hydronephrosis seen on either side.

Right kidney measures ~ 11.2 cm.

Left kidney measures ~ 11.0 cm.

Urinary bladder is distended and appears normal. No evidence of abnormal wall thickening noted.

Prevoid Volume: ~ 413 cc.

Postvoid Volume: ~ 23 cc.

Prostate appears enlarged in size (Volume ~ 59 cc) and shows a small intraparenchymal cyst measuring ~ 1.0 x 0.9 cm - ? degenerative cyst.

No evidence of ascites seen.

N.B. : This is only a professional opinion and not the final diagnosis. Radiological investigations are subject to variations due to technical limitations. Hence, correlation with clinical findings and other investigations should be carried out to know true nature of illness.

DEPARTMENT OF RADIOLOGY

Patient's Details	: Mr. SUBBARAO .	M 58 Years
UHID	: AHS.0000251823	Ward/Bed No. : OP /
I.P.No./Bill No.	: AHSOPP801725	Scanned on : 08-Oct-2022 14:2
Accession Number	: 10391.222087320	Reported On : 08-Oct-2022 14:40
Referring Doctor	: SELF REFERRAL	

IMPRESSION:

- Grade I fatty changes in liver.
- Prostatomegaly.


(H)

Dr. Punith Kumar B M
Radiologist
Dept. Of Radiology and Imaging

---END OF THE REPORT---

N.B. : This is only a professional opinion and not the final diagnosis. Radiological investigations are subject to variations due to technical limitations. Hence, correlation with clinical findings and other investigations should be carried out to know true nature of illness.

DEPARTMENT OF CARDIOLOGY

Patient Details : Mr. SUBBARAO . | Male | 58Yr 0Mth 24Days
UHID : AHS.0000251823 **Patient Location:** OP
Patient Identifier: AHSOPP801725 
DRN : 5622122525 **Completed on :** 08-OCT-2022 15:15
Ref Doctor : SELF REFERRAL

ECHO/TMT - OPTIONAL

MEASUREMENTS (M- MODE)

AO :2.9 cms LVID(d):4.92 cms
 LA :3.5 cms LVID(s):3.41 cms
 RVID :1.6 cms IVS (d):1.21 cms
 ESV : 46 ml IVS (s):1.31 cms
 EDV : 115 ml PW (d):1.22 cms
 EF : 60 % PW (s):1.35 cms

VALVES

Mitral Valve : Normal
 Aortic valve : Normal
 Tricuspid Valve : Normal.
 Pulmonary Valve : Normal.

CHAMBERS

Left Atrium : Normal .
 Right Atrium : Normal.
 Left Ventricle : Mild LVH
 Right Ventricle : Normal.

IVS : Intact.
 IAS : Intact.

Aorta : Normal.
 Pulmonary Artery : Normal.

DOPPLER DATA

Mr. SUBBARAO .

AHS.0000251823

AHSOPP801725

ECHO/TMT - OPTIONAL

Aortic valve : 1.30 m/sec

Tricuspid Valve : Trivial TR Jet Gradient 20 mmHg, Pasp 30 mmHg

Pulmonary Valve : 1.02 m/sec

PULMONAR VEINS : Normal

SYSTEMIC VEINS : Normal

IVC : Normal

WALL MOTION ABNORMALITIES : Absent

PERICARDIUM : Normal

VEGETATION/THROMBUS : Normal

OTHER FINDINGS : Nil

FINAL IMPRESSION

MILD LVH

NO REGIONAL WALL MOTION ABNORMALITY OF LV AT REST

NORMAL LV SYSTOLIC FUNCTION

NO LV DIASTOLIC DYSFUNCTION

NO LV CLOT / VEGETATION / PE / COA / PAH

--- END OF THE REPORT ---



JAYARANGANATH M MBBS,MD,DM

CONSULTANT - CARDIOLOGY

DEPARTMENT OF RADIOLOGY

Patient's Details :	Mr. SUBBARAO .	M	58 Years
UHID :	AHS.0000251823	Ward/Bed No. :	OP /
I.P.No./Bill No. :	AHSOPP801725	Scanned on :	08-Oct-2022
Accession Number :	10391.122106976	Reported On :	11:2
Referring Doctor :			08-Oct-2022
			11:48

X-RAY CHEST - PA VIEW

X-ray No: 407

Clinical Information: Not provided at the time of reporting.

FINDINGS:

Lung fields are clear.
 Cardia appears normal.
 Costophrenic angles appear normal on both sides.
 Domes of the diaphragm appear normal.
 Both hila are unremarkable.

IMPRESSION:

- No significant abnormality noted on the chest radiograph.

Dr. Punith Kumar B M
 Radiologist

N.B. : This is only a professional opinion and not the final diagnosis. Radiological investigations are subject to variations due to technical limitations. Hence, correlation with clinical findings and other investigations should be carried out to know true nature of illness.

251823

Form # 0009



OPHTHALMIC EXAMINATION

Sushu Rao

58

M

NAME :

AGE :

SEX :

VISION :

RIGHT EYE :

LEFT EYE :

VISION WITH GLASS :

VA 6/6 URIG NV glau

OCULAR MOVEMENTS :

ANTERIOR SEGMENT :

Normal Both Eyes

FUNDUSCOPY :

ANY OTHER ABNORMALITY :

IMPRESSION :

DATE :

8/16/22

Dr. K. K. K. K.

BANGALORE :

Sushu Rao

DEPT. OF APOLLO HEALTH CHECK



CASE RECORD

Name : <i>ms Subba Rao</i>	Age : <i>58</i>	Sex : <i>M/F</i>
Age :		UHID :

Physical Examination

General : Build Height *178cm* Weight *73.9kg* BMI :

Anaemia Icterus Cyanosis Clubbing

Oedema Glands Temp *98.6*

HEAD & NECK :

SpO₂ *93%*
P_r *70/100*

ENT :

CVS : Heart Rate & Rhythm

B.P. : Supine

Sitting *120/70* Standing *100/60*

Chest shape

Heart Sounds

Murmurs

Thrills

RS : Rate & Type

Breath Sounds

GE MAC1200 ST , , APOLLO HOSPITAL SHESHADRIPURAM

HR 62 bpm

TEST: M: AGE:

Measurement Results:	
QRS	: 92 ms
QT/QTcB	: 398 / 407 ms
PR	: 128 ms
P	: 102 ms
RR/PP	: 954 / 950 ms
P/QRS/T	: 15/ 40/ 10 degrees
QTD/QTcBD	: 52 / 53 ms
Sokolow	: 2.2 mV
NK	: 7



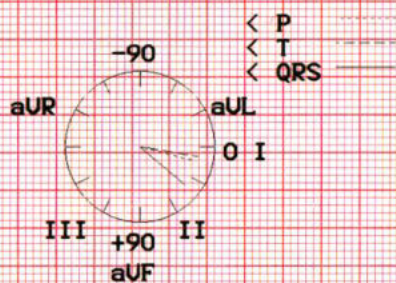

Interpretation:

Mr. Subbarao
AHS: 251823

Unconfirmed report.

