

DEPARTMENT OF LABORATORY MEDICINE

Final Report

Patient Name : Mr Kapil Dev Yadav MRN : 17650000251960 Gender/Age : MALE , 33y (06/02/1990)

Collected On : 16/09/2023 10:14 AM Received On : 16/09/2023 10:15 AM Reported On : 16/09/2023 02:22 PM

Barcode : J32309160011 Specimen : Serum Consultant : EXTERNAL(EXTERNAL)

Sample adequacy : Satisfactory Visit No : OP-001 Patient Mobile No : 8777205928

IMMONOLOGY

Test	Result	Unit	Biological Reference Interval
Prostate Specific Antigen (PSA) (Enhanced Chemiluminescence Immunoassay (CLIA))	0.393	ng/mL	0.0-2.5
THYROID PROFILE (T3, T4, TSH)			
Tri Iodo Thyronine (T3) (Enhanced Chemiluminescence Immunoassay (CLIA))	1.25	ng/mL	0.97-1.69
Thyroxine (T4) (Enhanced Chemiluminescence Immunoassay (CLIA))	6.70	µg/dl	5.53-11.0
TSH (Thyroid Stimulating Hormone) (Enhanced Chemiluminescence Immunoassay (CLIA))	1.691	µIU/mL	0.4001-4.049

--End of Report--



Dr. Ritu Priya
MBBS, MD, Biochemistry
Consultant

Note

- Abnormal results are highlighted.
- Results relate to the sample only.
- Kindly correlate clinically.



DEPARTMENT OF LABORATORY MEDICINE

Final Report

Patient Name : Mr Kapil Dev Yadav MRN : 17650000251960 Gender/Age : MALE , 33y (06/02/1990)

Collected On : 16/09/2023 10:14 AM Received On : 16/09/2023 10:15 AM Reported On : 16/09/2023 12:23 PM

Barcode : J12309160115 Specimen : Plasma Consultant : EXTERNAL(EXTERNAL)

Sample adequacy : Satisfactory Visit No : OP-001 Patient Mobile No : 8777205928

BIOCHEMISTRY

Test	Result	Unit	Biological Reference Interval
Fasting Blood Sugar (FBS) (Glucose Oxidase, Peroxidase)	98	mg/dL	Both: Normal: 70-99 Both: Pre-diabetes: 100-125 Both: Diabetes: => 126 ADA standards 2019

--End of Report--



Dr. Ritu Priya
MBBS, MD, Biochemistry
Consultant

Note

- Abnormal results are highlighted.
- Results relate to the sample only.
- Kindly correlate clinically.



Narayana Superspeciality Hospital

(A Unit of Meridian Medical Research & Hospital Ltd.) CIN U85110W81995PLC071440
Registered office : Andul Road, Podrah, Howrah 711 109
Hospital Address : 120/1, Andul Road, Howrah 711 103
Email: info.nshhowrah@narayanahealth.org | www.narayanahealth.org



Appointments
180-0309-0309 (Toll Free)

Emergencies
83348 30003

DEPARTMENT OF LABORATORY MEDICINE

Final Report

Patient Name : Mr Kapil Dev Yadav MRN : 17650000251960 Gender/Age : MALE , 33y (06/02/1990)

Collected On : 16/09/2023 04:29 PM Received On : 16/09/2023 04:30 PM Reported On : 16/09/2023 06:40 PM

Barcode : J12309160191 Specimen : Plasma Consultant : EXTERNAL(EXTERNAL)

Sample adequacy : Satisfactory Visit No : OP-001 Patient Mobile No : 8777205928

BIOCHEMISTRY

Test	Result	Unit	Biological Reference Interval
Post Prandial Blood Sugar (PPBS) (Glucose Oxidase, Peroxidase)	79	mg/dL	Normal: 70-139 Pre-diabetes: 140-199 Diabetes: => 200 ADA standards 2019

Interpretations:

(ADA Standards Jan 2017)

PPBS can be less than FBS in certain conditions like post prandial reactive hypoglycaemia, exaggerated response to insulin, subclinical hypothyroidism, very lean/anxious individuals. In non-diabetic individuals, such patients can be followed up with GTT.

--End of Report--



Dr. Ritu Priya
MBBS, MD, Biochemistry
Consultant

Note

- Abnormal results are highlighted.
- Results relate to the sample only.
- Kindly correlate clinically.



Narayana Superspeciality Hospital

(A Unit of Meridian Medical Research & Hospital Ltd.) CIN U85110W81995PLC071440
Registered office : Andul Road, Podrah, Howrah 711 109
Hospital Address : 120/1, Andul Road, Howrah 711 103
Email: info.nshhowrah@narayanahealth.org | www.narayanahealth.org



Appointments
180-0309-0309 (Toll Free)

Emergencies
83348 30003

DEPARTMENT OF LABORATORY MEDICINE

Final Report

Patient Name : Mr Kapil Dev Yadav MRN : 17650000251960 Gender/Age : MALE , 33y (06/02/1990)

Collected On : 16/09/2023 10:14 AM Received On : 16/09/2023 10:15 AM Reported On : 16/09/2023 11:31 AM

Barcode : J22309160102 Specimen : Whole Blood Consultant : EXTERNAL(EXTERNAL)

Sample adequacy : Satisfactory Visit No : OP-001 Patient Mobile No : 8777205928

HAEMATOLOGY

Test	Result	Unit	Biological Reference Interval
COMPLETE BLOOD COUNT (CBC)			
Haemoglobin (Hb%) (sodium Lauryl Sulphate (SLS) Method)	12.3 L	g/dL	13.0-17.0
Red Blood Cell Count (Electrical Impedance)	4.25 L	millions/ µL	4.5-5.5
PCV (Packed Cell Volume) / Hematocrit (Calculated)	38.6 L	%	40.0-54.0
MCV (Mean Corpuscular Volume) (Derived)	90.9	fL	83.0-101.0
MCH (Mean Corpuscular Haemoglobin) (Calculated)	29.0	pg	27.0-32.0
MCHC (Mean Corpuscular Haemoglobin Concentration) (Calculated)	31.9	%	31.5-34.5
Red Cell Distribution Width (RDW)	15.4 H	%	11.6-14.0
Platelet Count (Electrical Impedance)	142 L	Thous/Cumm	150.0-400.0
Mean Platelet Volume (MPV)	13.5 H	fL	7.0-11.7
Total Leucocyte Count(WBC) (Electrical Impedance)	6.0	-	4.0-10.0
DIFFERENTIAL COUNT (DC)			
Neutrophils	55.2	%	40.0-75.0
Lymphocytes (Fluorescent Flow Cytometry)	33.7	%	20.0-40.0
Monocytes (Fluorescent Flow Cytometry)	7.5	%	2.0-10.0
Eosinophils (Fluorescent Flow Cytometry)	3.2	%	1.0-6.0

<p>Narayana Superspeciality Hospital (A Unit of Meridian Medical Research & Hospital Ltd.) CIN U85110W81995PLC071440 Registered office : Andul Road, Podrah, Howrah 711 109 Hospital Address : 120/1, Andul Road, Howrah 711 103 Email: info.nshhowrah@narayanahealth.org www.narayanahealth.org</p>	 <p>Appointments 180-0309-0309 (Toll Free) Emergencies 83348 30003</p>
---	---

Patient Name : Mr Kapil Dev Yadav MRN : 17650000251960 Gender/Age : MALE , 33y (06/02/1990)

Basophils (Fluorescent Flow Cytometry)	0.4	%	0.0-2.0
Absolute Neutrophil Count	3.32	-	-
Absolute Lymphocyte Count	2.03	-	-
Absolute Monocyte Count	0.45	-	-
Absolute Eosinophil Count	0.2	-	-
Absolute Basophil Count	0.03	-	-

As per the recommendation of International Council for Standardization in Hematology, the differential counts are additionally being reported as absolute numbers.

--End of Report--



Dr. Smita Priyam
MBBS, MD, Pathology
REGISTRAR

Note

- Abnormal results are highlighted.
- Results relate to the sample only.
- Kindly correlate clinically.



Narayana Superspeciality Hospital

(A Unit of Meridian Medical Research & Hospital Ltd.) CIN U85110W81995PLC071440
Registered office : Andul Road, Podrah, Howrah 711 109
Hospital Address : 120/1, Andul Road, Howrah 711 103
Email: info.nshhowrah@narayanahealth.org | www.narayanahealth.org



Appointments
180-0309-0309 (Toll Free)

Emergencies
83348 30003

DEPARTMENT OF LABORATORY MEDICINE

Final Report

Patient Name : Mr Kapil Dev Yadav MRN : 17650000251960 Gender/Age : MALE , 33y (06/02/1990)

Collected On : 16/09/2023 10:14 AM Received On : 16/09/2023 10:15 AM Reported On : 16/09/2023 01:15 PM

Barcode : J12309160114 Specimen : Serum Consultant : EXTERNAL(EXTERNAL)

Sample adequacy : Satisfactory Visit No : OP-001 Patient Mobile No : 8777205928

BIOCHEMISTRY

Test	Result	Unit	Biological Reference Interval
SERUM CREATININE			
Serum Creatinine (Two Point Rate - Creatinine Aminohydrolase)	1.13	mg/dL	0.66-1.25
eGFR (Calculated By MDRD Formula)	74.8	mL/min/1.73m ²	Indicative for renal impairment: <60 Note: eGFR is inaccurate for Hemodynamically unstable patients . eGFR is not applicable for less than 18 years of age .
Blood Urea Nitrogen (BUN) (Endpoint /Colorimetric - Urease)	9.81	mg/dL	9.0-20.0
Serum Sodium (Direct ISE - Potentiometric)	142	mmol/L	137.0-145.0
Serum Potassium (Direct ISE - Potentiometric)	4.2	mmol/L	3.5-5.1
LIPID PROFILE (CHOL,TRIG,HDL,LDL,VLDL)			
Cholesterol Total (Colorimetric - Cholesterol Oxidase)	211 H	mg/dL	Both: Desirable: < 200 Both: Borderline High: 200-239 Both: High: > 240
Triglycerides	195	mg/dL	Both: Normal: < 150 Both: Borderline: 150-199 Both: High: 200-499 Both: Very High: > 500
HDL Cholesterol (HDLC) (Colorimetric: Non HDL Precipitation Phosphotungstic Acid Method)	38 L	mg/dL	40.0-60.0
Non-HDL Cholesterol	173	-	-
LDL Cholesterol (Colorimetric)	140.00 H	mg/dL	Both: Optimal: < 100 Both: Near to above optimal: 100-129 Both: Borderline High: 130-159 Both: High: 160-189 Both: Very High: > 190

Narayana Superspeciality Hospital

(A Unit of Meridian Medical Research & Hospital Ltd.) CIN U85110W81995PLC071440
Registered office : Andul Road, Podrah, Howrah 711 109
Hospital Address : 120/1, Andul Road, Howrah 711 103
Email: info.nshhowrah@narayanahealth.org | www.narayanahealth.org



Appointments
180-0309-0309 (Toll Free)

Emergencies
83348 30003

Patient Name : Mr Kapil Dev Yadav MRN : 17650000251960 Gender/Age : MALE , 33y (06/02/1990)

VLDL Cholesterol (Calculated)	39	mg/dL	0.0-40.0
Cholesterol /HDL Ratio	5.6	-	-


LIVER FUNCTION TEST(LFT)

Bilirubin Total (Colorimetric -Diazo Method)	0.8	mg/dL	0.2-1.3
Conjugated Bilirubin (Direct) (Calculated)	0.2	mg/dL	0.0-0.4
Unconjugated Bilirubin (Indirect)	0.6	-	-
Total Protein (Colorimetric - Biuret Method)	8.6 H	g/dL	6.3-8.2
Serum Albumin (Colorimetric - Bromo-Cresol Green)	4.9	gm/dL	3.5-5.0
Serum Globulin (Calculated)	3.7 H	g/dL	2.0-3.5
Albumin To Globulin (A/G)Ratio (Calculated)	1.32	-	1.0-2.1
SGOT (AST) (Multipoint-Rate With P-5-P (pyridoxal-5-phosphate))	36	U/L	17.0-59.0
SGPT (ALT) (Multipoint-Rate With P-5-P (pyridoxal-5-phosphate))	48	U/L	<50.0
Alkaline Phosphatase (ALP) (Multipoint-Rate - P-nitro Phenyl Phosphate, AMP Buffer)	66	U/L	38.0-126.0
Gamma Glutamyl Transferase (GGT) (Multipoint Rate - L-glutamyl-p-nitroanilide (Szasz Method))	20	U/L	15.0-73.0

--End of Report--



Dr. Ritu Priya
MBBS, MD, Biochemistry
Consultant

<p>Narayana Superspeciality Hospital (A Unit of Meridian Medical Research & Hospital Ltd.) CIN U85110W81995PLC071440 Registered office : Andul Road, Podrah, Howrah 711 109 Hospital Address : 120/1, Andul Road, Howrah 711 103 Email: info.nshhowrah@narayanahealth.org www.narayanahealth.org</p>	 <p>Appointments 180-0309-0309 (Toll Free) Emergencies 83348 30003</p>
---	---

Patient Name : Mr Kapil Dev Yadav MRN : 17650000251960 Gender/Age : MALE , 33y (06/02/1990)

Note

- Abnormal results are highlighted.
- Results relate to the sample only.
- Kindly correlate clinically.



Narayana Superspeciality Hospital

(A Unit of Meridian Medical Research & Hospital Ltd.) CIN U85110W81995PLC071440
Registered office : Andul Road, Podrah, Howrah 711 109
Hospital Address : 120/1, Andul Road, Howrah 711 103
Email: info.nshhowrah@narayanahealth.org | www.narayanahealth.org



Appointments
180-0309-0309 (Toll Free)

Emergencies
83348 30003

DEPARTMENT OF LABORATORY MEDICINE

Final Report

Patient Name : Mr Kapil Dev Yadav MRN : 17650000251960 Gender/Age : MALE , 33y (06/02/1990)

Collected On : 16/09/2023 10:14 AM Received On : 16/09/2023 10:15 AM Reported On : 16/09/2023 12:16 PM

Barcode : J22309160101 Specimen : Whole Blood - ESR Consultant : EXTERNAL(EXTERNAL)

Sample adequacy : Satisfactory Visit No : OP-001 Patient Mobile No : 8777205928

HAEMATOLOGY

Test	Result	Unit	Biological Reference Interval
Erythrocyte Sedimentation Rate (ESR) (Modified Westergren Method)	15 H	mm/1hr	0.0-10.0

--End of Report--



Dr. Smita Priyam
MBBS, MD, Pathology
REGISTRAR

Note

- Abnormal results are highlighted.
- Results relate to the sample only.
- Kindly correlate clinically.



Narayana Superspeciality Hospital

(A Unit of Meridian Medical Research & Hospital Ltd.) CIN U85110W81995PLC071440
Registered office : Andul Road, Podrah, Howrah 711 109
Hospital Address : 120/1, Andul Road, Howrah 711 103
Email: info.nshhowrah@narayanahealth.org | www.narayanahealth.org



Appointments
180-0309-0309 (Toll Free)

Emergencies
83348 30003

Patient details:
Name:MR.KAPIL DEV YADAV
Age: 33 YEARS
Examination Date: 16.09.2023
Consultant Name:DR.

MRN:17650000251960
Gender:MALE
Processed Date: 16.09.2023
Patient Location: OPD

ECHOCARDIOGRAPHY REPORT

MEASUREMENT:

AO: 30 (20-40) mm	LVID(d): 45 (36-52) mm	IVS(d): 10 (6-11) mm
LA: 35 (19-40) mm	LVID(s): 28 (23-39) mm	PWd: 10 (6-11) mm
RVOT: 26 mm	TAPSE: 22 mm	LVEF ~ 65 %

VALVES:

Mitral Valve : Normal

Aortic Valve : Normal

Tricuspid Valve : Normal

Pulmonary Valve: Normal

CHAMBERS (Dimension)

Left Atrium : Normal

Right Atrium : Normal

Left Ventricle : Normal

Right Ventricle : Normal

SEPTAL

IVS : Intact

IAS : Intact

GREAT ARTERIES:

Aorta : Normal

Pulmonary Artery: Normal



PATIENT HELPLINE
1800-309-0309

Meridian Medical Research & Hospital Ltd.

Narayana Superspeciality Hospital

(CIN NO: U85110WS1995PLC071440)

120/1, Andul Road, Howrah-711 103

(Junction of 2nd Hooghly Bridge & Andul Road)

Tel: 033-71205055

info.nshhowrah@narayanahealth.org, www.narayanahealth.org

DOPPLER DATA:

	Velocity(in m/s)	Peak PG(mmHg)	Mean PG(mmHg)	Regurgitation
Mitral	E - 0.5 , A - 0.4			0/4
Aortic	1.0	4.0		0/4
Tricuspid	2.1	18		Trivial
Pulmonary	0.9	3.3		Trivial

LVOT : No significant gradient noted.

Vegetation/Thrombus: Nil

Pericardium : Normal

Other Findings : E/E'

Final Diagnosis:


Normal sized cardiac chambers.
 No significant regional wall motion abnormality of LV at rest.
 Normal LV systolic function. LV EF~ 65%
 Adequate LV diastolic compliance.

Clinical correlation please.

NOTE: Echo of Patient: MR.KAPIL DEV YADAV

MRN: 17650000251960

has been done on 16.09.2023 and reported on 16.09.2023



DR. SHAMICK SAHA
 Junior consultant

TECHNICIAN
 ASIS

TB: K. DEB



PATIENT HELPLINE
1800-309-0309

Meridian Medical Research & Hospital Ltd.
 Narayana Superspeciality Hospital
 (CIN NO: U85110WB1995PLC071440)
 120/1, Andul Road, Howrah-711 103
 (Junction of 2nd Hooghly Bridge & Andul Road)
 Tel: 033-71205055
info.nshhowrah@narayanahealth.org, www.narayanahealth.org

Patient Name	Kapil Dev Yadav	Requested By	EXTERNAL
MRN	17650000251960	Procedure DateTime	2023-09-16 13:23:57
Age/Sex	33Y 7M / Male	Hospital	NH-NMH & NSH

USG OF WHOLE ABDOMEN (SCREENING)

USG OBSERVATIONS:

LIVER: Normal in size, shape and outline. Parenchymal echogenicity is diffusely increased. No focal cystic or solid mass lesion. No intrahepatic biliary dilatation. Intrahepatic portion of IVC is normal. Porta hepatitis is normal.

GALL BLADDER: Wall thickness is normal. Luminal echoes are normal. No calculi. No pericholecystic fluid seen.

PORTAL VEIN: It appears normal.

C.B.D: Not dilated.

PANCREAS: Parenchymal echotexture normal. MPD appears normal. No focal lesion.

SPLEEN: Normal in size with normal echotexture. No focal or diffuse lesion.

KIDNEYS:

Right kidney measures 10.9 cm.

Left kidney measures 10.0 cm.

Both kidneys are normal in size, shape and outline. Parenchymal echotexture normal. Corticomedullary differentiation is well made out and is normal. Sinus echoes are normal. No hydronephrosis seen in both kidneys.

URINARY BLADDER: Wall thickness normal. Luminal echoes normal. No calculi.

PROSTATE: Measures: 2.5 x 3.4 x 2.1 cm =10 gms. Normal in size, shape and echo pattern with well demarcated outlines. No obvious focal area of calcification or mass lesion.

- No Ascites/ pleural effusion is seen at present.



IMPRESSION:

Present study suggests:

- Grade - I fatty liver.



DR. TRUNNI BHATTACHARJEE
MBBS, MDRD
Associate Consultant
WBMC. 84069

This is a digitally signed valid document. Reported Date/Time: 2023-09-16 13:48:59

Page 2 of 2



PATIENT HELPLINE
1800-309-0309

Meridian Medical Research & Hospital Ltd.
Narayana Superspeciality Hospital
(CIN NO: U85110W81995PLC071440)
120/1, Andul Road, Howrah-711 103
(Junction of 2nd Hooghly Bridge & Andul Road)
Tel: 033-71205055
www.narayanahealth.org. www.narayanahealth.org

Patient Name	Kapil Dev Yadav	Requested By	EXTERNAL
MRN	17650000251960	Procedure DateTime	2023-09-16 12:17:40
Age/Sex	33Y 7M / Male	Hospital	NH-NMH & NSH

X-RAY CHEST PA VIEW

Bilateral bronchovascular markings are prominent.

Bilateral costophrenic angles are unremarkable.

Bilateral hila are unremarkable.

Domes of diaphragm are normal in morphology and contour.

Cardiac size is within normal limits.

Bony thoracic cage appears normal.

Not for medico legal purpose. This is only a Radiological Impression and not Diagnosis. Like all diagnostic modalities, X-ray Scan also has its limitations. Therefore, X-ray Scan report should be interpreted in correlation with clinical and pathological findings. In case of any discrepancy in report due to machine or typing error kindly get it rectified immediately. All typing and topographical error is regretted and if detected at any time is correctable. Please inform us immediately. Undisplaced fractures may be overlooked on Plain x-ray examination, further evaluation with CT or other relevant investigation may be recommended if there is clinical suspicion.



Dr Manish Kumar Jha
MD Radio Diagnosis
Consultant Radiologist

This is a digitally signed valid document. Reported Date/Time: 2023-09-17 10:08:30



Patient Name	Kapil Dev Yadav	Requested By	EXTERNAL
MRN	17650000251960	Procedure DateTime	2023-09-16 12:17:40
Age/Sex	33Y 7M / Male	Hospital	NH-NMH & NSH

X-RAY CHEST PA VIEW

Bilateral bronchovascular markings are prominent.

Bilateral costophrenic angles are unremarkable.


Bilateral hila are unremarkable.

Domes of diaphragm are normal in morphology and contour.

Cardiac size is within normal limits.

Bony thoracic cage appears normal.

Not for medico legal purpose. This is only a Radiological Impression and not Diagnosis. Like all diagnostic modalities, X-ray Scan also has its limitations. Therefore, X-ray Scan report should be interpreted in correlation with clinical and pathological findings. In case of any discrepancy in report due to machine or typing error kindly get it rectified immediately. All typing and topographical error is regretted and if detected at any time is correctable. Please inform us immediately. Undisplaced fractures may be overlooked on Plain x-ray examination, further evaluation with CT or other relevant investigation may be recommended if there is clinical suspicion.



Dr Manish Kumar Jha
MD Radio Diagnosis
Consultant Radiologist

This is a digitally signed valid document. Reported Date/Time: 2023-09-17 10:08:30



ID: 11650000251960
Name: Dev Yadav, Kapil
Age: 33 Years
Gender: Male

2023-09-16 10:43:17

Vent. Rate 68 bpm
PR Interval 158 ms
QRS Duration 90 ms
QT/QTc Interval 348/362 ms
P/QRS/T Axes 23/57/11 deg
QTc/QTcdgcs

Sinus rhythm
Small inferior Q waves noted: probably normal ECG
Normal ECG

Unconfirmed Diagnosis

PLEASE CORRELATE CLINICALLY



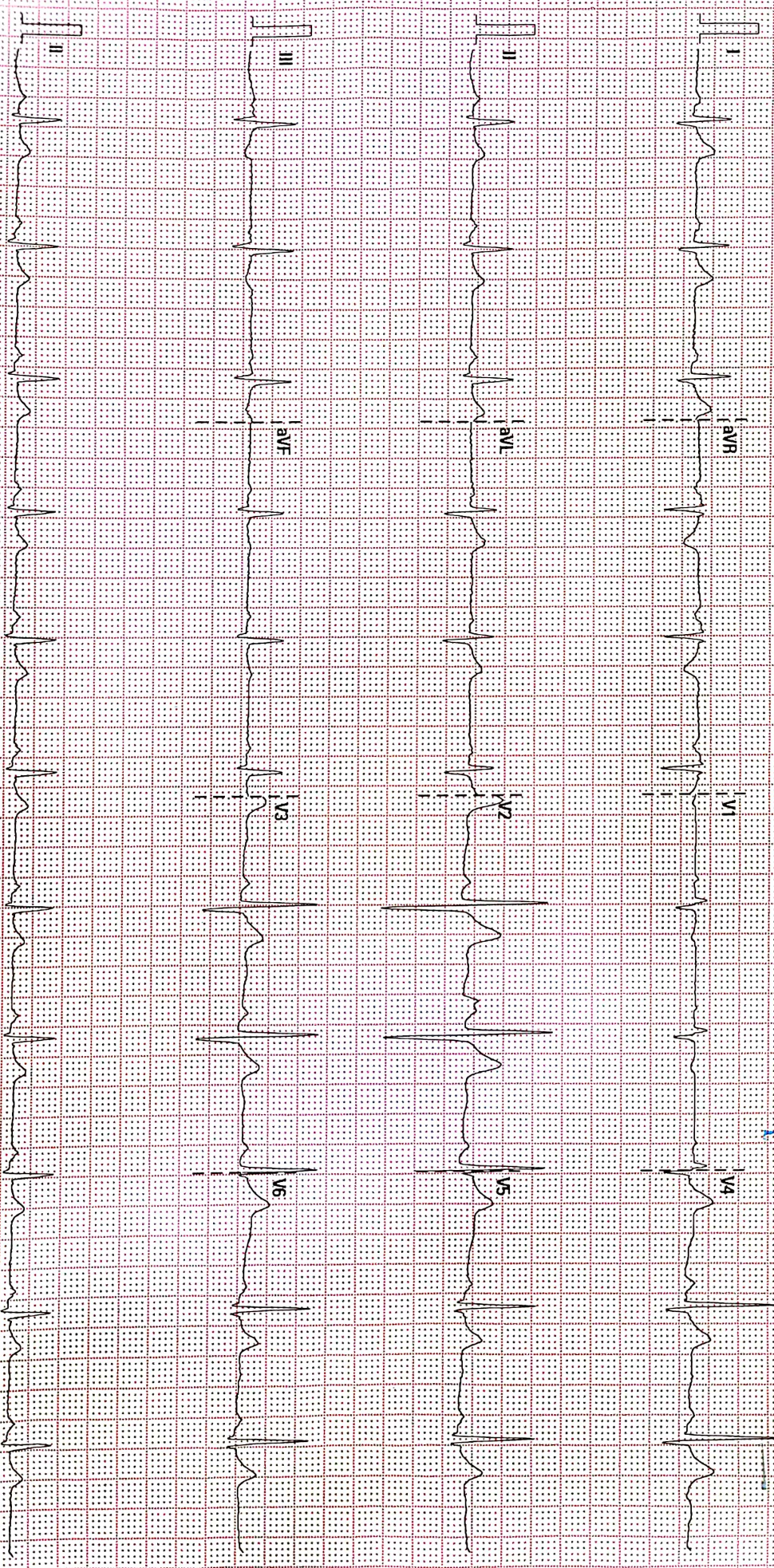

25 mm/s 10 mm/mV 50 Hz BDR 35 Hz

Narayana Superspecialty Hospital

02:10:00/28 4:1

SN:FA-19030337

Please Keep A Photocopy

DEPARTMENT OF LABORATORY MEDICINE

Final Report

Patient Name : Mr Kapil Dev Yadav MRN : 17650000251960 Gender/Age : MALE , 33y (06/02/1990)

Collected On : 16/09/2023 10:14 AM Received On : 16/09/2023 10:15 AM Reported On : 16/09/2023 12:24 PM

Barcode : J12309160116 Specimen : Whole Blood Consultant : EXTERNAL(EXTERNAL)

Sample adequacy : Satisfactory Visit No : OP-001 Patient Mobile No : 8777205928

BIOCHEMISTRY

Test	Result	Unit	Biological Reference Interval
HBA1C			
HbA1c (HPLC)	5.6	%	Both: Normal: 4.0-5.6 Both: Prediabetes: 5.7-6.4 Both: Diabetes: => 6.5 ADA standards 2019 (Carpenter/ Coustan)
Estimated Average Glucose	114.02	-	-

Interpretation:
1. HbA1C above 6.5% can be used to diagnose diabetes provided the patient has symptoms. If the patient does not have symptoms with HbA1C>6.5%, repeat measurement on further sample. If the repeat test result is <6.5%, consider as diabetes high risk and repeat measurement after 6 months.
2. HbA1C measurement is not appropriate in diagnosing diabetes in children, suspicion of type 1 diabetes, symptoms of diabetes for less than 2 months, pregnancy, hemoglobinopathies, medications that may result sudden increase in glucose, anemia, renal failure, HIV infection, malignancies, severe chronic hepatic, and renal disease.
3. Any sample with >15% should be suspected of having a haemoglobin variant.

--End of Report--



Dr. Ritu Priya
MBBS, MD, Biochemistry
Consultant

- Note**
- Abnormal results are highlighted.
 - Results relate to the sample only.
 - Kindly correlate clinically.



DEPARTMENT OF LABORATORY MEDICINE

Final Report

Patient Name : Mr Kapil Dev Yadav MRN : 17650000251960 Gender/Age : MALE , 33y (06/02/1990)

Collected On : 16/09/2023 12:45 PM Received On : 16/09/2023 12:46 PM Reported On : 18/09/2023 02:43 PM

Barcode : J42309160008 Specimen : Urine Consultant : EXTERNAL(EXTERNAL)

Sample adequacy : Satisfactory Visit No : OP-001 Patient Mobile No : 8777205928

CLINICAL PATHOLOGY

Test	Result	Unit	Biological Reference Interval
Urine For Sugar	Absent	-	-

URINE ROUTINE & MICROSCOPY

PHYSICAL EXAMINATION

Volume	50	ml	-
Colour	Pale Straw	-	-
Appearance	Clear	-	-

CHEMICAL EXAMINATION

pH(Reaction)	6.5	-	4.8-7.5
Sp. Gravity	1.010	-	1.002-1.030
Protein	Absent	-	-
Urine Glucose	Absent	-	Negative
Ketone Bodies	Absent	-	-
Bile Salts	Absent	-	Negative
Bile Pigment (Bilirubin)	Absent	-	Negative
Urobilinogen	Normal	-	-
Urine Leucocyte Esterase	Absent	-	-
Blood Urine	Absent	-	Negative
Nitrite	Absent	-	Negative

Narayana Superspeciality Hospital

(A Unit of Meridian Medical Research & Hospital Ltd.) CIN U85110W81995PLC071440
Registered office : Andul Road, Podrah, Howrah 711 109
Hospital Address : 120/1, Andul Road, Howrah 711 103
Email: info.nshhowrah@narayanahealth.org | www.narayanahealth.org



Appointments
180-0309-0309 (Toll Free)

Emergencies
83348 30003

Patient Name : Mr Kapil Dev Yadav MRN : 17650000251960 Gender/Age : MALE , 33y (06/02/1990)

MICROSCOPIC EXAMINATION

Pus Cells	2-3	/hpf	0 - 2
RBC	Not Found	-	0 - 3
Epithelial Cells	1-2	/hpf	-
Crystals	Not Found	-	-
Casts	Not Found	-	-
Bacteria	Not Found	-	-
Yeast Cells	Not Found	-	-

--End of Report--



Dr. Smita Priyam
MBBS, MD, Pathology
REGISTRAR

Note

- Abnormal results are highlighted.
- Results relate to the sample only.
- Kindly correlate clinically.



Narayana Superspeciality Hospital

(A Unit of Meridian Medical Research & Hospital Ltd.) CIN U85110W81995PLC071440
Registered office : Andul Road, Podrah, Howrah 711 109
Hospital Address : 120/1, Andul Road, Howrah 711 103
Email: info.nshhowrah@narayanahealth.org | www.narayanahealth.org



Appointments
180-0309-0309 (Toll Free)

Emergencies
83348 30003