

HC 48529
31 Years

AKANKSHA Pal
Female

3/20/2024 11:30:36 AM

Rate 63 . Sinus arrhythmia.....V-rate 54- 78, variation>10%

PR 181
QRSD 88
QT 365
QTc 374

--AXIS--

P 81
QRS 76
T 54

- OTHERWISE NORMAL ECG -

12 Lead; Standard Placement

Unconfirmed Diagnosis



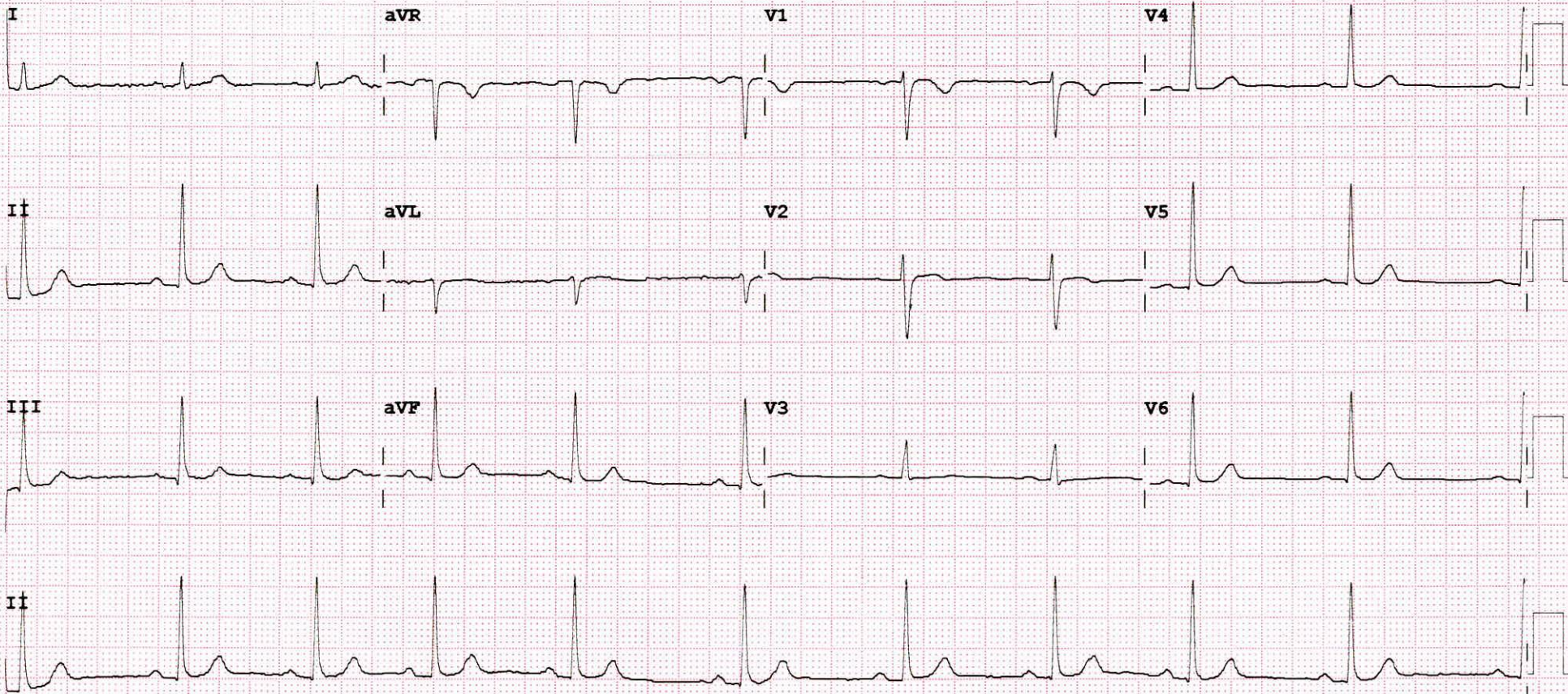

Device:

Speed: 25 mm/sec

Limb: 10 mm/mV

Chest: 10.0 mm/mV

F 60~ 0.50- 40 Hz W

100B CL

P?



DEPARTMENT OF LABORATORY

NAVI MUMBAI

Patient Name : Mrs. AKANKSHA PAL	Age / Gender : 31 Y(s)/Female
Bill No/ UMR No : NMBC62818/NMU0048529	Referred By : Dr. DMO
Received Dt : 20-Mar-24 08:40 am	Report Date : 21-Mar-24 09:26 am

FINAL REPORT

<u>Parameters</u>	<u>Specimen</u>	<u>Result</u>	<u>Biological Reference Intervals</u>	<u>Method</u>
CUE (COMPLETE URINE EXAMINATION)				
<u>PHYSICAL EXAMINATION</u>				
VOLUME	Urine	30ML		
COLOUR		PALE YELLOW	PALE YELLOW	
APPEARANCE		SLIGHTLY HAZY	CLEAR	
DEPOSIT		ABSENT	ABSENT	
<u>CHEMICAL EXAMINATION</u>				
SPECIFIC GRAVITY	Urine	1.015	1.000 - 1.030	Dipstick
PH		5.0	5.0 - 8.0	Dipstick
PROTEIN		NEGATIVE	NEGATIVE	Dipstick/Heat coagulation test
GLUCOSE		ABSENT	ABSENT	Dipstick/Benedict's test
UROBILINOGEN		NORMAL	NORMAL	Dipstick
KETONE		NEGATIVE	NEGATIVE	Dipstick/Rothera's Nitroprusside test.
BILIRUBIN		NEGATIVE	NEGATIVE	Dipstick/Fouchet's test
BILE SALT		NEGATIVE	NEGATIVE	Hay's sulphur powder test
BILE PIGMENT		NEGATIVE	NEGATIVE	Fouchet test
NITRITE		NEGATIVE	NEGATIVE	Dipstick
LEUCOCYTE ESTERASE		NEGATIVE	NEGATIVE	
<u>MICROSCOPIC EXAMINATION</u>				
PUS CELLS	Urine	3-4	0 - 5 /hpf	MICROSCOPIC EXAMINATION
RBC		NIL	0 - 5 /hpf	MICROSCOPIC EXAMINATION
EPITHELIAL CELLS		6-8	0 - 5 /hpf	MICROSCOPIC EXAMINATION
CRYSTALS		NIL	NIL	MICROSCOPIC EXAMINATION
CASTS		NIL	NIL	MICROSCOPIC EXAMINATION
BACTERIA		Occasional		MICROSCOPIC EXAMINATION
YEAST		ABSENT		
AMORPHOUS DEPOSITS		ABSENT		
SPERMATOZOA				

Microscopic examination of urine is carried out on centrifuged urinary sediment.

*** End Of Report ***





MEDICOVER HOSPITALS

DEPARTMENT OF LABORATORY

NAVI MUMBAI

Patient Name : Mrs. AKANKSHA PAL

Age / Gender : 31 Y(s)/Female

Bill No/ UMR No : NMBC62818/NMU0048529

Referred By : Dr. DMO

Received Dt : 20-Mar-24 08:40 am

Report Date : 21-Mar-24 09:26 am

Parameters

Specimen

Result

Biological Reference In Method





DEPARTMENT OF LABORATORY

NAVI MUMBAI

Patient Name : Mrs. AKANKSHA PAL	Age / Gender : 31 Y(s)/Female
Bill No/ UMR No : NMBC62818/NMU0048529	Referred By : Dr. DMO
Received Dt : 20-Mar-24 08:40 am	Report Date : 20-Mar-24 12:44 pm

FINAL REPORT

<u>Parameter</u>	<u>Specimen</u>	<u>Result Values</u>	<u>Biological Reference</u>	<u>Method</u>
COMPLETE BLOOD COUNT				
RBC				
R B C COUNT	Blood	4.54	3.8 - 4.8 $10^6/\mu\text{L}$	
HEMOGLOBIN		11.7	12.0 - 15.0 g/dl	
PCV/HCT		36.3	40 - 50 %	
MCV		80	36 - 46 %	
MCH		25.7	83 - 101 fl	
MCHC		32.1	83 - 101 fl	
RDW(cv)		13.3	27 - 32 pg	
			31.5 - 34.5 g/dL	
			11.6 - 14.0 %	
PLATELETS				
PLATELET COUNT	Blood	100	150 - 400 $10^3/\mu\text{L}$	
MPV		14.1	7.5 - 11.5 fl	
WBC				
TC (TOTAL LEUCOCYTE COUNT)	Blood	7.5	4.0 - 11.0 $10^3/\mu\text{l}$	
DIFFERENTIAL COUNT				
NEUTROPHILS	Blood	52	40 - 80 %	
LYMPHOCYTES		44	20 - 40 %	
MONOCYTES		03	02 - 10 %	
EOSINOPHILS		01	00 - 06 %	
BASOPHILS		00	00 - 01 %	
PERIPHERAL SMEAR EXAMINATION		:		
RBC				
WBC				
PLATELETS				
ESR	CITRATED BLOOD	70	0 - 20 mm/1st hour	WESTERGREN'S METHOD
BLOOD GROUPING AND RH				
BLOOD GROUP		" O "		
RH TYPE		POSITIVE		TUBE AGGLUTINATION

Mild anisopoikilocytosis. Predominantly normocytic normochromic with microcytes and ovalocytes.
Normal morphology.
Reduced in smear. Macroplatelets and giant platelets are also seen.

*** End Of Report ***





MEDICOVER HOSPITALS

DEPARTMENT OF LABORATORY

NAVI MUMBAI

Patient Name : Mrs. AKANKSHA PAL

Age / Gender : 31 Y(s)/Female

Bill No/ UMR No : NMBC62818/NMU0048529

Referred By : Dr. DMO

Received Dt : 20-Mar-24 08:40 am

Report Date : 20-Mar-24 03:53 pm

Parameters

Specimen Result

TUBE AGGLUTINATI





MEDICOVER HOSPITALS

DEPARTMENT OF LABORATORY

NAVI MUMBAI

Patient Name : Mrs. AKANKSHA PAL	Age / Gender : 31 Y(s)/Female
Bill No/ UMR No : NMBC62818/NMU0048529	Referred By : Dr. DMO
Received Dt : 20-Mar-24 08:40 am	Report Date : 20-Mar-24 11:11 am

FINAL REPORT

<u>Parameters</u>	<u>Specimen</u>	<u>Result</u>	<u>Biological Reference Intervals</u>	<u>Method</u>
SERUM ELECTROLYTES				
SERUM SODIUM		142	136 - 145 mmol/L	ISE INDIRECT
SERUM POTASSIUM		4.4	3.5 - 5.1 mmol/L	ISE INDIRECT
SERUM CHLORIDES		105	98 - 107 mmol/L	ISE INDIRECT
T3,T4 AND TSH				
T3		110.9	70 - 204 ng/dL	Method : ECLIA
T4		5.63	5.1 - 14.1 ug/dL	Method : ECLIA
TSH(THYROID STIMULATING HORMONE)		5.23	0.270 - 4.20 uIU/mL	Method : ECLIA
SERUM CREATININE				
CREATININE		0.62	0.6 - 1.2 mg/dl	Method : jaffe
BUN / CREATININE RATIO				
BUN (Blood Urea Nitrogen.)		7	7.0 - 21.0 mg/dL	Calculated
SERUM CREATININE		0.62	0.6 - 1.2 mg/dL	
BUN / CREATININE RATIO		11.29	10 - 20	
LFT(LIVER FUNCTION TEST)				
TOTAL BILIRUBIN		0.4	< 1.2 mg/dL	Method : Diazo Method
DIRECT BILIRUBIN		0.1	<= 0.20 mg/dL	Method: Diazo Method
INDIRECT BILIRUBIN		0.3	<= 1.0 mg/dL	
SGPT (ALT)		26	<= 33 U/L	Method : UV without P5P
SGOT (AST)		21	<= 32 U/L	Method : UV without P5P
ALKALINE PHOSPHATASE (ALP)		135	40 - 129 U/L	Method : PNPP, AMP Buffer - IFCC Ref.
TOTAL PROTEINS		7.7	35 - 105 U/L	Method : Biuret method
SERUM ALBUMIN		4.8	6.0 - 8.0 g/dL	Method : Bromcresol Green (BCG)
GLOBULINS		2.9	3.5 - 5.2 g/dL	
A/G RATIO		1.66	2.5 - 3.5 g/dL	
GAMMA GLUTAMYL TRANSFERASE(GGT)		57	1.2 - 2.5	Method : G-glutamyl-carboxy-nitr oanilide - IFCC Ref.
			6 - 42 U/L	
BUN(BLOOD UREA NITROGEN)				
BUN (Blood Urea Nitrogen.)		7	7.0 - 21.0 mg/dL	Calculated





DEPARTMENT OF LABORATORY

NAVI MUMBAI

Patient Name : Mrs. AKANKSHA PAL	Age /Gender : 31 Y(s)/Female
Bill No/ UMR No : NMBC62818/NMU0048529	Referred By : Dr. DMO
Received Dt : 20-Mar-24 08:40 am	Report Date : 20-Mar-24 12:14 pm

<u>Parameter</u>	<u>Specimen</u>	<u>Result Values</u>	<u>Biological Reference</u>	<u>Method</u>
TOTAL PROTEIN				
TOTAL PROTEINS		7.7	6.0 - 8.0 g/dL	Method : Biuret method
LIPID PROFILE				
TOTAL CHOLESTEROL		197	Desirable : : < 200 mg/dL Borderline High : : 200 - 239 mg/dL High risk : > 240 mg/dL	METHOD : Enzymatic colorimetric
HDL CHOLESTEROL		48	Low : : < 40 mg/dL High : : > 60 mg/dL	Homogeneous enzymatic colorimetric
LDL CHOLESTEROL		134	Optimal : - < 100 mg/dL Near Optimal : 100 - 129 mg/dL Borderline High : 130 - 159 mg/dL High : 160 - 189 mg/dL Very High : - > 190 mg/dL	Direct-Enzymatic colorimetric
VLDL		18		
SERUM TRYGLYCERIDES		90	< 150 mg/dL Borderline High : 150 - 199 mg/dL High : 200 - 499 mg/dL	METHOD: Enzymatic colorimetric
CHO/HDL RATIO		4.1	Normal : - < 3.5 High Risk : - > 5.0	
LDL/HDL RATIO		2.79		
SERUM URIC ACID		5.5	2.4 - 5.7 mg/dL	uricase
FBS (FASTING BLOOD GLUCOSE WITH URINE GLUCOSE)				
FASTING BLOOD GLUCOSE		97	Normal Range : 70 - 99 mg/dL	Hexokinase
HBA1C (GLYCOSYLATED HAEMOGLOBIN)				
HBA1C		5.9	< 5.7 Normal Prediabetic 5.7 - 6.4 & >=6.5 Diabetic %	TINIA
MPG(Mean Plasma Glucose)		123	Excellent Control : 90 - 120 mg/dL Good Control : 121 - 150 mg/dL	
PLBS (POST LUNCH BLOOD SUGAR WITH URINE SUGAR)				
PLBS (POST LUNCH BLOOD GLUCOSE)		120	110 - 180 mg/dL	Hexokinase
URINE SUGAR		Nil		Dipstick

*** End Of Report ***





MEDICOVER HOSPITALS

DEPARTMENT OF LABORATORY

NAVI MUMBAI

Patient Name : Mrs. AKANKSHA PAL

Age / Gender : 31 Y(s)/Female

Bill No/ UMR No : NMBC62818/NMU0048529

Referred By : Dr. DMO

Received Dt : 20-Mar-24 12:00 pm

Report Date : 21-Mar-24 08:36 am

<u>Parameter</u>	<u>Specimen</u>	<u>Result Values</u>	<u>Biological Reference</u>	<u>Method</u>
------------------	-----------------	----------------------	-----------------------------	---------------

Lab Incharge

Dr. VISHAL MEHROTRA, MD Pathology
Head of Laboratory Services

Verified By : : 028941

Test results related only to the item tested.

No part of the report can be reproduced without written permission of the laboratory.





MEDICOVER HOSPITALS

MEDICAL HEALTH CHECK- UP ASSESMENT FORM

NAME : Mr / Mrs Akanksha - Pal

DATE: 20/3/24

AGE : 31 y/o

SEX: Male / Female

NMU: NMU000 48529

DOCTOR'S NAME:
Health - Package

TEMP :	<u>96.2</u>	° f	BP :	<u>100/60</u>	mmHg
PULSE :	<u>56</u>	b/m	HEIGHT :	<u>159</u>	cm
RR :	<u>20</u>	b/m	WEIGHT :	<u>67.2</u>	kg
SPO2 :	<u>98</u>	% RA	HGT:	<u>-</u>	

REMARK:



MEDICOVER
HOSPITALS

NAVI MUMBAI

Atanksha Pal.

S/B :- Dr. Mandira Kamble -

O/E :- Caries present :- $\frac{8}{6}$

Stain⁺ Calculus⁺⁺

Advice :- Oral prophylaxis.

Restoration :- $\frac{8}{6}$

Dr. Mandira Sushil Kamble
MDS in Conservative Dentistry And Endodontics
Reg. No. A-43282

M. Kamble





DEPARTMENT OF OPHTHALMOLOGY

MEDICOVER HOSPITALS

DATE: 20/3/24

PATIENT NAME: ~~xxxx~~ Alconcha pol AGE / SEX: 31/P NAVI MUMBAI

UMR NO: 00000048529

	RE	LE
VA (DISTANCE)	6/6 <u>ang</u>	6/6 <u>ang</u>
VA(NEAR)	Ng <u>ang</u>	Ng <u>ang</u>
COLOUR VISION	Normal	Normal

		SPHERE	CYLINDER	AXIS	VA
MRx	O D Ⓡ	-0.50	-0.75	60°	6/6, Ng
	O S Ⓛ	-0.50	-0.75	180°	6/6, Ng

HISTORY :

- H/O Thyroid disorders - 5 yrs. H/O using spectacles.
 - N/H/O Ocular trauma Allergis. & surgeries.

OCULAR FINDINGS :

ADVICE:





MEDICOVER
HOSPITALS

NAVI MUMBAI

2 D Transthoracic Echocardiography and Colour Doppler

NAME	UMR No	REF. BY
MRS. AKANKSHA PAL	48529	HEALTH CHECK UP

DATE	AGE	SEX
20/03/2024	31 YRS.	FEMALE

ECHO FINDINGS :

No RWMA.

LVEF is 60%.

No left ventricle diastolic dysfunction.

Trivial mitral regurgitation.

No aortic regurgitation. No aortic stenosis.

Trivial tricuspid regurgitation. No pulmonary hypertension.

PASP = 25 mmHg.

IAS & IVS Are Intact.

No Thrombus/ Vegetation/ Pericardial Effusion.

Normal RV systolic function. No hepatic congestion.

DR ANUP V MAHAJANI

MBBS, MD (MED), DNB (CARDIOLOGY)

INTERVENTIONAL CARDIOLOGIST

REG NO 2013/05/1759





MEDICOVER
HOSPITALS

NAVI MUMBAI

M- MODE MEASUREMENTS (in Cm)

LA	3.4
AORTA	2.9
LVID (d)	4.3
LVID (s)	3.3
IVS (d)	1.0
PW (d)	1.0
LVEF %	60

COLOUR DOPPLER

Mitral Velocity	AJV	PJV	MS	MR	AS	AR	TR
A>E	1.4	0.7	Nil	Trivial	Nil	Nil	Trivial

-----**END OF THE REPORT**-----


DR ANUP V MAHAJANI

MBBS, MD (MED), DNB (CARDIOLOGY)

INTERVENTIONAL CARDIOLOGIST

REG NO 2013/05/1759



Patient ID:	NMU0048529	Patient Name:	AKANKSHA PAL
Age:	31 Years	Sex:	F
Accession Number:	NMBC62818	Modality:	DX
Referring Physician:	DR.DMO	Study:	CHEST
Study Date:	20-Mar-2024		

X RAY CHEST PA VIEW

Both lungs are clear.

The frontal cardiac dimensions are normal.

The pleural spaces are clear.

Both hilar shadows are normal in position and density.

No diaphragmatic abnormality is seen.

The soft tissues and bony thorax are normal.

Impression:

- **No significant abnormality is seen.**



Dr. Ashwin Y.
M.D. (Radio-Diagnosis)

Patient ID:	NMU0048529	Patient Name:	AKANKSHA PAL
Age:	31 Years	Sex:	F
Accession Number:	NMBC62818	Modality:	US
Referring Physician:	DR.DMO	Study:	USG ABDOMEN WHOLE
Study Date:	20-Mar-2024	Study Time:	09:25:00

USG WHOLE ABDOMEN (TAS)

LIVER is moderately enlarged in size (18.4 cm), normal in shape and echotexture. No evidence of any focal lesion. The portal vein appears normal & shows normal hepato-petal flow. No evidence of intra-hepatic biliary duct dilatation.

GALL BLADDER appears partially distended with normal wall thickness. There is no obvious calculus or pericholecystic collection. CBD appears normal.

Visualised parts of head & body of PANCREAS appear normal.

SPLEEN is normal in size and echotexture. No focal lesion seen. Splenic vein is normal.

Both kidneys are normal in size, shape and echotexture with normal parenchymal reflectivity and maintained cortico-medullary differentiation. No hydronephrosis or calculi or mass seen.

URINARY BLADDER is adequately distended; no e/o wall thickening or mass or calculi seen. Post-void residue is not significant.

UTERUS is anteverted and is normal in size, shape and echotexture; No focal lesion seen. ET measures – 8.0 mm.

Both ovaries are normal in size, shape and position.


Visualised bowel loops appear normal. There is no free fluid seen.

NB:- This scan does not rule out all pathologies related to bowel and appendix.

IMPRESSION –

- **Moderate hepatomegaly.**
- **No other significant abnormality detected.**

THIS REPORT IS NOT TO BE USED FOR MEDICOLEGAL PURPOSE. THE CONTENTS OF THIS REPORT REQUIRE CLINICAL CO-RELATION BEFORE ANY APPLICATION.



Dr. Ashwin Y.
M.D. (Radio-Diagnosis)