SUBURBAN DIAGNOSTICS - VASHI



Patient Name:PADMAVATI S SORAGAVIPatient ID:2120532689

Date and Time: 24th Jul 21 9:55 AM

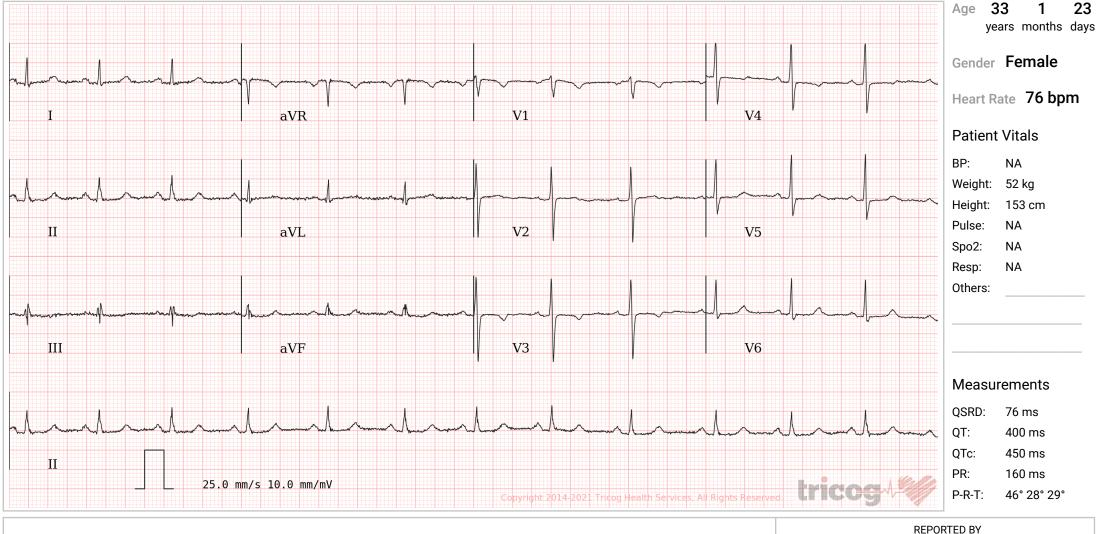

Sinus Rhythm, Normal Axis. T wave changes seen in Anterior wall chest leads may be a normal variant in females, however, please rule out ischemia and kindly correlate clinically.Please correlate clinically.

REPORTED BY

Dr.Anand N Motwani M.D (General Medicine) Reg No 39329 M.M.C

Disclaimer: 1) Analysis in this report is based on ECG alone and should be used as an adjunct to clinical history, symptoms, and results of other invasive and non-invasive tests and must be interpreted by a qualified physician. 2) Patient vitals are as entered by the clinician and not derived from the ECG.