

DEPT. OF APOLLO HEALTH CHECK

QF400AHB.pf.8202

AHB.0000914328
MRS. V NAGAJYOTHI
Age: 30 Year(s) Year(s)/Female
22 Oct 2022 10:23:33 AM

CASE RECORD



Age :

Sex : M/F

UHID :

Physical Examination

General : Build

Height 161cm Weight 69.4kg BMI :

Anaemia

Icterus

Cyanosis

Clubbing

Oedema

Glands

HEAD & NECK :

ENT :

CVS :

Heart Rate & Rhythm 96 bpm.

B.P. : Supine 104/63 Sitting

Standing SpO2 98

Chest shape mmHg

Heart Sounds

Murmurs

Thrills

Rate & Type

Breath Sounds

Screening Echo
Normal LV function
EF 60%
No Rums
Rsp 20 + Rsp
Abdomen - 9 cm

Dr. MEHTA . Y

MBBS, DNB (Family Medicine)
Senior Consultant Physician
Reg. No. : ANP20010000845KTK

Place Label Here

Mrs. V Nagayothi
AHB-0000914328
30/F

If label not available, write Pt. Name, UHID No.,
Age, Sex, Date, Name of Treating Physician

Allergies : ? Pain killers	Fall Risk Assessment		Wt: 69.4	Ht: 161	T: _____	P: 96	BP: 104/63
	H/o fall (within 1 year)	Yes No					
Mobility Aid	Yes No						
Gait	Dep. Indep.	Pain 0 /10	<input checked="" type="checkbox"/> Psychological & Social Assessment done				

- Routine HC

- G/o Irregular periods - on treatment
- G/o Recurrent infections (hr) arm pit
- H/o ? TB - used ATT for 9 months in 2021
- S/P ? I&D of (R) axillary abscess - in Jan 2021

- ① Prediabetes - HbA1c - 6.2%
- ② LDL-C - 105 mg/dl; TG - 285 mg/dl
- ③ Hypertension
- ④ Bilateral cystic ovaries

Adv:

- Gynecological consultation
- Diabetes, low fat high fiber diet
- Dr. Vinay consultation

Kindly get this document scanned at the counter for the record purpose

Heav
Signature and Date

DENTAL SCRIPT



080-41103111

Date: 22/10/2022

Patient ID: AMB 0000914328

MHC

Patient Name: Nagajyothi

Age: 30

Sex: Male

Female

Main Complaint: ARC

Medical History: NRH

Drug Allergy: Not known

Medication currently taken by the Guest :

Initial Screenign Findings :

Dental Caries: +7

Missing Teeth :

Impacted Teeth :

Attrition / Abrasion :

Bleeding :

Pockets / Recession :

Calculus / Stains: + + / +

Mobility :

Restored Teeth :

Non - restorable Teeth for extraction /
Root Stumps :

Malocclusion :

None 7/

Others :

Advice :-

Seal prophylaxis
Restoration 7/

Doctor

Name & Signature : Dr. Midhi Khondra

[Signature]
22/10/22

YOUR CLINICAL TEST RESULTS

Mrs. V NAGAJYOTHI

FEMALE / 30 Yrs / AHB.0000914328 / AHBHC110487

2022 MEDIWHEEL FULL BODY HEALTH CHECK UP FEMALE BELOW 40 YEARS

Date : 22/10/2022

HEMOGRAM

Test Name	Result	Unit	Level	Range
Hemoglobin : Oxyhemoglobin method (Photometric measurement)	12.8	g/dL	●	11.5 - 15.5
RBC Count (Impedance)	4.71	$\times(10)^{12}$ /l	●	3.7 - 4.8
Packed cell volume (Calculated)	40	%	●	34 - 46
MCV (Derived from RBC histogram)	85	fl	●	83 - 101
MCH (Calculated)	27	pg	●	27 - 32
MCHC (Calculated)	32	g/dl	●	31.5 - 34.5
RDW (Calculated)	13.4	%	●	11.60-14.00
Platelet Count (Impedance)	359	$\times(10)^9$ /l	●	150 - 450
WBC Count (Impedance)	10.36	$\times(10)^9$ /l	●	4 - 11
Neutrophils	69	%	●	40 - 80
Lymphocytes	26	%	●	8.6 - 23.8
Monocytes	3	%	●	2 - 10
Eosinophils	2	%	●	1 - 6
Basophils	0	%	●	0 - 2
LEUCOCYTE SEDIMENTATION RATE (ESR) (Teflon Capillary Photometry)	40 *	mm/1st hr	●	Adult Female- 0 - 20

URINE ROUTINE (CUE)

Test Name	Result	Unit	Level	Range
Color :	Yellow		●	Yellow
	● Within Normal Range	● Boderline High/Low	● Outside Range	

YOUR CLINICAL TEST RESULTS

Mrs. V NAGAJYOTHI

FEMALE / 30 Yrs / AHB.0000914328 / AHBHC110487

2022 MEDIWHEEL FULL BODY HEALTH CHECK UP FEMALE BELOW 40 YEARS

Date : 22/10/2022

Volume :	30	ml	
Appearance	Turbid		Clear
pH	6.5		
Specific Gravity	1.010 *		
Protein :	NEGATIVE	●	1.016 - 1.022
Glucose:	NEGATIVE		NEGATIVE
Ketone	NEGATIVE		NEGATIVE
Bile Salts :	NEGATIVE		NEGATIVE
Bile Pigments:	NEGATIVE		NEGATIVE
Urobilinogen	0.2	E.U./dL	NEGATIVE
Blood :	3+	●	0.2 - 1.0
Nitrate:	NEGATIVE		NEGATIVE
Leucocyte Esterases	NEGATIVE		NEGATIVE
RBC	12-14 /h.p.f	Cells/hpf	NEGATIVE
Pus Cells	2-4 /h.p.f	/HPF	0 - 2
Epithelial Cells	1-2 /h.p.f		0 - 5
			Occasional - Few

BLOOD GROUPING AND TYPING (ABO and Rh)

Test Name	Result	Unit	Level	Range
Blood Group:	O			
Rh (D) Type:	POSITIVE			

● Within Normal Range ● Borderline High/Low ● Outside Range

YOUR CLINICAL TEST RESULTS

Mrs. V NAGAJYOTHI

FEMALE / 30 Yrs / AHB.0000914328 / AHBHC110487

2022 MEDIWHEEL FULL BODY HEALTH CHECK UP FEMALE BELOW 40 YEARS

Date : 22/10/2022

Method: COLUMN AGGLUTINATION

LIVER FUNCTION TEST (PACKAGE)

Test Name	Result	Unit	Level	Range
ALT(SGPT) - SERUM	10	U/L	●	<= 35

Test Name	Result	Unit	Level	Range
GLOBULIN - SERUM - CALCULATED	3.6	g/dL	●	Adult 2.0 - 4.0
ALBUMIN:GLOBULIN (RATIO) - CALCULATED	1.2		●	0.8 - 2.0
ALBUMIN - SERUM	4.3	g/dL	●	Adult- 3.5-5.2

Test Name	Result	Unit	Level	Range
ALKALINE PHOSPHATASE - SERUM	82	U/L	●	Adult: 30 - 120

Test Name	Result	Unit	Level	Range
ASPARTATE AMINOTRANSFERASE (SGOT) - SERUM	19	U/L	●	<= 35

Test Name	Result	Unit	Level	Range
BILIRUBIN, TOTAL - SERUM	0.8	mg/dL	●	0.30-1.20

NEPHROLOGY RENAL PROFILE (RANDOM)

● Within Normal Range ● Boderline High/Low ● Outside Range

YOUR CLINICAL TEST RESULTS

Mrs. V NAGAJYOTHI

FEMALE / 30 Yrs / AHB.0000914328 / AHBHC110487

2022 MEDIWHEEL FULL BODY HEALTH CHECK UP FEMALE BELOW 40 YEARS

Date : 22/10/2022

Test Name	Result	Unit	Level	Range
CHLORIDE - SERUM	102	mmol/L	●	98 - 107

LIPID PROFILE TEST (PACKAGE)

Test Name	Result	Unit	Level	Range
Total Cholesterol	150	mg/dL	●	"Desirable : <200 Borderline : 200 - 239 High Risk : >239 "

NEPHROLOGY RENAL PROFILE (RANDOM)

Test Name	Result	Unit	Level	Range
CREATININE - SERUM	0.99	mg/dL	●	Female: 0.6 -1.1

LIVER FUNCTION TEST (PACKAGE)

Test Name	Result	Unit	Level	Range
GGTP: GAMMA GLUTAMYL TRANSPEPTIDASE - SERUM	13	U/L	●	<= 38

GLUCOSE - SERUM / PLASMA (FASTING)

Name	Result	Unit	Level	Range
Glucose - Plasma (Fasting)	114 *	mg/dL	●	"Non-Diabetic :<= 100 Impaired Fasting Glucose:100-125 Diabetic :>= 126 "

GLUCOSE - SERUM / PLASMA (POST PRANDIAL)

Test Name	Result	Unit	Level	Range
	● Within Normal Range		● Boderline High/Low	● Outside Range

YOUR CLINICAL TEST RESULTS

Mrs. V NAGAJYOTHI

FEMALE / 30 Yrs / AHB.0000914328 / AHBHC110487

2022 MEDIWHEEL FULL BODY HEALTH CHECK UP FEMALE BELOW 40 YEARS

Date : 22/10/2022

Glucose - Plasma (POST PRANDIAL)	87	mg/dL	●	"Non-Diabetic : <=140 Impaired Glucose Tolerance : 140-199Diabetic : >=200 "
----------------------------------	----	-------	---	--

GLYCOSYLATED HEMOGLOBIN (HBA1C) - WHOLE BLOOD

Test Name	Result	Unit	Level	Range
Glycosylated Hemoglobin (HbA1c)	6.2	%	●	"NON-DIABETICS <=5.6 PRE-DIABETIC: 5.7-6.4 DIABETIC >=6.5"

LIPID PROFILE TEST (PACKAGE)

Test Name	Result	Unit	Level	Range
HDL CHOLESTEROL - SERUM	37 *	mg/dL	●	"Low : <40 High: >59"

Test Name	Result	Unit	Level	Range
LDL Cholesterol (Direct LDL)	105 *	mg/dL	●	"Optimal : <100 Near/Above Optimal: 100 - 129 Borderline High: 130 - 159 High: 160 - 189 Very High: > 189"

NEPHROLOGY RENAL PROFILE (RANDOM)

Test Name	Result	Unit	Level	Range
POTASSIUM - SERUM	4.3	mmol/L	●	3.5-5.1

LIVER FUNCTION TEST (PACKAGE)

Test Name	Result	Unit	Level	Range
PROTEIN TOTAL - SERUM	7.9	g/dL	●	ADULT: 6.0 - 8.5

Within Normal Range
 Boderline High/Low
 Outside Range

YOUR CLINICAL TEST RESULTS

Mrs. V NAGAJYOTHI

FEMALE / 30 Yrs / AHB.0000914328 / AHBHC110487

2022 MEDIWHEEL FULL BODY HEALTH CHECK UP FEMALE BELOW 40 YEARS

Date : 22/10/2022

NEPHROLOGY RENAL PROFILE (RANDOM)

Test Name	Result	Unit	Level	Range
SODIUM - SERUM	137	mmol/L	●	135 - 145

THYROID PROFILE - I(T3,T4 AND TSH)

Test Name	Result	Unit	Level	Range
TOTAL T3: TRI IODOTHYRONINE - SERUM	110.27	ng/dL	●	Adults: 87 - 178

Test Name	Result	Unit	Level	Range
TOTAL T4: THYROXINE - SERUM	9.9	µg/dL	●	5.93 - 13.29

LIPID PROFILE TEST (PACKAGE)

Test Name	Result	Unit	Level	Range
Triglycerides - Serum	285 *	mg/dL	●	"Normal: < 150 Borderline High: 150 - 199 High: 200 - 499 Very High: > 499"
TOTAL CHOLESTEROL/HDL CHOLESTEROL RATIO(Calculated)	4.1		●	< 5.0

THYROID PROFILE - I(T3,T4 AND TSH)

Test Name	Result	Unit	Level	Range
THYROID STIMULATING HORMONE [TSH]	3.12	µIU/mL	●	0.34 - 5.6

● Within Normal Range ● Boderline High/Low ● Outside Range

YOUR CLINICAL TEST RESULTS

Mrs. V NAGAJYOTHI

FEMALE / 30 Yrs / AHB.0000914328 / AHBHC110487

2022 MEDIWHEEL FULL BODY HEALTH CHECK UP FEMALE BELOW 40 YEARS

Date : 22/10/2022

NEPHROLOGY RENAL PROFILE (RANDOM)

Test Name	Result	Unit	Level	Range
UREA - SERUM	28	mg/dL	●	15 - 45

Test Name	Result	Unit	Level	Range
URIC ACID - SERUM	7.7 *	mg/dL	●	Adult Female: 2.5 - 6.0

LIPID PROFILE TEST (PACKAGE)

Test Name	Result	Unit	Level	Range
VLDL CHOLESTEROL - SERUM	57 *	mg/dl	●	Desirable: <30

LIVER FUNCTION TEST (PACKAGE)

Test Name	Result	Unit	Level	Range
BILIRUBIN DIRECT - SERUM	0.12	mg/dL	●	upto 0.4
BILIRUBIN INDIRECT - SERUM - CALCULATED	0.68	mg/dL	●	0.1 - 1.0

NEPHROLOGY RENAL PROFILE (RANDOM)

Test Name	Result	Unit	Level	Range
BICARBONATE (HCO ₃) - SERUM	32 *		●	Healthy Adults: 22 - 29

● Within Normal Range ● Boderline High/Low ● Outside Range

YOUR CLINICAL TEST RESULTS

Mrs. V NAGAJYOTHI

FEMALE / 30 Yrs / AHB.0000914328 / AHBHC110487

2022 MEDIWHEEL FULL BODY HEALTH CHECK UP FEMALE BELOW 40 YEARS

Date : 22/10/2022

INVESTIGATIONS NOT DONE / NOT YET REPORTED / NOT PART OF PACKAGE (LAB, RADIOLOGY & CARDIOLOGY)

Haematology

STOOL ROUTINE

Histopathology

PAP SMEAR (CONVENTIONAL METHOD)

Biochemistry

GLUCOSE - SERUM / PLASMA (RANDOM)

RADIOLOGY

ECHO/TMT - OPTIONAL

Ultrasound Radiology

ULTRASOUND - WHOLE ABDOMEN

CARDIOLOGY

ECG

X Ray

X-RAY CHEST PA

● Within Normal Range ● Boderline High/Low ● Outside Range

DEPARTMENT OF RADIOLOGY

AH-QF-RD-04

Patient's Details :	Mrs. V NAGAJYOTHI	Ward/Bed No. :	F 030Y
UHID :	AHB.0000914328	Scanned on :	AHC / 22-Oct-2022
I.P.No./Bill No. :	AHBHC110487	Reported On :	11:21 22-Oct-2022
Accession Number :	10601.122113028		
Referring Doctor :	Dr. MHC		

X-RAY CHEST PA VIEW

Clinical Information: health check up

Positional rotation present.

Lung fields appear clear bilaterally with normal bronchovascular markings.

Cardiac silhouette and cardiothoracic ratio appear normal.

Costophrenic angles appear normal on both sides.

Domes of the diaphragm appear normal.

Underlying bony and soft tissue shadows appear normal.

IMPRESSION:

No definite abnormality noted on the chest radiograph.

Suggested clinical correlation.

Dr Salim Shaikh
Sr Resident

---END OF THE REPORT---

N.B. : This is only a professional opinion and not the final diagnosis. Radiological investigations are subject to variations due to technical limitations. Hence, correlation with clinical findings and other investigations should be carried out to know true nature of illness.

DEPARTMENT OF RADIOLOGY

Patient's Details : Mrs. V NAGAJYOTHI	F 030Y
UHID : AHB.0000914328	Ward/Bed No. : AHC /
I.P.No./Bill No. : AHBHC110487	Scanned on : 22-Oct-2022 11:30
Accession Number : 10601.222092559	Reported On :
Referring Doctor : Dr. MHC	

ULTRASOUND WHOLE ABDOMEN

Clinical Information: General health checkup

Liver appears normal in size, shape and echopattern. No focal parenchymal lesions identified. No evidence of intra/extrahepatic biliary tree dilatation noted. Portal vein appears to be of normal size.

Gall bladder moderately distended. No definite calculi identified. No evidence of abnormal wall thickening noted.

Spleen appears normal in size, shape and echopattern. No focal parenchymal lesions identified.

Pancreas appears normal in size, shape and echopattern. No definite calcification or ductal dilatation noted.

Both kidneys appear normal in size, shape and echopattern. Corticomedullary differentiation appears maintained. No evidence of calculi / hydronephrosis seen on either side.

Urinary bladder distended and appears normal. No evidence of abnormal wall thickening noted.

Uterus anteverted and appears normal in size. Myometrial echoes appear normal with no focal lesions identified. Endometrial thickness measures ~ 4mm.

Right ovary measures ~ 10cc. Left ovary measures ~ 8.5cc. Both ovaries appear normal in size and show multiple small peripherally arranged follicles.

No evidence of ascites or pleural effusion seen.

IMPRESSION:

Bilateral cystic ovaries.

(Enclose reports) Mn

DR. APURVA A J
RESIDENT

DR. SHRIVALLIN
MBBS, DMRD, DNB
CONSULTANT RADIOLOGIST

N.B. : This is only a professional opinion and not the final diagnosis. Radiological investigations are subject to variations due to technical limitations. Hence, correlation with clinical findings and other investigations should be carried out to know true nature of illness.

APOLLO HOSPITALS

Patient Details

Date: 22-Oct-22

Time: 15:56:27

Name: V NAGAJYOTHI ID: AHB914328

Age: 30 y Sex: F

Height: 161 cms

Weight: 69 Kgs



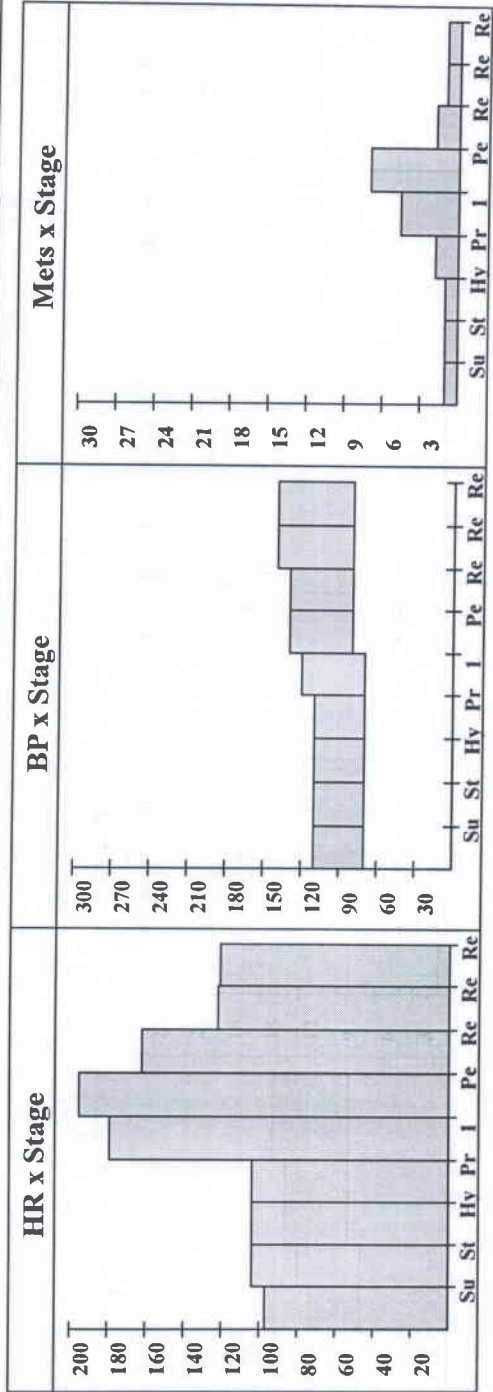

Interpretation

MODERATE EFFORT TOLERANCE
 NORMAL HR AND BP RESPONSE
 NO ANGINA OR ARRHYTHMIAS
 NO SIGNIFICANT ST-T CHANGES NOTED
 IMP:- STRESS TEST NEGATIVE FOR INDUCIBLE ISCHAEMIA.

Ref. Doctor: AHC

Doctor: DR K M NAIR

(Summary Report edited by user)

Schiller CS-20 V1.9

Rate 82
 PR 134
 QRSD 68
 QT 357
 QTc 417
 --AXIS--
 P 35
 QRS 58
 T -56

AHB.0000814328
 MRS. V NAGAJYOTHI
 Age: 30 Year(s) Year(s)/Female
 22 Oct 2022 10:23:32 AM



12 Lead; Standard Placement



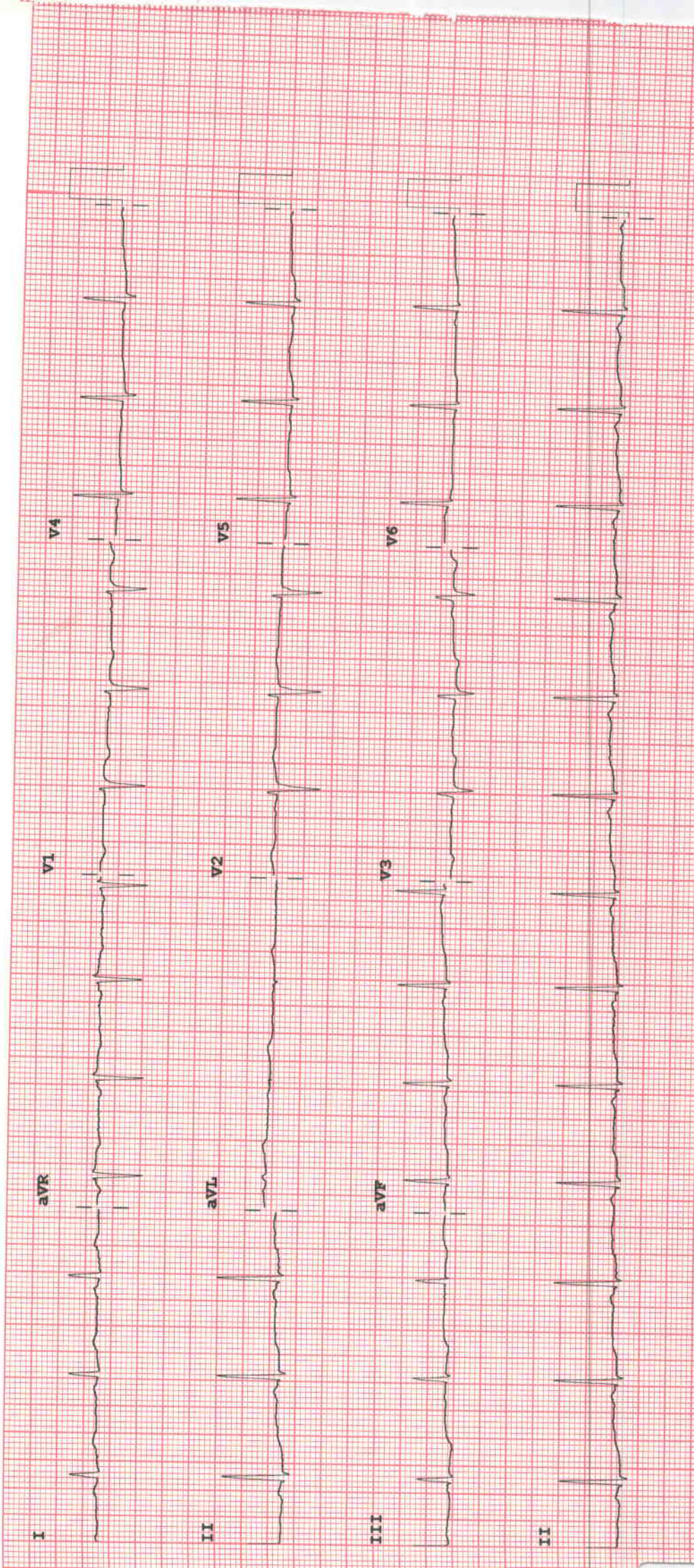

Device: Speed: 25 mm/sec Limb: 10 mm/mV Chest: 10.0 mm/mV

F 50~ 0.15-100 Hz 100B CL P?