

Patient Name	: Mrs. DAYADI SWETHA MADHURI	Age	: 35 Y/F
UHID	: CKON.0000418588	OP Visit No	: CKONOPV610975
Conducted By:	: Dr. RAMU ANKAM	Conducted Date	: 14-10-2023 15:39
Referred By	: SELF		

2D-ECHO WITH COLOUR DOPPLER

Dimensions:

Ao (cd)	3.0 CM
LA (es)	3.1 CM
LVID (cd)	4.5 CM
LVID (cs)	2.9 CM
IVS (Ed)	1.1 CM
LVPW (Ed)	1.1 CM
EF	65.00%
%ED	35.00%

MITRAL VALVE : NORMAL

AMI : NORMAL

PMI : NORMAL

AORTIC VALVE : NORMAL

TRICUSPID VALVE : NORMAL

RIGHT VENTRICLE : NORMAL

INTER ATRIAL SEPTUM : INTACT

INTER VENTRICULAR SEPTUM : INTACT

AORTA : NORMAL

RIGHT ATRIUM : NORMAL

LEFT ATRIUM : NORMAL

Pulmonary Valve : NORMAL

PERICARDIUM : NORMAL

LEFT VENTRICLE:

NO REGIONAL WALL MOTION ABNORMALITY

COLOUR AND DOPPLER STUDIES

EVIEWS

APPROX

Apollo Health and Lifestyle Limited

(CIN - U85110TG2000PLC046089) Regd. Office: 7-1-617/A, 7th Floor, Imperial Towers, Ameerpet, Hyderabad-500016, Telangana.

APOLLO CLINICS NETWORK

Andhra Pradesh: Tirupati (Sankarambadi Circle) **Vizag** (Seethamma Peta)

Telangana: Hyderabad (AS Rao Nagar | Chanda Nagar | Jubilee Hills | Kondapur | Nallakunta | Nizampet | SR Nagar | Vanasthalipuram)

Online appointments: www.apolloedoc.in | Online reports: <https://phr.apolloclinic.com> | www.apolloclinic.com


TO BOOK AN APPOINTMENT



1860 500 7788

A: 0.6

IMPRESSION:-
NORMAL CHAMBERS
NO RWMA
GOOD LV/ RV SYSTOLIC FUNCTION
NO MR, TR/ PAH
NO CLCl/ NO PE



Dr. RAMU
ANKAM

Apollo Health and Lifestyle Limited

(CIN - U85110TG2000PLC046089) Regd. Office: 7-1-617/A, 7th Floor, Imperial Towers, Ameerpet, Hyderabad-500016, Telangana.

APOLLO CLINICS NETWORK

Andhra Pradesh: Tirupati (Sankarambadi Circle) **Vizag** (Seethamma Peta)

Telangana: Hyderabad (AS Rao Nagar | Chanda Nagar | Jubilee Hills | Kondapur | Nallakunta | Nizampet | SR Nagar | Vanasthalipuram)

Online appointments: www.apolloedoc.in | Online reports: <https://phr.apolloclinic.com> | www.apolloclinic.com

TO BOOK AN APPOINTMENT



1860 500 7788

Name <u>Mrs. D. Swetha Madhuri</u>	Date <u>14-10-23</u>
Age <u>35y</u>	UHID No. <u>419588</u>
<input type="checkbox"/> Male <input checked="" type="checkbox"/> Female	Ref. Physician
Ref. Diagnosis	

Echocardiogram Report

Echogenicity Poor Adequate Good Ht. _____ Wt. _____ BSA _____

DIMENSIONS	NORMAL	DIMENSIONS	NORMAL
Ao (ed) <u>3.0</u> cm	(1.5cm / m2)	IVS (Ed) <u>1.1</u> cm	(0.6 - 1.2 cm)
LA (es) <u>3.1</u> cm	(1.5cm / m2)	LVPW (Ed) <u>1.1</u> cm	(0.6 - 1.1 cm)
RVID (ed) <u>3.2</u> cm	(0.9 cm / m2)	EF <u>65</u>	(0.62 - 0.85)
LVID (ed) <u>4.9</u> cm	(2.6 - 3.4 cm / m2)	% FD <u>35</u>	(2.8% - 42%)
LVID (es) <u>2.9</u>			

MORPHOLOGICAL DATA

Mitral Valve	AML <u>2</u>	Interatrial septum <u>2mm</u>
	PML <u>2</u>	Interventricular septum <u>2mm</u>
Aortic Valve	<u>2</u>	Pulmonary artery <u>2</u>
Tricuspid valve	<u>2</u>	Aorta <u>2</u>
Pulmonary valve	<u>2</u>	Right atrium <u>2</u>
Right ventricle	<u>2</u>	Left atrium <u>2</u>

Patient Name	: Mrs. DAYADI SWETHA MADHURI	Age	: 35 Y/F
UHID	: CKON.0000418588	OP Visit No	: CKONOPV610975
Reported By:	: Dr. VENKATA RAYUDU NEKKANTI	Conducted Date	: 14-10-2023 15:49
Referred By	: SELF		

ECG REPORT

Observation :-

1. Normal Sinus Rhythm.
2. Heart rate is 84 beats per minutes.
3. No pathological Q wave or S-T,T changes seen.
4. Normal P,Q,R,S,T waves and axis.
5. No evidence of chamber, hypertrophy or enlargement seen.

Impression:

R S R V1 V2.
NO ST CHANGES.

----- END OF THE REPORT -----



Dr. VENKATA RAYUDU NEKKANTI

Apollo Health and Lifestyle Limited

(CIN - U85110TG2000PLC046089) Regd. Office: 7-1-617/A, 7th Floor, Imperial Towers, Ameerpet, Hyderabad-500016, Telangana.

APOLLO CLINICS NETWORK

Andhra Pradesh: **Tirupati** (Sankarambadi Circle) **Vizag** (Seethamma Peta)

Telangana: **Hyderabad** (AS Rao Nagar | Chanda Nagar | Jubilee Hills | Kondapur | Nallakunta | Nizampet | SR Nagar | Vanasthalipuram)

Online appointments: www.apolloedoc.in | Online reports: <https://phr.apolloclinic.com> | www.apolloclinic.com

TO BOOK AN APPOINTMENT



1860 500 7788

Name: Mrs. DAYADI SWETHA MADHURI
 Age/Gender: 35 Y/F
 Address: HYD
 Location: HYDERABAD, TELANGANA
 Doctor: GENERAL
 Department: KONDAPUR_06042023
 Rate Plan: ARCOFEMI HEALTHCARE LIMITED
 Sponsor:

MR No: CKON.0000418388
 Visit ID: CKONOPV610975
 Visit Date: 14-10-2023 09:39
 Discharge Date:
 Referred By: SELF

Vitals:

Date	Pulse (Beats/min)	B.P (mmHg)	Resp (Rate/min)	Temp (F)	Height (cms)	Weight (Kgs)	Body Fat Percentage (%)	Visceral Fat Level (%)	Body Age (Years)	BMI (cms)	Waist Circum (cms)	Hip (cms)	Waist (cms)	Waist & Hip Ratio	User
14-10-2023 16:48	84 Beats/min	130/80 mmHg	Rate/min	F	158 cms	58 Kgs	%	%	Years	23.23	82 cms	99 cms	94 cms		AHLL09485

AGE: 35
 Measurement Results:
 QRS : 102 ms
 QT/QTcB : 388 / 460 ms
 PR : 160 ms
 P : 132 ms
 RR/PP : 710 / 710 ms
 P/QRS/T : 70 / 60 / 40 degrees
 QT/QTcBD : 45 / 55 ms
 Sokolow NK : 1.3 mV
 12

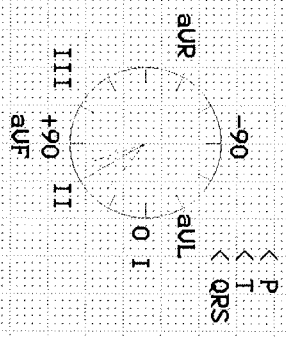

Interpretation:
 RSR' pattern
 low QRS amplitudes
 probably abnormal ECG

Handwritten notes:
 QRS Q1, Q2
 QRS Q1, Q2

Unconfirmed report

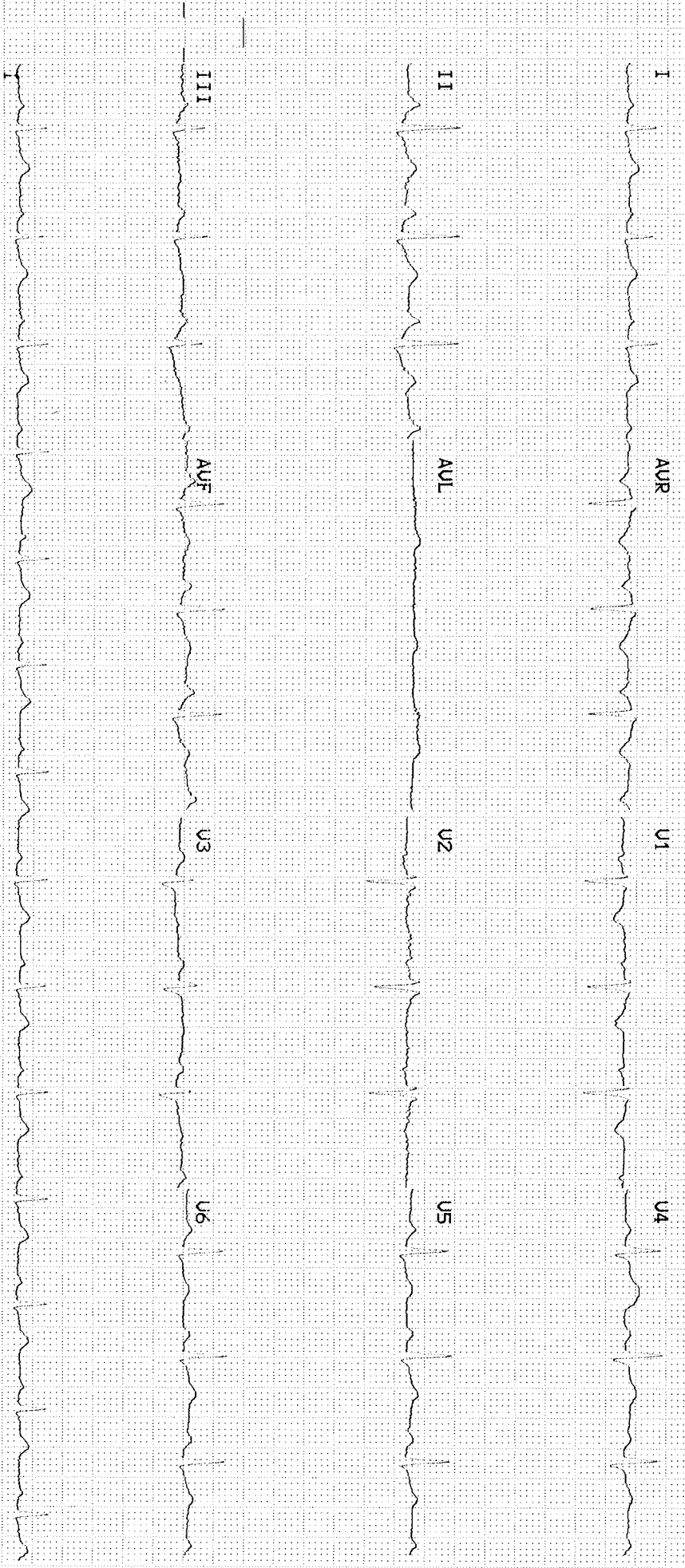

Patient Name : Mrs. DAYADI SWETHA MADHURI

Age/Gender : 35 Y/F

UHID/MR No. : CKON.0000418588

OP Visit No : CKONOPV610975

Sample Collected on :

Reported on : 14-10-2023 18:23

LRN# : RAD2125556

Specimen :

Ref Doctor : SELF

Emp/Auth/TPA ID : 3546546

DEPARTMENT OF RADIOLOGY

X-RAY CHEST PA

Both lung fields and hila are normal .

No obvious active pleuro-parenchymal lesion seen .


Both costophrenic and cardiophrenic angles are clear .

Both diaphragms are normal in position and contour .

Thoracic wall and soft tissues appear normal.

CONCLUSION :

No obvious abnormality seen.



Dr. VIJAYA KUMAR M
MBBS, DMRD
Consultant Radiologist

Patient Name	: Mrs. DAYADI SWETHA MADHURI	Age/Gender	: 35 Y/F
UHID/MR No.	: CKON.0000418588	OP Visit No	: CKONOPV610975
Sample Collected on	:	Reported on	: 14-10-2023 16:43
LRN#	: RAD2125556	Specimen	:
Ref Doctor	: SELF		
Emp/Auth/TPA ID	: 3546546		

DEPARTMENT OF RADIOLOGY

ULTRASOUND - WHOLE ABDOMEN

Liver appears normal in size measures 14.37 cm and echotexture. No focal lesion is seen. PV and CBD normal.No dilatation of the intrahepatic biliary radicals.

Gall bladder SPC.

Spleen appears normal measures 11.22cm. No focal lesion seen. Splenic vein appears normal.

Pancreas appears normal in echopattern. No focal/mass lesion/calcification.

No evidence of peripancreatic free fluid or collection. Pancreatic duct appears normal.

Both the kidneys appear normal in size, shape and echopattern. Cortical thickness and CM differentiation are maintained. No calculus / hydronephrosis seen on either side.

Right kidney measures 9.42 x 4.07 cm. Left kidney measures 11.48 x 5.02 cm.

Urinary Bladder is well distended and appears normal. No evidence of any wall thickening or abnormality. No evidence of any intrinsic or extrinsic bladder abnormality detected.

Uterus appears normal in size measures 8.06 x 5.00 x 3.81 cm. It shows normal shape & echo pattern.Endometrial echo-complex appears normal and measures 1.27 cm.No intra/extra uterine gestational sac seen.

Both ovaries appear normal in size, shape and echotexture.

Right ovary measures 2.91 x 1.23 cm. Left ovary measures 2.54 x 1.74 cm.

IMPRESSION:-

****NO SIGNIFICANT ABNORMALITY IS SEEN.**

Patient Name : Mrs. DAYADI SWETHA MADHURI

Age/Gender : 35 Y/F

Suggest – clinical correlation.

(The sonography findings should always be considered in correlation with the clinical and other investigation finding where applicable.) It is only a professional opinion, Not valid for medico legal purpose.

DR.RAHEEMUDDIN.
Consultant Radiologist.



प्रति,

समन्वयक,
Mediwheel (Arcofemi Healthcare Limited)
हेल्पलाइन नंबर: 011-41195959

महोदय/ महोदया,

विषय: बैंक ऑफ़ बड़ौदा के कर्मचारियों के लिए वार्षिक स्वास्थ्य जांच।

हम आपको सूचित करना चाहते हैं कि हमारे कर्मचारी की पत्नी/पति जिनके विवरण निम्नानुसार हैं हमारे करार के अनुसार आपके द्वारा उपलब्ध कराई गई कैशलेस वार्षिक स्वास्थ्य जांच सुविधा का लाभ लेना चाहते हैं।

स्वास्थ्य जांच लाभार्थी के विवरण	
नाम	SWETHA MADHURIDAYADI
जन्म की तारीख	25-07-1988
कर्मचारी की पत्नी/पति के स्वास्थ्य जांच की प्रस्तावित तारीख	14-10-2023
बुकिंग संदर्भ सं.	23D115686100069190S
पत्नी/पति के विवरण	
कर्मचारी का नाम	MR. VEMULA MANOJ KUMAR
कर्मचारी की क.कू.संख्या	115686
कर्मचारी का पद	RRB-CBS OPERATION
कर्मचारी के कार्य का स्थान	HYDERABAD,DISASTER RECOVERY SI
कर्मचारी के जन्म की तारीख	10-04-1987

यह अनुमोदन/ संस्तुति पत्र तभी वैध माना जाएगा जब इसे बैंक ऑफ़ बड़ौदा के कर्मचारी आईडी कार्ड की प्रति के साथ प्रस्तुत किया जाएगा। यह अनुमोदन पत्र दिनांक 12-09-2023 से 31-03-2024 तक मान्य है। इस पत्र के साथ किए जाने वाले चिकित्सा जांच की सूची अनुलग्नक के रूप में दी गई है। कृपया नोट करें कि उक्त स्वास्थ्य जांच हमारी टाई-अप व्यवस्था के अनुसार कैशलेस सुविधा है। हम अनुरोध करते हैं कि आप हमारे कर्मचारी के पत्नी/पति की स्वास्थ्य जांच संबंधी आवश्यकताओं पर उचित कार्रवाई करें तथा इस संबंध में अपनी सर्वोच्च प्राथमिकता तथा सर्वोत्तम संसाधन उपलब्ध कराएं। उपर्युक्त सारणी में दी गई कर्मचारी कूट संख्या एवं बुकिंग संदर्भ संख्या का उल्लेख अनिवार्य रूप से इनवॉइस में किया जाना चाहिए।

हम इस संबंध में आपके सहयोग की अपेक्षा करते हैं।

भवदीय,

हस्ता/-

(मुख्य महाप्रबंधक)

मानव संसाधन प्रबंधन विभाग

बैंक ऑफ़ बड़ौदा

(नोट: यह कंप्यूटर द्वारा जनरेट किया गया पत्र है। हस्ताक्षर की आवश्यकता नहीं है। कृपया किसी भी स्पष्टीकरण के लिए Mediwheel (Arcofemi Healthcare Limited)से संपर्क करें।)



భారత ప్రభుత్వం
Government of India



దాయాది శ్వేత మాధురి
Dayadi Swetha Madhuri

పుట్టిన సంవత్సరం/Year of Birth: 1988
స్త్రీ / Female



6192 8839 3987

ఆధార్ - సామాన్యని హక్కు