Age / Gender: 36/Male
Patient ID: IDUN0402092122
Patient Name: Mr.VINOD YADAV-PKG10000238

Date and Time: 8th Jan 22 10:30 AM



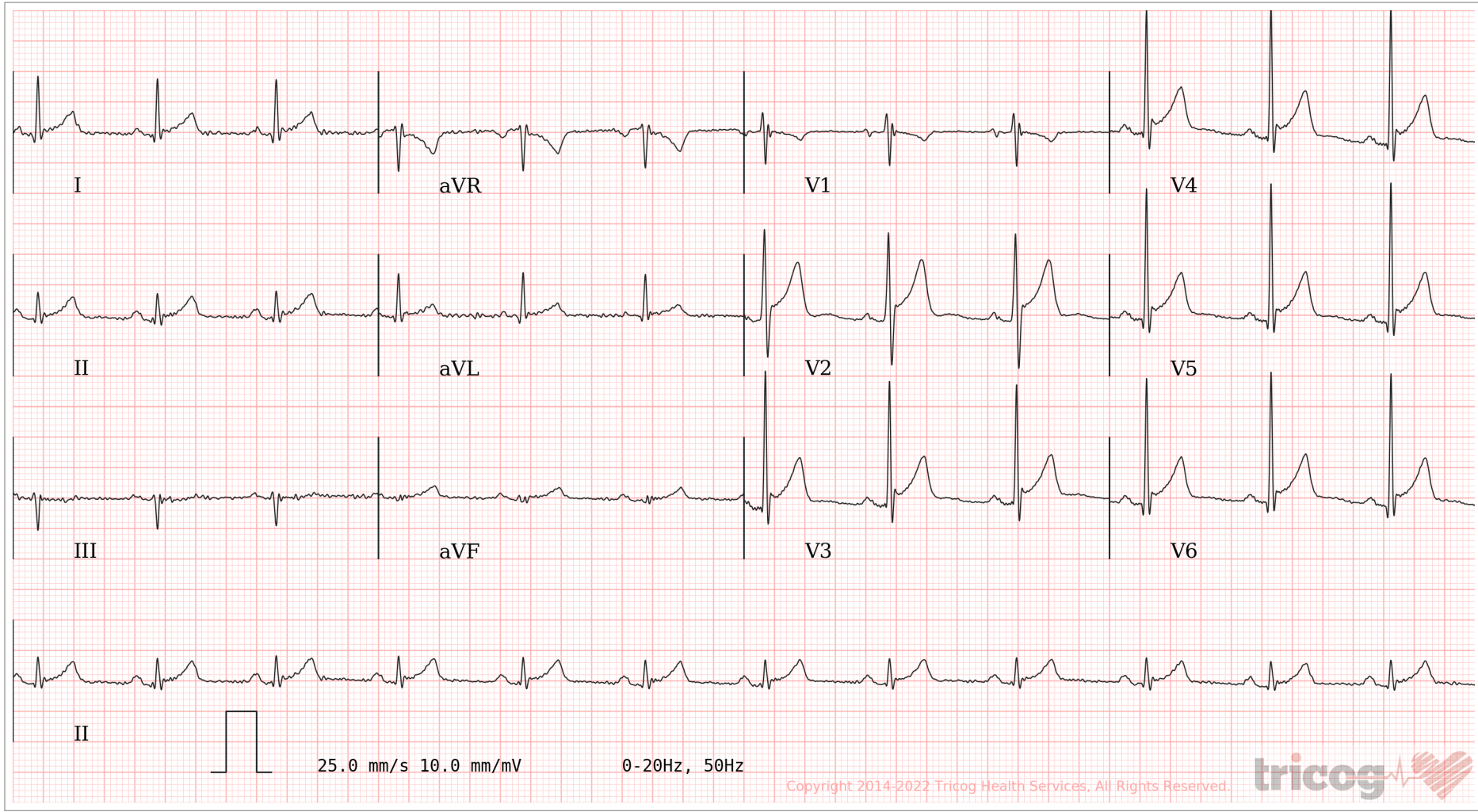

AR: 74 bpm VR: 74 bpm QRSD: 82 ms QT: 350 ms QTc: 388 ms PRI: 148 ms P-R-T: 51° -4° 35°

ECG Within Normal Limits: Sinus Rhythm, Normal Axis, Early Repolarization Pattern. This is a normal variant for Healthy Individuals. Please correlate clinically.

AUTHORIZED BY

Dr. Charit
MD, DM: Cardiology

REPORTED BY

Dr Kavitha A

63382