

NABH ACCREDITED

PRAKASH

EYE HOSPITAL & LASER CENTRE

Dr. AMIT GARG

M.B.B.S., D.N.B. (Oph.)

I-Lasik (Femto) Bladeless Topical Micro Phaco

& Medical Retina Specialist

Ex. Micro Phaco Surgeon

Venu Eye Institute & Research Centre, New Delhi

Name Vixendra Kumar Age/Sex 48 / m C/o Date 12 / Dec / 22

Routine eye checkup


Dr. AMIT GARG
M.B.B.S., D.N.B.
Garg Pathology, Meerut



Accredited Eye Hospital Western U.P.

First NABH ECO

प्रकाश आँखों का अस्पताल एवं लेजर सैन्टर



Website: www.prakashyehospital.in
Facebook: <http://www.prakashyehospital.in>

Counsellor 9837066186

7535832832

Manager 7895517715

OT 730222373

TPA 9837066186

(एर्ना सात दिन तक मान्य है)

Timings Morning : 9:30 am to 1:30 pm.

Evening : 5:00 pm to 7:00 pm.

Sunday : 9:30 am to 1:30 pm.

Near Nai Sarak, Garh Road, Meerut

E-mail : prakashyehosp@gmail.com

ID: 1157 12-12-2022 09:24:20

0.67-35Hz AC50 25mm/s 10mm/mV ●59 V1.0 SEMIP V1.7



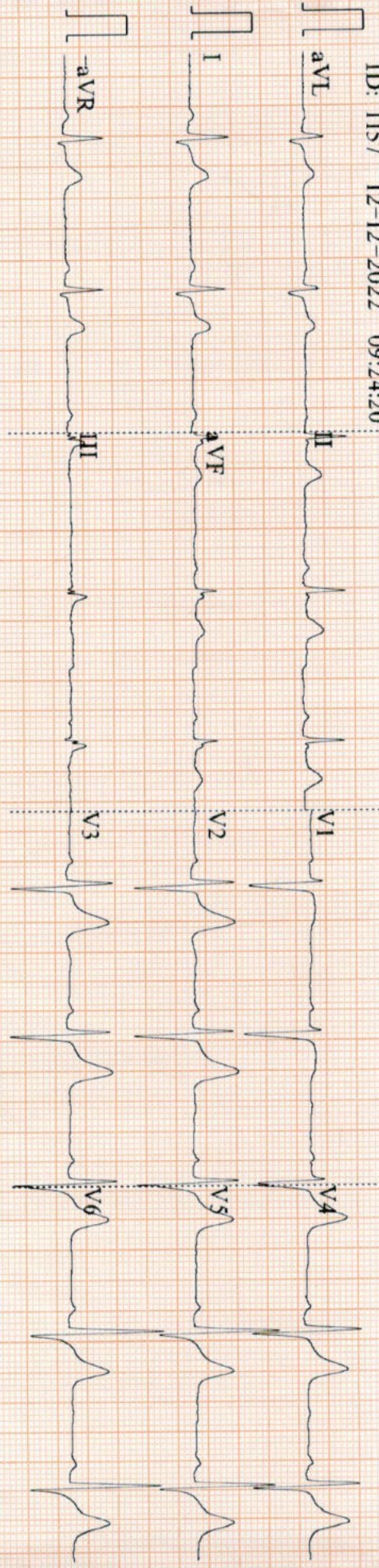

ID: 1157

Male
48 Years
cm

kg
kPa

Diagnosis Information:
Sinus Rhythm
Normal ECG

[Signature]

DR. ANIKA GARG
I.B.B.S., M.D. (Path.)
GARG PATHOLOGY

HR	: 60	bpm
P	: 104	ms
PR	: 168	ms
QRS	: 93	ms
QT/QTc	: 379/380	ms
P/ORS/T	: 26/55/26	°
RV5/SV1	: 1.400/0.997	mV

Report Confirmed by:

Vn $\left\{ \begin{array}{l} R\ 6/18 \\ L\ 6/6 \end{array} \right.$

PH $\left\{ \begin{array}{l} R\ 6/9 \\ L\ 6/6 \end{array} \right.$

IOP $\left\{ \begin{array}{l} R\ 12 \\ L\ 16 \end{array} \right.$ mmHg

BE Colour vision $\left\{ \begin{array}{l} \text{NORMAL} \\ \text{NORMAL} \end{array} \right.$

	RIGHT EYE				LEFT EYE			
	Sph.	Cyl.	Axis	Vision	Sph.	Cyl.	Axis	Vision
Distance	-1.75	—	—	6/9	+0.50	—	10°	6/6
Near Add RE	+1.50	—	—	N/6	+1.50	—	—	N/6



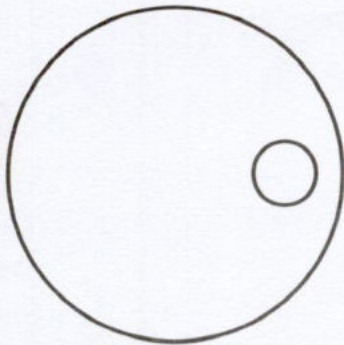

Dr. AMIT GARG
M.B.B.S., D.N.B.
Garg Pathology, Meerut



भारत सरकार
GOVERNMENT OF INDIA



विरेन्द्र कुमार
Virendra Kumar
जन्म तिथि/ DOB: 08/02/1974
पुरुष / MALE



5418 1683 9429

आधार-आम आदमी का अधिकार

Handwritten signature

भारतीय विशिष्ट पहचान प्राधिकरण
UNIQUE IDENTIFICATION AUTHORITY OF INDIA

पता: Address:
आत्मज: राम पाल सिंह, S/O: Ram Pal Singh, House Number
हाउस नंबर 552/बी-63, 552/B-63, Gokul Vihar, Meerut Cant,
गोकुल विहार, मेरठ कैंट, Meerut,
मेरठ, Uttar Pradesh - 250001
उत्तर प्रदेश - 250001

5418 1683 9429

Aadhaar-Aam Admi ka Adhikar

Handwritten signature

DR. MONIKA GARG
M.B.B.S., M.D. (Path.)
GARG PATHOLOGY



PAT...

GARG PATHOLOGY

Tommy Hilary

[Handwritten signature]

Dr. MONTIKA GARG
B.B.S., M.D. (Path)
GARG PATHOLOGY



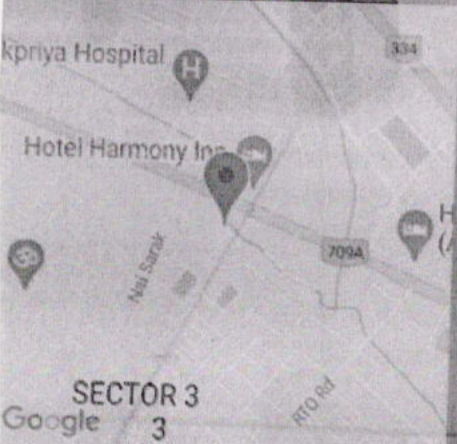

Dec 12, 2022 8:52:09 AM
206° SW

Tejgarhi
Meerut
Uttar Pradesh
Altitude: 90.3m

Index number: 163



Garg Pathology


Certified by :
National Accreditation Board For Testing & Calibration Laboratories
ISO 9001:2008
Garden House Colony, Near Nai Sarak, Garh Road, Meerut
Ph.: 0121-2600454, 8979608687, 9837772828

DR. MONIKA GARG

M.D. (Path) Gold Medalist

Former Pathologist :

St. Stephan's Hospital, Delhi

PUID : 221212/602 **C. NO:** 602 **Collection Time** : 12-Dec-2022 8:54AM
Patient Name : Mr. VIRENDRA KUMAR 48Y / Male **Receiving Time** : 12-Dec-2022 9:00AM
Referred By : Dr. BANK OF BARODA **Reporting Time** : 12-Dec-2022 11:11AM
Sample By : **Centre Name** : Garg Pathology Lab - TPA
Organization : 

Investigation	Results	Units	Biological Ref-Interval
---------------	---------	-------	-------------------------

BIOCHEMISTRY (FLORIDE)

PLASMA SUGAR FASTING (GOD/POD method)	153.0	mg/dl	70 - 110
PLASMASUGAR P.P. (GOD/POD method)	228.0	mg/dl	80-140



*THIS TEST IS NOT UNDER NABL SCOPE

Checked By Technician:

Page 1 of 7

Dr. Monika Garg
MBBS, MD(Path)
(Consultant Pathologist)

२४ घंटे सुविधा उपलब्ध है।






Garg Pathology

Certified by :
National Accreditation Board For Testing & Calibration Laboratories
ISO 9001:2008
Garden House Colony, Near Nai Sarak, Garh Road, Meerut
Ph.: 0121-2600454, 8979608687, 9837772828

DR. MONIKA GARG
M.D. (Path) Gold Medalist
Former Pathologist :
St. Stephan's Hospital, Delhi

PUID : 221212/602	C. NO: 602	Collection Time : 12-Dec-2022 8:54AM
Patient Name : Mr. VIRENDRA KUMAR 48Y / Male		Receiving Time : 12-Dec-2022 9:00AM
Referred By : Dr. BANK OF BARODA		Reporting Time : 12-Dec-2022 11:11AM
Sample By :		Centre Name : Garg Pathology Lab - TPA
Organization :		

Investigation	Results	Units	Biological Ref-Interval
---------------	---------	-------	-------------------------

BIOCHEMISTRY (SERUM)

SERUM CREATININE (Enzymatic)	0.7	mg/dl	0.6-1.4
URIC ACID	5.1	mg/dL.	3.6-7.7
BLOOD UREA NITROGEN	16.20	mg/dL.	8-23



*THIS TEST IS NOT UNDER NABL SCOPE

Checked By Technician:

Dr. Monika Garg
MBBS, MD(Path)
(Consultant Pathologist)

24 घंटे सुविधा उपलब्ध है।





Garg Pathology

Certified by :
National Accreditation Board For Testing & Calibration Laboratories
ISO 9001:2008
Garden House Colony, Near Nai Sarak, Garh Road, Meerut
Ph.: 0121-2600454, 8979608687, 9837772828

DR. MONIKA GARG
M.D. (Path) Gold Medalist
Former Pathologist :
St. Stephan's Hospital, Delhi

PUID : 221212/602 **C. NO:** 602 **Collection Time** : 12-Dec-2022 8:54AM
Patient Name : Mr. VIRENDRA KUMAR 48Y / Male **Receiving Time** : 12-Dec-2022 9:00AM
Referred By : Dr. BANK OF BARODA **Reporting Time** : 12-Dec-2022 11:11AM
Sample By : **Centre Name** : Garg Pathology Lab - TPA
Organization :



Investigation	Results	Units	Biological Ref-Interval
---------------	---------	-------	-------------------------

LIVER FUNCTION TEST

SERUM BILIRUBIN

TOTAL (Diazo)	0.6	mg/dl	0.1-1.2
DIRECT (Diazo)	0.3	mg/dl	<0.3
INDIRECT (Calculated)	0.3	mg/dl	0.1-1.0
S.G.P.T. (IFCC method)	51.0	U/L	8-40
S.G.O.T. (IFCC method)	35.0	U/L	6-37
SERUM ALKALINE PHOSPHATASE (IFCC KINETIC)	101.0	IU/L.	50-126
SERUM PROTEINS			
TOTAL PROTEINS (Biuret)	7.2	Gm/dL.	6-8
ALBUMIN (Bromocresol green Dye)	4.2	Gm/dL.	3.5-5.0
GLOBULIN (Calculated)	3.0	Gm/dL.	2.5-3.5
A : G RATIO (Calculated)	1.4		1.5-2.5



*THIS TEST IS NOT UNDER NABL SCOPE

Checked By Technician:

Page 3 of 7

Dr. Monika Garg
MBBS, MD(Path)
(Consultant Pathologist)

२४ घंटे सुविधा उपलब्ध है।






Garg Pathology

Certified by :
National Accreditation Board For Testing & Calibration Laboratories
ISO 9001:2008
Garden House Colony, Near Nai Sarak, Garh Road, Meerut
Ph.: 0121-2600454, 8979608687, 9837772828

DR. MONIKA GARG
M.D. (Path) Gold Medalist
Former Pathologist :
St. Stephan's Hospital, Delhi

PUID : 221212/602	C. NO: 602	Collection Time : 12-Dec-2022 8:54AM
Patient Name : Mr. VIRENDRA KUMAR 48Y / Male		Receiving Time : 12-Dec-2022 9:00AM
Referred By : Dr. BANK OF BARODA		Reporting Time : 12-Dec-2022 11:11AM
Sample By :		Centre Name : Garg Pathology Lab - TPA
Organization :		

Investigation	Results	Units	Biological Ref-Interval
---------------	---------	-------	-------------------------

PSA*	0.698	ng/ml	
-------------	-------	-------	--

ECLIA
NORMAL VALUE

Age (years)	Median (ng/ml)
<49	<2.0
50-59	<3.5
60-69	<4.5
70-79	<6.5



*THIS TEST IS NOT UNDER NABL SCOPE

Checked By Technician:

Page 4 of 7

Dr. Monika Garg
MBBS, MD(Path)
(Consultant Pathologist)

24 घंटे सुविधा उपलब्ध है।





Garg Pathology

Certified by :
National Accreditation Board For Testing & Calibration Laboratories
ISO 9001:2008
Garden House Colony, Near Nai Sarak, Garh Road, Meerut
Ph.: 0121-2600454, 8979608687, 9837772828

DR. MONIKA GARG
M.D. (Path) Gold Medalist
Former Pathologist :
St. Stephan's Hospital, Delhi

PUID : 221212/602 **C. NO:** 602 **Collection Time** : 12-Dec-2022 8:54AM
Patient Name : Mr. VIRENDRA KUMAR 48Y / Male **Receiving Time** : 12-Dec-2022 9:00AM
Referred By : Dr. BANK OF BARODA **Reporting Time** : 12-Dec-2022 11:11AM
Sample By : **Centre Name** : Garg Pathology Lab - TPA
Organization :



Investigation	Results	Units	Biological Ref-Interval
---------------	---------	-------	-------------------------

LIPID PROFILE

SERUM CHOLESTEROL (CHOD - PAP)	154.6	mg/dl	150-250
SERUM TRIGYCERIDE (GPO-PAP)	107.0	mg/dl	70-150
HDL CHOLESTEROL * (PRECIPITATION METHOD)	44.5	mg/dl	30-60
VLDL CHOLESTEROL * (Calculated)	21.4	mg/dl	10-30
LDL CHOLESTEROL * (Calculated)	88.7	mg/dL.	0-100
LDL/HDL RATIO * (Calculated)	02.0	ratio	<3.55
CHOL/HDL CHOLESTROL RATIO* (Calculated)	3.5	ratio	3.8-5.9

Interpretation :

Paitient Should be Fast overnight For Minimum 12 hours and normal diet for one week

NOTE :

Lipid Profile Ranges As PER NCEP-ATP III :

SERUM CHOESTEROL : Desirable : < 200 Borderline : 200 - 239 Elevated : > 240 mg/dl
HDLCHOLESTEROL : Desirable : > 60 Borderline : 40- 60 Decreased : < 40 mg/dl
LDL CHOLESTEROL : Desirable : 100 mg/dl, Borderline : 100- 159 Elevated : >160 mg/dl
Triglycerides : Desirable : 150 Borderline : 150- 199 High : 200 - 499 Very High : >500

Friedwald Equation, VLDL & LDL values are not applicable for triglyceride > 400 mg/dl.

SERUM SODIUM (Na) * 142.0 mEq/litre 135 - 155
(ISE method)
(ISE)



*THIS TEST IS NOT UNDER NABL SCOPE

Checked By Technician:

Page 5 of 7

Dr. Monika Garg
MBBS, MD(Path)
(Consultant Pathologist)

२१ घंटे सुविधा उपलब्ध है।





Garg Pathology

Certified by :
National Accreditation Board For Testing & Calibration Laboratories
ISO 9001:2008
Garden House Colony, Near Nai Sarak, Garh Road, Meerut
Ph.: 0121-2600454, 8979608687, 9837772828

DR. MONIKA GARG
M.D. (Path) Gold Medalist
Former Pathologist :
St. Stephan's Hospital, Delhi

PUID : 221212/602 **C. NO:** 602 **Collection Time** : 12-Dec-2022 8:54AM
Patient Name : Mr. VIRENDRA KUMAR 48Y / Male **Receiving Time** : 12-Dec-2022 9:00AM
Referred By : Dr. BANK OF BARODA **Reporting Time** : 12-Dec-2022 11:11AM
Sample By : **Centre Name** : Garg Pathology Lab - TPA
Organization :



Investigation	Results	Units	Biological Ref-Interval
---------------	---------	-------	-------------------------

THYROID PROFILE*

Triiodothyronine (T3) * (ECLIA)	1.321	ng/dl	0.79-1.58
Thyroxine (T4) * (ECLIA)	9.560	ug/dl	4.9-11.0
THYROID STIMULATING HORMONE (TSH) (ECLIA)	1.466	uIU/ml	0.38-5.30
Normal Range:-			
1 TO 4 DAYS	2.7-26.5		
4 TO 30 DAYS	1.2-13.1		

Hyperthyroid patient have suppressed TSH values, with the exception of those few individuals whos have hyperthyroidism caused by TSH producing pituitary tumor or other rare disorders such as pituitary resistance to thyroid hormones. Subclinical hyperthyroidism is defined as low TSH with levels of T4 and T3 within the reference interval. In most patients with hypothyroidism,serum TSH results are markedly elevated, but results are low in individuals with hypothyroidism caused by pituitary or hypothalamic disorders. An important cause of both increased and decreased TSH results is NTI. Patients with NTI tend to have low TSH results during their acute illness ,then TSH rises to within or above the reference range with resolution of the underlying illness,and finally returns to within the reference range. The situation is complicated because drugs,including glucagon and dopamine,suppress TSH . Sensitive TSH assays are helpful in evaluation of treatment with thyroid hormone both for replacement therapy and suppressive doses for malignant thyroid disease.

SERUM POTASSIUM (K) * (ISE method)	4.3	mEq/litre.	3.5 - 5.5
SERUM CALCIUM (Arsenazo)	9.9	mg/dl	9.2-11.0



*THIS TEST IS NOT UNDER NABL SCOPE

Checked By Technician:

Page 6 of 7

Dr. Monika Garg
MBBS, MD(Path)
(Consultant Pathologist)

२१ घंटे सुविधा उपलब्ध है।






Garg Pathology

Certified by :
National Accreditation Board For Testing & Calibration Laboratories
ISO 9001:2008
Garden House Colony, Near Nai Sarak, Garh Road, Meerut
Ph.: 0121-2600454, 8979608687, 9837772828

DR. MONIKA GARG
M.D. (Path) Gold Medalist
Former Pathologist :
St. Stephan's Hospital, Delhi

PUID : 221212/602	C. NO: 602	Collection Time : 12-Dec-2022 8:54AM
Patient Name : Mr. VIRENDRA KUMAR 48Y / Male		Receiving Time : 12-Dec-2022 9:00AM
Referred By : Dr. BANK OF BARODA		Reporting Time : 12-Dec-2022 11:13AM
Sample By :		Centre Name : Garg Pathology Lab - TPA
Organization :		

Investigation	Results	Units	Biological Ref-Interval
---------------	---------	-------	-------------------------

URINE

PHYSICAL EXAMINATION

Volume	20	ml	
Colour	Pale Yellow		
Appearance	Clear		Clear
Specific Gravity	1.010		1.000-1.030
PH (Reaction)	Acidic		

BIOCHEMICAL EXAMINATION

Protein	Nil		Nil
Sugar	Nil		Nil

MICROSCOPIC EXAMINATION

Red Blood Cells	Nil	/HPF	Nil
Pus cells	1-2	/HPF	0-2
Epithelial Cells	2-3	/HPF	1-3
Crystals	Nil		
Casts	Nil		

@ Special Examination

Bile Pigments	Absent		
Blood	Nil		
Bile Salts	Absent		

-----{END OF REPORT }-----



*THIS TEST IS NOT UNDER NABL SCOPE

Checked By Technician:

Page 7 of 7



Dr. Monika Garg
MBBS, MD(Path)
(Consultant Pathologist)

२१ घंटे सुविधा उपलब्ध है।



0

DATE	12.12.2022	REF. NO.	12941		
PATIENT NAME	VIRENDRA KUMAR	AGE	48 YRS	SEX	M
INVESTIGATION	X-RAY CHEST PA VIEW	REF. BY	GARG (PATHOLOGY)		

REPORT

- Trachea is central in position.
- Both lung show mildly prominent broncho vascular marking.
- Cardiac size is within normal limits.
- Both costophrenic angles are clear.
- Both domes of diaphragm are normal in contour and position.

IMPRESSION

Both lung show mildly prominent broncho vascular marking.

Dr. P.D. Sharma
 M.B.B.S., D.M.R.D. (VIMS & RC)
 Consultant Radiologist and Head

1. Impression is a professional opinion & not a diagnosis
2. All modern machines & procedures have their limitations. if there is variance clinically this examination may be repeated or reevaluated by other investigations
 Ps. All congenital anomalies are not picked upon ultrasounds.
3. Suspected typing errors should be informed back for correction immediately.
4. Not for medico-legal purpose. Identity of the patient cannot be verified.

• 1.5 Tesla MRI • 64 Slice CT • Ultrasound
 • Doppler • Dexa Scan / BMD • Digital X-ray

**PRENATAL DETERMINATION OF SEX IS BANNED,
 PREVENT FEMALE FOETICIDE**

DATE	12.12.2022	REF. NO.	3759		
PATIENT NAME	VIRENDRA KUMAR	AGE	48YRS	SEX:	M
INVESTIGATION	USG WHOLE ABDOMEN	REF. BY	GARG (PATHOLOGY)		

REPORT

Liver – appears normal in size and echotexture. No mass lesion seen. Portal vein is normal.

Gall bladder – Wall thickness is normal. No calculus / mass lesion seen. CBD is normal.

Pancreas- appears normal in size and echotexture. No mass lesion seen.

Spleen- is normal in size and echotexture.

Right Kidney - Normal in size and echotexture. Show well maintained corticomedullary differentiation. No calculus / hydronephrosis is noted.

Left Kidney - Normal in size and echotexture. Show well maintained corticomedullary differentiation. No calculus / hydronephrosis is noted.

Urinary bladder – appears distended. Wall thickness is normal. No calculus / mass seen.

Prostate – Normal in size (17g) & echotexture.

IMPRESSION

Essentially normal study

Dr. P.D. Sharma
M.B.B.S., D.M.R.D. (VIMS & RC)
Consultant Radiologist and Head

1. Impression is a professional opinion & not a diagnosis
2. All modern machines & procedures have their limitations. if there is variance clinically this examination may be repeated or reevaluated by other investigations
Ps. All congenital anomalies are not picked upon ultrasounds.
3. Suspected typing errors should be informed back for correction immediately.
4. Not for medico-legal purpose. Identity of the patient cannot be verified.

• 1.5 Tesla MRI • 64 Slice CT • Ultrasound
• Doppler • Dexa Scan / BMD • Digital X-ray

**PRENATAL DETERMINATION OF SEX IS BANNED,
PREVENT FEMALE FOETICIDE**

DEPARTMENT OF NON-INVASIVE CARDIOLOGY

DATE : 12/12/2022 REFERENCE NO. : 10062
 PATIENT NAME : VIRENDRA KUMAR AGE/SEX : 48YRS/M
 REFERRED BY : DR. MONIKA GARG ECHOGENECITY : NORMAL
 REFERRING DIAGNOSIS : To rule out structural heart disease.

ECHOCARDIOGRAPHY REPORT

DIMENSIONS		NORMAL			NORMAL
AO (ed)	2.5 cm	(2.1 - 3.7 cm)	IVS (ed)	0.8 cm	(0.6 - 1.2 cm)
LA (es)	3.0 cm	(2.1 - 3.7 cm)	LVPW (ed)	0.8 cm	(0.6 - 1.2 cm)
RVID (ed)	1.4 cm	(1.1 - 2.5 cm)	EF	60%	(62% - 85%)
LVID (ed)	3.9 cm	(3.6 - 5.2 cm)	FS	30%	(28% - 42%)
LVID (es)	2.7 cm	(2.3 - 3.9 cm)			

MORPHOLOGICAL DATA :

Mitral Valve: AML : Normal Interatrial septum : Intact
 PML : Normal Interventricular Septum : Intact
 Aortic Valve : Normal Pulmonary Artery : Normal
 Tricuspid Valve : Normal Aorta : Normal
 Pulmonary Valve : Normal Right Atrium : Normal
 Right Ventricle : Normal Left Atrium : Normal
 Left Ventricle : Normal

Cont. Page No. 2

:: 2 ::

2-D ECHOCARDIOGRAPHY FINDINGS :

LV normal in size with normal contractions. No LV regional wall motion abnormality seen. RV normal in size with adequate contractions. LA and RA normal. All cardiac valves are structurally normal. No chamber hypertrophy/intracardiac mass. Estimated LV ejection fraction is 60%.

DOPPLER STUDIES :

Valve	Regurgitation	Velocity m/sec	Gradient mmHg
Mitral Valve	No	0.94	3.4
Tricuspid Valve	No	0.88	2.8
Pulmonary Valve	No	0.75	2.2
Aortic Valve	No	0.69	2.1

IMPRESSION :

- No RWMA.
- Normal LV Systolic Function (LVEF = 60%).



DR. HARIOM TYAGI
MD, DM (CARDIOLOGY)
(Interventional Cardiologist)
for Director, Lokpriya Heart Centre

NOTE: Echocardiography report given is that of the procedure done on that day and needs to be correlated clinically. This is not for medico legal purpose, as patient's identity is not confirmed. No record of this report is kept in the Hospital