



**बैंक ऑफ बड़ोदा**  
**Bank of Baroda**

नाम: **तन्मय चौधुरी**  
Name: **TANMAY CHOWDHURY**  
कर्मचारी कद, क्र. १६९२७३  
E. C. No. **169273**

*(Signature)*  
अधीक्षक अधिकारी

*(Signature)*  
धरक के हस्ताक्षर

Scanned by TapScanner

K.Z.

**BANHISIKHA CHOWDHURY**  
8013913544

Group: **O+** Allergy: **NIL**

**MOLE ON LEFT CHEEK**

Scanned by TapScanner

*Tanmay Chowdhury*

**APOLLO CLINIC OM TOWER**  
36C, B.T ROAD OPP "RBU"  
KOL 700002  
Ph 033 25565555  
033 25563333



भारतीय विशिष्ट पहचान प्राधिकरण

भारत सरकार

Unique Identification Authority of India  
Government of India



E-Aadhaar Letter

তালিকাভুক্তির নম্বর/Enrolment No.: 1111/19416/04544

Tanmay Chowdhury (তন্ময় চৌধুরী)

., SUBHASH NAGAR, Nilgunj, North 24 Parganas,  
West Bengal - 700121

আপনার আধার সংখ্যা/ Your Aadhaar No.:

5271 4974 6671



আধার-সাধারণ মানুষের অধিকার

1947  
1800 300 1947

help@uidai.gov.in

www.uidai.gov.in

Signature Not Verified

Digitally signed by Sandeep Bhardwaj  
Date: 2015.05.06 22:30:15 IST

- আধার সারা দেশে মান্য
- আধার আধারের জন্য আপনার একবারই তালিকাভুক্তি করার  
আবশ্যিকতা আছে।
- অনুগ্রহ করে আপনার বর্তমান মোবাইল নম্বর এবং ই-মেইল ঠিকানা  
পঞ্জীকৃত করুন। এতে ভবিষ্যতে আপনার বিভিন্ন সুবিধা পাওয়া সহজ  
হবে।

- Aadhaar is valid throughout the country.
- You need to enrol only once for Aadhaar.
- Please update your mobile number and e-mail address. This  
will help you to avail various services in future.



भारत सरकार  
GOVERNMENT OF INDIA



भारतीय विशिष्ट पहचान प्राधिकरण  
UNIQUE IDENTIFICATION AUTHORITY OF INDIA



তন্ময় চৌধুরী  
Tanmay Chowdhury  
জন্মতারিখ/ DOB: 27/08/1983  
পুরুষ / MALE



ঠিকানা:

., সুভাষনগর, নীলগঞ্জ, উত্তর  
২৪ পরগনা,  
পশ্চিম বঙ্গ - 700121

Address:

., SUBHASH NAGAR, Nilgunj,  
North 24 Parganas,  
West Bengal - 700121

5271 4974 6671

5271 4974 6671

আধার-সাধারণ মানুষের অধিকার

Aadhaar-Aam Admi ka Adhikar

Tanmay Chowdhury

Date: 06/05/2015



APOLLO CLINIC UM TOWER.  
36C. B.T ROAD OPP "RBU"  
KOL 700002  
Ph 033 25565555  
033 25563333



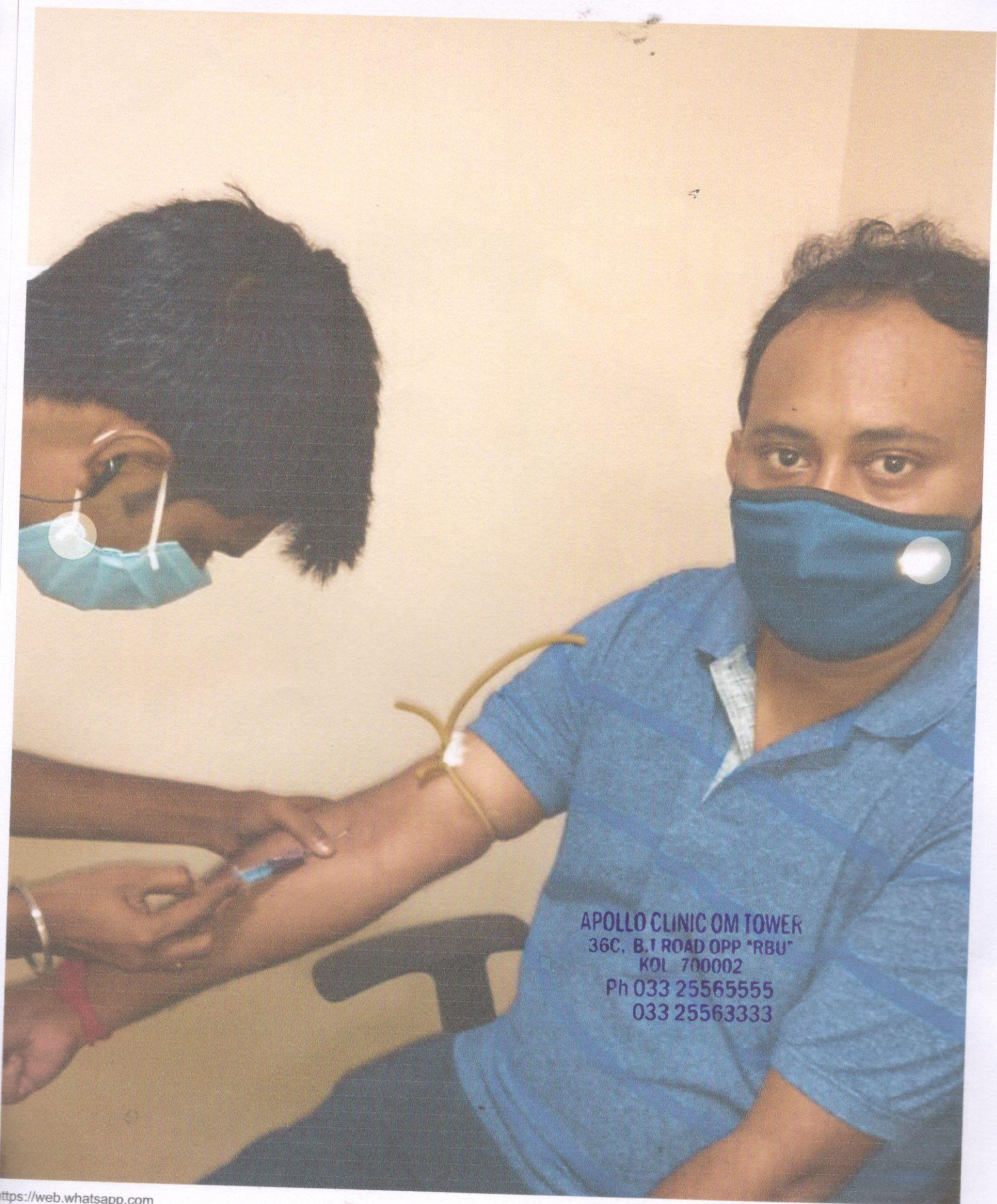

APOLLO CLINIC OM TOWER  
36C, B.T ROAD OPP "RBU"  
KOL 700002  
Ph 033 25565555  
033 25563333

# Apollo Clinic

Ex... closer to you.



**APOLLO CLINIC OM TOWER**  
36C, B.T ROAD OPP "RBU"  
KOL 700002  
Ph 033 25565555  
033 25563333

Patient Name: MR. TANMAY CHOWDHURY 38/M

Resting ECG Report

July 23, 2021

QT / QTc : 0.424 / 0.454 Sec

PR Interval: 0.14 sec

RR Interval: 0.87 sec

HR :

68 bpm

BP : 120 / 80 mmHg

Time 12:22:45

P-QRS-T Axis (20) (-8) (-37) deg

QRS Duration : 0.068 Sec



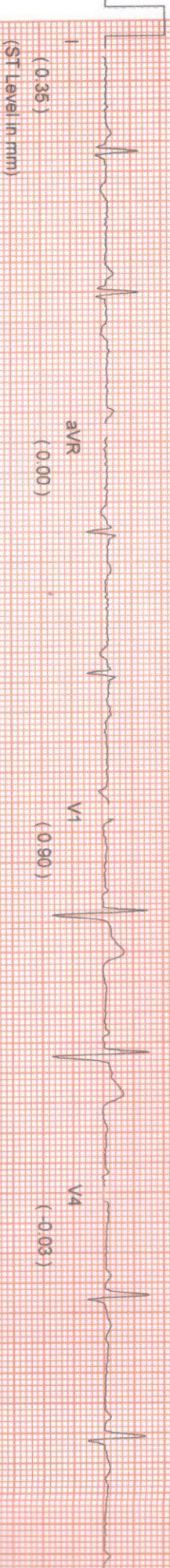

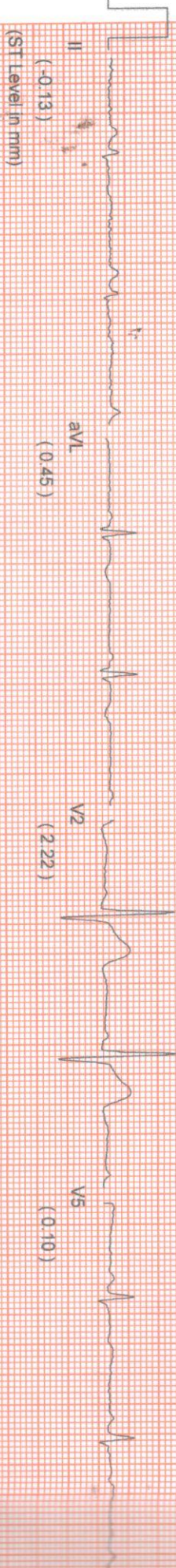

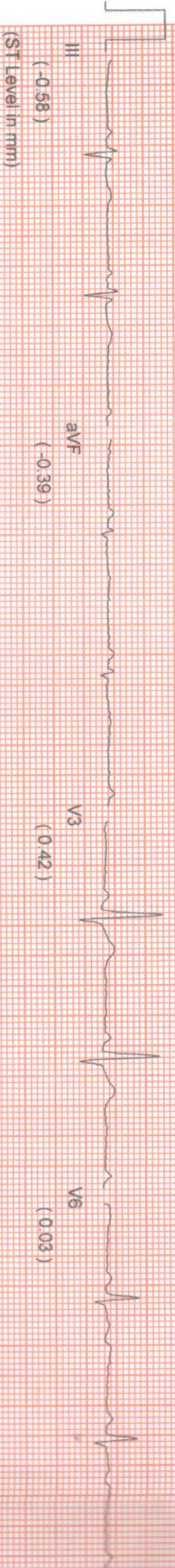

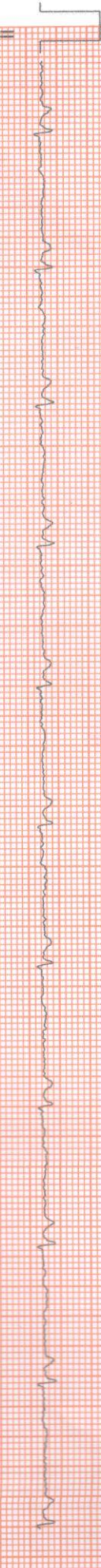

Comments :-

NAME:MR.TANMAY CHOWDHURY		MR NO: FSIN-0000	DATE : 23.07.2021
AGE: 38YRS.	SEX:MALE	REF BY: CORPORATE	

### ECG REPORT

HR	:	68 b/min
AXIS	:	NORMAL
RHYTHM	:	SINUS
PR INTERVAL	:	0.14 sec
QT INTERVAL	:	0.454 sec
QRS DURATION	:	0.068 sec
T-WAVE	:	NORMAL

### IMPRESSION:

- RESTING ECG IS WITHIN NORMAL LIMITS.



**Dr. SIDDHARTHA KUNDI**  
MBBS (Cal), PGDCC, CCEBDM  
Clinical Cardiologist  
Ex Sr Resident, Cardiology Dep:  
R.R Singh Hospital, Eastern Railway



**DEPARTMENT OF RADIOLOGY X-RAY OF CHEST (PA) VIEW**

MR. NO- FSIN.0000000

SEX-MALE

NAME: -MR TANMAY CHOWDHUARY

EXAMINATION DATE- 23/07/2021

AGE- 38 YRS

REPORT DATE- 23/07/2021

REF DR.: -SELF

**FINDINGS:**

- Bilateral lung fields are clear.
- Tracheal shadow is in the midline.
- Bilateral CP angle are clear
- Both hilum appear normal .
- CTR appears normal .
- No definite bone fracture is noted.

  
**DR. ARNAB MANDAL**

MD, Physician, PGDUS (Delhi) CEPT-USG (WBUHS KOLKATA)  
Fellow of Jefferson Ultrasound Radiology and Education Institute  
Philadelphia Ex-Radiology Resident (S.E. Railway)  
Regd.No:72022(WBMC)

**APOLLO CLINIC @ OM TOWER**  
**Opp. of Rabindra Bharati University**  
**Licensee : Satyam Credit Pvt. Ltd.**  
36C, B. T. Road, Kolkata - 700 002  
E-mail : [sinthimor@theapolloclinic.com](mailto:sinthimor@theapolloclinic.com)  
[satyamcreditpvtltd@gmail.com](mailto:satyamcreditpvtltd@gmail.com)



033 2556 3333



033 2556 5555



+91 98521 66666



+91 74392 97827



<b>NAME: MR.TANMAY CHOWDHURY</b>	<b>AGE:38YRS</b>	<b>SEX:MALE</b>
<b>REF BY: CORPORATE</b>	<b>MR NO:FSIN-0000</b>	<b>DATE: 23.07.2021</b>

**ULTRASOUND OF WHOLE ABDOMEN**

**LIVER:** Liver is **Enlarged Moderate fatty changes seen**. The intrahepatic tubular structures are normal.No focal area of altered echogenicity is noted. The porta hepatis is normal. The common bile duct at porta measures **0.32cm** . The portal vein measures **0.93cm** at porta.

**GALL BLADDER:** Gall bladder is distended. Wall is **thickened (0.46cm)**. No calculus or mass is seen within the gall bladder.

**PANCREAS:** It is normal in size, Shape, Outline and echotexture. Pancreatic duct is not dilated.

**SPLEEN:** Spleen in **enlarged size (12.46cm)**, Shape, Outline and echotexture. No parenchymal lesion is noted.

**RIGHT KIDNEY:** kidneys are normal in position, size, shape, outline and echotexture. The cortico medullary differentiation is maintained. **A calcification of 0.34cm seen in mid pole (right kidney).**

**RIGHT KIDNEY:** measures – **9.01cm**.

**LEFT KIDNEY:** kidneys are normal in position, size, shape, outline and echotexture.The cortico medullary differentiation is maintained. No calculus or hydronephrosis is seen No calculus or hydronephrosis is seen.


**LEFT KIDNEY:** measures – **9.31cm**.

**URINARY BLADDER:** : It is well distended with normal wall thickness . No calculus or mass is seen within the urinary bladder. The post void residual volume of urine is insignificant.

**PROSTATE:** It is normal in size, Shape & homogenous echotexture. The prostatic outline is smooth.The periprostatic plane is normal. It is normal measures (**2.99cmX3.26cmX2.85cm**) Vol-14.53ml.

**IMPRESSION:**

- HEPATOMEGALY WITH MODERATE FATTY CHANGES
- THICKENED GB WALL
- MILD SPLENOMEGALY

  
**DR.SUSMITA CHOWDHURY**  
MBBS,MD.  
CONSULTANT SONOLOGIST

**APOLLO CLINIC @ OM TOWER**  
Opp. of Rabindra Bharati University  
Licensee : **Satyam Credit Pvt. Ltd.**

36C, B.T. Road, Kolkata - 700 002

E-mail : [sinthimor@theapolloclinic.com](mailto:sinthimor@theapolloclinic.com)  
[satyamcreditpvtltd@gmail.com](mailto:satyamcreditpvtltd@gmail.com)



**033 2556 3333**



**033 2556 5555**



**+91 98521 66666**



**+91 74392 97827**