

Age / Gender: 30/Female

Date and Time: 1st May 22 10:05 AM

Patient ID: IDUN0036672223

Patient Name: Mrs. VANDANA VERMA-BOBS11693



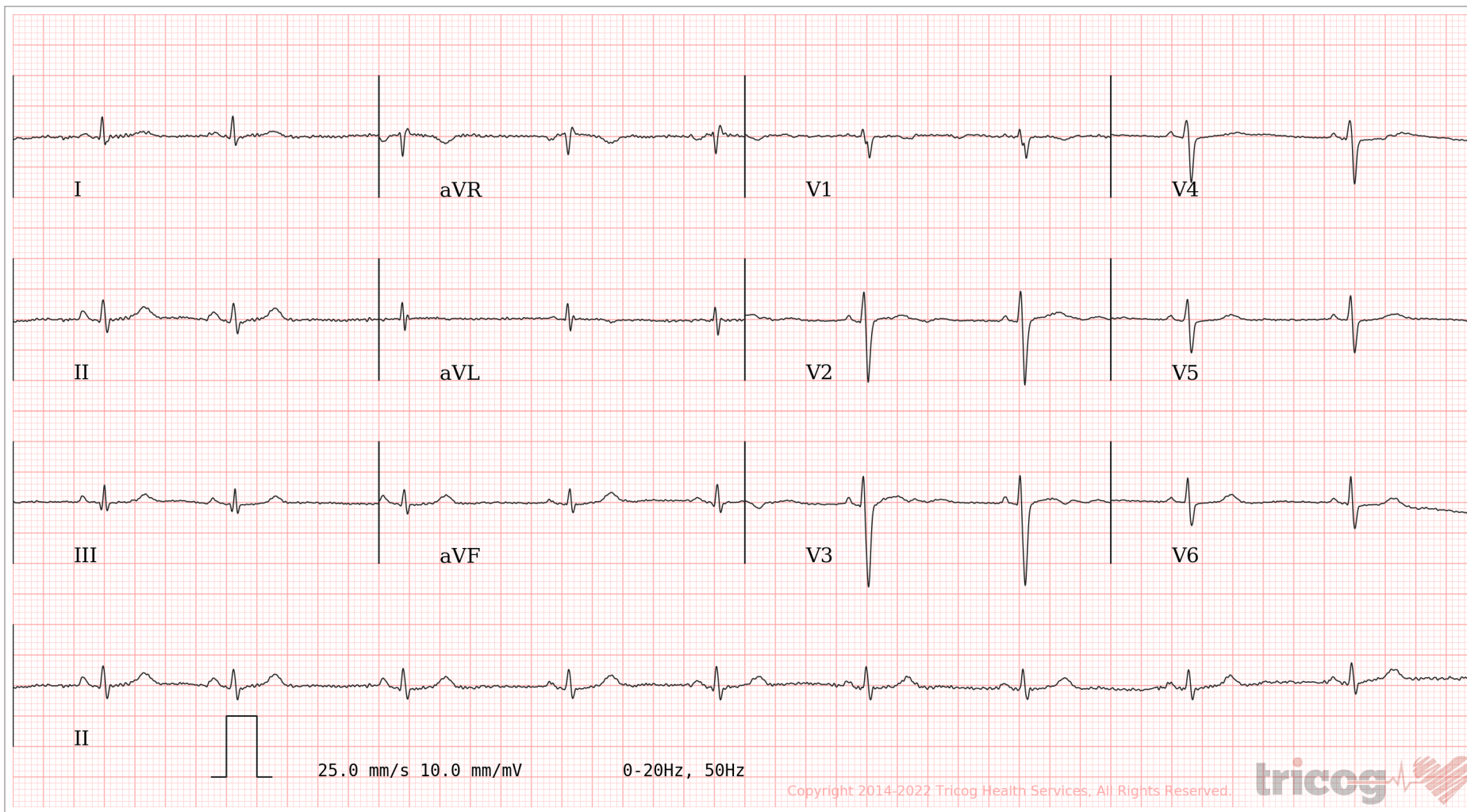

AR: 59bpm VR: 59bpm QRSD: 84ms QT: 390ms QTc: 386ms PRI: 118ms P-R-T: 54° 60° 65°

ECG Within Normal Limits: Sinus Bradycardia, with Sinus Arrhythmia. Please correlate clinically.

AUTHORIZED BY

Dr. Charit
MD, DM: Cardiology

REPORTED BY

Dr Kavitha A