



CASE RECORD

CKOR.0000118858
MR. CHARAN KUMAR BURDI
PAD
Age: 35 Year(s) Year(s)/Male
11 Mar 2023 10:12:09 AM



Age :

Sex : M/F

UHID :

Physical Examination

General : Build

Height 154.4 ~~cm~~ cm Weight 79.1 kg BMI :

Anaemia

Icterus

Cyanosis

Clubbing

Oedema

Glands

HEAD & NECK :

ENT :

CVS :

Heart Rate & Rhythm 88 bpm

B.P. : Supine

127/72

Sitting

Standing Spod 98

Chest shape

Heart Sounds

Murmurs

Thrills

RS :

Rate & Type

Breath Sounds

Screening echo report

Normal LV systolic functions

No RWMD.

LVEF: 60% abd: 106 cm



Dr. Shalini Shetty
MBBS, MS (Oph), FRCS (UK)
Sr. Consultant - Ophthalmology

Place Label Here
Mr. Charan Kumar
35/M 118658
If label not available, write Pt. Name, UHID No.,
Age, Sex, Date, Name of Treating Physician

Allergies :	Fall Risk Assessment		WT: _____	HT: _____	T: _____	P: _____	BP: _____
	H/o fall (within 1 year)	Yes No	Pain _____ /10 <input type="checkbox"/> Psychological & Social Assessment done				
Mobility Aid	Yes No						
Gait	Dep. Indep						

Routine Eye Test

R	L
6/6	6/6

With glasses

N6	N6
----	----

Refractive Error

Adv:- New glasses

colour vision

$\frac{17}{17}$	$\frac{17}{17}$
-----------------	-----------------

Clinically Normal

Kindly get this document scanned at the counter for the record purpose

Signature and Date

A.

11/03/23



Dr. Jyoti Jain
MBBS, DNB (Family Medicine), PGDGM
(Dip in Geriatric Medicine)
Senior Consultant - Dept. of Apollo Health Check

Place Label Here
CKOR - 118658
Mh. Churan Kumar Bundi
If label not available, write Pt. Name, UHTD No.,
Age, Sex, Date, Name of Treating Physician

Allergies : NKDA	Fall Risk Assessment		WT: 79.1	HT: 154.4	T: _____	P: 88	BP: 127
	H/o fall (within 1 year)	Yes No	Pain _____ /10				
	Mobility Aid	Yes No					
	Gait	Dep. Indep.					

Blood Reports

Gd I fatty liver.

Advice **Medicine Reconciliation Dose & Frequency**
Regular Exercise Advice & Plan

Kindly get this document scanned at the counter for the record purpose

Jyoti Jain
Signature and Date
11/3/23



DEPARTMENT OF BIOCHEMISTRY



Name : Mr. CHARAN KUMAR BURDIPAD . Age : 35Yr 7Mth 15Days Gender : Male
 UHID : CKOR.0000118658 / AHBHC119211 W/BNo/RefNo : AHC
 SIN \ LRN : 8584392 \ 3746672
 Specimen : Plasma
 Ref Doctor : Dr. MHC



Collected on : 11-MAR-2023 01:20 55 PM Received on : 11-MAR 2023 02:14 21 PM Reported on : 11-MAR-2023 02:45 08 PM

2022 MEDIWHEEL FULL BODY HEALTH CHECK UP MALE BELOW 40 YEARS

TEST NAME	RESULT	BIOLOGICAL REFERENCE INTERVALS	UNITS
GLUCOSE - SERUM / PLASMA (POST PRANDIAL) (HEXO KINASE)	92	Non-Diabetic : <=140 Impaired Glucose Tolerance : 140-199 Diabetic : >=200	mg/dL

Report Status:Final

* - Abnormal Value

* END OF REPORT *

CHECKED BY 143621
723076

Printed On : 11-MAR-2023 02:56:00 PM

GOVINDARAJU N L Dr. SABHARI PRIYA S
Clinical Biochemist Registrar

YOUR CLINICAL TEST RESULTS

Mr. CHARAN KUMAR BURDIPAD .

MALE / 35 Yrs / CKOR.0000118658 / AHBHC119211

2022 MEDIWHEEL FULL BODY HEALTH CHECK UP MALE BELOW 40 YEARS

Date : 11/03/2023

HEMOGRAM

Test Name	Result	Unit	Level	Range
Hemoglobin :Oxyhemoglobin method(Photometric measurement)	16.9	g/dL	●	13-17
RBC Count (Impedance)	6.37 *	x(10) ¹² /l	●	4.5 - 5.5
Packed cell volume (Calculated)	53 *	%	●	40 - 50
MCV (Derived from RBC histogram)	83	fl	●	83 - 101
MCH (Calculated)	27	pg	●	27 - 32
MCHC (Calculated)	32	g/dl	●	31.5 - 34.5
RDW (Calculated)	14.4 *	%	●	11.60-14.00
Platelet Count (Impedance)	120 *	x(10) ⁹ /l	●	150 - 450
WBC Count (Impedance)	6.26	x(10) ⁹ /l	●	4 - 11
Neutrophils	55	%	●	40 - 80
Lymphocytes	33	%	●	8.6 - 23.8
Monocytes	9	%	●	2 - 10
Eosinophils	3	%	●	1 - 6
Basophils	0	%	●	0 - 2
RBC:	Mild erythrocytosis with			
RBC:	Predominantly Normocytic Normochromic cells			
WBC:	Differentials within normal limits			
Platelets:	Adequate			
Impression	Normal study			
ERYTHROCYTE SEDIMENTATION RATE (ESR) (Teflon Capillary Photometry)	8	mm/1st hr	●	Adult Male- 0 - 10

URINE ROUTINE (CUE)

Test Name	Result	Unit	Level	Range
	● Within Normal Range			
		● Boderline High/Low		
			● Outside Range	

YOUR CLINICAL TEST RESULTS

Mr. CHARAN KUMAR BURDIPAD .

MALE / 35 Yrs / CKOR.0000118658 / AHBHC119211

2022 MEDIWHEEL FULL BODY HEALTH CHECK UP MALE BELOW 40 YEARS

Date : 11/03/2023

Color :	Yellow		Yellow
Appearance	Clear		Clear
Volume :	30	ml	
pH	6.0		
Specific Gravity	1.010 *		1.016 - 1.022
Protein	NEGATIVE		NEGATIVE
Glucose	NEGATIVE		NEGATIVE
Ketone	NEGATIVE		NEGATIVE
Bile Salts :	NEGATIVE		NEGATIVE
Bile Pigments:	NEGATIVE		NEGATIVE
Urobilinogen	0.2	E U/dL	0.2 - 1.0
Blood :	1+		NEGATIVE
Nitrate:	NEGATIVE		NEGATIVE
Leucocyte Esterases	NEGATIVE		NEGATIVE
RBC	1-2 /h p f	Cells/hpf	0 - 2
Pus Cells	2-4 /h p f	/HPF	0 - 5
Epithelial Cells	Occasional		Occasional - Few

LIVER FUNCTION TEST (PACKAGE)

Test Name	Result	Unit	Level	Range
ALT(SGPT) - SERUM	28	U/L	●	<= 50
GLOBULIN - SERUM - CALCULATED	3.2	g/dL	●	Adult 2.0 - 4.0
ALBUMIN:GLOBULIN (RATIO) - CALCULATED	1.4		●	0.8 - 2.0
ALBUMIN - SERUM	4.6	g/dL	●	Adult- 3.5-5.2
ALKALINE PHOSPHATASE - SERUM	114	U/L	●	Adult: 30 - 120
AST (SGOT) - SERUM	33	U/L	●	<= 50



Within Normal Range

Boderline High/Low



Outside Range

YOUR CLINICAL TEST RESULTS

Mr. CHARAN KUMAR BURDIPAD .

MALE / 35 Yrs / CKOR.0000118658 / AHBHC119211

2022 MEDIWHEEL FULL BODY HEALTH CHECK UP MALE BELOW 40 YEARS

Date : 11/03/2023

BILIRUBIN, TOTAL - SERUM	0.47	mg/dL	●	0.30-1.20
--------------------------	------	-------	---	-----------

NEPHROLOGY RENAL PROFILE (RANDOM)

Test Name	Result	Unit	Level	Range
CHLORIDE - SERUM	105	mmol/L	●	98 - 107

LIPID PROFILE TEST (PACKAGE)

Test Name	Result	Unit	Level	Range
Total Cholesterol	158	mg/dL	●	"Desirable : <200 Borderline : 200 - 239 High Risk : >239 "

NEPHROLOGY RENAL PROFILE (RANDOM)

Test Name	Result	Unit	Level	Range
CREATININE - SERUM	0.93	mg/dL	●	Male : 0.9 - 1.3

LIVER FUNCTION TEST (PACKAGE)

Test Name	Result	Unit	Level	Range
GGTP: GAMMA GLUTAMYL TRANSPEPTIDASE - SERUM	15	U/L	●	<= 55

GLUCOSE - SERUM / PLASMA (FASTING)

Test Name	Result	Unit	Level	Range
Glucose - Plasma (Fasting)	81	mg/dL	●	"Non-Diabetic : <= 100 Impaired Fasting Glucose: 100-125 Diabetic : >= 126 "

GLYCATED HEMOGLOBIN (HBA1C) - WHOLE BLOOD

Test Name	Result	Unit	Level	Range
Glycosylated Hemoglobin (HbA1c)	5.6	%	●	"NON-DIABETICS <= 5.6 PRE-DIABETIC: 5.7-6.4 DIABETIC >= 6.5"

LIPID PROFILE TEST (PACKAGE)

Test Name	Result	Unit	Level	Range
HDL CHOLESTEROL - SERUM	53	mg/dL	●	"Low : <40 High : >59"

● Within Normal Range
● Boderline High/Low
● Outside Range

YOUR CLINICAL TEST RESULTS

Mr. CHARAN KUMAR BURDIPAD .

MALE / 35 Yrs / CKOR.0000118658 / AHBHC119211

2022 MEDIWHEEL FULL BODY HEALTH CHECK UP MALE BELOW 40 YEARS

Date : 11/03/2023

LDL Cholesterol (Direct LDL)

95

mg/dL

"Optimal : <100Near/Above
Optimal: 100 - 129Borderline
High: 130 - 159High: 160 -
189Very High: > 189"

NEPHROLOGY RENAL PROFILE (RANDOM)

Test Name	Result	Unit	Level	Range
POTASSIUM - SERUM	4.3	mmol/L	●	3.5-5.1

LIVER FUNCTION TEST (PACKAGE)

Test Name	Result	Unit	Level	Range
PROTEIN TOTAL - SERUM	7.8	g/dL	●	ADULT: 6.0 - 8.5

NEPHROLOGY RENAL PROFILE (RANDOM)

Test Name	Result	Unit	Level	Range
SODIUM - SERUM	138	mmol/L	●	135 - 145

THYROID PROFILE - I (T3, T4 AND TSH)

Test Name	Result	Unit	Level	Range
TOTAL T3 TRI IODOTHYRONINE - SERUM	136.28	ng/dL	●	Adults 87 - 178
TOTAL T4: THYROXINE - SERUM	8.9	µg/dL	●	5.93 - 13.29

LIPID PROFILE TEST (PACKAGE)

Test Name	Result	Unit	Level	Range
Triglycerides - Serum	119	mg/dL	●	"Normal: < 150Borderline High: 150 - 199High: 200 - 499Very High: > 499" < 5.0
TOTAL CHOLESTEROL/HDL CHOLESTEROL RATIO(Calculated)	3.0		●	

THYROID PROFILE - I (T3, T4 AND TSH)

Test Name	Result	Unit	Level	Range
THYROID STIMULATING HORMONE [TSH]	3.06	µIU/mL	●	0.34 - 5.6

NEPHROLOGY RENAL PROFILE (RANDOM)

● Within Normal Range ● Boderline High/Low ● Outside Range

YOUR CLINICAL TEST RESULTS

Mr. CHARAN KUMAR BURDIPAD .

MALE / 35 Yrs / CKOR.0000118658 / AHBHC119211

2022 MEDIWHEEL FULL BODY HEALTH CHECK UP MALE BELOW 40 YEARS

Date : 11/03/2023

Test Name	Result	Unit	Level	Range
UREA - SERUM	12 *	mg/dL	●	15 - 45
URIC ACID - SERUM	6.0	mg/dL	●	Adult Male: 3.0 - 7.0

LIPID PROFILE TEST (PACKAGE)

Test Name	Result	Unit	Level	Range
VLDL CHOLESTEROL - SERUM	24	mg/dl	●	Desirable: <30

LIVER FUNCTION TEST (PACKAGE)

Test Name	Result	Unit	Level	Range
BILIRUBIN DIRECT - SERUM	0.11	mg/dL	●	upto 0.4
BILIRUBIN INDIRECT - SERUM - CALCULATED	0.36	mg/dL	●	0.1 - 1.0

NEPHROLOGY RENAL PROFILE (RANDOM)

Test Name	Result	Unit	Level	Range
BICARBONATE (HCO3) - SERUM	22		●	Healthy Adults: 22 - 29

● Within Normal Range ● Boderline High/Low ● Outside Range

YOUR CLINICAL TEST RESULTS

Mr. CHARAN KUMAR BURDIPAD .

MALE / 35 Yrs / CKOR.0000118658 / AHBHC119211

2022 MEDIWHEEL FULL BODY HEALTH CHECK UP MALE BELOW 40 YEARS

Date : 11/03/2023

INVESTIGATIONS NOT DONE / NOT YET REPORTED / NOT PART OF PACKAGE (LAB, RADIOLOGY & RADIOLOGY)

Haematology

STOOL ROUTINE

Blood Bank - 2 Services

BLOOD GROUPING AND TYPING (ABO and Rh)

Biochemistry

GLUCOSE - SERUM / PLASMA (RANDOM)

GLUCOSE - SERUM / PLASMA (POST PRANDIAL)

CARDIOLOGY

ECHO/TMT - OPTIONAL

Ultrasound Radiology

ULTRASOUND - WHOLE ABDOMEN

CARDIOLOGY

ECG

X Ray

X-RAY CHEST PA

● Within Normal Range

● Boderline High/Low

● Outside Range

DEPARTMENT OF RADIOLOGY

AH-QF-RD-04

Patient's Details	: Mr. CHARAN KUMAR BURDIPAD	Ward/Bed No.	: I M 035Y
UHID	: CKOR.0000118658	Scanned on	: AHC / AHC 11-Mar-2023 13:16
I.P.No./Bill No.	: AHBHC119211	Reported On	: 11-Mar-2023 13:49:34
Accession Number	: 10601.123029029		
Referring Doctor	: null		

X-RAY CHEST PA VIEW

Clinical information: Routine health checkup.

Lung fields appear clear bilaterally with normal bronchovascular markings.

Cardiac silhouette and cardiothoracic ratio appear normal.

Costophrenic angles appear normal on both sides.

Domes of the diaphragm appear normal.

Underlying bony and soft tissue shadows appear normal.

=====

IMPRESSION:

No definite abnormality noted on the chest radiograph.

-suggested clinical correlation

=====

Dr.Pruthvi.S
Sr.Resident

---END OF THE REPORT---

N.B. : This is only a professional opinion and not the final diagnosis. Radiological investigations are subject to variations due to technical limitations. Hence, correlation with clinical findings and other investigations should be carried out to know true nature of illness.

DEPARTMENT OF RADIOLOGY

AH-QF-RD-04

Patient's Details :	Mr. CHARAN KUMAR BURDIPAD .	Ward/Bed No. :	I M 035Y
UHID :	CKOR.0000118658	Scanned on :	AHC / AHC 11-Mar-2023 13:16
I.P.No./Bill No. :	AHBHC119211	Reported On :	11-Mar-2023 13:49:34
Accession Number :	I0601.123029029		
Referring Doctor :	null		

N.B. : This is only a professional opinion and not the final diagnosis. Radiological investigations are subject to variations due to technical limitations. Hence, correlation with clinical findings and other investigations should be carried out to know true nature of illness.

DEPARTMENT OF RADIOLOGY

Patient's Details : Mr. CHARAN KUMAR BURDIPAD .	M 035Y
UHID : CKOR.0000118658	Ward/Bed No. : AHC / AHC
I.P.No./Bill No. : AHBHC119211	Scanned on : 11-Mar-2023 11:29
Accession Number : 10601.223022799	Reported On :
Referring Doctor : null	

ULTRASOUND WHOLE ABDOMEN

Clinical Information: - Routine health checkup.

Liver appears normal in size, shape and shows diffuse increase in echogenicity. No focal parenchymal lesions identified. No evidence of intra/extrahepatic biliary tree dilatation noted. Portal vein appears to be of normal size.

Gall bladder is moderately distended. No definite calculi identified. No evidence of abnormal wall thickening noted.

Spleen appears normal in size, shape and echopattern. No focal parenchymal lesions identified.

Pancreas appears normal in size, shape and echopattern. No definite calcification or ductal dilatation noted.

Both kidneys appear normal in size, shape and echopattern. Corticomedullary differentiation appears maintained. No evidence of calculi or hydronephrosis seen on either side.

Urinary bladder is distended and appears normal. No evidence of abnormal wall thickening noted.

Prostate appears normal in size. Normal echopattern noted within the gland.

No evidence of ascites or pleural effusion seen.

IMPRESSION:

Grade I fatty liver.

- Suggested clinical correlation.

(Enclosed report) MI

DR. APURVA A J
RESIDENT

DR. ARUNA R. PATIL
MD, DNB, FRCR
CONSULTANT

N.B. : This is only a professional opinion and not the final diagnosis. Radiological investigations are subject to variations due to technical limitations. Hence, correlation with clinical findings and other investigations should be carried out to know true nature of illness.

APOLLO HOSPITALS

Patient Details

Name: CHARAN KUMAR BURDIPAD ID: CKOR000018658
 Date: 11-Mar-23 Time: 12:49:38
 Age: 35 y Height: 154 cms
 Sex: M Weight: 79 Kgs



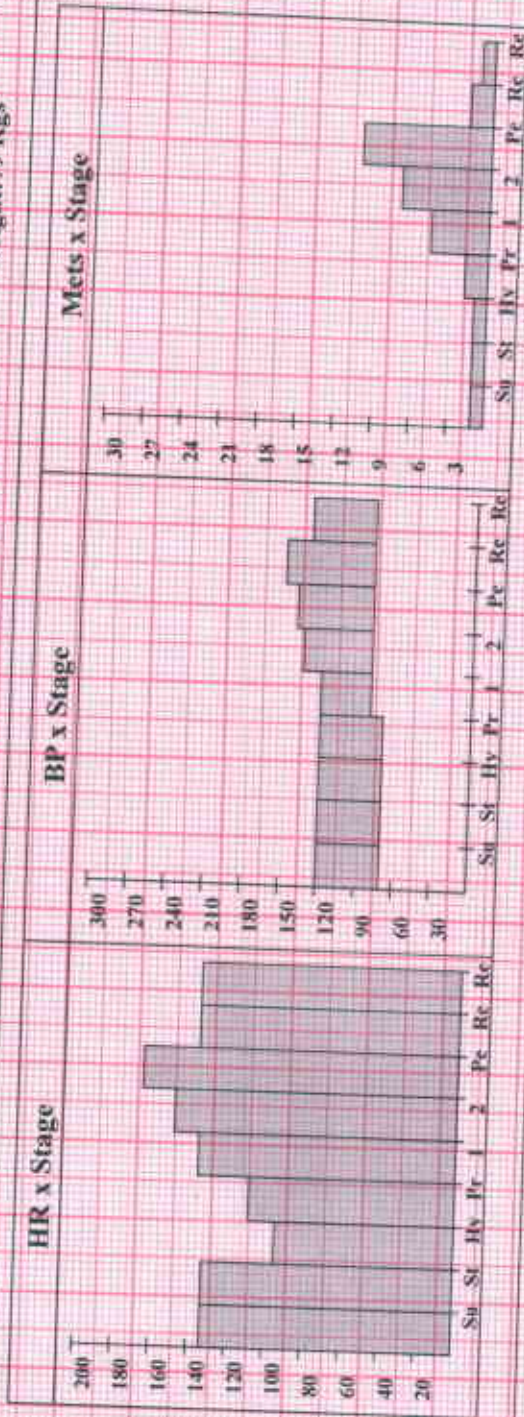

Interpretation

GOOD EFFORT TOLERANCE
 NORMAL HR AND BP RESPONSE
 NO ANGINA OR ARRHYTHMIAS
 NO SIGNIFICANT ST-T CHANGES NOTED
 IMP - STRESS TEST NEGATIVE FOR INDUCIBLE ISCHAEMIA.

[Handwritten signature]

Ref. Doctor: AHC

(Summary Report edited by user)

Doctor: DR K M NAIR

Schiller CS-20 V1.9

[Handwritten signature]

11-Mar-23 11:14:04 AM

Male

35 years

Rate 81
 PR 140
 QRSd 91
 QT 375
 QTc 436

CKOR.0000118868
 MR. CHARAN KUMAR BURDI
 PAD
 Age: 35 Year(s) Year(s)/Male
 11 Mar 2023 10:12:06 AM



--AXIS--
 P 53
 QRS -72
 T 43

12 lead; Standard Placement



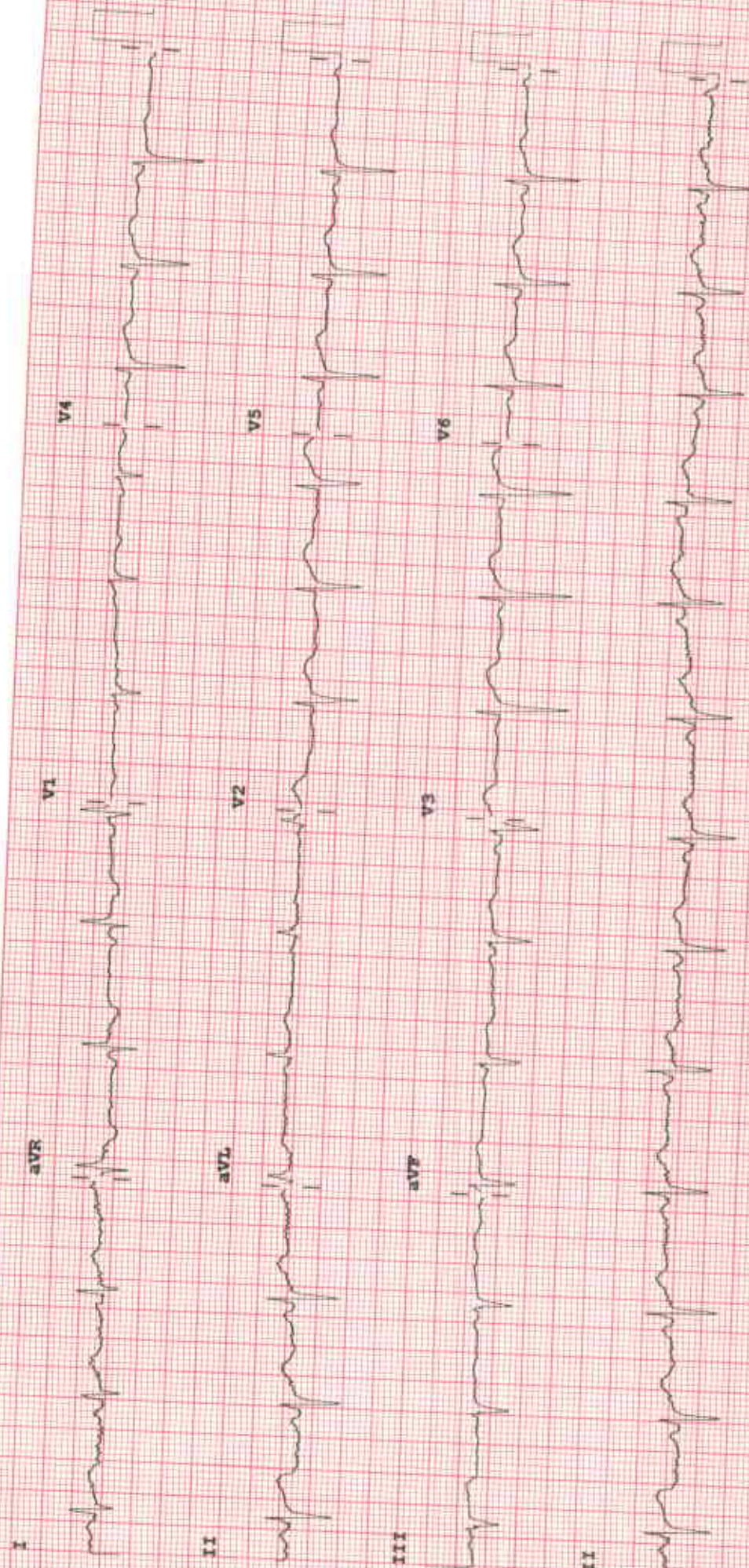

Device: Speed: 25 mm/sec Limb: 10 mm/mV Chest: 10.0 mm/mV

F 50~ 0.15~100 Hz

100B CL PF