

## HEALTH CHECKUP REPORT

Patient Name: SHAILESH BHRAMBHATT

26/11/2022

Age/Gender: 57/M

Reg. No: 390566

Package: MEDIWHEEL

### COMPLAINTS (IF ANY):

- Asymptomatic

### STORY OF HEALTH STATUS:

- Hypertension
- Hernia repair

### PRESENT MEDICATIONS:

- TAB. TKMIRIDE - H 1-0-0

HYPERSENSITIVITY TO ANY DRUG: No

### PERSONAL HISTORY:

- Bowel : Regular
- Micturition : Normal
- Sleep : Adequate
- Appetite : Adequate

Diet : Veg  
Habits : tobacco  
Physical Activity/Exercise: Walking

HISTORY OF ILLNESS (WITH PAST MEDICATIONS): No

### FAMILY HISTORY:

- Father :- IHD , hypertension

### VITAL SIGNS:

- Height : 159 cms
- Weight : 58 Kgs

Pulse : 80/min.  
B.P. : 120/78mmHg



**PHYSICIAN CONSULTATION:**

**1) Clinical Impression**

Atypical hemangioma lesion in right kidney interaction

**2) Recommendations**

CECT abdomen

Healthy life style

(Dr. Rashmi chovatia)

**OPHTHALMO CONSULTATION:**

RE

LE

Best corrected visual acuity

6/6

6/6

(Dr. Jignesh Shah)

**DENTAL CONSULTATION:**

Adv:

- Cleaning

(Dr. Parvin Chandarana)

**GYNEC CONSULTATION: done**

(Dr. Devang patel)

**Please take regular medicine as prescribed by the Doctor. (If given)**





|   |                                       |
|---|---------------------------------------|
| Reg. No : CIMS/A/2022/390566            | Visit No : HC/261122/4 [HCV]          |
| Patient Name : MR. SHAILESH BHARAMBHATT | Age(Y-M-D)/Sex : 57 Y 0 M 20 D / Male |
| Referring Doctor : Dr. CIMS DOCTOR      | Doctor                                |
| Ward/Room :                             | Bed                                   |

ORD/261122/343 Lab No : 2022174536 LSN : 937168 ( Whole Blood ) Sample Quality : Normal  
 Collection Time : 26/11/2022 8:16:39 Arrival : 26/11/2022 9:05:40 Validation Time : 26/11/2022 11:28:49AM

|   | Result | Unit     | Reference Range      |
|---|--------|----------|----------------------|
| <b>CBC With ESR</b>                                       |        |          |                      |
| <b>TOTAL COUNT</b>  |        |          |                      |
| Hemoglobin<br><i>(SLS Hemoglobin Diatection method)</i>   | 14     | g/dl     | 13.5 - 18.0 g/dl     |
| Total RBC Count<br><i>(Hydro Dynamic Focusing Method)</i> | 4.98   | mill/Cmm | 4.7 - 6.0 mill/Cmm   |
| HCT<br><i>(Hydro Dynamic Focusing Method)</i>             | 43.3   | %        | 42 - 52 %            |
| Total WBC Count<br><i>(Flow Cytometry)</i>                | 3550   | /Cmm     | 4000 - 10500 /Cmm    |
| Platelet Count<br><i>(Hydro Dynamic Focusing Method)</i>  | 269000 | /Cmm     | 150000 - 450000 /Cmm |

**DIFFERENTIAL COUNT (by Flow Cytometry)**

|                       |    |   |           |
|-----------------------|----|---|-----------|
| Polymorphs            | 64 | % | 40 - 70 % |
| Lymphocytes           | 28 | % | 22 - 45 % |
| Eosinophils           | 01 | % | 01 - 04 % |
| Monocytes             | 07 | % | 01 - 06 % |
| Basophils             | 00 | % | 00 - 01 % |
| Immature Granulocytes | 00 | % | 0 - 2 %   |
| Smear Study           |    |   |           |

RBCs are Normochromic & Normocytic.  
 WBCs Shows Leucopenia.  
 Platelets are adequate in number.  
 Malarial Parasites are not seen.  
 No Premature cells are seen.

**BLOOD INDICES (by Calculated Method)**

|         |      |       |               |
|---------|------|-------|---------------|
| M.C.V   | 87.3 | fl    | 78 - 100 fl   |
| M.C.H   | 28.2 | pg    | 27 - 31 pg    |
| M.C.H.C | 32.3 | gm/dl | 32 - 36 gm/dl |
| RDW-CV  | 11.7 | %     | 11.5 - 14.0 % |

**ESR (Red Cell Aggregation)**

|                |    |    |           |
|----------------|----|----|-----------|
| After One Hour | 04 | mm | 0 - 12 mm |
|----------------|----|----|-----------|

**Blood Group Rh**

Dr. Manisha Shah  
 MD (Path & Bact)  
 Consultant Pathologist  
 Reg. No. : G-15496

Dr. Jitendra Nayak  
 MD (Path)  
 Consultant Pathologist  
 Reg. No. : G-14786

  
 Dr. Shraya Patel  
 MD (Path)  
 Consultant Pathologist





|                  |                            |                |                         |
|------------------|----------------------------|----------------|-------------------------|
| Reg. No          | : CIMS/A/2022/390566       | Visit No :     | HC/261122/4 [HCV]       |
| Patient Name     | : MR. SHAILESH BHARAMBHATT | Age(Y-M-D)/Sex | : 57 Y 0 M 20.D. / Male |
| Referring Doctor | : Dr. CIMS DOCTOR          | Doctor         | :                       |
| Ward/Room        | :                          | Bed            | :                       |

ORD/261122/343 Lab No : 2022174536 LSN :937168 ( Whole Blood ) Sample Quality : Normal  
 Collection Time :26/11/2022 8:16:39 Arrival : 26/11/2022 9:05:40 Validation Time: 26/11/2022 11:26:44AM

ABO "B"  
 Rh POSITIVE

**HbA1c (Glycosylated Haemoglobin )**

**TEST**

|   |       |       |  |
|---|-------|-------|--|
| HbA1c (Glyco Hb)<br><i>(Immuno Turbidimetric)</i> | 5.70  | %     | 4.8-5.9% Normal<br>5.9-7.0% Good diabetic control<br>7.0-10.0% Fair diabetic control<br>>10.0% Poor diabetic control |
| Mean Plasma Glucose                               | 125.6 | mg/dL | 80 - 140 mg/dl   |

\*\*\* END OF REPORT \*\*\*

Dr. Shreya Patel  
 MD(Path)  
 Consultant Pathologist

Dr. Manisha Shafi  
 MD (Path & Bact)  
 Consultant Pathologist  
 Reg. No. : G-15496

Dr. Jitendra Nayak  
 MD (Path)  
 Consultant Pathologist  
 Reg. No. : G-14786


|  |                                       |
|--|---------------------------------------|
| Reg. No : CIMS/A/2022/390566           | Visit No : HC/261122/4 [HCV]          |
| Patient Name : MR. SHAILESH BHRAMBHATT | Age(Y-M-D)/Sex : 57 Y 0 M 20 D / Male |
| Referring Doctor : Dr. CIMS DOCTOR     | Doctor                                |
| Ward/Room :                            | Bed                                   |

ORD/261122/343 Lab No : 2022174537 LSN : 937168 ( SERUM ) Sample Quality : Normal  
 Collection Time : 26/11/2022 8:16:39 Arrival : 26/11/2022 9:05:40 Validation Time : 26/11/2022 11:16:36AM

**Liver Function Test**

|   | Result | Unit  | Reference Range   |
|---|--------|-------|-------------------|
| Alkaline Phosphatase<br><i>(PNPP, AMP Buffer Method, Colorimetric)</i>      | 99     | U/L   | 40 - 129 U/L      |
| <b>Billirubin</b>   |        |       |                   |
| Total Billirubin<br><i>(Diazospecial Iazonium Iron with Blank)</i>          | 0.34   | mg/dL | 0.0 - 1.0 mg/dL   |
| Direct Billirubin<br><i>(Dialzo (Evolyn Maltoy) with Blank)</i>             | 0.17   | mg/dL | 0.0 - 0.2 mg/dL   |
| Indirect Billirubin<br><i>(Calculated from Total and Direct Billirubin)</i> | 0.2    | mg/dL | 0.0 - 0.8 mg/dL   |
| SGPT (ALT)<br><i>(IFCC without pyridoxal phosphate)</i>                     | 14.6   | U/L   | 0 - 41 U/L        |
| SGOT (AST)<br><i>(IFCC without pyridoxal 5 phosphate)</i>                   | 21.1   | U/L   | 0 - 40 U/L        |
| <b>Total Protein</b>  |        |       |                   |
| Total Proteins<br><i>(Biref Method)</i>                                     | 8.8    | gm/dl | 8.4 - 8.3 gm/dl   |
| Albumin<br><i>(Bromocresol Green Colorimetric)</i>                          | 4.54   | gm/dl | 3.97 - 4.95 gm/dl |



Dr. Shreya Patel  
MD(Path)  
Consultant Pathologist

Dr. Manisha Shah  
MD (Path & Bact)  
Consultant Pathologist  
Reg. No. : G-15496

Dr. Jitendra Nayak  
MD (Path)  
Consultant Pathologist  
Reg. No. : G-14785





**Marengo CIMS  
Hospital**

cims.org

Reg. No : CIMS/A/2022/390566  
 Patient Name : MR. SHAILESH BHRAMBHATT  
 Referring Doctor : Dr. CIMS DOCTOR  
 Ward/Room :  
 VisitNo : HC/261122/4 [HCV]  
 Age(Y-M-D)/Sex : 57 Y 8 M 20 D / Male  
 Doctor  
 Bed

ORD/261122/343 Lab No : 2022174537 LSN : 937168 ( SERUM ) Sample Quality : Normal  
 Collection Time : 26/11/2022 8:16:39 Arrival : 26/11/2022 9:05:40 Validation Time : 26/11/2022 11:16:35AM

|  | Result | Unit   | Reference Range     |
|--|--------|--------|---------------------|
| Creatinine<br><i>(Buffered Jaffe Reaction Kinetic Compensated)</i> | 0.87   | mg/dL  | 0.7 - 1.2 mg/dL     |
| Fasting Glucose<br><i>(Hexokinase)</i>                             | 94     | mg/dL  | 70 - 100 mg/dL      |
| PSA<br><i>(ECLIA)</i>  | 0.99   | ng/ml  | 0 - 4 ng/ml         |
| <b>Thyroid Function Test</b>                                       |        |        |                     |
| TOTAL T3 (T3) *<br><i>(Electrochemiluminescence Assay)</i>         | 1.07   | ng/ml  | 0.846 - 2.02 ng/ml  |
| TOTAL T4 (T4) *<br><i>(Electrochemiluminescence Assay)</i>         | 6.24   | µgm/dl | 5.13 - 14.06 µgm/dl |
| TSH<br><i>(Electrochemiluminescence Assay)</i>                     | 2.79   | µIU/ml | 0.27 - 4.20 µIU/ml  |
| Uric Acid<br><i>(Uricase Colorimetric Enzymatic)</i>               | 5.8    | mg/dL  | 3.4 - 7.0 mg/dL     |

\*\*\* END OF REPORT \*\*\*

Dr. Manisha Shah  
 MD (Path & Bact)  
 Consultant Pathologist  
 Reg. No. : G-15496

Dr. Jitendra Nayak  
 MD (Path)  
 Consultant Pathologist  
 Reg. No. : G-14786

  
 Dr. Shreya Patel  
 MD(Path)  
 Consultant Pathologist



**CIMS Hospital Private Limited**

Plot No 67/1, Opp. Panchamrut Bungalows, Near Shukra Mall, Off Science City Road, Sola, Ahmedabad - 380060, Gujarat

☎ 7800 309 9999 CIN No. U85110GJ2001PTCO39962

Print By: ankita rainut



**Marengo CIMS  
Hospital**

cims.org

|  |                                 |   |
|--|---------------------------------|---|
| Reg. No : CIMS/A/2022/390566           | VisitNo : HC/261122/4           | (HCV)                                   |
| Patient Name : MR. SHAILESH BHRAMBHATT | Age(Y-M-D)/Sex : 57 Y 0' M 20 D | Male                                    |
| Referring Doctor : Dr. CIMS DOCTOR     | Doctor                          |   |
| Ward/Room                              | Bed                             |   |
| ORD/261122/343 Lab No : 2022174538     | LSN : 937168 ( SERUM )          | Sample Quality : Normal                 |
| Collection Time : 26/11/2022 8:16:39   | Arrival : 26/11/2022 9:05:40    | Validation Time : 26/11/2022 11:26:31AM |


| <u>BUN *</u><br>(Ureas with UV) | <u>Result</u> | <u>Unit</u> | <u>Reference Range</u> |
|---------------------------------|---------------|-------------|------------------------|
|                                 | 8.8           | mg/dL       | 6 - 20 mg/dL           |

\*\*\* END OF REPORT \*\*\*

CIMS HOSPITAL  
 CHEMISTRY REPORTS  
 1800 309 9999

Dr. Manisha Shah  
MD (Path & Bact)  
Consultant Pathologist  
Reg. No. : G-15496

Dr. Jitendra Nayak  
MD (Path)  
Consultant Pathologist  
Reg. No. : G-14786

  
Dr. Shreya Patel  
MD(Path)  
Consultant Pathologist



**CIMS Hospital Private Limited**

Plot No 67/1, Opp. Panchamrut Bunglows, Near Shukan Mall, Off Science City Road, Sola, Ahmedabad - 380060, Gujarat

1800 309 9999 CIN No. U8510GJ2001PTC039962

Print By: ankita minot



**Marengo CIMS  
Hospital**

CIMS Logo

|  |                                       |
|--|---------------------------------------|
| Reg. No : CIMS/A/2022/390566           | Visit No : HC/261122/4 [HCV]          |
| Patient Name : MR. SHAILESH BHRAMBHATT | Age(Y-M-D)/Sex : 57 Y 0 M 20 D / Male |
| Referring Doctor : Dr. CIMS DOCTOR     | Doctor :                              |
| Ward/Room :                            | Bed :                                 |

ORD/261122/343 Lab No : 2022174537 LSN : 937168 ( SERUM ) Sample Quality : Normal  
Collection : 26/11/2022 8:16:39AM Arrival: 26/11/2022 9:09:28 Validation Time 26/11/2022 11:11:36

| <u>Lipid Profile (With Direct LDL)</u>   | <u>Result</u> | <u>Unit</u> | <u>Reference Range</u>   |
|--|---------------|-------------|--|
| Cholesterol<br><i>(Enzymatic/Colorimetric, Cholesterol Oxidase, Esterase, Peroxidase Gen. 2)</i>       | : 175.4       | mg/dL       | Less than 160 mg/dl Excellent<br>Less than 200 mg/dl Desirable<br>200-239 mg/dl Borderline High<br>240 mg/dl & over High   |
| Triglyceride<br><i>(Enzymatic Colorimetric without Glycerol Blank without Serum Blank)</i>             | : 92.3        | mg/dL       | Less than 150 mg/dl Normal<br>150 - 199 mg/dl Borderline High<br>200-499 mg/dl High<br>500 mg/dl or greater Very High  |
| LDL Cholesterol<br><i>(Direct Measure Homogenous Technique Modified Enzymatic Colorimetric Gen. 3)</i> | : 46.7        | mg/dL       | Less than 40 mg/dl Low<br>60 mg/dl or above Excellent  |
| L D L Cholesterol (DIRECT)<br><i>(Homogenous Enzymatic colorimetric Assay)</i>                         | : 118.6       | mg/dL       | Less than 80 mg/dl Excellent<br>Less than 100 mg/dl Optimal<br>100 - 129 mg/dl Near or above optimal<br>130 - 159 mg/dl Borderline High<br>160 - 189 mg/dl High<br>190 mg/dl & above Very High |
| VLDL Cholesterol<br><i>(Calculated)</i>  | : 18.46       | mg/dL       | 15 - 35 mg%  |
| Cholesterol/HDL Ratio<br><i>(Calculated)</i>   | : 3.76        |             | Normal upto 4.5  |
| LDL/HDL Ratio<br><i>(Calculated)</i>   | : 2.54        |             | Less than 3.5  |

Remarks :

\*\*\* END OF REPORT \*\*\*

Dr. Shreya Patel  
MD(Path)  
Consultant Pathologist

Dr. Manishe Shah  
MD (Path & Bact)  
Consultant Pathologist  
Reg. No. : G-15496

Dr. Jitendra Nayak  
MD (Path)  
Consultant Pathologist  
Reg. No. : G-14786





Reg. No : CIMS/A/2022/390566  
 Patient Name : MR. SHAILESH BHARAMBHATT  
 Referring Doctor : Dr. CIMS DOCTOR  
 Ward/Room :

VisitNo : HC/261122/A [HCV]  
 Age(Y-M-D)/Sex : 57 Y:0 M 20 D. / Male  
 Doctor  
 Bed

ORD/261122/343 Lab No : 2022174629 LSN : 937168 ( Urine ) Sample Quality : Normal  
 Collection Time : 26/11/2022 9:51:58 Arrival : 26/11/2022 9:55:57 Validation Time : 26/11/2022 11:08:16AM

|                                | <u>Result</u> | <u>Unit</u> | <u>Reference Range</u> |
|--------------------------------|---------------|-------------|------------------------|
| <b>Urine R &amp; M</b>         |               |             |                        |
| <b>PHYSICAL EXAMINATION</b>    |               |             |                        |
| Quantity                       | 20 cc         |             |                        |
| Colour                         | Pale Yellow   |             |                        |
| Transparency                   | Clear         |             |                        |
| Reaction                       | 6.0           |             |                        |
| (QDS-10 Strip)                 |               |             |                        |
| Sp. Gravity                    | 1.015         |             | 1.005 - 1.035          |
| (QDS-10 Strip)                 |               |             |                        |
| <b>CHEMICAL EXAMINATION</b>    |               |             |                        |
| U. Albumin                     | Nil           |             |                        |
| (QDS-10 Strip/Manual)          |               |             |                        |
| U. Glucose                     | Nil           |             |                        |
| (QDS-10 Strip/Manual)          |               |             |                        |
| U. Acetone                     | Absent        |             |                        |
| (QDS-10 Strip/Manual)          |               |             |                        |
| BS/BP                          | Absent        |             |                        |
| (QDS-10 Strip/Manual)          |               |             |                        |
| <b>MICROSCOPIC EXAMINATION</b> |               |             |                        |
| Pus Cell                       | Occasional    | /H.P.F.     | /H.P.F.                |
| Red Blood Cell                 | Nil           | /H.P.F.     | /H.P.F.                |
| Epithelial Cell                | 1-2           | /H.P.F.     | /H.P.F.                |
| Cast                           | Not Seen      |             |                        |
| Crystals                       | Not Seen      |             |                        |
| Amorphous                      | Absent        |             |                        |
| Monilia                        | Absent        |             |                        |

\*\*\* END OF REPORT \*\*\*

Dr. Manisha Shah  
 MD (Path & Bact)  
 Consultant Pathologist  
 Reg. No. : G-15496

Dr. Jitendra Nayak  
 MD (Path)  
 Consultant Pathologist  
 Reg. No. : G-14786

  
 Dr. Shreya Patel  
 MD(Path)  
 Consultant Pathologist



Name : MR. SHAILESH  
BHRAMBHATT  
Reg No : CIMS/A/2022/39050  
DoB/Sex : 06/11/1965 / Male

**ECHO Report**

**Dt : 26/11/2022**

**Patient Details**

**Patient ID** 321888  
**Name** Mr. SHAILESH BHRAMBHATT  
**Age** 56 Years  
**Gender** Male  
**Blood Group**  
**Referral Doctor**

**ECHO Identification Detail**

**Doctor Incharge** Dr. VIPUL KAPOOR

**Clinical Status Of Patient**

**ECHO Code** RP

**Finding Description**

1. Normal cardiac chambers dimensions.
2. Normal LV systolic function, LVEF: 55-60%.
3. No significant RWMA.
4. Reduced LV compliance.
6. All cardiac valves are structurally normal.
7. Mild MR, Mild TR, Trivial PR, Trivial AR
8. No PAH, RVSP: 25mmHg.
9. No clot/vegetation/pericardial effusion.

**Dr. VIPUL KAPOOR**



ID: 1094

Years

HR 73 bpm  
 P 99 ms  
 PR 124 ms  
 QRS 81 ms  
 QT/QTc 350/386 ms  
 P/QRS/T 58/73/17 °  
 RV5/SV1 1.2/1.6/0.6/3 mV

Diagnosis Information

Name : MR SHAILESH  
 BHRAMBHATT  
 Reg No : CIMS/A/2022/390586  
 DoB /Sex : 05/11/1965 / Male

NSR/CONL

Report Confirmed by





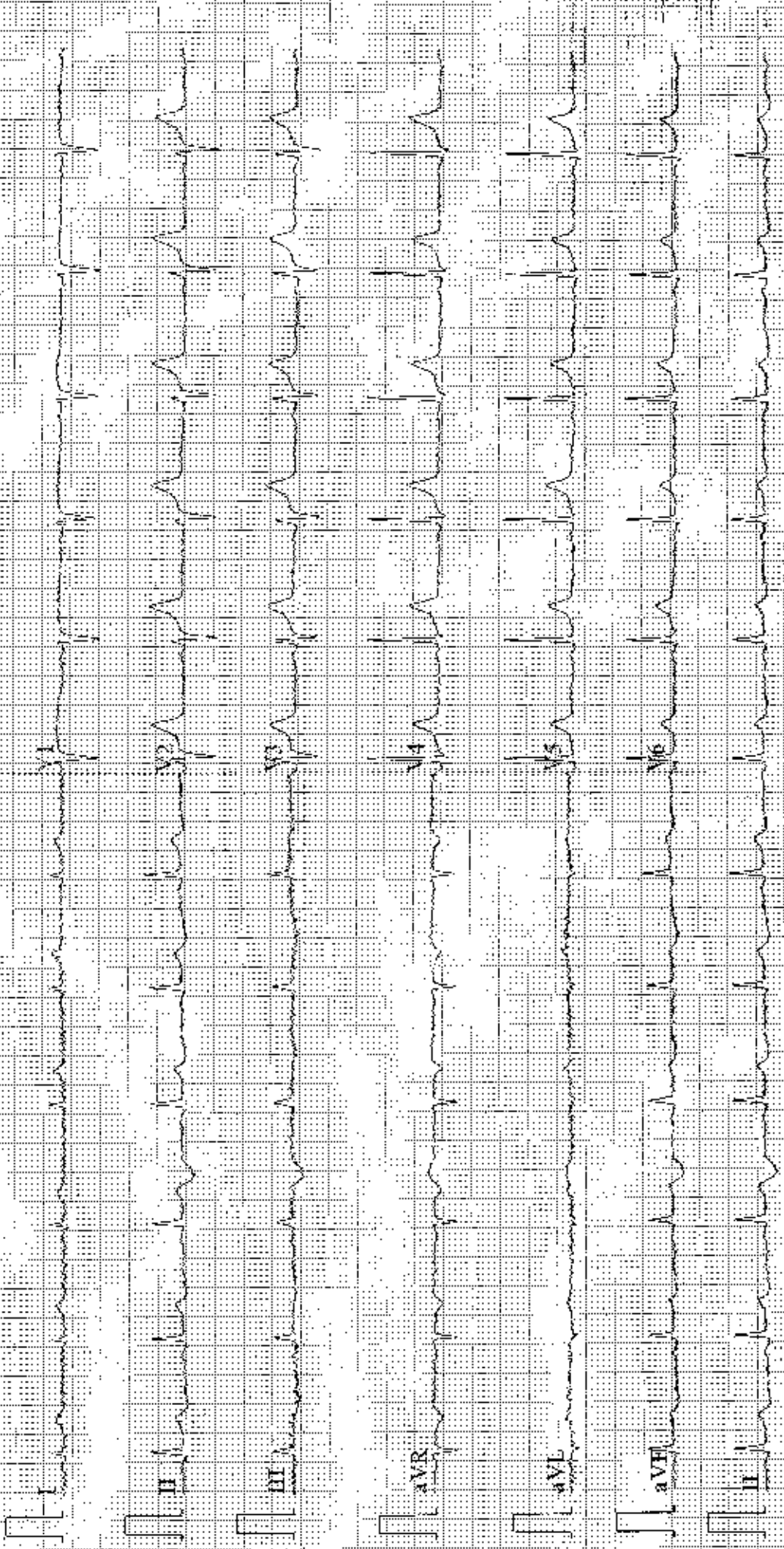

|                                      |                  |
|--------------------------------------|------------------|
| Patient's Name :SHAILESH BHARAMBHATT | Age, Sex :57Y/M  |
| Reg. No. (IP/OP):HC-380566           | Date :26/11/2022 |
| Referred By Dr. :CIMS                |                  |

**Plain Skiagram of Chest PA Standing View:**  
(Serial No-B-6750)

Both lung fields appear normal.

No evidence of pleural effusion or pneumothorax is seen on either side.

Mediastinal shadow appears normal.

Heart size and aorta appear normal.

Domes of diaphragm appear normal.

Degenerative changes are seen in visualized spine.

Kindly correlate clinically.

DR KIRTAN SHAH M.D. RADIOLOGIST  
DR DEEPA SHAH M.D., D.M.R.E. CONS. RADIOLOGIST  
DR UMA MEHTA D.M.R.D. F.R.C.R. CONS. RADIOLOGIST  
DR NIMISH SHARMA D.M.R.D. (D.N.B.) CONS. RADIOLOGIST  
DR RAVINA CHAUHAN M.D. RADIOLOGIST CONS. RADIOLOGIST  
DR YASH PATEL M.D., D.N.B. CONS. RADIOLOGIST  
DR SUNALI DESAI MD, DNB, DM, FRCR CONS. RADIOLOGIST NEURORADIOLOGIST

Note: This is only a radiological impression and not the final diagnosis. All diagnostic modalities have their own limitations. Therefore radiological modality report should be interpreted in correlation with clinical and pathological findings.

FOR RADIOLOGY REPORTS ONLY



Patient's Name : SHAILESH BHARAMBHATT  
Reg. No. (IP/OP): HC-380566  
Referred By Dr. : CIMS

Age, Sex : 57Y/M  
Date : 26/11/2022

**USG OF ABDOMEN & PELVIS**

**LIVER:** Liver is normal in size and shows presence of an echogenic rimmed hypoechoic lesion in right lobe segment VIII measuring 42x23mm ? atypical hemangioma. No evidence of any other focal SOL or dilatation of IHBR seen. Porta hepatis appear normal.

**GALLBLADDER:** Gallbladder is contracted.

**PANCREAS:** Visualised pancreas appeared normal in size and echotexture. No focal lesion, mass or pancreatitis.

**SPLEEN:** Spleen appears normal in size and echotexture.

**PARAAORTIC REGION:** Aorta grossly appeared normal. No paraaortic lymphnodes seen.

**KIDNEYS:** Both kidneys appear normal in size, shape and in position.

Right kidney shows presence of 7mm sized calculus in lower calyx and 6mm sized calculus in upper calyx.

Presence of focal intracortical echogenic lesion measuring 6x5mm noted in right kidney at mid pole.

Left kidney shows presence of 6mm sized two calculi in mid calyces.

Focal left upper pole scarring is noted.

No evidence of obstructive uropathy on either side.

Collecting system of both kidneys appeared normal.

Right kidney: 98x45mm. Left kidney: 90x41mm.

**URINARY BLADDER:** Bladder is partially filled and appeared normal. No calculus or mass lesion is seen.

**PROSTATE:** Prostate appears borderline enlarged.  
Size of prostate: 32x35x44mm. Volume: 26cc.

No evidence of free fluid or collection is seen in peritoneal spaces.  
Normal small bowel peristalsis noted.

**COMMENTS:** Appearance suggests

- > Focal lesion in right lobe of liver as described ? atypical hemangioma - further evaluation / follow up is suggested.
- > Bilateral non-obstructive renal calculi.
- > Left upper pole renal scarring.
- > Focal intracortical hyperechoic lesion at mid pole of right kidney.
- > Borderline prostatic enlargement.

Kindly correlate clinically.

DR KIRTAN SHAH M.D., D.M.R.E. CONS. RADIOLOGIST  
DR DEEPA SHAH M.D., D.M.R.E. CONS. RADIOLOGIST  
DR UMA MEHTA D.M.R.D., F.R.C.R. CONS. RADIOLOGIST  
DR NIMISH SHARMA D.M.R.D. (D.N.B.) CONS. RADIOLOGIST  
DR RAVINA CHAUHAN M.D., D.N.B. CONS. RADIOLOGIST  
DR YASH PATEL M.D., D.N.B. CONS. RADIOLOGIST  
DR SUNALI DESAI MD, DNB, DM, FRCR CONS. RADIOLOGIST NEURORADIOLOGIST

Note: This is only a radiological impression and not the final diagnosis. All diagnostic modalities have their own limitations. Therefore radiological modality report should be interpreted in correlation with clinical and pathological findings.



**CIMS Hospital Private Limited**

Plot No 67/i, Opp. Panchnamrut Bungalows, Near Shukan Mall, Off Science City Road, Sola, Ahmedabad - 380060, Gujarat  
☎ 1800 309 9999 CIN No. U8510GJ2001PTC033962

FOR RADIOLOGY REPORTS ONLY