Age / Gender: 30/Male
Patient ID: IKNP0039482122
Patient Name: ADITY KUMAR -PKG10000238

Date and Time: 9th Aug 21 2:07 PM



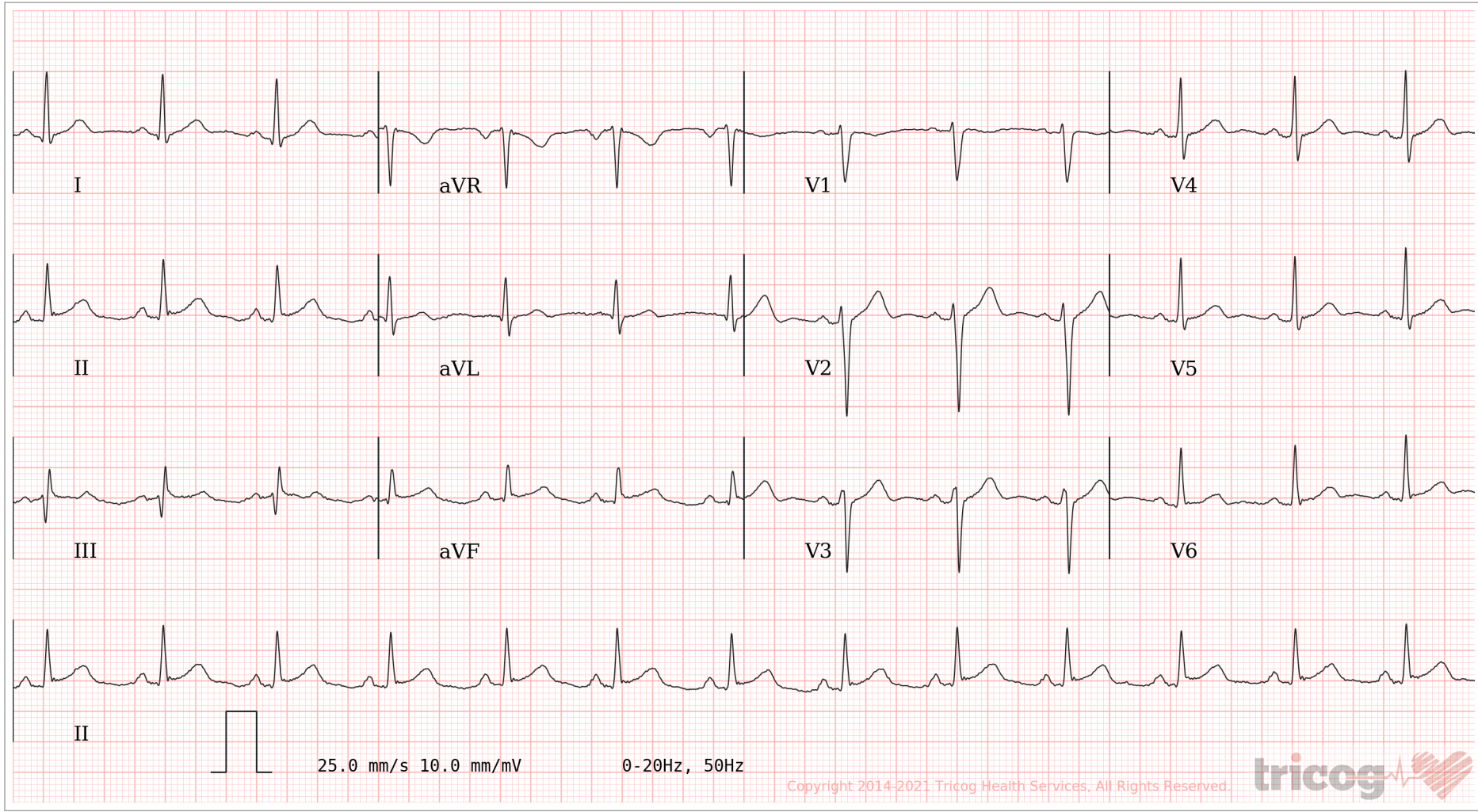

AR: 81 bpm VR: 81 bpm QRSD: 88 ms QT: 370 ms QTc: 429 ms PRI: 140 ms P-R-T: 47° 38° 43°

ECG Within Normal Limits: Sinus Rhythm, Normal Axis. Please correlate clinically.

AUTHORIZED BY	REPORTED BY
Dr. Charit MD, DM: Cardiology	Dr. Bharati R
63382	72470