



Aakriti Labs

3, Mahatma Gandhi Marg, Gandhi Nagar Mod,
Tonk Road, Jaipur (Raj.) Ph.: 0141-2710661
www.aakritilabs.com
CIN No. U85195RJ2004PTC019563



Name : Ms. MAMTA SAINI

Age/Gender: 27 Y/Female

Patient ID : 012303110097

BarcodeNo : 10079135

Referred By : Self

Registration No: 53769

Registered : 11/Mar/2023 10:42AM

Analysed : 13/Mar/2023 02:33PM

Reported : 13/Mar/2023 02:33PM

Panel : Medi Wheel (ArcoFemi
Healthcare Ltd)

DIGITAL X-RAY CHEST PA VIEW

Metallic artifacts are seen.

Soft tissue shadow and bony cages are normal.

Trachea is central.

Bilateral lung field and both CP angle are clear.

Domes of diaphragm are normally placed.


Transverse diameter of heart appears with normal limits.

IMPRESSION:- NO OBVIOUS ABNORMALITY DETECTED.

*** End Of Report ***

Page 1 of 1




Dr. Neera Mehta
M.B.B.S.,D.M.R.D.
RMCNO.005807/14853



Aakriti Labs

3, Mahatma Gandhi Marg, Gandhi Nagar Mod,
Tonk Road, Jaipur (Raj.) Ph.: 0141-2710661
www.aakritilabs.com
CIN No. U85195RJ2004PTC019563

NAME	MS. MAMTA SAINI	AGE	27 YRS	SEX	FEMALE
REF BY	MEDI WHEEL	DATE	11/03/2023	REG NO	

ECHOCARDIOGRAM REPORT

WINDOW- POOR/ADEQUATE/GOODVALVE

MITRAL	NORMAL	TRICUSPID	NORMAL
AORTIC	NORMAL	PULMONARY	NORMAL

2D/M-MOD

IVSD mm	10.1	IVSS mm	7.8	AORTA mm	19.3
LVID mm	37.2	LVIS mm	26.0	LA mm	21.3
LVPWD mm	9.8	LVPWS mm	9.5	EF%	60%

CHAMBERS

LA	NORMAL	RA	NORMAL
LV	NORMAL	RV	NORMAL
PERICARDIUM	NORMAL		

DOPPLER STUDY MITRAL

PEAK VELOCITY m/s E/A	0.99/0.44	PEAK GRADIANT MmHg	
MEAN VELOCITY m/s		MEAN GRADIANT MmHg	
MVA cm2 (PLANIMETERY)		MVA cm2 (PHT)	
MR			

AORTIC

PEAK VELOCITY m/s	1.75	PEAK GRADIANT MmHg	
MEAN VELOCITY m/s		MEAN GRADIANT MmHg	
AR			

TRICUSPID

PEAK VELOCITY m/s	0.73	PEAK GRADIANT MmHg	
MEAN VELOCITY m/s		MEAN GRADIANT MmHg	
TR		PASP mmHg	

PULMONARY

PEAK VELOCITY m/s	1.40	PEAK GRADIANT MmHg	
MEAN VELOCITY m/s		MEAN GRADIANT MmHg	
PR		RVEDP mmHg	

IMPRESSION

- NORMAL LV SYSTOLIC & DIASTOLIC FUNCTION
- NO RWMA LVEF 60%
- NORMAL RV FUNCTION
- NORMAL CHAMBER DIMENSIONS
- NORMAL VALVULAR ECHO
- INTACT IAS / IVS
- NO THROMBUS, NO VEGETATION, NORMAL PERICARDIUM.
- IVC NORMAL

CONCLUSION : FAIR LV FUNCTION.


Cardiologist

AAKRITI LABS PVT.LTD JAIPUR

48905 / MS MAMTA SAINI / 27 Yrs / F / Non Smoker

Heart Rate : 74 bpm / Tested On : 11-Mar-23 13:54:42 / HF 0.05 Hz - LF 100 Hz / Notch 50 Hz / Sn 1.00 Cm/mV / Sw 25 mm/s

/ Refd By: MEDICAL WHEEL

ECG



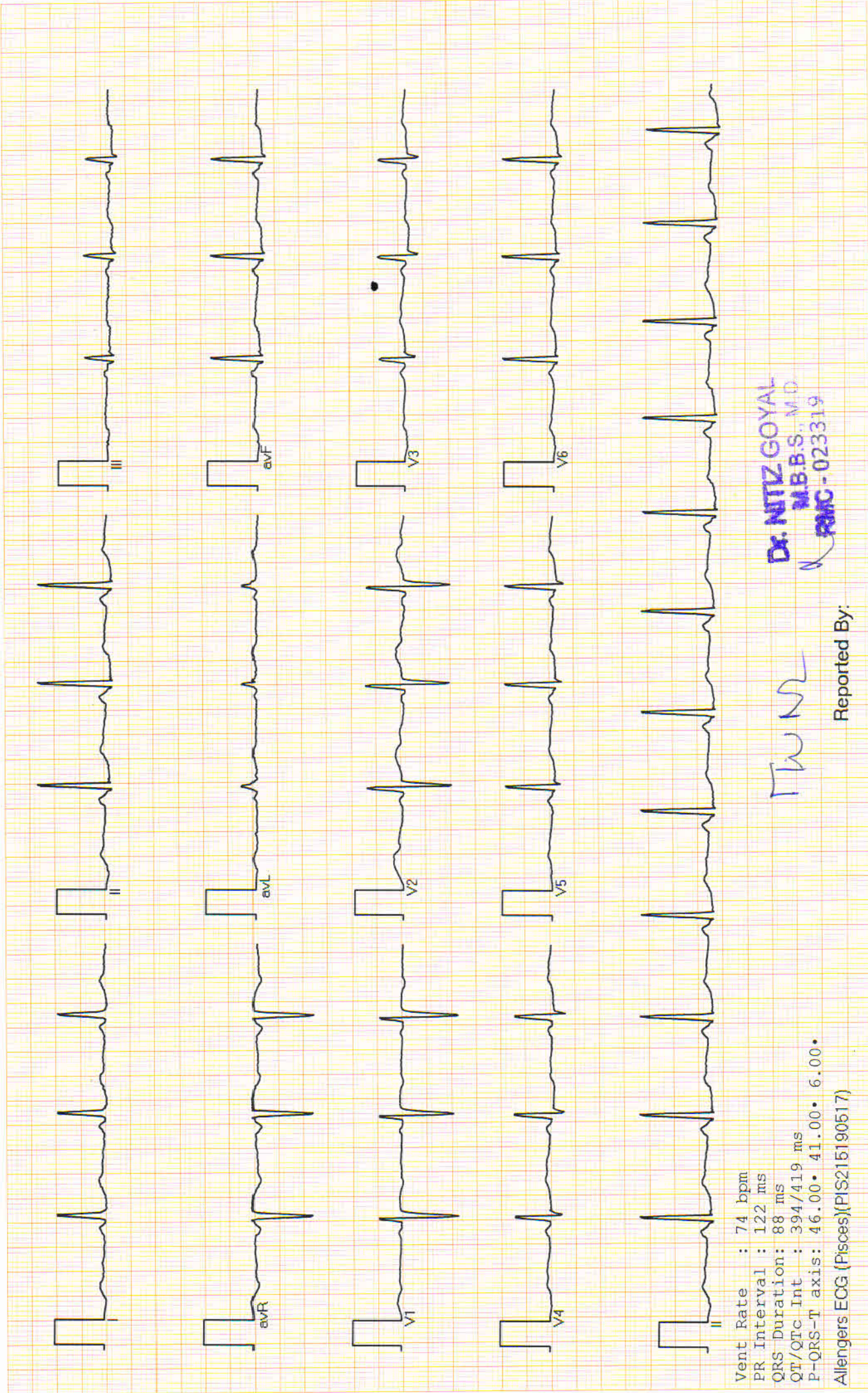

Vent Rate : 74 bpm
PR Interval : 122 ms
QRS Duration: 88 ms
QT/QTc Int : 394/419 ms
P-QRS-T axis: 46.00° 41.00° 6.00°

Allengers ECG (Piscas)(PIS215190517)

Dr. NITZ GOYAL
M.B.B.S., M.D.
FAC - 023319

TWNL

Reported By:



Aakriti Labs

3, Mahatma Gandhi Marg, Gandhi Nagar Mod,
Tonk Road, Jaipur (Raj.) Ph.: 0141-2710661
www.aakritilabs.com
CIN No. U85195RJ2004PTC019563



Name : **Ms. MAMTA SAINI**
Age/Gender: 27 Y/Female
Patient ID : 012303110097
BarcodeNo : 10079135
Referred By : Self

Registration No: 53769
Registered : 11/Mar/2023 10:42AM
Analysed : 11/Mar/2023 02:14PM
Reported : 11/Mar/2023 02:14PM
Panel : Medi Wheel (ArcoFemi
Healthcare Ltd)

USG: WHOLE ABDOMEN (Female)

LIVER : Is normal in size, shape and echogenecity.
The IHBR and hepatic radicals are not dilated.
No evidence of focal echopoor/echorich lesion seen.
Portal vein diameter and Common bile duct normal in size

GALL : Is normal in size, shape and echotexture. Walls are smooth and
BLADDER regular with normal thickness. There is no evidence of cholelithiasis.

PANCREAS: Is normal in size, shape and echotexture. Pancreatic duct is not dilated.
SPLEEN : Is normal in size, shape and echogenecity. Spleenic hilum is not dilated.

KIDNEYS : Bilateral Kidneys are normal in size, shape and echotexture,
corticomedullary differentiation is fair and ratio appears normal.
Pelvi calyceal system is normal. No evidence of hydronephrosis/ nephrolithiasis.

URINARY : Bladder is partially filled as patient not willing to hold urine.
BLADDER : Post void Vol: 45 ml

UTERUS : Uterus and ovaries could not be seen due to partially filled bladder.


SPECIFIC : No evidence of retroperitoneal mass or free fluid seen in peritoneal cavity.
NO evidence of lymphadenopathy or mass lesion in retroperitoneum.
Visualized bowel loop appear normal. Great vessels appear normal.

IMPRESSION: Ultra Sonography findings are suggestive of: **NORMAL STUDY.**

*** End Of Report ***

Page 1 of 1




Dr. Neera Mehta
M.B.B.S., D.M.R.D.
RMCNO.005807/14853