

Name : Ms. SANGEETA KARORIWAL175678 (30 /F)

Date : 14/04/2023

Address : BOB, AHMEDABAD, AHMEDABAD, GUJARAT, INDIA

Examined by : Dr .BHAWANA DAGA

UHID : AHCC.0000127982

Package : MEDIWHEEL-FULL BODY CHK-BELOW40-FEMALE

AHC No : AHCCA5063



CHIEF COMPLAINTS

For corporate health checkup
No specific complaints

PRESENT KNOWN ILLNESS

No history of - Diabetes mellitus,
Hypertension,
Dyslipidemia, Heart
disease, Stroke, Asthma,
COPD, Cancer, Impaired
Glycemia
Thyroid disease - hypothyroidism; Since -
7 YEARS; Medication -
regular



SYSTEMIC REVIEW

Cardiovascular system

Nil Significant

Present medications

TAB ELTROXIN 50MCG OD.; Compliance -
regular

Past medical history

Do you have any - No
allergies?
Covid 19 - Yes
Hospitalization for - No
Covid 19



Surgical history

Surgical history - Nil

Immunization history

- Covid Dose1,Covid Dose2



Personal history

Marital status - Married
Diet - Vegetarian

Alcohol - does not consume alcohol
Smoking - No
Chews tobacco - No
Physical activity - Moderate



Family history

Coronary artery - none
disease
Cancer - None

PHYSICAL EXAMINATION



General

General appearance - normal
Build - over weight
Height - 147
Weight - 65.8
BMI - 30.45
Pallor - No
Oedema - no



Cardiovascular system

Heart rate (Per minute) - 90
Rhythm - Regular
Systolic(mm of Hg) - 110
Diastolic(mm of Hg) - 72
Heart sounds - S1S2+

Respiratory system

Breath sounds - Normal vesicular breath
sounds



Abdomen

Organomegaly - No
Tenderness - No

Printed By : BHAWANA DAGA

Name : Ms. SANGEETA KARORIWAL175678
(30 /F)

UHID : AHCC.0000127982

Date : 14/04/2023

Package : MEDIWHEEL-FULL BODY CHK-BELOW40-FEMALE

AHC No : AHCCA5063

URINE FOR ROUTINE EXAMINATION

Test Name	Result	Unit	Level	Range
Specific Gravity	1.020			
Colour:	Pale-Yellow			
Transparency:	Clear			
pH	6			
Protein :	Nil			
Sugar:	Nil			
Blood:	Negative			
Ketone	Absent			
Bile Pigments:	Absent			
Urobilinogen	Normal	E.U./d L		
Nitrite	Negative			
Pus Cells	Occassional		0-5	
RBC	Nil	/hpf	0-5/hpf	
Epithelial Cells	Occassional			
Casts:	Absent			
Crystals:	Absent			

Eosinophils	01	%	●	01-06
Basophils	00	%	●	0-1
Platelet Count (Impedance)	493000 *	/cu mm	●	150000-450000
MPV (Calculated)	7.8	fl	●	7-11
RBC:	Hypochromic Microcytic RBCs			
RBC::	Anisocytosis (+)-Hypochromia (+)-Microcytes (+)			
ERYTHROCYTE SEDIMENTATION RATE (ESR) (Automated/ optic-electronic)	23 *	mm/1st hr	●	0-20

URINE GLUCOSE(POST PRANDIAL)

Test Name	Result	Unit	Level	Range
Urine Glucose (Post Prandial)	Nil			

BLOOD GROUPING AND TYPING (ABO and Rh)

Test Name	Result	Unit	Level	Range
BLOOD GROUP:	O Positive			

COMPLETE BLOOD COUNT WITH ESR

Test Name	Result	Unit	Level	Range
Hemoglobin (Photometric Measurement)	12	gm%	●	12-16
Packed cell volume(Calculated)	37.7	%	●	36-46
RBC COUNT (Impedance)	5.03	Million/ ul	●	3.8-5.2
MCV (From RBC Histogram)	74.9 *	fl	●	80-100
MCH(Calculated)	23.9 *	pg	●	27-32
MCHC(Calculated)	31.8	%	●	31-36
RDW(Calculated)	14.9 *	%	●	11.5-14.5
WBC Count (Impedance)	11100 *	/cu mm	●	4000-11000
Neutrophils	70	%	●	40-75
Lymphocytes	25	%	●	20-40
Monocytes	04	%	●	2-10

LFT (LIVER FUNCTION TEST)

Test Name	Result	Unit	Level	Range
ALT(SGPT) - SERUM / PLASMA	27	U/L	●	0-35
ALKALINE PHOSPHATASE - SERUM/PLASMA	130 *	U/L	●	Adult(Female): 35 - 104
AST (SGOT) - SERUM	23	U/L	●	>1 year Female :<32
Total Bilirubin	0.34	mg/dL	●	0.300-1.200
Direct Bilirubin	0.129	mg/dL	●	Upto 0.3 mg/dl

● Within Normal Range ● Borderline High/Low ● Out of Range

Name : Ms. SANGEETA KARORIWAL175678
(30 /F)

UHID : AHCC.0000127982

Date : 14/04/2023

Package : MEDIWHEEL-FULL BODY CHK-BELOW40-FEMALE

AHC No : AHCCA5063

Indirect Bilirubin 0.21 mg/dL ●
 1 Day ≤5.1 mg/dL
 2 Days ≤7.2 mg/dL
 3-5 Days ≤10.3 mg/dL
 6-7 Days ≤8.4 mg/dL
 8-9 Days ≤6.5 mg/dL
 10-11 Days ≤4.6 mg/dL
 12-13 Days ≤2.7 mg/dL
 14 Days - 9 Years 0.2-0.8 mg/dL
 10-19 Years 0.2-1.1 mg/dL
 ≥20 Years 0.2-1.2 mg/dL

Glucose - Plasma (Post Prandial) 131 mg/dL ● 70-140

GLYCOSYLATED HEMOGLOBIN (HBA1C) - WHOLE BLOOD

Test Name	Result	Unit	Level	Range
Glycosylated Hemoglobin (HbA1c)	6.0 *	%	●	Normal < 5.7
				%Increased risk for Diabetes 5.7 - 6.4%
				Diabetes ≥= 6.5%
				Monitoring criteria for Diabetes Mellitus <7.0 : Well Controlled Diabetes 7.1 – 8.0 : Unsatisfactory Control > 8.0 : Poor Control & Needs Immediate Treatment

CREATININE - SERUM / PLASMA

Test Name	Result	Unit	Level	Range
CREATININE - SERUM / PLASMA	0.57	mg/dL	●	Adult Female: 0.5 - 1.2

LFT (LIVER FUNCTION TEST)

Test Name	Result	Unit	Level	Range
GGTP: GAMMA GLUTAMYL TRANSPEPTIDASE - SERUM	27	U/L	●	Male : 10 - 71 Female : 6 - 42

Mean Blood Sugar 126

GLUCOSE - SERUM / PLASMA (FASTING)

Test Name	Result	Unit	Level	Range
Glucose - Plasma (Fasting)	87	mg/dL	●	70 - 100 : Normal 100 - 125 : Impaired Glucose Tolerance ≥= 126 : Diabetes Mellitus

LFT (LIVER FUNCTION TEST)

Test Name	Result	Unit	Level	Range
PROTEIN TOTAL - SERUM / PLASMA	6.56	g/dL	●	6.00-8.00
ALBUMIN - SERUM	3.81	g/dL	●	Adult(18 - 60 Yr): 3.5 - 5.2
Globulin-Serum/Plasma	2.8		●	2.20-4.20
A/G ratio	1.4		●	1.00-2.00

THYROID PROFILE (T3,T4 AND TSH)

Test Name	Result	Unit	Level	Range
TOTAL T3: TRI IODOTHYRONINE - SERUM	1.12	ng/mL	●	0.8 - 2.0

● Within Normal Range ● Borderline High/Low ● Out of Range

Name : Ms. SANGEETA KARORIWAL175678
(30 /F)

UHID : AHCC.0000127982

Date : 14/04/2023

Package : MEDIWHEEL-FULL BODY CHK-BELOW40-FEMALE

AHC No : AHCCA5063

TOTAL T4: THYROXINE - SERUM	10.72 *	ug/dL	●	5.1 - 14.1	LDL Cholesterol (Direct LDL)	122	mg/dL	●	100 : Optimal 100-129 : Near Optimal 130-159 : Borderline High 160-189 : High ≥190 : Very High
TSH: THYROID STIMULATING HORMONE - SERUM	2.37	μIU/mL	●	14-120 years : 0.27 - 4.20					

URIC ACID - SERUM

Test Name	Result	Unit	Level	Range	VLDL CHOLESTEROL	23	●	< 40 mg/dl
URIC ACID - SERUM	4.5	mg/dL	●	Male : 3.4-7.0 Female : 2.4-5.7	C/H RATIO	4.3	●	0-4.5

BUN (BLOOD UREA NITROGEN)

Test Name	Result	Unit	Level	Range
BUN (BLOOD UREA NITROGEN)	9	mg/dL	●	6-20
UREA - SERUM / PLASMA	20	mg/dL	●	15 - 50

USG WHOLE ABDOMEN

LIPID PROFILE - SERUM

Test Name	Result	Unit	Level	Range
Total Cholesterol	184	mg/dl	●	0 - 200 : Desirable 200 - 240 : Borderline High 240 - 280 : High > 280 : Very High
Triglycerides - Serum	113	mg/dL	●	0-150
HDL CHOLESTEROL - SERUM / PLASMA (Direct Enzymatic Colorimetric)	43 *	mg/dL	●	< 40 : Major risk factor for heart disease 40 - 59 : The higher The better. ≥60 : Considered protective against heart disease

● Within Normal Range ● Borderline High/Low ● Out of Range

Name : Ms. SANGEETA KARORIWAL175678
(30 /F)

UHID : AHCC.0000127982

Date : 14/04/2023

Package : MEDIWHEEL-FULL BODY CHK-BELOW40-FEMALE

AHC No : AHCCA5063

Liver appears normal in size and shows grade I fatty echotexture. No evidence of focal or diffuse pathology seen. Intra and extra hepatic biliary radicles are not dilated. Portal vein is normal in caliber. Intrahepatic portal radicles appear normal.

Gall bladder appears normal with no evidence of calculus. Wall thickness appears normal. No evidence of pericholecystic collection. Visualized pancreas appear normal in size and echotexture. No focal lesions identified. Visualize pancreatic duct appears normal in caliber. Spleen is normal in size and shows uniform echotexture.

Both kidneys are normal in size and show normal echopattern with good corticomedullary differentiation. Cortical outlines appear smooth. No evidence of calculi. Pelvicalyceal system on both sides appear normal.

No evidence of ascites or significant lymphadenopathy. Visualized bowel loops appear normal and shows normal peristalsis.

Urinary bladder is normal in contour and outline. Wall thickness appears normal. No evidence of any intraluminal pathology seen.

On transabdominal scan;
ET measures 9 mm.

Uterus is anteverted and appears normal in size and echotexture. No focal lesion noted. Myometrial and endometrial echotexture appears normal.

Both ovaries show multiple small follicles. No definite evidence of adnexal/pelvic mass is seen. Minimal free fluid seen in pelvis.

IMPRESSION :
Grade I fatty liver

X-RAY CHEST PA

NORMAL STUDY.

INVESTIGATIONS NOT DONE / NOT YET REPORTED / NOT PART OF PACKAGE(LAB,RADIOLOGY & CARDIOLOGY)

Haematology

URINE GLUCOSE(FASTING)

STOOL ROUTINE

Histopathology

CONVENTIONAL PAP SMEAR /CERVICAL SMEAR

CARDIOLOGY

ECHO/TMT

ECG



Within Normal Range



Borderline High/Low



Out of Range

Name : Ms. SANGEETA KARORIWAL175678
(30 /F)


UHID : AHCC.0000127982

Date : 14/04/2023

Package : MEDIWHEEL-FULL BODY CHK-BELOW40-FEMALE


AHC No : AHCCA5063

Executive Summary


 ALL PHYSICAL FINDINGS ARE WNL.
HYPOTHYROID.
GRADE 1 FATTY LIVER

Wellness Prescription

Advice On Diet :-

 LOW CARB DIET.
LOW FAT DIET.

Advice On Physical Activity :-

 REGULAR EXERCISE.

Medications

TAB ELTROXIN 50MCG OD.

Printed By : BHAWANA DAGA



Note :- The Health Check-up examinations and routine investigations have certain limitations and may not be able to detect all the diseases. Any new or persisting symptoms should be brought to the attention of the Consulting Physician. Additional tests, consultations and follow up may be required in some cases.

Name : Ms. SANGEETA KARORIWAL175678
(30 /F)

UHID : AHCC.0000127982

Date : 14/04/2023

Package : MEDIWHEEL-FULL BODY CHK-BELOW40-FEMALE

AHC No : AHCCA5063

Medications

TAB ELTROXIN 50MCG OD.





Organization is Accredited
by Joint Commission International



DEPARTMENT OF HAEMATOLOGY

--

Name : Ms. SANGEETA KARORIWAL175678
 UHID : AHCC.0000127982 / AHCCAH5063
 SIN \LRN : 3914485 \ 1674003
 Specimen : Whole Blood (EDTA)
 Ref Doctor : DR. MHC

Age : 30Yr 5Mth 6Days Gender : Female
 W/BNo/RefNo : AHC



Collected on : 14-APR-2023 08:53:00 AM Received on : 14-APR-2023 09:24:13 AM Reported on : 14-APR-2023 10:31:18 AM

MEDIWHEEL-FULL BODY CHK-BELOW40-FEMALE

TEST NAME	RESULT	BIOLOGICAL REFERENCE INTERVALS	UNITS
COMPLETE BLOOD COUNT WITH ESR			
Hemoglobin (Photometric Measurement)	12	12 - 16	gm%
Packed cell volume(Calculated)	37.7	36 - 46	%
RBC COUNT (Impedance)	5.03	3.8 - 5.2	Million/ul
MCV (From RBC Histogram)	74.9 *	80 - 100	fl
MCH(Calculated)	23.9 *	27 - 32	pg
MCHC(Calculated)	31.8	31 - 36	%
RDW(Calculated)	14.9 *	11.5 - 14.5	%
WBC Count (Impedance)	11100 *	4000 - 11000	/cu mm
Differential Count (VCS Technology and Microscopy)			
Neutrophils	70	40 - 75	%
Lymphocytes	25	20 - 40	%
Monocytes	04	2 - 10	%
Eosinophils	01	01 - 06	%
Basophils	00	0 - 1	%
Platelet Count (Impedance)	493000 *	150000 - 450000	/cu mm
MPV (Calculated)	7.8	7 - 11	fl
PERIPHERAL SMEAR(Microscopy)			
RBC:	Hypochromic Microcytic RBCs		
RBC::	Anisocytosis (+),Hypochromia (+),Microcytes (+)		
ERYTHROCYTE SEDIMENTATION RATE (ESR) (Automated/ optic-electronic)	23 *	0 - 20	mm/1st hr

For Enquiry/Appointments Contact : +91 76988 15003 / +91 79 66701880

Apollo Hospitals International Limited
 Plot No.-1A, Bhat, GIDC, Gandhinagar, Gujarat - 382428, India.
 Phone : +91 79 66701800 | Fax No. : +91 79 66701843
 E-mail : info@apolloahd.com | www.ahmedabad.apollohospitals.com

Apollo Hospitals - City Centre (NON NABH-JCI)
 1, TulsiBaag Society, Nr. Parimal Garden, Ahmedabad.
 Phone : +91 79 66305800 / 01 or +91 76988 15148
 E-mail : infoahcc@apolloahd.com

Regd. Office
 19, Bishop Gardens, R.A. Puram, Chennai - 600 028
 CIN No. : U65110TN1997PLC039016 | GSTIn : 24AABCA4150H225
 For online appointment : www.askapollo.com



For online appointment : www.askapollo.com
 Keep the records carefully and bring them along during your next visit to our Hospital

The Emergency Specialist
 Saving time. Saving lives.



Organization is Accredited
by Joint Commission International

DEPARTMENT OF HAEMATOLOGY

--

Name : Ms. SANGEETA KARORIWAL175678
 UHID : AHCC.0000127982 / AHCCAH5063
 SIN \LRN : 3914485 \ 1674003
 Specimen : Whole Blood (EDTA)
 Ref Doctor : DR. MHC

Age : 30Yr 5Mth 6Days Gender : Female
 W/BN/RefNo : AHC



Collected on : 14-APR-2023 08:53:00 AM Received on : 14-APR-2023 09:24:13 AM Reported on : 14-APR-2023 10:31:18 AM

Comments : 14/04/2023

Report Status:Final

* END OF REPORT *

CHECKED BY : 1010616
 717880



Printed On : 14-APR-2023 05:47:38 PM

Dr.HARDIK KOSHTI
 MD PATHOLOGY,
 CONSULTANT





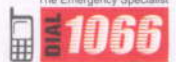

Organization is Accredited
by Joint Commission International



DEPARTMENT OF BIOCHEMISTRY AND IMMUNOLOGY

Name : Ms. SANGEETA KARORIWAL175678
 UHID : AHCC.0000127982 / AHCCA5063
 SIN \ LRN : 3914478 \ 3914479 \ 3914481 \ 3914483 \ 1674003
 Specimen : Plasma
 Ref Doctor : DR. MHC
 Age : 30Yr 5Mth 6Days Gender : Female
 W/BNo/RefNo : AHC



Collected on : 14-APR-2023 08:53:00 AM Received on : 14-APR-2023 09:27:45 AM Reported on : 14-APR-2023 11:28:29 AM

MEDIWHEEL-FULL BODY CHK-BELOW40-FEMALE

TEST NAME	RESULT	BIOLOGICAL REFERENCE INTERVALS	UNITS
GLUCOSE - SERUM / PLASMA (FASTING) (Hexokinase)	87	70 - 100 : Normal 100 - 125 : Impaired Glucose Tolerance ≥ 126 : Diabetes Mellitus	mg/dL
GLYCOSYLATED HEMOGLOBIN (HBA1C) - WHOLE BLOOD (Immunoturbidimetric)	6.0 *	Normal < 5.7% Increased risk for Diabetes 5.7 - 6.4% Diabetes ≥ 6.5% Monitoring criteria for Diabetes Mellitus <7.0 : Well Controlled Diabetes 7.1 – 8.0 : Unsatisfactory Control > 8.0 : Poor Control & Needs Immediate Treatment	%
Mean Blood Sugar	126		
ALT(SGPT) - SERUM / PLASMA (UV without P5P)	27	Adult Female : <34	U/L
ALKALINE PHOSPHATASE - SERUM/PLASMA (PNP AMP BUFFER)	130 *	Adult(Female): 35 - 104	U/L

For Enquiry/Appointments Contact +91 76988 15003 / +91 79 66701880

Apollo Hospitals International Limited
 Plot No.-1A, Bhat, GIDC, Gandhinagar, Gujarat - 382428, India.
 Phone : +91 79 66701800 | Fax No. : +91 79 66701843
 E-mail : info@apolloahd.com | www.ahmedabad.apollohospitals.com

Apollo Hospitals - City Centre (NON NABH-JCI)
 1, TulsiBaag Society, Nr. Parimal Garden, Ahmedabad.
 Phone : +91 79 66305800 / 01 or +91 76988 15148
 E-mail : infoahcc@apolloahd.com

Regd. Office
 19, Bishop Gardens, R.A. Puram, Chennai - 600 028
 CIN No. : U85110TN1997PLC039016 | GSTIn : 24AABCA4150H225
 For online appointment : www.askapollo.com

The Emergency Specialist



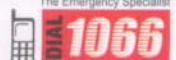

Saving time. Saving lives.



Organization is Accredited
by Joint Commission International



DEPARTMENT OF BIOCHEMISTRY AND IMMUNOLOGY

Name : Ms. SANGEETA KARORI WAL175678 Age : 30Yr 5Mth 6Days Gender : Female
 UHID : AHCC.0000127982 / AHCCA5063 W/BNo/RefNo : AHC
 SIN \ LRN : 3914478 \ 3914479 \ 3914481 \ 3914483 \
 Specimen : 1674003 Plasma
 Ref Doctor : DR. MHC



Collected on : 14-APR-2023 08:53:00 AM Received on : 14-APR-2023 09:27:45 AM Reported on : 14-APR-2023 11:28:29 AM

AST (SGOT) - SERUM (UV without P5P)	23	>1 year Female : <32	U/L
BILIRUBIN (DIRECT/INDIRECT/TOTAL) - SERUM (Diazotization)			
Bilirubin Total	0.34	0-1 days : 0 - 6mg/dl 1-2 days : 0 - 8mg/dl 2-5 days : 0 - 12mg/dl 5days - 4 months : 0.3 - 1.2mg/dl >4 months : 0.3-1.2 mg/dl	mg/dL
Direct Bilirubin	0.129	Upto 0.3 mg/dl	mg/dL
Indirect Bilirubin	0.21	1 Day ≤5.1 mg/dL 2 Days ≤7.2 mg/dL 3-5 Days ≤10.3 mg/dL 6-7 Days ≤8.4 mg/dL 8-9 Days ≤6.5 mg/dL 10-11 Days ≤4.6 mg/dL 12-13 Days ≤2.7 mg/dL 14 Days - 9 Years 0.2-0.8 mg/dL 10-19 Years 0.2-1.1 mg/dL ≥20 Years 0.2-1.2 mg/dL	mg/dL
CREATININE - SERUM / PLASMA (Alkaline picrate - kinetic rate blanked)	0.57	Adult Female: 0.5 - 1.2	mg/dL
GGTP: GAMMA GLUTAMYL TRANSPEPTIDASE - SERUM (IFCC)	27	Male : 10 - 71 Female : 6 - 42	U/L





Organization is Accredited
by Joint Commission International



DEPARTMENT OF BIOCHEMISTRY AND IMMUNOLOGY

Name : Ms. SANGEETA KARORIWAL175678
 UHID : AHCC.0000127982 / AHCCA5063
 SIN \ LRN : 3914478 \ 3914479 \ 3914481 \ 3914483 \
 Specimen : Plasma
 Ref Doctor : DR. MHC

Age : 30Yr 5Mth 6Days Gender : Female
 W/BNo/RefNo : AHC



Collected on : 14-APR-2023 08:53:00 AM Received on : 14-APR-2023 09:27:45 AM Reported on : 14-APR-2023 11:28:29 AM

PROTEIN TOTAL - SERUM / PLASMA (Biuret)	6.56	>2 Year: 6.0 - 8.0	g/dL
ALBUMIN - SERUM	3.81	Adult(18 - 60 Yr): 3.5 - 5.2	g/dL
Globulin-Serum/Plasma	2.8	2.2 - 4.2	g/dL
A/G ratio	1.4	1.00 - 2.00	
TOTAL T3: TRI IODOTHYRONINE - SERUM (Electrochemiluminescence:ECLIA)	1.12	0.8 - 2.0	ng/mL
TOTAL T4: THYROXINE - SERUM (Electrochemiluminescence:ECLIA)	10.72 *	5.1 - 14.1	ug/dL
TSH: THYROID STIMULATING HORMONE - SERUM (Electrochemiluminescence:ECLIA)	2.37	14-120 years : 0.27 - 4.20	μIU/mL
URIC ACID - SERUM (Uricase, colorimetric)	4.5	Male : 3.4-7.0 Female : 2.4-5.7	mg/dL
BUN (BLOOD UREA NITROGEN) (Histology)	9	Adult : 6 - 20	mg/dL
UREA - SERUM / PLASMA	20	15 - 50	mg/dL



Organization is Accredited
by Joint Commission International



DEPARTMENT OF BIOCHEMISTRY AND IMMUNOLOGY

--

Name : Ms. SANGEETA KARORIWAL175678 Age : 30Yr 5Mth 6Days Gender : Female
 UHID : AHCC.0000127982 / AHCCA5063 W/BNo/RefNo : AHC
 SIN \ LRN : 3914478 \ 3914479 \ 3914481 \ 3914483 \
 Specimen : Plasma
 Ref Doctor : DR. MHC



Collected on : 14-APR-2023 08:53:00 AM Received on : 14-APR-2023 09:27:45 AM Reported on : 14-APR-2023 11:28:29 AM

LIPID PROFILE - SERUM

TOTAL CHOLESTEROL (CHOD POD)	184	0 - 200 : Desirable 200 - 240 : Borderline High 240 - 280 : High > 280 : Very High	mg/dl
TRIGLYCERIDES - SERUM (Enzymatic Endpoint)	113	Normal: <150 High: 150 - 199 Hypertriglyceridemic: 200 - 499 Very High: >=500	mg/dL
HDL CHOLESTEROL - SERUM / PLASMA (Direct Enzymatic Colorimetric)	43 *	< 40 : Major risk factor for heart disease 40 - 59 : The higher The better. >=60 : Considered protective against heart disease	mg/dL
LDL CHOLESTEROL - SERUM / PLASMA (Direct LDL)	122	< 100 : Optimal 100-129 : Near Optimal 130-159 : Borderline High 160-189 : High >=190 : Very High	mg/dL
VLDL CHOLESTEROL (Calculated)	23	< 40 mg/dl	
C/H RATIO (Calculated)	4.3	< 4.5	
GLUCOSE - SERUM / PLASMA (POST PRANDIAL) - PPBS (Hexokinase)			
GLUCOSE - SERUM / PLASMA (POST PRANDIAL)	131	70 - 140	mg/dL

For Enquiry/Appointments Contact +91 76988 15003 / +91 79 66701880.

Apollo Hospitals International Limited
 Plot No. -1A, Bhat, GIDC, Gandhinagar, Gujarat - 382428, India.
 Phone : +91 79 66701800 | Fax No. : +91 79 66701843
 E-mail : info@apolloahd.com | www.ahmedabad.apollohospitals.com

Apollo Hospitals - City Centre (NON NABH-JCI)
 1, Tulsibaug Society, Nr. Parimal Garden, Ahmedabad.
 Phone : +91 79 66305800 / 01 or +91 76988 15148
 E-mail : infoahcc@apolloahd.com

Regd. Office
 19, Bishop Gardens, R.A. Puram, Chennai - 600 028
 CIN No. : U85110TN1997PLC039016 | GSTIn : 24AABCA4150H225
 For online appointment : www.askapollo.com






Organization is Accredited
by Joint Commission International



DEPARTMENT OF BIOCHEMISTRY AND IMMUNOLOGY

Name : Ms. SANGEETA KARORIWAL175678
 UHID : AHCC.0000127982 / AHCCA5063
 SIN \ LRN : 3914478 \ 3914479 \ 3914481 \ 3914483 \
 Specimen : 1674003 Plasma
 Ref Doctor : DR. MHC

Age : 30Yr 5Mth 6Days Gender : Female
 W/BNo/RefNo : AHC



Collected on : 14-APR-2023 08:53:00 AM Received on : 14-APR-2023 09:27:45 AM Reported on : 14-APR-2023 11:28:29 AM

14/04/2023

Report Status:Final

* END OF REPORT *

CHECKED BY 1010616
717880

Printed On : 14-APR-2023 05:47:52 PM

Dr.HARDIK KOSHTI
MD PATHOLOGY,
CONSULTANT

For Enquiry/Appointments Contact +91 76988 15003 / +91 79 66701880.

Apollo Hospitals International Limited
Plot No.-1A, Bhat, GIDC, Gandhinagar, Gujarat - 382428, India.
Phone : +91 79 66701800 | Fax No. : +91 79 66701843
E-mail : info@apolloahd.com | www.ahmedabad.apollohospitals.com

Apollo Hospitals - City Centre (NON NABH-JCI)
1, Tulsibaug Society, Nr. Parimal Garden, Ahmedabad.
Phone : +91 79 66305800 / 01 or +91 76988 15148
E-mail : infoahcc@apolloahd.com

Regd. Office
19, Bishop Gardens, R.A. Puram, Chennai - 600 028
CIN No. : U85110TN1997PLC039016 | GSTIN : 24AAABCA4150H225
For online appointment : www.askapollo.com



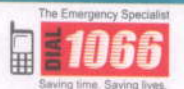

For online appointment : www.askapollo.com
Keep the records carefully and bring them along during your next visit to our Hospital

Saving time. Saving lives.



Organization is Accredited
by Joint Commission International



DEPARTMENT OF CLINICAL PATHOLOGY

Name : Ms. SANGEETA KARORIWAL175678
UHID : AHCC.0000127982 / AHCCAH5063
SIN \LRN : 3914476 \ 1674003
Specimen : Urine
Ref Doctor : DR. MHC

Age : 30Yr 5Mth 6Days Gender : Female
W/BNo/RefNo : AHC



Collected on : 14-APR-2023 08:53:00 AM Received on : 14-APR-2023 09:28:33 AM Reported on : 14-APR-2023 02:22:03 PM

MEDIWHEEL-FULL BODY CHK-BELOW40-FEMALE

TEST NAME **RESULT**

URINE GLUCOSE(POST PRANDIAL)
\$ URINE GLUCOSE(POST PRANDIAL) Nll

*14/04/2023
Report Status:Final

* END OF REPORT *

CHECKED BY : 1060162
717880



Printed On : 14-APR-2023 05:48:11 PM

Dr.HARDIK KOSHTI
MD PATHOLOGY,
CONSULTANT

For Enquiry/Appointments Contact +91 76988 15003 / +91 79 66701880.

Apollo Hospitals International Limited
Plot No.-1A, Bhat, GIDC, Gandhinagar, Gujarat - 382428, India.
Phone : +91 79 66701800 | Fax No. : +91 79 66701843
E-mail : info@apolloahd.com | www.ahmedabad.apollohospitals.com

Apollo Hospitals - City Centre (NON NABH-JCI)
1, Tulsibaug Society, Nr. Parimal Garden, Ahmedabad.
Phone : +91 79 66305800 / 01 or +91 76988 15148
E-mail : infoahcc@apolloahd.com

Regd. Office
19, Bishop Gardens, R.A. Puram, Chennai - 600 028
CIN No. : U85110TN1997PLC039016 | GSTin : 24AAABCA4150H2Z5
For online appointment : www.askapollo.com



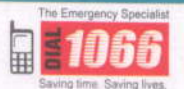

For online appointment : www.askapollo.com
Keep the records carefully and bring them along during your next visit to our Hospital

Saving time. Saving lives.



Organization is Accredited
by Joint Commission International



DEPARTMENT OF CLINICAL PATHOLOGY

Name : Ms. SANGEETA KARORIWAL175678
 UHID : AHCC.0000127982 / AHCCAH5063
 SIN \LRN : 3914482 \ 1674003
 Specimen : Urine
 Ref Doctor : DR. MHC

Age : 30Yr 5Mth 6Days Gender : Female
 W/BNo/RefNo : AHC



Collected on : 14-APR-2023 08:53:00 AM Received on : 14-APR-2023 09:28:33 AM Reported on : 14-APR-2023 12:41:30 PM

MEDIWHEEL-FULL BODY CHK-BELOW40-FEMALE

TEST NAME	RESULT	BIOLOGICAL REFERENCE INTERVALS	UNITS
URINE FOR ROUTINE EXAMINATION : (Solubility Method)			
PHYSICAL EXAMINATION			
Specific Gravity	1.020		
Colour:	Pale-Yellow		
Transparency:	Clear		
CHEMICAL EXAMINATION			
pH	6		
Protein :	Nil		
Sugar:	Nil		
Blood:	Negative		
Ketone	Absent		
Bile Pigments:	Absent		
Urobilinogen	Normal		
Nitrite	Negative		E.U./dL
Cells:			
Pus Cells	Occassional	0-5/hpf	
RBC	Nil	0-5/hpf	
Epithelial Cells	Occassional		/hpf
Casts:	Absent		
Crystals:	Absent		

For Enquiry/Appointments Contact +91 76988 15003 / +91 79 66701880

Apollo Hospitals International Limited
 Plot No.-1A, Bhat, GIDC, Gandhinagar, Gujarat - 382428, India.
 Phone : +91 79 66701800 | Fax No. : +91 79 66701843
 E-mail : info@apolloahd.com | www.ahmedabad.apollohospitals.com

Apollo Hospitals - City Centre (NON NABH-IC)
 1, Tulsibaug Society, Nr. Parimal Garden, Ahmedabad.
 Phone : +91 79 66305800 / 01 or +91 76988 15148
 E-mail : infoahcc@apolloahd.com

Regd. Office
 19, Bishop Gardens, R.A. Puram, Chennai - 600 028
 CIN No. : U85110TN1997PLC039016 | GSTIn : 24AABCA4150H2Z5
 For online appointment : www.askapollo.com



For online appointment : www.askapollo.com
 Keep the records carefully and bring them along during your next visit to our Hospital

The Emergency Specialist
 Saving time. Saving lives.



Organization is Accredited
by Joint Commission International



DEPARTMENT OF CLINICAL PATHOLOGY

Name : Ms. SANGEETA KARORIWAL175678
UHID : AHCC.0000127982 / AHCCAH5063
SIN \LRN : 3914482 \ 1674003
Specimen : Urine
Ref Doctor : DR. MHC

Age : 30Yr 5Mth 6Days Gender : Female
W/BNo/RefNo : AHC



Collected on : 14-APR-2023 08:53:00 AM Received on : 14-APR-2023 09:28:33 AM Reported on : 14-APR-2023 12:41:30 PM

14/04/2023

Report Status:Final

* END OF REPORT *

CHECKED BY : 1060162
717880



Printed On : 14-APR-2023 05:48:26 PM

Dr.HARDIK KOSHTI
MD PATHOLOGY,
CONSULTANT



Organization is Accredited
by Joint Commission International



DEPARTMENT OF BLOOD BANK

Name : Ms. SANGEETA KARORIWAL175678
UHID : AHCC.0000127982 / AHCCAH5063
SIN \LRN : 3914484 \ 1674003
Specimen : Blood
Ref Doctor : DR. BHAWANA DAGA

Age : 30Yr 5Mth 6Days Gender : Female
W/BNo/RefNo : AHC



Collected on : 14-APR-2023 08:53:00 AM Received on : 14-APR-2023 03:49:55 PM Reported on : 14-APR-2023 05:32:16 PM

MEDIWHEEL-FULL BODY CHK-BELOW40-FEMALE

TEST NAME **RESULT**

BLOOD GROUPING AND TYPING (ABO and Rh)
BLOOD GROUP: O Positive
Report Status:Final

* END OF REPORT *

CHECKED BY : 1012969
717844

Printed On : 15-APR-2023 12:58:26 PM



Dr.SANJAY GUPTA
MBBS, DIHBT,
CONSULTANT, BLOOD BANK

For Enquiry/Appointments Contact +91 76988 15003 / +91 79 66701880

Apollo Hospitals International Limited
Plot No.-1A, Bhat, GIDC, Gandhinagar, Gujarat - 382428, India.
Phone : +91 79 66701800 | Fax No. : +91 79 66701843
E-mail : info@apolloahd.com | www.ahmedabad.apollohospitals.com

Apollo Hospitals - City Centre (NON NABH-JCI)
1, Tulsibaug Society, Nr. Parimal Garden, Ahmedabad.
Phone : +91 79 66305800 / 01 or +91 76988 15148
E-mail : infoahcc@apolloahd.com

Regd. Office
19, Bishop Gardens, R.A. Puram, Chennai - 600 028
CIN No. : U85110TN1997PLC039016 | GSTin : 24AABCA4150H225
For online appointment : www.askapollo.com

The Emergency Specialist



Saving time. Saving lives.

For online appointment : www.askapollo.com
Keep the records carefully and bring them along during your next visit to our Hospital

EYE CHECK UP

NAME *ms Sangeeta Kasariwal*

Date *14/10/23*
30/F

VA *6/6*
6/6

BCVA(Distance & Near)

RE *-3.500 6/6*
LE *-3.50 6/6*

Colour Vision *Normal*

Advice:

Anterior Segment

Fundus

Advice:



Diagnosis

Checked By



ELECTROCARDIOGRAM REPORT

AHCC.0000127982
 MS. SANGEETA KARORIWA
 175678
 Age: 30Year(s) Year(s)/Female
 14 Apr 2023 8:23:40 AM



Name: _____ Age/Sex: _____ Date: _____
 Ref. By: _____ ECG No.: _____ UHID/IP: _____

Referral Diagnosis:

Atria - Rate:

Rhythm:

Axis:

PR Interval:

P Wave:

Voltage:

Q Wave:

S-T Changes:

Final Impression:

Reported By:

Ventricular Rate:

QRS:

QTc:

	V _{4R}	V ₁	V ₂	V ₅	V ₆
R/S					

NSP/wm



*Caution: Please get the ECG photocopied for future reference.

Copy ID:

Name:

Birth date:

years

1100 Sinus rhythm

4068 Nonspecific Twave abnormality [flat T or negative T (aVF, V3, V4)]

Sex: cm kg

mmHg

Medication:

Symptoms:

History:

Vent. rate

PR int

QRS dur

QT/QTc(E) int

P/QRS/T axis

RV5/SV1 amp

RV5+SV1 amp

88 bpm

136 ms

78 ms

358/ 403 ms

44/ 65/ 17 °

1.28/ 0.47 mV

1.75 mV

AHCC.0000127982
MS. SANGEETA KARORIWA
175678
Age: 30Year(s) Year(s)/Female
14 Apr 2023 8:23:41 AM



Unconfirmed Report
Reviewed by:

10 mm/mV

10 mm/mV

Filter: H50 D 35 Hz 10 mm/mV

10 mm/mV 25 mm/s





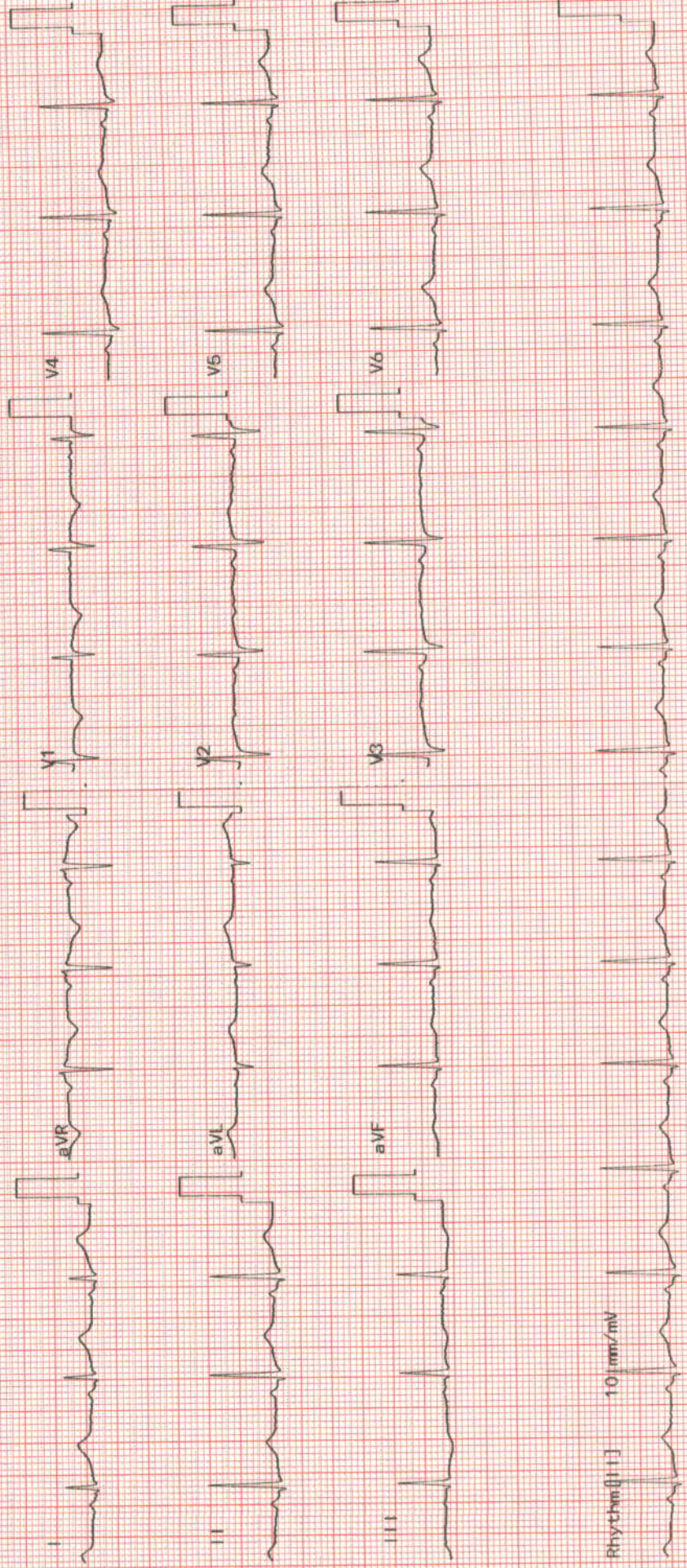

AHCC.0000127982
 MS. SANGEETA KARORIWA
 175678
 Age: 30 Year(s) Year(s)/Female
 14 Apr 2023 8:23:38 AM



DENTISTRY

Name : Date : 14/04/23 Unit No. :
 Occupation : Ref. Physician :
 Age : Sex : Male Female
 Copies to :

DENTAL RECORD

ALLERGIES :

PAIN : Score (0-10) _____ Location : _____ Character : _____

DENTAL CLEANING HABIT Once Twice Occasionally
 Brush Finger Stick Any other
 Tooth Paste Powder Any other

DO THE GUMS BLEED WHEN YOU BRUSH YOUR TEETH? Yes No

ARE YOUR TEETH SENSITIVE TO HEAT / COLD? Yes No

ORAL HYGIENE Good Fair Poor

ORAL TISSUE EXAMINATION	PERIODONTAL EXAMINATION			OCCLUSION		
	MILD	MOD	SEV	CLASS I	II	III
NORMAL FINDINGS IN DISEASE				CROSSBITE		
Lips :				Hypoplasia		
Cheeks :				Impaction		
Tongue :				Non-vital		
Floor of the mouth :				Fracture		
Palate :				Abscess		
Tonsillar Area :				Ulcers		
Any other :				Caries		
				Missing Teeth		
				Supernumerary		
				Others		

PRESENT COMPLAINT :

PRE-MEDICAL HISTORY: DM HTN Thyroid Acidity Pregnancy
 Anticoagulant Under Drug Therapy

6-7 year
Letroxime 50mg



AHCC.0000127982
MS. SANGEETA KARORIWA
175678
Age: 30Year(s) Year(s)/Female
14 Apr 2023 8:23:38 AM



OBSTETRICS & GYNAECOLOGY - AHC

Name :	Date :	Unit No. :
Occupation :	Ref. Physician :	
Age : Sex : <input type="checkbox"/> Male <input type="checkbox"/> Female	Copies to :	

GYNAEC CHECK UP

Chief Complaint:

Nil

Children: Nil

Deliveries:

Last Child:

Abortions: 1

Periods: Regular

LMP: 23/03/23

Menopause:

G. Condition: Good

P/A: Soft

S/E:

PV: ut & v, NS, fx clear

P/R:

Impression:

Weight:

BP:

Breasts: NAJ

PAP Smear: Done

Previous Medical H/O:

Nil

Previous Surgical H/O:

Nil

J.C. Desai

Doctor Signature
Date & Time




Organization is Accredited
by Joint Commission International



DEPARTMENT OF RADIOLOGY AND IMAGING SCIENCES

Patient Details : Ms. SANGEETA KARORIWAL175678 | Female | 30Yr 5Mth 6Days

UHID : AHCC.0000127982 **Patient Location:** AHC

Patient Identifier: AHCCA5063 

DRN : 123049706 **Completed on :** 14-APR-2023 09:52

Ref Doctor : DR. MHC

X-RAY CHEST PA

FINDINGS :

Both lung fields appear normal. No evidence of consolidation or collapse.
Bilateral hilar shadows appear normal. Trachea and major bronchi appear normal.
Cardiothoracic ratio is normal.
Both costophrenic angles are clear. Domes of diaphragm are well delineated.
Visualized bony thorax appear normal.

IMPRESSION

NORMAL STUDY.

— END OF THE REPORT —



TIRTH VINAYKUMAR PARIKH

Printed on : 14-Apr-2023 10:57

Printed By : 717876

Reported By : 717876

Page 1 of 1

For Enquiry/Appointments Contact +91 76988 15003 / +91 79 66701880

Apollo Hospitals International Limited
Plot No.-1A, Bhat, GIDC, Gandhinagar, Gujarat - 382428, India.
Phone : +91 79 66701800 | Fax No. : +91 79 66701843
E-mail : info@apolloahd.com | www.ahmedabad.apollohospitals.com

Apollo Hospitals - City Centre (NON NABH-JCI)
1, TulsiBaag Society, Nr. Parimal Garden, Ahmedabad.
Phone : +91 79 66305800 / 01 or +91 76988 15148
E-mail : infoahcc@apolloahd.com

Regd. Office
19, Bishop Gardens, R.A. Puram, Chennai - 600 028
CIN No. : U85110TN1997PLC039016 | GSTin : 24AABCA4150H225
For online appointment : www.askapollo.com



For online appointment : www.askapollo.com
Keep the records carefully and bring them along during your next visit to our Hospital



Organization is Accredited
by Joint Commission International



DEPARTMENT OF RADIOLOGY AND IMAGING SCIENCES

Patient Details : Ms. SANGEETA KARORIWAL175678 | Female | 30Yr 5Mth 6Days
UHID : AHCC.0000127982 **Patient Location:** AHC
Patient Identifier: AHCCA5063 
DRN : 223020730 **Completed on :** 14-APR-2023 09:40
Ref Doctor : DR. MHC

USG WHOLE ABDOMEN

IMPRESSION

Liver appears normal in size and shows grade I fatty echotexture. No evidence of focal or diffuse pathology seen. Intra and extra hepatic biliary radicles are not dilated. Portal vein is normal in caliber. Intrahepatic portal radicles appear normal.

Gall bladder appears normal with no evidence of calculus. Wall thickness appears normal. No evidence of pericholecystic collection.

Visualized pancreas appear normal in size and echotexture. No focal lesions identified.

Visualize pancreatic duct appears normal in caliber.

Spleen is normal in size and shows uniform echotexture.

Both kidneys are normal in size and show normal echopattern with good corticomedullary differentiation. Cortical outlines appear smooth. No evidence of calculi. Pelvicalyceal system on both sides appear normal.

No evidence of ascites or significant lymphadenopathy. Visualized bowel loops appear normal and shows normal peristalsis.

Urinary bladder is normal in contour and outline. Wall thickness appears normal. No evidence of any intraluminal pathology seen.

On transabdominal scan;

ET measures 9 mm.

Uterus is anteverted and appears normal in size and echotexture. No focal lesion noted.

Myometrial and endometrial echotexture appears normal.

Both ovaries show multiple small follicles. No definite evidence of adnexal/pelvic mass is seen. Minimal free fluid seen in pelvis.

IMPRESSION :

Grade I fatty liver

Printed on : 14-Apr-2023 10:57

Printed By : 717876

Reported By : 717876

Page 1 of 2

For Enquiry/Appointments Contact +91 76988 15003 / +91 79 66701880

Apollo Hospitals International Limited
Plot No.-1A, Bhat, GIDC, Gandhinagar, Gujarat - 382428, India.
Phone : +91 79 66701800 | Fax No. : +91 79 66701843
E-mail : info@apolloahd.com | www.ahmedabad.apollohospitals.com

Apollo Hospitals - City Centre (NON NABH-JCI)
1, Tulsibaug Society, Nr. Parimal Garden, Ahmedabad.
Phone : +91 79 66305800 / 01 or +91 76988 15148
E-mail : infoahcc@apolloahd.com

Regd. Office
19, Bishop Gardens, R.A. Puram, Chennai - 600 028
CIN No. : U85110TN1997PLC039016 | GSTin : 24AAABCA4150H225
For online appointment : www.askapollo.com



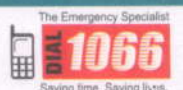

For online appointment : www.askapollo.com
Keep the records carefully and bring them along during your next visit to our Hospital

Saving time. Saving lives.



Organization is Accredited
by Joint Commission International



Ms. SANGEETA KARORIWAL175678

AHCC.0000127982

AHCCA5063

USG WHOLE ABDOMEN

— END OF THE REPORT —

T.V. Parikh

TIRTH VINAYKUMAR PARIKH

Printed on : 14-Apr-2023 10:57

Printed By : 717876

Reported By : 717876

Page 2 of 2

For Enquiry/Appointments Contact +91 76988 15003 / +91 79 66701880

Apollo Hospitals International Limited

Plot No.-1A, Bhat, GIDC, Gandhinagar, Gujarat - 382428, India.
Phone : +91 79 66701800 | Fax No. : +91 79 66701843
E-mail : info@apolloahd.com | www.ahmedabad.apollohospitals.com

Apollo Hospitals - City Centre (NON NABH-JCI)

1, Tulsibaug Society, Nr. Parimal Garden, Ahmedabad.
Phone : +91 79 66305800 / 01 or +91 76988 15148
E-mail : infoahcc@apolloahd.com

Regd. Office

19, Bishop Gardens, R.A. Puram, Chennai - 600 028
CIN No. : U85110TN1997PLC039016 | GSTin : 24AABCA4150H225
For online appointment : www.askapollo.com

For online appointment : www.askapollo.com

Keep the records carefully and bring them along during your next visit to our Hospital



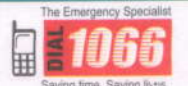

AFOLLO HOSPITAL - CITY CENTER

OPP. DOCTOR HOUSE, ELLISBRIDGE, AHMEDABAD

Ms. MS. SANGEETA KARORIWAL
 Age : 30/F
 Ref. by : MEDIWHEEL
 Indication1 : CVS EVALUATION
 Indication2 : TECH. JAYESH N SHAH
 Indication3 :

ID : 127982
 Ht/Wt : 147/65
 Recorded : 14-4-2023 9:13

TREADMILL TEST SUMMARY REPORT
 Protocol: BRUCE PROCTOCAL
 History: Routine Check Up.
 Medication1 : NIL
 Medication2 : NIL
 Medication3 : NIL

PHASE	PHASE TIME	STAGE TIME	SPEED (Km./Hr.)	GRADE (%)	H.R. (BPM)	B.P. (mmHg)	RPP X100	II	ST LEVEL (mm) V2	V5	METS
SUPINE											
STAGE 1	2:59	2:59	2.70	10.00	99	110/70	108	0.2	0.9	-0.1	
STAGE 2	5:59	2:59	5.40	14.00	120	112/72	134	-0.5	0.2	-0.3	4.80
STAGE 3	6:14	0:14	7.40	18.00	160	118/74	188	-0.6	0.1	-0.1	7.10
PEAK EXER	6:15	0:15			169	124/76	209	-0.7	0.1	-0.3	7.33
RESULTS					170	124/76	210	-0.7	0.1	-0.3	7.34

Exercise Duration : 6.15 Minutes
 Max Heart Rate : 170 bpm 89 % of target heart rate 190 bpm
 Max Blood Pressure : 124/76 mmHg
 Max Work Load : 7.34 METS
 Reason of Termination :

IMPRESSIONS
 TEST IS NEGATIVE AT MODERATE WORK LOAD.
 NO ANGINA OR ARRHYTHMIA PROVOKED.
 NORMAL HEAMODYNAMIC RESPONSE.
 NO GALLOP OR MURMUR HEART AT PEAK EXERCISE.
 TEST TERMINATED DUE TO THR ACHIEVED.
 MODERATE EFFORT TOLERANCE.


 DR BHAWANA L. DAGA