

DEPT. OF APOLLO HEALTH CHECK



CASE RECORD

AHJN.0000192814
MR. ABHAYA KUMAR ...
Age: 30 Year(s) Year(s)/Male
14 Jan 2023 10:18:27 AM

Name :	Age :	Sex : M/F
Age :		UHID :



Physical Examination

General : Build Height 177.2 cm Weight 82.6 kg BMI :

Anaemia

Icterus

Cyanosis

Clubbing

Oedema

Glands

HEAD & NECK :

ENT :

CVS : Heart Rate & Rhythm 86 bpm

B.P. : Supine $\frac{114}{74}$ Sitting

Standing SpO2 97%

Chest shape mm 1 kg.

Heart Sounds

Murmurs

Thrills

RS : Rate & Type

Breath Sounds

Screening Echo report

@ LVEF function.

No RWMA
LVEF - 60%

DEPARTMENT OF BIOCHEMISTRY

Name : Mr. ABHAY KUMAR ... / AHBHC115732
 UHID : AHJN.0000132614
 SIN \ LRN : 8403486 \ 3672370
 Specimen : Blood
 Ref Doctor : Dr. MHC

Age : 30Yr 9Mth 24Days Gender : Male
 W/BNo/RefNo : AHC



Collected on : 14-JAN-2023 10:34:36 AM Received on : 14-JAN-2023 11:15:53 AM Reported on : 14-JAN-2023 03:14:53 PM

2022 MEDIWHEEL FULL BODY HEALTH CHECK UP MALE BELOW 40 YEARS

TEST NAME	RESULT	BIOLOGICAL REFERENCE INTERVALS	UNITS
TOTAL T3: TRI IODOTHYRONINE - SERUM (CLIA)	108.67	Adults: 87 - 178	ng/dL
TOTAL T4: THYROXINE - SERUM (CLIA)	9.00	5.93 - 13.29	µg/dL
THYROID STIMULATING HORMONE [TSH] (CLIA)	1.72	0.34 - 5.6	µIU/mL

Report Status: Final

* - Abnormal Value

* END OF REPORT *

CHECKED BY 1091281
723076

Printed On : 14-JAN-2023 03:25:07 PM

Govindaraju N L
 GOVINDARAJU N L Dr. SABHARI PRIYA S
 Clinical Biochemist Registrar

DEPARTMENT OF RADIOLOGY

Patient's Details : Mr. ABHAY?KUMAR ...	M 030Y
UHD : AHJN.0000132614	Ward/Bed No. : AHC / AHC
I.P.No./Bill No. : AHBHC115732	Scanned on : 14-Jan-2023 12:19
Accession Number : 10601.223004501	Reported On : 14-Jan-2023 14:36:18
Referring Doctor : null	

ULTRASOUND WHOLE ABDOMEN

Clinical Information: - General health checkup.

Liver appears normal in size and shows diffuse increase in echogenicity. No focal parenchymal lesions identified. No evidence of intra/extrahepatic biliary tree dilatation noted. Portal vein appears to be of normal size.

Gall bladder is contracted.

Spleen appears normal in size, shape and echopattern. No focal parenchymal lesions identified.

Pancreas head appears normal. Rest obscured by bowel gas.

Both kidneys appear normal in size, shape and echopattern. Corticomedullary differentiation appears maintained. No evidence of calculi or hydronephrosis seen on either side.

Urinary bladder is partially distended.

Prostate appears grossly normal.

No evidence of ascites or pleural effusion seen.

IMPRESSION:

Fatty liver.

- Suggested clinical correlation.

(enclosed report) LM

DR. ANJITHA S
RESIDENT

DR. SHRIVALLI N
MBBS, DMRD, DNB
CONSULTANT RADIOLOGIST

N.B. : This is only a professional opinion and not the final diagnosis. Radiological investigations are subject to variations due to technical limitations. Hence, correlation with clinical findings and other investigations should be carried out to know true nature of illness.

YOUR CLINICAL TEST RESULTS

Mr. ABHAY KUMAR ...

MALE / 30 Yrs / AHJN.0000132614 / AHBHC115732

2022 MEDIWHEEL FULL BODY HEALTH CHECK UP MALE BELOW 40 YEARS

Date : 14/01/2023

HEMOGRAM

Test Name	Result	Unit	Level	Range
Hemoglobin :Oxyhemoglobin method(Photometric measurement)	14.5	g/dL	●	13-17
RBC Count (Impedance)	5.14	x(10) ¹² /l	●	4.5 - 5.5
Packed cell volume (Calculated)	43	%	●	40 - 50
CV (Derived from RBC histogram)	84	fl	●	83 - 101
MCH (Calculated)	28	pg	●	27 - 32
MCHC (Calculated)	34	g/dl	●	31.5 - 34.5
RDW (Calculated)	14.5 *	%	●	11.60-14.00
Platelet Count (Impedance)	136 *	x(10) ⁹ /l	●	150 - 450
WBC Count (Impedance)	6.5	x(10) ⁹ /l	●	4 - 11
Neutrophils	46	%	●	40 - 80
Lymphocytes	43 *	%	●	8.6 -23.8
Monocytes	7	%	●	2 - 10
Eosinophils	4	%	●	1 - 6
Basophils	0	%	●	0 - 2
ERYTHROCYTE SEDIMENTATION RATE (ESR) (Teflon Capillary Photometry)	15 *	mm/1st hr	●	Adult Male- 0 - 10

URINE ROUTINE (CUE)

Test Name	Result	Unit	Level	Range
Color :	Yellow			Yellow
Volume :	30	ml		
Appearance	Clear			Clear
pH	6.0			
Specific Gravity	1.015 *		●	1.016 - 1.022



Within Normal Range



Boderline High/Low



Outside Range

YOUR CLINICAL TEST RESULTS

Mr. ABHAY KUMAR ...

MALE / 30 Yrs / AHJN.0000132614 / AHBHC115732

2022 MEDIWHEEL FULL BODY HEALTH CHECK UP MALE BELOW 40 YEARS

Date : 14/01/2023

Protein :	NEGATIVE		NEGATIVE
Glucose:	NEGATIVE		NEGATIVE
Ketone	NEGATIVE		NEGATIVE
Bile Salts :	NEGATIVE		NEGATIVE
Bile Pigments:	NEGATIVE		NEGATIVE
Urobilinogen	0.2	E. U./dL	0.2 - 1.0
Blood :	NEGATIVE		NEGATIVE
Nitrate:	NEGATIVE		NEGATIVE
Leucocyte Esterases	NEGATIVE		NEGATIVE
RBC	Nil	Cells/hpf	0 - 2
Pus Cells	1-2 /h.p.f	/HPF	0 - 5
Epithelial Cells	Occasional		Occasional - Few

BLOOD GROUPING AND TYPING (ABO and Rh)

Test Name	Result	Unit	Level	Range
Blood Group:	A			
Rh (D) Type:	NEGATIVE			
Method:	COLUMN AGGLUTINATION			

LIVER FUNCTION TEST (PACKAGE)

Test Name	Result	Unit	Level	Range
ALT(SGPT) - SERUM	52 *	U/L	●	<= 50
GLOBULIN - SERUM - CALCULATED	3.3	g/dL	●	Adult 2.0 - 4.0
ALBUMIN:GLOBULIN (RATIO) - CALCULATED	1.3		●	0.8 - 2.0
ALBUMIN - SERUM	4.3	g/dL	●	Adult- 3.5-5.2
ALKALINE PHOSPHATASE - SERUM	84	U/L	●	Adult: 30 - 120
AST (SGOT) - SERUM	32	U/L	●	<= 50

Within Normal Range
 Borderline High/Low
 Outside Range

YOUR CLINICAL TEST RESULTS

Mr. ABHAY KUMAR ...

MALE / 30 Yrs / AHJN.0000132614 / AHBHC115732

2022 MEDIWHEEL FULL BODY HEALTH CHECK UP MALE BELOW 40 YEARS

Date : 14/01/2023

BILIRUBIN, TOTAL - SERUM	0.65	mg/dL	●	0.30-1.20
--------------------------	------	-------	---	-----------

NEPHROLOGY RENAL PROFILE (RANDOM)

Test Name	Result	Unit	Level	Range
CHLORIDE - SERUM	107	mmol/L	●	98 - 107

LIPID PROFILE TEST (PACKAGE)

Test Name	Result	Unit	Level	Range
Total Cholesterol	181	mg/dL	●	"Desirable : <200 Borderline : 200 - 239 High Risk : >239 "

NEPHROLOGY RENAL PROFILE (RANDOM)

Test Name	Result	Unit	Level	Range
CREATININE - SERUM	0.95	mg/dL	●	Male : 0.9 -1.3

LIVER FUNCTION TEST (PACKAGE)

Test Name	Result	Unit	Level	Range
GGTP: GAMMA GLUTAMYL TRANSPEPTIDASE - SERUM	20	U/L	●	<= 55

GLUCOSE - SERUM / PLASMA (FASTING)

Test Name	Result	Unit	Level	Range
Glucose - Plasma (Fasting)	93	mg/dL	●	"Non-Diabetic : <= 100 Impaired Fasting Glucose: 100-125 Diabetic : >= 126 "

GLYCATED HEMOGLOBIN (HBA1C) - WHOLE BLOOD

Test Name	Result	Unit	Level	Range
Glycosylated Hemoglobin (HbA1c)	5.6	%	●	"NON-DIABETICS <= 5.6 PRE-DIABETIC: 5.7-6.4 DIABETIC >= 6.5"

LIPID PROFILE TEST (PACKAGE)

Test Name	Result	Unit	Level	Range
HDL CHOLESTEROL - SERUM	46	mg/dL	●	"Low : <40 High: >59"

● Within Normal Range ● Boderline High/Low ● Outside Range

YOUR CLINICAL TEST RESULTS

Mr. ABHAY KUMAR ...

MALE / 30 Yrs / AHJN.0000132614 / AHBHC115732

2022 MEDIWHEEL FULL BODY HEALTH CHECK UP MALE BELOW 40 YEARS

Date : 14/01/2023

LDL Cholesterol (Direct LDL)	130 *	mg/dL	●	"Optimal : <100Near/Above Optimal: 100 – 129Borderline High: 130 – 159High: 160 – 189Very High: > 189"
------------------------------	-------	-------	---	---

NEPHROLOGY RENAL PROFILE (RANDOM)

Test Name	Result	Unit	Level	Range
POTASSIUM - SERUM	4.1	mmol/L	●	3.5-5.1

LIVER FUNCTION TEST (PACKAGE)

Test Name	Result	Unit	Level	Range
PROTEIN TOTAL - SERUM	7.6	g/dL	●	ADULT: 6.0 - 8.5

NEPHROLOGY RENAL PROFILE (RANDOM)

Test Name	Result	Unit	Level	Range
SODIUM - SERUM	139	mmol/L	●	135 - 145

LIPID PROFILE TEST (PACKAGE)

Test Name	Result	Unit	Level	Range
Triglycerides - Serum	107	mg/dL	●	"Normal: < 150Borderline High: 150 – 199High: 200 – 499Very High: > 499" < 5.0
TOTAL CHOLESTEROL/HDL CHOLESTEROL RATIO(Calculated)	3.9		●	

NEPHROLOGY RENAL PROFILE (RANDOM)

Test Name	Result	Unit	Level	Range
UREA - SERUM	22	mg/dL	●	15 - 45
URIC ACID - SERUM	4.9	mg/dL	●	Adult Male: 3.0 - 7.0

LIPID PROFILE TEST (PACKAGE)

Test Name	Result	Unit	Level	Range
VLDL CHOLESTEROL - SERUM	21	mg/dl	●	Desirable: <30

LIVER FUNCTION TEST (PACKAGE)

● Within Normal Range ● Boderline High/Low ● Outside Range

YOUR CLINICAL TEST RESULTS

Mr. ABHAY KUMAR ...

MALE / 30 Yrs / AHJN.0000132614 / AHBHC115732

2022 MEDIWHEEL FULL BODY HEALTH CHECK UP MALE BELOW 40 YEARS

Date : 14/01/2023

Test Name	Result	Unit	Level	Range
BILIRUBIN DIRECT - SERUM	0.10	mg/dL	●	upto 0.4
BILIRUBIN INDIRECT - SERUM - CALCULATED	0.55	mg/dL	●	0.1 - 1.0

NEPHROLOGY RENAL PROFILE (RANDOM)

Test Name	Result	Unit	Level	Range
ICARBONATE (HCO ₃) - SERUM	26		●	Healthy Adults: 22 - 29

● Within Normal Range ● Boderline High/Low ● Outside Range

YOUR CLINICAL TEST RESULTS

Mr. ABHAY KUMAR ...

MALE / 30 Yrs / AHJN.0000132614 / AHBHC115732

2022 MEDIWHEEL FULL BODY HEALTH CHECK UP MALE BELOW 40 YEARS

Date : 14/01/2023

INVESTIGATIONS NOT DONE / NOT YET REPORTED / NOT PART OF PACKAGE (LAB, RADIOLOGY & CARDIOLOGY)

Haematology

STOOL ROUTINE

Biochemistry

TOTAL T3: TRI IODOTHYRONINE - SERUM

THYROID STIMULATING HORMONE [TSH]

GLUCOSE - SERUM / PLASMA (RANDOM)

GLUCOSE - SERUM / PLASMA (POST PRANDIAL)

TOTAL T4: THYROXINE - SERUM

CARDIOLOGY

ECHO/TMT - OPTIONAL

Ultrasound Radiology

ULTRASOUND - WHOLE ABDOMEN

CARDIOLOGY

ECG

X Ray

X-RAY CHEST PA



Within Normal Range



Boderline High/Low



Outside Range

AH-QF-RD-04

DEPARTMENT OF RADIOLOGY

Patient's Details :	ABHAYA KUMAR	Sex :	M	Age :	30 Years
UHID :	AHJN.0000132614	Ward/Bed No. :	/	Scanned on :	14-Jan-2023 11:26
I.P.No./Bill No. :		Reported On :			14-Jan-2023 12:07:08
Accession Number :					
Referring Doctor :					

X-RAY CHEST PA VIEW

Clinical information: Health check

Lung fields appear clear bilaterally with normal bronchovascular markings.
 Cardiac silhouette and cardiothoracic ratio appear normal.
 Costophrenic angles appear normal on both sides.
 Domes of the diaphragm appear normal.
 Underlying bony and soft tissue shadows appear normal.

IMPRESSION: No definite abnormality noted on the chest radiograph.

Dr Apurva AJ
Resident

---END OF THE REPORT---

N.B. : This is only a professional opinion and not the final diagnosis. Radiological investigations are subject to variations due to technical limitations. Hence, correlation with clinical findings and other investigations should be carried out to know true nature of illness.

Rate 75
 PR 138
 QRS 98
 QT 351
 QTc 392
 --AXIS--
 P 43
 QRS 33
 T 44
 12 Lead; Standard Placement

AHJN.0000132814
 MR. ABHAYA KUMAR
 Age: 30 Year(s) Year(s)/Male
 14 Jan 2023 10:16:28 AM



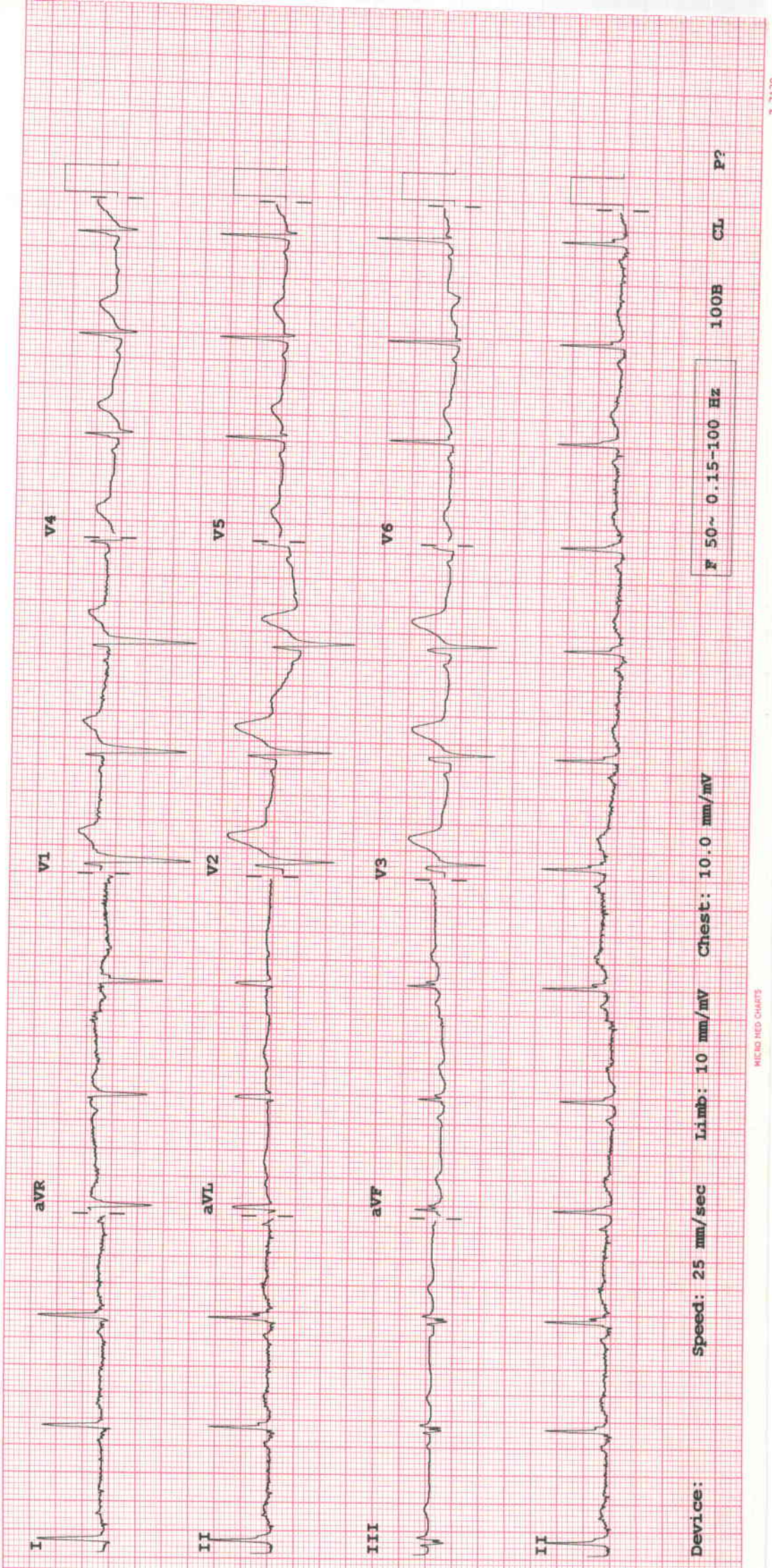

Device: Speed: 25 mm/sec Limb: 10 mm/mV Chest: 10.0 mm/mV
 F 50~ 0.15-100 Hz 100B CL P?

080-41103111

DENTAL SCRIPT



Date: 16/11/23

Patient ID: AMSN. 0000132614 MHC

Patient Name: Mr. Abhaya Kumar Age: 30 Sex: Male Female

Main Complaint: ATL

Medical History: NRH

Drug Allergy: Not known

Medication currently taken by the Guest :

Initial Screenign Findings :

Dental Caries :

Missing Teeth :

Impacted Teeth :

Attrition / Abrasion :

Bleeding :

Pockets / Recession :

Calculus / Stains : ++/ft

Mobility :

Restored Teeth :

Non - restorable Teeth for extraction /
Root Stumps :

Malocclusion :

Others : Tenderness on percussion
76
OPG

Advice :-

① Endo opinion 76
② Perio opinion

Doctor

Name & Signature :