



बैंक ऑफ बड़ोदा
Bank of Baroda





  बैंक ऑफ बड़ोदा
Bank of Baroda

नाम हेमंत वर्मा
Name Hemant Verma

कर्मचारी इड नंख्या
E C Number 166764


जारीकर्ता अधिकारी
Issuing Authority

धारक के हस्ताक्षर
Holder's Signature

Indra Diagnostic Centre Aliganj 1, Lucknow



Age / Gender: 34/Male
Patient ID: CALI0038332122
Patient Name: Mr.HEMANT VERMA

Date and Time: 11th Jul 21 10:35 AM



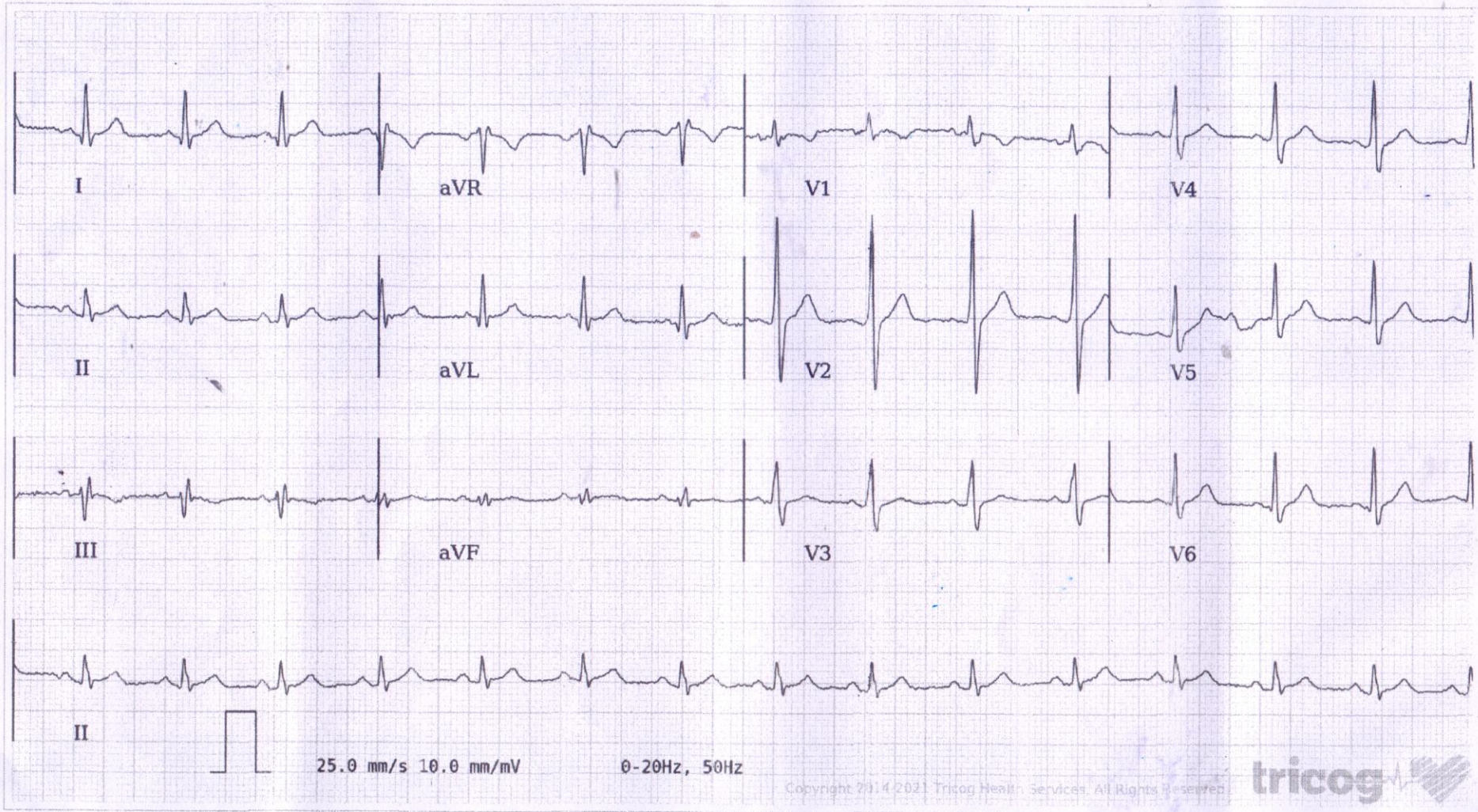

AR: 92 bpm VR: 92 bpm QRSD: 102 ms QT: 348 ms QTc: 430 ms PRI: 118 ms P-R-T: 32° 13° 16°

ECG Within Normal Limits: Sinus Rhythm, Normal Axis. Please correlate clinically.

AUTHORIZED BY

Dr. Charit
MD, DM: Cardiology

REPORTED BY

Dr Prathima S.K.

Disclaimer: Analysis in this report is based on ECG alone and should only be used as an adjunct to clinical history, symptoms and results of other invasive and non-invasive tests and must be interpreted by a qualified physician.

63382