Patient Name: NIRAJ SURENDRA KUMAR DUBEY  
Patient ID: 2213005995

Date and Time: 10th May 22 10:32 AM



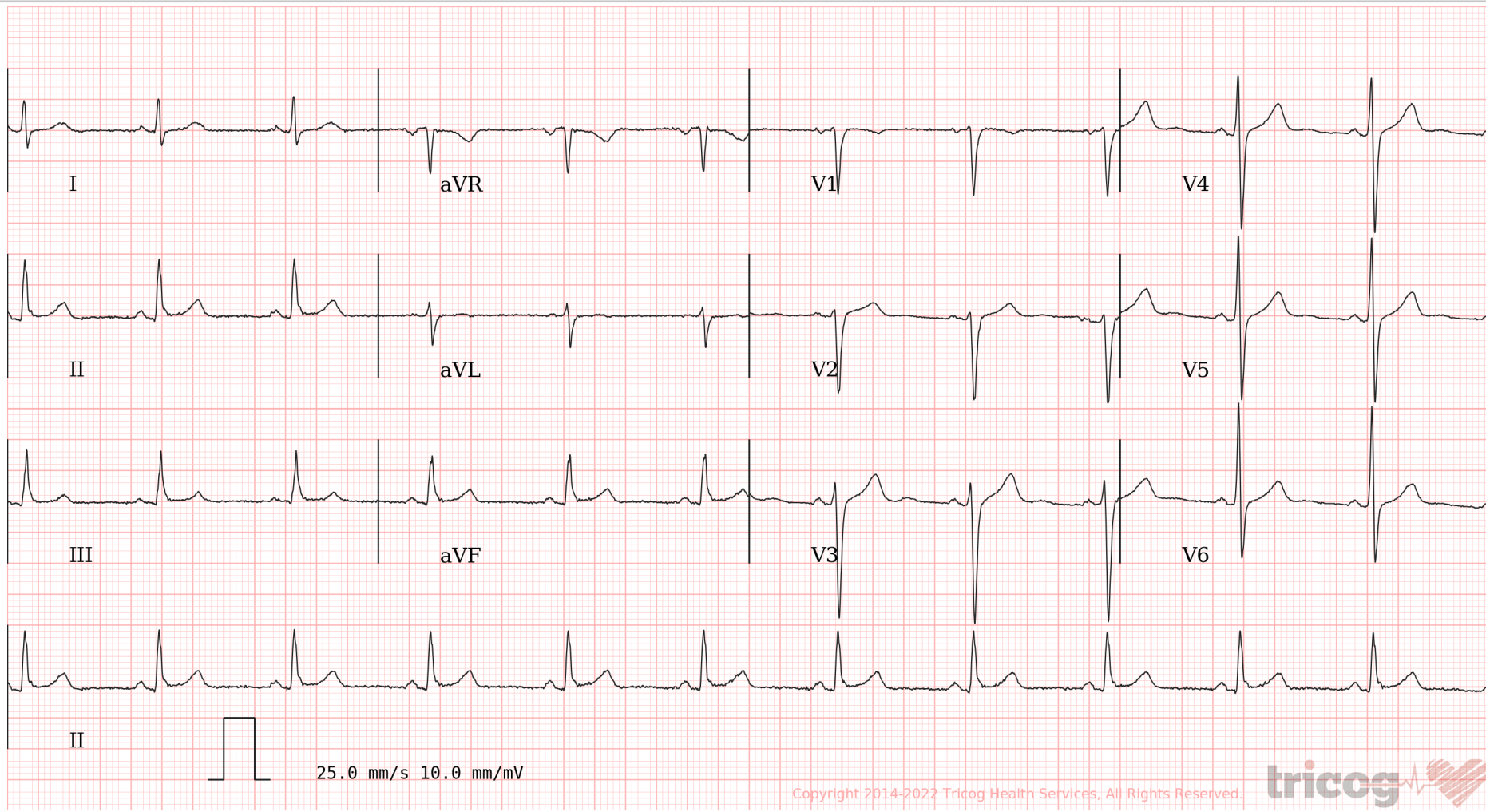

Age **38** **11** **NA**  
years months days

Gender **Male**

Heart Rate **69bpm**

**Patient Vitals**

BP: NA  
Weight: NA  
Height: NA  
Pulse: NA  
Spo2: NA  
Resp: NA  
Others: \_\_\_\_\_

**Measurements**

QSRD: 102ms  
QT: 382ms  
QTc: 409ms  
PR: 124ms  
P-R-T: 52° 76° 57°

**ECG Within Normal Limits: Sinus Rhythm, Normal Axis. Please correlate clinically.**

REPORTED BY

**DR RAVI CHAVAN**  
MD, D.CARD, D. DIABETES  
Cardiologist & Diabetologist  
2004/06/2468