

HR : 51
 R-R : 1156
 P-R : 133
 QRS : 101
 QT/QTc : 440/408
 P/QRS/T : 46/22/11
 RV5/SV1 : 1.250/0.910 mV
 RV5-SV1 : 2.160

Name: Sygata Singh
 Sex: M
 Age: 50 Y 1 F

Dr. Krishna Prasad
 MD, PGD
 Associate Consultant-Cardiology
 Reg. No. G-50510

iCure Heart and Dial Clinic
 Vadodra

Incentified Report Verified by:

25/09/2021
 25/09/2021



Shreeji Multispeciality Hospital

Inspiring better health...

Shreeji Occupational Centre Shreeji Pathology Laboratory

112F, Tower-A, Senate Square, Opp. Gangotri Apartment, Vuda Char Rasta, Gotri, Vadodara-390021.
M. : 9157022510, Email : shreejihospital19@yahoo.com, smh31082015@gmail.com

NAME	Sujata Singh	DATE	25/09/2021
		SR. NO.	
		SEX.	F
		AGE	50 y
		HEIGHT	153 cm
		WEIGHT	72 kg

HISTORY

Present History : NO
 Past Illness History : NO Diabetes/Hypertension/Tuberculosis/Asthma/Epilepsy NO
 Past Occupational History : NO HM x 3 years.
 Family History : NO On Pa.
 Personal History : NO
 Addiction : NO Tobacco/Gutkha/Smoking/Alcohol NO

GENERAL EXAMINATION

T.P.R. : 7 | 72 | 26 B.P. : 118 | 80 mm Hg :
 Pallor/Icterus/Cyanosis/Varicosity/Lymph Nodes/Thyroid/Oedema/NVE/Other : normal.

SYSTEMIC EXAMINATION

R.S. : NO
 C.V.S : NO
 C.N.S : NO
 A.S. : NO
 Musculo-skelet System : normal.

E.N.T. Ex.	NO	ACUITY OF VISION		R EYE	LT EYE
		Without Glass	DISTANT	6/ 6	6/ 6
			Near	6/ 6	6/ 6
		With Glass	DISTANT	6/ -	6/ -
Near	6/ -		6/ -		
Dental Ex.	NO	COLOUR BLINDNESS			
Skin Ex.	NO	N/A			
Psychic Ex.	NO				

REMARK : Nil
 ADVICE : NO
 The Worker is FIT/UNFIT for the assigned job.

Dr. Krish P. Vaidya
 MD, PGDCC
 Associate Consultant-Cardiology
 Reg. No. G-50510
 DR. KRISH VAIDYA



MD G-50510, CIH

ભારતનું ચૂંટણી પંચ
ELECTION COMMISSION OF INDIA
મતદાર ફોટો ઓળખપત્ર - ELECTOR PHOTO IDENTITY CARD

UAR3234598

નામ : સિંઘ સુજાતા
Name : Singh Sujata
પતિનું નામ : વિનોદકુમાર
Husband's Name : Vinodkumar

Sujata

જાતિ / Sex : સ્ત્રી / Female
જન્મ તારીખ / ઉંમર : 03/08/1971
સરનામું : ડી-1/502, આત્મીય હાઈવેસ, જશોદા
કોલોની પાસે, માણેજા, વડોદરા -
390013, તા. - વડોદરા, જિ. - વડોદરા

Address : D-1/502, Aatmiya Heights, Nr Jasoda
Colony, Maneja, Vadodara - 390013,
Ta - Vadodara, Dist - Vadodara

Date : 05/04/2019 મતદાર નોંધણી અધિકારી
Electoral Registration Officer
વિધાનસભા મતવિભાગનો નંબર અને નામ : 145-માજલપુર
Assembly Constituency No. & Name : 145-Manjalpur
ભાગનો નંબર અને નામ : 194-મકરપુરા-31
Part No. & Name : 194-Makarpura-31

નોંધ / Note
1. આ ઓળખપત્ર ફક્ત ધારણ કરવાથી તમે પ્રવર્તમાન મતદાર યાદીમાં મતદાર છો એવી બાંહેધરી મળતી નથી. કૃપા કરી દરેક ચૂંટણી પહેલાં તમારું નામ પ્રવર્તમાન મતદાર યાદીમાં ચકાસી લેવું.
2. આ ઓળખપત્રમાં દર્શાવેલ જન્મતારીખને મતદાર યાદીમાં નામ નોંધાવવા સિવાય અન્ય કોઈપણ હેતુ માટે ઉંમર/જન્મ તારીખના પુરાવા તરીકે માન્ય રાખવામાં નહીં આવે.
Date of Birth mentioned in this card shall not be treated as a proof of age / D.O.B. for any purpose other than registration in electoral roll.



PARAMOUNT DIAGNOSTIC & RESEARCH CENTRE

(A Unit of Paramount Charity Trust)



Radiology ■ Pathology ■ Histopathology ■ Molecular Biology



TEST REPORT

Reg. No	2109101050	Sr. No:	H21/00533	Reg. Date	25-Sep-2021 14:26
Name	SUJATA SINGH			Collected On	25-Sep-2021 14:26
Age/Sex	50 Years / FEMALE			Approved On	25-Sep-2021 17:31
Referred By				Printed On	25-Sep-2021
Client	ICure Heart & Diet Clinic				

HISTOPATHOLOGY REPORT

Specimen

Pap smear received in container with preservative (for liquid based cytology)

Clinical Diagnosis

No details available

Microscopic Description

Pap20/21: Two LBC smears had been prepared
The smears show predominantly superficial and intermediate squamous cells with plenty of benign endocervical cells.

Few metaplastic squamous cells are also seen with mild to moderate inflammation

There is no evidence of intraepithelial lesion or malignancy in studied smears

Diagnosis

NEGATIVE FOR INTRAEPITHELIAL LESION OR MALIGNANCY (NILM), LIQUID BASED CERVICAL CYTOLOGY SMEARS.
End Of Report

All stained slides and paraffin blocks labeled **Pap20/21** returned along with report. Please preserve them Carefully
Specimen will be discarded after 3 weeks of dispatch of report



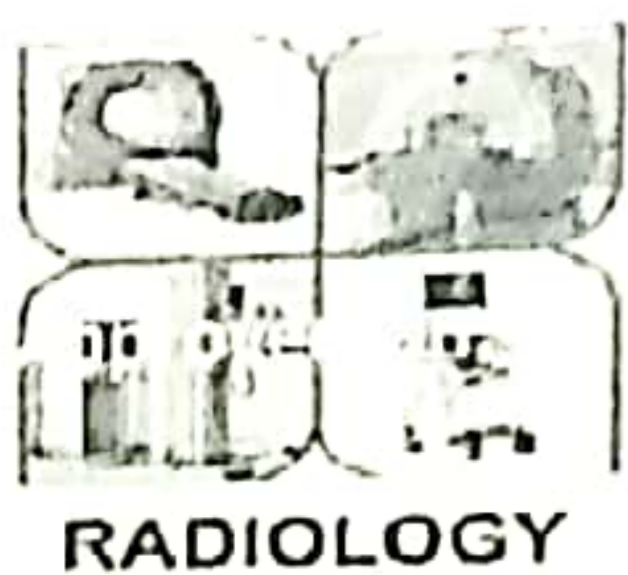

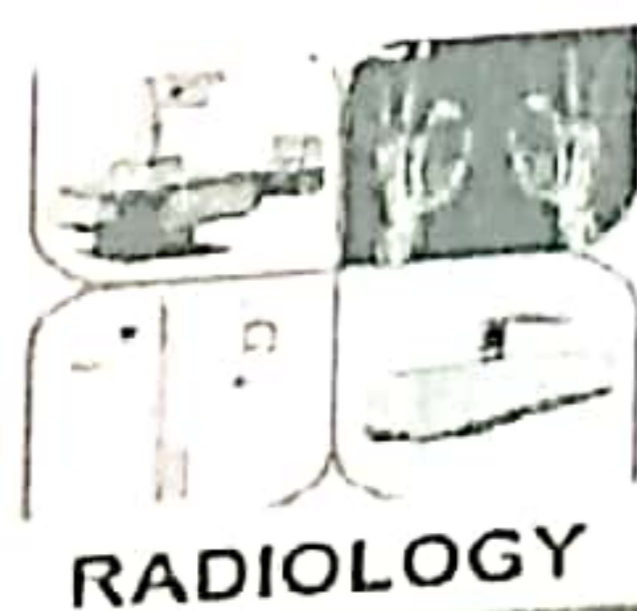

Approved By:

DR. ASHISH JAWARKAR
MD Pathology(MUMBAI)
REG. NO. G-22786



RADIOLOGY

RADIOLOGY

PATHOLOGY/MICROBIOLOGY

HISTO/HIC/FLOW CYTO

MOLECULAR/CYTOGENETICS

PARAMOUNT DIAGNOSTIC & RESEARCH CENTRE

(A Unit of Paramount Charity Trust)

Radiology ■ Pathology ■ Histopathology ■ Molecular Biology



TEST REPORT

Reg. No : 2109101050
 Name : SUJATA SINGH
 Age/Sex : 50 Years / Female
 Ref. By :
 Client : ICure Heart & Diet Clinic

Reg. Date : 25-Sep-2021
 Collected On : 25-Sep-2021 14:26
 Approved On : 25-Sep-2021 16:18
 Printed On : 25-Sep-2021 17:58
 Sample Type : Urine

Parameter	Method Name	Result	Unit	Biological Reference Interval
-----------	-------------	--------	------	-------------------------------

URINE ROUTINE EXAMINATION

Physical Examination

Sample		Fasting		
Colour		Pale Yellow		
Appearance		Clear		
pH	Dipstick	5.0		4.6 - 8.0
Sp. Gravity	Dipstick	1.005		1.005 - 1.030

Chemical Examination

Protein Urine	Dipstick	Nil		Nil
Urine Glucose	Dipstick	Nil		Nil
Ketone Bodies	Dipstick	Nil		Nil
Bilirubin	Dipstick	Nil		Nil
Urobilinogen	Dipstick	Nil		Trace
Blood	Dipstick	Nil		Nil
Nitrite	Dipstick	Nil		Nil
Leucocytes	Dipstick	Nil		Nil

Microscopic Examination

Pus Cells		2-3	/hpf	0-5
Red Cells		Nil	/hpf	0-2
Epithelial Cells		3-4	/hpf	0-2
Crystals		Absent		Absent
Casts		Absent		Absent
Bacteria		Absent		Absent

----- End Of Report -----

Note: (LL= Very low, L-Low, H-High, HH-Very High,# =Outsource)

This is an electronically authenticated report.



Page 11 of 12
 Test done from collected sample

Reviewed By : JIGNA

Approved by: DR HIRAL PATEL
 M.D.Pathology



RADIOLOGY



RADIOLOGY



PATHOLOGY/MICROBIOLOGY



HISTO/IHC/FLOW CYTO



MOLECULAR/CYTOGENETICS

24 hours 64 Slice Cardiac CT Scan / MRI / Pathology facility with extra emergency charge for emergency patients. AMBULANCE SERVICE AVAILABLE

Paramount Complex, Gotri Road, Race Course, Vadodra. Ph.: 2395772, 2397438, 6646333, 6545666
 City Branch : Opp. Brahman Sabha Hall, Pratap Road, Dandlabazar, Vadodra. Ph.: 0265-2423233, 6450102, 6647222

PARAMOUNT DIAGNOSTIC & RESEARCH CENTRE

(A Unit of Paramount Charity Trust)

Radiology ■ Pathology ■ Histopathology ■ Molecular Biology



TEST REPORT

Reg. No : 2109101050
Name : SUJATA SINGH
Age/Sex : 50 Years / Female
Ref. By :
Client : ICure Heart & Diet Clinic

Reg. Date : 25-Sep-2021
Collected On : 25-Sep-2021 14:26
Approved On : 25-Sep-2021 16:17
Printed On : 25-Sep-2021 17:58
Sample Type : Serum

Test	Method name	Result	Unit	Biological Reference Interval
GGT	Szasz method	24	U/L	12 - 58
Uric Acid	Uicase, Colorimetric	4.16	mg/dL	3.6 - 6.1

----- End Of Report -----



Note: (LL= Very low, L-Low, H-High, HH-Very High,#=Outsource)

This is an electronically authenticated report.

Page 10 of 12 Form collected sample

Reviewed By: RATIKA

Approved by: DR HIRAL PATEL
M.D.Pathology



RADIOLOGY



RADIOLOGY



PATHOLOGY/MICROBIOLOGY



HISTO/IHC/FLOW CYTO



MOLECULAR/CYTOGENETICS

PARAMOUNT DIAGNOSTIC & RESEARCH CENTRE

(A Unit of Paramount Charity Trust)

Radiology ■ Pathology ■ Histopathology ■ Molecular Biology



TEST REPORT

Reg. No : 2109101050
 Name : SUJATA SINGH
 Age/Sex : 50 Years / Female
 Ref. By :
 Client : ICure Heart & Diet Clinic

Reg. Date : 25-Sep-2021
 Collected On : 25-Sep-2021 14:26
 Approved On : 25-Sep-2021 17:14
 Printed On : 25-Sep-2021 17:58
 Sample Type : EDTA

Parameter	Method Name	Result	Unit	Biological Reference Interval
-----------	-------------	--------	------	-------------------------------

HEMOGLOBIN A1 C ESTIMATION

SPECIMEN: BLOOD EDTA

# Hb A1C	Capillary Electrophoresis Technique	4.9	% of Total Hb	For Screening: Diabetes:>6.5% Pre-Diabetes:5.7%-6.4% Non-Diabetes:<5.7%
Mean Blood Glucose	Calculated	97.14	mg/dL	For Diabetic Patient: Poor Control:>7.0% Good Control:6.0-7.0%

----- End Of Report -----



Note: (LL= Very low, L-Low, H-High, HH-Very High,# =Outsource)

This is an electronically authenticated report.



RADIOLOGY



RADIOLOGY



PATHOLOGY/MICROBIOLOGY



HISTO/IHC/FLOW CYTO

DR HIRA
 M.D.Pathology
 MOLECULAR/CYTOGENETICS

PARAMOUNT DIAGNOSTIC & RESEARCH CENTRE

(A Unit of Paramount Charity Trust)

Radiology ■ Pathology ■ Histopathology ■ Molecular Biology



TEST REPORT

Reg. No : 2109101050
Name : SUJATA SINGH
Age/Sex : 50 Years / Female
Ref. By :
Client : ICure Heart & Diet Clinic

Reg. Date : 25-Sep-2021
Collected On : 25-Sep-2021 14:26
Approved On : 25-Sep-2021 16:18
Printed On : 25-Sep-2021 17:58
Sample Type : Serum

Parameter	Method Name	Result	Unit	Biological Reference Interval
CLINICAL BIOCHEMISTRY				
UREA	Urease end point reaction	17.61	mg/dL	15.0 - 36.3
BUN	Calculated	8.23	mg/dL	7 - 23
----- End Of Report -----				

Note: (LL= Very low, L-Low, H-High, HH-Very High,# =Outsource)

This is an electronically authenticated report.

Page 8 of 12
Test done from collected sample

Reviewed By : SANDHYA



Approved by: DR HIRAL PATEL
M.D.Pathology



RADIOLOGY



RADIOLOGY



PATHOLOGY/MICROBIOLOGY



HISTO/HC/FLOW CYTO



MOLECULAR/CYTOGENETICS

24 hours 64 Slice Cardiac CT Scan / MRI / Pathology facility with extra emergency charge for emergency patients. AMBULANCE SERVICE AVAILABLE

Paramount Complex, Gotri Road, Race Course, Vadodara. Ph.: 2395772, 2397430, 6646333, 6545666
City Branch : Opp. Brahman Sabha Hall, Pratao Road, Dandiabazar, Vadodara. Ph.: 0265-2423233, 6450102, 6647222

PARAMOUNT DIAGNOSTIC & RESEARCH CENTRE

(A Unit of Paramount Charity Trust)

Radiology ■ Pathology ■ Histopathology ■ Molecular Biology



TEST REPORT

Reg. No : 2109101050	Reg. Date : 25-Sep-2021
Name : SUJATA SINGH	Collected On : 25-Sep-2021 14:26
Age/Sex : 50 Years / Female	Approved On : 25-Sep-2021 16:18
Ref. By :	Printed On : 25-Sep-2021 17:58
Client : ICure Heart & Diet Clinic	Sample Type : Serum

Parameter	Method Name	Result	Unit	Biological Reference Interval
CLINICAL BIOCHEMISTRY				
Creatinine	Enzymatic & IFCC- IDMS Reference Standardized	0.75	mg/dL	0.5 - 1.2
EGFR	Calculated	87	ml/min/1.73 m2	> 60

----- End Of Report -----



Note: (LL= Very low, L-Low, H-High, HH-Very High,# =Outsource) This is an electronically authenticated report.

Page 7 of 12
 Test done from collected sample Reviewed By : SANDHYA

Approved by: DR HIRAL PATEL
 M.D.Pathology



RADIOLOGY



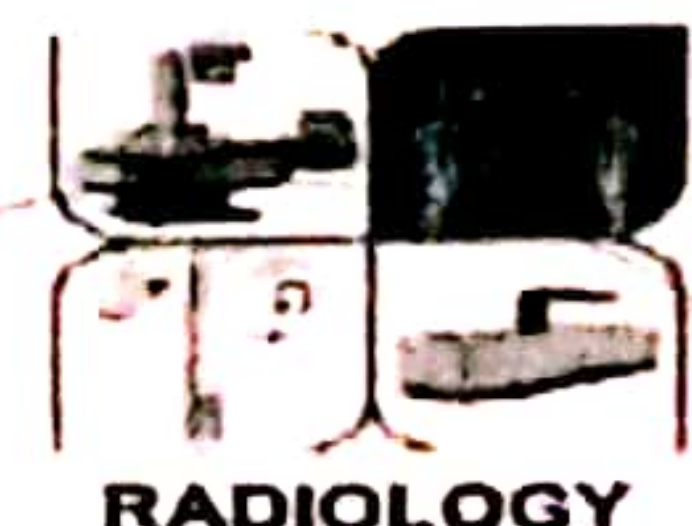

RADIOLOGY



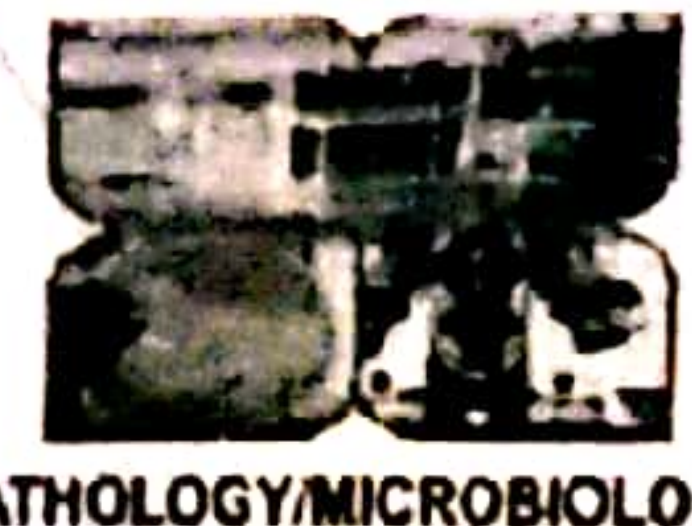

PATHOLOGY/MICROBIOLOGY



HISTO/IHC/FLOW CYTO



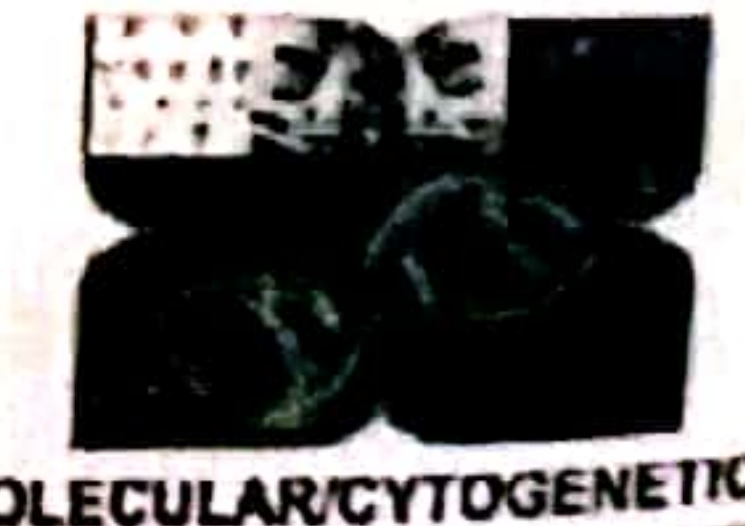

MOLECULAR/CYTOGENETICS

PARAMOUNT DIAGNOSTIC & RESEARCH CENTRE

(A Unit of Paramount Charity Trust)

Radiology ■ Pathology ■ Histopathology ■ Molecular Biology



TEST REPORT

Reg. No	: 2109101050	Reg. Date	: 25-Sep-2021
Name	: SUJATA SINGH	Collected On	: 25-Sep-2021 14:26
Age/Sex	: 50 Years / Female	Approved On	: 25-Sep-2021 16:18
Ref. By	:	Printed On	: 25-Sep-2021 17:58
Client	: ICure Heart & Diet Clinic	Sample Type	: Serum

Parameter	Method Name	Result	Unit	Biological Reference Interval
-----------	-------------	--------	------	-------------------------------

LIVER FUNCTION TEST

Total Bilirubin	Spectrophotometric	0.69	mg/dL	0.1 - 1.2
Conjugated Bilirubin	Spectrophotometric	0.05	mg/dL	0.0 - 0.3
Unconjugated Bilirubin	Spectrophotometric	0.64	mg/dL	0.0 - 1.1
SGOT	UV with P5P	23	U/L	15 - 46
SGPT	UV with P5P-IFCC	14	U/L	< 35
Alkaline Phosphatase	PNPP-AMP Buffer-IFCC	H 145	U/L	30 - 120
Total Protein	Biurate, endpoint	6.91	g/dL	6.4 - 8.2
S.Albumin	Bromocresol Green	4.06	g/dL	3.5 - 5.0
Globulin	Calculated	2.85		2.3 - 3.5
A/G Ratio	Calculated	1.42		0.8 - 2.0

----- End Of Report -----

Note: (LL= Very low, L-Low, H-High, HH-Very High, # =Outsource)

This is an electronically authenticated report.

Page 6 of 12
Test done from collected sample

Reviewed By: SANDHYA

Approved by: DR HIRAL PATEL
M.D.Pathology



RADIOLOGY



RADIOLOGY



PATHOLOGY/MICROBIOLOGY



HISTO/HC/FLOW CYTO



MOLECULAR/CYTOGENETICS

24 hours 64 Bedded Centre CT Scan / MRI / Pathology facility with extra emergency charge for emergency patients. AMBULANCE SERVICE AVAILABLE

Paramount Complex, Gotri Road, Race Course, Vadodara. Ph.: 2395772, 2397430, 6646333, 0545666
City Branch: Opp. Brahman Babha Hall, Pratao Road, Dandiabazar, Vadodara. Ph: 0265-2423233, 6450102, 6647222

PARAMOUNT DIAGNOSTIC & RESEARCH CENTRE

(A Unit of Paramount Charity Trust)

Radiology ■ Pathology ■ Histopathology ■ Molecular Biology



TEST REPORT

Reg. No : 2109101050
 Name : SUJATA SINGH
 Age/Sex : 50 Years / Female
 Ref. By :
 Client : ICure Heart & Diet Clinic

Reg. Date : 25-Sep-2021
 Collected On : 25-Sep-2021 14:26
 Approved On : 25-Sep-2021 16:18
 Printed On : 25-Sep-2021 17:58
 Sample Type : Serum

Parameter	Method Name	Result	Unit	Biological Reference Interval
-----------	-------------	--------	------	-------------------------------

LIPID PROFILE

Triglyceride	Enzymatic Reaction With Glycerol Kinase	H 243.7	mg/dL	Normal : < 150.0 Borderline : 150-199 High : 200-499 Very High : > 500.0
Cholesterol	Cholesterol Oxidase	144	mg/dL	Desirable : < 200.0 Borderline High : 200-239 High : > 240.0
HDL Cholesterol	Direct Measure PTA/MgCl ₂	L 37.7	mg/dL	Major risk factor for heart disease < 40 Normal 40-59 considered protective against heart disease >= 60
LDL CHOLESTEROL	Calculated	57.56	mg/dL	Optimal : < 100.0 Near / above optimal : 100-129 Borderline High : 130-159 High : 160-189 Very High : >190.0
VLDL	Calculated	H 48.74	mg/dL	15 - 35
Cholesterol /HDL Ratio	Calculated	3.82		0 - 5.0
LDL / HDL RATIO	Calculated	1.53		0 - 3.5

----- End Of Report -----



Note: (LL= Very low, L-Low, H-High, HH-Very High,# =Outsource)

This is an electronically authenticated report.



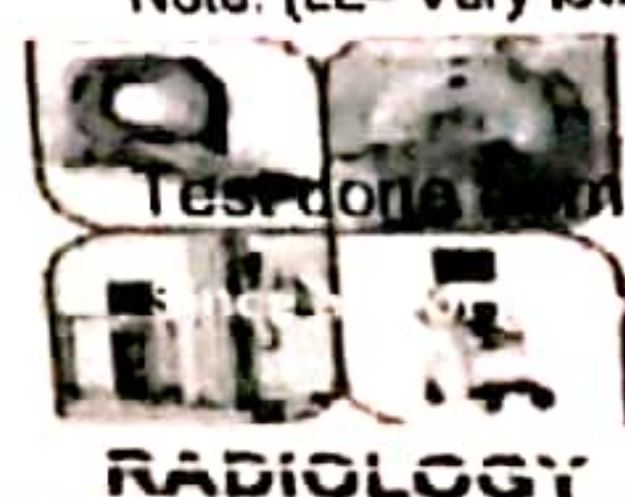

RADIOLOGY



RADIOLOGY



PATHOLOGY/MICROBIOLOGY



HISTO/IHC/FLOW CYTO

DR HIRA
 M.D. Pathology
 MOLECULAR/CYTOGENETICS

PARAMOUNT DIAGNOSTIC & RESEARCH CENTRE

(A Unit of Paramount Charity Trust)

Radiology ■ Pathology ■ Histopathology ■ Molecular Biology



TEST REPORT

Reg. No : 2109101050
 Name : SUJATA SINGH
 Age/Sex : 50 Years / Female
 Ref. By :
 Client : ICure Heart & Diet Clinic

Reg. Date : 25-Sep-2021
 Collected On : 25-Sep-2021 14:26
 Approved On : 25-Sep-2021 16:19
 Printed On : 25-Sep-2021 17:58

Parameter	Method Name	Result	Unit	Reference Interval
Fasting Blood Sugar (FBS)	Glucose Oxidase-Peroxidase	89.6	mg/dL	74 - 106
Urine Glucose -F	Dipstick	Nil		NIL
Urine Acetone -F	Dipstick	Nil		NIL
Post Prandial Blood Sugar (PPBS)	Glucose Oxidase-Peroxidase	78.8	mg/dL	Normal: < 140 Prediabetes: 140-199 Diabetes: >= 200
Urine Glucose- PP	Dipstick	S.N.R		NIL
Urine Acetone- PP	Dipstick	S.N.R		NIL

Criteria for the diagnosis of diabetes as per American diabetes association .

- HbA1c >= 6.5 *
- Or
- Fasting plasma glucose >=126 gm/dL. Fasting is defined as no caloric intake at least for 8 hrs.
- Or
- Two hour plasma glucose >= 200mg/dL during an oral glucose tolerance test by using a glucose load containing equivalent of 75 gm (anhydrous) glucose dissolved in water.
- Or
- In a patient with classic symptoms of hyperglycemia or hyperglycemic crisis, a random plasma glucose >= 200 mg/dL.

*In the absence of unequivocal hyperglycemia, criteria 1-3 should be confirmed by repeat testing.
 American diabetes association. Standards of medical care in diabetes 2011. Diabetes care 2011;34:S11.

————— End Of Report —————



*Note: (LL= Very low, L-Low, H-High, HH-Very High)

This is an electronically authenticated report.

Page 4 of 12
 Test tube from collected sample

Reviewed By : RATIKA

Approved by: DR HIRAL PATEL
 M.D.Pathology



RADIOLOGY



RADIOLOGY



PATHOLOGY/MICROBIOLOGY



HISTO/IHC/FLOW CYTO



MOLECULAR/CYTOGENETICS

24 hours 64 Slice Cardiac CT Scan / MRI / Pathology facility with extra emergency charge for emergency patients. AMBULANCE SERVICE AVAILABLE

Paramount Complex, Gotri Road, Race Course, Vadodra. Ph.: 2395772, 2397430, 6646333, 6545660
 City Branch : Opp. Brahman Sabha Hall, Pratan Road, Dandiabazar, Vadodra. Ph.: 0200-2423233, 6450102, 6647222

PARAMOUNT DIAGNOSTIC & RESEARCH CENTRE

(A Unit of Paramount Charity Trust)

Radiology ■ Pathology ■ Histopathology ■ Molecular Biology



TEST REPORT

Reg. No : 2109101050
Name : SUJATA SINGH
Age/Sex : 50 Years / Female
Ref. By :
Client : ICure Heart & Diet Clinic

Reg. Date : 25-Sep-2021
Collected On : 25-Sep-2021 14:26
Approved On : 25-Sep-2021 16:08
Printed On : 25-Sep-2021 17:58
Sample Type : EDTA

Test	Method name	Result	Unit	Biological Reference Interval
------	-------------	--------	------	-------------------------------

Erythrocyte Sedimentation Rate

ESR (After 1 hour)	Modified Westergren Method	H 40	mm/hr	0 - 21
--------------------	----------------------------	------	-------	--------

----- End Of Report -----



Note: (LL= Very low, L-Low, H-High, HH-Very High,#=Outsource)

This is an electronically authenticated report.

Page 2 of 2 from collected sample

Reviewed By: RATIKA

Approved by: DR HIRAL PATEL
M.D.Pathology



RADIOLOGY



RADIOLOGY



PATHOLOGY/MICROBIOLOGY



HISTO/HC/FLOW CYTO



MOLECULAR/CYTOGENETICS

24 hours 64 Slice Cardiac CT Scan / MRI / Pathology facility with extra emergency charge for emergency patients. AMBULANCE SERVICE AVAILABLE

Paramount Complex, Gotri Road, Race Course, Vadodara. Ph.: 2395772, 2397438, 6646333, 6545666
City Branch : Opp. Brahman Sabha Hall, Pratao Road, Dandiabazar, Vadodara. Ph.: 0265-2423233, 6450102, 6647222

PARAMOUNT DIAGNOSTIC & RESEARCH CENTRE

(A Unit of Paramount Charity Trust)

Radiology ■ Pathology ■ Histopathology ■ Molecular Biology



TEST REPORT

Reg. No : 2109101050
Name : SUJATA SINGH
Age/Sex : 50 Years / Female
Ref. By :
Client : ICure Heart & Diet Clinic

Reg. Date : 25-Sep-2021
Collected On : 25-Sep-2021 14:26
Approved On : 25-Sep-2021 15:23
Printed On : 25-Sep-2021 17:58
Sample Type : Serum

Parameter	Method Name	Result
-----------	-------------	--------

BLOOD GROUP & RH

Specimen: EDTA and Serum; Method: Haemagglutination

ABO	Gel Card	'O'
Rh (D)		Positive

----- End Of Report -----



Note: (LL= Very low, L-Low, H-High, HH-Very High,# =Outsource)

This is an electronically authenticated report.

Page 2 of 12
Test done from collected sample

Reviewed By: JIGNA

Approved by: DR HIRAL PATEL
M.D.Pathology



RADIOLOGY



RADIOLOGY



PATHOLOGY/MICROBIOLOGY



HISTO/IHC/FLOW CYTO



MOLECULAR/CYTOGENETICS

24 hours 64 Slice Cardiac CT Scan / MRI / Pathology facility with extra emergency charge for emergency patients. AMBULANCE SERVICE AVAILABLE
Paramount Complex, Gotri Road, Race Course, Vadodara. Ph.: 2395772, 2397439, 6640333, 6545666
City Branch : Opp. Brahman Sabha Hall, Prajao Road, Dandiabazar, Vadodara. Ph.: 0265-2423233, 6450102, 6647222

PARAMOUNT DIAGNOSTIC & RESEARCH CENTRE

(A Unit of Paramount Charity Trust)

Radiology ■ Pathology ■ Histopathology ■ Molecular Biology



MC-4073



TEST REPORT

Reg. No : 2109101050	Reg. Date : 25-Sep-2021
Name : SUJATA SINGH	Collected On : 25-Sep-2021 14:26
Age/Sex : 50 Years / Female	Approved On : 25-Sep-2021 14:49
Ref. By :	Printed On : 25-Sep-2021 17:58
Client : ICure Heart & Diet Clinic	Sample Type : EDTA

Parameter	Method Name	Result	Unit	Biological Reference Interval
-----------	-------------	--------	------	-------------------------------

COMPLETE BLOOD COUNT (CBC)

Hb Indices

Hemoglobin	Photometric measurement	L 10.8	g/dL	12.0 - 15.0
RBC Count	Electrical Impedance	L 3.68	million/cmm	3.8 - 4.8
Hematocrit	Calculated	L 33.6	%	40 - 54
MCV	Derived from RBC Histogram	91.2	fL	83 - 101
MCH	Calculated	29.5	Pg	27 - 32
MCHC	Calculated	32.3	g/dL	31.5 - 34.5
RDW - SD	Derived from RBC Histogram	H 49.0	fL	36.4 - 46.3
WBC Count	Electrical Impedance	6800	/cmm	4000 - 10000
Platelets				
Platelet Count	Electrical Impedance	150000	/cmm	150000 - 410000
W.B.C. Differential Count				
Neutrophils (%)	Microscopy	57.8	%	38 - 70
Lymphocytes (%)	Microscopy	36.7	%	20 - 45
Eosinophils (%)	Microscopy	L 0.9	%	1 - 6
Monocytes (%)	Microscopy	4.4	%	0 - 11
Basophils (%)	Microscopy	0.2	%	0 - 1
Neutrophils (Abs)	Calculated	3900	/cmm	1800 - 7000
Lymphocytes (Abs)	Calculated	2500	/cmm	1000 - 4800
Eosinophils (Abs)	Calculated	100	/cmm	upto 450
Monocytes (Abs)	Calculated	300	/cmm	upto 800
Basophils (Abs)	Calculated	0	/cmm	upto 100

----- End Of Report -----



Page 1 of 12

Note: (LL= Very low, L-Low, H-High, HH-Very High, # =Outsource)

This is an electronically authenticated report.

Test done from collected sample	Reviewed By : [Signature]	Interval and report in [Signature]	DR HIRA [Signature]	M.D. Pathology
RADIOLOGY	RADIOLOGY	PATHOLOGY/MICROBIOLOGY	HISTO/IHC/FLOW CYTO	MOLECULAR/CYTOGENETICS

24 hours 64 Slice Cardiac CT Scan / MRI / Pathology facility with extra emergency charge for emergency patients. AMBULANCE SERVICE AVAILABLE
 Paramount Complex, Gotri Road, Race Course, Vadodara. Ph.: 2395772, 2397430, 6646333, 6545666
 City Branch : Opp. Brahman Sabha Hall, Pratan Road, Dandiabazar, Vadodara. Ph.: 0265-2423233, 6450102, 6647222


Heart & General Clinic

iCure Heart & Diet Clinic, 402, Epsilon tower, opp Pasha bhai park, Race course, Vadodara

NAME : SUJATA SINGH	AGE : 50 Y/F	DATE : 25/09/2021
----------------------------	---------------------	--------------------------

X RAY CHEST (PA)

OBSERVATIONS:

Both the lung fields and apices appear clear.

Both the hilar shadow appears normal.

Mild cardiomegaly

Both the costophrenic sinuses are clear.

Mediastinal and tracheal shadows are normal.

Both the domes of diaphragm are normal.

Visualized rib cage and clavicle are normal.

COMMENTS:

- **Mild cardiomegaly**
- **No other significant abnormality is seen.**

Mehul Prajapati

**DR. MEHUL PRAJAPATI
CONSULTANT RADIOLOGIST**




Heart & General Clinic

iCure Heart & Diet Clinic, 402, Epsilon tower, opp Pasha bhai park, Race course, Vadodara

NAME : SUJATA SINGH	AGE : 50 Y/F	DATE : 25/09/2021
----------------------------	---------------------	--------------------------

ULTRASONOGRAPHY OF WHOLE ABDOMEN
(Screening Only)

Liver is normal in size and echotexture and shows normal parenchymal reflectivity. No focal lesion is seen. Hepatic veins appear normal. There is no evidence of any dilated intra hepatic biliary radicals.

Portal Vein appears normal in diameter.

Common Bile Duct is of normal diameter.

Gallbladder is physiologically distended with normal wall thickness. There is no evidence of gallstones. No evidence of peri-cholecystic fluid or probe tenderness.

Pancreas is normal in size and shows homogenous reflectivity. There is no evidence of any calcification or ductal dilatation.

Spleen is normal size and shows a homogenous echotexture. There is no evidence of any focal lesion.

Both Kidneys are normal in position and size. They show normal cortical reflectivity and cortico-medullary distinction. Right kidney measures 93x46mm. Left kidney measures 93x50mm. There is no evidence of renal calculi, hydronephrosis or mass seen.

Bladder is well distended and shows normal wall thickness. No evidence of intra-luminal mass or calculi.

Uterus appears normal in size. Uterine myometrial echotexture is homogeneous. No focal lesion is seen. **CET** measures 7.5mm.

Both Ovaries appears normal in size & reflectivity. No evidence of any adnexal mass.

There is no evidence of ascites.

No evidence of any gross bowel mass seen.

No evidence of any aorto-caval or mesenteric root lymphadenopathy.

No mass or collection in right iliac fossa.

CONCLUSION: No sonographic abnormality is seen.

Mehul Prajapati

DR. MEHUL PRAJAPATI
CONSULTANT RADIOLOGIST




Heart & General Clinic

2D Echocardiography & Color Doppler Report

iCure Hear care, 402, Epsilon tower, opp Pasha bhai park, Race course, Vadodara

Name : Mr. Sujata Singh		Age/ Sex : 50yrs/male	Date: 25/09/2021
MEASUREMENTS		OBSERVED	
AORTIC ROOT	[22-33]	25	
LEFT ATRIUM	[29-40]	37	
LEFT VENTRICLE [ES]	[22-37]	26	
LEFT VENTRICLE [ED]	[39-51]	49	
RIGHT VENTRICLE [ED]	[13-24]	22	
I.V.S THICKNESS	[8 - 10]	10	
L.V.P.WALL THICKNESS [ED]	[8 - 10]	10	
I.V.S / L.V.P.W RATIO		-	
L V EJECTION FRACTION	[50-70]	60%	
FRACTIONAL SHORTENING	[27- 43]	40%	

MOTION:

I.V.S.: Normal

L.V.P.W: Normal

VALVES:

ANTERIOR MITRAL

LEAFLET : NORMAL
EF - SLOPE : NORMAL
DE EXCN : NORMAL
EPSS : NORMAL

POSTERIOR MITRAL

LEAFLET : NORMAL
STRUCTURE : NORMAL
MOTION : NORMAL
SUB VAL FUSION : NORMAL

AORTIC VALVE : NORMAL

TRICUSPID VALVE : NORMAL

PULMONARY VALVE : NORMAL

RVOT : NORMAL

OTHER ABNORMALITIES : NIL

CALCIFICATION: NIL

DOPPLER EVALUATION:

Structure	Flow Velocity	
	E	A
MV	1.35	1.95
AV	1.5	
TV	1.9	
PV	1.2	
SHUNT	NIL	




Dr. Krish Vaidya
 MD. G-50510
 Associate Consultant-Cardiology
 PGDCC

 icure™
Heart & General Clinic

CONCLUSION:

Normal LV systolic function. [LV EF – 60%]
No RWMA
Normal Cardiac Chambers
Grade I LVDD
Mild MR, No MS
No AR, No AS
Normal values & blood flow velocities.
No TR, NO PAH
No e/o PE / PAH / clot / shunt.


Dr. Krish P. Vaidya
MD, PGCC
Associate Consultant-Cardiology
Reg. No. G-50510

Dr. Krish Vaidya
MD. G-50510

