Name: _____
_____ yrs _____ cm _____ Kg BP _____

Pancham Prity
35/M
[Signature]

UNIL



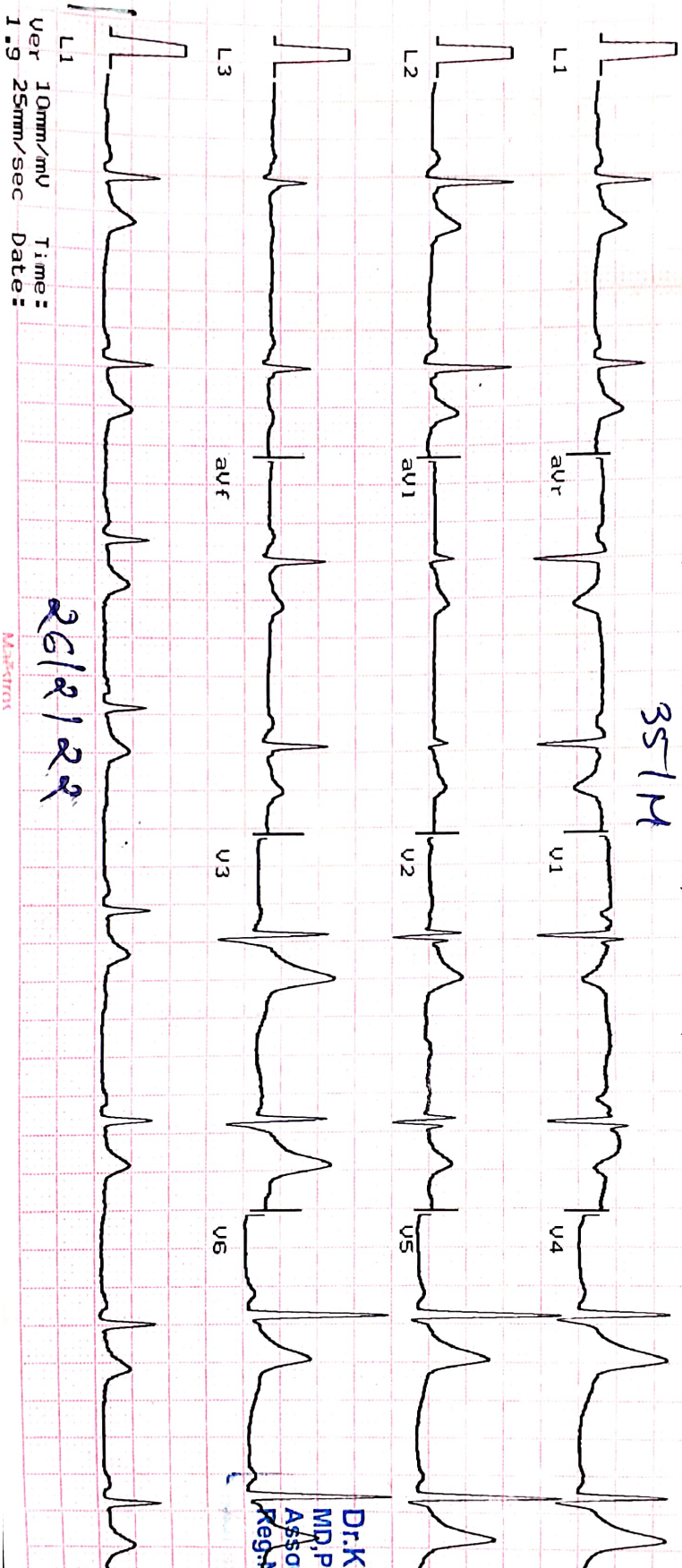

Heart Rate : 58 bpm

INTERVAL (ms)
PR: 125 QRS: 55
QT: 695 QTc: 695
ST: 615


AXIS(deg)
P : 59 QRS: 44
T : 28

26/12/22
Mackinnon



Dr. Krish P. Vaidya
MD, PGDCC
Associate Consultant-Cardiology
Reg. No. G-58418nd

Ver 1.0mm/mV
1.9 25mm/sec
Time:
Date:

 **iCure™**
Heart & General Clinic

iCure Heart & Diet Clinic, 402, Epsilon tower, opp Pasha bhai park, Race course, Vadodara

:: PERSONAL HEALTH REPORT ::

NAME Parnachem Priy DATE 26/02/22.

SR. NO.
 SEX. Male
 AGE 35
 HEIGHT 170cm.
 WEIGHT 66kg

HISTORY

Present History : Indigestion & Acidity for past 4 months
 Past Illness History : NO Diabetes/Hypertension/Tuberculosis/Asthma/Epilepsy
 Past Occupational History : NO
 Family History : NO
 Personal History : NO
 Addiction : NO Tobacco/Gutkha/Smoking/Alcohol

GENERAL EXAMINATION

T.P.R. : B.P. : 130/80 mm Hg :
 Pallor/Icterus/Cyanosis/Varicosity/Lymph Nodes/Thyroid/Oedema/NVE/Other : NAD

SYSTEMIC EXAMINATION

R.S. : NAD
 C.V.S : NAD
 C.N.S : NAD
 A.S. : NAD
 Musculo-skelet System : NAD

E.N.T. Ex. <u>NAD</u>	ACUITY OF VISION		RT EYE	LT EYE
	Without Glass	DISTANT	6/ 6	6/ 6
Near		6/ 6	6/ 6	
Dental Ex. <u>NAD</u>	With Glass	DISTANT	6/	6/
Skin Ex. <u>NAD</u>		Near	6/	6/
Psychic Ex. <u>NAD</u>	COLOUR BLINDNESS <u>NAD</u>			

REMARK


ADVICE


The Worker is FIT/UNFIT for the assigned job.



Dr. Krish P. Vaidya
 MD, PGDCG
 Ass. Prof. in Internal Cardiology
 Reg. No. G-50510
 MD G-50510, CIH


 भारत सरकार
Government of India

 प्रिय पंचम
Priy Pancham
जन्म तारीख/DOB: 26/10/1986
पुरुष/ MALE




3404 9939 3319


माझे आधार, माझी ओळख


 बँक ऑफ बड़ौदा
Bank of Baroda

नाम
Name प्रिय पंचम
Priy Pancham

कर्मचारी फूट नं.
E.C. No. 116548


जारीकर्ता प्राधिकारी
Issuing Authority




धारक के हस्ताक्षर
Signature of Holder







J K V LABORATORY



Name : PANCHAM PRIY
Ref By : ICURE HEART & DIET CLINIC

Age/Sex : 35 Yrs./M
Date : 26/02/2022
Report ID. : 13

BIOCHEMISTRY

<u>TEST</u>	<u>RESULT</u>	<u>UNIT</u>	<u>REFERENCE INTERVAL</u>
<u>FASTING (FBS)</u>			
Blood Glucose	: 72.0	mg/dL	70 - 110 mg/dL
<u>POST-PRANDIAL</u>			
Blood Glucose	: 85.0	mg/dL	80 - 140 mg/dL

Done By Fully Auto Analyzer MIURA, A-1004

EXAMINATION OF URINE

Sample : FASTING

PHYSICAL EXAMINATION

Quantity : 20 mL
 Colour : YELLOW
 Transparency : CLEAR
 Specific Gravity : 1.030
 Reaction : ACIDIC
 Deposits : ABSENT

CHEMICAL EXAMINATION

Albumin : NIL
 Sugar : NIL
 Acetone : ABSENT
 Bile Salts : ABSENT
 Bile Pigments : ABSENT
 Urobilinogen : NORMAL : ~ < 1.0 mg/dL
 Occult Blood : ABSENT
 Nitrate : ABSENT

MICROSCOPIC EXAMINATION

Pus Cells : 0-1 / hpf
 RBC : NIL
 Epithelial Cells : NIL
 Crystals : NIL
 Amorphous Phosphate : NIL
 Cast : NIL

DR JIGAR (Reg. No. 23327)
 M.D. Pathologist

Time : 7 a.m. to 9.00 p.m. • Emergency 24 Hrs.

FF-5, Pancham Elite, Khodiyar Nagar, New V.I.P. Road, Vadodara-390 022

☎ 8320343731 / 9601969303 ✉ jkvlaboratory2021@gmail.com

Test Reports are subject to technical limitations & should be clinically correlated. Laboratory may be contacted whenever required.

Free Home Service



J K V LABORATORY

FF-5, Pancham Elite, Khodiyar Nagar, New V.I.P. Road, Vadodara-390 022.
8320343731 / 9601969303 | jkvlaboratory2021@gmail.com



Patient's Name : PANCHAM PRIYA
Referred by : I Cure Heart & Diet Clinic
Date : 26/02/2022 18:34
Ref. No. : 10210
Age : 35 Years
Sex : Male

BIOCHEMICAL TESTS

Test Name	Result	Units	Biological Reference Interval
Uric Acid :	<u>2.94</u>	mg/dl	3.4 - 7.0



DR. K.K. PATEL
Reg. G-20476
CONSULTANT PATHOLOGIST
M.D. (Pathology)



J K V LABORATORY



FF-5, Pancham Elite, Khodiyar Nagar, New V.I.P. Road, Vadodara-390 022.
8320343731 / 9601969303M jkvlaboratory2021@gmail.com

Patient's Name	: PANCHAM PRIYA	Ref. No.	: 10210
Referred by	: I Cure Heart & Diet Clinic	Age	: 35 Years
Date	: 26/02/2022 18:34	Sex	: Male

BLOOD GROUP

Test Name	Result
ABO System :	"O"
Rh Typing :	"POSITIVE"



DR K K PATEL
Reg.
MD (G-20476)
CONSULTANT PATHOLOGIST



J K V LABORATORY



FF-5, Pancham Elite, Khodiyar Nagar, New V.I.P. Road, Vadodara-390 022.
8320343731 / 9601969303M jkvlaboratory2021@gmail.com

Patient's Name : PANCHAM PRIYA
Referred by : I Cure Heart & Diet Clinic
Date : 26/02/2022 18:34

Ref. No. : 10210
Age : 35 Years
Sex : Male

THYROID FUNCTION TEST

Test Name	Result	Units	Biological Reference Interval
Serum T3 :	0.92	ng/ml	[0.60 - 1.81]
Serum T4 :	6.75	µg/dl	[4.50 - 10.90]
Serum TSH : (CHEMILUMINESCENCE)	2.89	µIU/ml	[0.55 - 4.78]

Thyroid stimulating hormone (TSH) is synthesized and secreted by the anterior pituitary in response to a negative feedback mechanism involving concentrations of FT3 (free T3) and FT4 (free T4). Additionally, the hypothalamic tripeptide, thyrotropin-releasing hormone (TRH), directly stimulates TSH production. TSH stimulates thyroid cell production and hypertrophy, also stimulate the thyroid gland to synthesize and secrete T3 and T4. Quantification of TSH is significant to differentiate primary (thyroid) from secondary (pituitary) and tertiary (hypothalamus) hypothyroidism. In primary hypothyroidism, TSH levels are significantly elevated, while in secondary and tertiary hypothyroidism, TSH levels are low.

TSH levels During Pregnancy :

- First Trimester : 0.1 to 2.5 µIU/mL
- Second Trimester : 0.2 to 3.0 µIU/mL
- Third trimester : 0.3 to 3.0 µIU/mL

Reference : Carl A.Burtis,Edward R.Ashwood,David E.Bruns. Tietz Textbook of Clinical Chemistry and Molecular Diagnostics. 5th Edition. Philadelphia: WB Saunders,2012:2170


DR. K. PATEL
G-23327
MD (G-20476)
CONSULTANT PATHOLOGIST



J K V LABORATORY



FF-5, Pancham Elite, Khodiyar Nagar, New V.I.P. Road, Vadodara-390 022.
☎ 8320343731 / 9601969303 ✉ jkvlaboratory2021@gmail.com

Patient's Name : PANCHAM PRIYA Ref. No. : 10210
Referred by : I Cure Heart & Diet Clinic Age : 35 Years
Date : 26/02/2022 18:34 Sex : Male

HBA1C [Glycosylated Haemoglobin]

Test Name	Result	Units	Biological Reference Interval
Glycosylated Haemoglobin : (HBA1C)	5.1	%	Excellent control: 4.2-6.2 Good Control : 6.3-7.2 Fair Control : 7.3-8.2 Poor Control : >8.3
Estimated Average glucose :	99.67	mg/dl	

Comment *As per the new 2009 update of American Diabetes Association regarding HbA1C & Mean Blood Glucose relationship.

NOTE: This test is used to monitor diabetic patients compliance with the therapeutic regimen and long term blood glucose control. It's level is proportional to both the average blood glucose concentration and the life span of the red blood cells (RBC) in circulation. HbA1c values are free of day to day glucose fluctuations and are unaffected by exercise or recent food intake.


DR K K PATEL
MD (G-20476)
CONSULTANT PATHOLOGIST



J K V LABORATORY

FF-5, Pancham Elite, Khodiyar Nagar, New V.I.P. Road, Vadodara-390 022.
8320343731 / 9601969303M jkvlaboratory2021@gmail.com




Patient's Name : PANCHAM PRIYA
Referred by : I Cure Heart & Diet Clinic
Date : 26/02/2022 18:34

Ref. No. : 10210
Age : 35 Years
Sex : Male

RENAL FUNCTION TEST

Test Name	Result	Units	Biological Reference Interval
Blood Urea :	23.0	mg/dl	[12.6 to 42.6]
Blood Urea Nitrogen :	11.8	mg/dl	[8 to 23]
Serum Creatinine :	0.87	mg/dl	[Male : 0.6 to 1.1] [Female : 0.5 to 0.9]


DR. K. K. PATEL
MD (G-20476)
G-23327
CONSULTANT PATHOLOGIST
D.D. (Pathology)



J K V LABORATORY

FF-5, Pancham Elite, Khodiyar Nagar, New V.I.P. Road, Vadodara-390 022.
8320343731 / 9601969303M jkvlaboratory2021@gmail.com



Patient's Name : PANCHAM PRIYA
Referred by : I Cure Heart & Diet Clinic
Date : 26/02/2022 18:34

Ref. No. : 10210
Age : 35 Years
Sex : Male

LIVER FUNCTION TEST

Test Name	Result	Units	Biological Reference Interval
S.G.P.T. (ALT) :	18.3	U/L	30- 65
S.G.O.T. (AST) :	17.2	IU/L	[Female: 0 - 31] [Male: 0 - 35]
S. Alkaline Phosphatase :	102	IU/L	[upto 15 yrs Female 50-162] [>20 yrs Female 42 - 141] [>20 yrs Male 53 - 119]
S. Bilirubin (Total) :	0.93	mg/dl	[0.1 to 1.2]
S. Bilirubin (Direct) :	0.16	mg/dl	[0.0 to 0.3]
S. Bilirubin (Indirect) :	0.77	mg/dl	[0.0 to 0.9]
S. Proteins: (Total) :	7.09	gm/dl	[6.6 to 8.8]
S. Albumin :	3.82	gm/dl	[3.5 to 5.2]
S. Globulin :	3.27	gm/dl	[2.5 to 3.0]
A/G Ratio :	1.2		
G.G.T. : (Gamma-Glutamyl Transferase)	40.6	IU/L	[8 to 78]


DR. K.K. PATEL
Reg. No. 88327
MB (G-20476)
CONSULTANT PATHOLOGIST



J K V LABORATORY



FF-5, Pancham Elite, Khodiyar Nagar, New V.I.P. Road, Vadodara-390 022.
8320343731 / 9601969303 jkvlaboratory2021@gmail.com

Patient's Name : PANCHAM PRIYA
Referred by : I Cure Heart & Diet Clinic
Date : 26/02/2022 18:34
Ref. No. : 10210
Age : 35 Years
Sex : Male

LIPID PROFILE

Test Name	Result	Units	Biological Reference Interval
Cholesterol :	162.4	mg/dl	Desirable level/low risk : < 200 Borderline level/moderate risk : 200-250 Elevated level/ high risk : > 250
Triglyceride :	109.7	mg/dl	Normal : <150 Borderline high : 150-200 High : > 200
HDL Cholesterol :	52.0	mg/dl	Desirable level/low risk : >60 Borderline level/moderate risk : 35-60 Elevated level/ high risk : <35
LDL Cholesterol :	88.46	mg/dl	Desirable level/low risk : <130 Borderline level/moderate risk : 130-159 Elevated level/ high risk : >159
VLDL :	21.94	mg/dl	Upto 34
Chol./HDL Ratio :	3.1		
LDL/HDL Ratio :	1.7		Desirable level/low risk : 0.5-3.0 Borderline level/moderate risk : 3.0-6.0 Elevated level/ high risk : >6.0
Total Lipids :	634.5	mg/dl	400 - 1000


DR K K PATEL
Reg.
MD (G-20476)
CONSULTANT PATHOLOGIST



J K V LABORATORY



FF-5, Pancham Elite, Khodiyar Nagar, New V.I.P. Road, Vadodara-390 022.
8320343731 / 9601969303M jkvlaboratory2021@gmail.com

Patient's Name : PANCHAM PRIYA▲
Referred by : I Cure Heart & Diet Clinic
Date : 26/02/2022 18:34

Ref. No. : 10210
Age : 35 Years
Sex : Male

HEMOGRAM

Test Name	Result	Units	Biological Reference Interval
Hemoglobin :	12.6	g/dl	[13.0-18.0]
Total RBC Count :	4.22	mill/cmm	[4.7-6.0]
<u>Blood Indices</u>			
P.C.V. :	40.1	%	[42-52]
M.C.V. :	95.02	femtolitre	[78-100]
M.C.H. :	29.86	pg	[27-31]
M.C.H.C. :	31.4	g/dl	[32-36]
R.D.W. :	13.1	%	[11.5-14.0]
Total WBC Count :	4000	/cmm	[4000-10000]
Platelet Count :	212000	/cmm	150000-450000
<u>Differential WBC Count</u>			
Polymorphs :	55	%	[60 - 70]
Lymphocytes :	40	%	[20 - 40]
Eosinophils :	03	%	[1 - 4]
Monocytes :	02	%	[2 - 6]
Basophils :	00	%	[0 - 1]
MPV :	10.4		
PDW-CV :	14.1		
PDW-SD :	12.2		
PCT :	0.21		
P-LCR :	30.0		
<u>Erythrocyte Sedimentation Rate</u> [Modified Westergren]			
After 1 hour :	07	mm	[M: 1 - 7 / F: 3 - 12]



DR K K PATEL

MD (G-20476)

CONSULTANT PATHOLOGIST


Heart & General Clinic

2D Echocardiography & Color Doppler Report

iCure Hear care, 402, Epsilon tower, opp Pasha bhai park, Race course, Vadodara

Name :Mr Pancham Priya Age/ Sex : 35 yrs/female		Date: 26/02/2022
MEASUREMENTS		OBSERVED
AORTIC ROOT	[22-33]	25
LEFT ATRIUM	[29-40]	30
LEFT VENTRICLE [ES]	[22-37]	25
LEFT VENTRICLE [ED]	[39-51]	44
RIGHT VENTRICLE [ED]	[13-24]	21
L.V.S THICKNESS	[8 - 10]	09
L.V.P.WALL THICKNESS[ED]	[8 - 10]	10
L.V.S / L.V.P.W RATIO		-
L.V EJECTION FRACTION	[50-70]	64%
FRACTIONAL SHORTENING	[27- 43]	40%

MOTION:

L.V.S.: Normal

L.V.P.W: Normal

VALVES:

ANTERIOR MITRAL

LEAFLET : NORMAL

CO-A2 - SLOPE : NORMAL

REGURGITATION : NORMAL

STENOSIS : NORMAL

POSTERIOR MITRAL

LEAFLET : NORMAL

STRUCTURE : NORMAL

MOTION : NORMAL

SUB VAL FUSION : NORMAL

AORTIC VALVE : NORMAL

MITRAL VALVE : NORMAL

PULMONARY VALVE : NORMAL

TROPHIC : NORMAL

OTHER ABNORMALITIES : NIL

CALCIFICATION: NIL

DOPPLER EVALUATION:

Structure	Flow Velocity	
MV	E - 1.56	A- 0.55
AV	1.4	
TV	1.8	
PV	1.9	
SHUNT	NIL	



Dr. Krish P. Vaidya
MD, PGCC
Associate Consultant-Cardiology
Reg.No.G-50510

Dr. Krish Vaidya
MD. G-50510

 **iCURE™**
Heart & General Clinic

CONCLUSION:

Fair LV systolic function. [LV EF – 64%]
No RWMA
Normal Cardiac Chambers
NO LVDD
Mild MR, No MS
No AR, No AS
Normal values & blood flow velocities.
No TR, No PAH
No e/o PE / PAH / clot / shunt.



Dr. Krish P. Vaidya
MD, PGCC
Associate Consultant-Cardiology
Reg.No.G-50510

Dr. Krish Vaidya
MD. G-50510

PARAMOUNT DIAGNOSTIC & RESEARCH CENTRE

(A Unit of Paramount Charity Trust)

Radiology ■ Pathology ■ Histopathology ■ Molecular Biology

NAME : PANCHAM PRIY

AGE : 35 Y/M

DATE : 26/02/2022

X RAY CHEST (PA)

OBSERVATIONS:

- Both the lung fields and apices appear clear.
- Both the hilar shadow appears normal.
- Cardiac silhouette appears normal.
- Both the costophrenic sinuses are clear.
- Mediastinal and tracheal shadows are normal.
- Both the domes of diaphragm are normal.
- Visualized rib cage and clavicle are normal.

COMMENTS:

- No significant abnormality is seen.

Mehul Prajapati

DR. MEHUL PRAJAPATI
CONSULTANT RADIOLOGIST



PARAMOUNT DIAGNOSTIC & RESEARCH CENTRE

(A Unit of Paramount Charity Trust)

Radiology ■ Pathology ■ Histopathology ■ Molecular Biology

NAME : PANCHAMPRIY	AGE: 35 Y/M	DATE : 26/02/2022
--------------------	-------------	-------------------

ULTRASOUND WHOLE ABDOMEN (Screening Only)

Liver is normal in size and shows normal parenchymal reflectivity. No focal lesion is seen. Hepatic veins appear normal. There is no evidence of any dilated intra hepatic billiary radicals.

Portal Vein appears normal in diameter. **Common Bile Duct** is of normal diameter.

Gallbladder is distended with normal wall thickness. There is no evidence of gallstones. No evidence of peri-cholecystic fluid or probe tenderness.

Pancreas is normal in size and shows homogenous reflectivity. There is no evidence of any calcification or ductal dilatation.

Spleen is normal size and shows a homogenous echotexture. There is no evidence of any focal lesion.

Both Kidneys are normal in position and size. They show normal cortical reflectivity and cortico-medullary distinction. Right kidney measures 107x47mm. Left kidney measures 108x51mm. There is no evidence of renal calculi, hydronephrosis or mass seen.

Bladder is well distended and shows normal wall thickness. No evidence of intra-luminal mass or calculi.

Prostate gland is normal in size. It has smooth outlines and normal reflectivity. Estimated volume is around 19cc.

There is no evidence of ascites.

No evidence of any gross bowel mass seen.

No evidence of any aorto-caval or mesenteric root lymphadenopathy.

Appendix cannot be imaged. No mass or collection in right iliac fossa.

CONCLUSION: No sonographic abnormality is seen.

Mehul Prajapati

DR. MEHUL PRAJAPATI
CONSULTANT RADIOLOGIST

