



ਭਾਰਤ ਸਰਕਾਰ
Unique Identification Authority of India

ਦਾਖਿਲੇ ਦੀ ਪਛਾਣ / Enrollment No.: 2063/30911/08701

To
ਦੀਪਕ ਥਾਪਰ
Deepak Thapar
S/O Prem Parkash Thapar
Mohalla Purhiraan
Hoshiarpur
Hoshiarpur
Hoshiarpur Hoshiarpur
Punjab 146001
9417248356

12/08/2011
359861317



MA818613178FT



ਤੁਹਾਡਾ ਆਧਾਰ ਨੰਬਰ / Your Aadhaar No. :

6517 5171 2435

ਮੇਰਾ ਆਧਾਰ, ਮੇਰੀ ਪਛਾਣ



ਭਾਰਤ ਸਰਕਾਰ

Unique Identification Authority of India

ਦੀਪਕ ਥਾਪਰ
Deepak Thapar
ਜਨਮ ਮਿਤੀ / DOB : 09/02/1962
ਪੁਰਸ਼ / Male



6517 5171 2435

ਮੇਰਾ ਆਧਾਰ, ਮੇਰੀ ਪਛਾਣ

[Handwritten Signature]

[Handwritten Signature]

Dr. KAPIL GUPTA
MD
MEDICAL SPECIALIST
KAPIL HOSPITAL
NEAR NEW COURTS, JALANDHAR CITY
PMC-35401



KAPIL HOSPITAL

Multispeciality, Comprehensive & Intensive Care Centre
A Centre approved for Cashless Hospitalization by all Insurance Companies/TPAs/GIPSA
Civil Lines, Rajinder Nagar, opp. Commissioner's Office, Jalandhar City.(PB.)-144 001



Phone : 0181-2230822, 2235822
Telefax : 0181-2230822 (R)2456833
e-mail : guptakapil.12@gmail.com
Website: www.kapilhospital.com

NABH ACCREDITED HOSPITAL

Page No.1

NAME	DEEPAK THAPER	DATE	07/02/2022
FATHER NAME	P. P. THAPER.		
AGE	59/Yrs	HOSPITAL ID	50/22
SEX	Male		
MARITAL STATUS	Married	EXAMINED BY	Dr. KAPIL GUPTA

PERSONAL HISTORY

HISTORY OF PRESENTING ILLNESS :	Nothing Significant
PAST HISTORY	Nothing Significant

DIET	Non-Vegetarian	BOWELS	Normal
APPETITE	Good	MICTURITION	Normal
SLEEP	Normal	HABITS	SMOKING: Nil
ALLERGY	Nil		ALCOHOL: Nil

PHYSICAL EXAMINATION

HEIGHT	1173 cm	VISION	Cataract lens -2.25 B/E
WEIGHT	80 Kg	Chest:104/108cm	
BP	140/80 mmhg	Abdomen:100cm	COULOUR VISION - Normal
PULSE	72/mnt	Dental check up	Normal
RESP. RATE	18/mnt		
TEMP	97.6° F		
SKIN	Normal		

Handwritten signature

KAPIL GUPTA
MEDICAL SPECIALIST
KAPIL HOSPITAL
19 NEW COURTS, JALANDHAR



KAPIL HOSPITAL

Multispeciality, Comprehensive & Intensive Care Centre
A Centre approved for Cashless Hospitalization by all Insurance Companies/TPAs/GIPSA
Civil Lines, Rajinder Nagar, opp. Commissioner's Office, Jalandhar City.(PB.)-144 001



Phone : 0181-2230822, 2235822
Telefax : 0181-2230822 (R)2456833
e-mail : guptakapil.12@gmail.com
Website: www.kapilhospital.com

NABH ACCREDITED HOSPITAL

Page No.2

	JVP	Normal
	APEX BEAT	5 th ICS mid clavicular line
CVS	THRILLS	Absent
	HEART SOUNDS	Normal
	MURMURS	Absent

	TRACHEAL POSITION	Central
	SHAPE OF CHEST	Normal
RS	MOVEMENTS	Equal Bilateral
	BREATH SOUNDS	Vesicular
	ADVENTITIOUS SOUNDS	Absent

	TENDERNESS	Nil
	LIVER	Normal
ABDOMEN	SPLEEN	Not Palpable
	KIDNEY	Normal
	FREE FLUID	Absent
	BOWEL SOUND	Normal
	HERNIAL ORIFICES	Normal

	HIGHER MENTAL FUNCTION	Normal
	CRANIAL NERVES	Normal
CNS	SENSORY SYSTEMS	Normal
	MOTER SYSTEMS	No Abnormality
	REFLEXES	Normal

MUSCULOSKELETAL SYSTEM	Normal
------------------------	--------

IMPRESSION: - CLINICALLY AND INVESTIGATION WISE FIT.

DOCTOR SIGNATURE & SEAL :

DR KAPIL GUPTA
MD

DR. KAPIL GUPTA
MD
MEDICAL SPECIALIST
KAPIL HOSPITAL
NEAR NEW COURTS, JALANDHAR CITY
PMC-35401

1
60 years
Deepak Thaper
Male

07/02/2022 10:02:30
KAPIL HOSPITAL JALANDHAR

Rate 78

PR 142
QRSD 86
QT 363
QTc 414

Opinion
outside group lead.

kyu

--AXIS--
P 46
QRS 62
T 29
12 Lead: Standard Placement

DR. KAPIL GUPTA
MEDICAL SPECIALIST
KAPIL HOSPITAL
NEAR NEW COURTS, JALANDHAR CITY
PMC-35401

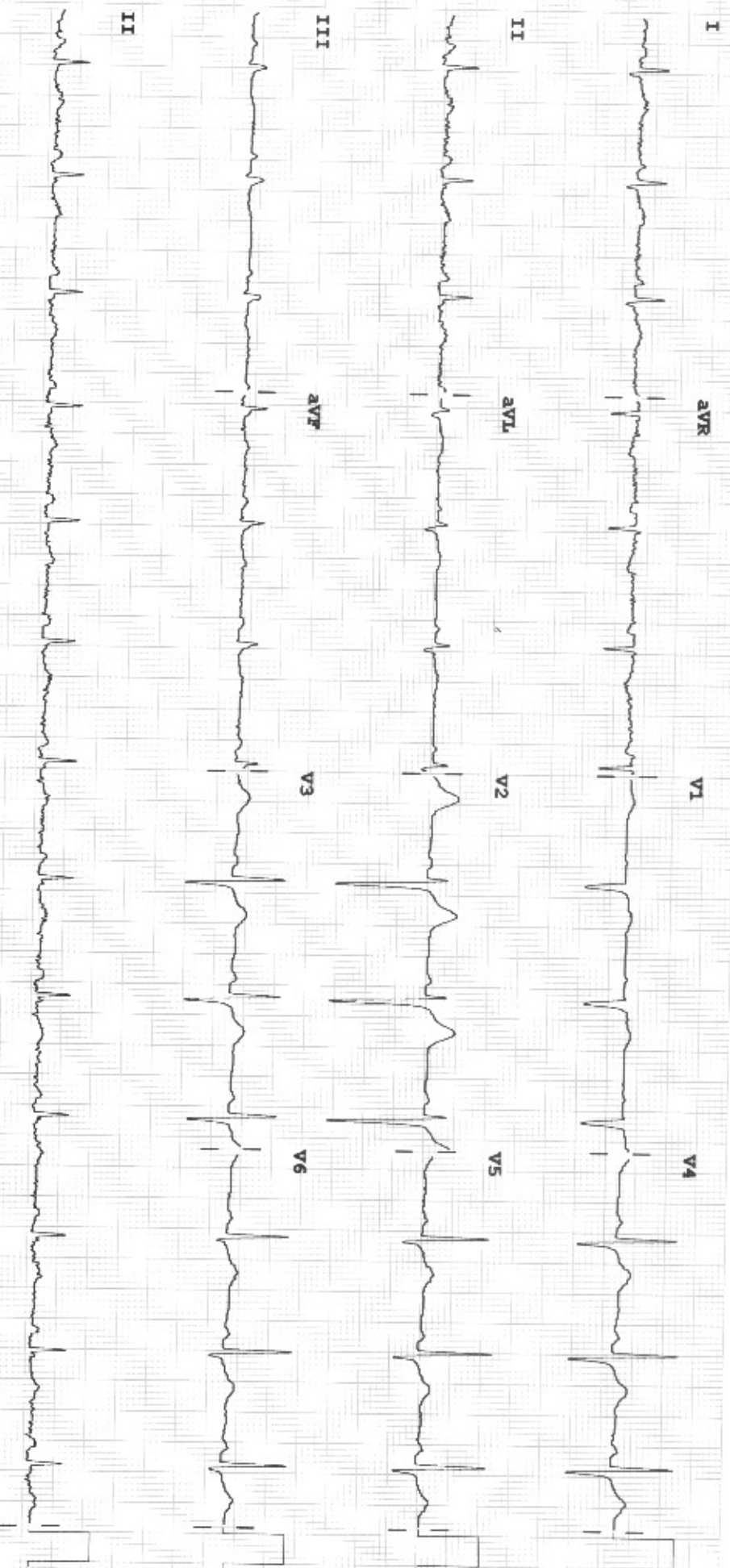

[Handwritten signature]

Device:

Speed: 25 mm/sec

Limb: 10 mm/mV

Chest: 10.0 mm/mV

F 60~0.50~40 Hz W

PH10

CL

P?



K.S. Clinical Lab.

Inside Kapil Hospital

NABH ACCREDITED HOSPITAL

A CENTRE APPROVED FOR CASHLESS HOSPITALIZATION

NEAR NEW COURTS, JALANDHAR CITY.

(Authorised Collection Centre for Dr. Lal Path Lab., Reliance, Metropolis etc.)

Phone : 0181-2230822, 2235822
Telefax : 0181-2230822 (R) 2456833
e-mail : guptakapil.12@gmail.com
Website : www.kapilhospital.in



Client Name:-Mr.Deepak Thaper	Age/Sex: 59Yrs/Male
Date: 07/02/2022	Incharge: Dr N K Sardana MD(Path)
Package Code :-PKG10000246	

Haemogram	Patients Value	Normal Range
Hb	12.8gm/dl	12.0 -14.0 gm/dl
T.L.C	8600/cumm	4000-10000/cumm
D.L.C		
Polymorphs	70%	40-70 %
Lymphocytes	21%	20-40 %
Monocytes	05%	02-06 %
Eosinophils	04%	02-04 %
Basophils	00 %	00-01 %
P.C.V	35.7%	20-45 %
R.B.C	4.84 m/cumm	4-5.5m/cumm
M.C.V	85.9fl	77-93 fl
M.C.H	29.5pg	27-32 pg
M.C.H.C	35.1g/dl	29-35 g/dl
Platelets Count	2,74,000/cumm	1,50,000-4,50,000/cumm
E.S.R	14.0 mm/1st hr	5.0-20.mm/1st hr

Investigations	Patients Value	Normal Range
Blood Sugar(F)	106 mg/dl	70-110 mg/dl
Blood Sugar(PP)	129 mg/dl	80-140 mg/dl
BUN	18 mg/dl	10-25 mg/dl
Blood Urea	32 mg/dl	15-45 mg/dl
S.Creatinine	1.1 mg/dl	0.4-1.2 mg/dl
S.Uric Acid	5.2 mg/dl	2.5-7.5 mg/dl

Lipid Profile	Patients Value	Normal Range
S.Cholesterol	168.0 mg/dl	150-190.0 mg/dl
S.H.D.L.Cholesterol	47.0 mg/dl	29-67.0 mg/dl
S.V.L.D.L.Cholesterol	36.0 mg/dl	05-23.0 mg/dl
S.L.D.L.Cholesterol	85.0 mg/dl	100-140.0 mg/dl
S.Triglycerides	180.0 mg/dl	35-160.0 mg/dl
Chol/HDL Ratio	3.5	<5.0
LDL/HDL Ratio	1.8	

DR. KAPIL GUPTA
MD
MEDICAL SPECIALIST
KAPIL HOSPITAL
NEAR NEW COURTS, JALANDHAR CITY
RMC-35401

Dr. N. K. Sardana

M.D. (Pathology)
Consultant Pathologist (Visiting)

Lab Technician



K.S. Clinical Lab.

Inside Kapil Hospital



Phone : 0181-2230822, 2235822
 Telefax : 0181-2230822 (R) 2456833
 e-mail : guptakapil.12@gmail.com
 Website : www.kapilhospital.in

NABH ACCREDITED HOSPITAL

A CENTRE APPROVED FOR CASHLESS HOSPITALIZATION
 NEAR NEW COURTS, JALANDHAR CITY.

(Authorised Collection Centre for Dr. Lal Path Lab., Reliance, Metropolis etc.)

Client Name:-Mr.Deepak Thaper	Age/Sex: 59Yrs/Male
Date: 07/02/2022	Incharge: Dr N K Sardana MD(Path)
Package Code :-PKG10000246	

Liver Function Test	Patients Value	Normal Range
S.Bilirubin (Total)	0.7mg/dl	0.2-1.0 mg/dl
S.Bilirubin (Direct)	0.3 mg/dl	0.2-0.4 mg/dl
S.Bilirubin (Indirect)	0.4 mg/dl	0.2-0.6 mg/dl
S.G.O.T	24.0 Units/ml	5-35 Units/ml
S.G.P.T	27.0 Units/ml	7-40 Units/ml
S.G.G.T.P	33.0 IU/L	17-70 IU/L
S.Alkaline phosphatase	85.0 U/L	43-240 U/L
S.Total Proteins	6.6 gm/dl	6.0-8.0 gm/dl
S.Albumin	4.2gm/dl	3.8-5.0 gm/dl
S.Globulin	2.4gm/dl	2.3-3.5 gm/dl

Urine Analysis	
Color	Pale Yellow
Sugar	Nil
Sugar(PP)	Nil
Albumin	Nil
Ketones	Nil
Bilirubin	Nil
Urobilinogen	Normal
Leucocyte esterase	Negative
Microscopic Examination/HPF	
Leucocytes/Pus Cells	3-5
R.B.Cs.	Nil
Casts	Nil
Epithelial Cells	Nil
Significant Crystals	Nil
Specific Gravity	1.015
PH	6.5

Dr. KAPIL GUPTA
 MD
 MEDICAL SPECIALIST
 KAPIL HOSPITAL
 NEAR NEW COURTS, JALANDHAR CITY
 PMC-3540

Dr. N. K. Sardana

M.D. (Pathology)
 Consultant Pathologist (Visiting)

Lab Technician



K.S. Clinical Lab.

Inside Kapil Hospital



Phone : 0181-2230822, 2235822
Telefax : 0181-2230822 (R) 2456833
e-mail : guptakapil.12@gmail.com
Website : www.kapilhospital.in

NABH ACCREDITED HOSPITAL

A CENTRE APPROVED FOR CASHLESS HOSPITALIZATION
NEAR NEW COURTS, JALANDHAR CITY.

(Authorised Collection Centre for Dr. Lal Path Lab., Reliance, Metropolis etc.)

Client Name:-Mr.Deepak Thaper	Age/Sex: 59Yrs/Male
Date: 07/02/2022	Incharge: Dr N K Sardana MD(Path)
Package Code :-PKG10000246	

INTERPRETATION:-

Fasting Blood Sugar: 106.0mg/dl (Normal value: 70-110.0 mg/dl)

Clients HbA1c: 5.0% (Normal value (4.0% - 6.0 %))

HBA1C	NORMAL RANGE	
	Non Diabetic	4.0% - 6.0%
	Good Control	6.1% - 8.0%
	Poor Control	8.1% - 9.0%
	Unsatisfactory	>9%

Note:-

- 1. A three monthly monitoring is recommended in diabetics.
- 2. Since HbA1c concentration represents the integrated values for blood glucose over the preceding 6-10 weeks and is not affected by daily glucose flocculation, exercise and recent food intake, it is a more useful tool for monitoring diabetics.

Clinical Use:-

- Clinical management of diabetes mellitus through routine monitoring.
- Assess compliance with therapeutic regimen.

Report Completed:-

Test Requested:

GLYCOSYLATED HEMOGLOBIN/HbA1c.


Lab Technician

Dr. KAPIL GUPTA
MD
MEDICAL SPECIALIST
KAPIL HOSPITAL
NEAR NEW COURTS, JALANDHAR CITY
PMC-35401
Dr. N. K. Sardana
M.D. (Pathology)
Consultant Pathologist (Visiting)



K.S. Clinical Lab.

Inside Kapil Hospital



Phone : 0181-2230822, 2235822
Telefax : 0181-2230822 (R) 2456833
e-mail : guptakapil.12@gmail.com
Website : www.kapilhospital.in

NABH ACCREDITED HOSPITAL

A CENTRE APPROVED FOR CASHLESS HOSPITALIZATION
NEAR NEW COURTS, JALANDHAR CITY.

(Authorised Collection Centre for Dr. Lal Path Lab., Reliance, Metropolis etc.)

Client Name:-Mr.Deepak Thaper	Age/Sex: 59Yrs/Male
Date: 07/02/2022	Incharge: Dr N K Sardana MD(Path)
Package Code :-PKG10000246	

Stool Examination	
Gross Examination	
Colour	Brownish
Blood	Absent
Mucous	Absent
Reaction	Acidic
Viscosity	Formed
Microscopic Examination	
Trophozoites	Absent
Ova/Egg	Absent
Prec Cyst	Absent
Cyst	Absent
Entamoeba Histolitica (E H Cyst)	Absent
PH	6.0
Occult Blood	Negative


Lab Technician

DR. KAPIL GUPTA
MD
MEDICAL SPECIALIST
KAPIL HOSPITAL
NEAR NEW COURTS, JALANDHAR CITY
PMC-35401
Dr. N. K. Sardana
M.D. (Pathology)
Consultant Pathologist (Visiting)



K.S. Clinical Lab.

Inside Kapil Hospital



Phone : 0181-2230822, 2235822
 Telefax : 0181-2230822 (R) 2456833
 e-mail : guptakapil.12@gmail.com
 Website : www.kapilhospital.in

NABH ACCREDITED HOSPITAL

A CENTRE APPROVED FOR CASHLESS HOSPITALIZATION
 NEAR NEW COURTS, JALANDHAR CITY.

(Authorised Collection Centre for Dr. Lal Path Lab., Reliance, Metropolis etc.)

Client Name:-Mr.Deepak Thaper	Age/Sex: 59Yrs/Male
Date: 07/02/2022	Incharge: Dr N K Sardana MD(Path)
Package Code :-PKG10000246	

THYROID FUNCTION TEST:

<u>Investigation</u>	<u>Observed Value</u>	<u>Unit</u>	<u>Biological ReferenceInterval</u>
Thyroid Panel-1			
T3 (Total)	79.21	ng/dl	70-204 First Trimester:81-190 Second Trimester:100-260 Third Trimesters:100-260
T4 (Total)	6.6	µg/dl	5.0-12.5
TSH (Ultrasensitive)	4.2	µIU/ML	0.45-4.5 First Trimester : 0.1-2.5 Second Trimester : 0.2-3.0 Third Trimester :0.3-3.0

References:1.Interpretaion of thyroid function tests.Dayan et al.
 THELANCET.Vol357.Febuary24,2001.
 2.Laboratory Evaluation of Thyroid function,India Thyroid Guidelines,
 JAPI, January 2011,Vol.59

---END OF REPORT---

DR. KAPIL GUPTA
 MD
 MEDICAL SPECIALIST
 KAPIL HOSPITAL
 NEAR NEW COURTS, JALANDHAR CITY
 PMC-35401

Lab Technician

Dr. N. K. Sardana
 M.D. (Pathology)
 Consultant Pathologist (Visiting)



KAPIL HOSPITAL

Phone : 0181-2230822, 2235822
Telefax : 0181-2230822 (R)2456833
e-mail : guptakapil.12@gmail.com
Website: www.kapilhospital.com

Multispeciality, Comprehensive & Intensive Care Centre
A Centre approved for Cashless Hospitalization by all Insurance Companies/TPAs/GIPSA
Civil Lines, Rajinder Nagar, opp. Commissioner's Office, Jalandhar City.(PB.)-144 001



NABH ACCREDITED HOSPITAL

ULTRA SONOGRAPHY REPORT

Patient Name: Mr. Deepak Thaper	Age/Sex: 59Yrs/ Male
PART Scanned:- ABDOMEN	Sonography Window :- Good/Bad/Reasonable
Non fasting	07/02/2022

Liver is enlarged in size to 12.9cm, shape, outline and show areas of hyperechogenicity S/O fatty liver. No sol. is seen. I.H.B.R. are normal. Portal vein is 10.6. No pathology seen in Porta.

Gall Bladder is normal in size. Walls are thick and more than 1mm in size. There are multiple small calculi in lumen of gall bladder without post acoustic shadow. To be repeated on fasting- ? calculi ? adenomyosis ? GB mass

Common Bile Duct is normal in calibre. No obstruction /mass/calculus could be seen up to the length scanned.

Pancreas is normal in size, shape, outline and echopattern. PD is normal. No sol. seen. Peripancreatic region is normal.

Spleen is normal in size and echopattern. No sol. seen. Splenic vein is normal in size. No collaterals could be seen.

Kidneys: Both kidneys are normal in size, shape, outline and parenchymal echopattern. Cortico medullary distinction is well maintained bilaterally. Central echoes are compact. No calculi/hydronephrosis seen in both kidneys. Peri renal area is normal Rt kidney 9.8x 3.8cm, Lt kidney 9.6 x 3.1cm.

Ureters: seem to be normal upto the parts scanned.

Urinary Bladder is normal. No calculus/mass is seen. UB wall is normal. vesicles are Psoas muscles seem to be normal.

Bowel loops: Right iliac region seem to be grossly normal. No sol. seen. No free fluid/gross lymphadenopathy noted.

Pleural: spaces are normal.


Prostate: is enlarged in size to 46 gm capsule intact, no nodules

IMPRESSION: Early Fatty Liver Changes With Chololelithiasis ?

Adenomyosis With BPH. (Grade-III)

Advise: Repeat USS fasting/CECT abdomen

Date: 07/02/2022


Dr Kapil Gupta
MD
DR. KAPIL GUPTA
MD
MEDICAL SPECIALIST
KAPIL HOSPITAL
NEAR NEW COURTS, JALANDHAR CITY
PMC-35401



KAPIL HOSPITAL

Phone : 0181-2230822, 2235822
Telefax : 0181-2230822 (R)2456833
e-mail : guptakapil.12@gmail.com
Website: www.kapilhospital.com

Multispeciality, Comprehensive & Intensive Care Centre
A Centre approved for Cashless Hospitalization by all Insurance Companies/TPAs/GIPSA
Civil Lines, Rajinder Nagar, opp. Commissioner's Office, Jalandhar City.(PB.)-144 001



NABH ACCREDITED HOSPITAL

Client Name:Mr. Deepak Thaper	Age/Sex:59Yrs/Male
Date: 07/02/2022	Incharge:Dr.Kapil Gupta MD
Package Code:PKG10000247	

X-RAY CHEST REPORT

REPORT:

- Trachea is centrally placed.
- Heart size is normal along with all normal .
- Both costo – phrenic and cardio – phrenic angles are clear.
- Both lungs clear and no parenchymal destruction or lesion seen.
- No any Retro – sternal or mediastinal soft tissue abnormality seen.
- Both domes of diaphragms are normal with well delineated cupulae and margins.
- Normal sub – diaphragmatic stomach shadow noticed.
- Broncho – vascular shadows are normal both side.
- Hilar region both side normal.

OPINION/IMPRESSION:-

No cardiopulmonary lesion seen.

Dr KAPIL GUPTA MD
Medical & Heart Specialist

Dr. KAPIL GUPTA
MD
MEDICAL SPECIALIST
KAPIL HOSPITAL
NEAR NEW COURTS, JALANDHAR CITY
PMC-35401