

Customer Name	MS.KALA M	Customer ID	MED110827678
Age & Gender	43Y/FEMALE	Visit Date	25/12/2021
Ref Doctor	MediWheel		

ABDOMINO-PELVIC ULTRASONOGRAPHY

LIVER is normal in size and shows diffuse fatty changes. No evidence of focal lesion or intrahepatic biliary ductal dilatation. Hepatic and portal vein radicals are normal.

GALL BLADDER shows normal shape and has clear contents. Gall bladder wall is of normal thickness. CBD is of normal calibre.

PANCREAS has normal shape, size and uniform echopattern. No evidence of ductal dilatation or calcification.

SPLEEN shows normal shape, size and echopattern.
No demonstrable Para -aortic lymphadenopathy.

KIDNEYS move well with respiration and have normal shape, size and echopattern.
Cortico- medullary differentiations are well made out. No evidence of calculus or hydronephrosis.

The kidney measures as follows:

	Bipolar length (cms)	Parenchymal thickness (cms)
Right Kidney	9.6	1.5
Left Kidney	10.7	1.5

URINARY BLADDER shows normal shape and wall thickness. It has clear contents. No evidence of diverticula.

UTERUS is anteverted and normal in size. It has uniform myometrial echopattern.

Endometrial thickness measures 7mm

Uterus measures as follows: LS: 9.8cms AP: 3.8cms TS: 4.9cms.

OVARIES are normal in size, shape and echotexture. No focal lesion seen.

Ovaries measure as follows: **Right ovary:** 2.6 x 2.0cms **Left ovary:** 2.8 x 1.5cms

POD & adnexae are free.

No evidence of ascites/pleural effusion.

IMPRESSION:

➤ **GRADE I FATTY INFILTRATION OF LIVER.**

CONSULTANT RADIOLOGISTS
DR. H.K. ANAND
A/gp


DR. APARNA



CLUMAX DIAGNOSTICS

--- A MEDALL COMPANY ---

Date 25-Dec-2021 9:29 AM

Customer Name : **MS.KALA M**DOB : **13 Nov 1978**Ref Dr Name : **MediWheel**Age : **43Y/FEMALE**Customer Id : **MED110827678**Visit ID : **421100127**

Email Id :

Phone No : **9902068799**Corp Name : **MediWheel**

Address :

Package Name : **Mediwheel Full Body Health Checkup Female Above 40**

S.No	Modality	Study	Accession No	Time	Seq	Signature
1	LAB	BLOOD UREA NITROGEN (BUN)				
2	LAB	CREATININE				
3	LAB	GLUCOSE - FASTING				
4	LAB	GLUCOSE - POSTPRANDIAL (2 HRS)				
5	LAB	GLYCOSYLATED HAEMOGLOBIN (HbA1c)				
6	LAB	URIC ACID				
7	LAB	LIPID PROFILE				
8	LAB	LIVER FUNCTION TEST (LFT)				
9	LAB	THYROID PROFILE/ TFT(T3, T4, TSH)				
10	LAB	URINE GLUCOSE - FASTING				
11	LAB	URINE GLUCOSE - POSTPRANDIAL (2 Hrs)				
12	LAB	COMPLETE BLOOD COUNT WITH ESR				
13	LAB	URINE ROUTINE				
14	LAB	PAP SMEAR BY CONVENTIONAL METHOD				
15	LAB	STOOL ANALYSIS -				

		BUN/CREATININE RATIO				
		BLOOD GROUP & RH TYPE (Forward Reverse)				
18	OTHERS	Treadmill / 2D Echo	IND127991714690			
19	OTHERS	physical examination	IND127991715279			
20	US	ULTRASOUND ABDOMEN	IND127991715292			
21	OTHERS	Gynaecologist consultation	IND127991715704			
22	MAMMOGRAPHY	MAMMOGRAPHY-BOTH BREASTS	IND127991716054			
23	OTHERS	Dental Consultation	IND127991716289			
24	OTHERS	EYE CHECKUP	IND127991717756			
25	X-RAY	X RAY CHEST	IND127991718659			
26	ECG	ELECTROCARDIOGRAM ECG	IND127991718721			
27	OTHERS	Consultation Physician	IND127991718736			

Registered By
(POOJA.SHEKAR)

Customer Name	MS.KALA M	Customer ID	MED110827678
Age & Gender	43Y/FEMALE	Visit Date	25/12/2021
Ref Doctor	MediWheel		

X-ray mammogram (mediolateral oblique and craniocaudal views) followed by Sonomammography was performed.

MAMMOGRAPHY OF BOTH BREASTS

Both breasts show symmetrical fibro glandular fatty tissue.

No evidence of focal soft tissue lesion.

No evidence of cluster micro calcification.

Subcutaneous fat deposition is within normal limits.

SONOMAMMOGRAPHY OF BOTH BREASTS

Both breasts show normal echopattern.

No evidence of focal solid / cystic areas in either breast.

No evidence of ductal dilatation.

Few lymphnodes with maintained fatty hilum are noted in both axillae.

IMPRESSION:

➤ NO SIGNIFICANT ABNORMALITY.

ASSESSMENT: BI-RADS CATEGORY -1

DR. H.K. ANAND
CONSULTANT RADIOLOGISTS

A/gp


DR. APARNA

BI-RADS CLASSIFICATION

<u>CATEGORY</u>	<u>RESULT</u>
0	Assessment incomplete. Need additional imaging evaluation
1	Negative. Routine mammogram in 1 year recommended.
2	Benign finding. Routine mammogram in 1 year recommended.
3	Probably benign finding. Short interval follow-up suggested.
4	Suspicious. Biopsy should be considered.
5	Highly suggestive of malignancy. Appropriate action should be taken.



KALA M
MED110827678

25.12.2021 12:06:43
CLUMAX DIAGNOSTICS
THIPPASANDRA
BANGALORE

78 bpm
-- / -- mmHg

Normal ECG
14

Female

QRS : 74 ms
QT / QTcBaz : 332 / 378 ms
PR : 150 ms
P : 106 ms
RR / PP : 770 / 769 ms
P / QRS / T : 50 / 33 / 25 degrees



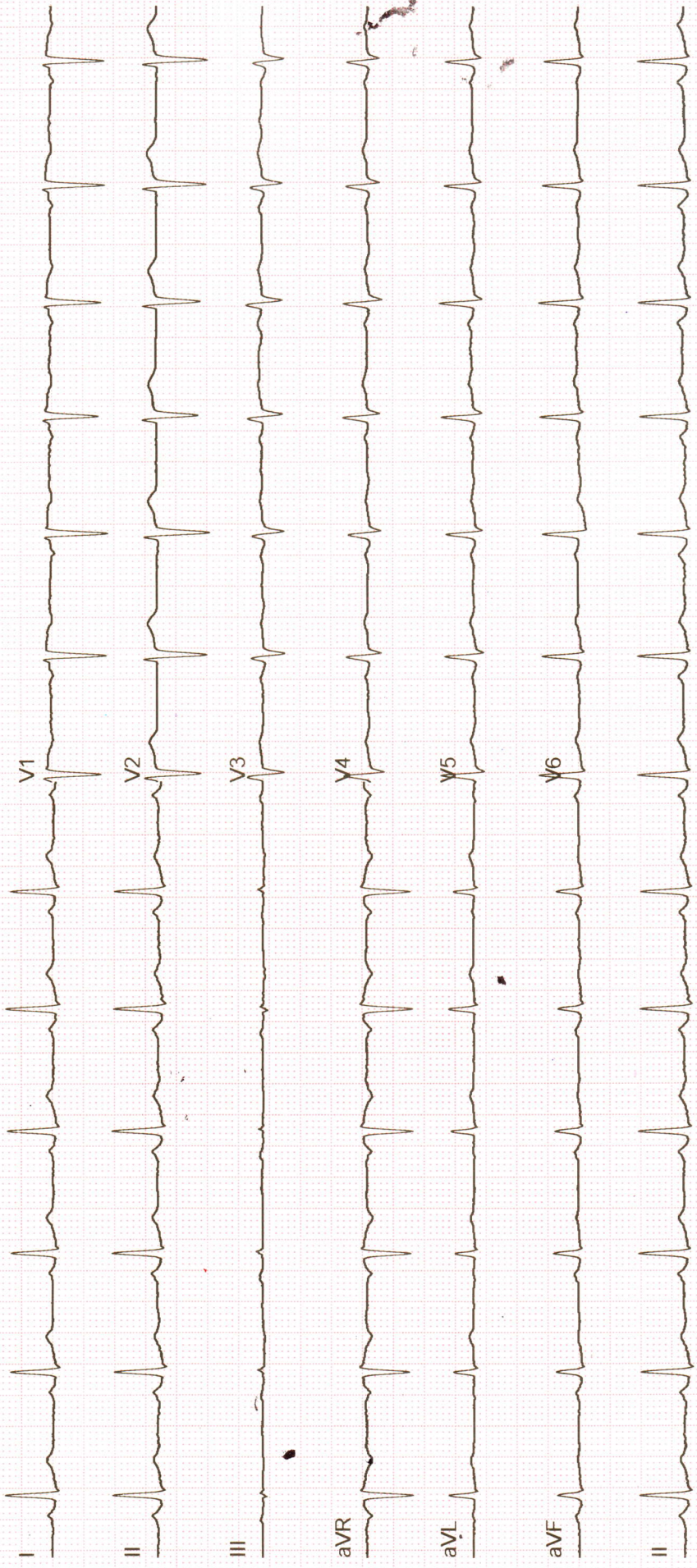

Name	KALA M	Customer ID	MED110827678
Age & Gender	43Y/F	Visit Date	Dec 25 2021 9:29AM
Ref Doctor	MediWheel		

X- RAY CHEST PA VIEW

Bilateral lung fields appear normal.

Cardiac size is within normal limits.

Bilateral hilar regions appear normal.

Bilateral domes of diaphragm and costophrenic angles are normal.

Visualised bones and soft tissues appear normal.

IMPRESSION:

- **No significant abnormality detected.**

DR. H.K. ANAND

DR. SHWETHA S

DR. CHARUL


DR. APARNA

CONSULTANT RADIOLOGISTS

