



# MURUGAN HOSPITALS

HEALING HANDS



## LAB REPORT

Patient Name : Mr. CHANDRASEKHARAN RAJA  
Age / Gender : 63-Years / Male  
UHID ID : MH20210033170  
Doctor Name : Dr. ARUN PRAKASH

OP Report No. : INVA2103502  
Bill No. : INV2105983  
Sample Date : 11/12/2021 - 04:30 PM  
Report Date : 11/12/2021 - 05:21 PM

Test Name	Result	Units	Reference Interval
<b>HAEMATOLOGY</b>			
<b>Complete Blood Cell Count(CBC)</b>			
HAEMOGLOBIN	15.7	gms/dl	male :13.0 - 17.0 female :12.0 - 15.0
PACKED CELL VOLUME	48.7	%	male : 40 - 50 female : 36 - 46
RBC COUNT	<u>5.50</u>	millions cells/cu.mm	female: 3.8 - 4.8 male : 4.5 - 5.5
TOTAL WBC	6,400	Cells/Cumm	4,000 - 11,000
<b>Differential Count</b>			
NEUTROPHILS	<u>69</u>	%	40 - 65
LYMPHOCYTES	<u>26</u>	%	30-50
EOSINOPHILS	05	%	01-06
MONOCYTES	<u>00</u>	%	1-10
BASOPHILS	00	%	0-2
ESR 60 MTS	<u>03</u>	mm	5 - 20
PLATELET COUNT	2.37	Lakhs/cumm	1.5 - 4.5
MCV	88.6	fL	76 - 96
MCH	28.5	pg	27 - 32
MCHC	32.2	gms/dl	30 - 36

INTERPRETATION: Test done on automated three part cell counter, all abnormal results are reviewed and confirmed microscopically.

**BLOOD GROUPING & RH TYPING** " A " POSITIVE

**Healing Hearts and Lives**

264/125, Kilpauk Garden Road, Kilpauk, Chennai - 600 010.  
Phone : +91 44 4644 8989 / 75500 53335 | Email : muruganhosp@gmail.com  
Website : www.muruganhospitals.in





# MURUGAN HOSPITALS

HEALING HANDS



## LAB REPORT

Patient Name : Mr. CHANDRASEKHARAN RAJA  
 Age / Gender : 63-Years / Male  
 UHID ID : MH20210033170  
 Doctor Name : Dr. ARUN PRAKASH

OP Report No. : INVA2103502  
 Bill No. : INV2105983  
 Sample Date : 11/12/2021 - 04:30 PM  
 Report Date : 11/12/2021 - 05:21 PM

Test Name	Result	Units	Reference Interval
-----------	--------	-------	--------------------

### BIO CHEMISTRY

BLOOD SUGAR FASTING	96	mgs/dl	70-110
BLOOD SUGAR POST PRANDIAL	108	mgs/dl	80- 160
SERUM CREATININE	1.0	mg/dl	0.7-1.4
SERUM URIC ACID	5.0	mg/dl	male 3.1-7.0 , female 2.5-5.6

### LIPID PROFILE

TOTALCHOLESTEROL	208	mg/dl	< 200
TRIGLYCERIDE	187	mg/dl	< 150
HDL	45	mg/dl	35 - 80
VLDL	<u>37</u>	mg/dl	2 to 30
LDL	126	mg/dl	<130
CHOLESTEROL/ HDL RATIO	4.6	mg/dl	

**Healing Hearts and Lives**

264/125, Kilpauk Garden Road, Kilpauk, Chennai - 600 010.  
 Phone : +91 44 4644 8989 / 75500 53335 | Email : muruganhosp@gmail.com  
 Website : www.muruganhospitals.in





# MURUGAN HOSPITALS

HEALING HANDS



## LAB REPORT

Patient Name : Mr. CHANDRASEKHARAN RAJA  
 Age / Gender : 63-Years / Male  
 UHID ID : MH20210033170  
 Doctor Name : Dr. ARUN PRAKASH

OP Report No. : INVA2103502  
 Bill No. : INV2105983  
 Sample Date : 11/12/2021 - 04:30 PM  
 Report Date : 11/12/2021 - 05:21 PM

Test Name	Result	Units	Reference Interval
<b>LIVER FUNCTION TEST</b>			
BILLIRUBIN(TOTAL)	0.9	mg/dl	0.0 -1.0
BILLIRUBIN(DIRECT)	0.2	mg/dl	0.1- 0.30
BILLIRUBIN(INDIRECT)	0.7	mg/dl	0.2-0.8
SGOT	19	IU/L	0-38
SGPT	23	IU/L	0.0-40
ALKALINE PHOSPHATASE	57	IU/L	40-140 4-6Years 93-309 13-15Years 74-390
TOTAL PROTEIN	7.6	gm/dl	6.6-8.7
ALBUMIN	4.6	gm/dl	3.5 - 5.5
GLOBULIN	3.0	gm/dl	2.0-3.5
AG RATIO	1.5		
GAMMA G T	28	U/L	male<49 female<32
BLOOD UREA NITROGEN	14	mg/dl	7-21
HBA1C	5.5	%	normal: <6.0 good control: 6.1-7.0 fair control: 7.1- 8.0 poor control:8.1 -10.0 unsatisfactory: >10.0

**Healing Hearts and Lives**

264/125, Kilpauk Garden Road, Kilpauk, Chennai - 600 010.  
 Phone : +91 44 4644 8989 / 75500 53335 | Email : muruganhosp@gmail.com  
 Website : www.muruganhospitals.in





# MURUGAN HOSPITALS

HEALING HANDS



## LAB REPORT

Patient Name : Mr. CHANDRASEKHARAN RAJA  
 Age / Gender : 63-Years / Male  
 UHID ID : MH20210033170  
 Doctor Name : Dr. ARUN PRAKASH

OP Report No. : INVA2103502  
 Bill No. : INV2105983  
 Sample Date : 11/12/2021 - 04:30 PM  
 Report Date : 11/12/2021 - 05:21 PM

Test Name	Result	Units	Reference Interval
<b><u>CLINICAL PATHOLOGY</u></b>			
URINE SUGAR (PP)	NIL		
<b>URINE ROUTINE</b>			
COLOUR	PALE YELLOW		
APPEARANCE	CLEAR		
REACTION	ACIDIC		
SUGAR	NIL		
ALBUMIN	NIL		
<b>DEPOSITES</b>			
PUS CELLS	1 - 2	/ HPF	
EPI CELLS	1 - 2	/ HPF	
RBC COUNT	NIL	/ HPF	
CAST	NIL		
CRYSTALS	NIL		
OTHERS	NIL		

NITHYALAB

Verified by

\*\*\* End of Report \*\*\*



**Healing Hearts and Lives**

264/125, Kilpauk Garden Road, Kilpauk, Chennai - 600 010.  
 Phone : +91 44 4644 8989 / 75500 53335 | Email : muruganhosp@gmail.com  
 Website : www.muruganhospitals.in





# MURUGAN HOSPITALS

HEALING HANDS



## LAB REPORT

Patient Name : Mr. CHANDRASEKHARAN RAJA  
Age / Gender : 63-Years / Male  
UHID ID : MH20210033170  
Doctor Name : Dr. ARUN PRAKASH

OP Report No. : INVA2103502  
Bill No. : INV2105983  
Sample Date : 11/12/2021 - 04:30 PM  
Report Date : 12/12/2021 - 11:06 AM

Test Name	Result	Units	Reference Interval
<b>ENDOCRINOLOGY</b>			
T3	0.541	ng/ml	0.52-1.85
T4	6.359	ug/dl	5.0 -13.0 ug/dl
TSH	2.001	uIU/ml	0.39 - 6.16 uIU/ml

SHENBAGAVALLI

Verified by

\*\*\* End of Report \*\*\*



**Healing Hearts and Lives**

264/125, Kilpauk Garden Road, Kilpauk, Chennai - 600 010.  
Phone : +91 44 4644 8989 / 75500 53335 | Email : muruganhosp@gmail.com  
Website : www.muruganhospitals.in





# MURUGAN HOSPITALS

HEALING HANDS



## LAB REPORT

Reg.ID : I - 32707  
Patient Name : MR. CHANDRASEKHAR RAJA  
Contact No : -  
Age : 63 (Male)  
Referral : DR. ARUN PRAKASH S.  
Source : MURUGAN HOSPITALS  
Report ID : 49040

Reg. Date : Dec 11, 2021, 05:18 p.m.  
Sample Date : Dec 11, 2021, 05:20 p.m.  
Report Date : Dec 11, 2021, 07:46 p.m.  
Print Date : Dec 12, 2021, 10:42 a.m.  
Sample ID :   
1921120336

Test Description	Value(s)	Reference Range
------------------	----------	-----------------


### TEST REPORT

#### IMMUNOLOGY

PSA - TOTAL (Method/Sample : ECLIA/Serum)	: 2.30 ng/mL	0.0 - 4.0
--	--------------	-----------

\*\*END OF REPORT\*\*



  
Dr. Hema Vaneeswari, C., MD  
CONSULTANT PATHOLOGIST

Note: All Lab test values are subjective and may have variation in context to age, gender and clinical status. The reference values given are a guidance, all variations in test values are to be interpreted with clinical correlation and physicians advice only.

Verified By / Date Time : - / Dec 12, 2021, 10:42 a.m.

**Healing Hearts and Lives**

264/125, Kilpauk Garden Road, Kilpauk, Chennai - 600 010.  
Phone : +91 44 4644 8989 / 75500 53335 | Email : muruganhosp@gmail.com  
Website : www.muruganhospitals.in



To :

The Chief Doctor,  
Mungam Hospital,  
Chennai.

From :


Chandrasekharan Raja,  
24, Shanti Str, Ch-82.

11/12/21

Sir,

\* Sir, please to give stool sample  
as part of the medical examination.  
Kindly avoid this test.

Regards,



(Chandrasekharan Raja)





# MURUGAN HOSPITALS

HEALING HANDS



## SCAN REPORT

NAME : Mr.CHANDRASEKHARANRAJAN

UHID NO : MH20210033170

AGE / SEX: 63 YEARS /MALE

DATE : 11 - 12- 2021

CONSULTANT: DR. ARUN PRAKASH

OP/IP :OUT PATIENT

### CHEST XRAY PA VIEW

- Trachea is in midline.
- Hila appear Normal.
- Mediastinal shadow appears normal.
- Costophrenic&Cardiophrenic angles appear free.
- Cardiothoracic ratio is within normal limits.
- Lungs fields appear clear
- Bony thorax and soft tissue appear normal

### IMPRESSION:

- No significant abnormality noted.



CONSULTANT RADIOLOGIST

Healing Hearts and Lives

264/125, Kilpauk Garden Road, Kilpauk, Chennai - 600 010. Phone : +91 44 4644 8989 / 75500 53335  
Email : muruganhosp@gmail.com | Website : www.muruganhospitals.in





# MURUGAN HOSPITALS

HEALING HANDS

11/12/2024

Mr. Chandrasekharan Raja

Dental Carvers ⊕.

Throat Normal

Tonsils Normal

No Ear discharge



264/125, Kilpauk Garden Road, Kilpauk, Chennai - 600 010.

☎ : +91 44 4644 8989 / 75500 53335 email : muruganhosp@gmail.com

Website : www.muruganhospitals.in





# MURUGAN HOSPITALS

HEALING HANDS

Date : 11/12/2021

NAME OF PATIENT : MR.CHANDRASEKHARAN RAJAN

AGE : 63/ Y/MALE

Nil visual complaints

O/E

V/A

OD : 6/6 N6

OS : 6/6 N6

Within normal limits in both eyes.

### IMPRESSION :

- Nil ophthalmic problem



Medical Officer



ID : 2112110000	DataTime: 2021-12-11 00:13	Hospital: MURUGAN HOSPITALS
Name: MR CHANDRASEKARANRAJ	Age : 62	Height : 171 cm
Sex : Male	BP : 140/80 mmHg	Weight : 80 kg
Divisions:	Bed No. :	Hospital No. :
HR 90 bpm	RV5/SV1 amp 1.184/0.758mV	Minnesota Code
P-Dur/PR int 90/138ms	RV5+SV1 amp 1.942mV	5-2-1(aVL)
QRS Dur 88 ms	RV6/SV2 amp 1.120/1.343mV	9-4-2(V4)
QT/QTc int 326/399 ms		
P/QRS/T axis 58/37/102 °		Diagnosis Info
		800: Sinus Rhythm
		***Normal ECG***

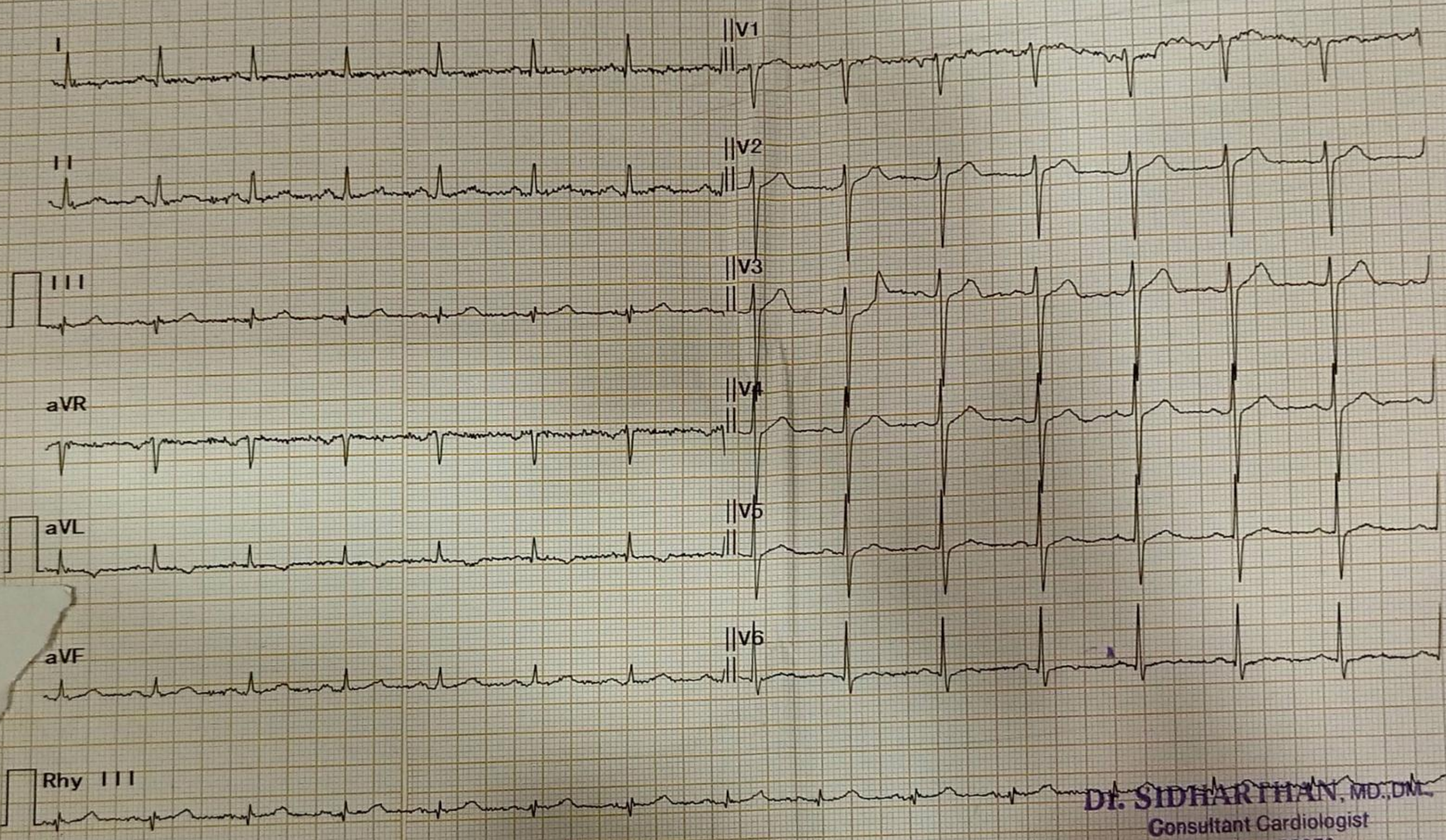

*(Handwritten signature)*

Diagnosis for reference, ask your doctor to confirm  
 AUTO PRINT 6X2+1R 90bpm 10 mm/mV 0.50Hz-45Hz AC 50Hz 25 mm/sec Confirmed By: **DR. SIDHARTHAN, MD, DM**  
 Consultant Cardiologist  
 Reg. No. 62979





## SCAN REPORT

NAME : MR.CHANDRASEKARAN RAJAN  
AGE / SEX : /MALE  
CONSULTANT: DR. ARUN PRAKASH

UHID NO : MH20210033170  
IP / OP NO: OUTPATIENT  
DATE : 11-12-2021

### ULTRA SOUND SCAN OF ABDOMEN

**LIVER:** Mildly enlarged in size and measures- 15.6 cm and increased in echotexture. No focal lesions are seen. No dilatation of intra-hepatic biliary radicals present. Hepatic veins and IVC appear normal. Portal vein is normal in caliber. Common bile duct is normal in caliber.

**GALL BLADDER:** Contracted.

**PANCREAS:** Normal in size and echotexture. No focal lesions are seen. No evidence of calculi or calcifications. No evidence of pancreatic duct dilation.

**PARA AORTIC AREAS:** Aorta and IVC appear normal. No evidence of para aortic lymphadenopathy.

**SPLEEN:** Normal in size and measures 9.2 cm. Normal in echotexture. No evidence of focal lesions.

**RIGHT KIDNEY:** Measures 9.7 x 4.7 cm and is normal in size and echotexture. Cortico medullary differentiation is well maintained. There is no calculus hydronephrosis or mass.

**LEFT KIDNEY:** Measures 10.3 x 3.6 cm and is normal in size and echotexture. Cortico medullary differentiation is well maintained. There is no calculus or hydronephrosis or mass.

**Healing Hearts and Lives**

264/125, Kilpauk Garden Road, Kilpauk, Chennai - 600 010. Phone : +91 44 4644 8989 / 75500 53335  
Email : muruganhosp@gmail.com | Website : www.muruganhospitals.in



**URINARY BLADDER:** Normal in size, contour and wall thickness. There is no evidence of calculus or mass. No vesical diverticulum present.

**PROSTATE:** Normal in size and echotexture. Measures 3.2 X 3.0 X 2.8 cm and approximate volume being 20 cc. Seminal vesicles appear normal.

No ascites present. No retroperitoneal lymphadenopathy present.

**IMPRESSION:**

- Mild hepatomegaly with fatty infiltration.
- No other significant abnormality.



**Dr. SAKTHI, MDRD.**  
**Consultant Radiologist.**





# MURUGAN HOSPITALS

HEALING HANDS



## ECHO CARDIOGRAM REPORT

NAME : MR. CHANDRASEKARAN RAJAN

UHID NO:MH20210033170

AGE&SEX : 63Y /MALE

IP/OP : OUTPATIENT

CONSULTANT: DR. ARUN PRAKASH

DATE : 11-12-2021

### 2D PLAX (mm)

RV - 25 mm  
AO - 29 mm  
LA - 33 mm

### COLOR DOPPLER

Normal

### M-Mode (mm)

IVS - 08 mm  
PW - 08 mm  
LVD - 42 mm  
LVS - 27 mm  
EF - 66 %  
FS - 36 %

### DOPPLER (m/sec)

MITRAL E - 0.5 m/s  
MITRAL A - 0.9 m/s  
PULMONARY - 0.6 m/s  
AORTIC - 0.9 m/s  
TRICUSPID - 0.3 m/s

### IMPRESSION:

No RWMA  
Normal LV Systolic function  
Grade I left ventricular diastolic dysfunction  
Normal RV function  
No pulmonary hypertension  
No pericardial effusion  
No clot/ Vegetation.



DR.SIDHARTHAN MD.,DM.,  
CONSULTANT CARDIOLOGIST

Healing Hearts and Lives

264/125, Kilpauk Garden Road, Kilpauk, Chennai - 600 010.  
Phone : +91 44 4644 8989 / 75500 53335 | Email : muruganhosp@gmail.com

Website : www.muruganhospitals.in



**UNION OF INDIA Driving Licence (Tamil Nadu)**

DL. No. **TN05 20040007786**

 Date of Issue **06-08-2004** Valid Till **11-01-2026**

Date of Birth **05-01-1958** Blood Group **A+**

Name **CHANDRA SEKARAN RAJA**

Son/Daughter/Wife of **CHANDRA SEKARAN N**





*Handwritten signature*

**TND04442901** **TN05 20040007786**

 **LMV**  
**08-07-2016**

 **MCWG**  
**06-08-2004**

Address  
**19A SHANTHI STREET  
VETRI NAGAR EXTN CHENNAI  
CHENNAI, CHENNAI, TN 600082**

Badge Date  
Badge No.



Signature of Issuing Authority  
**TN05 CHENNAI NORTH RTO**

Holder's Signature

Form 7 Rule 16(2)



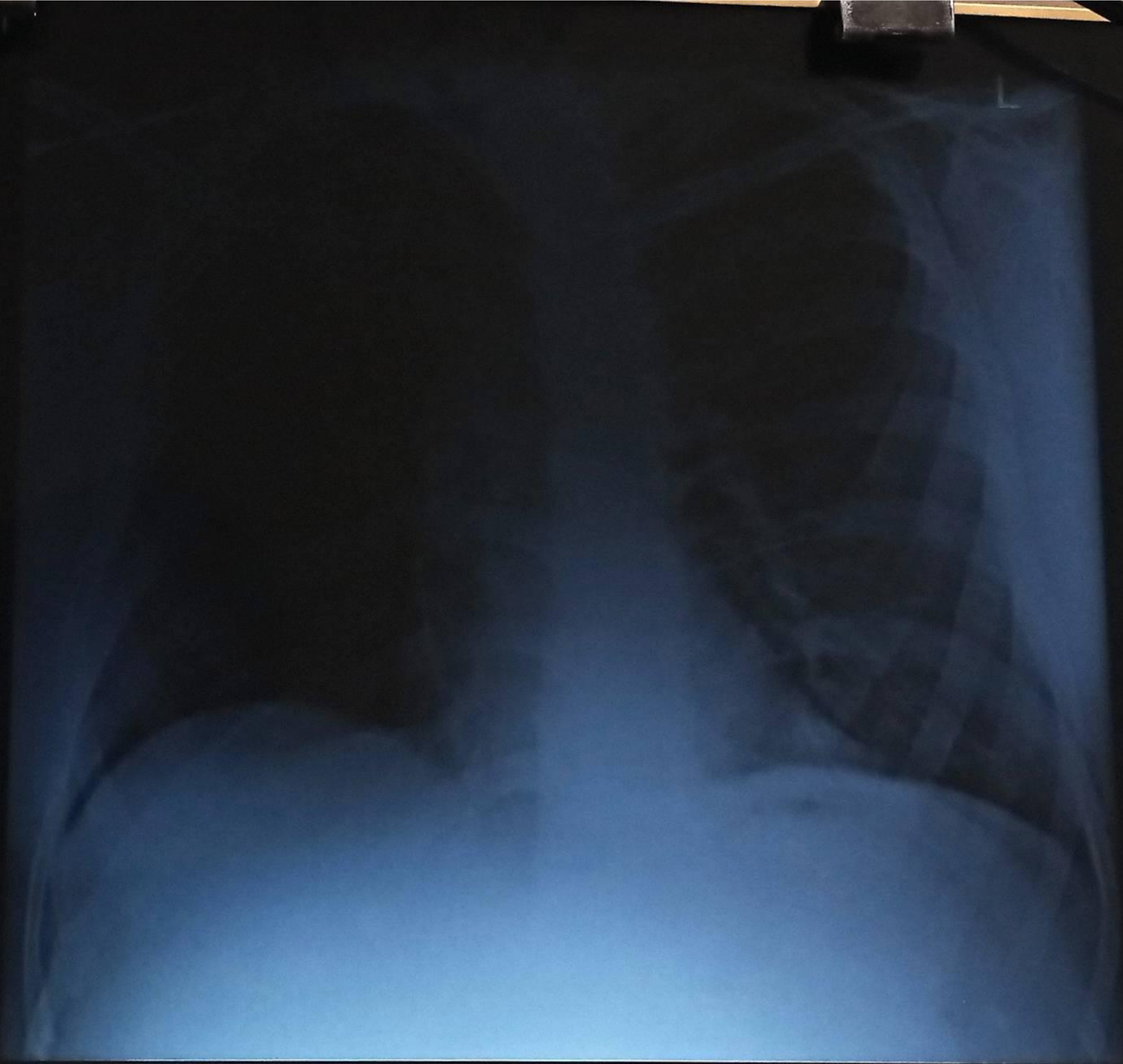

MR.CHANDRASEKHARAN RAJA 63YRS 33170 CHEST-PA 11-12-2021  
MURUGAN HOSPITALS, KILPAUK,CHENNAI-10 PH NO: 7550053335/ 46448989