



**DEPT. OF APOLLO HEALTH CHECK**

**CASE RECORD**

Name :	Mrs Shobha V	Age :	51 yrs	Sex : M/F	<input checked="" type="checkbox"/> F
Age :		UHID :	253228		

**Physical Examination**

<b>General :</b>	Build	Height	145cm	Weight	67.7kg	BMI :	
	Anaemia	Icterus		Cyanosis		Clubbing	
		Oedema		Glands			

**HEAD & NECK :**

Temp → 97.3°F  
 SpO<sub>2</sub> → 100%

**ENT :**

**CVS :**

Heart Rate & Rhythm 79 bpm.

B.P. : Supine

Sitting

Standing

153/90  
 mmHg

Chest shape

Heart Sounds

Murmurs

Thrills

**RS :**

Rate & Type

Breath Sounds



**DEPARTMENT OF RADIOLOGY**

<b>Patient's Details</b> :	Mrs. SHOBHA V	F	51 Years
<b>UHID</b> :	AHS.0000253229	<b>Ward/Bed No.</b> :	AHC /
<b>I.P.No./Bill No.</b> :	AHSHC41963	<b>Scanned on</b> :	22-Oct-2022
<b>Accession Number</b> :	10391.122113042	<b>Reported On</b> :	12:4
<b>Referring Doctor</b> :			22-Oct-2022
			13:37

**X-RAY CHEST – PA VIEW**

**X-ray No:** 1314

**Clinical Information:** Health checkup.

**FINDINGS:**

Lung fields are clear.  
 Cardia appears normal.  
 Costophrenic angles appear normal on both sides.  
 Domes of the diaphragm appear normal.  
 Both hila are unremarkable.

**IMPRESSION:**

- No significant abnormality noted on the chest radiograph.

**Dr. Mohammed Hashim Rashid**  
**Radiologist**  
**Dept. of Radiology & Imaging**

---END OF THE REPORT---

N.B. : This is only a professional opinion and not the final diagnosis. Radiological investigations are subject to variations due to technical limitations. Hence, correlation with clinical findings and other investigations should be carried out to know true nature of illness.



## YOUR CLINICAL TEST RESULTS

**Mrs. SHOBHA V**

FEMALE / 51 Yrs / AHS.0000253229 / AHSHC41963

MEDIWHEEL FULL BODY HC FEMALE ABOVE 40

Date : 22/10/2022

### ERYTHROCYTE SEDIMENTATION RATE (ESR)

Test Name	Result	Unit	Level	Range
ERYTHROCYTE SEDIMENTATION RATE (ESR) [Capillary photometry]	18	mm/1st hr	●	0-20

### STOOL ROUTINE

Test Name	Result	Unit	Level	Range
Color : (Physical examination)	BROWNISH			
Consistency :	Semi Solid			
Reaction:	Acidic			7.2-7.8
Blood : (Peroxidase-Automated)	NEGATIVE			
Mucus:	Absent			
Pus Cells (Microscopy)	2-4 /h.p.f	/HPF		0-5
RBC (Microscopy)	Nil	Cells/hpf		
Ova:	Absent			
Cysts:	Absent			
Trophozoite	Absent			
Yeast Cells	Yeast Cells Not Seen			
Vegetable Matter	Absent			

### URINE ROUTINE (CUE)

Test Name	Result	Unit	Level	Range
Color : (Physical examination)	PALEYELLOW			
<span style="display: inline-block; width: 10px; height: 10px; background-color: black; border-radius: 50%; margin-right: 5px;"></span> Within Normal Range <span style="display: inline-block; width: 10px; height: 10px; background-color: gray; border-radius: 50%; margin-right: 5px; margin-left: 20px;"></span> Boderline High/Low <span style="display: inline-block; width: 10px; height: 10px; background-color: black; border-radius: 50%; margin-right: 5px; margin-left: 20px;"></span> Outside Range				



## YOUR CLINICAL TEST RESULTS

**Mrs. SHOBHA V**

FEMALE / 51 Yrs / AHS.0000253229 / AHS41963

MEDIWHEEL FULL BODY HC FEMALE ABOVE 40

Date : 22/10/2022

Appearance (Physical examination)	CLEAR			
Volume : (Physical examination)	30	ml		
pH (Double indicator- Automated)	7.0		●	5.5-7.0
Specific Gravity (Pka change- Automated)	1.010		●	1.005-1.025
Protein : (Protein error of indicator- Automated)	NEGATIVE			
Glucose: (GOD-POD - Automated)	NEGATIVE			
Ketone (Rothera - Automated)	NEGATIVE			
Bile Pigments: (Diazotization-Automated)	NEGATIVE			
Urobilinogen (Ehrlich reaction- Automated )	NORMAL			
Blood : (Peroxidase-Automated)	1+			
Nitrate: (Greiss reaction- Automated)	NEGATIVE			
Leucocyte Esterases (Hydrolysis - Automated)	NEGATIVE			
RBC (Microscopy)	4-6 /h.p.f	Cells/hpf		
Pus Cells (Microscopy)	2-4 /h.p.f	/HPF		0-5
Epithelial Cells (Microscopy)	2-4 /h.p.f			
Casts: (Microscopy)	NIL			
Crystals: (Microscopy)	NIL			

### CBC

Test Name	Result	Unit	Level	Range
Hemoglobin (Photometry)	14.1	g/dL	●	11.5-15.5
	● Within Normal Range	● Boderline High/Low	● Outside Range	



## YOUR CLINICAL TEST RESULTS

**Mrs. SHOBHA V**

FEMALE / 51 Yrs / AHS.0000253229 / AHSHC41963

MEDIWHEEL FULL BODY HC FEMALE ABOVE 40

Date : 22/10/2022

Test Name	Result	Unit	Level	Range
RBC COUNT (Electrical impedance)	5.13 *	x(10) <sup>12</sup> /l	●	3.7-4.8
Packed cell volume (Calculated)	42	%	●	34-46
WBC Count (Impedance)	6.9	x(10) <sup>9</sup> /l	●	4-11
Neutrophils (Flowcytometry/ Microscopy)	50	%	●	40-80
Lymphocytes (Flowcytometry/ Microscopy)	40	%	●	20-40
Monocytes (Flowcytometry/ Microscopy)	08	%	●	2-10
Eosinophils (Flowcytometry/ Microscopy)	02	%	●	1-6
Basophils (Flowcytometry/ Microscopy)	00	%	●	0-2
Platelet Count (Electrical impedance)	181	x(10) <sup>9</sup> /l	●	150-450

### BLOOD GROUPING AND TYPING (ABO and Rh)

Test Name	Result	Unit	Level	Range
BLOOD GROUP	B			
Rh (D) Type:	POSITIVE			
Method:	COLUMN AGGLUTINATION			

### LIVER FUNCTION TEST (PACKAGE)

Test Name	Result	Unit	Level	Range
ALT(SGPT) - SERUM	42 *	U/L	●	5-35

● Within Normal Range    ● Borderline High/Low    ● Outside Range



## YOUR CLINICAL TEST RESULTS

**Mrs. SHOBHA V**

FEMALE / 51 Yrs / AHS.0000253229 / AHS HC41963

MEDIWHEEL FULL BODY HC FEMALE ABOVE 40

Date : 22/10/2022

Test Name	Result	Unit	Level	Range
ALBUMIN - SERUM	4.4	g/dL	●	3.5-5.2
GLOBULIN - SERUM - CALCULATED	3.2	g/dL	●	2.0-4.0
ALBUMIN:GLOBULIN (RATIO) - CALCULATED	1.4		●	0.8-2.0

Test Name	Result	Unit	Level	Range
ALKALINE PHOSPHATASE - SERUM	86.7	U/L	●	30.0-120.0

Test Name	Result	Unit	Level	Range
AST (SGOT) - SERUM	31	U/L	●	5-35

Test Name	Result	Unit	Level	Range
BILIRUBIN, TOTAL - SERUM	0.6	mg/dL	●	0.3-1.20

### NEPHROLOGY RENAL PROFILE (FASTING)

Test Name	Result	Unit	Level	Range
CHLORIDE - SERUM	104	mmol/L	●	101-109.0

### LIPID PROFILE TEST (PACKAGE)

Test Name	Result	Unit	Level	Range
Total Cholesterol	274 *	mg/dL	●	0-200

● Within Normal Range    ● Boderline High/Low    ● Outside Range



## YOUR CLINICAL TEST RESULTS

**Mrs. SHOBHA V**

FEMALE / 51 Yrs / AHS.0000253229 / AHSHC41963

MEDIWHEEL FULL BODY HC FEMALE ABOVE 40

Date : 22/10/2022

### NEPHROLOGY RENAL PROFILE (FASTING)

Test Name	Result	Unit	Level	Range
CREATININE - SERUM	0.57	mg/dL	●	0.51-0.95

### LIVER FUNCTION TEST (PACKAGE)

Test Name	Result	Unit	Level	Range
GGTP: GAMMA GLUTAMYL TRANSPEPTIDASE - SERUM	26	U/L	●	10-38

### NEPHROLOGY RENAL PROFILE (FASTING)

Test Name	Result	Unit	Level	Range
Glucose - Plasma (Fasting)	87	mg/dL	●	74-100
Glucose - Plasma (Fasting)	87	mg/dL	●	74-100

### GLUCOSE - SERUM / PLASMA (POST PRANDIAL)

Test Name	Result	Unit	Level	Range
Glucose - Plasma (POST PRANDIAL)	108	mg/dL	●	80-140

### GLYCOSYLATED HEMOGLOBIN (HBA1C) - WHOLE BLOOD

Test Name	Result	Unit	Level	Range
Glycosylated Hemoglobin (HbA1c)	4.9	%	●	4.0-6.0

### LIPID PROFILE TEST (PACKAGE)

● Within Normal Range    ● Borderline High/Low    ● Outside Range



## YOUR CLINICAL TEST RESULTS

**Mrs. SHOBHA V**

FEMALE / 51 Yrs / AHS.0000253229 / AHS41963

MEDIWHEEL FULL BODY HC FEMALE ABOVE 40

Date : 22/10/2022

Test Name	Result	Unit	Level	Range
HDL CHOLESTEROL - SERUM	64 *	mg/dL	●	"Low : <40High: >59"

Test Name	Result	Unit	Level	Range
LDL Cholesterol (Direct LDL)	205 *	mg/dL	●	0-100

### NEPHROLOGY RENAL PROFILE (FASTING)

Test Name	Result	Unit	Level	Range
POTASSIUM - SERUM	4.7	mmol/L	●	3.5-5.1

### LIVER FUNCTION TEST (PACKAGE)

Test Name	Result	Unit	Level	Range
PROTEIN TOTAL - SERUM	7.6	g/dL	●	6.3-8.1

### NEPHROLOGY RENAL PROFILE (FASTING)

Test Name	Result	Unit	Level	Range
SODIUM - SERUM	139	mmol/L	●	136-146

### THYROID PROFILE - I(T3,T4 AND TSH)

Test Name	Result	Unit	Level	Range
TOTAL T3: TRI IODOTHYRONINE - SERUM	149	ng/dL	●	87-178

● Within Normal Range    ● Boderline High/Low    ● Outside Range



## YOUR CLINICAL TEST RESULTS

**Mrs. SHOBHA V**

FEMALE / 51 Yrs / AHS.0000253229 / AHSHC41963

MEDIWHEEL FULL BODY HC FEMALE ABOVE 40

Date : 22/10/2022

Test Name	Result	Unit	Level	Range
TOTAL T4: THYROXINE - SERUM	10.27	µg/dL	●	4.87-11.72

### LIPID PROFILE TEST (PACKAGE)

Test Name	Result	Unit	Level	Range
Triglycerides - Serum	183 *	mg/dL	●	0-150
TOTAL CHOLESTEROL/HDL CHOLESTEROL RATIO(Calculated)	3.3		●	0.0-100

### THYROID PROFILE - I(T3,T4 AND TSH)

Test Name	Result	Unit	Level	Range
THYROID STIMULATING HORMONE [TSH]	4.58	µIU/mL	●	0.35-4.94

### NEPHROLOGY RENAL PROFILE (FASTING)

Test Name	Result	Unit	Level	Range
UREA - SERUM / PLASMA	18.8	mg/dL	●	8.00-19.00

Test Name	Result	Unit	Level	Range
URIC ACID - SERUM	7.00 *	mg/dL	●	2.60-6.00

### LIPID PROFILE TEST (PACKAGE)

Test Name	Result	Unit	Level	Range
	● Within Normal Range		● Boderline High/Low	● Outside Range



## YOUR CLINICAL TEST RESULTS

**Mrs. SHOBHA V**

FEMALE / 51 Yrs / AHS.0000253229 / AHS41963

MEDIWHEEL FULL BODY HC FEMALE ABOVE 40

Date : 22/10/2022

VLDL CHOLESTEROL - SERUM:	37 *	mg/dl	●	10-35
---------------------------	------	-------	---	-------

### LIVER FUNCTION TEST (PACKAGE)

Test Name	Result	Unit	Level	Range
BILIRUBIN CONJUGATED (DIRECT) - SERUM	0.1	mg/dL	●	0.0-0.4
BILIRUBIN INDIRECT - SERUM - CALCULATED	0.5	mg/dL	●	0.1-1.0

### NEPHROLOGY RENAL PROFILE (FASTING)

Test Name	Result	Unit	Level	Range
BICARBONATE (HCO <sub>3</sub> ) - SERUM	28		●	21-31

● Within Normal Range      ● Boderline High/Low      ● Outside Range



### Cardiology

**Patient Details** : Mrs. SHOBHA V | Female | 51Yr 0Mth 0Days

**UHID** : AHS.0000253229

**Patient Location:** AHC

**Patient Identifier:** AHSHC41963



**DRN** : 5622129464

**Completed on :** 22-OCT-2022 11:49

**Ref Doctor** : Dr. MHC

### ECHO/TMT - OPTIONAL

#### MEASUREMENTS (M- MODE)

AO :2.8 cms LVID(d):4.22 cms  
 LA :3.5 cms LVID(s):2.91 cms  
 RVID :1.6 cms IVS (d):1.21 cms  
 ESV : 28 ml IVS (s):1.31 cms  
 EDV : 72 ml PW (d):1.32 cms  
 EF : 58 % PW (s):1.35 cms

#### VALVES

Mitral Valve : Normal  
 Aortic valve : Normal  
 Tricuspid Valve : Normal.  
 Pulmonary Valve : Normal.

#### CHAMBERS

Left Atrium : Normal .  
 Right Atrium : Normal.  
 Left Ventricle : Mild LVH  
 Right Ventricle : Normal.

IVS : Intact.  
 IAS : Intact.

Aorta : Normal.  
 Pulmonary Artery : Normal.

#### DOPPLER DATA

Mitral Valve : E -0.56 m/sec A -0.71 m/sec



Mrs. SHOBHA V

AHS.0000253229

AHSHC41963

**ECHO/TMT - OPTIONAL**

Aortic valve : 1.40 m/sec, Mild AR  
Tricuspid Valve : Trivial TR Jet Gradient 20 mmHg, Pasp 30 mmHg  
Pulmonary Valve : 1.02 m/sec

PULMONAR VEINS : Normal

SYSTEMIC VEINS : Normal

IVC : Normal

WALL MOTION ABNORMALITIES : Absent

PERICARDIUM : Normal

VEGETATION/THROMBUS : Normal

OTHER FINDINGS : Nil

**FINAL IMPRESSION**

MILD LVH

NO REGIONAL WALL MOTION ABNORMALITY OF LV AT REST

NORMAL LV SYSTOLIC FUNCTION

GRADE-I LV DIASTOLIC DYSFUNCTION

MILD AR, NO AS

NO LV CLOT / VEGETATION / PE / COA / PAH

--- END OF THE REPORT ---



Dr B.C Srinivas MBBS,MD,DM

Consultant - Cardiology



GE MAC1200 ST , , APOLLO HOSPITAL SHESHADRI PURAM

HR 89 bpm

TEST:

M:

AGE:

Measurement Results:

Interpretation:

QRS	:	82 ms
QT/QTcB	:	370 / 452 ms
PR	:	124 ms
P	:	100 ms
RR/PP	:	670 / 670 ms
P/QRS/T	:	65 / 45 / 60 degrees
QTD/QTcBD	:	26 / 32 ms
Sokolow	:	2.6 mV
NK	:	13



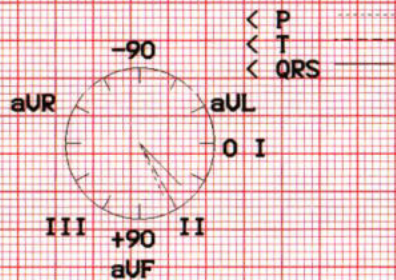

*Mrs. Shobha*  
*Att 253229*

Unconfirmed report.

