



To,

The Coordinator,  
Mediwheel (Arcofemi Healthcare Limited)  
Helpline number: 011- 41195959

Dear Sir / Madam,

**Sub: Annual Health Checkup for the employees of Bank of Baroda**

This is to inform you that the following spouse of our employee wishes to avail the facility of Cashless Annual Health Checkup provided by you in terms of our agreement.

PARTICULARS OF HEALTH CHECK UP BENEFICIARY	
NAME	SUJITA SETHI
DATE OF BIRTH	29-06-1991
PROPOSED DATE OF HEALTH CHECKUP FOR EMPLOYEE SPOUSE	26-08-2021
BOOKING REFERENCE NO.	21S117054100002874S
SPOUSE DETAILS	
EMPLOYEE NAME	MR. SETHI JAGANNATH
EMPLOYEE EC NO.	117054
EMPLOYEE DESIGNATION	HEAD CASHIER "E" _II
EMPLOYEE PLACE OF WORK	LATHI_GANJAM
EMPLOYEE BIRTHDATE	12-05-1990

This letter of approval / recommendation is valid if submitted along with copy of the Bank of Baroda employee id card. This approval is valid from **25-08-2021** till **31-03-2022**. The list of medical tests to be conducted is provided in the annexure to this letter. Please note that the said health checkup is a **cashless facility** as per our tie up arrangement. We request you to attend to the health checkup requirement of our employee's spouse and accord your top priority and best resources in this regard. The EC Number and the booking reference number as given in the above table shall be mentioned in the invoice, invariably.

We solicit your co-operation in this regard.

Yours faithfully,

Sd/-

**Chief General Manager  
HRM Department  
Bank of Baroda**

(Note: This is a computer generated letter. No Signature required. For any clarification, please contact Mediwheel (Arcofemi Healthcare Limited))



भारत सरकार

Government of India



सुजीता सेठी

Sujita Sethi

जन्म तिथि / DOB : 29/06/1991

महिला / Female



9388 7198 0134

आधार - आम आदमी का अधिकार



भारतीय विशिष्ट पहचान प्राधिकरण

Unique Identification Authority of India

पता:

आत्मजा: उच्चव सेठी, वॉर्ड नं. 32,  
उडीया स्कूल मेन रोड, गोदरीपारा,  
चिरिमिरी, गोदरीपारा, गोदरीपारा,  
कोरिया, छत्तीसगढ़, 497555

Address:

D/C. Uchhav Sethi, ward no. 32,  
udiya school men road, godripara,  
chirimiri, Godripara, Godripara,  
Koriya, Chhattisgarh, 497555

9388 7198 0134

1847  
1800 300 1947

help@uidai.gov.in

www  
www.uidai.gov.in





# New NEELACHALA HOSPITAL

*A Promise for Life...*

(AN ISO 9001 : 2008 CERTIFIED HOSPITAL)

<b>NAME</b>	Sujita Sethi	<b>Age/Sex</b>	30Yrs/F
<b>Ref. By.</b>	New Neelachala Hospital	<b>EC No.</b>	21S117054100002874S
<b>Sample.Dt.</b>	28-08-2021	<b>Reporting Dt</b>	30-08-2021

## LIVER FUNCTION TEST (L.F.T)

<u>TEST</u>	<u>OBSERVED VALUE</u>	<u>UNIT</u>	<u>NORMAL VALUE</u>
Total Protein	6.2	g/dl	5.5 - 8.0
Albumin	4.1	g/dl	3.5 - 5.0
Globulin	2:1	g/dl	2.0 - 3.0
A/G Ratio	1.95		
S.G.O.T	18	IU/L	5 - 40
S.G.P.T	22	IU/L	5 - 50
G.G.T.P	24	mg/dl	15 - 40
Serum Bilirubin (Total)	0.6	mg/dl	0.3 - 1.0
(Direct)	0.2	mg/dl	0.0 - 0.3
(Indirect)	0.4	mg/dl	0.2 - 0.8
Alkaline Phosphate	129	IU/ML	60 - 170

## Thyroid Test

<u>TEST</u>	<u>OBSERVED VALUE</u>	<u>UNIT</u>	<u>NORMAL VALUE</u>
T3	0.95	ng/mL	0.6 - 1.81
T4	7.34	ug/dl	4.61 - 14.94
TSH	2.78	IU/ml	0.35 - 5.5

<u>TEST</u>	<u>OBSERVED VALUE</u>	<u>UNIT</u>	<u>NORMAL VALUE</u>
HBA1C	5.2	%	below 6.0%-Normal Value 6.0%-7.0%-Good control 7.0%-8.0%-Fair Control 8.0%-10%-Unsatisfactory Control Above 10%-Poor Control

Swayam Priya Pradhan  
signature  
MB Pathologist  
Regd. No.9431

**N. B. : THIS REPORT IS NOT MEANT FOR MEDICO LEGAL PURPOSE**

KAMAPALI - GOILUNDI LINK ROAD, NEAR NANDIGHOSH APARTMENT, BERHAMPUR - 760 004 (ODISHA)  
CELL : 9438251721, 9337859729



New  
**NEELACHALA HOSPITAL**

*A Promise for Life...*

(AN ISO 9001 : 2008 CERTIFIED HOSPITAL)

<b>NAME</b>	Sujita Sethi	<b>Age/Sex</b>	30Yrs/F
<b>Ref. By.</b>	New Neelachala Hospital	<b>EC No.</b>	21S117054100002874S
<b>Sample.Dt.</b>	28-08-2021	<b>Reporting Dt</b>	30-08-2021

**BIOCHEMICAL TEST**

<u>TEST</u>	<u>OBSERVED VALUE</u>	<u>UNIT</u>	<u>NORMAL VALUE</u>
Fasting Blood Sugar	85.4	mg/dl	70 - 110
Fasting Urine Sugar	0.6	mmol/L	0 - 0.8
2H PPBS	88	mg/dl	> 140
PP Urine Sugar	06	mg/dl	0 - 15
Serum Uric Acid	5.8	mg/dl	3.4 - 7.0
Serum Creatinine	0.8	mg/dl	0.0 - 1.2
Blood Urea Nitrogen	13.2	mg/dl	07 - 20
BUN Ratio	16.5		

**LIPID PROFILE**

<u>TEST</u>	<u>OBSERVED VALUE</u>	<u>UNIT</u>	<u>NORMAL VALUE</u>
Cholesterol	168	mg/dl	130 - 220
Triglycerides	120	mg/dl	50 - 160
HDL Cholesterol	51.4	mg/dl	35 - 70
LDL Cholesterol	92.6	mg/dl	60 - 130
VLDL	32	mg/dl	25 - 50
Cholesterol/HDL Ratio	3.27	mg/dl	< 4.5
LDL/HDL Ratio	1.8		

Swamy Pooja Pradhan  
S. Pooja Pradhan  
Regd. No.9431

**N. B. : THIS REPORT IS NOT MEANT FOR MEDICO LEGAL PURPOSE**

KAMAPALI - GOILUNDI LINK ROAD, NEAR NANDIGHOSH APARTMENT, BERHAMPUR - 760 004 (ODISHA)  
CELL : 9438251721, 9337859729





New  
**NEELACHALA HOSPITAL**

*A Promise for Life...*

(AN ISO 9001 : 2008 CERTIFIED HOSPITAL)

<b>NAME</b>	Sujita Sethi	<b>Age/Sex</b>	30Yrs/F
<b>Ref. By.</b>	New Neelachala Hospital	<b>EC No.</b>	21S117054100002874S
<b>Sample.Dt.</b>	28-08-2021	<b>Reporting Dt</b>	30-08-2021

**HAEMOGRAM REPORT**

<u>INVESTIGATION</u>	<u>RESULT</u>	<u>UNIT</u>	<u>NORMAL VALUE</u>
Hb%	: 12.5	gm%	(11.0 - 15.0 gm%)
TWBC	: 7700	Cumm	(4500-11000/ Cumm)
TRBC	: 4.5	Mill	(4.0- 5.5 Mill/ Cumm)
TPC	: 2.3	Lacs / Cumm	(1.5 - 4.0 Lacs / Cumm)
PCV	: 42	%	(35- 50%)
MCV	: 86	fl	(76 - 96 fl)
MCH	: 29.5	pg	(28 - 32 pg)
MCHC	: 34.4	%	(28 - 43%)
RDW (CV)	: 14.6	%	(13 - 16%)
MPV	: 9.1	fl	(8.0 - 10.5 fl)
PDW	: 8.7	fl	(8.2 - 10.0 fl)

**DIFFERENTIAL COUNT**

<u>INVESTIGATION</u>	<u>RESULT</u>	<u>UNIT</u>	<u>NORMAL VALUE</u>
Neutrophil	66	%	40 - 70
Eosinophil	02	%	01 - 06
Basophil	00	%	00 - 01
Lymphocyte	26	%	15 - 40
Monocyte	06	%	02 - 10

<u>INVESTIGATION</u>	<u>RESULT</u>	<u>UNIT</u>	<u>NORMAL VALUE</u>
ESR	: 16	/mm in 1 <sup>st</sup> hour	05 - 20

Swayam Brwa Pradhan  
Signature  
MD Pathologist  
Regd. No.9431

**N. B. : THIS REPORT IS NOT MEANT FOR MEDICO LEGAL PURPOSE**

KAMAPALI - GOILUNDI LINK ROAD, NEAR NANDIGHOSH APARTMENT, BERHAMPUR - 760 004 (ODISHA)  
CELL : 9438251721, 9337859729



New  
**NEELACHALA HOSPITAL**

*A Promise for Life...*

(AN ISO 9001 : 2008 CERTIFIED HOSPITAL)

<b>NAME</b>	<i>Sujita Sethi</i>	<b>Age/Sex</b>	<i>30Yrs/F</i>
<b>Ref. By.</b>	<i>New Neelachala Hospital</i>	<b>EC No.</b>	<i>21S117054100002874S</i>
<b>Sample.Dt.</b>	<i>28-08-2021</i>	<b>Reporting Dt</b>	<i>30-08-2021</i>

**STOOL ANALYSIS REPORT**

COLOUR	: -	Yellow
CONSISTENCY	: -	Pesty
REACTION	: -	Acidic
MUCUS	: -	Absent
BLOOD	: -	Absent
PARASITS	: -	Adequate
R.B.C.	: -	Not Seen
VEG.CELLS	: -	Present
STARCH	: -	Not Seen
MICROPHAGES	: -	Not Seen
FAT GLOBULES	: -	Not Seen
BACTERIAL FLORA	: -	Reduced.
YEAST/MOULD	: -	Not Seen
SUGAR	: -	Not Seen
OVA/LARVA OF HELMINTUS	: -	Not Seen
CYST.VEG FORMS PROTOZOA	: -	Not Seen
OCCULT BLOOD	: -	Not Seen
PROTOZOA (Cysts/Trochozoites)	: -	Not Seen
HELMINTHES (Ova/Larva)	: -	Not Seen

*Swayam Prava Pradhan*  
S.M.D Pathologist  
Regd. No.9431

**N. B. : THIS REPORT IS NOT MEANT FOR MEDICO LEGAL PURPOSE**

KAMAPALI - GOILUNDI LINK ROAD, NEAR NANDIGHOSH APARTMENT, BERHAMPUR - 760 004 (ODISHA)  
CELL : 9438251721, 9337859729





New  
**NEELACHALA HOSPITAL**

*A Promise for Life...*

(AN ISO 9001 : 2008 CERTIFIED HOSPITAL)

NAME	Sujita Sethi	Age/Sex	30Yrs/F
Ref. By.	New Neelachala Hospital	EC No.	21S117054100002874S
Sample.Dt.	28-08-2021	Reporting Dt	30-08-2021

**URINE ANALYSIS REPORT**

**PHYSICAL EXAMINATION**

VOLUME	:	10 ML.
SPECIFIC GRAVITY	:	1.017
COLOUR	:	PALE YELLOW.
APPEARANCE	:	CLEAR.
TURBIDITY	:	ABSENT.
SEDIMENT	:	ABSENT.
REACTION	:	ACIDIC.

**CHEMICAL EXAMINATION**

ALBUMIN	:	ABSENT.
SUGAR	:	NIL.
PHOSPHATE	:	ABSENT.
ACETONE	:	ABSENT.
BILE SALT	:	ABSENT.
BILE PIGMENT	:	NEGATIVE.
UROBILINOGEN	:	ABSENT.
CHYLE	:	ABSENT.
HAEMATURIA	:	ABSENT.

**MICROSCOPIC EXAMINATION**

EPITHELIAL CELL	:	0 - 3/ H.P.F
PUS CELL	:	2 - 5 / H.P.F
R.B.C	:	NIL.
CAST	:	NIL.
CRYSTAL	:	NIL.
YEAST	:	ABSENT.
OTHERS	:	ABSENT

Swayam Prava Pradhan  
S.M.D. Pathologist  
Regd. No.9431

**N. B. : THIS REPORT IS NOT MEANT FOR MEDICO LEGAL PURPOSE**

KAMAPALI - GOILUNDI LINK ROAD, NEAR NANDIGHOSH APARTMENT, BERHAMPUR - 760 004 (ODISHA)  
CELL : 9438251721, 9337859729

**BHABANI DIAGNOSTIC CENTRE**

Goilundi-Kamapalli Road,  
Infront of Nandighos Apartment, Brahmapur  
Mob. : 9078214639, 7008833151

**PATIENTS NAME: SUJITA SETHI****AGE:30 YRS SEX: F****REFERRED BY : NEELANCHAL HOSPITAL****DATE:27.08.2021****X-RAY CHEST PA / VIEW**

- Tracheas is central.
- Mediastium is central and normal.
- Both lung fields are normal.
- Pulmonary vasculatures are normal.
- Both hila are normal.
- Both CP angle is normal.
- Cardiac size is normal.
- Both domes of diaphragm are normal is position.
- Thoracic cage and soft tissue are normal.

**IMPRESSION : NORMAL STUDY.****PROF: S.N.SAHU****CONSULTANT RADIOLOGIST**

NB. : This report is not valid for medico legal purpose

**ULTRA SOUND, DIGITAL X-RAY, VIDEO ENDOSCOPY, ECG, ALL PATHOLOGICAL INVESTIGATION DONE HERE**



28-08-2021-05

**R**

**L**

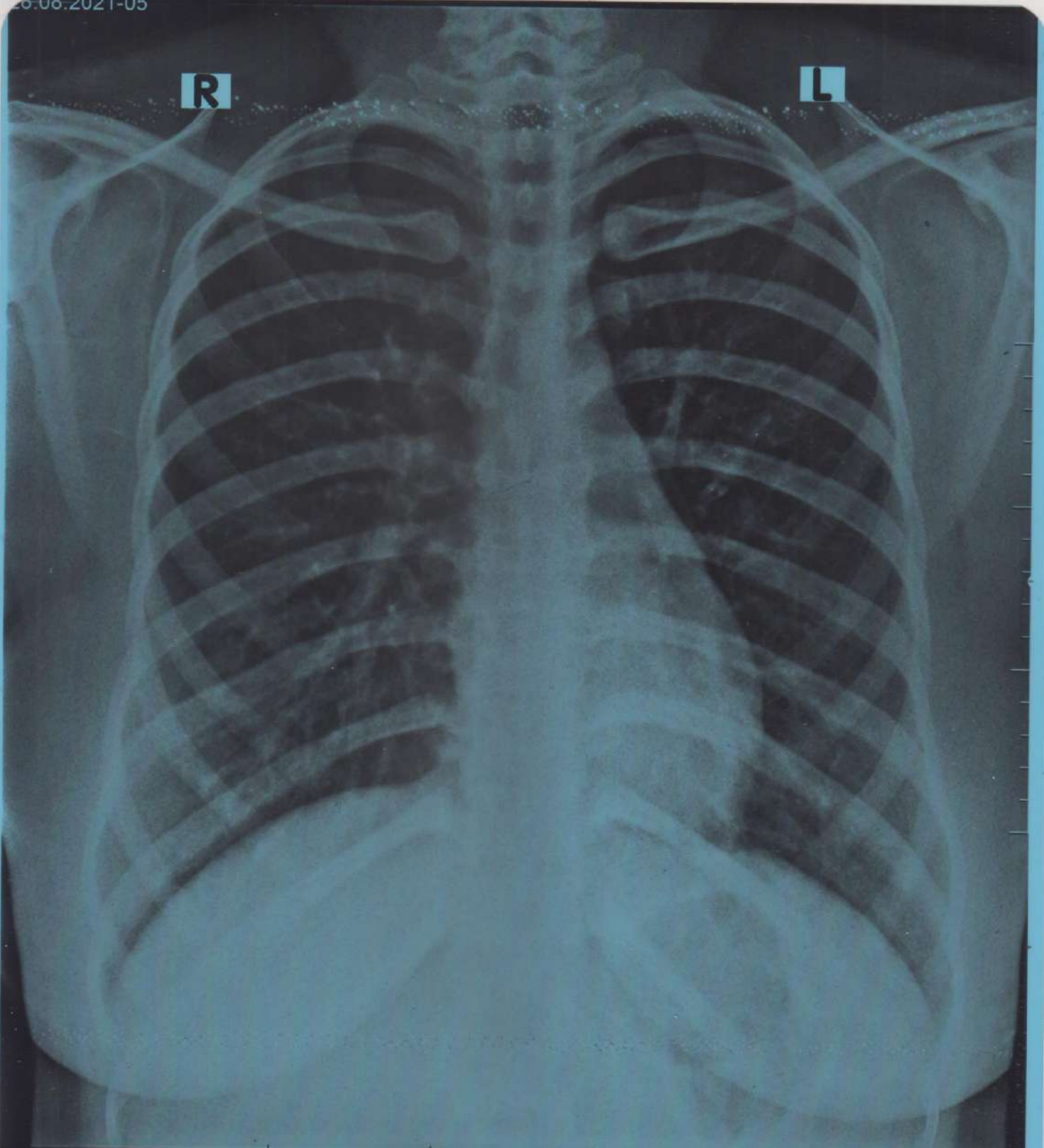

SC: 62 %

28.08.2021-05 SUJITA SETHI , AGE-30 YRS (NEELACHAL HOSPITAL ) FEMALE  
2021.AUG.28, X-RAY CHEST PA VIEW  
BHABANI DIAGNOSTIC CENTER, BERHAMPUR



# BHABANI DIAGNOSTIC CENTRE

Golundi-Kamapalli Road,  
Infront of Nandighos Apartment, Brahmapur  
Mob. : 9078214639, 7008833151

PATIENT NAME : Mrs.SUJITA SETHI

AGE :30Yrs SEX: F

REFERRED BY : NEELANCHAL HOSPITAL

DATE: 31-Aug-21..

## REAL TIME USG SCAN OF ABDOMEN & PELVIS

- LIVER** : Normal in size. Measures 12.9 cm in midclavicular line.  
: Outline and echogenicity normal.  
: No focal lesion seen.  
: Intrahepatic biliary and vascular radicles are normal.
- CBD** : Normal in caliber. Lumen clear.
- GALL BLADDER** : Normal in size.  
: Wall and contents do not show any abnormality.
- PANCREAS** : Size, outline and echogenicity are normal.  
: Peripancreatic planes are well defined.  
: No calcification or ductal dilatation seen.
- KIDNEYS** : RK measures 9.7 cm x 4.2 cm  
: LK measures 9.7 cm x 4.3 cm  
: Size of both kidneys are within normal limits.  
: Corticomedullary differentiation normal with compact central sinus echocomplex.  
: No e/o any calculi or hydronephrotic changes or mass lesion seen.
- SPLEEN** : Measures 9.0 cm from pole to pole.  
: Homogenous parenchymal echopattern.  
: No focal lesion seen.
- LYMPH NODE** : Not enlarged.
- ASCITIS** : No free fluid seen in the abdomen.
- URINARY BLADDER** : Normal in capacity and contour.  
: Walls and contents do not show any abnormality
- UTERUS** : Anteverted and measures 7.8 cm x 4.4 cm x 5.7 cm.  
: Myometrium echo normal. Endometrial thickness normal (7 mm).
- OVARIES** : RO measures 2.6 cm x 1.7 cm.  
: LO measures 2.5 cm x 1.8 cm.  
: Both ovaries are normal in size and echotexture.
- R.I.F** : Rt.ilic fossa appears normal. Appendix not visualized.  
: No focal collection or mass lesion seen.
- AORTA & PARA-AORTIC AREA** : Normal.

**IMPRESSION** : NO SIGNIFICANT ABNORMALITY IS NOTED IN ABDOMEN & PELVIS.

*Needs clinical correlation.*

(Consultant Sonologist)



