

HEALTH CHECKUP REPORT

DATE: 26/11/2022

Patient Name: PUSHPABEN MAKWANA

Age/Gender: 55/F

Reg. No: 3905788

Package: MEDIWHEEL

COMPLAINTS (IF ANY):

- Asymptomatic

HISTORY OF HEALTH STATUS:

- Trouble ligation

PRESENT MEDICATIONS: No

HYPERSENSITIVITY TO ANY DRUG: No

PERSONAL HISTORY:

- Bowel : Regular
- Micturition : Normal
- Sleep : Adequate
- Appetite : Adequate

Diet : Veg + non
Habits : No
Physical Activity/Exercise: Walking

HISTORY OF ILLNESS (WITH PAST MEDICATIONS):

- Lmp :- manopaused

FAMILY HISTORY: No

VITAL SIGNS:

- Pulse : 104/min.
- B.P: 168/102mmHg



PHYSICIAN CONSULTATION:

1) Clinical Impression

- Essential ht
- Pre diabetic
- Sub clinical hypothyroidism

2) Recommendations

- 1 hr walk daily
- Salt restriction in diet
- Dermatologist opinion
- Healthy life style

(DrRashmi chovatia)

OPHTHALMO CONSULTATION:

Best corrected visual acuity

RE

6/6

LE

6/6

(Dr. Jignesh Shah)

DENTAL CONSULTATION:

Adv:

Cleaning

(Dr. Parvin Chandarana)

GYNEC CONSULTATION: done

(Dr. Devang patel)

Please take regular medicine as prescribed by the Doctor. (If given)





20
21
22
23
24
25
26
27
28
29
30
31
32
33
34
35
36
37
38
39
40
41
42
43
44
45
46
47
48
49
50
51
52
53
54
55
56
57
58
59
60
61
62
63
64
65
66
67
68
69
70
71
72
73
74
75
76
77
78
79
80
81
82
83
84
85
86
87
88
89
90
91
92
93
94
95
96
97
98
99
100

Patient ID 321889
Patient Name Mrs. PUSHAPA M MAJWANA
Gender/Age Female/55
Doctor

Dt: 26/11/2022

Rx

	Drug Name	Generic Name		Morning	Afternoon	Evening	Night	Duration
Tab.	OLMIZEST oral	(40 mg)		1	0	0	0	2 Month(s)

Dr. Rashmi Chovatia



Dr. Devang Patel
 MD (Obst. & Gynec) Gold Medalist
 FNB (High Risk Pregnancy & Perinatology)
 First FNB (HRP&P) of Gujarat
 Feto-Maternal Medicine Specialist
 Mobile: +91-98256 88956
 Email : devang.patel@cimshospital.org

Mrs Lakshya Brahmbhatt

Age 52y/f

for health checkup

M/H = Menopause + 3y

D/H - 7500D
 15250

BT / NIL

Md/H = NIL
 Sx/H = NIL

PE = P/A soft
 P/L - uter

MS
 J font
 J ch

~~Adls~~

fy with reports

(A)

Dr. Devang Patel

FOR OPD CONSULTATION ONLY



Marengo CIMS Hospital

CIMS-09

Reg. No : CIMS/A/2022/390572 Visit No : HC/261122/1 [HCV]
 Patient Name : Mrs. PUSHAPA M MAKWANA Age(Y-M-D)/Sex : 55 Y 5 M 25 D. / Female
 Referring Doctor : Dr. CIMS DOCTOR Doctor
 Ward/Room : Bed

ORD/261122/318 Lab No : 2022174527 LSN : 937165 (Whole Blood) Sample Quality : Normal
 Collection Time : 26/11/2022 8:22:39 Arrival : 26/11/2022 9:05:40 Validation Time : 26/11/2022 11:20:26AM

	<u>Result</u>	<u>Unit</u>	<u>Reference Range</u>
CBC With ESR			
TOTAL COUNT			
Hemoglobin <i>(SLS Hemoglobin Detection method)</i>	12.7	g/dl	12.5 - 16.0 g/dl
Total RBC Count <i>(Hydro Dynamic Focusing Method)</i>	4.72	mill/Cmm	4.2 - 5.4 mill/Cmm
HCT <i>(Hydro Dynamic Focusing Method)</i>	38.3	%	37 - 47 %
Total WBC Count <i>(Flow Cytometry)</i>	6760	/Cmm	4000 - 10500 /Cmm
Platelet Count <i>(Hydro Dynamic Focusing Method)</i>	335000	/Cmm	150000 - 450000 /Cmm
DIFFERENTIAL COUNT (by Flow Cytometry)			
Polymorphs	46	%	40 - 70 %
Lymphocytes	46	%	22 - 45 %
Eosinophils	03	%	01 - 04 %
Monocytes	05	%	01 - 08 %
Basophils	00	%	00 - 01 %
Immature Granulocytes	00	%	0 - 2 %
Smear Study	RBCs are Normochromic & Normocytic. Platelets are adequate in number. Malarial Parasites are not seen. No Premature cells are seen.		
BLOOD INDICES (by Calculated Method)			
M.C.V	81.1	fl	78 - 100 fl
M.C.H	28.9	pg	27 - 31 pg
M.C.H.C	33.2	gm/dl	32 - 36 gm/dl
RDW-CV	13.2	%	11.5 - 14.0 %
ESR (Red Cell Aggregation)			
After One Hour	51	mm	0 - 19 mm
Blood Group Rh			
ABO	"B"		

Dr. Manisha Shah
MD (Path & Bact)
Consultant Pathologist
Reg. No. : C-15496

Dr. Jitendra Nayak
MD (Path)
Consultant Pathologist
Reg. No. : G-14786


Dr. Shreya Patel
MD(Path)
Consultant Pathologist



CIMS Hospital Private Limited

Plot No 67/1, Opp. Panchamrut Bunglows, Near Shukan Mall, Off Science City Road, Soia, Ahmedabad - 380060, Gujarat
 ☎ 1800 309 9999 CIN No. U8510GJ2001PTC039962

Reg. No : CIMS/A/2022/390572	VisitNo : HC/261122/1 [HCV]
Patient Name : Mrs. PUSHAPA M MAKWANA	Age(Y-M-D)/Sex : 55 Y 5 M 25 D. / Female
Referring Doctor : Dr. CIMS DOCTOR	Doctor
Ward/Room :	Bed

ORD/261122/318 Lab No : 2022174527 LSN : 937165 (Whole Blood) Sample Quality : Normal
 Collection Time : 26/11/2022 8:22:39 Arrival : 26/11/2022 9:05:40 Validation Time : 26/11/2022 11:20:26AM

Rh POSITIVE

HbA1c (Glycosylated Haemoglobin)

TEST

HbA1c (Glyco-Hb) <i>(Immuno Turbidimetric)</i>	6.11	%	4.8-5.9% Normal 5.9-7.0% Good diabetic control 7.0-10.0% Fair diabetic control >10.0% Poor diabetic control
Mean Plasma Glucose	140.3	mg/dL	80 - 140 mg/dL

*** END OF REPORT ***

Dr. Manisha Shah
MD (Path & Bact)
Consultant Pathologist
Reg. No. : G-15496

Dr. Jitendra Nayak
MD (Path)
Consultant Pathologist
Reg. No. : G 14786



Dr. Shreya Patel
MD(Path)
Consultant Pathologist



Reg. No : CIMS/A/2022/390572 VisitNo : HC/261122/1 [HCV]
 Patient Name : Mrs. PUSHAPA M MAKWANA Age(Y-M-D)/Sex : 55 Y 5 M 25 D. / Female
 Referring Doctor : Dr. CIMS DOCTOR Doctor
 Ward/Room : Bed

ORD/261122/318 Lab No : 2022174528 LSN : 937165 (SERUM) Sample Quality : Normal
 Collection Time : 26/11/2022 8:22:39 Arrival : 26/11/2022 9:05:40 Validation Time : 26/11/2022 11:26:20AM

Liver Function Test

	<u>Result</u>	<u>Unit</u>	<u>Reference Range</u>
Alkaline Phosphatase <i>(PNPP, AMP Buffer Method, Colorimetric)</i>	104.2	U/L	35 - 104 U/L
Billirubin			
Total Billirubin <i>(Diazospecial Iazonium Iron with Blank)</i>	0.21	mg/dL	0.0 - 1.0 mg/dL
Direct Billirubin <i>(Dialzo, (Evelyn Malloy) with Blank)</i>	0.1	mg/dL	0.0 - 0.2 mg/dL
Indirect Billirubin <i>(Calculated from Total and Direct Billirubin)</i>	0.11	mg/dL	0.0 - 0.8 mg/dL
SGPT (ALT) <i>(IFCC without pyridoxal phosphate)</i>	20	U/L	0 - 33 U/L
SGOT (AST) <i>(IFCC without pyridoxal phosphate)</i>	17.2	U/L	0 - 32 U/L
Total Protein			
Total Proteins <i>(Biuret Method)</i>	8.2	gm/dl	6.4 - 8.3 gm/dl
Albumin <i>(Bromocresol Green Colorimetric)</i>	4.89	gm/dl	3.97 - 4.95 gm/dl
Globulin	3.31	gm/dl	2.2 - 3.5 gm/dl
A/G Ratio	1.48		0.9 - 2.1

Dr. Manisha Shah
MD (Path & Bact)
Consultant Pathologist
Reg. No. : G-15/196

Dr. Jitendra Nayak
MD (Path)
Consultant Pathologist
Reg. No. : G-14786



Dr. Shreya Patel
MD (Path)
Consultant Pathologist



CIMS Hospital Private Limited

Plot No 67/1, Opp. Panchamrut Bungalows, Near Shukan Mall, Off Science City Road, Solis, Ahmedabad - 380060, Gujarat.

☎ 1800 309 9999 CIN No. U85110GJ2001PTCG39962

Print By : ankita rainut



**Marengo CIMS
Hospital**

CIMS.ORG

Reg. No : CIMS/A/2022/390572	VisitNo : HC/261122/1 [HCV]
Patient Name : Mrs. PUSHAPA M MAKWANA	Age(Y-M-D)/Sex : 55 Y 5 M 25 D. / Female
Referring Doctor : Dr. CIMS DOCTOR	Doctor :
Ward/Room :	Bed :
ORD/261122/318 Lab No : 2022174528 LSN : 937165 (SERUM)	Sample Quality : Normal
Collection Time : 26/11/2022 8:22:39	Arrival : 26/11/2022 9:05:40 Validation Time: 26/11/2022 11:26:19AM

	Result	Unit	Reference Range
Creatinine <i>(Buffered Jaffe Reaction Kinetic Compensated)</i>	0.5	mg/dL	0.5 - 0.9 mg/dL
Estimated GFR	112.39	mL/min/1.73m2	60 - 102 mL/min/1.73m2
Fasting Glucose <i>(Hexokinase)</i>	108.6	mg/dL	70 - 100 mg/dL
Thyroid Function Test			
TOTAL T3 (T3) * <i>(Electrochemiluminescence Assay)</i>	1.73	ng/ml	0.846 - 2.02 ng/ml
TOTAL T4 (T4) * <i>(Electrochemiluminescence Assay)</i>	10.54	µgm/dl	5.13 - 14.06 µgm/dl
TSH <i>(Electrochemiluminescence Assay)</i>	6.01	µIU/ml	0.27- 4.20 µIU/ml
Advice : FT3,FT4.			
Uric Acid <i>(Uricase Colorimetric Enzymatic)</i>	4.28	mg/dL	2.4 - 5.7 mg/dL

*** END OF REPORT ***

MARENGO CIMS HOSPITAL

Dr. Manisha Shah
MD (Path & Bact)
Consultant Pathologist
Reg. No. : G-15496

Dr. Jitendra Nayak
MD (Path)
Consultant Pathologist
Reg. No. : G-14786


Dr. Shravya Patel
MD(Path)
Consultant Pathologist





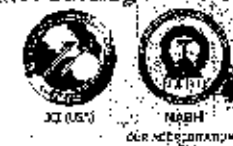

**Marengo CIMS
Hospital**

cims.org

Reg. No : CIMS/AJ/2022/390572	Visit No : HC/261122/1 [HCV]
Patient Name : Mrs. PUSHAPA M MAKWANA	Age(Y-M-D)/Sex : 55 Y 5 M 25 D. / Female
Referring Doctor : Dr. CIMS DOCTOR	Doctor
Ward/Room :	Bed

QRD/261122/318 Lab No : 2022174529 LSN : 937165 (SERUM) Sample Quality : Normal
 Collection Time : 26/11/2022 8:22:39 Arrival : 26/11/2022 9:05:40 Validation Time : 26/11/2022 11:27:30AM


	<u>Result</u>	<u>Unit</u>	<u>Reference Range</u>
BUN * (Ureas with U/)	5.3	mg/dL	6 - 20 mg/dL

*** END OF REPORT ***

FOR PATHOLOGICAL REPORTS

Dr. Manisha Shah
MD (Path & Bact)
Consultant Pathologist
Reg. No. : G-15496

Dr. Jitendra Nayak
MD (Path)
Consultant Pathologist
Reg. No. : G-14786


Dr. Shreya Patel

MD(Path)
Consultant Pathologist



CIMS Hospital Private Limited

Plot No 67/1, Opp. Panchamrut Bungalows, Near Shukan Mall, Off Science City Road, Sola, Ahmedabad - 380060, Gujarat.

1800 309 9999 CIN No. U85110GJ2001PTC039962

Print By : ankita rainut



Marengo CIMS Hospital


cims.org

Reg. No : CIMS/A/2022/390572	VisitNo : HC/261122/1 [HCV]
Patient Name : Mrs. PUSHAPA M MAKWANA	Age(Y-M-D)/Sex : 55 Y 5 M 25 D. / Female
Referring Doctor : Dr. CIMS DOCTOR	Doctor :
Ward/Room :	Bed :

ORD/261122/318 Lab No : 2022174528 LSN : 937165 (SERUM) Sample Quality : Normal
 Collection : 26/11/2022 8:22:39AM Arrival: 26/11/2022 9:06:03 Validation Time 26/11/2022 11:13:14

<u>Lipid Profile (With Direct LDL)</u>	<u>Result</u>	<u>Unit</u>	<u>Reference Range</u>
Type of Sample	: Fasting	.	
Cholesterol <i>(Enzymatic/Colorimetric, Cholesterol Oxidase, Esterase, Peroxidase Gen. 2)</i>	: 210.9	mg/dL	Less than 160 mg/dl Excellent Less than 200 mg/dl Desirable 200-239 mg/dl Borderline High 240 mg/dl & over High
Triglyceride <i>(Enzymatic Colorimetric without Glycerol Blank without Serum Blank)</i>	: 99	mg/dL	Less than 150 mg/dl Normal 150 - 199 mg/dl Borderline High 200-499 mg/dl High 500 mg/dl or greater Very High
HDL Cholesterol <i>(Direct Measure Homogenous Technique Modified Enzymatic Colorimetric Gen. 3)</i>	: 52.6	mg/dL	Less than 40 mg/dl Low 60 mg/dl or above Excellent
LDL Cholesterol (DIRECT) <i>(Homogenous Enzymatic colorimetric Assay)</i>	: 144.1 <i><130</i>	mg/dL	Less than 80 mg/dl Excellent Less than 100 mg/dl Optimal 100 - 129 mg/dl Near or above optimal 130 - 159 mg/dl Borderline High 160 - 189 mg/dl High 190 mg/dl & above Very High
VLDL Cholesterol <i>(Calculated)</i>	: 19.8	mg/dL	15 - 30 mg%*
Cholesterol/HDL Ratio <i>(Calculated)</i>	: 4.01		Normal upto 4.5
LDL/HDL Ratio <i>(Calculated)</i>	: 2.74		Less than 3.5

Remarks :


 Dr. Shreya Patel
 MD(Path)
 Consultant Pathologist

Dr. Manisha Shah
 MD (Path & Bact)
 Consultant Pathologist
 Reg. No. : G-15496

Dr. Jitendra Nayak
 MD (Path)
 Consultant Pathologist
 Reg. No. : G-14786





Reg. No : CIMS/A/2022/390572 Visit No : HC/261122/1 [HCV]
 Patient Name : Mrs. PUSHAPA M MAKWANA Age(Y-M-D)/Sex : 55 Y 5 M 25 D. / Female
 Referring Doctor : Dr. CIMS DOCTOR Doctor
 Ward/Room : Bed


ORD/261122/318 Lab No : 2022174626 LSN : 937165 (Urine) Sample Quality : Normal
 Collection Time : 26/11/2022 9:51:58 Arrival : 26/11/2022 9:55:57 Validation Time : 26/11/2022 11:09:05AM

	<u>Result</u>	<u>Unit</u>	<u>Reference Range</u>
Urine R & M			
PHYSICAL EXAMINATION			
Quantity	20 cc		
Colour	Pale Yellow		
Transparency	Clear		
Reaction (QDS-10 Strip)	7.0		
Sp. Gravity (QDS-10 Strip)	1.010		1.005 - 1.035
CHEMICAL EXAMINATION			
U. Albumin (QDS-10 Strip/Manual)	Nil		
U. Glucose (QDS-10 Strip/Manual)	Nil		
U. Acetone (QDS-10 Strip/Manual)	Absent		
BS/BP (QDS-10 Strip/Manual)	Absent		
MICROSCOPIC EXAMINATION			
Pus Cell	Occasional	/H.P.F.	/H.P.F.
Red Blood Cell	Nil	/H.P.F.	/H.P.F.
Epithelial Cell	1-2	/H.P.F.	/H.P.F.
Cast	Not Seen		
Crystals	Not Seen		
Amorphous	Absent		
Monilia	Absent		

*** END OF REPORT ***

Dr. Manisha Shah
 MD (Path & Bact)
 Consultant Pathologist
 Reg. No. : G-15496

Dr. Jitendra Nayak
 MD (Path)
 Consultant Pathologist
 Reg. No. : G-14786


 Dr. Shreya Patel
 MD(Path)
 Consultant Pathologist



ID: 1086

Years

HR 82 bpm
 P 32 ms
 PR 137 ms
 QRS 77 ms
 QT/QTc 344/418 ms
 P/QRST 53/55/36
 RV-SV1 0.69/0.400 mV

Diagnosis Information

Name : Mrs. PUSHPA M
 MAKWANA
 Reg No : GIMS/A/2022/390672
 DoB /Sex : 01/06/1967 / Female

NSR/WM

Report Confirmed by:



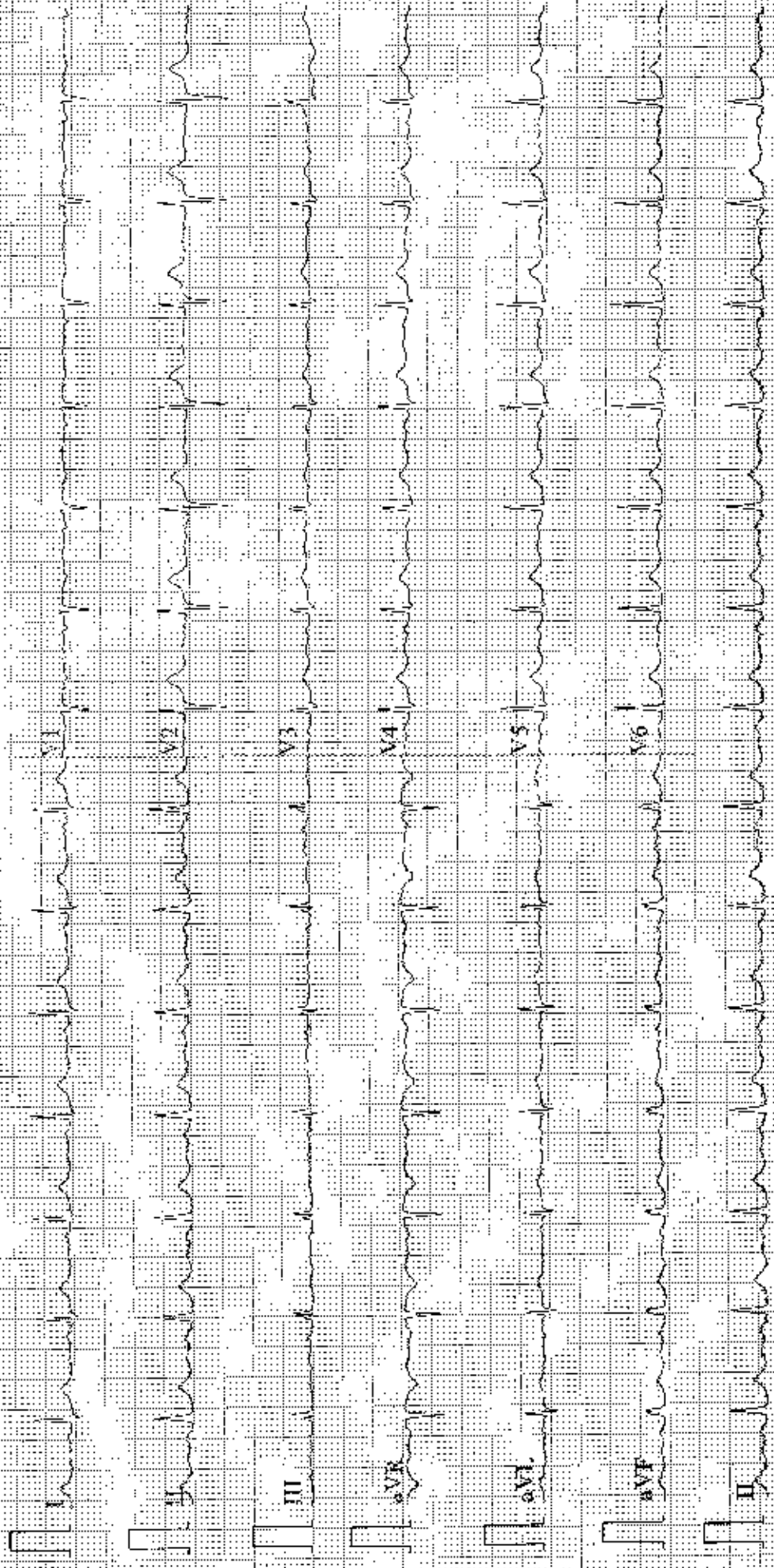

Name : Mrs. PUSHAPA M
MAKWANA
Reg No : CIMS/A/2022/390672
DoB/Sex : 01/06/1957 / Female

ECHO Report

Dt : 26/11/2022

Patient Details

Patient ID 321889
Name Mrs. PUSHAPA M MAJWANA
Age 55 Years
Gender Female
Blood Group
Referral Doctor

ECHO Identification Detail

Doctor Incharge Dr. VIPUL KAPOOR
Clinical Status Of Patient
ECHO Code RP
Finding Description

1. Normal cardiac chambers dimensions.
2. Normal LV systolic function, LVEF: 56%.
3. No significant RWMA.
4. Reduced LV compliance.
6. All cardiac valves are structurally normal.
7. Mild MR, Mild TR, Trivial PR, No AR.
8. No PAH, RVSP: 33mmHg.
9. No clot/vegetation/pericardial effusion.

Dr. VIPUL KAPOOR





Patient's Name :PUSHPA M MAKWANA	Age, Sex :55Y/F
Reg. No. (IP/OP):HC-390572	Date :26/11/2022
Referred By Dr. :CIMS	

FOR RADIOLOGY REPORTS ONLY

Plain Skiagram of Chest PA Standing View:
(Serial No-B+-6741)

Both lung fields appear normal.
 No evidence of pleural effusion or pneumothorax is seen on either side.
 Mediastinal shadow appears normal.
 Heart size cannot be commented due to suboptimal inspiration.
 Atheromatous aortic knuckle calcification noted.
 Domes of diaphragm appear normal.
 Bones under view appears normal.
 Kindly correlate clinically.

DR KIRTAN SHAH M.D. RADIODIAG. CONS. RADIOLOGIST
 DR DEEPA SHAH M.D., D.M.R.E CONS. RADIOLOGIST
 DR UMA MEHTA D.M.R.D. F.R.C.R CONS. RADIOLOGIST
 DR NIMISH SHARMA D.M.R.D. (D.N.B.) CONS. RADIOLOGIST
 DR RAVINA CHAUHAN M.D. RADIODIAG. CONS. RADIOLOGIST
 DR YASH PATEL M.D., D.N.B. CONS. RADIOLOGIST
 DR SUNALI DESAI MD, DNB, DM, FRCR CONS. RADIOLOGIST NEURORADIOLOGIST

Note: This is only a radiological impression and not the final diagnosis. All diagnostic modalities have their own limitations. Therefore radiological modality report should be interpreted in correlation with clinical and pathological findings.





Patient's Name :PUSHPA M MAKWANA
Reg. No. (IP/OP):HC-390572
Referred By Dr. :CIMS

Age, Sex :55Y/F
Date :26/11/2022

USG OF ABDOMEN & PELVIS

LIVER: Liver shows bright echotexture and is normal in size. S/O Fatty liver (Grade-I). No evidence of focal SOL or dilatation of IHBR seen. Porta hepatis appear normal.

GALLBLADDER: Gallbladder appeared normal. No calculus or mass lesion seen.

PANCREAS: Visualised pancreas appeared normal in size and echotexture. No focal lesion, mass or pancreatitis.

SPLEEN: Spleen appears normal in size and echotexture.

PARAAORTIC REGION: Aorta grossly appeared normal. No paraaortic lymphnodes seen.

KIDNEYS: Both kidneys appear normal in size, shape and in position.

Cortex and collecting system of both kidneys appeared normal.

No evidence of calculus or obstructive uropathy on either side.

Right kidney: 105x45mm. Left kidney: 98x40mm.

URINARY BLADDER: Bladder appeared normal. No calculus or mass lesion is seen.

UTERUS: Uterus appears postmenopausal in status.

Endometrial thickness appears normal.

No fibroid seen.

No adnexal mass lesion seen on either side.

No evidence of free fluid or collection is seen in peritoneal spaces.

Normal small bowel peristalsis noted.

COMMENTS: Appearance suggests

➤ Fatty liver (Grade-I).

Kindly correlate clinically.

DR KIRTAN SHAH
M.D., RADIO DIAG.
CONS. RADIOLOGIST

DR DEEPA SHAH
M.D., D.M.R.E
CONS. RADIOLOGIST

DR UMA MEHTA
D.M.R.D. F.R.C.R
CONS. RADIOLOGIST

DR NIMISH SHARMA
D.M.R.D. (D.N.B.)
CONS. RADIOLOGIST

DR RAVINA CHAUHAN
M.D. RADIO DIAG.
CONS. RADIOLOGIST

DR YASH PATEL
M.D., D.N.B.
CONS. RADIOLOGIST

DR SUNALI DESAI
MD, DNB, DM, FRCR
CONS. RADIOLOGIST NEURORADIOLOGIST

Note: This is only a radiological impression and not the final diagnosis. All diagnostic modalities have their own limitations. Therefore radiological modality report should be interpreted in correlation with clinical and pathological findings.

FOR RADIOLOGY REPORTS ONLY



Patient's Name :PUSHPA M MAKWANA	Age, Sex :55Y/F
Reg. No. (IP/OP):HC-390572	Date :26/11/2022
Referred By Dr. :CIMS	

BILATERAL MAMMOGRAPHY:

Bilateral mammogram has been obtained using a low radiation dose film screen technique in the craniocaudal and oblique projections. Film markers are in the axillary / lateral portions of both breasts.

Both breasts reveal mixed fatty and fibroglandular parenchyma.
A rimmed calcification is noted in left breast inferomedially.

No obvious evidence of focal spiculated mass lesion, retraction of tissues or clusters of micro calcification.
No definite evidence of skin thickening seen.

SONOMAMMOGRAPHY:

- > No evidence of any solid or cystic mass lesion in either breast.
- > No evidence of axillary lymphadenopathy on either side.

CONCLUSION: Appearances suggest,

- > Benign macrocalcification in left breast.

BI-RADS Assessment Categories: Category 2: Benign findings.

DR KIRTAN SHAH M.D. RADIODIAG. CONS. RADIOLOGIST	DR DEEPA SHAH M.D., D.M.R.E CONS. RADIOLOGIST	DR UMA MEHTA D.M.R.D, F.R.C.R CONS. RADIOLOGIST	DR NIMISH SHARMA D.M.R.D. (D.N.B.) CONS. RADIOLOGIST	DR RAVINA CHAUHAN M.D. RADIODIAG. CONS. RADIOLOGIST	DR YASH PATEL M.D., D.N.B. CONS. RADIOLOGIST	DR SUNALI DESAI MD, DNB, DM, FRCS CONS. RADIOLOGIST NEURORADIOLOGIST
--	---	---	--	---	--	--

Note: This is only a radiological impression and not the final diagnosis. All diagnostic modalities have their own limitations. Therefore radiological modality report should be interpreted in correlation with clinical and pathological findings.

BI-RADS Assessment Categories: (0=Requires additional evaluation, 1=Negative, 2=Benign findings, 3=Probably benign findings, 4=Suspicious abnormality, 5=Highly suggestive of malignancy)

NOTE: False negative rate of mammography is approximately 10%. Management of a palpable abnormality must be based on clinical grounds. If you detect a lump or any other change in your breast before your next screening mammogram, consult your doctor immediately.





CIMS[®]

CARE INSTITUTE OF MEDICAL SCIENCES

Leading Trust with World-Class Practices



JCI (USA)



NABH



Certified: 26/03/2019



www.cims.org



CIMS Hospital

Dr. Devang Patel

MD (Obst. & Gynec) Gold Medalist

FNB (High Risk Pregnancy & Perinatology)

First FNB (HRP&P) of Gujarat

Feto-Maternal Medicine Specialist

Mobile: +91-98256 88956

Email : devang.patel@cimshospital.org

Mrs Rushpa Makwana

Age 52y / F

26/11/2022

FOR OPD CONSULTATION ONLY

D/n → 2 FND Tda

m/n → AMH by Menopause x 2yr

Ally / NIL med/n / NIL
BT / NIL Syln / NIL

D/E =

P/A soft

P/S in MA

Ph - ut - A

AS

for fac

Adis

→ sup with reports

(A/)

Dr. Devang Patel

CIMS Hospital : Regd Office: Plot No.67/1, Opp. Panchamrut Bunglows, Nr. Shukan Mall, Off Science City Road, Sola, Ahmedabad - 380060, Ph. : +91-79-2771 2771-72 Fax: +91-79-2771 2770. www.cims.org

For OPD appointment call 079 2771 2771. For admission call 079 2771 2771. Time : 9:00 AM - 5:00 PM. Email : devang.patel@cimshospital.org

Ambulance / અમરુદ્ધવા : +91-98244 50000 Emergency / ઇમરજન્સી : +91-97234 50000