

Making a family smile...

SHARANYA
Multispeciality Hospital
BURDWAN



Name: Dhiraj Jaiswal. AGE: 39 Yrs. Sex M

Ref By Dr. Bank of baroda. Date : 13.03.2022.

X-RAY CHEST PA VIEW.

Bronchovascular marking are normal

Domes of diaphragms are smooth and regular.

Costophrenic angles are clear.

Mediastinum is central.

Hila shadow are normal.

Cardiac shadow is normal.

IMP: 1. Normal study.

Clinical correlation suggested.

Dr. Anoop Sastry
Consultant Radiologist



SHARANYA
Multispeciality Hospital
BURDWAN



Name : Dhiraj Jaiswal. AGE: 39 yrs. Sex : M.

Ref. by : Dr. Bank of Baroda. Date : 14.03.2022.

ECHO CARDIOGRAPHY
2D & M-MODE

LA : 37 mm.
ACS : 20 mm.
AO : 31 mm.
IVSD : 09 mm.
LVPW : 11 mm.
LVIDD : 45 mm.
LVIDS : 28 mm.
EJECTION FRACTION: 67 %
FS : %.
EPSS : 08 mm.
DE : 17 mm.
E.F.SLOPE : 80 m/Sec.

Comments

- LV cavity size and wall thickened normal
- Good LV systolic function.
 - No RWMA.
 - Normal LA, RA & RV size.
 - No pericardial effusion.
- No mass, clot, vegetation noted.

IMPRESSION Normal study.


Dr. S.K. Baral (MBBS, DIP CARDIO)
Consultant Cardiologist

ELECTRO CARDIOGRAM



Name..... Dhishay Jaiswal

Ref. by Dr. Bank of Boroda

Age..... 39 Yrs..... Sex(✓)M F Date..... 13/03/22

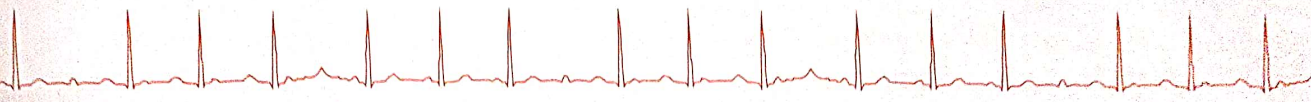

Bamchandaipur, N.H.2, Purba Burdhaman - 703103, West Bengal, India
Phone : +91 9475641904, +91 9233333583
E-mail: info.sharanyahospital@gmail.com
Web-site: www.sharanyahospital.com



SHARANYA
Multispeciality Hospital
BURDWAN






HAEMATOLOGY

NAME : Mr. Dhraj Jaiswal
AGE/SEX : 39 Yr(s) MALE
REQ. NO. : 01-DIRQ-PL-21-040683
REF. BY : DR. BANK OF BORODA
TAT : 2 Hrs 49 Mins

REG. NO. : 01-21-050737
REG. DATE : 13/03/2022
REQ. DATE : 13/03/2022
COLLECTION DT. : 13/03/2022
REP. DATE : 13/03/2022

<u>INVESTIGATION</u>	<u>RESULT</u>	<u>UNIT</u>	<u>BIOLOGICAL REFERENCE RANGE</u>
C B C Complete Haemogram			
Haemoglobin, Blood	14.2	gm/dl	13-18
Total Red Blood Corpuscles	5.40	millllion/cumm	4.5-5.5
Total White Blood Corpuscles	6800	/cumm	4000-11000
Differential Leucocyte Count			
Neutrophils	58	%	45-75
Lymphocytes	38	%	25-45
Monocytes	02	%	2-5
Eosinophils	02	%	2-6
Basophils	00	%	<1
Platelet Count	1.50	Lakh/cumm	1.5-4.5
ESR 1st Hr	23	mm/1st hr.	5-30
Haematocrit/PCV, Blood	43.5	%	40-50
MCV	80.5	fl	83-101
MCH	26.3	Picogram	27-32
MCHC	32.7	%	30-35
Neutrophil : Lymphocyte Ratio (NLR)	1.52	-	1-3


Dr. S.G. Mukhopadhyay
MD, Pathologist.
Consultant Pathologist

P.B. : JOYDIP ADITYA

CLINICAL PATHOLOGY

Patient Name : Mr. Dhiraj Jaiswal
Age / Sex : 39 Years / Male
Ref. By : DR. BANK OF BORODA
Lab No :
TAT : 1 Hrs 56 Mins

Reg No / Visit No : 01-21-050737/1
Requisition No : 01-DIRQ-PL-21-040683
Requisition Date : 13-Mar-2022
Collection Date : 13-Mar-2022 10:44 AM
Report Date : 13-Mar-2022

URINE ROUTINE EXAMINATION			
TEST PARAMETERS	RESULT	TEST PARAMETER	RESULT
PHYSICAL EXAMINATION		MICROSCOPICAL EXAMINATION	
VOLUME	20 ml	PUS CELLS	2-3 /HPF
COLOUR	Straw	RBC	Nil
APPEARANCE	Slightly Hazy	EPITHELIAL CELLS	1-2 /HPF
SPECIFIC GRAVITY	1.015	CASTS	NOT SEEN
		MICRO ORGANISM	Nil
CHEMICAL EXAMINATION			
REACTION	ACIDIC	CRYSTALS	NOT SEEN
PROTEIN	+		
GLUCOSE	ABSENT	PHOSPHATES	ABSENT
BLOOD	Nil	NITRITE	ABSENT
BILE PIGMENTS	ABSENT	KETONE	ABSENT
		BILE SALT	ABSENT

Dr. Anup Kumar Boler
MBBS,MD, (path)

Dr. S. G. Mukhopadhyay
MBBS,MD(Path)

Dr. Debkumar Ray
MBBS,MD(Biochemistry)

Dr. Purbasha Ghosh
MBBS, MD(Microbiology)

P.B.: PATHOLOGY STUDENT

Page 01

HAEMATOLOGY

NAME : Mr. Dhiraj Jaiswal
AGE/SEX : 39 Yr(s) MALE
REQ. NO. : 01-DIRQ-PL-21-040683
REF. BY : DR. BANK OF BORODA
TAT : 4 Hrs

REG. NO. : 01-21-050737
REG. DATE : 13/03/2022
REQ. DATE : 13/03/2022
COLLECTION DT. : 13/03/2022
REP. DATE : 13/03/2022

INVESTIGATION

RESULT

Blood Grouping (ABO, Rh)

Blood Group (ABO)

" B "

Rh (D) Factor

POSITIVE

"Note: Please correlate clinically"

End of Report



Dr. Debkumar Ray
MBBS,MD
Consultant
Biochemistry

Dr. Anup Kumar Boler
MBBS,MD, Pathology
Consultant Pathologist

Dr. S.G Mukhopadhyay
MD, Pathologist.
Consultant Pathologist

Dr. Purbasha Ghosh
MBBS, M.D.
(Microbiology)
Consultant
Microbiologist


P.B. : PATHOLOGY STUDEN

BIOCHEMISTRY

NAME : Mr. Dhiraj Jaiswal
AGE/SEX : 39 Yr(s) MALE
REQ. NO. : 01-DIRQ-PL-21-040683
REF. BY : DR. BANK OF BORODA
TAT : 3 Hrs 47 Mins

REG. NO. : 01-21-050737
REG. DATE : 13/03/2022
REQ. DATE : 13/03/2022
COLLECTION DT. : 13/03/2022
REP. DATE : 13/03/2022

<u>INVESTIGATION</u>	<u>RESULT</u>	<u>UNIT</u>	<u>BIOLOGICAL REFERENCE RANGE</u>
Urea, Serum	25.6	mg/dl	13-50
Creatinine, Serum	1.04	mg/dl	0.7-1.4
Uric Acid	5.9	mg/dl	3.4-7
<u>Lipid Profile, Serum</u>			
Total Cholesterol	199.2	mg/dl	<250
Triglycerides	129.2	mg/dl	<170
HDL Cholesterol	50.0	mg/dl	<55
LDL Cholesterol	109.36	mg/dl	<160
VLDL Cholesterol	39.84	mg/dl	10-35
Blood Glucose (Fasting)	81.4	mg/dl	70-110
<u>LIVER FUNCTION TEST</u>			
Total Billirubin	0.56	mg/dl	0.1-1.2
Direct Billirubin	0.37	mg/dl	<0.3
Indirect Billirubin	0.19	mg/dl	
SGPT/ALT	21.4	U/L	<40
SGOT/AST	32.9	U/L	<40
Alkaline Phosphatase .	95.0	U/L	108-306
Total Protein	6.10	gm/dl	6.3-8.4
Albumin	4.50	gm/dl	3.5-5



Dr. Debkumar Ray
MBBS,MD
Consultant
Biochemistry

Dr. Anup Kumar Boler
MBBS,MD, Pathology
Consultant Pathologist

Dr. S.G Mukhopadhyay
MD, Pathologist.
Consultant Pathologist

Dr. Purbasha Ghosh
MBBS, M.D.
(Microbiology)
Consultant
Microbiologist

P.B. : JOYDIP ADITYA



BIOCHEMISTRY

NAME : Mr. Dhiraj Jaiswal
AGE/SEX : 39 Yr(s) MALE
REQ. NO. : 01-DIRQ-PL-21-040683
REF. BY : DR. BANK OF BORODA
TAT : 3 Hrs 47 Mins

REG. NO. : 01-21-050737
REG. DATE : 13/03/2022
REQ. DATE : 13/03/2022
COLLECTION DT. : 13/03/2022
REP. DATE : 13/03/2022

INVESTIGATION	RESULT	UNIT	BIOLOGICAL REFERENCE RANGE
Globulin	1.60	gms/dl	2.5-3.5

"Note: Please correlate clinically"

End of Report

Dr. Debkumar Ray
MBBS, MD
Consultant
Biochemistry

Dr. Anup Kumar Boler
MBBS, MD, Pathology
Consultant Pathologist

Dr. S.G Mukhopadhyay
MD, Pathologist.
Consultant Pathologist

Dr. Purbasha Ghosh
MBBS, M.D.
(Microbiology)
Consultant
Microbiologist

P.B. / JOYDIP ADITYA

BIOCHEMISTRY

Patient Name : Mr. Dhiraj Jaiswal
Age / Sex : 39 Years / Male
Ref. By : DR. BANK OF BORODA
Lab No :
TAT : 3 Hrs 42 Mins

Reg No / Visit No : 01-21-050737/1
Requisition No : 01-DIRQ-PL-21-040683
Requisition Date : 13-Mar-2022
Collection Date : 13-Mar-2022 10:00 AM
Report Date : 13-Mar-2022

Sample : Blood

<u>Test Parameters</u>	<u>Result</u>	<u>Unit</u>	<u>Normal Range</u>
HbA1C (Glycosylated Hb)	5.9	%	Non Diabetics 4-6 % Target of therapy < 7% Change of therapy > 8%

Comment : Kindly Correlate Clinically.

END OF REPORT


Dr. Debkumar Ray
MBBS,MD
Consultant
Biochemistry

Dr. Anup Kumar Boler
MBBS,MD, Pathology
Consultant Pathologist

Dr. S.G Mukhopadhyay
MD, Pathologist.
Consultant Pathologist

Dr. Purbasha Ghosh
MBBS, M.D.
(Microbiology)
Consultant
Microbiologist

Dr. Binita Kangsabanik
MBBS,MD(Microbiology)
Consultant
Microbiologist

BIOCHEMISTRY

NAME : Mr. Dhiraj Jaiswal
AGE/SEX : 39 Yr(s) MALE
REQ. NO. : 01-DIRQ-PL-21-040683
REF. BY : DR. BANK OF BORODA
TAT : 3 Hrs 38 Mins

REG. NO. : 01-21-050737
REG. DATE : 13/03/2022
REQ. DATE : 13/03/2022
COLLECTION DT. : 13/03/2022
REP. DATE : 13/03/2022

<u>INVESTIGATION</u>	<u>RESULT</u>	<u>UNIT</u>	<u>BIOLOGICAL REFERENCE RANGE</u>
Blood Glucose (PP)	150.3	mg/dl	80-140

"Note: Please correlate clinically"

End of Report


Dr. Debkumar Ray
MBBS, MD
Consultant
Biochemistry

Dr. Anup Kumar Boler
MBBS, MD, Pathology
Consultant Pathologist

Dr. S.G Mukhopadhyay
MD, Pathologist.
Consultant Pathologist

Dr. Purbasha Ghosh
MBBS, M.D.
(Microbiology)
Consultant
Microbiologist

P.B. : JOYDIP ADITYA



SHARANYA
Multispeciality Hospital
BURDWAN



ADVANCED BIOCHEMISTRY

NAME : Mr. Dhiraj Jaiswal
AGE/SEX : 39 Yr(s) MALE
REQ. NO. : 01-DIRQ-PL-21-040683
REF. BY : DR. BANK OF BORODA
TAT : 54 Hrs 46 Mins

REG. NO. : 01-21-050737
REG. DATE : 13/03/2022
REQ. DATE : 13/03/2022
COLLECTION DT. : 13/03/2022
REP. DATE : 15/03/2022

<u>INVESTIGATION</u>	<u>RESULT</u>	<u>UNIT</u>	<u>BIOLOGICAL REFERENCE RANGE</u>
T3, T4, TSH			
T3, Serum	1.9	ng/ml	0.69-2.15
T4, Serum	8.9	ug/dl	5.2-12.7
TSH, Serum	2.0	μIU/ml	0.3-4.5

"Note: Please correlate clinically"

End of Report

Method -CLIA (Snibe Maglumi-800)

Dr. Debkumar Ray
MBBS,MD
Consultant
Biochemistry

P.B. : JOYDIP ADITYA

Dr. Anup Kumar Boler
MBBS,MD, Pathology
Consultant Pathologist

Dr. S.G Mukhopadhyay
MD, Pathologist.
Consultant Pathologist

Dr. Purbasha Ghosh
MBBS, M.D.
(Microbiology)
Consultant
Microbiologist

Barochandaipur, N.H. 2, Purba Burdhaman-713104, West Bengal, India
Phone : +91 9475641904, +91 9233313583
E-mail : info.sharanyahospital@gmail.com, Web : www.sharanyahospital.com

DEPARTMENT OF USG

Patient Name : Mr. Dhiraj Jaiswal
Age / Sex : 39 Years / Male
Ref. By : DR. BANK OF BORODA

Reg No / Visit No : 01-21-050737/1
Requisition No : 01-DIRQ-US-21-004192
Report Date : 14-Mar-2022

USG- WHOLE ABDOMEN

Liver: Normal in size with **raised echotexture**. I H B R are not dilated. No focal S O L is seen

Portal Vein: Normal in size, measures 0.81cm in diameter at porta .

Common Bile Duct:: Measures 0.36cm in diameter at porta normal Its lumen appears clear.(visualized part)

Gall Bladder: : Normal in size, shape and position with regular wall .
No luminal calculus or sludge or mass lesion is visualized at present

Pancreas: Normal in size, with normal echo texture. No focal S O L is seen.
Main Pancreatic duct is not dilated.

Spleen: : Length is 8.8cm. Normal in size and echotexture. No focal S O L is seen.

Kidneys: Right kidney 10.5cm Left kidney 10.8cm
Both kidneys are normal in size, shape and position. Both kidney have regular outlines and show normal cortico medullary differentiation. No evidence of any hydronephrosis, renal calculus or mass lesion is visualized.

Both Ureters: Both ureters are not seen; hence not dilated.

Urinary bladder: Walls are smooth and regular .Lumen free

Prostate: Normal in size . Echotexture is normal. No calcification is noted at present .Volume is 18cc (approx).

IMPRESSION :: Grade-I fatty liver

Please correlate clinically.



Dr. S.Z. AHAMED.
MD (Radiologist)
(Reg-No-68381)

Patient	Exam
ID	Accession #
Name	Exam Date
Birth Date	Description
Gender	Sonographer
14-03-2022-0012	14032022
DHIRAJ JAISWAL	
Other	SARANYA HOSPITAL

