SUBURBAN DIAGNOSTICS

SUBURBAN DIAGNOSTICS - KANDIVALI EAST

Patient Name: ROSBIN CYRIL Date and Time: 24th Jul 21 10:00 AM

Patient ID: 2120532416



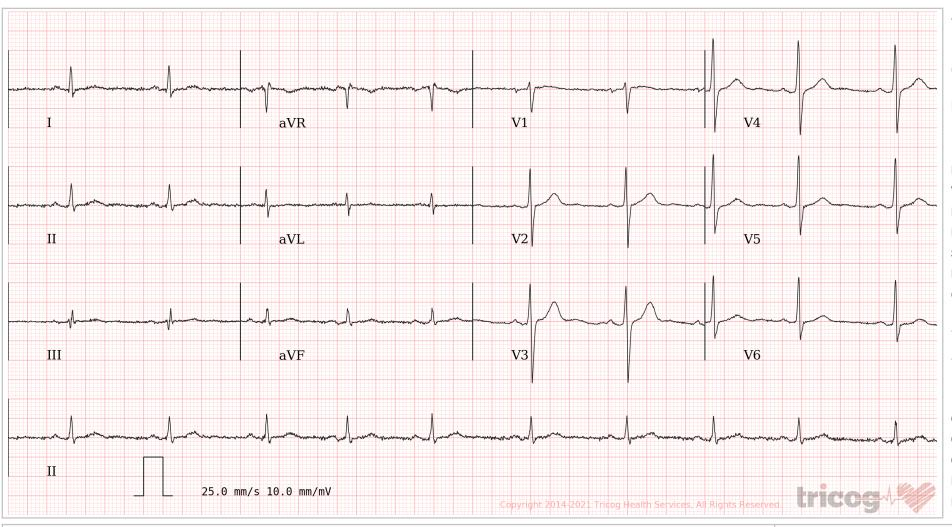

Age 33 2 1 years months days

Gender Male

Heart Rate 63 bpm

Patient Vitals

BP: NA
Weight: NA
Height: NA
Pulse: NA
Spo2: NA
Resp: NA
Others:

Measurements

QSRD: 92 ms
QT: 400 ms
QTc: 409 ms
PR: 162 ms

P-R-T: 44° 44° 55°

ECG Within Normal Limits: Sinus Rhythm, Normal Axis. Please correlate clinically.

REPORTED BY

DR AKHIL PARULEKAR MBBS.MD. MEDICINE, DNB Cardiology Cardiologist 2012082483

Disclaimer: 1) Analysis in this report is based on ECG alone and should be used as an adjunct to clinical history, symptoms, and results of other invasive and non-invasive tests and must be interpreted by a qualified physician. 2) Patient vitals are as entered by the clinician and not derived from the ECG.