

Patient Name: Mrs. Rosy Badhai**Referral: SELF****Age/Gender: 27y/Female****Reporting Date: 28.02.2022****Patient ID: 11****ULTRASONOGRAPHY OF WHOLE ABDOMEN****LIVER:**

It is normal in size (12.72 cm) with normal in shape, outline and echotexture. There is no focal area of altered echogenicity. Portal vein at porta measures 10.7 mm.

GALL BLADDER:

It is normally distended. Its wall thickness is within normal limits. No obvious intraluminal calculus or mass is seen.

BILIARY TREE:

IHBR- not dilated. The common duct at porta hepatitis measures 3 mm. Visualized lumen appears clear.

PANCREAS:

It is normal in shape, size, outline and echotexture. MPD is not dilated. No focal lesion seen.

SPLEEN:

It is normal in shape, size, outline and echotexture. Spleno-portal axis is patent and normal in dimensions. Splenic span is 8.72 cm. No focal lesion seen.

KIDNEYS:

Right kidney measures 9.87 cm. Right kidney is normal in shape, size, position and echotexture. The cortical thickness is within normal limits. The cortico-medullary differentiation is intact. There is no hydronephrosis/calculus seen.

Left kidney measures 10.01 cm. Left kidney is normal in shape, size, position and echotexture. The cortical thickness is within normal limits. The cortico-medullary differentiation is intact. There is no hydronephrosis/calculus seen.

URINARY BLADDER:

It is normal in capacity and contour. The bladder wall is normal. There is no obvious intravesical calculus or mass.

Continued on Page 2

Patient Name: Mrs. Rosy Badhai**Age/Gender: 27y/Female****Patient ID: 11****Referral: SELF****Reporting Date: 28.02.2022****UTERUS:**

It is anteverted, anteflexed and measures 8.74x2.89x4.82 cm. There is no detectable myometrial lesion. The endometrium is in midline and measures 4.5 mm. The cervix appears normal. **No RPOC is seen.**

ADNEXA:

Both ovaries are normal in shape, size and echotexture. No focal lesion seen.

PERITONEUM:

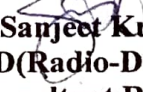
There is no free or loculated fluid in peritoneal cavity.

RETROPERITONEUM:

There is no detectable lymphadenopathy. Aorta and IVC appear normal.

IMPRESSION: No significant abnormalities seen.**(Thank you for your kind referral)**

Clinical correlation and further evaluation suggested


Dr. Sanjeet Kumar Nayak
MD(Radio-Diagnosis)
Consultant Radiologist

Dr. Sanjeet Kumar Nayak
Consultant Radiologist
Regd No: 18956/09

RT
PA



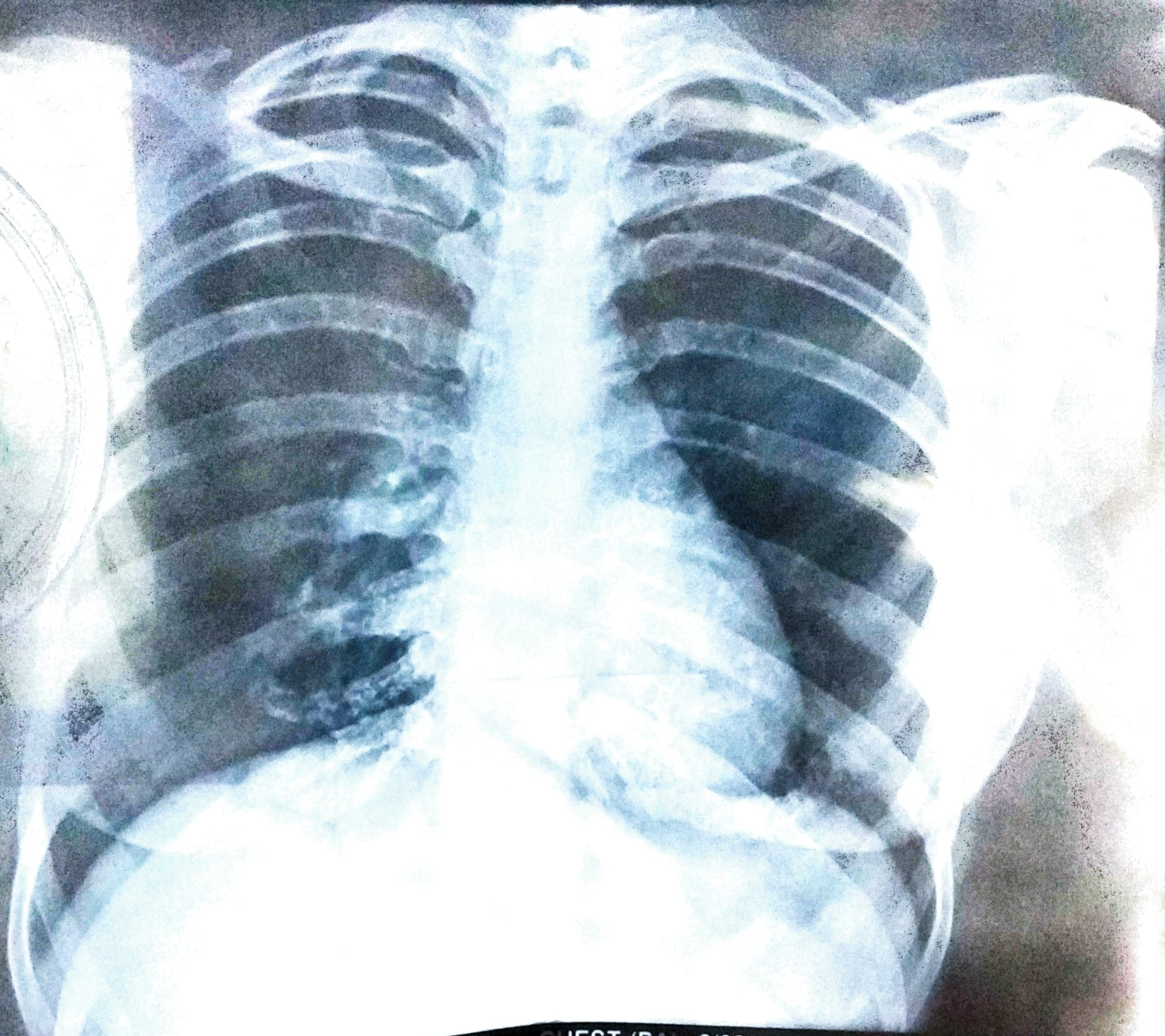

ROSY BADHAI 27Y F 9515 CHEST-(PA) 2/28/2022
TRUSCAN DIAGNOSTIC CENTER, BBSR-19

QT - 390 ms
 QTc - 40 ms
 ST - 0.2 mV
 PR - 160 ms
 HR - 92 bpm
 PR - 160 ms
 ST - 0.2 mV

Sinus rhythm with short PR
Otherwise normal ECG

Technique:
Cable: [Type]
Polarity: [Type]
Intensity: [Type]

