

DEPT. OF APOLLO HEALTH CHECK



CASE RECORD

Name	Age :	Sex : M/F
Age :		UHID :

VHB.0001115843
 MR. MUSTAQ AHMED SHAIK
 Age: 48 Year(s) Year(s)/Male
 0 Dec 2022 9:59:48 AM



Physical Examination

General : Build Height 173 cm Weight 84.9 kg BMI :
 Anaemia Icterus Cyanosis Clubbing
 Oedema Glands

HEAD & NECK :

ENT :

CVS :

Heart Rate & Rhythm 84 bpm
 B.P. : Supine Sitting Standing SpO2 . 98

Chest shape 125 / 86 Echo screening Report

Heart Sounds mmhg - Normal LV systolic function
 Murmurs - NO RWMA
 Thrills - LVEF=60 %
 - Trivial MR/TR, RVSP 26+

RS :

Rate & Type
 Breath Sounds



Dr. MEHTA .Y
MBBS, DNB (Family Medicine)
Senior Consultant
Reg. No. : ANP20010000845KTK

Place Label Here

Mustafaa Ahmed Shaik
AHB-0001115843
48 years
If label not available, write Pt. Name, UHID No.,
Age, Sex, Date, Name of Treating Physician



Allergies : NIL	Fall Risk Assessment		Wt: 84.9 Ht: 173 T: - P: 84 BP: 125/86
	H/o fall (within 1 year)	Yes No	Pain 0 /10 <input checked="" type="checkbox"/> Psychological & Social Assessment done
Mobility Aid	Yes No		
Gait	(N) Dep. <input checked="" type="checkbox"/> Indep.		

- Routine HC

- ① Prediabetes - HbA1c - 6.2%
- ② Inc LDL-C - 133 mg/dl.
- ③ Prostatomegaly.
- ~~④~~

Adv.

Low fat, diabetic diet
Regular exercise

Medicine Reconciliation Dose & Frequency
Advice & Plan

FBS, PPBS, HbA1c - after 6 months

Urology consultation

Kindly get this document scanned at the counter for the record purpose

Signature and Date

YOUR CLINICAL TEST RESULTS

Mr. MUSTAQ AHMED SHAIK

MALE / 48 Yrs / AHB.0001115843 / AHBHC113516

2022 MEDIWHEEL FULL BODY HEALTH CHECK UP MALE ABOVE 40 YEARS

Date : 10/12/2022

HEMOGRAM

Test Name	Result	Unit	Level	Range
Hemoglobin :Oxyhemoglobin method(Photometric measurement)	15.4	g/dL	●	13-17
RBC Count (Impedance)	5.08	x(10) ¹² /l	●	4.5 - 5.5
Packed cell volume (Calculated)	46	%	●	40 - 50
MCV (Derived from RBC histogram)	91	fl	●	83 - 101
MCH (Calculated)	30	pg	●	27 - 32
RDW (Calculated)	13.9	%	●	11.60-14.00
MCHC (Calculated)	33	g/dl	●	31.5 - 34.5
Platelet Count (Impedance)	254	x(10) ⁹ /l	●	150 - 450
WBC Count (Impedance)	4.8	x(10) ⁹ /l	●	4 - 11
Neutrophils	58	%	●	40 - 80
Lymphocytes	30	%	●	8.6 -23.8
Monocytes	10	%	●	2 - 10
Monocytes	10	%	●	2 - 10
Eosinophils	2	%	●	1 - 6
Basophils	0	%	●	0 - 2
ERYTHROCYTE SEDIMENTATION RATE (ESR) (Teflon Capillary Photometry)	23 *	mm/1st hr	●	Adult Male- 0 - 10

URINE ROUTINE (CUE)

Test Name	Result	Unit	Level	Range
Color :	Yellow			Yellow
Volume :	30	ml		
Appearance	Clear			Clear
pH	5.5			



Within Normal Range

Boderline High/Low



Outside Range

YOUR CLINICAL TEST RESULTS

Mr. MUSTAQ AHMED SHAIK

MALE / 48 Yrs / AHB.0001115843 / AHBHC113516

2022 MEDIWHEEL FULL BODY HEALTH CHECK UP MALE ABOVE 40 YEARS

Date : 10/12/2022

Specific Gravity	>=1.030		1.016 - 1.022
Protein :	NEGATIVE		NEGATIVE
Glucose:	NEGATIVE		NEGATIVE
Ketone	NEGATIVE		NEGATIVE
Bile Salts :	NEGATIVE		NEGATIVE
Bile Pigments:	NEGATIVE		NEGATIVE
Urobilinogen	0.2	E U /dL	0.2 - 1.0
Blood :	NEGATIVE		NEGATIVE
Nitrate:	NEGATIVE		NEGATIVE
Leucocyte Esterases	NEGATIVE		NEGATIVE
RBC	Nil	Cells/hpf	0 - 2
Pus Cells	1-2 /h.p.f	/HPF	0 - 5
Epithelial Cells	Occasional		Occasional - Few

BLOOD GROUPING AND TYPING (ABO and Rh)

Test Name	Result	Unit	Level	Range
Blood Group:	B			
Rh (D) Type:	POSITIVE			
Method:	COLUMN AGGLUTINATION			

LIVER FUNCTION TEST (PACKAGE)

Test Name	Result	Unit	Level	Range
ALT(SGPT) - SERUM	42	U/L	●	<= 50
GLOBULIN - SERUM - CALCULATED	3.2	g/dL	●	Adult 2.0 - 4.0
ALBUMIN:GLOBULIN (RATIO) - CALCULATED	1.3		●	0.8 - 2.0
ALBUMIN - SERUM	4.3	g/dL	●	Adult- 3.5-5.2
ALKALINE PHOSPHATASE -	85	U/L	●	Adult: 30 - 120

Within Normal Range
 Boderline High/Low
 Outside Range

YOUR CLINICAL TEST RESULTS

Mr. MUSTAQ AHMED SHAIK

MALE / 48 Yrs / AHB.0001115843 / AHBHC113516

2022 MEDIWHEEL FULL BODY HEALTH CHECK UP MALE ABOVE 40 YEARS

Date : 10/12/2022

SERUM

AST (SGOT) - SERUM	29	U/L	●	<= 50
BILIRUBIN, TOTAL - SERUM	0.78	mg/dL	●	0.30-1.20

NEPHROLOGY RENAL PROFILE (RANDOM)

Test Name	Result	Unit	Level	Range
CHLORIDE - SERUM	104	mmol/L	●	98 - 107

LIPID PROFILE TEST (PACKAGE)

Test Name	Result	Unit	Level	Range
Total Cholesterol	184	mg/dL	●	"Desirable : <200 Borderline : 200 – 239 High Risk : >239"

NEPHROLOGY RENAL PROFILE (RANDOM)

Test Name	Result	Unit	Level	Range
CREATININE - SERUM	0.97	mg/dL	●	Male : 0.9 - 1.3

LIVER FUNCTION TEST (PACKAGE)

Test Name	Result	Unit	Level	Range
GGTP: GAMMA GLUTAMYL TRANSPEPTIDASE - SERUM	19	U/L	●	<= 55

GLUCOSE - SERUM / PLASMA (FASTING)

Test Name	Result	Unit	Level	Range
Glucose - Plasma (Fasting)	111 *	mg/dL	●	"Non-Diabetic : <= 100 Impaired Fasting Glucose: 100-125 Diabetic : >= 126"

NEPHROLOGY RENAL PROFILE (RANDOM)

Test Name	Result	Unit	Level	Range
GLUCOSE - SERUM / PLASMA (RANDOM/CASUAL)		mg/dL		70-140

GLYCATED HEMOGLOBIN (HBA1C) - WHOLE BLOOD

Test Name	Result	Unit	Level	Range
			●	

Within Normal Range
 Boderline High/Low
 Outside Range

YOUR CLINICAL TEST RESULTS

Mr. MUSTAQ AHMED SHAIK

MALE / 48 Yrs / AHB.0001115843 / AHBHC113516

2022 MEDIWHEEL FULL BODY HEALTH CHECK UP MALE ABOVE 40 YEARS

Date : 10/12/2022

Glycosylated Hemoglobin (HbA1c)	6.2	%	●	"NON-DIABETICS<=5.6PRE-DIABETIC: 5.7-6.4DIABETIC>=6.5"
---------------------------------	-----	---	---	--

LIPID PROFILE TEST (PACKAGE)

Test Name	Result	Unit	Level	Range
HDL CHOLESTEROL - SERUM	43	mg/dL	●	"Low : <40High: >59"
LDL Cholesterol (Direct LDL)	133 *	mg/dL	●	"Optimal : <100Near/Above Optimal: 100 – 129Borderline High: 130 – 159High: 160 – 189Very High: > 189"

NEPHROLOGY RENAL PROFILE (RANDOM)

Test Name	Result	Unit	Level	Range
POTASSIUM - SERUM	4.3	mmol/L	●	3.5-5.1

LIVER FUNCTION TEST (PACKAGE)

Test Name	Result	Unit	Level	Range
PROTEIN TOTAL - SERUM	7.5	g/dL	●	ADULT: 6.0 - 8.5

NEPHROLOGY RENAL PROFILE (RANDOM)

Test Name	Result	Unit	Level	Range
SODIUM - SERUM	138	mmol/L	●	135 - 145

THYROID PROFILE - I(T3,T4 AND TSH)

Test Name	Result	Unit	Level	Range
TOTAL T3: TRI IODOTHYRONINE - SERUM	131.45	ng/dL	●	Adults: 87 - 178
TOTAL T4: THYROXINE - SERUM	11.5	µg/dL	●	5.93 - 13.29

LIPID PROFILE TEST (PACKAGE)

Test Name	Result	Unit	Level	Range
Triglycerides - Serum	74	mg/dL	●	"Normal: < 150Borderline High: 150 – 199High: 200 – 499Very High: > 499"
TOTAL CHOLESTEROL/HDL	4.3		●	< 5.0

● Within Normal Range ● Boderline High/Low ● Outside Range

YOUR CLINICAL TEST RESULTS

Mr. MUSTAQ AHMED SHAIK

MALE / 48 Yrs / AHB.0001115843 / AHBHC113516

2022 MEDIWHEEL FULL BODY HEALTH CHECK UP MALE ABOVE 40 YEARS

Date : 10/12/2022

CHOLESTEROL RATIO(Calculated)

THYROID PROFILE - I(T3,T4 AND TSH)

Test Name	Result	Unit	Level	Range
THYROID STIMULATING HORMONE [TSH]	2.49	µIU/mL	●	0.34 - 5.6

NEPHROLOGY RENAL PROFILE (RANDOM)

Test Name	Result	Unit	Level	Range
UREA - SERUM	18	mg/dL	●	15 - 45
URIC ACID - SERUM	6.4	mg/dL	●	Adult Male: 3.0 - 7.0

LIPID PROFILE TEST (PACKAGE)

Test Name	Result	Unit	Level	Range
VLDL CHOLESTEROL - SERUM	15	mg/dl	●	Desirable: <30

LIVER FUNCTION TEST (PACKAGE)

Test Name	Result	Unit	Level	Range
BILIRUBIN DIRECT - SERUM	0.10	mg/dL	●	upto 0.4
BILIRUBIN INDIRECT - SERUM - CALCULATED	0.68	mg/dL	●	0.1 - 1.0

PROSTATE SPECIFIC ANTIGEN (PSA TOTAL) - SERUM

Test Name	Result	Unit	Level	Range
PROSTATIC SPECIFIC ANTIGEN (PSA TOTAL) - SERUM	0.68	ng/mL	●	0.000-4.000

NEPHROLOGY RENAL PROFILE (RANDOM)

Test Name	Result	Unit	Level	Range
BICARBONATE (HCO ₃) - SERUM	27		●	Healthy Adults: 22 - 29

● Within Normal Range ● Boderline High/Low ● Outside Range

YOUR CLINICAL TEST RESULTS

Mr. MUSTAQ AHMED SHAIK

MALE / 48 Yrs / AHB.0001115843 / AHBHC113516

2022 MEDIWHEEL FULL BODY HEALTH CHECK UP MALE ABOVE 40 YEARS

Date : 10/12/2022

INVESTIGATIONS NOT DONE / NOT YET REPORTED / NOT PART OF PACKAGE(LAB,RADIOLOGY & CARDIOLOGY)

Haematology

STOOL ROUTINE

Biochemistry

GLUCOSE - SERUM / PLASMA (POST PRANDIAL)

CARDIOLOGY

ECHO/TMT - OPTIONAL

Ultrasound Radiology

ULTRASOUND - WHOLE ABDOMEN

CARDIOLOGY

ECG

X Ray

X-RAY CHEST PA



Within Normal Range

Boderline High/Low



Outside Range



MC-2547

DEPARTMENT OF BIOCHEMISTRY



Name : Mr. MUSTAQ AHMED SHAIK Age : 48Yr 3Mth 22Days Gender : Male
 UHID : AHB.0001115843 / AHBHC113516 W/BNo/RefNo : AHC
 SIN \ LRN : 8289768 \ 3625810
 Specimen : Plasma
 Ref Doctor : Dr. MHC



Collected on : 10-DEC-2022 01:02:19 PM Received on : 10-DEC-2022 02:30:51 PM Reported on : 10-DEC-2022 02:58:52 PM

2022 MEDIWHEEL FULL BODY HEALTH CHECK UP MALE ABOVE 40 YEARS

TEST NAME	RESULT	BIOLOGICAL REFERENCE INTERVALS	UNITS
GLUCOSE - SERUM / PLASMA (POST PRANDIAL) (HEXO KINASE)			
GLUCOSE - PLASMA (POST PRANDIAL)	151 *	Non-Diabetic : <=140 Impaired Glucose Tolerance : 140-199 Diabetic : >=200	mg/dL

Report Status:Final

* - Abnormal Value

* END OF REPORT *

CHECKED BY 1091281
723076

Printed On : 10-DEC-2022 04:09:24 PM

GOVINDARAJU N L Dr.SABHARI PRIYA S
Clinical Biochemist Registrar

AH-QF-RD-04

DEPARTMENT OF RADIOLOGY

Patient's Details	Mr. MUSTAQ AHMED SHAIK	M	048Y
UHID	AHB.0001115843	Ward/Bed No.	AHC /
I.P.No./Bill No.	AHBHC113516	Scanned on	10-Dec-2022
Accession Number	10601.122134059	Reported On	11:14
Referring Doctor	Dr. MHC		10-Dec-2022

X-RAY CHEST PA VIEW

Clinical information: Routine health check.

Positional rotation present.

Lung fields appear clear bilaterally with normal bronchovascular markings.
 Cardiac silhouette and cardiothoracic ratio appear normal.
 Costophrenic angles appear normal on both sides.
 Domes of the diaphragm appear normal.
 Underlying bony and soft tissue shadows appear normal.

IMPRESSION:

No definite abnormality noted on the chest radiograph.

Suggested clinical correlation

N.B. : This is only a professional opinion and not the final diagnosis. Radiological investigations are subject to variations due to technical limitations. Hence, correlation with clinical findings and other investigations should be carried out to know true nature of illness.

DEPARTMENT OF RADIOLOGY

Patient's Details : Mr. MUSTAQ AHMED SHAIK | M | 048Y
UHID : AHB.0001115843 Ward/Bed No. : AHC /
I.P.No./Bill No. : AHBHC113516 Scanned on : 10-Dec-2022 15:05
Accession Number : 10601.222109833 Reported On :
Referring Doctor : Dr. MHC

ULTRASOUND WHOLE ABDOMEN

Clinical Information: - General health checkup.

Liver appears normal in size, shape and echopattern. No focal parenchymal lesions identified. No evidence of intra/extrahepatic biliary tree dilatation noted. Portal vein appears to be of normal size.

Gall bladder: Partially distended.

Spleen appears normal in size, shape and echopattern. No focal parenchymal lesions identified.

Pancreas: Head and body appear normal. Tail obscured by bowel gas.

Both kidneys appear normal in size, shape and echopattern. Corticomedullary differentiation appears maintained. No evidence of calculi or hydronephrosis seen on either side.

Urinary bladder: partially distended. Prevoid volume ~ 150cc, postvoid volume ~28 cc


Prostate appears enlarged in size (volume ~ 28 cc).

No evidence of ascites or pleural effusion seen.

IMPRESSION:

Prostatomegaly.

-Suggested clinical correlation.

(Enclosed report) 

**DR. ANJITHA S
RESIDENT**

**Dr. SHANTHALA Y
MBBS, DMRD, DNB
CONSULTANT RADIOLOGIST**

N.B. : This is only a professional opinion and not the final diagnosis. Radiological investigations are subject to variations due to technical limitations. Hence, correlation with clinical findings and other investigations should be carried out to know true nature of illness.

Rate 78
 PR 151
 QRSD 115
 QT 414
 QTc 472
 --AXIS--
 P 48
 QRS -35
 T

IHB.000116843
 MR. MUSTAQ AHMED SHAIK
 Age: 48 Year(s) Year(s)/Male
 0 Dec 2022 8:38:45 AM



12 Lead; Standard Placement



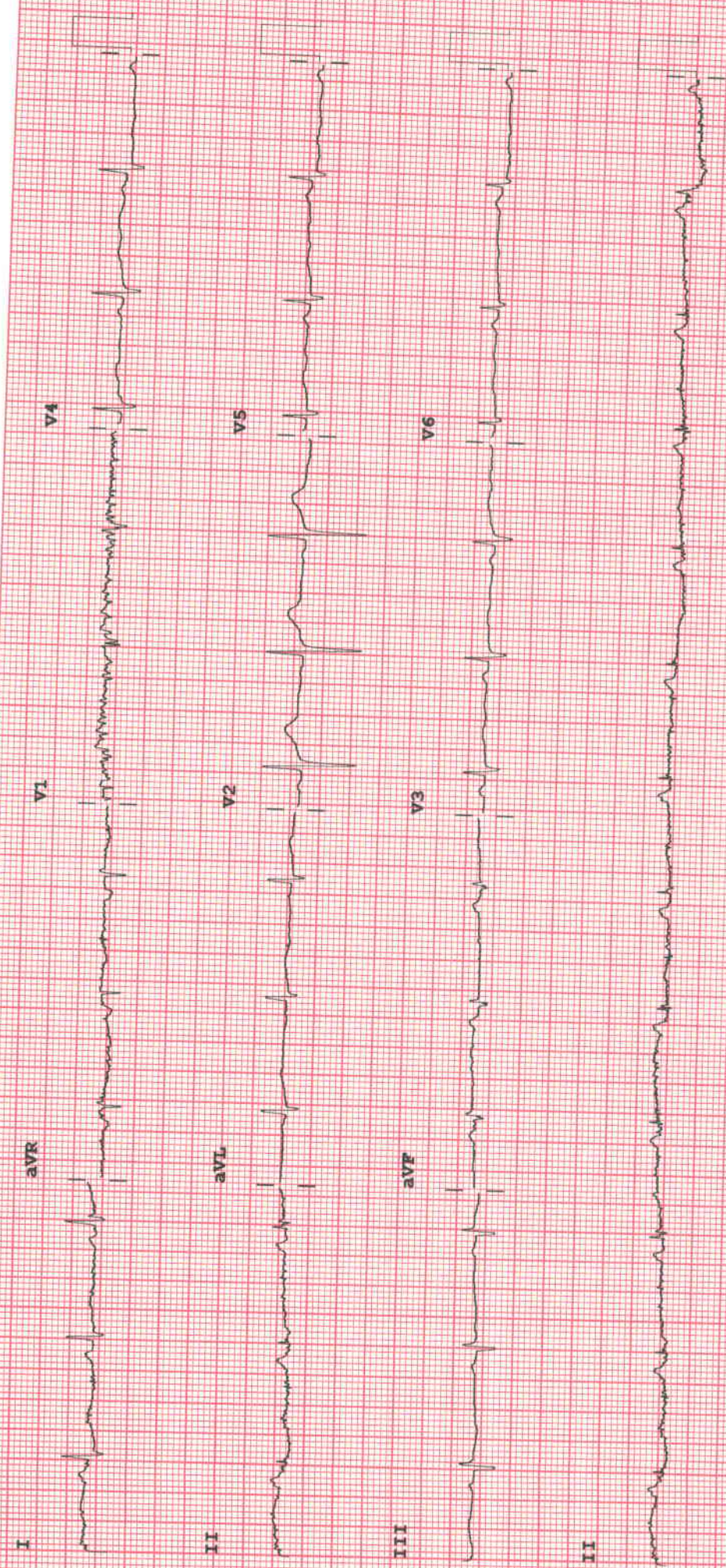

Device: Speed: 25 mm/sec Limb: 10 mm/mV Chest: 10.0 mm/mV
 P 50~ 0.15-100 Hz 100B CL P?

APOLLO HOSPITALS

Patient Details

Date: 10-Dec-22

Time: 14:07:55

Name: MUSTAQ AHMED SHAIK ID: AHB1115843

Height: 173 cms

Age: 48 y

Sex: M

Weight: 84 Kgs



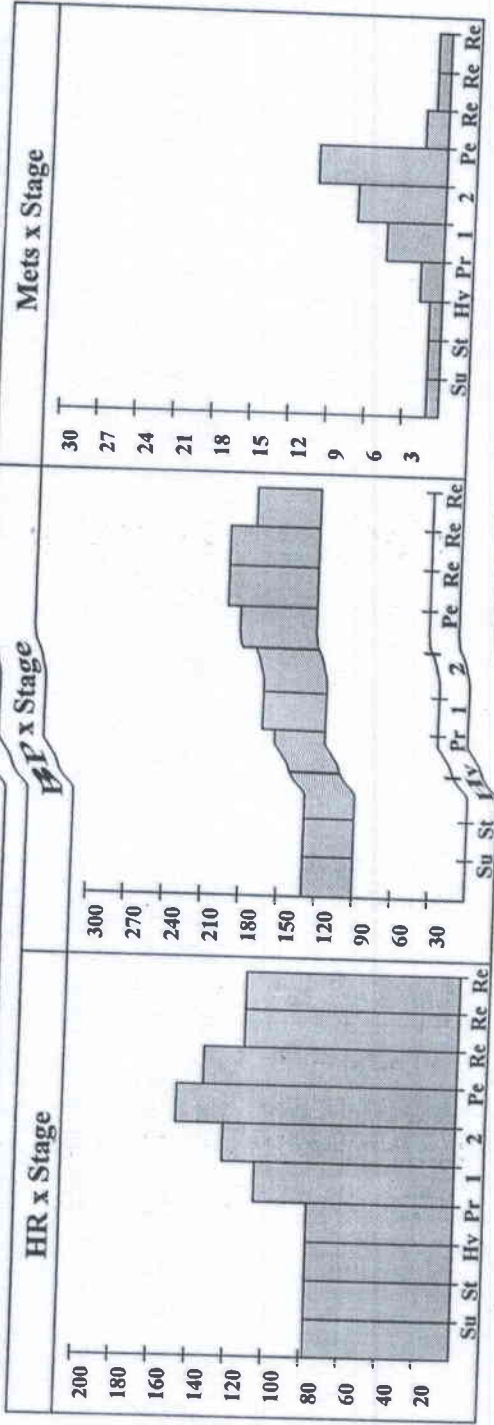

Interpretation

GOOD EFFORT TOLERANCE
 NORMAL HR AND BP RESPONSE
 NO ANGINA OR ARRHYTHMIAS
 NO SIGNIFICANT ST-T CHANGES NOTED
 IMP:- STRESS TEST NEGATIVE FOR INDUCIBLE ISCHAEMIA.

Ref. Doctor: AHC

Doctor: DR K M NAIR

(Summary Report edited by user)