



DIAGNOSTICS REPORT

Patient Name	: Mr. KALLOL BHATTACHARJEE	Order Date	: 21/12/2022 12:48
Age/Sex	: 50 Year(s)/Male	Report Date	: 21/12/2022 19:00
UHID	: NMHK.2201430	IP No	:
Ref. Doctor	: NMH	Facility	: NARAYAN MEMORIAL HOSPITAL
Address	: A3/11 SAIDHAM, DIAMOND PARK, JOKA, Kolkata, West Bengal, 700104	Mobile	: 7980020096

USG REPORT OF WHOLE ABDOMEN (SCREENING)

LIVER : Liver is normal in size (14.5 cm). **Parenchymal echogenicity is raised.** Intrahepatic biliary radicles are not dilated. No focal mass lesion is seen.

PORTA :PV : Normal. PV measures 0.8 cm.
CD : Normal.

GALL BLADDER :Gall bladder is normal in size, contour, outline and position. No calculus is seen. Wall thickness is normal.

PANCREAS :Pancreas is normal in size and parenchymal echogenicity. Pancreatic duct is not dilated.

SPLEEN :Spleen is not enlarged and parenchyma shows normal homogeneous pattern. Spleen measures : 11.6 cm.

KIDNEYS :Both kidneys are normal in size, shape, outline, position and parenchymal echogenicity. Corticomedullary differentiation maintained. No evidence of any calculus/ mass / hydronephrosis is seen.

Right kidney measures : 10.2 cm x 4.3 cm
Left kidney measures : 10.3 cm x 4.6 cm.

URINARY BLADDER : Urinary bladder is normal in contour, outline and distension. No vesical lesion is seen.

DIAGNOSTICS REPORT

Patient Name	: Mr. KALLOL BHATTACHARJEE	Order Date	: 21/12/2022 12:48
Age/Sex	: 50 Year(s)/Male	Report Date	: 21/12/2022 19:00
UHID	: NMHK.2201430	IP No	:
Ref. Doctor	: NMH	Facility	: NARAYAN MEMORIAL HOSPITAL
Address	: A3/11 SAIDHAM, DIAMOND PARK, JOKA, Kolkata, West Bengal, 700104	Mobile	: 7980020096

POST VOID BLADDER : No significant residual urine is seen.

PROSTATE : Prostate is enlarged in size. Outline and echotexture appear normal. No focal lesion is seen. Prostate measures 3.7 cm x 3.9 cm x 4.0 cm. It weight approx 30.7 gm.

PERITONEUM : : No free fluid is noted.

RETROPERITONEUM : IVC and aorta appear normal. No lymphadenopathy is seen.

IMPRESSION :

1. Grade I fatty liver.
2. Grade I prostatomegaly.



Dr.Sayani Mahal , MD Radiology
(AIIMS),PDCC (AIIMS)

RegNo: 74369



DIAGNOSTICS REPORT

Patient Name	: Mr. KALLOL BHATTACHARJEE	Order Date	: 21/12/2022 12:48
Age/Sex	: 50 Year(s)/Male	Report Date	: 21/12/2022 15:02
UHID	: NMHK.2201430	IP No	:
Ref. Doctor	: NMH	Facility	: NARAYAN MEMORIAL HOSPITAL
Address	: A3/11 SAIDHAM, DIAMOND PARK, JOKA,Kolkata, West Bengal, 700104	Mobile	: 7980020096

CHEST X-RAY REPORT OF PA VIEW

Lung fields are clear. No focal parenchymal opacity is seen.

No appreciable pleural thickening / calcification is noted.

Costo-phrenic angles are normal.

Cardiac shadow appears normal.

Bilateral hilar shadows are normal.

No obvious bony abnormality is seen.

Dr. Sayani Mahal, MD Radiology
(AIIMS), PDCC (AIIMS)

RegNo: 74369



DIAGNOSTICS REPORT

Patient Name	: Mr. KALLOL BHATTACHARJEE	Order Date	: 21/12/2022 12:48
Age/Sex	: 50 Year(s)/Male	Report Date	: 21/12/2022 20:04
UHID	: NMHK.2201430	IP No	:
Ref. Doctor	: NMH	Facility	: NARAYAN MEMORIAL HOSPITAL
Address	: A3/11 SAIDHAM, DIAMOND PARK, JOKA, Kolkata, West Bengal, 700104	Mobile	: 7980020096

STRESS TEST (TREAD MILL)

The patient exercised according to the BRUCE for 7.55 mins, achieving a work level of Max. METS: 10.2. The resting heart rate of 77 bpm rose to a maximal heart rate of 155 (91% of Pr.MHR) bpm. The resting blood pressure of 120/70 mmHg, rose to a maximum blood pressure of 150/70 mmHg. The exercise stress test was stopped due to THR achieved.

Interpretation

Summary: Resting ECG: normal. Functional capacity: normal. HR response to Exercise: appropriate. BP response to Exercise: appropriate. Chest pain: none. Arrhythmia: none. ST changes: Horizontal and downsloping depression noted in inferior leads during recovery.

Conclusion

**EXERCISE STRESS TEST IS POSITIVE FOR EVIDENCE OF PROVOCABLE MYOCARDIAL ISCHAEMIA.
GOOD EFFORT TOLERANCE.**

Please correlate clinically.

**Dr.INDIRA BANERJEE ,
MD,DNB,MRCPC (UK)**

Board Certified Comprehensive
Echocardiographer (USA)

Narayan Memorial Hospital

(A Unit of Narayan Health Services Pvt. Ltd.)



DIAGNOSTICS REPORT

HCU

Patient Name	: Mr. KALLOL BHATTACHARJEE	Order Date	: 21/12/2022 12:48
Age/Sex	: 50 Year(s)/Male	Report Date	: 21/12/2022 13:14
UHID	: NMHK.2201430	IP No	:
Ref. Doctor	: NMH	Facility	: NARAYAN MEMORIAL HOSPITAL
Address	: A3/11 SAIDHAM, DIAMOND PARK, JOKA, Kolkata, West Bengal, 700104	Mobile	: 7980020096

ELECTROCARDIOGRAM REPORT (ECG)

HR : 59 bpm
Rhythm : Sinus
P wave : Normal
PR Interval : 176 msec
QRS axis : Normal (60 Degree)
QRS duration : 82 msec
QRS configuration : Normal
T wave : Non specific changes
ST segment : Non specific changes
QTc : 370 msec
QT : 370 msec

IMPRESSION:

- Sinus rhythm. Normal QRS axis.
 - Non specific ST-T changes.
- Clinical correlation please.


Dr. MUNNA DAS, MD
(MEDICINE), DM (CARDIOLOGY)
Consultant Cardiologist
RegNo: 55696

KALLOL BHATTACHARJEE

2201430

Male

50 years / kg

HR 59/min

Intervals:
RR 1015 ms
P 106 ms
PR 176 ms
QRS 82 ms
QT 370 ms
QTc 370 ms
(Bazett)

Axis:
P 64°
QRS 60°
T 11°

SINUS RHYTHM
NORMAL ECG
6.02

UNCONFIRMED REPORT

10 mm/mV

10 mm/mV



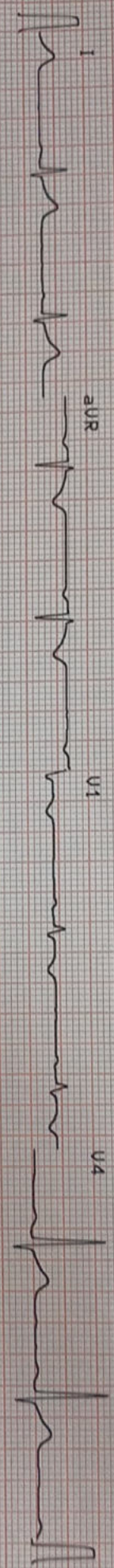

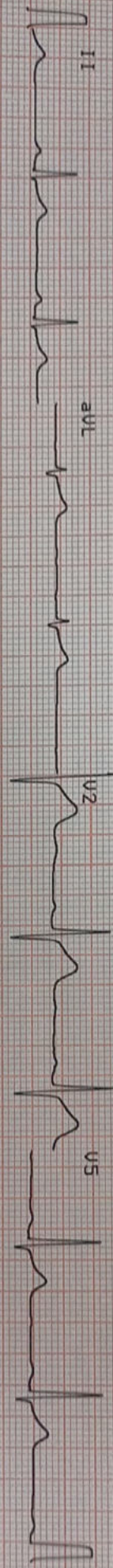

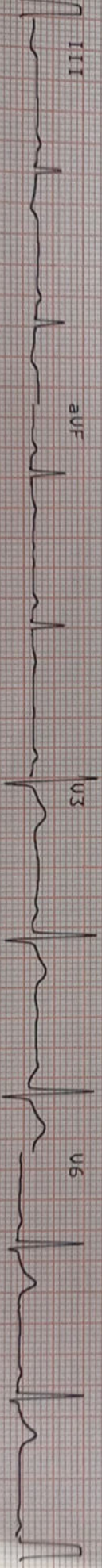

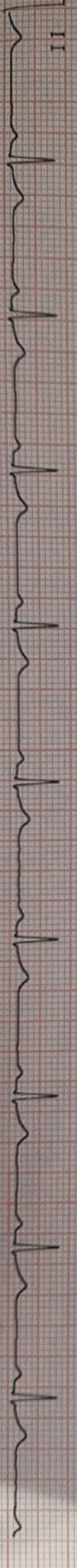

0.05-25 Hz (50), F50, 55F 585 21.12.2022 11:25:05

NARAYAN MEMORIAL HOSPITAL, BEHALA

AT-102plus 1.25 Ct