

**HEALTH CHECK UP**

Name : KUMAR GANDHARVA

Date : 21/04/23

Age : 39 yrs

Sex : Male / Female

Marital status : Married / Single

**PERSONAL HISTORY**

Habits : Smoking / Tobacco & Snuff / Alcohol NO

Drug allergy if any : NO

Medical : NO

Surgical : NO

Height 172 cm Weight 85 Kg. BP 110/80 Pulse 65/min

Vision : Rt 6/6 Lt 6/12 With Spectacles Rt. Lt.

Colour Vision : Normal / Abnormal Near Vision 1/500 eyes

**FAMILY HISTORY**

Father DM Mother NORMAL Siblings 1(S) 45; DM

CVS : Heart Sound ..... Normal Murmurs ..... Absent Thrills ..... Absent

RS : Rate ..... /mt Breath sounds ..... Normal Adventitious ..... Absent

ABDOMEN : Tenderness ..... Absent Rigidity ..... Absent Bowel sound ..... Normal

Liver ..... NAD Kidney ..... NAD Hernia ..... Absent

CNS : Cranial Nerves ..... NAD Sensory System ..... NAD Motor System ..... NAD

ENT ..... NAD

Remarks Advised: HbA, C levels.

Dr. Bharti Jeswani MBBS      Dr. Seema Kale MBBS, MD      Dr. S. K. Suri MBBS      Dr. Meenakshi MBBS



HOME SAMPLE COLLECTION FACILITY AVAILABLE



**APOLLO CLINIC**  
C-70 RAJOURI GARDEN

Medicaid

**Last Name:** MIR KUMAR GANDHARVA  
**ID:** .1007  
**Date:** 21/04/2023  
**Predicted:** ERS 93

**Date of Birth:** 18/01/1984  
**Sex:** Male  
**Ethnic Corr:** 100%  
**Description:**  
**Comments:**

**Age:**  
**Weight (Kg):**  
**Height (cm):**  
**BSA (m2):**  
**Smoke:**

**Spirometry Results**

Parameter	Pred	Pre	%Pred
FVC	4.55	3.45	76
FEV <sub>5</sub>	---	1.96	---
FEV <sub>1</sub>	3.77	2.87	76
PEFR	9.03	7.05	78
PIFR	---	0.16	---
FEF <sub>25-75</sub>	4.36	3.96	91
FEF <sub>25%</sub>	7.79	6.82	88
FEF <sub>50%</sub>	4.96	4.68	94
FEF <sub>75%</sub>	2.14	2.09	98
FEV <sub>1</sub> /FVC	80.19	83.19	104
FVC Time	---	1.84	---
SVC	4.75	9.4	198
ERV	---	4.45	---
IRV	---	1.25	---
VE	---	32.89	---
Rf	---	8.89	---
Ti	---	3	---
Te	---	3.75	---
Vt	---	3.7	---
Vt/Ti	---	1.23	---
TV/Tot	---	0.44	---
IC	---	4.95	---
MVV	---	134.91	---
MRF	---	55.4	41
MVt	---	20	---
MVVt	---	2.77	---
ELA	---	15.38	---
<b>ELA (Years)</b>	<b>37</b>	<b>65</b>	<b>---</b>

Pre Medication Report Indicates  
Mild Restriction( %FEV<sub>1</sub>/FVC>80%Pred%FEV<sub>1</sub>/FVC and 80%PredFVC>FVC>65%PredFVC)



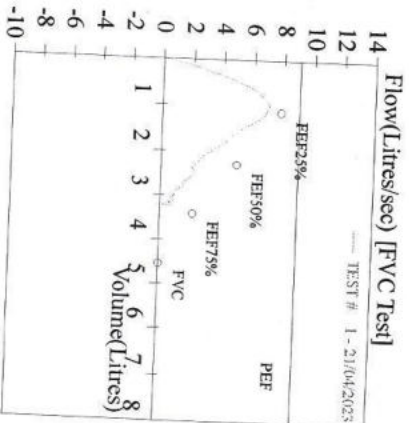

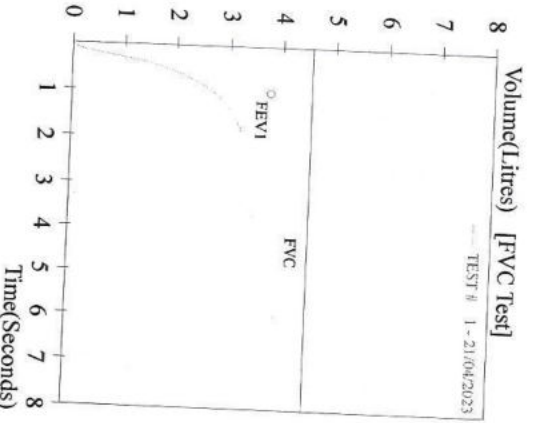

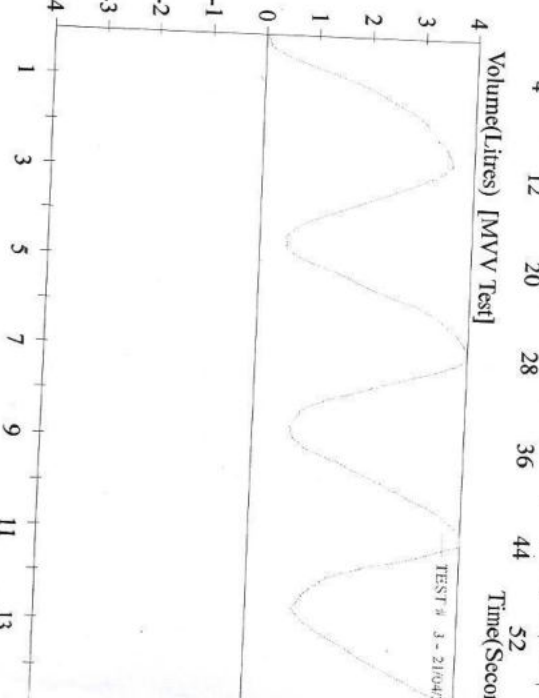

Patient Name	: Mr. Kumar Gandharva	Age / Gender	: 39Y/Male
UHID/MR No.	: FRAJ.0000228196	OP Visit No	: FRAJOPV103668
Visit Date	: 21-04-2023 09:56	Reported on	: 21-04-2023 12:51
Sample Collected on	: 21-04-2023 10:05	Specimen	: EDTA Blood
Ref Doctor	: SELF	Pres Doctor:	:
Emp/Auth/TPA ID	: huig[p5465		
Sponsor Name	: MEDIWHEELS HEALTH CARE		

DEPARTMENT OF LABORATORY MEDICINE

TEST NAME	RESULT	BIOLOGICAL REFERENCE INTERVALS	UNITS
<b>BLOOD GROUP AND RH TYPE</b>			
ABO Group	A		
RH	Positive		
<b>HAEMOGRAM</b>			
Hb(Haemoglobin) Method: Non Cyanide	13.9	13 - 17	gm/dl
PCV / Haematocrit Method: Pulse Height Detection	40.2	40 - 50	%
ESR. Method: Westergren's Method.	07	0 - 20	mms at the end of 1 hr
Total Leukocyte Count Method: DC Detection Method	5000	4000 - 10000	/Cumm
Platelet Count Method: DC Detection Method	1.58	1.5 - 4.1	lakhs/cumm
RBC Count Method: DC Detection Method	4.3*	4.5 - 6.0	Million/Cumm
MCV Method: Calculated.	93.0	77 - 98	fl
MCH. Method: Calculated	32.0	27 - 32	pg
MCHC. Method: Calculated.	34.5	31.5 - 34.5	gm/dl
Neutrophil Method: Slide Test	53	40 - 70	%
Lymphocyte Method: Slide Test	40	20 - 40	%
Eosinophil Method: Slide Test	04	1 - 6	%
Monocyte Method: Slide Test	03	2 - 10	%

Note: PERIPHERAL SMEAR - RBC's are normocytic normochromic. Leucocyte counts are within normal limits. Platelets are normal in number & morphology.  
No immature cells or haemoparasite detected.

IMPRESSION: NORMOCYTIC NORMOCHROMIC BLOOD PICTURE.

End of the report

• CLINICAL CORRELATION IS ESSENTIAL FOR FINAL DIAGNOSIS. • IF THE TESTS RESULTS ARE UNEXPECTED PLEASE CONTACT THE LABORATORY.  
• ALL THE CONGENITAL ANOMOLIES IN THE FETUS MAY NOT BE DIAGNOSED IN ULTRASONOGRAPHY. • THIS REPORT IS NOT VALID FOR MEDICOLEGAL PURPOSE.

Licensee : Bharti Medicare Pvt. Ltd. The Apollo Clinic, C-70, Major Sudesh Kumar Marg, Opp. Madhav Park, Near Main Market, Rajouri Garden, New Delhi-110 027  
Phone : (011) 2591 8222 / 8333 / 8444, 9811061009, E-mail : rajourigarden@theapolloclicin.com, Website : www.apolloclicinrajourigarden.com Page 1 of

MSME UAM NO. : DL11E0021531




Patient Name : Mr. Kumar Gandharva  
UHID/MR No. : FRAJ.0000228196  
Visit Date : 21-04-2023 09:56  
Sample Collected on : 21-04-2023 10:05  
Ref Doctor : SELF  
Emp/Auth/TPA ID : huig[p5465  
Sponsor Name : MEDIWHEELS HEALTH CARE

Age / Gender : 39Y/Male  
OP Visit No : FRAJOPV103668  
Reported on : 21-04-2023 12:51  
Specimen : EDTA Blood  
Pres Doctor: :

*Results are to be correlated clinically*

Lab Technician / Technologist  
Yogita

  
Dr. Prashant Purwar  
MBBS, DCP  
Consultant Pathologist

• CLINICAL CORRELATION IS ESSENTIAL FOR FINAL DIAGNOSIS. • IF THE TESTS RESULTS ARE UNEXPECTED PLEASE CONTACT THE LABORATORY.  
• ALL THE CONGENITAL ANOMOLIES IN THE FETUS MAY NOT BE DIAGNOSED IN ULTRASONOGRAPHY. • THIS REPORT IS NOT VALID FOR MEDICOLEGAL PURPOSE.

Licensee : Bharti Medicare Pvt. Ltd. The Apollo Clinic, C-70, Major Sudesh Kumar Marg, Opp. Madhav Park, Near Main Market, Rajouri Garden, New Delhi-110 027  
Phone : (011) 2591 8222 / 8333 / 8444, 9811061009, E-mail : rajourigarden@theapolloclinic.com, Website : www.apolloclinicrajourigarden.com Page 2 of

**MSME UAM NO. : DL11E0021531**

Patient Name : Mr. Kumar Gandharva  
 UHID/MR No. : FRAJ.0000228196  
 Visit Date : 21-04-2023 09:56  
 Sample Collected on : 21-04-2023 10:05  
 Ref Doctor : SELF  
 Emp/Auth/TPA ID : huig[p5465  
 Sponsor Name : MEDIWHEELS HEALTH CARE

Age / Gender : 39Y/Male  
 OP Visit No : FRAJOPV103668  
 Reported on : 21-04-2023 14:38  
 Specimen : Plasma(Fluoride)  
 Pres Doctor: :

DEPARTMENT OF LABORATORY MEDICINE

TEST NAME	RESULT	BIOLOGICAL REFERENCE INTERVALS	UNITS
<b>GLUCOSE - ( FASTING )</b>			
GLUCOSE - ( FASTING ) Method: (GOD-POD).	102	70 - 110	mg/dL
<b>GLUCOSE - ( POST PRANDIAL)</b>			
GLUCOSE - ( POST PRANDIAL) Method: (GOD-POD)	115	70-140	mg/dl
<b>GLYCOSYLATED HEMOGLOBIN (HBA1C)</b>			
GLYCOSYLATED HEMOGLOBIN (HBA1C) - WHOLE BLOOD Method: BORONATE AFFINITY	5.6	4.2 - 6.0	%
<b>Thyroid Profile 2(Free T4, Free T3 And TSH)</b>			
Serum FT3	4.5	3.2 - 5.9	pmol/l
Serum FT4	15.7	10.6 - 21.0	pmol/l
Serum TSH	3.4	0.38 - 5.0	uIU/ml
<b>LIPID PROFILE TEST (PACKAGE)</b>			
CHOLESTEROL Method: CHOD - PAP	189	Desirable < 200 Borderline High : 200-239 High : > 240	mg/dl
Triglyceride Method: GPO-PAP	145	50-200	mg/dl
HDL Method: DIRECT	50.0	30 - 50	mg/dl
LDL Method: DIRECT	110.0*	60 - 100	mg/dl
VLDL Method: Calculated	29.0	<40	mg/dl
CHOLESTEROL / HDL RATIO Method: Calculated.	3.7	0 - 4.5	

End of the report

Results are to be correlated clinically

Lab Technician / Technologist  
Yogita

  
Dr. Prashant Purwar

MBBS DCP  
Consultant Pathologist

• CLINICAL CORRELATION IS ESSENTIAL FOR FINAL DIAGNOSIS. • IF THE TESTS RESULTS ARE UNEXPECTED PLEASE CONTACT THE LABORATORY.  
 • ALL THE CONGENITAL ANOMALIES IN THE FETUS MAY NOT BE DIAGNOSED IN ULTRASONOGRAPHY. • THIS REPORT IS NOT VALID FOR MEDICOLEGAL PURPOSE.

Licensee : Bharti Medicare Pvt. Ltd. The Apollo Clinic, C-70, Major Sudesh Kumar Marg, Opp. Madhav Park, Near Main Market, Rajouri Garden, New Delhi-110 027  
 Phone : (011) 2591 8222 / 8333 / 8444, 9811061009, E-mail : rajourigarden@theapolloclinic.com, Website : www.apolloclinicrajourigarden.com Page 1 of

MSME UAM NO. : DL11E0021531

Patient Name : Mr. Kumar Gandharva  
 JHID/MR No. : FRAJ.0000228196  
 Visit Date : 21-04-2023 09:56  
 Sample Collected on : 21-04-2023 10:02  
 Ref Doctor : SELF  
 Emp/Auth/TPA ID : huig[p5465  
 Sponsor Name : MEDIWHEELS HEALTH CARE

Age / Gender : 39Y/Male  
 OP Visit No : FRAJOPV103668  
 Reported on : 21-04-2023 14:39  
 Specimen : Serum  
 Pres Doctor: :

DEPARTMENT OF LABORATORY MEDICINE

TEST NAME	RESULT	BIOLOGICAL REFERENCE INTERVALS	UNITS
<b>LIVER FUNCTION TEST (PACKAGE)</b>			
BILIRUBIN - TOTAL. Method: Jendrassik	0.89	0.1 - 1.3	mg/dl
Bilirubin (Direct)-Serum Method: Diazo.	0.24	0 - 0.3	mg/dl
A/G Method: Calculated	1.6	1.0 - 2.0	
BILIRUBIN - INDIRECT. Method: Calculated.	0.65	<1.1	mg/dl
SGOT /AST Method: IFCC (With P5P)	34.2	0 - 35	U/L
SGPT/ALT Method: IFCC (With P5P)	45.0	0 - 45	U/L
ALKALINE PHOSPHATE Method: AMP BUFFER	59.3	30 - 117	U/L
GGT. Method: SZAZ	13.1	10 - 50	U/L
TOTAL PROTEIN Method: Biuret	7.4	5.8-8.0	g/dl
ALBUMIN Method: BCG	4.6	3.7-5.2	g/dl
GLOBULIN Method: Calculated	2.8	2.5 - 3.5	mg/dL

End of the report

Results are to be correlated clinically

Lab Technician / Technologist  
Yogita

Dr. Prashant Purwar  
MBBS, DCP  
Consultant Pathologist

• CLINICAL CORRELATION IS ESSENTIAL FOR FINAL DIAGNOSIS. • IF THE TESTS RESULTS ARE UNEXPECTED PLEASE CONTACT THE LABORATORY.  
 • ALL THE CONGENITAL ANAMOLIES IN THE FETUS MAY NOT BE DIAGNOSED IN ULTRASONOGRAPHY. • THIS REPORT IS NOT VALID FOR MEDICOLEGAL PURPOSE.

Licensee : Bharti Medicare Pvt. Ltd. The Apollo Clinic, C-70, Major Sudesh Kumar Marg, Opp. Madhav Park, Near Main Market, Rajouri Garden, New Delhi-110 027  
 Phone : (011) 2591 8222 / 8333 / 8444, 9811061009, E-mail : rajourigarden@theapolloclinik.com, Website : www.apolloclinikrajourigarden.com Page 1 of

MSME UAM NO. : DL11E0021531



Patient Name : Mr. Kumar Gandharva  
 UHID/MR No. : FRAJ.0000228196  
 Visit Date : 21-04-2023 09:56  
 Sample Collected on : 21-04-2023 10:02  
 Ref Doctor : SELF  
 Emp/Auth/TPA ID : huigp5465  
 Sponsor Name : MEDIWHEELS HEALTH CARE

Age / Gender : 39Y/Male  
 OP Visit No : FRAJOPV103668  
 Reported on : 21-04-2023 14:40  
 Specimen : Serum  
 Pres Doctor: :


DEPARTMENT OF LABORATORY MEDICINE

TEST NAME	RESULT	BIOLOGICAL REFERENCE INTERVALS	UNITS
<b>KFT - RENAL PROFILE-SERUM</b>			
UREA Method: Urease	23.3	10-50	mg/dl
Creatinine Method: Jaffe	0.96	0.5 - 1.3	mg/dl
Uric Acid Method: Uricase	6.3	3.5 - 7.2	mg/dl
Sodium(Na) Method: ISE	140.1	136 - 142	mmol/L
Potassium(K) Method: ISE	4.2	3.8 - 5.0	mmol/L
Chloride(Cl) Method: ISE	98.7	95 - 103	mmol/L
Calcium. Method: OCPC	9.5	9.2 - 11.0	mg/dl
Phosphorus Method: Molybdate UV	2.4	2.3 - 4.7	mg/dl

End of the report

Results are to be correlated clinically

Lab Technician / Technologist  
Yogita

  
 Dr. Prashant Purwar  
 MBBS, DCP  
 Consultant Pathologist

• CLINICAL CORRELATION IS ESSENTIAL FOR FINAL DIAGNOSIS. • IF THE TESTS RESULTS ARE UNEXPECTED PLEASE CONTACT THE LABORATORY.  
 • ALL THE CONGENITAL ANOMALIES IN THE FETUS MAY NOT BE DIAGNOSED IN ULTRASONOGRAPHY. • THIS REPORT IS NOT VALID FOR MEDICOLEGAL PURPOSE.

Licensee : Bharti Medicare Pvt. Ltd. The Apollo Clinic, C-70, Major Sudesh Kumar Marg, Opp. Madhav Park, Near Main Market, Rajouri Garden, New Delhi-110 027  
 Phone : (011) 2591 8222 / 8333 / 8444, 9811061009, E-mail : rajourigarden@theapolloclinic.com, Website : www.apolloclinicrajourigarden.com Page 1 of

MSME UAM NO. : DL11E0021531

Patient Name : Mr. Kumar Gandharva  
 UHID/MR No. : FRAJ.0000228196  
 Visit Date : 21-04-2023 09:56  
 Sample Collected on : 21-04-2023 10:05  
 Ref Doctor : SELF  
 Emp/Auth/TPA ID : huig[p5465  
 Sponsor Name : MEDIWHEELS HEALTH CARE

Age / Gender : 39Y/Male  
 OP Visit No : FRAJOPV103668  
 Reported on : 21-04-2023 12:51  
 Specimen : Urine  
 Pres Doctor: :

DEPARTMENT OF LABORATORY MEDICINE

URINE ROUTINE EXAMINATION

URINE EXAMINATION TEST REPORT

Test Name	Observed Value	Unit	Reference Range
<b>Urine R/M Examination</b>			
Quantity	30	ml.	
Colour	Pale Yellow		Pale Yellow
Transparency	Clear		Clear
Urine Specific Gravity	1.025		1.005 - 1.030
Dipstick			
pH	6.0		5.5 - 7.5
Dipstick / pH paper			
<b>Chemical Examination</b>			
Protein	Nil		Nil
Dipstick/Heat & acetic acid			
Sugar	Nil		Nil
Dipstick/Benedicts reagent			


**Microscopic Examination**

Pus Cells	2-4		
RBC'S	Nil	/HPF	1-2
Casts	Nil	/HPF	Nil
Crystals	Nil	/HPF	Nil
Epithelial Cells	Occasional	/HPF	Nil
Bacteria	Nil	/HPF	1-2
		/HPF	Nil

End of the report

Results are to be correlated clinically

Lab Technician / Technologist  
 Dr. Prashant

  
 Dr. Prashant Purwar  
 MBBS, DCP  
 Consultant Pathologist

• CLINICAL CORRELATION IS ESSENTIAL FOR FINAL DIAGNOSIS. • IF THE TESTS RESULTS ARE UNEXPECTED PLEASE CONTACT THE LABORATORY.  
 • ALL THE CONGENITAL ANOMOLIES IN THE FETUS MAY NOT BE DIAGNOSED IN ULTRASONOGRAPHY. • THIS REPORT IS NOT VALID FOR MEDICOLEGAL PURPOSE.

Licensee : Bharti Medicare Pvt. Ltd. The Apollo Clinic, C-70, Major Sudesh Kumar Marg, Opp. Madhav Park, Near Main Market, Rajouri Garden, New Delhi-110 027  
 Phone : (011) 2591 8222 / 8333 / 8444, 9811061009, E-mail : rajourigarden@theapolloclicin.com, Website : www.apolloclicinrajourigarden.com Page 1 of

MSME UAM NO. : DL11E0021531



Name : MR KUMAR GANDHARVA

Age/sex: 39YRS/  
M

Ref

Date 21/04/2023

**TMT (Tread Mill / Stress Test)**

**Result :** The pre exercise ECG was normal with no significant ST-T segment changes. During peak exercise & recovery there were no significant ST-T change seen. Person could exercise for 06 min. 26 sec on the Bruce protocol & achieved a workload of 10.80 mets.

He/She attained a peak heart rate of 180 beats/minute which is 99 % of the predicted maximum heart rate. The exercise was terminated owing to THR. There was no classical angina and no arrhythmia. Clinically the blood pressure response was normal [140/80] and there was no S3 S4 gallop in the recovery period.

**IMPRESSION: -** NORMAL EXERCISE TOLERANCE.  
NORMAL HEMODYNAMIC RESPONSE.  
TMT IS NEGATIVE FOR PROVOCABLE  
ISCHAEMIA



Dr. SEEMA KALE MD  
SEN. PHYSICIAN

• CLINICAL CORRELATION IS ESSENTIAL FOR FINAL DIAGNOSIS. • IF THE TESTS RESULTS ARE UNEXPECTED PLEASE CONTACT THE LABORATORY.  
• ALL THE CONGENITAL ANOMOLIES IN THE FETUS MAY NOT BE DIAGNOSED IN ULTRASONOGRAPHY. • THIS REPORT IS NOT VALID FOR MEDICOLEGAL PURPOSE.

Licensee : Bharti Medicare Pvt. Ltd. The Apollo Clinic, C-70, Major Sudesh Kumar Marg, Opp. Madhav Park, Near Main Market, Rajouri Garden, New Delhi-110 027  
Phone : (011) 2591 8222 / 8333 / 8444, 9811061009, E-mail : rajourigarden@theapolloclinic.com, Website : www.apolloclinicrajourigarden.com

MSME UAM NO. DI 11E0021531

Patient Name : Mr. Kumar Gandharav	MR No	: FRAJ0000
Age/Sex : 39Y/M	Visit No	: FRAJOPV
Pres Doctor :	Bill Date	: 21.04.2023
Ref.by :	Report Date	: 21.04.2023

---

**ULTRASOUND WHOLE ABDOMEN**

**LIVER:** Liver is normal in size with increased parenchymal echogenicity s/o fatty liver. No focal intra-hepatic lesion detected. Intra-hepatic biliary radicals are not dilated. Portal vein is normal in calibre.

**GALL BLADDER:** Gall bladder is well visualised. Its wall thickness is normal. No calculus or mass lesion is seen in gall bladder.

**PANCREAS:** Pancreas appears normal in size and echopattern.  
**SPLEEN:** Spleen appears normal in size and echopattern.

**KIDNEYS:** Both kidneys are normal in position, size and outline. Cortico-medullary differentiation of both kidneys is maintained. Central sinus echoes are compact.No calculus / hydronephrosis is noted.

Visualised parts of retroperitoneum do not show any lymphadenopathy.


**URINARY BLADDER:** Urinary bladder is well distended and shows clear contents.

**PROSTATE:** Prostate is normal in shape, size and echotexture.

No free fluid detected.

**IMPRESSION: - MILD FATTY LIVER CHANGES.**

To be correlate clinically.

  
**Dr. Manish Kumar**  
**Consultant Radiologist.**

**Disclaimer:** Renal calculi less than 5mm could be missed on an Ultrasound. NCCT KUB is the modality of choice for the same.

• CLINICAL CORRELATION IS ESSENTIAL FOR FINAL DIAGNOSIS. • IF THE TESTS RESULTS ARE UNEXPECTED PLEASE CONTACT THE LABORATORY.  
• ALL THE CONGENITAL ANAMOLIES IN THE FETUS MAY NOT BE DIAGNOSED IN ULTRASONOGRAPHY. • THIS REPORT IS NOT VALID FOR MEDICOLEGAL PURPOSE.

Licensee : Bharti Medicare Pvt. Ltd. The Apollo Clinic, C-70, Major Sudesh Kumar Marg, Opp. Madhav Park, Near Main Market, Rajouri Garden, New Delhi-110 027  
Phone : (011) 2591 8222 / 8333 / 8444, 9811061009, E-mail : rajourigarden@theapolloclicin.com, Website : www.apolloclicinrajourigarden.com

MSME UAM NO - DI 11E0021531

Patient Name	: Mr. Kumar Gandharva	MR No	: FRAJ.0000228196
Age/Sex	: 39 Y/M	Visit No	: FRAJOPV103668
Pres Doctor	:	Bill Date	:21-04-2023 09:56
Ref.by	: SELF	Report Date	: 21-04-2023 11:46

**X-RAY CHEST PA VIEW**

- Both lungs fields do not show any active parenchymal lesion.
- Both costophrenic angles are normal.
- B/L hila appear normal in size & density.
- Both domes of diaphragm are normal.
- Cardiac silhouette appears normal.
- Visualised soft tissues and bony cage appear normal.

**IMPRESSION:- NORMAL STUDY.**

To be correlate clinically.

  
**Dr. Manish Kumar**  
Consultant Radiologist.