



दिवाकर डायग्नोस्टिक सेंटर

E-7/636, पंजाब नेशनल बैंक के पास, मैन रोड, अरेरा कॉलोनी, भोपाल (म.प्र.)

मॉ : 9826340190

Pt Name :	Mr.Sourabh Mane
Age :	38/M
Lab. No. :	02
Date :	28/10/2023

EXAMINATION OF BLOOD

TEST	RESULT	NORMAL VALUE
Haemoglobin	13.5gms%	Female 12-16gms%, Male 14-18gms%
Red Cell count	5.52	4.5-5.6 million /cumm
Platelet Count	2.57	1.5-5.6 Lac/cumm
Leucocytes per.cu.mm	7100/cumm	5000-11000/cumm
Neutrophils	52%	50-70%
Lymphocytes	37%	20-40%
Eosinophils	06%	0-7%
Monocytes	05%	2-8%
PCV	42.9	37-47
MCV	77.8	76-96
MCH	24.4	27-32
MCHC	31.4	31-35
ESR	04	Male 0-9, Female 0-20mm/FHR
Blood Group	*O* Positive	By slide method
Total Serum Cholesterol	180.0	100-250 mg%
Serum Triglyceride	160.0	Up to 150 mg%
Serum Cholesterol HDL	48.0	Up to 65 mg%
Serum Cholesterol LDL	100.0	Up to 125 mg%
VLDL	32.0	Up to 30 mg%
S Bilirubin(Total)	0.85	0.2-1.0mg/dl
Direct	0.45	0.0-0.25mg/dl
Indirect	0.40	
SGOT	29.0	5-35U/L
SGPT	34.0	8-40U/L
Alk Phosphatase	10.2	3-13 KA units
S. Protein(Total)	6.5	6.0-8.0mg%
Albumin	4.3	3.7-5.3mg%
Globulin	2.2	1.5 to 3.5 mg%
Blood Urea	23.0	Up to 40 mg%
S.Creatine	1.01	0.5-1.4mg/dl
S. Uric Acid	7.0	3.5-7.5mg%
GGT	32.0	5-35 UL/dl
Fasting Blood Sugar	91.5	Up to 110 mg%
PP Blood Sugar	124.0	Up to 125 mg%
Glycosylated Hemoglobin HBA1c	5.8	Below - 6.0 % -Non Diabetic control 6-7 % -Excellent control Above- 8 % -Poor control
Thyrod Stimulating Hormone(TSH)	3.91	0.27-4.2

Pathologist

All test have technical limitation. Collaborative clinic pathological interpretation is mandatory. In case of disparity test may be repeated immediately. Typographical mistakes should be get correct instantly. This report is not valid for medico legal purpose.



Dr. Deepika Agrawal
MBBS, MD.
Consultant Pathologist



दिवाकर डायग्नोस्टिक सेंटर

E-7/636, पंजाब नेशनल बैंक के पास, मैन रोड, अरेरा कॉलोनी, भांपाल (म.प्र.
मॉ : 9826340190

Pt Name :	Mr.Sourabh Mane
Age :	38/M
Lab. No. :	02
Date :	28/10/2023

URINE ANALYSIS

<u>A. PHYSICAL EXAMINATION</u>	
1. Colour	Pale Yellow
2. Appearance	Clear
3. Specific Gravity	Q.N.S.
<u>B. CHEMICAL EXAMINATION</u>	
1.Reaction	Acidic
2.Albumin	Nil
3.Sugar	Nil
4.Bile Salts	Absent
<u>C. MICROSCOPI EXAMINATION</u>	
Pus Cells	2-3/HPF
R.B.C.	Nil
Epithelial Cell	1-2/HPF
Cast	Nil
Crystals(Cal.Oxa)	Nil
Bacteria	Nil
Amorphous	Nil
T. Vaginitis	Nil




Dr. **Anurag**
MBBS, MD.
Consultant Pathologist



दिवाकर डायग्नोस्टिक सेंटर

E-7/636, पंजाब नेशनल बैंक के पास, मैन रोड, अररा कॉलोनी, भांपाल (म.प्र.
मॉ : 9826340190

Pt Name :	Mr.Sourabh Mane
Age :	38/M
Lab. No. :	02
Date :	28/10/2023
Skigram	X Ray Chest PA View
Radiologist	Dr. B.M.Agarwal MD (Radiology)

REPORT

Tricia Central

Thoracic cage normal

Both Lungs Field Clear.

Both hilers normal

Cardiac border normal

Both cp angles clear

Both domes and diaphragm normal

IMPRESSION

- NO CARDIO PULMONARY PATHOLOGY
- COORELATE WITH CLINICAL FINDINGS.

Dr. B. M. Agarwal
MD, Radiology
Consultant Radiologist

Radiologist



Mr. Saurabh Mane - 38/m. 28/10/23

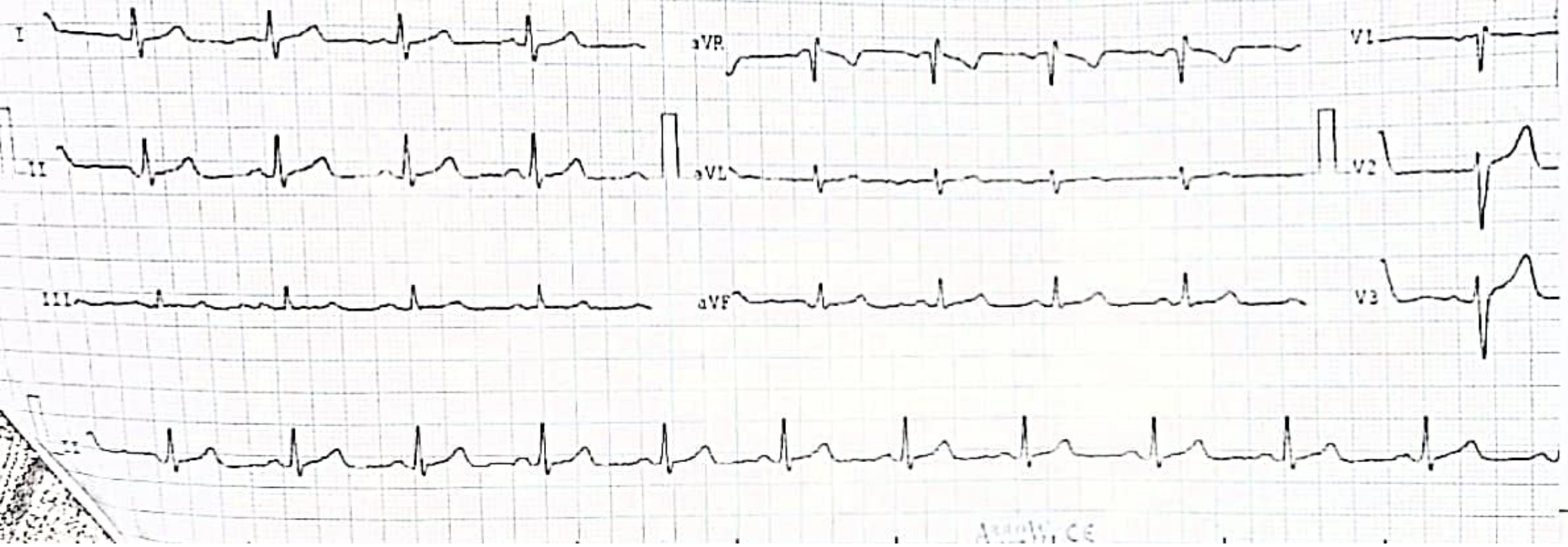

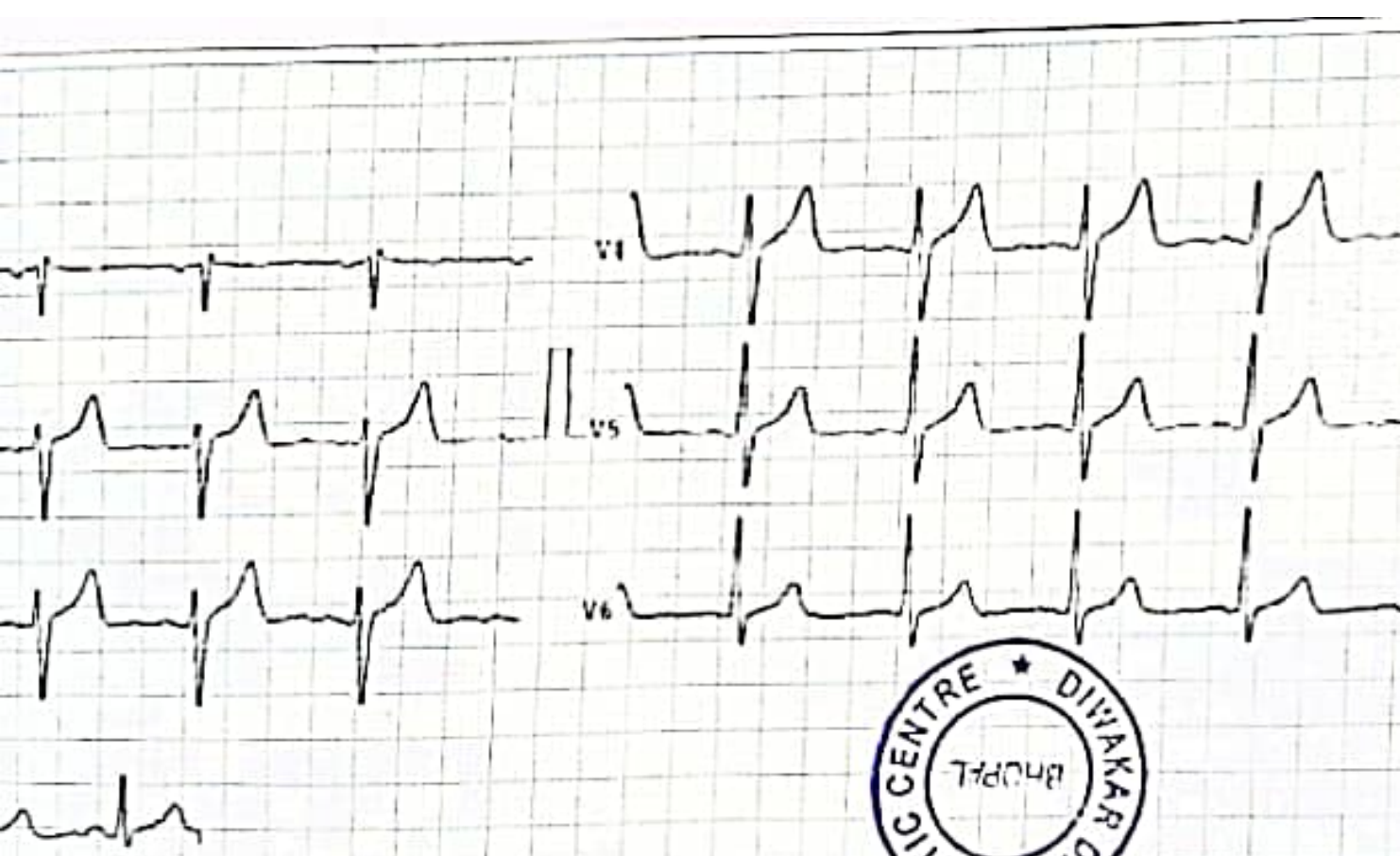

Observations :-

HR :- 79 bpm
 R-R :- 756 ms
 P-R :- 067 ms
 QRS :- 65 ms
 QT/QTc :- 333/382 ms
 P Axis :- 77°
 R Axis :- 60°
 T Axis :- 76°



Signature

Remarks :-

आयकर विभाग
INCOME TAX DEPARTMENT



भारत सरकार
GOVT. OF INDIA

SOURABH MANE

SHARAD MANE

20/01/1985

Permanent Account Number

BDMPM4708B

Signature



23112016

