SUBURBAN DIAGNOSTICS

SUBURBAN DIAGNOSTICS - BHAYANDER EAST

Patient Name: SONAM GAURAV VERMA Date and Time: 13th Nov 21 9:05 AM

Patient ID: 2131733897



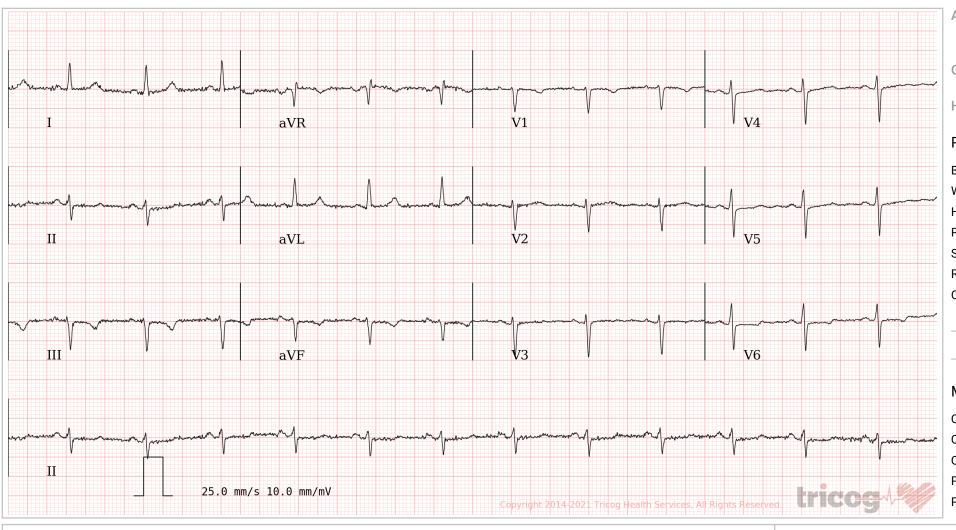

Age 33 10 8 years months days

Gender Female

Heart Rate 79 bpm

Patient Vitals

BP: NA
Weight: NA
Height: NA
Pulse: NA
Spo2: NA
Resp: NA
Others:

Measurements

QSRD: 74 ms
QT: 410 ms
QTc: 470 ms
PR: 142 ms
P-R-T: 35° -40° -24°

Sinus Rhythm, Left Axis Deviation, T waves inversion noted in inferior leads. Please correlate clinically.

سلمنام

REPORTED BY

Dr. SHISHIR SHETTY MBBS.D-CARD 2006/01/0250

Disclaimer: 1) Analysis in this report is based on ECG alone and should be used as an adjunct to clinical history, symptoms, and results of other invasive and non-invasive tests and must be interpreted by a qualified physician. 2) Patient vitals are as entered by the clinician and not derived from the ECG.