

CID : 2310416777 Name : MRS.RADHIKA DAREKAR Age / Gender : 53 Years / Female Consulting Dr. : -Reg. Location : Borivali West (Main Centre) Authenticity Check

R

E

P

0

R

Use a QR Code Scanner Application To Scan the Code

Collected Reported :14-Apr-2023 / 08:42 :14-Apr-2023 / 11:50

MEDIWHEEL FULL BODY HEALTH CHECKUP FEMALE ABOVE 40/2D ECHO

CBC (Complete Blood Count), Blood				
PARAMETER	<u>RESULTS</u>	BIOLOGICAL REF RANGE	<u>METHOD</u>	
RBC PARAMETERS				
Haemoglobin	12.5	12.0-15.0 g/dL	Spectrophotometric	
RBC	3.94	3.8-4.8 mil/cmm	Elect. Impedance	
PCV	39.1	36-46 %	Measured	
MCV	99	80-100 fl	Calculated	
MCH	31.6	27-32 pg	Calculated	
MCHC	31.9	31.5-34.5 g/dL	Calculated	
RDW	12.9	11.6-14.0 %	Calculated	
WBC PARAMETERS				
WBC Total Count	4070	4000-10000 /cmm	Elect. Impedance	
WBC DIFFERENTIAL AND A	BSOLUTE COUNTS			
Lymphocytes	37.5	20-40 %		
Absolute Lymphocytes	1526.3	1000-3000 /cmm	Calculated	
Monocytes	8.8	2-10 %		
Absolute Monocytes	358.2	200-1000 /cmm	Calculated	
Neutrophils	49.8	40-80 %		
Absolute Neutrophils	2026.9	2000-7000 /cmm	Calculated	
Eosinophils	3.5	1-6 %		
Absolute Eosinophils	142.4	20-500 /cmm	Calculated	
Basophils	0.4	0.1-2 %		
Absolute Basophils	16.3	20-100 /cmm	Calculated	
Immature Leukocytes	-			

WBC Differential Count by Absorbance & Impedance method/Microscopy.

PLATELET PARAMETERS Platelet Count 230000 150000-400000 /cmm Elect. Impedance MPV 8.8 6-11 fl Calculated PDW 16.7 11-18 % Calculated **RBC MORPHOLOGY** Hypochromia Microcytosis

Page 1 of 11

REGD. OFFICE: Suburban Diagnostics (India) Pvt. Ltd., Aston, 2rd Floor, Sundervan Complex, Above Mercedes Showroom, Andheri West, Mumbai - 400053. CENTRAL REFERENCE LABORATORY: Shop No. 9, 101 to 105, Skyline Wealth Space Building, Near Dmart, Premier Road, Vidyavihar (W), Mumbai - 400086. HEALTHLINE: 022-6170-0000 | E-MAIL: customerservice@suburbandiagnostics.com | WEBSITE: www.suburbandiagnostics.com

Corporate Identity Number (CIN): U85110MH2002PTC136144



Poikilocytosis

	C S S				
ECISE TESTING-HEAL				P	
CID	: 2310416777			0	
Name	: MRS.RADHIKA DAREKAR		目的建設を設めま	R	
Age / Gender	: 53 Years / Female		Use a QR Code Scanner Application To Scan the Code	т	
Consulting Dr.	: -	Collected	:14-Apr-2023 / 08:42	2	
Reg. Location	: Borivali West (Main Centre)	Reported	:14-Apr-2023 / 12:04		
Macrocytosis	-				
Anisocytosis	-				

Polychromasia	-		
Target Cells	-		
Basophilic Stippling	-		
Normoblasts	-		
Others	Normocytic,Normochromic		
WBC MORPHOLOGY	-		
PLATELET MORPHOLOGY	-		
COMMENT	-		
Specimen: EDTA Whole Blood			
ESR, EDTA WB-ESR	32	2-30 mm at 1 hr.	Sedimentation
*Sample processed at SUBURBAN DIA	GNOSTICS (INDIA) PVT. LTD Bori	vali Lab, Borivali West	

*** End Of Report ***



Thakken -

Authenticity Check

R

Dr.JYOT THAKKER M.D. (PATH), DPB Pathologist & AVP(Medical Services)

Page 2 of 11

REGD. OFFICE: Suburban Diagnostics (India) Pvt. Ltd., Aston, 2rd Floor, Sundervan Complex, Above Mercedes Showroom, Andheri West, Mumbai - 400053. CENTRAL REFERENCE LABORATORY: Shop No. 9, 101 to 105, Skyline Wealth Space Building, Near Omart, Premier Road, Vidyavihar (W), Mumbal - 400086. HEALTHLINE: 022-6170-0000 | E-MAIL: customerservice@suburbandiagnostics.com | WEBSITE: www.suburbandiagnostics.com Corporate Identity Number (CIN): U85110MH2002PTC136144



R

E

P

0

R

т

CID : 2310416777 Name : MRS.RADHIKA DAREKAR Age / Gender : 53 Years / Female Consulting Dr. : -Reg. Location : Borivali West (Main Centre)

Use a QR Code Scanner Application To Scan the Code

Collected Reported :14-Apr-2023 / 08:42 :14-Apr-2023 / 17:36

MEDIWHEEL FULL BODY HEALTH CHECKUP FEMALE ABOVE 40/2D ECHO				
<u>PARAMETER</u>	<u>RESULTS</u>	BIOLOGICAL REF RANGE	<u>METHOD</u>	
GLUCOSE (SUGAR) FASTING, Fluoride Plasma	130.0	Non-Diabetic: < 100 mg/dl Impaired Fasting Glucose: 100-125 mg/dl Diabetic: >/= 126 mg/dl	Hexokinase	
GLUCOSE (SUGAR) PP, Fluoride Plasma PP/R	206.1	Non-Diabetic: < 140 mg/dl Impaired Glucose Tolerance: 140-199 mg/dl Diabetic: >/= 200 mg/dl	Hexokinase	
Urine Sugar (Fasting)	Absent	Absent		
Urine Ketones (Fasting)	Absent	Absent		
*Sample processed at SUBURBAN DIAGNOSTICS (INDIA) PVT. LTD Borivali Lab, Borivali West *** End Of Report ***				



Bmhaskar

Dr.KETAKI MHASKAR M.D. (PATH) Pathologist

Page 3 of 11

 REGD. OFFICE: Suburban Diagnostics (India) Pvt. Ltd., Aston, 2rd Floor, Sundervan Complex, Above Mercedes Showroom, Andheri West, Mumbai - 400053.

 CENTRAL REFERENCE LABORATORY: Shop No. 9, 101 to 105, Skyline Wealth Space Building, Near Dmart, Premier Road, Vidyavihar (W), Mumbai - 400086.

 HEALTHLINE: 022-6170-0000 | E-MAIL: customerservice@suburbandiagnostics.com | WEBSITE: www.suburbandiagnostics.com

 Corporate Identity Number (CIN): U85110MH2002PTC136144



CID	: 2310416777
Name	: MRS.RADHIKA DAREKAR
Age / Gender	: 53 Years / Female
Consulting Dr. Reg. Location	: - : Borivali West (Main Centre)



E

P

0

R

т

Use a QR Code Scanner Application To Scan the Code

Collected Reported :14-Apr-2023 / 08:42 :14-Apr-2023 / 14:54

MEDIWHEEL FULL BODY HEALTH CHECKUP FEMALE ABOVE 40/2D ECHO KIDNEY FUNCTION TESTS

PARAMETER	<u>RESULTS</u>	BIOLOGICAL REF RANGE	<u>METHOD</u>
BLOOD UREA, Serum	22.0	12.8-42.8 mg/dl	Kinetic
BUN, Serum	10.3	6-20 mg/dl	Calculated
CREATININE, Serum	0.80	0.51-0.95 mg/dl	Enzymatic
eGFR, Serum	80	>60 ml/min/1.73sqm	Calculated
TOTAL PROTEINS, Serum	7.1	6.4-8.3 g/dL	Biuret
ALBUMIN, Serum	4.4	3.5-5.2 g/dL	BCG
GLOBULIN, Serum	2.7	2.3-3.5 g/dL	Calculated
A/G RATIO, Serum	1.6	1 - 2	Calculated
URIC ACID, Serum	5.0	2.4-5.7 mg/dl	Enzymatic
PHOSPHORUS, Serum	4.4	2.7-4.5 mg/dl	Molybdate UV
CALCIUM, Serum	9.6	8.6-10.0 mg/dl	N-BAPTA
SODIUM, Serum	143	135-148 mmol/l	ISE
POTASSIUM, Serum	4.3	3.5-5.3 mmol/l	ISE
CHLORIDE, Serum	107	98-107 mmol/l	ISE

*Sample processed at SUBURBAN DIAGNOSTICS (INDIA) PVT. LTD Borivali Lab, Borivali West *** End Of Report ***



Bmhaskav

Dr.KETAKI MHASKAR M.D. (PATH) Pathologist

Page 4 of 11

REGD. OFFICE: Suburban Diagnostics (India) Pvt. Ltd., Aston, 2rd Floor, Sundervan Complex, Above Mercedes Showroom, Andheri West, Mumbai - 400053. CENTRAL REFERENCE LABORATORY: Shop No. 9, 101 to 105, Skyline Wealth Space Building, Near Dmart, Premier Road, Vidyavihar (W), Mumbai - 400086. HEALTHLINE: 022-6170-0000 | E-MAIL: customerservice@suburbandiagnostics.com | WEBSITE: www.suburbandiagnostics.com Corporate Identity Number (CIN): U85110MH2002PTC136144



CID :2310416777 Name : MRS.RADHIKA DAREKAR Age / Gender : 53 Years / Female Consulting Dr. : -Reg. Location : Borivali West (Main Centre)





Use a QR Code Scanner Application To Scan the Code

Collected Reported

:14-Apr-2023 / 08:42 :14-Apr-2023 / 12:57

HPLC

Calculated

MEDIWHEEL FULL BODY HEALTH CHECKUP FEMALE ABOVE 40/2D ECHO GLYCOSYLATED HEMOGLOBIN (HbA1c) RESULTS

<u>PAr</u>	KAME	. Er	(
			-

BIOLOGICAL REF RANGE METHOD

mg/dl

Non-Diabetic Level: < 5.7 %

Prediabetic Level: 5.7-6.4 % Diabetic Level: >/= 6.5 %

Glycosylated Hemoglobin 7.5 (HbA1c), EDTA WB - CC

Estimated Average Glucose 168.6 (eAG), EDTA WB - CC

Intended use:

- In patients who are meeting treatment goals, HbA1c test should be performed at least 2 times a year
- In patients whose therapy has changed or who are not meeting glycemic goals, it should be performed quarterly
- For microvascular disease prevention, the HbA1C goal for non pregnant adults in general is Less than 7%.

Clinical Significance:

- HbA1c, Glycosylated hemoglobin or glycated hemoglobin, is hemoglobin with glucose molecule attached to it.
- The HbA1c test evaluates the average amount of glucose in the blood over the last 2 to 3 months by measuring the percentage of glycosylated hemoglobin in the blood.

Test Interpretation:

- The HbA1c test evaluates the average amount of glucose in the blood over the last 2 to 3 months by measuring the percentage of Glycosylated hemoglobin in the blood.
- HbA1c test may be used to screen for and diagnose diabetes or risk of developing diabetes.
- To monitor compliance and long term blood glucose level control in patients with diabetes.
- Index of diabetic control, predicting development and progression of diabetic micro vascular complications.

Factors affecting HbA1c results:

Increased in: High fetal hemoglobin, Chronic renal failure, Iron deficiency anemia, Splenectomy, Increased serum triglycerides, Alcohol ingestion, Lead/opiate poisoning and Salicylate treatment.

Decreased in: Shortened RBC lifespan (Hemolytic anemia, blood loss), following transfusions, pregnancy, ingestion of large amount of Vitamin E or Vitamin C and Hemoglobinopathies

Reflex tests: Blood glucose levels, CGM (Continuous Glucose monitoring)

References: ADA recommendations, AACC, Wallach's interpretation of diagnostic tests 10th edition.

*Sample processed at SUBURBAN DIAGNOSTICS (INDIA) PVT. LTD Borivali Lab, Borivali West *** End Of Report ***



Bmhaskar

Dr.KETAKI MHASKAR M.D. (PATH) Pathologist

Page 5 of 11

REGD. OFFICE: Suburban Diagnostics (India) Pvt. Ltd., Aston, 2rd Floor, Sundervan Complex, Above Mercedes Showroom, Andheri West, Mumbai - 400053. CENTRAL REFERENCE LABORATORY: Shop No. 9, 101 to 105, Skyline Wealth Space Building, Near Dmart, Premier Road, Vidyavihar (W), Mumbal - 400086. HEALTHLINE: 022-6170-0000 | E-MAIL: customerservice@suburbandiagnostics.com | WEBSITE: www.suburbandiagnostics.com Corporate Identity Number (CIN): U85110MH2002PTC136144



CID : 2310416777 Name : MRS.RADHIKA DAREKAR Age / Gender : 53 Years / Female Consulting Dr. : -Reg. Location : Borivali West (Main Centre)

Use a QR Code Scanner Application To Scan the Code

Collected Reported

:14-Apr-2023 / 08:42 :14-Apr-2023 / 17:07

MEDIWHEEL FULL BODY HEALTH CHECKUP FEMALE ABOVE 40/2D ECHO URINE EXAMINATION REPORT

<u>PARAMETER</u>	<u>RESULTS</u>	BIOLOGICAL REF RANGE	<u>METHOD</u>
PHYSICAL EXAMINATION			
Color	Pale yellow	Pale Yellow	-
Reaction (pH)	5.0	4.5 - 8.0	Chemical Indicator
Specific Gravity	1.020	1.001-1.030	Chemical Indicator
Transparency	Clear	Clear	-
Volume (ml)	40	-	-
CHEMICAL EXAMINATION			
Proteins	Absent	Absent	pH Indicator
Glucose	Absent	Absent	GOD-POD
Ketones	Absent	Absent	Legals Test
Blood	Absent	Absent	Peroxidase
Bilirubin	Absent	Absent	Diazonium Salt
Urobilinogen	Normal	Normal	Diazonium Salt
Nitrite	Absent	Absent	Griess Test
MICROSCOPIC EXAMINATION			
Leukocytes(Pus cells)/hpf	1-2	0-5/hpf	
Red Blood Cells / hpf	Absent	0-2/hpf	
Epithelial Cells / hpf	1-2		
Casts	Absent	Absent	
Crystals	Absent	Absent	
Amorphous debris	Absent	Absent	
Bacteria / hpf	8-10	Less than 20/hpf	
Othere			

Others

Interpretation: The concentration values of Chemical analytes corresponding to the grading given in the report are as follows:

- Protein:(1+ ~25 mg/dl, 2+ ~75 mg/dl, 3+ ~ 150 mg/dl, 4+ ~ 500 mg/dl)
- Glucose:(1+ ~ 50 mg/dl, 2+ ~100 mg/dl, 3+ ~300 mg/dl,4+ ~1000 mg/dl)
- Ketone:(1+ ~5 mg/dl, 2+ ~15 mg/dl, 3+ ~ 50 mg/dl, 4+ ~ 150 mg/dl)

Reference: Pack insert

*Sample processed at SUBURBAN DIAGNOSTICS (INDIA) PVT. LTD Borivali Lab, Borivali West *** End Of Report ***



Bmhaskar

Dr.KETAKI MHASKAR M.D. (PATH) Pathologist

Page 6 of 11

REGD. OFFICE: Suburban Diagnostics (India) Pvt. Ltd., Aston, 2rd Floor, Sundervan Complex, Above Mercedes Showroom, Andheri West, Mumbai - 400053. CENTRAL REFERENCE LABORATORY: Shop No. 9, 101 to 105, Skyline Wealth Space Building, Near Omart, Premier Road, Vidyavihar (W), Mumbai - 400086.

HEALTHLINE: 022-6170-0000 | E-MAIL: customerservice@suburbandiagnostics.com | WEBSITE: www.suburbandiagnostics.com

Corporate Identity Number (CIN): U85110MH2002PTC136144

R

E

P



CID : 2310416777 Name : MRS.RADHIKA DAREKAR Age / Gender : 53 Years / Female Consulting Dr. : -Reg. Location : Borivali West (Main Centre) Authenticity Check



R

Е

Application To Sc

Collected Reported :14-Apr-2023 / 08:42 :14-Apr-2023 / 13:36

MEDIWHEEL FULL BODY HEALTH CHECKUP FEMALE ABOVE 40/2D ECHO BLOOD GROUPING & Rh TYPING

PARAMETER

RESULTS

ABO GROUP A Rh TYPING Positive

NOTE: Test performed by automated Erythrocytes magnetized technology (EMT) which is more sensitive than conventional methods.

Specimen: EDTA Whole Blood and/or serum

Clinical significance:

ABO system is most important of all blood group in transfusion medicine

Limitations:

- ABO blood group of new born is performed only by cell (forward) grouping because allo antibodies in cord blood are of maternal origin.
- Since A & B antigens are not fully developed at birth, both Anti-A & Anti-B antibodies appear after the first 4 to 6 months of life. As a result, weaker reactions may occur with red cells of newborns than of adults.
- Confirmation of newborn's blood group is indicated when A & B antigen expression and the isoagglutinins are fully developed at 2 to 4 years of age & remains constant throughout life.
- Cord blood is contaminated with Wharton's jelly that causes red cell aggregation leading to false positive result
- The Hh blood group also known as Oh or Bombay blood group is rare blood group type. The term Bombay is used to refer the phenotype that lacks normal expression of ABH antigens because of inheritance of hh genotype.

Refernces:

- 1. Denise M Harmening, Modern Blood Banking and Transfusion Practices- 6th Edition 2012. F.A. Davis company. Philadelphia
- 2. AABB technical manual

*Sample processed at SUBURBAN DIAGNOSTICS (INDIA) PVT. LTD SDRL, Vidyavihar Lab

*** End Of Report ***



June Sung

Dr.VRUSHALI SHROFF M.D.(PATH) Pathologist

Page 7 of 11

REGD. OFFICE: Suburban Diagnostics (India) Pvt. Ltd., Aston, 2rd Floor, Sundervan Complex, Above Mercedes Showroom, Andheri West, Mumbai - 400053. CENTRAL REFERENCE LABORATORY: Shop No. 9, 101 to 105, Skyline Wealth Space Building, Near Omart, Premier Road, Vidyavihar (W), Mumbai - 400086. HEALTHLINE: 022-6170-0000 | E-MAIL: customerservice@suburbandiagnostics.com | WEBSITE: www.suburbandiagnostics.com Corporate Identity Number (CIN): U85110MH2002PTC136144



CID	: 2310416777
Name	: MRS.RADHIKA DAREKAR
Age / Gender	: 53 Years / Female
Consulting Dr.	: -
Reg. Location	: Borivali West (Main Centre)





E

P

0

R

т

Use a QR Code Scanner Application To Scan the Code

Collected Reported :14-Apr-2023 / 08:42 :14-Apr-2023 / 12:00

MEDIWHEEL FULL BODY HEALTH CHECKUP FEMALE ABOVE 40/2D ECHO LIPID PROFILE

PARAMETER	RESULTS	BIOLOGICAL REF RANGE	<u>METHOD</u>
CHOLESTEROL, Serum	136.4	Desirable: <200 mg/dl Borderline High: 200-239mg/dl High: >/=240 mg/dl	CHOD-POD
TRIGLYCERIDES, Serum	77.3	Normal: <150 mg/dl Borderline-high: 150 - 199 mg/dl High: 200 - 499 mg/dl Very high:>/=500 mg/dl	GPO-POD
HDL CHOLESTEROL, Serum	40.8	Desirable: >60 mg/dl Borderline: 40 - 60 mg/dl Low (High risk): <40 mg/dl	Homogeneous enzymatic colorimetric assay
NON HDL CHOLESTEROL, Serum	95.6	Desirable: <130 mg/dl Borderline-high:130 - 159 mg/dl High:160 - 189 mg/dl Very high: >/=190 mg/dl	Calculated
LDL CHOLESTEROL, Serum	81.0	Optimal: <100 mg/dl Near Optimal: 100 - 129 mg/dl Borderline High: 130 - 159 mg/dl High: 160 - 189 mg/dl Very High: >/= 190 mg/dl	Calculated
VLDL CHOLESTEROL, Serum	14.6	< /= 30 mg/dl	Calculated
CHOL / HDL CHOL RATIO, Serum	3.3	0-4.5 Ratio	Calculated
LDL CHOL / HDL CHOL RATIO, Serum	2.0	0-3.5 Ratio	Calculated

*Sample processed at SUBURBAN DIAGNOSTICS (INDIA) PVT. LTD Borivali Lab, Borivali West *** End Of Report ***



kken The

Dr.JYOT THAKKER M.D. (PATH), DPB Pathologist & AVP(Medical Services)

Page 8 of 11

REGD. OFFICE: Suburban Diagnostics (India) Pvt. Ltd., Aston, 2rd Floor, Sundervan Complex, Above Mercedes Showroom, Andheri West, Mumbai - 400053. CENTRAL REFERENCE LABORATORY: Shop No. 9, 101 to 105, Skyline Wealth Space Building, Near Omart, Premier Road, Vidyavihar (W), Mumbai - 400086. HEALTHLINE: 022-6170-0000 | E-MAIL: customerservice@suburbandiagnostics.com | WEBSITE: www.suburbandiagnostics.com Corporate Identity Number (CIN): U85110MH2002PTC136144





R

E

P

О

R

т

CID	: 2310416777
Name	: MRS.RADHIKA DAREKAR
Age / Gender	: 53 Years / Female
Consulting Dr. Reg. Location	: - : Borivali West (Main Centre)

Use a QR Code Scanner Application To Scan the Code

Collected Reported

0.35-5.5 microlU/ml

First Trimester:0.1-2.5 Second Trimester:0.2-3.0 Third Trimester:0.3-3.0

:14-Apr-2023 / 08:42 :14-Apr-2023 / 13:12

ECLIA

MEDIWHEEL FULL BODY HEALTH CHECKUP FEMALE ABOVE 40/2D ECHO **THYROID FUNCTION TESTS** RESULTS **BIOLOGICAL REF RANGE** PARAMETER METHOD Free T3, Serum 3.8 3.5-6.5 pmol/L ECLIA Free T4, Serum 17.8 11.5-22.7 pmol/L **ECLIA** First Trimester:9.0-24.7 Second Trimester: 6.4-20.59 Third Trimester: 6.4-20.59

sensitiveTSH, Serum

5.14

Page 9 of 11

REGD. OFFICE: Suburban Diagnostics (India) Pvt. Ltd., Aston, 2rd Floor, Sundervan Complex, Above Mercedes Showroom, Andheri West, Mumbai - 400053. CENTRAL REFERENCE LABORATORY: Shop No. 9, 101 to 105, Skyline Wealth Space Building, Near Omart, Premier Road, Vidyavihar (W), Mumbai - 400086. HEALTHLINE: 022-6170-0000 | E-MAIL: customerservice@suburbandiagnostics.com | WEBSITE: www.suburbandiagnostics.com Corporate Identity Number (CIN): U85110MH2002PTC136144



CID	: 2310416777			
Name	: MRS.RADHIKA DAREKAR			
Age / Gender	: 53 Years / Female		Use a QR Code Scanner Application To Scan the Code	
Consulting Dr.	: -	Collected	:14-Apr-2023 / 08:42	
Reg. Location	: Borivali West (Main Centre)	Reported	:14-Apr-2023 / 13:12	

Interpretation:

A thyroid panel is used to evaluate thyroid function and/or help diagnose various thyroid disorders.

Clinical Significance:

1)TSH Values between high abnormal upto15 microIU/ml should be correlated clinically or repeat the test with new sample as physiological factors

can give falsely high TSH.

2)TSH values may be trasiently altered becuase of non thyroidal illness like severe infections, liver disease, renal and heart severe burns, trauma and surgery etc.

TSH	FT4 / T4	FT3 / T3	Interpretation
High	Normal	Normal	Subclinical hypothyroidism, poor compliance with thyroxine, drugs like amiodarone, Recovery phase of non-thyroidal illness, TSH Resistance.
High	Low	Low	Hypothyroidism, Autoimmune thyroiditis, post radio iodine Rx, post thyroidectomy, Anti thyroid drugs, tyrosine kinase inhibitors & amiodarone, amyloid deposits in thyroid, thyroid tumors & congenital hypothyroidism.
Low	High	High	Hyperthyroidism, Graves disease, toxic multinodular goiter, toxic adenoma, excess iodine or thyroxine intake, pregnancy related (hyperemesis gravidarum, hydatiform mole)
Low	Normal	Normal	Subclinical Hyperthyroidism, recent Rx for Hyperthyroidism, drugs like steroids & dopamine), Non thyroidal illness.
Low	Low	Low	Central Hypothyroidism, Non Thyroidal Illness, Recent Rx for Hyperthyroidism.
High	High	High	Interfering anti TPO antibodies, Drug interference: Amiodarone, Heparin, Beta Blockers, steroids & anti epileptics.

Diurnal Variation:TSH follows a diurnal rhythm and is at maximum between 2 am and 4 am , and is at a minimum between 6 pm and 10 pm. The variation is on the order of 50 to 206%. Biological variation:19.7% (with in subject variation)

Reflex Tests: Anti thyroid Antibodies, USG Thyroid , TSH receptor Antibody. Thyroglobulin, Calcitonin

Limitations:

1. Samples should not be taken from patients receiving therapy with high biotin doses (i.e. >5 mg/day) until atleast 8 hours

following the last biotin administration.

2. Patient samples may contain heterophilic antibodies that could react in immunoassays to give falsely elevated or depressed results. this assay is designed to minimize interference from heterophilic antibodies.

and assay is designed to minimize interference norm heterophilic a

Reference:

1.O.koulouri et al. / Best Practice and Research clinical Endocrinology and Metabolism 27(2013)

2.Interpretation of the thyroid function tests, Dayan et al. THE LANCET . Vol 357

3. Tietz , Text Book of Clinical Chemistry and Molecular Biology -5th Edition

4.Biological Variation: From principles to Practice-Callum G Fraser (AACC Press)

*Sample processed at SUBURBAN DIAGNOSTICS (INDIA) PVT. LTD Borivali Lab, Borivali West *** End Of Report ***



Bmhaskar

Dr.KETAKI MHASKAR M.D. (PATH) Pathologist

Page 10 of 11

REGD. OFFICE: Suburban Diagnostics (India) Pvt. Ltd., Aston, 2rd Floor, Sundervan Complex, Above Mercedes Showroom, Andheri West, Mumbai - 400053. CENTRAL REFERENCE LABORATORY: Shop No. 9, 101 to 105, Skyline Wealth Space Building, Near Omart, Premier Road, Vidyavihar (W), Mumbai - 400086.

HEALTHLINE: 022-6170-0000 | E-MAIL: customerservice@suburbandiagnostics.com | WEBSITE: www.suburbandiagnostics.com

Corporate Identity Number (CIN): U85110MH2002PTC136144





CID	: 2310416777
Name	: MRS.RADHIKA DAREKAR
Age / Gender	: 53 Years / Female
Consulting Dr. Reg. Location	: - : Borivali West (Main Centre)



E

P

0

R

т

Use a QR Code Scanner Application To Scan the Code

Collected Reported :14-Apr-2023 / 08:42 :14-Apr-2023 / 12:00

MEDIWHEEL FULL BODY HEALTH CHECKUP FEMALE ABOVE 40/2D ECHO LIVER FUNCTION TESTS

PARAMETER	RESULTS	BIOLOGICAL REF RANGE	<u>METHOD</u>
BILIRUBIN (TOTAL), Serum	0.36	0.1-1.2 mg/dl	Colorimetric
BILIRUBIN (DIRECT), Serum	0.18	0-0.3 mg/dl	Diazo
BILIRUBIN (INDIRECT), Serum	0.18	0.1-1.0 mg/dl	Calculated
TOTAL PROTEINS, Serum	7.1	6.4-8.3 g/dL	Biuret
ALBUMIN, Serum	4.4	3.5-5.2 g/dL	BCG
GLOBULIN, Serum	2.7	2.3-3.5 g/dL	Calculated
A/G RATIO, Serum	1.6	1 - 2	Calculated
SGOT (AST), Serum	52.4	5-32 U/L	NADH (w/o P-5-P)
SGPT (ALT), Serum	44.3	5-33 U/L	NADH (w/o P-5-P)
GAMMA GT, Serum	26.1	3-40 U/L	Enzymatic
ALKALINE PHOSPHATASE, Serum	63.9	35-105 U/L	Colorimetric

*Sample processed at SUBURBAN DIAGNOSTICS (INDIA) PVT. LTD Borivali Lab, Borivali West *** End Of Report ***



Thakken

Dr.JYOT THAKKER M.D. (PATH), DPB Pathologist & AVP(Medical Services)

Page 11 of 11

 REGD. OFFICE: Suburban Diagnostics (India) Pvt. Ltd., Aston, 2rd Floor, Sundervan Complex, Above Mercedes Showroom, Andheri West, Mumbai - 400053.

 CENTRAL REFERENCE LABORATORY: Shop No. 9, 101 to 105, Skyline Wealth Space Building, Near Dmart, Premier Road, Vidyavihar (W), Mumbai - 400086.

 HEALTHLINE: 022-6170-0000 | E-MAIL: customerservice@suburbandiagnostics.com | WEBSITE: www.suburbandiagnostics.com

 Corporate Identity Number (CIN): U85110MH2002PTC136144

SUBURBAN DIAGNOSTICS - BORIVALI WEST



Patient Name: RADHIKA DAREKAR Patient ID: 2310416777 Date and Time: 14th Apr 23 8:53 AM



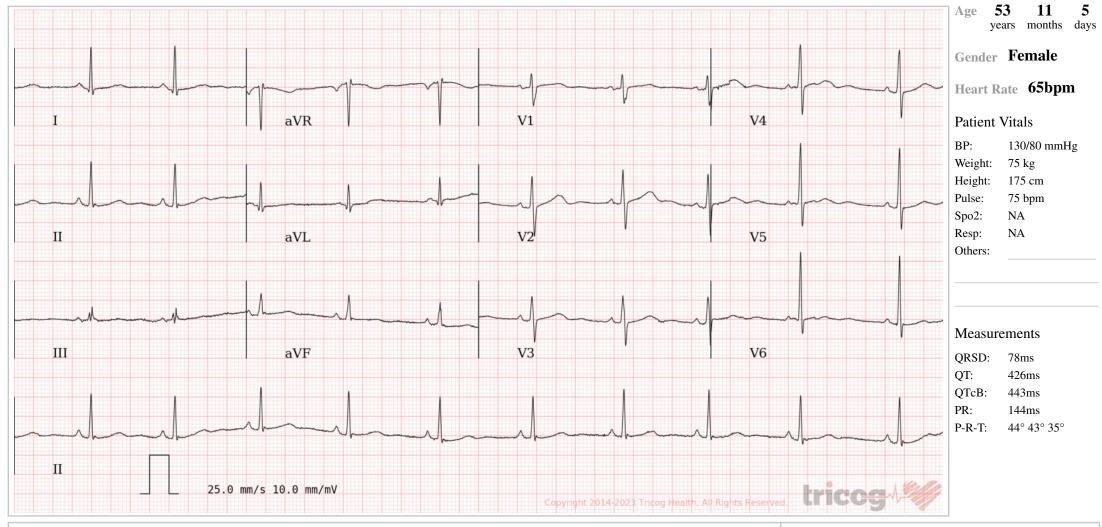

ECG Within Normal Limits: Sinus Rhythm, Normal axis. Please correlate clinically.

REPORTED BY

The.

Dr Nitin Sonavane M.B.B.S.AFLH, D.DIAB,D.CARD Consultant Cardiologist 87714

Disclaimer: 1) Analysis in this report is based on ECG alone and should be used as an adjunct to clinical history, symptoms, and results of other invasive and non-invasive tests and must be interpreted by a qualified physician. 2) Patient vitals are as entered by the clinician and not derived from the ECG.







CID : 2310416777 Name : Mrs RADHIKA DAREKAR Age / Sex : 53 Years/Female Ref. Dr : Reg. Location : Borivali West

Reg. Date Reported Use a QR Code Scanner Application To Scan the Code : 14-Apr-2023 : 14-Apr-2023 / 11:19

X-RAY CHEST PA VIEW

Increased bronchovascular markings are seen bilaterally in both lower zones.

Rest of the lung fields are clear.

Both costo-phrenic angles are clear.

The cardiac size and shape are within normal limits.

The domes of diaphragm are normal in position and outlines.

The skeleton under review appears normal.

-----End of Report-----

DR.SUDHANSHU SAXENA Consultant Radiologist M.B.B.S DMRE (RadioDiagnosis) RegNo .MMC 2016061376.

Click here to view images http://3.111.232.119/iRISViewer/NeoradViewer?AccessionNo=2023041408322819

REGD. OFFICE: Suburban Diagnostics (India) Pvt. Ltd., 2rd Flr., Sunshine Bldg., Opp. Shastri Nagar, Nr. Lokhandwala Circle, Andheri (W), Mumbai - 400053. CENTRAL REFERENCE LABORATORY: Shop No. 9, 101 to 105, Skyline Wealth Space Building, Near Dmart, Premier Road, Vidyavihar (W), Mumbai - 400086 HEALTHLINE: 022-6170-0000 | E-MAIL: customerservice@suburbandiagnostics.com | WEBSITE: www.suburbandiagnostics.com

R P O R



CID NO: 2310416777	
PATIENT'S NAME: MRS.RADHIKA DAREKAR	AGE/SEX: 53 Y/F
REF BY:	DATE: 14/04/2023

E

P

0

R

т

2-D ECHOCARDIOGRAPHY

- 1. RA, LA RV is Normal Size.
- 2. No LV Hypertrophy.
- 3. Normal LV systolic function. LVEF 60 % by bi-plane
- 4. No RWMA at rest.
- 5. Mitral, Tricuspid valves normal, Trivial PR, Mild sclerosis of aortic cusp.
- Great arteries: Aorta: Normal

 a. No mitral valve prolaps.
- 7. Inter-ventricular septum is intact and normal.
- 8. Intra Atrial Septum intact.
- 9. Pulmonary vein, IVC, hepatic are normal.
- 10.No LV clot.
- 11.No Pericardial Effusion
- 12.No Diastolic disfunction. No Doppler evidence of raised LVEDP.

REGD. OFFICE: Suburban Diagnostics (India) Pvt. Ltd., 2^{ss} Flr., Sunshine Bldg., Opp. Shastri Nagar, Nr. Lokhandwala Circle, Andheri (W), Mumbai - 400053. CENTRAL REFERENCE LABORATORY: Shop No. 9, 101 to 105, Skyline Wealth Space Building, Near Dmart, Premier Road, Vidyavihar (W), Mumbai - 400086. HEALTHLINE: 022-6170-0000 | E-MAIL: customerservice@suburbandiagnostics.com | WEBSITE: www.suburbandiagnostics.com



PATIENT'S NAME: MRS.RADI	HIKA DAREKAR	AGE/SEX: 53 Y/F
REF BY:	DATE: 14/04/2023	
1. AO root diameter	3.2 cm	
2. IVSd	1.3 cm	
3. LVIDd	4.2 cm	
4. LVIDs	1.7 cm	
5. LVPWd	1.3 cm	
6. LA dimension	3.6 cm	
7. RA dimension	3.7 cm	
8. RV dimension	3.1cm	
9. Pulmonary flow vel:	1.0 m/s	
10. Pulmonary Gradient	4.0 m/s	
11. Tricuspid flow vel	1.6 m/s	
12. Tricuspid Gradient	11 m/s	
13. PASP by TR Jet	21 mm Hg	
14. TAPSE	3.1 cm	
15. Aortic flow vel	1.3 m/s	
16. Aortic Gradient	7.0 m/s	
17. MV:E	0.7 m/s	
18. A vel	0.6 m/s	
19. IVC	16 mm	
20. E/E'	10	

Impression: Normal 2d echo study.

Disclaimer

Echo may have inter/Intra observer variations in measurements as the study is observer dependent and changes with Pt's hemodynamics. Please co-relate findings with patients clinical status.

End of Report

DR. S. NITIN Consultant Cardiologist

Reg. No. 87714

R

E

n

R

REGD. OFFICE: Suburban Diagnostics (India) Pvt. Ltd., 2^{ed} Flr., Sunshine Bldg., Opp. Shastri Nagar, Nr. Lokhandwala Circle, Andheri (W), Mumbai - 400053 CENTRAL REFERENCE LABORATORY: Shop No. 9, 101 to 105, Skyline Wealth Space Building, Near Dmart, Premier Road, Vidyavihar (W), Mumbai - 400086. HEALTHLINE: 022-6170-0000 | E-MAIL: customerservice@suburbandiagnostics.com | WEBSITE: www.suburbandiagnostics.com



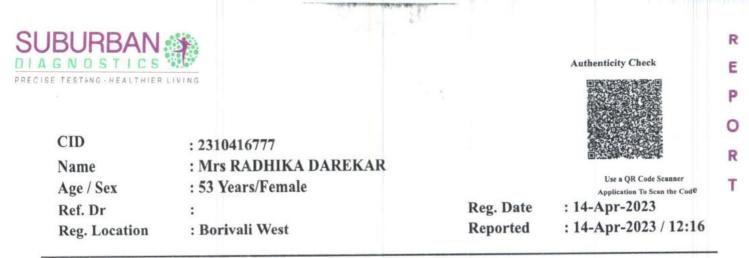

USG WHOLE ABDOMEN

LIVER: Liver is enlarged in size 16 cm with mild generalized increase in parenchymal echotexture. There is no intra-hepatic biliary radical dilatation. No evidence of any focal lesion.

GALL BLADDER: Gall bladder is distended and appears normal. No obvious wall thickening is noted. There is no evidence of any calculus.

PORTAL VEIN: Portal vein is normal. CBD: CBD is normal.

PANCREAS: Pancreas appears normal in echotexture. There is no evidence of any focal lesion or calcification.

KIDNEYS: Right kidney measures 10.3 x 4.6 cm. Left kidney measures 10.9 x 5.0 cm. Both kidneys are normal in shape and echotexture. Corticomedullary differentiation is maintained. There is no evidence of any hydronephrosis, hydroureter or calculus.

SPLEEN: Spleen is normal in size, shape and echotexture. No focal lesion is seen.

URINARY BLADDER: Urinary bladder is distended and normal. Wall thickness is within normal limits.

UTERUS: Uterus is not seen post operative status.

OVARIES:

The right ovary measures 1.5 x 1.1 cm. The left ovary is not seen post operative status.

No free fluid or obvious significant lymphadenopathy is seen.

Click here to view images http://3.111.232.119/iRISViewer/NeoradViewer?AccessionNo=2023041408322776

REGD. OFFICE: Suburban Diagnostics (India) Pvt. Ltd., 2nd Flr., Sunshine Bldg., Opp. Shastri Nagar, Nr. Lokhandwala Circle, Andheri (W), Mumbai - 400053. CENTRAL REFERENCE LABORATORY: Shop No. 9, 101 to 105, Skyline Wealth Space Building, Near Dmart, Premier Road, Vidyavihar (W), Mumbai - 400086 HEALTHLINE: 022-6170-0000 | E-MAIL: customerservice@suburbandiagnostics.com | WEBSITE: www.suburbandiagnostics.com



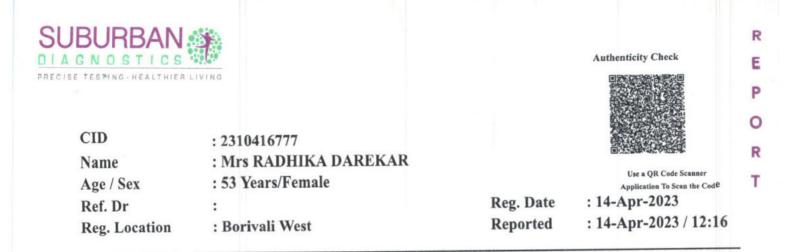

Opinion:

• Grade I fatty infiltration of liver with mild hepatomegaly, Advice LFT & Lipid profile correlation.

For clinical correlation and follow up.

Investigations have their limitations. They only help in diagnosing the disease in correlation to clinical symptoms and other related tests. Please interpret accordingly.

-----End of Report-----

DR.SUDHANSHU SAXENA Consultant Radiologist M.B.B.S DMRE (RadioDiagnosis) RegNo .MMC 2016061376.

Click here to view images http://3.111.232.119/iRISViewer/NeoradViewer?AccessionNo=2023041408322776

REGD. OFFICE: Suburban Diagnostics (India) Pvt. Ltd., 2nd Flr., Sunshine Bldg., Opp. Shastri Nagar, Nr. Lokhandwala Circle, Andheri (W), Mumbai - 400053. CENTRAL REFERENCE LABORATORY: Shop No. 9, 101 to 105, Skyline Wealth Space Building, Near Dmart, Premier Road, Vidyavihar (W), Mumbai - 400086. HEALTHLINE: 022-6170-0000 | E-MAIL: customerservice@suburbandiagnostics.com | WEBSITE: www.suburbandiagnostics.com

C	1.1		1	IC			٨	N	1	
0	U			זר		D	F	VI.	V	+
ו מ	A	G	N	0	S	т	Т	C	S	10 C

Reg. Location

CID Name Age / Sex Ref. Dr

			ĸ
		Authenticity Check <<< ORCode>>	E
RLIVING		~QRCouess	Ρ
			0
: 2310416777			R
: Mrs RADHIKA DAREKAR			ĸ
: 53 Years/Female		Use a QR Code Scanner Application To Scan the Cod®	Т
;	Reg. Date	: 14-Apr-2023	
: Borivali West	Reported	: 14-Apr-2023 / 12:27	

MAMMOGRAPHY

Bilateral mammograms have been obtained a low radiation dose film screen technique in the cranio-caudal and oblique projections. Film markers are in the axillary / lateral portions of the breasts.

Bilateral breasts are symmetrical with mixed fibroglandular pattern is noted.

No obvious evidence of focal spiculated suspicious mass lesion / clusters of microcalcification is seen.

No architectural distortion is seen.

No abnormal skin thickening is seen.

Skin and nipple shadows are normal.

No axillary lymph nodes seen.

Sonomammography of both breasts show normal parenchymal echotexture.

No obvious focal area of altered echoes seen on both sides.

No significant axillary lymphadenopathy is seen.

Opinion:

No significant abnormality detected in mammography and sonomammography of both breasts, ACR BIRADS CATEGORY I.

Suggest: Follow up mammography after one year is suggested. Please bring all the films for comparison.

Click here to view images <</ImageLink>>

REGD. OFFICE: Suburban Diagnostics (India) Pvt. Ltd., 2nd Flr., Sunshine Bldg., Opp. Shastri Nagar, Nr. Lokhandwala Circle, And BR (W), Muhdai - 400053. CENTRAL REFERENCE LABORATORY: Shop No. 9, 101 to 105, Skyline Wealth Space Building, Near Dmart, Premier Road, Vidyavihar (W), Mumbai - 400086. HEALTHLINE: 022-6170-0000 | E-MAIL: customerservice@suburbandiagnostics.com | WEBSITE: www.suburbandiagnostics.com



Authenticity Check <<< QRCode>>

R

F

	Use a QR Code Scanner Application To Scan the Code
Reg. Date	: 14-Apr-2023
Reported	: 14-Apr-2023 / 12:27
	0

ACR BIRADS CATEGORY

[American college of radiology breast imaging reporting and data system]. I Negative IV Suspicious (Indeterminate).

II Benign finding V Highly suggestive of malignancy.

III Probably benign finding.

Investigations have their limitations. They only help in diagnosing the disease in correlation to clinical symptoms and other related tests. Please interpret accordingly.

Disclaimer:-

Not all breast abnormalities show up on mammography. The false negative rate of mammography is approximately 10%. The management of palpable abnormality must be based on clinical grounds. If you detect a lump or any other change in your breast before your next screening mammogram consult your doctor immediately.

-----End of Report-----

DR.SUDHANSHU SAXENA Consultant Radiologist M.B.B.S DMRE (RadioDiagnosis) RegNo .MMC 2016061376.

Click here to view images <</ImageLink>>

REGD. OFFICE: Suburban Diagnostics (India) Pvt. Ltd., 2^{erd} Flr., Sunshine Bldg., Opp. Shastri Nagar, Nr. Lokhandwala Circle, Aria 89 (W), A/Sh Zai - 400053. CENTRAL REFERENCE LABORATORY: Shop No. 9, 101 to 105, Skyline Wealth Space Building, Near Dmart, Premier Road, Vidyavihar (W), Mumbai - 400086. HEALTHLINE: 022-6170-0000 | E-MAIL: customerservice@suburbandiagnostics.com | WEBSITE: www.suburbandiagnostics.com