SUBURBAN DIAGNOSTICS - VASHI



Patient Name: LOVELY BAGHLA Patient ID: 2122423068 Date and Time: 12th Aug 21 10:35 AM

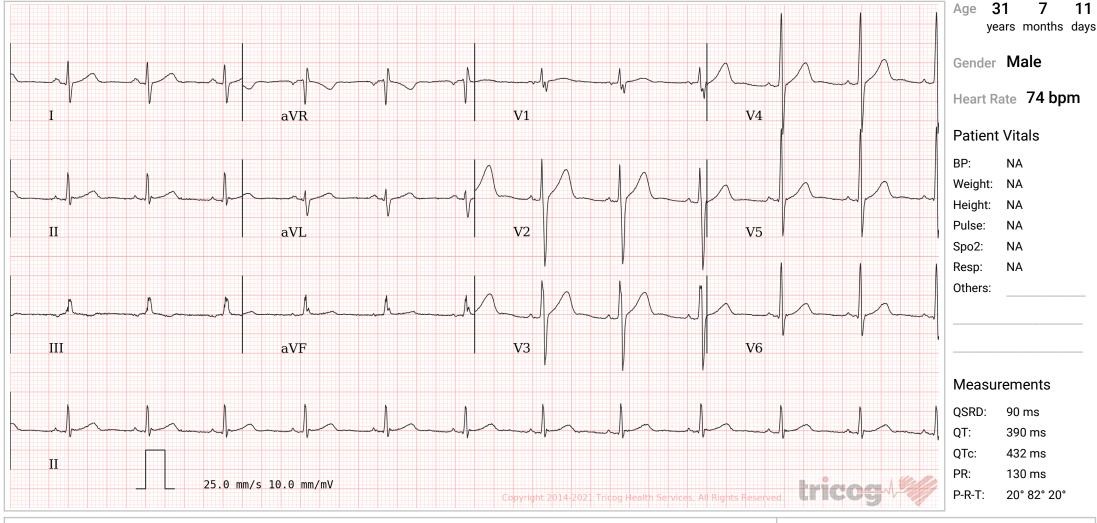

ECG Within Normal Limits: Sinus Rhythm, Normal Axis.Please correlate clinically.

REPORTED BY

Dr.Anand N Motwani M.D (General Medicine) Reg No 39329 M.M.C

Disclaimer: 1) Analysis in this report is based on ECG alone and should be used as an adjunct to clinical history, symptoms, and results of other invasive and non-invasive tests and must be interpreted by a qualified physician. 2) Patient vitals are as entered by the clinician and not derived from the ECG.