

117-244

25-03-2023 01:04:28 PM

MRS RAKHI NAG CHOUDHARY
Female 36Years

HR	: 84	bpm
P	: 112	ms
PR	: 142	ms
QRS	: 84	ms
QT/QTc	: 360/426	ms
P/QRS/T	: 56/46/19	°
RV5/SV1	: 1.059/1.157	mV

Diagnosis Information:
Sinus rhythm
QRS changes V3/V4 may be due to LVH but cannot rule out anterior infarct
Abnormal ECG

Dr. Varsha Zarwar
D.N.B. (Medicine)
Reg. No. C.G.M.C.2707/2009
Apollo Clinic, Raipur



Report Confirmed by Apollo Clinic, Raipur



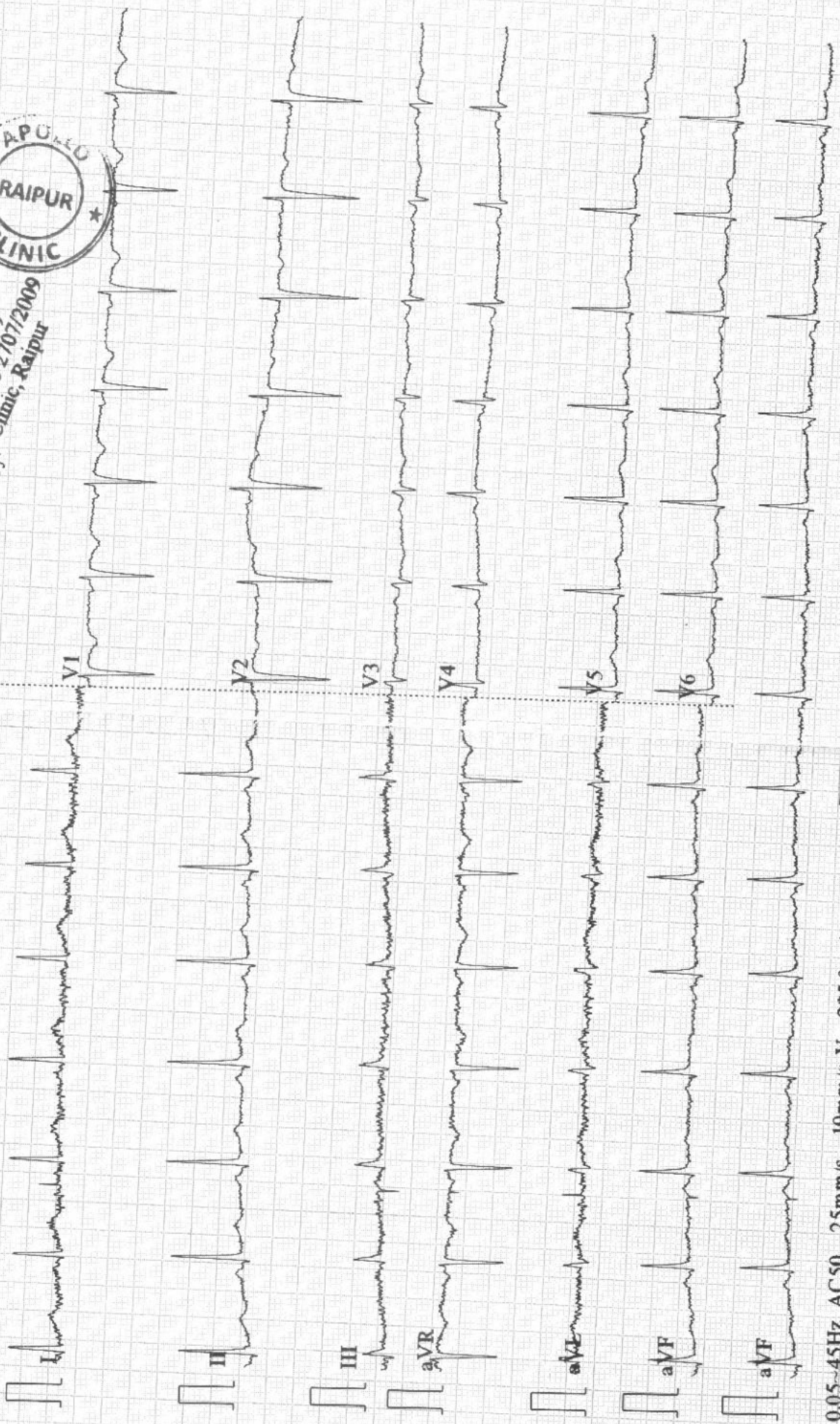

NAME OF PATIENT: MR. RAKHI CHOUDHRY

AGE: 36YRS /MALE

REFERRED BY : B.O.B.

DATE: 31/03/2023

CHEST X - RAY PA VIEW

FINDINGS:

- Both the domes of diaphragm and CP angles are normal.
- Both the hila and mediastinum are normal.
- Both the lung fields are clear. No e/o focal parenchymal lesion.
- Cardio-thoracic ratio is normal.
- Soft tissues and bony cage are unremarkable.

IMPRESSION:

- **NO SIGNIFICANT ABNORMALITY SEEN.**

Advised: Clinical correlation and further evaluation if clinically indicated.



Dr. Zeeshan Ateeb Dani
MBBS, MD
Consultant Radiologist
Reg. No. CGMC 2017/200
DR. ZEESHAN ATEEB DANI
(MD)
CONSULTANT RADIOLOGIST

This report is for perusal of the doctor only not the definitive diagnosis; findings have to be clinically correlated. This report is not for medico-legal purposes.

EXAMINATION OF EYES :- (BY OPHTHALMOLOGIST)

Patient Name Mrs. Rakhi

Date 25/3/23

Sex/Age 36y

MR No

Employee Id

EXTERNAL EXAMINATION				
NAD				
SQUINT				
NO				
NYSTAGMUS				
COLOUR VISION				
NORMAL				
FUNDUS:(RE):-		WNL	(LE):- WNL	
INDIVIDUAL COLOUR IDENTIFICATION				
Good				
DISTANT VISION:(RE):-		6/6	(LE):- 6/6	
NEAR VISION:(RE):-		N6	(LE):- N6	
NIGHT BLINDNESS				
NAD				
	SPH	CYL	AXIS	ADD
RIGHT				
LEFT				
REMARKS :-				

Dr. Vikas Mishra
MBBS, MS(Ophthalmologist)
Reg. No. CGMC 621/2006





PATIENT DETAILS

NAME:	RAKHI NAG CHOUDHRY	REFERENCE NO:	RWDTFSH010454
D / S / W O:		Age:	36 Yr
Address:	RAIPUR	Contact No:	
Sample received on:	26/03/2023 @ 14:30	Reported on:	27/03/2023 @ 11:00
Repeat Sample, if any:	NA	Reported on:	NA
Referred by:	APOLLO CLINIC	Hospital / Lab ID:	APOLLO CLINIC
		Gender:	FEMALE
		STATUS:	FINAL
		STATUS:	FINAL

HORMONAL ASSAY

Test	Specimen	Result	Units	Reference Range
#Thyroid Panel, TFT, TOTAL:				
• Triiodothyronine, T3	Blood, Serum	1.39	ng / ml	0.87 – 1.78
• Thyroxine, T4	""	8.73	µg / dL	6.0 – 12.2
• Thyroid stimulating hormone, TSH	""	1.80	µIU / ml	0.4 – 5.0

Indicative Interpretation:

TSH	Free T4	Free or total T3	Probable Inference
High	Normal	Normal	Mild (subclinical) hypothyroidism
High	Low	Low or Normal	Hypothyroidism
Low	Normal	Normal	Mild (subclinical) hyperthyroidism
Low	High or normal	High or normal	Hyperthyroidism
Low	Low or normal	Low or normal	Non-thyroidal illness; pituitary (secondary) hypothyroidism
Normal	High	High	Thyroid hormone resistance syndrome

Apollo Clinic
Lab Incharge

*THIS PAPER IS USED FOR CLINICAL REPORTING PURPOSE ONLY

LICENSEE: SAMRIDHI AROGYAM PVT. LTD.

Apollo Clinic @ Tiara Complex A.T. Classic Near Ashoka Ratan, VIP Estate, Shankar Nagar, Raipur (C.G.)

Email: raipur1@apolloclinic.com | Website: www.apolloclinic.com

Method: Automated chemiluminescent based assay.
Online appointments: www.askapollo.com | Online reports: <https://phr.apolloclinic.com>

Dr Mritunjai Saraf
MD (Pathology), Consultant Pathologist

+91 96918 26363

0771 403341/42

**NOTE: Test results are as per the submitted sample & represent indicative values meant only to be clinically correlated and assist physicians to make medical decisions. Any discrepancy must be notified via email within 24hr of reporting time. This is not a medical advice. **

Patient Name : Mr. RAKHI NAG CHOUDHURY
UHID/MR No. : FRAI.0000027278
Visit Date : 25-03-2023 16:05
Sample Collected on : 26-03-2023 08:45
Ref Doctor : Bank of Baroda
Emp/Auth/TPA ID : 55336
Sponsor Name : MEDIWHEEL PVT LTD

Age / Gender : 36Y/Male
OP Visit No : FRAIOPV49675
Reported on : 27-03-2023 11:28
Specimen : Serum
Pres Doctor: :

DEPARTMENT OF LABORATORY MEDICINE

TEST NAME	RESULT	BIOLOGICAL REFERENCE INTERVALS	UNITS
LIPID PROFILE TEST (PACKAGE)			
Total Cholesterol Method: Spectrophotometric	129.0	00 - 200	mg/dl
Triglyceride Method: Spectrophotometric	71.0	60 - 150	mg/dl
HDL Method: Spectrophotometric	41.0	35 - 60	mg/dl
LDL Method: Spectrophotometric	73.8	60 - 130	mg/dl
VLDL Method: Spectrophotometric	14.2	10 - 50	mg/dl
Cholesterol/HDL Method: Spectrophotometric	3.14		

End of the report

Results are to be correlated clinically

Lab Technician / Technologist
Kamlesh_Kumar



Dr. PRIYANKA R SAHAI
M.B.B.S, MD
PATHOLOGIST

Patient Name : Mr. RAKHI NAG CHOUDHURY
UHID/MR No. : FRAI.0000027278
Visit Date : 25-03-2023 16:05
Sample Collected on : 26-03-2023 08:45
Ref Doctor : Bank of Baroda
Emp/Auth/TPA ID : 55336
Sponsor Name : MEDIWHEEL PVT LTD

Age / Gender : 36Y/Male
OP Visit No : FRAIOPV49675
Reported on : 27-03-2023 11:28
Specimen : Urine
Pres Doctor: :

DEPARTMENT OF LABORATORY MEDICINE

URINE ROUTINE EXAMINATION

Test	Result	Bio. Ref. Interval
PHYSICAL EXAMINATION:		
Volume of urine	30 ml	
Colour	Pale Yellow	
Specific Gravity	1.010	1.001 - 1.030
Deposit	Absent	Absent
Appearance	Clear	Clear
pH	7.0	5.0 - 7.5
CHEMICAL EXAMINATION:		
Protein	Absent	Absent
Sugar	Absent	Absent
Ketone Bodies	Absent	Absent
Blood	Absent	Absent
Leukocytes	Present (+)	Absent
Urobilinogen	Absent	Absent
Bili Pigments	Absent	Absent
MICROSCOPIC EXAMINATION:		
Pus Cell	8 - 10	0 - 5 / hpf
Red Blood Cells	Not Seen	0 - 2 / hpf
Epithelial Cells	6 - 8	0 - 5 / hpf
Cast	Not Seen	Not seen
Crystals	Not Seen	Not seen

End of the report

Results are to be correlated clinically

Lab Technician / Technologist
Kamlesh_Kumar


Dr. PRIYANKA R SAHAI
 M.B.B.S, MD
 PATHOLOGIST

Patient Name : Mr. RAKHI NAG CHOUDHURY
UHID/MR No. : FRAI.0000027278
Visit Date : 25-03-2023 16:05
Sample Collected on : 26-03-2023 08:45
Ref Doctor : Bank of Baroda
Emp/Auth/TPA ID : 55336
Sponsor Name : MEDIWHEEL PVT LTD

Age / Gender : 36Y/Male
OP Visit No : FRAIOPV49675
Reported on : 27-03-2023 11:28
Specimen : Serum
Pres Doctor: :

DEPARTMENT OF LABORATORY MEDICINE

TEST NAME	RESULT	BIOLOGICAL REFERENCE INTERVALS	UNITS
LFT WITH GGT			
TOTAL BILIRUBIN (DPD) Method: Enzymatic	0.8	0.1 - 1.2	mg/dl
DIRECT BILIRUBIN (DPD) Method: Spectrophotometric	0.2	0.05 - 0.3	mg/dl
INDIRECT BILLIRUBIN Method: Spectrophotometric	0.6	0.1 - 1	mg/dl
SGPT/ALT (IFCC) Method: Enzymatic	36	6 - 40	U/L
SGOT/AST (IFCC) Method: Enzymatic	31	6 - 32	U/L
S.ALKALINE PHOSPHATASE Method: Spectrophotometric	112	25 - 147	IU/L
GGT (IFCC) Method: Spectrophotometric	70	5 - 80	U/L
TOTAL PROTEIN (BIURET) Method: Spectrophotometric	6.1	6 - 8	g/dl
ALBUMIN (BCG) Method: Spectrophotometric	3.9	3.5 - 5.0	g/dl
S.GLOBULIN Method: Spectrophotometric	2.2	1.5 - 3.6	g/dl
S.A/G RATIO Method: Spectrophotometric	1.77		

End of the report

Results are to be correlated clinically

Lab Technician / Technologist
Kamlesh_Kumar



Dr. PRIYANKA R SAHAI
M.B.B.S, MD
PATHOLOGIST

Patient Name : Mr. RAKHI NAG CHOUDHURY
UHID/MR No. : FRAI.0000027278
Visit Date : 25-03-2023 16:05
Sample Collected on : 26-03-2023 08:45
Ref Doctor : Bank of Baroda
Emp/Auth/TPA ID : 55336
Sponsor Name : MEDIWHEEL PVT LTD

Age / Gender : 36Y/Male
OP Visit No : FRAIOPV49675
Reported on : 27-03-2023 11:28
Specimen : EDTA Blood
Pres Doctor: :

DEPARTMENT OF LABORATORY MEDICINE

TEST NAME	RESULT	BIOLOGICAL REFERENCE INTERVALS	UNITS
BLOOD GROUP AND RH TYPE			
BLOOD GROUP Method: Slide Test	B	A, B, O, AB	
RH:	Positive	POSITIVE, NEGATIVE	
TEST NAME			
GLUCOSE - (FASTING)			
GLUCOSE - (FASTING) Method: REAGENT GRADE WATER	87.0	60 - 120	mg/dl
GLUCOSE - (POST PRANDIAL)			
GLUCOSE - (POST PRANDIAL) Method: REAGENT GRADE WATER	99.0	70 - 140	mg/dl
KFT - RENAL PROFILE-SERUM			
BUN : Method: Spectrophotometric	10	7 - 20	mg/dL
Creatinine . Method: Jaffe	0.81	0.6 - 1.2	mg/dL
Uric Acid Method: Enzymatic	2.96	2.6 - 7.2	mg/dL
GLYCOSYLATED HEMOGLOBIN (HBA1C)			
GLYCOSYLATED HEMOGLOBIN (HBA1C) - WHOLE BLOOD.. Method: TURBIDOMETRY	5.4	Non-diabetic: <= 5.6 Pre-diabetic: 5.7 - 6.4 Diabetic: >= 6.5	%

End of the report

Results are to be correlated clinically

Lab Technician / Technologist
Kamlesh_Kumar



Dr. PRIYANKA R SAHAI
M.B.B.S, MD
PATHOLOGIST

Patient Name : Mr. RAKHI NAG CHOUDHURY
UHID/MR No. : FRAI.0000027278
Visit Date : 25-03-2023 16:05
Sample Collected on : 26-03-2023 08:45
Ref Doctor : Bank of Baroda
Emp/Auth/TPA ID : 55336
Sponsor Name : MEDIWHEEL PVT LTD

Age / Gender : 36Y/Male
OP Visit No : FRAIOPV49675
Reported on : 27-03-2023 11:31
Specimen : Whole Blood (Edta)
Pres Doctor: :

DEPARTMENT OF LABORATORY MEDICINE

TEST NAME	RESULT	BIOLOGICAL REFERENCE INTERVALS	UNITS
COMPLETE BLOOD COUNT			
HAEMOGLOBIN Method: CELL COUNTER	13.0	13.0 - 17.2	gm%
RBC COUNT Method: CELL COUNTER	4.54	3.5 - 5.5	million/cumm
HEMATOCRIT(PCV) Method: CELL COUNTER	39.8	37 - 50	%
MCV Method: CELL COUNTER	87.6	76 - 96	fl
MCH Method: CELL COUNTER	28.7	27 - 32	pg
MCHC Method: CELL COUNTER	32.7	31 - 35	gm/dl
RDW Method: CELL COUNTER	12.2	12 - 15.10	%
TOTAL WBC COUNT Method: CELL COUNTER	6.91	4 - 11	thous/cumm
NEUTROPHIL Method: CELL COUNTER	62	40 - 75	%
LYMPHOCYTE Method: CELL COUNTER	29	20 - 40	%
EOSINOPHIL Method: CELL COUNTER	03	01 - 06	%
MONOCYTE Method: CELL COUNTER	06	02 - 08	%
BASOPHIL Method: CELL COUNTER	00	00 - 01	%
PLATELET COUNT Method: CELL COUNTER	291	150 - 450	lacs/cumm
ERYTHROCYTE SEDIMENTATION RATE (ESR)			
ERYTHROCYTE SEDIMENTATION RATE (ESR) Method: Westergren	12	00 - 20	mm/hr

End of the report

PATIENT NAME: MRS.RAKHI NAG CHOUDHURY
REF BY:- BOB

AGE / SEX: 36YRS/F
DATE: 25/03/2023

USG ABDOMEN

Liver: Liver is normal in size cm smooth in outline & echotexture. IHBR's are not dilated. CBD is not dilated. Portal vein and hepatic veins are normal.

Gall bladder: Distended & normal.

Pancreas & Paraaortic Region: Normal.

Spleen: Is normal in size measures cm, and echotexture.

Kidneys	RIGHT	LEFT
SIZE	10.2x3.5Cm	10.5 x 4Cm
CORTICAL ECHOGENICITY	Normal	Normal
CORTICOMEDULLARY DIFFERENTIATION	Maintained	Maintained
PCS	Not Dilated	Not Dilated
Any other remarks	Nil	Nil

Urinary bladder: Distended & normal.

Uterus is normal in size (8.4 x 5.3 x 2.8 cm, Vol. – 65.7 cc) and echotexture. Endometrial thickness 4.8 mm. intramural fibroid 4.3 x 2 cm at anterior wall of uterus & 4.4 X 3.6 cm at posterior wall of uterus.

Right Ovary: Normal in size (2.7 x 1.6 cm) , shape and echotexture.

Left Ovary: Normal in size (4.5 x 1.8 cm) , shape and echotexture.

No evidence of free fluid in abdomen or pelvis.

IMPRESSION:

- TWO INTRAMURAL FIBROIDS SEEN IN ANTERIOR & POSTERIOR WALL OF UTERUS.

Advised clinical correlation/further evaluation if clinically indicated.

